



भारत सरकार

Government of India



आलोक कुमार सिंह

Alok Kumar Singh

जन्म तिथि / DOB : 30/06/1992

पुरुष / MALE



8788 2818 5231

मेरा आधार, मेरी पहचान

Handwritten signature

(for Health Checkup purpose)

Indra Diagnostic Centre Alambagh, Lucknow



Age / Gender: 29/Male
Patient ID: CDCA0121592122
Patient Name: Mr.ALOK KUMAR SINGH

Date and Time: 10th Jul 21 11:26 AM



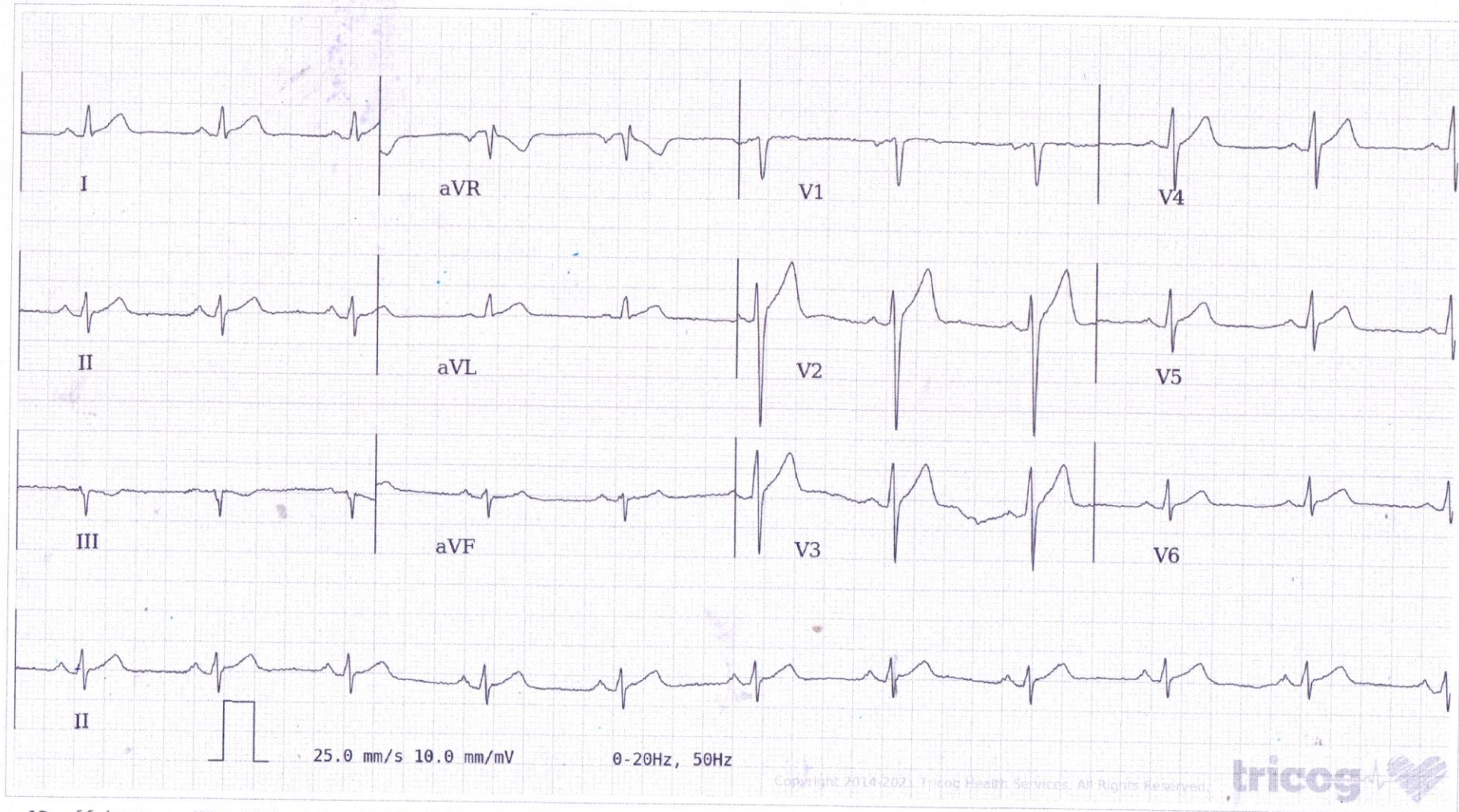

AR: 66 bpm VR: 66 bpm QRSD: 84 ms QT: 352 ms QTc: 369 ms PRI: 156 ms P-R-T: 35° -22° 25°

ECG Within Normal Limits: Sinus Rhythm, Normal Axis. Please correlate clinically.

AUTHORIZED BY

Dr. Charit
MD, DM: Cardiology

REPORTED BY

Dr Arunkumar Kakhandaki

63382

Disclaimer: Analysis in this report is based on ECG alone and should only be used as an adjunct to clinical history, symptoms and results of other invasive and non-invasive tests and must be interpreted by a qualified physician.