Indra Diagnostic Centre 1 Alambagh, Lucknow



Age / Gender: 25/Female
Patient ID: cdca0140762223
Patient Name: Miss.SHAILJA SINGH

Date and Time: 24th Sep 22 12:09 PM



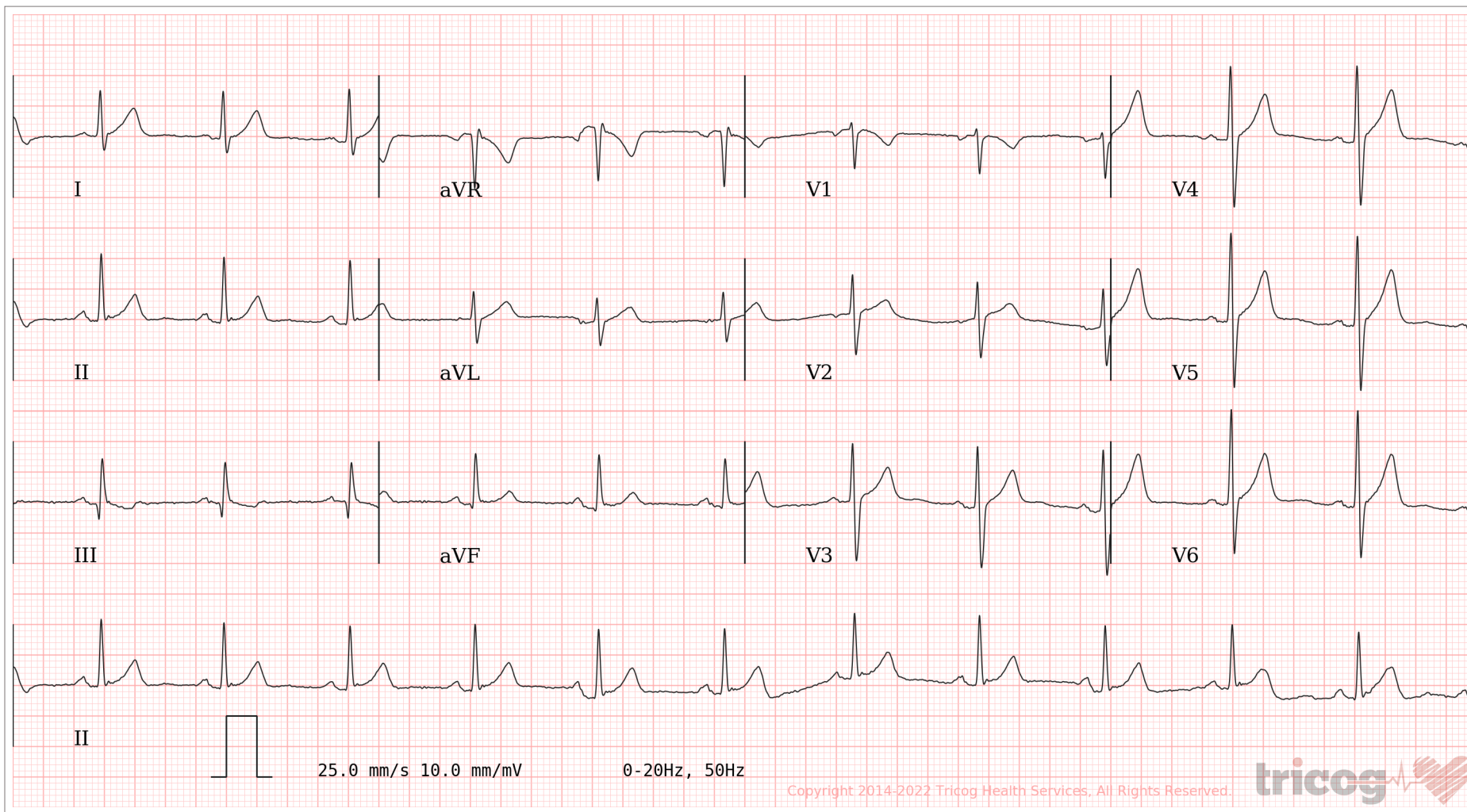

AR: 73bpm VR: 73bpm QRSD: 90ms QT: 342ms QTc: 376ms PRI: 138ms P-R-T: 65° 58° 27°

ECG Within Normal Limits: Sinus Rhythm, Normal Axis. Please correlate clinically.

AUTHORIZED BY

Dr. Charit
MD, DM: Cardiology

63382

REPORTED BY

Dr Nandhini V

111938

Disclaimer: Analysis in this report is based on ECG alone and should only be used as an adjunct to clinical history, symptoms and results of other invasive and non-invasive tests and must be interpreted by a qualified physician.