



**Health Check-up Certificate**

Company Name:- Mediwheel HDP Date:- 14/5/22  
Name: Mrs Anshu Rawat Age/Sex:- 39/f

Personal, Family & Occupational History	
General Appearance	No
Height in cm	Av
Weight in kg	68 kg
Pulse Rate/minute	88
BP in mmhg	130/86
Eye Examination	} N/A
ENT Examination or Audiometry	
Respiratory System	
Cardio Vascular System	
Gastro Intestinal System	
Genito Urinary System	
Central Nervous System	
Pathological Test	lip Pr - N/A, Uge - N/A gl Sg = A + 14, Ege ↑ Stool - N/A, gl Sugar - N/A
Radiologic and other studies	Sk, KFT, LFT = N/A
CXR-PA View	done = N/A
ECG	N/A
Spirometry	—
USA w/ Abd - N/A	

Doctor's Remark:- [Signature]

Doctor Signature & Stamp  
[Signature]  
19/5/22

NOT FOR MEDICOLEGAL PURPOSE



39 AM

:: OPD Billing ::

W - 68kg ✓  
H → 5cm

14



### METRO HOSPITAL & HEART INSTITUTE

(A unit of Sunhill Hospitals Private Ltd.), CIN No. U33201DL2006PTC156918

Reg. Off : 21, Community Centre, Preet Vihar, Delhi - 92

GST No.: 05AAKCS5409G1ZD

Plot No. F-1, Sector-6A, SIDCUL, Ranipur, Haridwar (UK) - 249403, www.metrohospitals.com

Phone No.: 01334-239040, 239042, 239053

#### BILL OF SUPPLY (OUTPATIENT CREDIT BILL)

Bill No	: MHWOP/202203076	Date/Time	: 14/05/2022 10:48
Name	: Mrs. Aarti Rawat	UHID	: MHWID/2022008628
Age/Sex	: 37 Y /Female	Category	: CASH
Address	: Mediwheel, Haridwar Uttarakhand India	Req. Dr.	: Dr. Krishna Kumar Caroli
Tel	: 9568262078		
Comp Name	: MEDIWHEEL#ARCOFEMI HEALTH LTD. (MEDIWHEEL_HARIDWAR)		

HEALTH CARE SERVICES	Req. No.	AMOUNT(Rs.)
Package - MediWheel Full Body Health Checkup Female Below 40(Rs.1900)Feb2022		1900.00
CBC (COMPLETE BLOOD COUNT/HAEMOGRAM)	10300145	
ESR	10300145	
URINE ROUTINE ANALYSIS	10300145	
STOOL ROUTINE EXAMINATION	10300145	
BLOOD GROUP	10300145	
BLOOD SUGAR -FASTING	10300145	
URINE SUGAR	10300145	
BLOOD SUGAR -PP	10300145	
HBIAC	10300145	
THYROID PROFILE	10300145	
LIPID PROFILE	10300145	
KFT (KIDNEY FUNCTION TEST)	10300145	
LFT (LIVER FUNCTION TEST)	10300145	
ECG	80087963	
TMT/ECHO	80087963	
X RAY CHEST PA View	70194266	
USG WHOLE ABDOMEN	70194266	
PAP SMEAR	10300145	
Dr. Physician Consultation (Second Visit)	Patient No 55	
Dr. Eye Consultation (Second Visit)	Patient No 54	

MA

MA

S.M.K.

Bill Amount: 1900.00  
Net Bill Amt Credit: 1900.00

Credit Bill Towards **MEDIWHEEL#ARCOFEMI HEALTH LTD.** an Amount of Rupees One Thousand Nine Hundred Only

Signature of Patient/Attendant.....  
Relation with patient.....  
Contact No.....  
Run Date : 14/05/2022 10:48

CASHIER  
Use Praveenrawat

GE MAC1200 ST METRO HOSPITAL HARIDWAR

GE Healthcare REF 10197281S1

LOT D708 MK 91 dpm

Name - Mrs Anshu Rajawat

Age - 37y/F

Date - 14-5-22

Interpretation:  
short PR interval  
occasional premature supraventricular complexes  
R/S inversion area between U1 and U2  
probably normal ECG

Measurement Results:

QRS	:	90 ms	
QT/QTcB	:	396 / 471 ms	
PR	:	114 ms	
P	:	94 ms	
RR/PP	:	706 / 705 ms	
P/QRS/T	:	75 / 50 / 25 degrees	
QTd/QTcBd	:	68 / 81 ms	
Sokolow	:	1.4 mV	
NK	:	11	

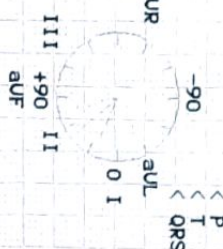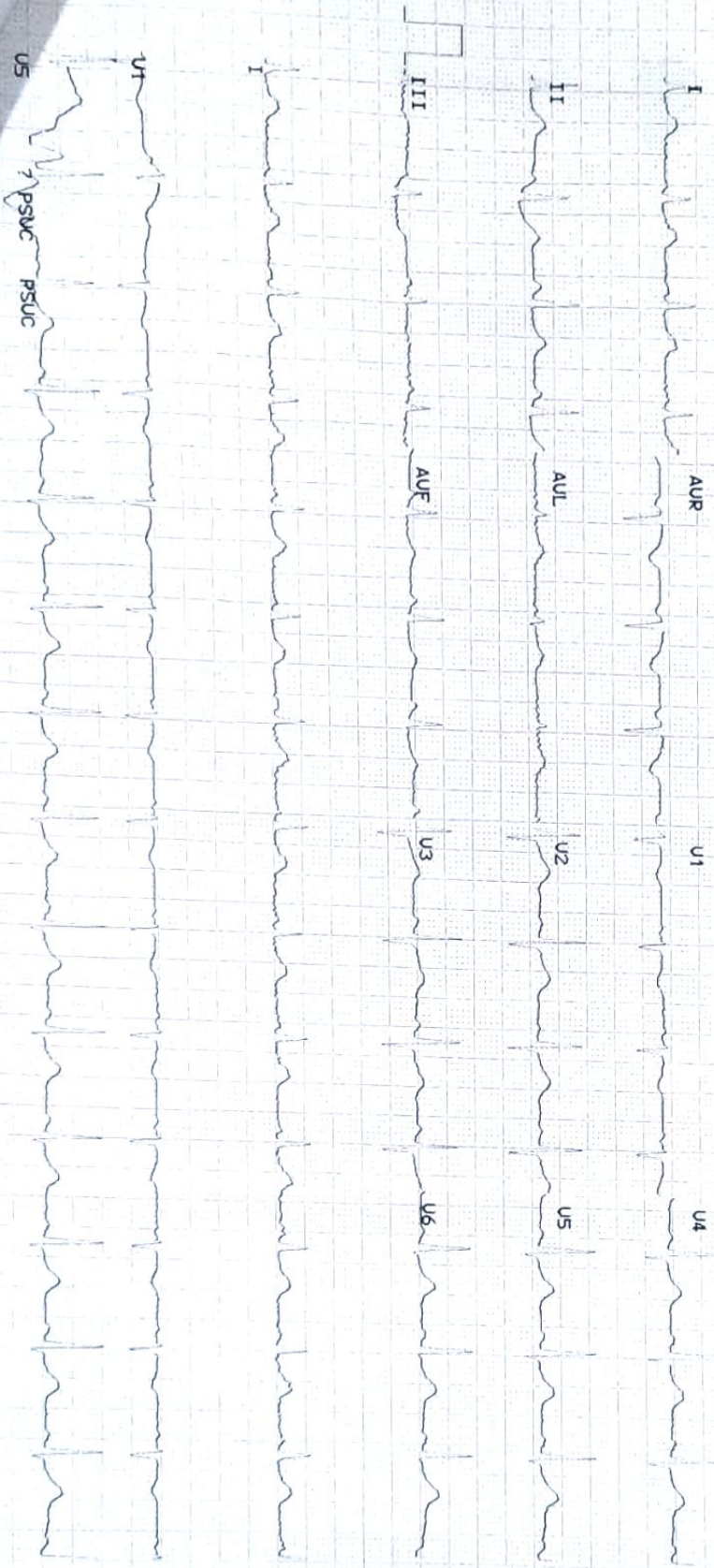

9/11/2022 11:53:06 2.5mm/s 10mm/mV ADS 50Hz 0.08 - 20Hz 4x2 SR3 Automatic U6.2 121 (1)

Unconfirmed report.

Pathology Report

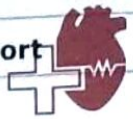

**METRO  
PATH LABS**

Name : Mrs. Aarti Rawat  
 Ref. By : Dr. Krishna Kumar Caroli  
 IP/OP : OP/202203076  
 Sample Date : 14/05/2022  
 Reporting Date: 14/05/2022

Age/Sex : 37 Y/F  
 UHID : 2022008628  
 (A unit of Sunhill Hospitals Private Limited)  
 Request No. : 1030045  
 (ISO 15189 Certified)  
 Sample Time : 14/05/2022  
 Reporting Time : 21:48  
 IN No.: 149211DLZ006PTC156918

Test	Result	Unit	Bio. Ref. Inter. Test Method
<b>Biochemistry</b>			
<b>LIPID PROFILE</b>			
TOTAL CHOLESTEROL	146.0	mg/dl	00-250.0
HDL-CHOLESTEROL	50.0	mg/dl	00-50.0
LDL	74.0	mg/dl	00-150.0
TRIGLYCERIDES	110.0	md/dl	30-150
VLDL	22.0	mg/dl	0-50
CHOL/HDL Ratio	2.9		<4.5
<b>Hematology</b>			
<b>CBC (COMPLETE BLOOD COUNT/HAEMOGRAM)</b>			
HB	12.1	gm/dl	F - 11.5-15
TLC	7100	/cumm	4000-11000
<b>DLC (WBC DIFFERENTIAL)</b>			
NEUTROPHILS	54	%	45-75
LYMPHOCYTES	36	%	25-45
EOSINOPHILS	06	%	1-6
MONOCYTES	04	%	2-8
BASOPHILS	00	%	<2
RBC	4.35	million	3.5-5.5
PCV	38.5	%	36-52
MCV	88.5	fL	80-100
MCH	27.8	PG	27-32
MCHC	31.4	gm/dl	31-37
PLATELET COUNT	3.90	lakh/cumm	1.5-4.5
RDW	12.6	%	11.5-15
<b>BLOOD GROUP</b>			
ABO	A		-
Rh	POSITIVE		-
ESR	22	mm/hr	20

\*\*\* End of Reports \*\*\*

Dr. Vishal Arora  
 MBBS, DCP  
 (Consultant Pathologist)

Checked By

**Note:**

1. These reports are mere estimation of values at that particular time and are liable to vary/change in different conditions in different laboratories.
2. The values are to be collaborated with clinical findings by qualified doctor and any alarming and unexpected results should be reported to Lab urgently for recheck and manual typing errors.
3. These reports are not valid for medicolegal purposes and all doctor unsigned reports should be considered provisional only.
4. All card based tests are screening test therefore need confirmation by other alternative test like (PCR, ELISA).

Plot No. F-1, Sector-6A, SIDCUL, Haridwar - 249 403  
 Emergency : +91 8191902600, Phone : 01334 - 239040 / 42 / 43, Fax : 01334 - 239043  
 E-mail : metroharidwar@metrohospitals.com, Website: www.metrohospitals.com

Regd. Office : 21, Community Center, Preet Vihar, New Delhi-110092

MHHI/CL/0116/Rev. No. 01

Pathology Report

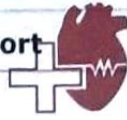

**METRO  
PATH LABS**

Name : Mrs. Aarti Rawat  
 Ref. By : Dr. Krishna Kumar Caroli  
 IP/OP : OP/202203076  
 Sample Date : 14/05/2022  
 Reporting Date: 14/05/2022

Age/Sex : 37 Y/F  
 UHID : 2022008678  
 Request No. : 10300145  
 Sample Time : 11:22  
 Reporting Time : 21:48  
(A unit of Sunhill Hospitals Private Limited)  
 ISO 9001:2015 Certified  
 CIN No: 143201DL2006PTC156918

Test	Result	Unit	Bio. Ref. Inter.	Test Method
------	--------	------	------------------	-------------

**Stool Examination**

STOOL ROUTINE EXAMINATION

MACROSCOPIC EXAMINATION

COLOUR	YELLOWISH		-NA	
CONSISTENCY	SEMI SOLID		-NA	
BLOOD	NIL		-NIL	
MUCUS	NIL		-NIL	

MICROSCOPIC EXAMINATION

PUS CELLS	0-1		-NIL	
RBC	NIL		-NIL	
VEGETABLE CELLS	NIL		-NIL	
OVA	NIL		-NIL	
CYSTS	NIL		-NIL	
OTHERS	NIL		-NIL	

\*\*\* End of Reports \*\*\*

Dr. Vishal Arora  
 MBBS, DCP  
 (Consultant Pathologist)

Checked By

**Note:**

1. These reports are mere estimation of values at that particular time and are liable to vary/change in different conditions in different laboratories.
2. The values are to be collaborated with clinical findings by qualified doctor and any alarming and unexpected results should be reported to Lab urgently for recheck and manual typing errors.
3. These reports are not valid for medicolegal purposes and all doctor unsigned reports should be considered provisional only.
4. All card based tests are screening test therefore need confirmation by other alternative test like (PCR, ELISA).

Plot No. F-1, Sector-6A, SIDCUL, Haridwar - 249 403  
 Emergency : +91 8191902600, Phone : 01334 - 239040 / 42 / 43, Fax : 01334 - 239043  
 E-mail : metroharidwar@metrohospitals.com, Website: www.metrohospitals.com

Regd. Office : 21, Community Center, Preet Vihar, New Delhi-110092

MHHI/CL/0116/Rev. No. 01

## Pathology Report

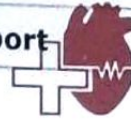

# METRO PATH LABS

Age/Sex : 37 Y/F  
 UHB : 2022008628  
 (A unit of Sunhill Hospitals Private Limited)  
 Request No. : 10300145  
 Sample Time : 14/05/2022  
 Reporting Time : 21:48  
 CIN No. 120101DL2006PTC156918  
 ISO 9001:2015 NABH Certified

Name : Mrs. Aarti Rawat  
 Ref. By : Dr. Krishna Kumar Caroli  
 IP/OP : OP/202203076  
 Sample Date : 14/05/2022  
 Reporting Date : 14/05/2022

Test	Result	Unit	Bio. Ref. Inter.	Test Method
<b>Biochemistry</b>				
HB1AC	6.0	%	4.5-6.3	
BLOOD SUGAR -FASTING	87.0	mg/dl	70.0-110.0	
BLOOD SUGAR -PP	100.0	mg/dl	70.0-140.0	
<b>LFT (LIVER FUNCTION TEST)</b>				
BILIRUBIN INDIRECT	0.30	mg/dl	0.2-0.8	
SGOT	27.0	U/L	10-42	
SGPT	30.0	U/L	10-42	
BILIRUBIN TOTAL	0.60	mg/dl	0.2-1.0	
ALKALINE PHOSPHATASE	46.0	IU/L	28-111	
BILIRUBIN DIRECT	0.30	mg/dl	0.1-0.4	
TOTAL PROTEIN	7.5	gm/dl	6.4-8.2	
ALBUMIN	4.0	g/dl	3.5-5.0	
GLOBULIN	3.5	gm/dl	2.0-4.0	
AG RATIO	1.1		-	
<b>KFT (KIDNEY FUNCTION TEST)</b>				
UREA	26.1	mg/dl	15-45	
SODIUM	139.0	mmol/L	135-155	
CREATININE	0.63	mg/dl	0.6-1.3	
URIC ACID	5.3	mg/dl	3.0-7.6	
BUN	12.4	mg/dl	05-20	
POTTASSIUM	4.0	mmol/L	3.5-5.5	
CALCIUM	10.1	mg/dl	8.5-10.5	
<b>Serology &amp; Immunology</b>				
<b>THYROID PROFILE</b>				
T3	2.35	nmol/L	1.70-3.10	
T4	10.8	µg/dl	5.95-15.4	
TSH	2.10	µIU/L	0.46-4.68	

\*\*\* End of Reports \*\*\*

Dr. Vishal Arora  
 MBBS, DCP  
 (Consultant Pathologist)

Checked By 

**Note:**

- These reports are mere estimation of values at that particular time and are liable to vary/change in different conditions in different laboratories.
- The values are to be collaborated with clinical findings by qualified doctor and any alarming and unexpected results should be reported to Lab urgently for recheck and manual typing errors.
- These reports are not valid for medicolegal purposes and all doctor unsigned reports should be considered provisional only.
- All card based tests are screening test therefore need confirmation by other alternative test like (PCR, ELISA).

Plot No. F-1, Sector-6A, SIDCUL, Haridwar - 249 403

Emergency : +91 8191902600, Phone : 01334 - 239040 / 42 / 43, Fax : 01334 - 239043

E-mail : metroharidwar@metrohospitals.com, Website: www.metrohospitals.com

Regd. Office : 21, Community Center, Preet Vihar, New Delhi-110092

MHHI/CL/0116/Rev. No. 01



**METRO**  
HOSPITAL & HEART INSTITUTE

(A unit of Sunhill Hospitals Private Limited)  
(NABH & ISO 9001: 2008 Certified)

**Radiology Investigation Report**

<b>Name</b>	: Mrs. Aarti Rawat	<b>Age/Sex</b>	: 37 Y/F
<b>Ref. By</b>	: Dr. Krishna Kumar Caroli	<b>UHID NO</b>	: 2022008628
<b>IP/OP</b>	: OP/202203076	<b>Request No</b>	: 70194266
<b>Date</b>	: 14/05/2022		

**X-RAY CHEST PA View**

Trachea is central.  
 Bilateral hila are normal in size & density.  
 Cardiac silhouette is normal.  
 Bilateral lung fields are clear.  
 Bilateral Costophrenic angles are normal.  
 Bilateral domes of diaphragm are normal in position & contour.  
 Bones and soft tissues are normal.

**IMPRESSION : Normal skiagram**

  
 DR. PRAKASH CHANDRA PANDEY  
 MBBS, DMRD  
 CONSULTANT RADIOLOGIST

**Note:**  
 (1) Not valid for medical-legal purposes  
 (2) This is a professional opinion based on imaging finding and not the diagnosis.  
 (3) In case of any discrepancy due to machine error or typing error, please get it rectified immediately.