

Patient Name : SUSHILA

Age / Gender : 29 years / Female

Endo ID : 153320

Organization : Goyal Diagnostics Profile

Referral : MEDIWHEEL

Collected Date & Time : Oct 22, 2023, 10:14 a.m.

Reported Date & Time : Oct 22, 2023, 11:05 a.m.

Sample ID :



232950015



Test Description	Value(s)	Unit(s)	Reference Range
HAEMATOLOGY			
Hemoglobin (HB)	11.9	gm/dl	13.5 - 18.0
Erythrocyte (RBC) Count	4.4	mil/cu.mm	4.7 - 6.0
Packed Cell Volume (PCV)	36.2	%	42 - 52
Mean Cell Volume (MCV)	82.4	FL	78 - 100
Mean Cell Haemoglobin (MCH)	27.0	Pg	27 - 31
Mean Corpuscular Hb Conc. (MCHC)	32.8	g/dl	32 - 36
Red Cell Distribution Width (RDW)	17.4	%	11.5 - 14.0
Total Leucocytes Count (WBC)	8500	Cell/cu.mm	4000 - 10000
Neutrophils	60	%	40 - 80
Lymphocytes	35	%	20 - 40
Monocytes	03	%	2 - 10
Eosinophils	02	%	1-6
Basophils	00	%	0-1
Mean Platelet Volume (MPV)	7.3	fL	7.2 - 11.7
PCT	0.16	%	0.2 - 0.5
Platelet Count	220	10 ³ /ul	150 - 450

END OF REPORT

Dr. Kusum Heda
M.D.(Patho.)

Dr. Nishi Prasad
M.D.(Patho.)

Consultant Radiologist & Sonologist

Dr. Roopa Goyal

MD (Radio-Diagnosis)

GOYAL
DIAGNOSTICS
4-D ULTRASOUND • COLOUR DOPPLER

SHOP NO. 16-17, 1ST FLOOR SHOPPING CENTRE, OPP. JLN HOSPITAL, AJMER -305 001 PHONE : 2428948

Patient Name : SUSHILA

Age / Gender : 29 years / Female

Endo ID : 153320

Organization : Goyal Diagnostics Profile

Referral : MEDIWHEEL



Collected Date & Time : Oct 22, 2023, 10:14 a.m.

Reported Date & Time : Oct 22, 2023, 11:23 a.m.

Sample ID :



232950015

Test Description	Value(s)	Unit(s)	Reference Range
------------------	----------	---------	-----------------

HAEMATOLOGY

ESR	14	mm	0 - 20
-----	----	----	--------

END OF REPORT

Dr. Kusum Heda
M.D.(Patho.)

Dr. Nishi Prasad
M.D.(Patho.)

Patient Name : SUSHILA

Age / Gender : 29 years / Female

Endo ID : 153320

Organization : Goyal Diagnostics Profile

Referral : MEDIWHEEL

Collected Date & Time : Oct 22, 2023, 10:14 a.m.

Reported Date & Time : Oct 22, 2023, 11:06 a.m.

Sample ID :



Test Description	Value(s)	Unit(s)	Reference Range
------------------	----------	---------	-----------------

CLINICAL PATHOLOGY

General Examination

Colour	Pale yellow		Pale Yellow
Transparency (Appearance)	S.Turbid		Clear
Reaction (pH)	Acidic		Acidic / Alkaline
Specific gravity	1.020		1.005-1.030

Chemical Examination

Urine Protein (Albumin)	Trace		NIL
Urine Glucose (Sugar)	NIL		NIL

Microscopic Examination

Pus cells (WBCs)	7-8	/hpf	0-4
Epithelial cells	35-40	/hpf	0-5
Red blood cells	NIL	/hpf	NIL
Crystals	Absent		Absent
Cast	Absent		Absent
Amorphous deposits	Absent		Absent
Bacteria	Present		Absent
Yeast cells	Absent		Absent

END OF REPORT

Dr. Kusum Heda
M.D.(Patho.)

Dr. Nishi Prasad
M.D.(Patho.)

Consultant Radiologist & Sonologist

Dr. Roopa Goyal

MD (Radio-Diagnosis)

GOYAL
DIAGNOSTICS
4-D ULTRASOUND • COLOUR DOPPLER

SHOP NO. 16-17, 1ST FLOOR SHOPPING CENTRE, OPP. JLN HOSPITAL, AJMER -305 001 PHONE : 2428948

Patient Name : SUSHILA

Age / Gender : 29 years / Female

Endo ID : 153320

Organization : Goyal Diagnostics Profile

Referral : MEDIWHEEL





Collected Date & Time : Oct 22, 2023, 10:14 a.m.

Reported Date & Time : Oct 22, 2023, 11:04 a.m.

Sample ID :





232950015

Test Description	Value(s)	Unit(s)	Reference Range
------------------	----------	---------	-----------------

HAEMATOLOGY

BLOOD GROUP ABO AND RHTYPE

'O' POSITIVE

Method : Gel Technique & Tube Agglutination

Medical Remark :

The blood group done is forward blood group only. In case of any discrepancy kindly contact the lab

END OF REPORT

Dr. Kusum Heda
M.D.(Patho.)

Dr. Nishi Prasad
M.D.(Patho.)

Patient Name : SUSHILA

Age / Gender : 29 years / Female

Endo ID : 153320

Organization : Goyal Diagnostics Profile

Referral : MEDIWHEEL



Collected Date & Time : Oct 22, 2023, 10:14 a.m.

Reported Date & Time : Oct 22, 2023, 11:05 a.m.

Sample ID :



232950015

Test Description	Value(s)	Unit(s)	Reference Range
BIOCHEMISTRY			
LIPID PROFILE			
Cholesterol Total Method : ENZYMETIC COLORIMETRIC METHOD CHOD - POD	182.0	mg/dL	130 -250
Triglycerides Method : ENZYMETIC COLORIMETRIC	90.2	mg/dL	60 -170
HDL Cholesterol Method : PHOSPHOTUNGSTIC ACID	45.7	mg/dL	Normal: 40-60 Major Risk for Heart: > 60
VLDL Cholesterol Method : Calculated	18.04	mg/dL	6 - 38
LDL Cholesterol Method : Calculated	118.26	mg/dL	Optimal < 100 Near / Above Optimal 100-129 Borderline High 130-159 High 160-189 Very High >or = 190
CHOL/HDL Ratio Method : Calculated	3.98		2.6-4.9
LDL/HDL Ratio Method : Calculated	2.59		0.5-3.4

END OF REPORT

Dr. Kusum Heda
M.D.(Patho.)

Dr. Nishi Prasad
M.D.(Patho.)

Patient Name : SUSHILA

Age / Gender : 29 years / Female

Endo ID : 153320

Organization : Goyal Diagnostics Profile

Referral : MEDIWHEEL





Collected Date & Time : Oct 22, 2023, 10:14 a.m.

Reported Date & Time : Oct 22, 2023, 11:05 a.m.

Sample ID :





232950015

Test Description	Value(s)	Unit(s)	Reference Range
BIOCHEMISTRY			
LIVER FUNCTION TEST			
Bilirubin - Total	0.69	gm/dl	0.0 - 1.20
Bilirubin - Direct	0.20	mg/dL	0.0 - 0.30
Bilirubin - Indirect	0.49	mg/dL	0.1 - 1.0
Method : Calculated			
ASPARTATE AMINO TRANSFERASE (SGOT-AST)	21.6	U/L	5.0 - 40.0
Method : IFCC with Serum			
ALANINE AMINO TRANSFERASE (SGPT-ALT)	19.6	U/L	5.0 - 40.0
Method : IFCC with POD Serum			
Alkaline Phosphatase	52.4	U/L	MALE & FEMALE 4-19 YEAR: 54-369 U/L 20-59 YEAR: 42-98 U/L >60 YEAR: 53-141 U/L
Method : IFCC with Serum			
Total Protein	6.82	g/dL	6.00 - 8.00
Method : Biuret, with Serum			
Albumin	4.11	g/dL	3.40 - 5.50
Method : Tech; BCG with Serum			
Globulin	2.71	g/dL	1.5 - 3.5
Method : Calculated			
A/G Ratio	1.52		1.5 - 2.5
Method : Calculated			

END OF REPORT

Dr. Kusum Heda
M.D.(Patho.)

Dr. Nishi Prasad
M.D.(Patho.)

Patient Name : SUSHILA

Age / Gender : 29 years / Female

Endo ID : 153320

Organization : Goyal Diagnostics Profile

Referral : MEDIWHEEL





Collected Date & Time : Oct 22, 2023, 10:14 a.m.

Reported Date & Time : Oct 22, 2023, 11:02 a.m.

Sample ID :





232950015

Test Description	Value(s)	Unit(s)	Reference Range
------------------	----------	---------	-----------------

HAEMATOLOGY

HbA1c (GLYCOSYLATED HEMOGLOBIN)

5.2

%

> 8% Action Suggested

BLOOD

7 - 8 % Good Control

Method : Nephelometry Methodology

6 - 7 % Near Normal Glycemia

< 6% Normal level

Instrument: Mispa i2

Clinical Information:

Glycated hemoglobin measurement is not appropriate where there has been a change in diet or treatment within 6 weeks. Hence, people with recent blood loss, hemolytic anemia, or genetic differences in the hemoglobin molecule (hemoglobinopathy and Hb variants viz: HbS, HbC, HbE, HbD, elevated HbF, as well as those that have donated blood recently, are not suitable for this test. Conditions associated with false increased HbA1C values: HbF, Uremia, Lead Poisoning, Hypertriglyceridemia, Alcoholism, Opiate addiction, Iron deficiency state, Postsplenectomy, Hyperbilirubinemia, Chronic aspirin therapy. Conditions associated with false low HbA1C values: HbS, HbC, Hemolytic anemia, Pregnancy, Acute or chronic blood loss

AVERAGE BLOOD GLUCOSE

102.54

90 - 120 Very Good Control

121 - 150 Adequate Control

151 - 180 Sub-optimal Control

181 - 210 Poor Control

> 211 Very Poor Control

****END OF REPORT****

Dr. Kusum Heda
M.D.(Patho.)

Dr. Nishi Prasad
M.D.(Patho.)

Patient Name : SUSHILA

Age / Gender : 29 years / Female

Endo ID : 153320

Organization : Goyal Diagnostics Profile

Referral : MEDIWHEEL

Collected Date & Time : Oct 22, 2023, 10:14 a.m.

Reported Date & Time : Oct 22, 2023, 11:05 a.m.

Sample ID :



Test Description	Value(s)	Unit(s)	Reference Range
IMMUNOLOGY			
T3-Triiodothyronine Method : CHEMILUMINOSCEANCE	1.08	ng/dL	0.60-1.81
T4-Thyroxine Method : CHEMILUMINOSCEANCE	9.1	ug/dL	4.5 -10.9
TSH -ULTRA SENSITIVE Method : CHEMILUMINOSCEANCE	4.36	uIU/mL	0.35-5.50

Interpretation:

TSH measurement is useful in screening and diagnosis for euthyroidism, hyperthyroidism and hypothyroidism. TSH levels may be affected by acute illness and drugs like doapmine and glucocorticoids. Low or undetectable TSH is suggestive of graves disease TSH between 5.5 to 15.0 with normal T3 T4 indicates impaired thyroid hormone or subclinical hypothyroidism or normal T3 T4 with slightly low TSH suggests subclinical Hyperthyroidism. TSH suppression does not reflect severity of hyperthyroidism therefore , measurement of FT3 FT4 is important. FreeT3 is first hormone to increase in early Hyperthyroidism. Only TSH level can prove to be misleading in patients on treatment. Therefore FreeT3 , FreeT4 along with TSH should be checked.

****END OF REPORT****

Dr. Kusum Heda
M.D.(Patho.)

Dr. Nishi Prasad
M.D.(Patho.)

Consultant Radiologist & Sonologist

Dr. Roopa Goyal

MD (Radio-Diagnosis)

GOYAL
DIAGNOSTICS
4-D ULTRASOUND • COLOUR DOPPLER

SHOP NO. 16-17, 1ST FLOOR SHOPPING CENTRE, OPP. JLN HOSPITAL, AJMER -305 001 PHONE : 2428948

Patient Name : SUSHILA

Age / Gender : 29 years / Female

Endo ID : 153320

Organization : Goyal Diagnostics Profile

Referral : MEDIWHEEL





Collected Date & Time : Oct 22, 2023, 10:14 a.m.

Reported Date & Time : Oct 22, 2023, 11:05 a.m.

Sample ID :





232950015

Test Description	Value(s)	Unit(s)	Reference Range
------------------	----------	---------	-----------------

BIOCHEMISTRY

Urea

21.8

mg/dL

10.0 - 40.0

Method : Uricase

CREATININE

0.74

mg/dL

0.60 - 1.40

Method : Serum, Jaffe

END OF REPORT

Dr. Kusum Heda
M.D.(Patho.)

Dr. Nishi Prasad
M.D.(Patho.)

Consultant Radiologist & Sonologist

Dr. Roopa Goyal

MD (Radio-Diagnosis)

GOYAL
DIAGNOSTICS
4-D ULTRASOUND • COLOUR DOPPLER

SHOP NO. 16-17, 1ST FLOOR SHOPPING CENTRE, OPP. JLN HOSPITAL, AJMER -305 001 PHONE : 2428948

Patient Name : SUSHILA

Age / Gender : 29 years / Female

Endo ID : 153320

Organization : Goyal Diagnostics Profile

Referral : MEDIWHEEL





Collected Date & Time : Oct 22, 2023, 10:14 a.m.

Reported Date & Time : Oct 22, 2023, 11:05 a.m.

Sample ID :





232950015

Test Description	Value(s)	Unit(s)	Reference Range
------------------	----------	---------	-----------------

BIOCHEMISTRY

Uric Acid	5.8	mg/dL	3.5-7.0
------------------	-----	-------	---------

Method : Uricase, Colorimetric

END OF REPORT

Dr. Kusum Heda
M.D.(Patho.)

Dr. Nishi Prasad
M.D.(Patho.)

Consultant Radiologist & Sonologist

Dr. Roopa Goyal

MD (Radio-Diagnosis)

GOYAL
DIAGNOSTICS
4-D ULTRASOUND • COLOUR DOPPLER

SHOP NO. 16-17, 1ST FLOOR SHOPPING CENTRE, OPP. JLN HOSPITAL, AJMER -305 001 PHONE : 2428948

Patient Name : SUSHILA

Age / Gender : 29 years / Female

Endo ID : 153320

Organization : Goyal Diagnostics Profile

Referral : MEDIWHEEL





Collected Date & Time : Oct 22, 2023, 10:14 a.m.

Reported Date & Time : Oct 22, 2023, 11:11 a.m.

Sample ID :



232950015

Test Description	Value(s)	Unit(s)	Reference Range
------------------	----------	---------	-----------------

BIOCHEMISTRY

Calcium

9.5

mg/dL

8.50 - 10.20

Method : Arsenazo III

****END OF REPORT****

Dr. Kusum Heda
M.D.(Patho.)

Dr. Nishi Prasad
M.D.(Patho.)

Consultant Radiologist & Sonologist

Dr. Roopa Goyal

MD (Radio-Diagnosis)

GOYAL
DIAGNOSTICS
4-D ULTRASOUND • COLOUR DOPPLER

SHOP NO. 16-17, 1ST FLOOR SHOPPING CENTRE, OPP. JLN HOSPITAL, AJMER -305 001 PHONE : 2428948

Patient Name : SUSHILA

Age / Gender : 29 years / Female

Endo ID : 153320

Organization : Goyal Diagnostics Profile

Referral : MEDIWHEEL





Collected Date & Time : Oct 22, 2023, 11:35 a.m.

Reported Date & Time : Oct 22, 2023, 11:58 a.m.

Sample ID :



232950045

Test Description	Value(s)	Unit(s)	Reference Range
------------------	----------	---------	-----------------

BIOCHEMISTRY

Gamma GT	22.7	U/L	5-36
----------	------	-----	------

Method : G-Glutamyl-Carboxy-Nitoanilide

Interpretation

A high GGT level can help rule out bone disease as the cause of an increased ALP level, but if GGT is low or normal, then an increased ALP is more likely due to bone disease. Even small amounts of alcohol within 24 hours of a GGT test may cause a temporary increase in the GGT.

END OF REPORT

Dr. Kusum Heda
M.D.(Patho.)

Dr. Nishi Prasad
M.D.(Patho.)

Consultant Radiologist & Sonologist

Dr. Roopa Goyal

MD (Radio-Diagnosis)

GOYAL
DIAGNOSTICS
4-D ULTRASOUND • COLOUR DOPPLER

SHOP NO. 16-17, 1ST FLOOR SHOPPING CENTRE, OPP. JLN HOSPITAL, AJMER -305 001 PHONE : 2428948

Patient Name : SUSHILA

Age / Gender : 29 years / Female

Endo ID : 153320

Organization : Goyal Diagnostics Profile

Referral : MEDIWHEEL





Collected Date & Time : Oct 22, 2023, 10:14 a.m.

Reported Date & Time : Oct 22, 2023, 11:05 a.m.

Sample ID :





232950015

Test Description	Value(s)	Unit(s)	Reference Range
------------------	----------	---------	-----------------

BIOCHEMISTRY

Glucose fasting	85.6	mg/dL	70.0-110.0
-----------------	------	-------	------------

Method : Fluoride Plasma-F, Hexokinase

END OF REPORT

Dr. Kusum Heda
M.D.(Patho.)

Dr. Nishi Prasad
M.D.(Patho.)

Consultant Radiologist & Sonologist

Dr. Roopa Goyal

MD (Radio-Diagnosis)

GOYAL
DIAGNOSTICS
4-D ULTRASOUND • COLOUR DOPPLER

SHOP NO. 16-17, 1ST FLOOR SHOPPING CENTRE, OPP. JLN HOSPITAL, AJMER -305 001 PHONE : 2428948

Patient Name : SUSHILA

Age / Gender : 29 years / Female

Endo ID : 153320

Organization : Goyal Diagnostics Profile

Referral : MEDIWHEEL





Collected Date & Time : Oct 22, 2023, 11:38 a.m.

Reported Date & Time : Oct 22, 2023, 11:57 a.m.

Sample ID :



232950047

Test Description	Value(s)	Unit(s)	Reference Range
------------------	----------	---------	-----------------

BIOCHEMISTRY

Blood Glucose-Post Prandial

104.4

mg/dL

70 - 140

Method : Hexokinase

END OF REPORT

Dr. Kusum Heda
M.D.(Patho.)

Dr. Nishi Prasad
M.D.(Patho.)

Consultant Radiologist & Sonologist

Dr. Roopa Goyal

MD (Radio-Diagnosis)

GOYAL
DIAGNOSTICS

4-D ULTRASOUND • COLOUR DOPPLER

SHOP NO. 16-17, 1ST FLOOR SHOPPING CENTRE, OPP. JLN HOSPITAL, AJMER -305 001 PHONE : 2428948

NAME - Mrs Sushila

AGE- 29 Yrs

DATE - 22-10-2023

REF BY- Mediwheel

SKIAGRAM CHEST PA VIEW

BOTH CP ANGLES ARE CLEAR

CARDIAC SIZE IS WITHIN NORMAL LIMITS

LUNG FIELDS ARE CLEAR

NAD IN HEART AND LUNGS .

Dr. ROOPA GOYAL (M.B.B.S., M.D.)
Consultant Radiologist & Sonologist
RMO-03450715600

भ्रूण लिंग परिक्षण करवाना जघन्य अपराध है। इसकी शिकायत 104 टोल फ्री सेवा पर की जा सकती है।

HOLTER TMT ECHOCARDIOGRAPHY SPIROMETRY DIGITAL X-RAY BMD OPG MAMMOGRAPHY CLINICAL LAB. PAP SMEAR FNAC
THE DIAGNOSIS, FINDING SHOULD ALWAYS BE CO-RELATED WITH THE CLINICAL AND OTHER INVESTIGATION FINDING WHERE APPLICABLE THIS REPORT IS NOT MEANT FOR MEDICO-LEGAL PURPOSE.

Consultant Radiologist & Sonologist

Dr. Roopa Goyal

MD (Radio-Diagnosis)

GOYAL
DIAGNOSTICS
4-D ULTRASOUND * COLOUR DOPPLER

SHOP NO. 16-17, 1ST FLOOR SHOPPING CENTRE, OPP. JLN HOSPITAL, AJMER -305 001 PHONE : 2428948

NAME - Mrs . Sushila

AGE - 29 Yrs

Date-- 22-10-2023

REF BY - Mediwheel

USG ABDOMEN-PELVIS

LIVER: is normal in size **12.1 cm** and shows homogeneous echotexture.
No evidence of intrahepatic biliary radicles dilatation / focal space occupying lesion.
The portal vein and common bile duct show normal caliber.

GALL BLADDER: distended and shows smooth walls. No evidence of sludge/ calculus . No evidence of pericholecystic collection.

SPLEEN: normal in size and shows normal echopattern.

PANCREAS: Normal in size , shape and position. Parenchyma is homogenous.

RT.KIDNEY- Normal in size, shape and position . Measures :-- **9.4 x 3.4 cm**
Cortex is homogenous. Corticomedullary differentiation is maintained
pelvicalyceal system is not dilated.
No evidence of any calculus is Seen

LT. KIDNEY- Normal in size, shape and position. Measures :-- **9.6 x 3.3 cm**
Cortex is homogenous. Corticomedullary differentiation is maintained.
pelvicalyceal system is not dilated.
No evidence of any calculus is Seen

URINARY BLADDER: is distended with Smooth walls.
No evidence of diverticulum or calculus

UTERUS: normal In Size Shape And Position **5.8 x 5.0 x 4.4 cm**
Myometrium is homogenous and normal in thickness.
Endometrium Is Normal

OVARY: both ovaries are normal in size and appear normal.
Right ovary:-- 3.4 x 2.2 cm
Left ovary :-- 3.0 x 1.9 cm

No evidence of ascites / pleural effusion.

IMPRESSION:-- Abdominal Organs are Within Normal Limits .

(Adv- clinical correlation, further evaluation)

Dr. ROOPA GOYAL (M.B.B.S., M.D.)
Consultant Radiologist & Sonologist
RMC No. 04507/15600

भ्रूण लिंग परिक्षण करवाना जघन्य अपराध है। इसकी शिकायत 104 टोल फ्री सेवा पर की जा सकती है।

STER TMT ECHOCARDIOGRAPHY SPIROMETRY DIGITAL X-RAY BMD OPG MAMMOGRAPHY CLINICAL LAB. PAP SMEAR FNAC
DIAGNOSIS, FINDING SHOULD ALWAYS BE CO-RELATED WITH THE CLINICAL AND OTHER INVESTIGATION FINDING WHERE APPLICABLE THIS REPORT IN NOT MEANT FOR MEDICO-LEGAL PURPOSE.



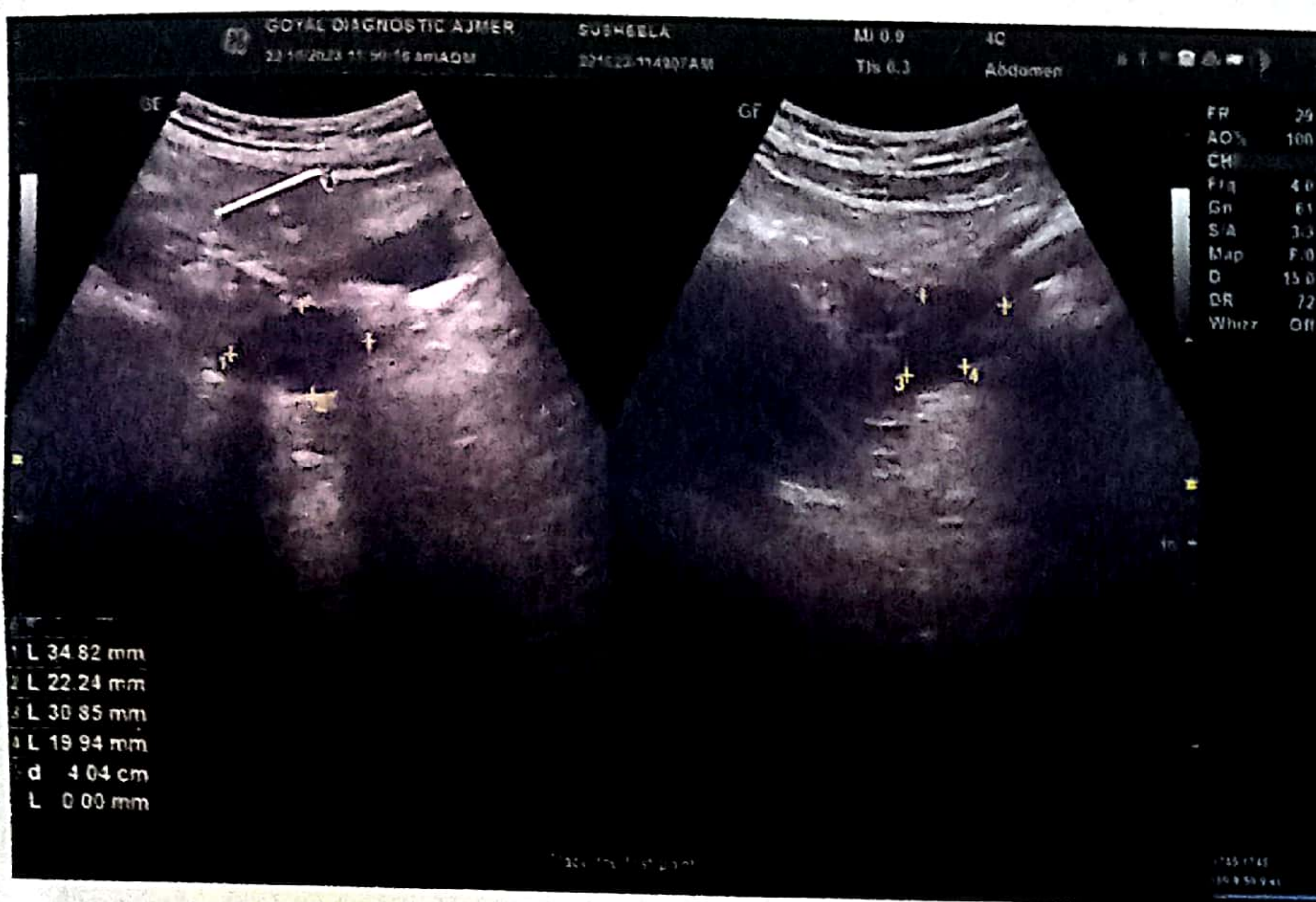

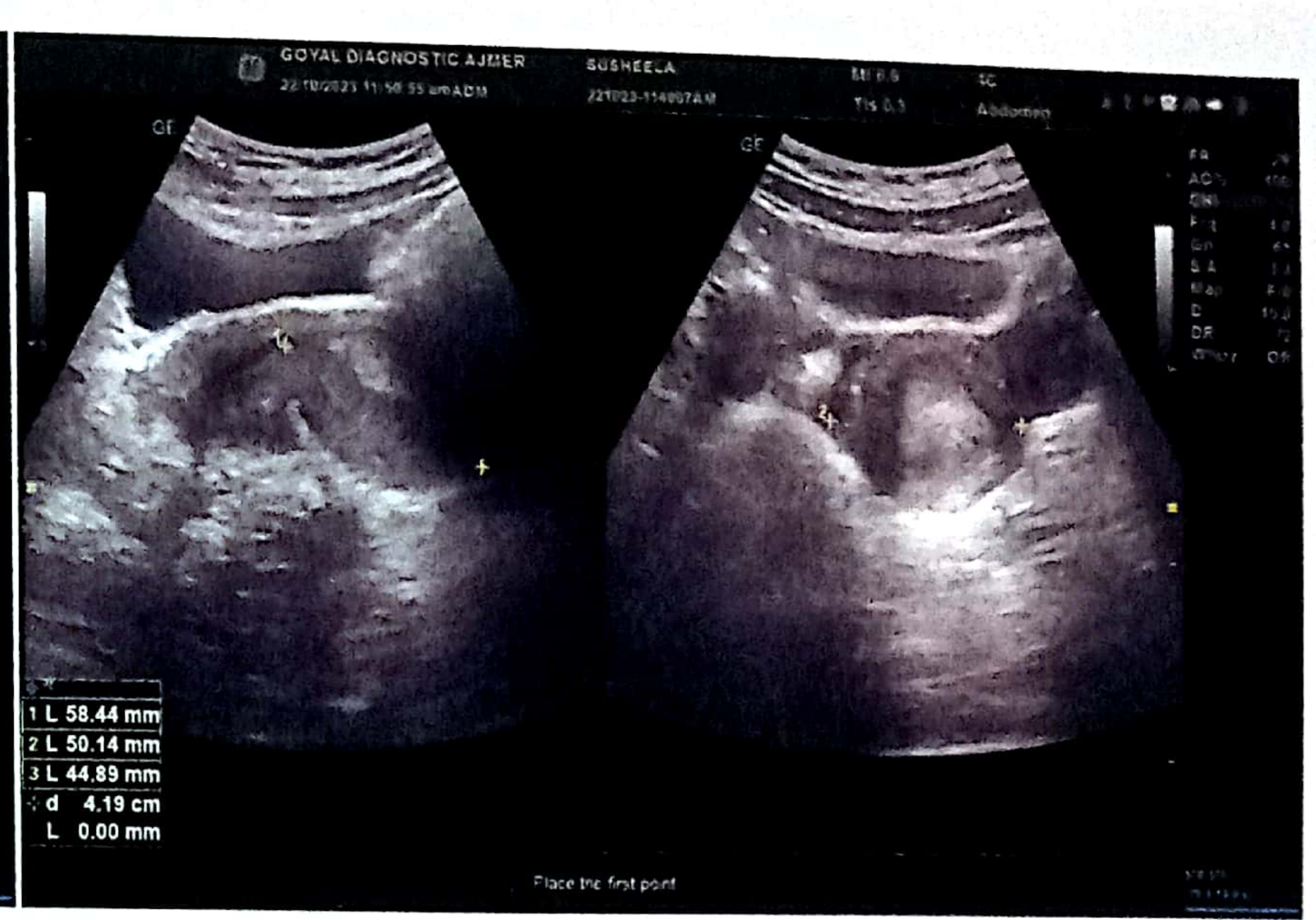

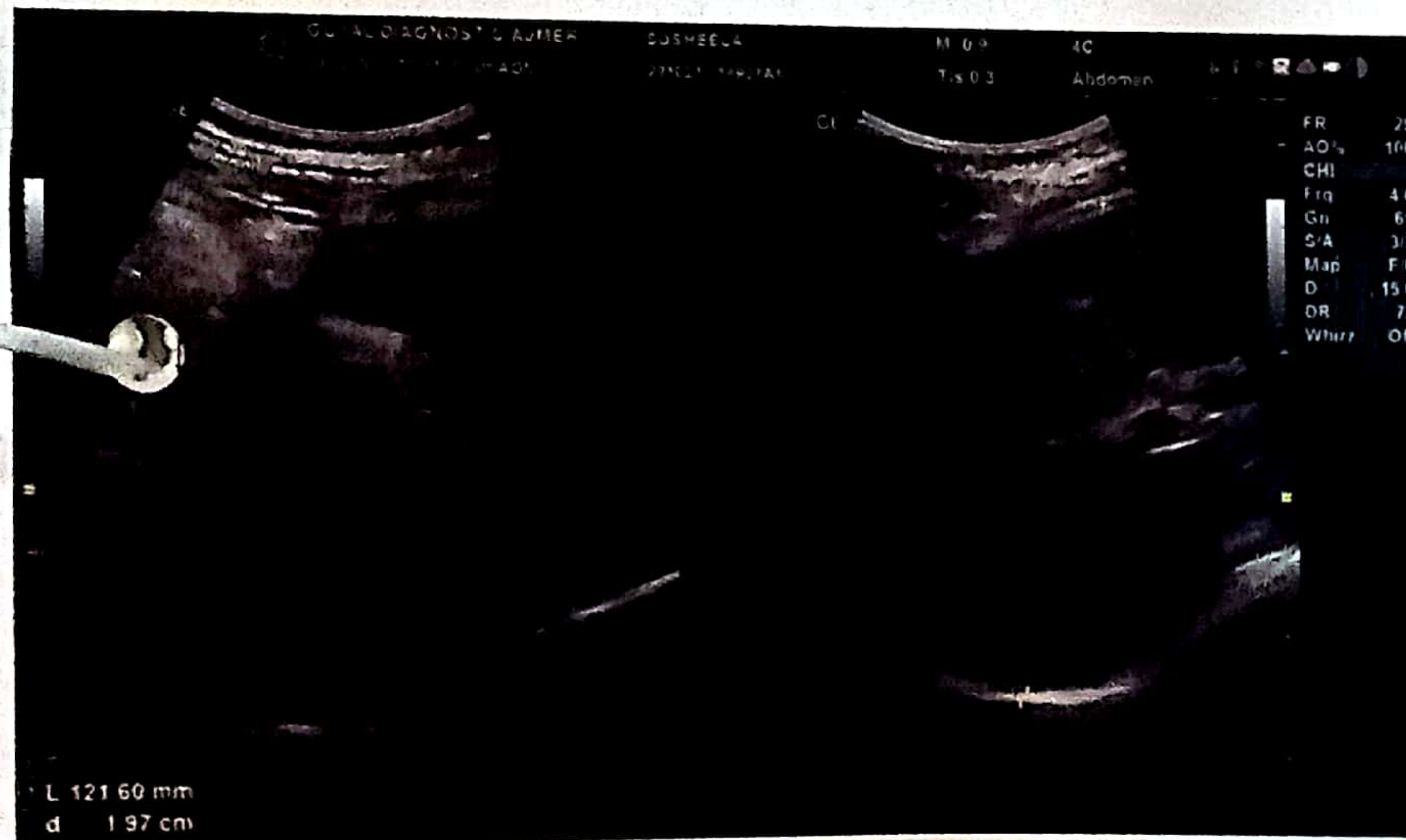

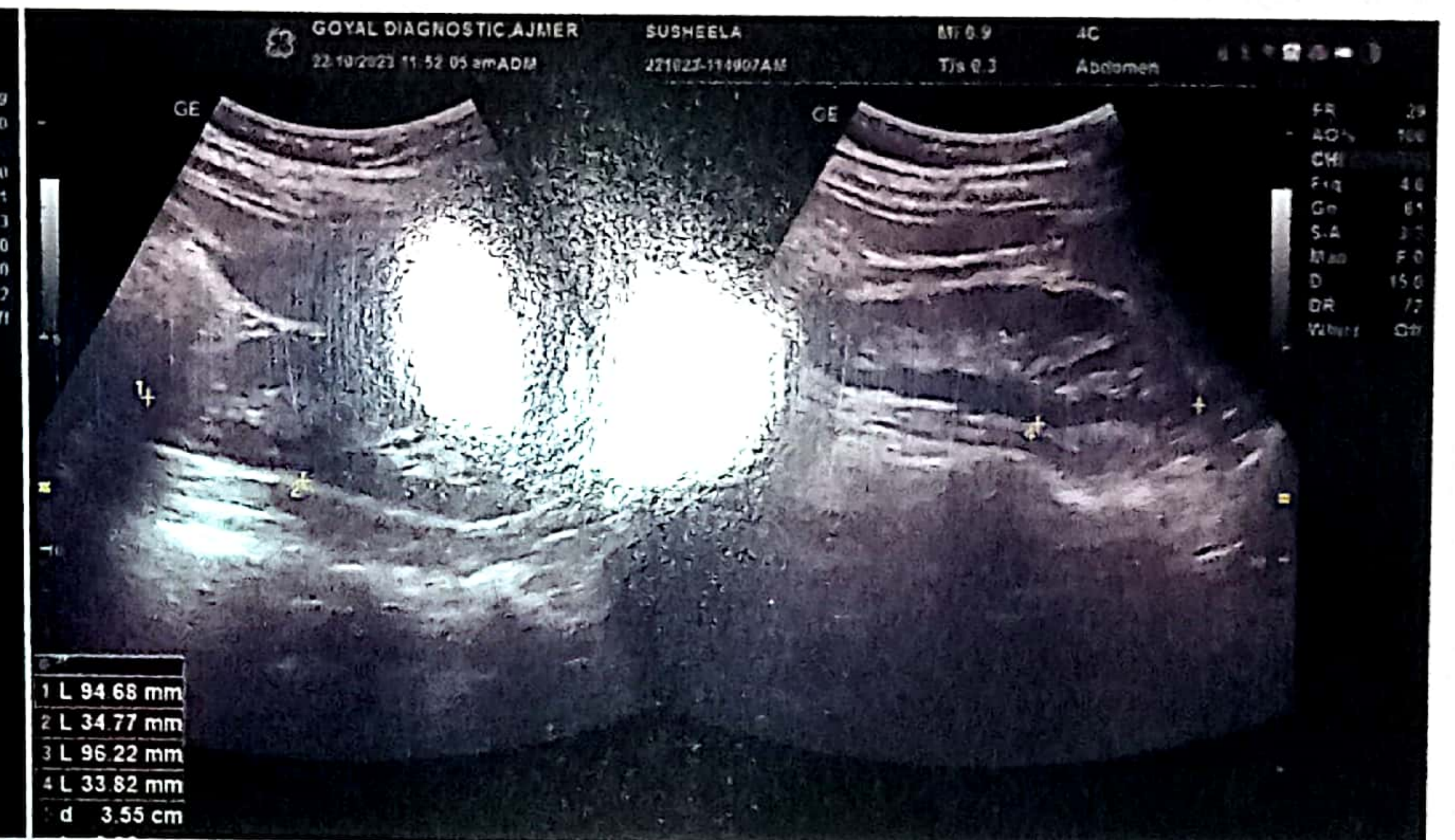

Consultant Radiologist & Sonologist

Dr. Roopa Goyal

MD (Radio-Diagnosis)

ROYAL
DIAGNOSTICS

4-D ULTRASOUND • COLOUR DOPPLER

SHOP NO. 16-17, 1ST FLOOR SHOPPING CENTRE, OPP. JLN HOSPITAL, AJMER -305 001 PHONE : 2428948

NAME	: MRS SUSHILA JI	DATE	: 22-10-2023
AGE	: 29 YEARS	REF BY	: MEDIWHEEL
SEX	: FEMALE		

INTERPRETATION SUMMARY

- . NORMAL CHAMBER DIMENSIONS
- . INTACT IAS/ IVS
- . ALL VALVES ARE NORMAL.
- . MILD TR
- . RVSP 30 MM HG
- . NO RWMA : LVEF 65 %
- . NO CLOT, VEGITATION.
- . NO PERICARDIAL EFFUSION
- . NORMAL PERICARDIUM .
- . SIZE OF MAIN PULMONARY ARTEY 20 MM

M.MODE/2D MEASUREMENTS (MM) & CALCULATIONS (ML)

LVID d	31.6	LVEDV	
LVID s	20.8	LVESV	
RVID(d)	---	SV	-
IVS d	9.3	F.S	35%
IVS S	13.0	EF	65%
LVPW d	9.9	C.O	-
LVPWS	13.6	MITRAL VALVE	-
AORTIC ROOT	25.1	EF SLOPE	-
LEFT ATRIUM	27.1	OPENING AMPLITUDE	-
AORTIC CUSP OPENING	-	E.P.S.S	-

DOPPLER MEASUREMENTS & CALCULATIONS:

STRUCTURE	MORPHOLOGY	VELOCITY(cm/sec.)	GRADIENT P/M	REGURGITATION
MITRAL VALVE	NORMAL	E- 129 A- 94	-	NIL
TRICUSPID VALVE	NORMAL	229	-	MILD
PUL VALVE	NORMAL	120	-	NIL
AORTIC VALVE	NORMAL	167	-	NIL

PULMONARY ARTERY	MITRAL VALVE AREA (BY P 1/2 T)
PEAK ACCELERATION TIME	PRESSURE HALF TIME
SYSTOLIC PRESSURE 30 MM HG	MVA

Dr. ROOPA GOYAL (M.B.B.S., M.D.)
Consultant Radiologist & Sonologist
Reg. No. 007115600

रिपोर्ट पर परीक्षण करवाना जघन्य अपराध है। इसकी शिकायत 104 टोल फ्री सेवा पर की जा सकती है।

MT ECHOCARDIOGRAPHY SPIROMETRY DIGITAL X-RAY BMD OPG MAMMOGRAPHY CLINICAL LAB. PAP SMEAR FNAC
FINDING SHOULD ALWAYS BE CO-RELATED WITH THE CLINICAL AND OTHER INVESTIGATION FINDING WHERE APPLICABLE THIS REPORT IN NOT MEANT FOR MEDICO-LEGAL PURPOSE.



2023.10.22 08:59



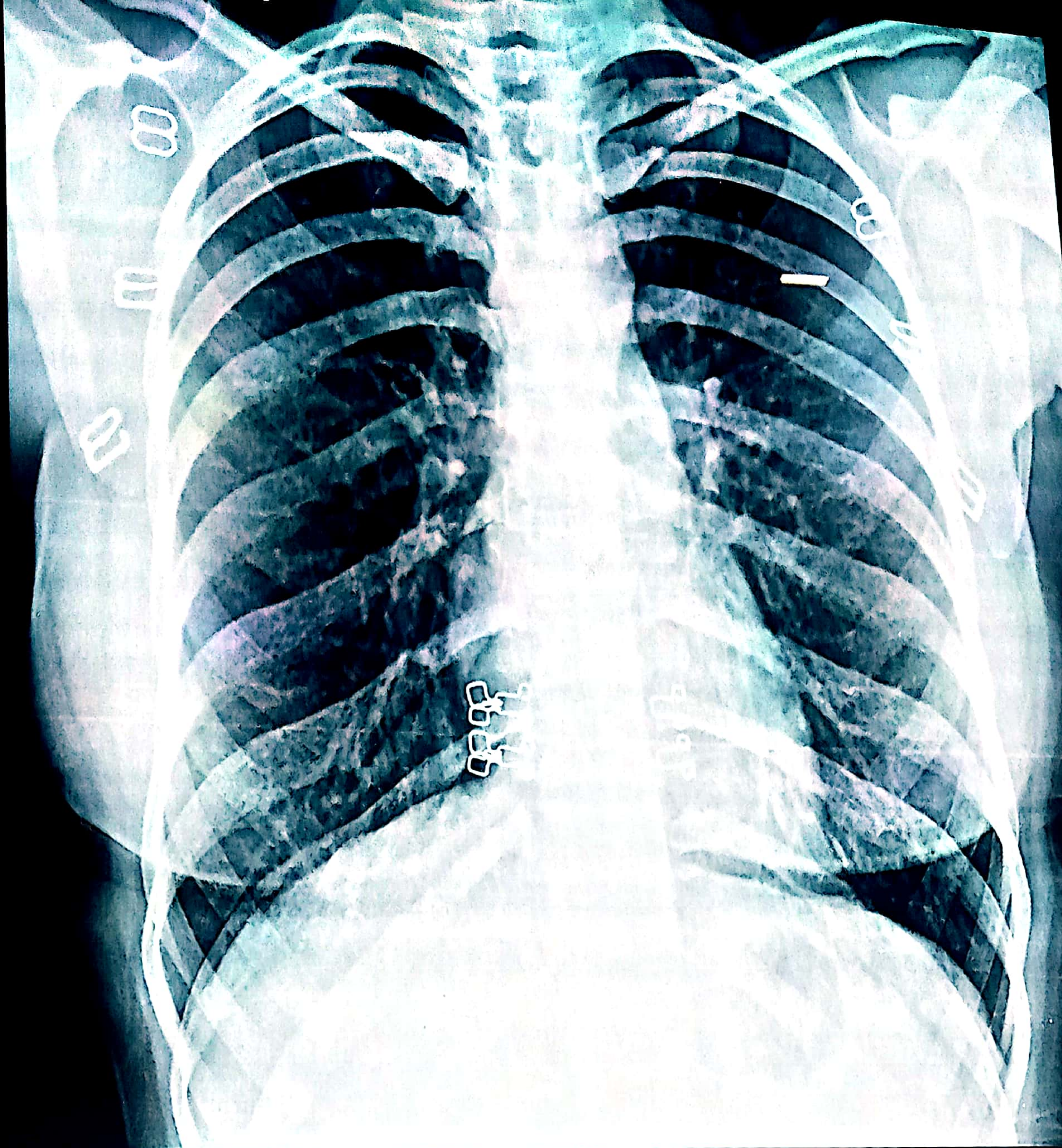

**MRS SUSHILA 29 2 F CHEST PA 22-Oct-23 08:49 AM
GOYAL DIAGNOSTIC CENTRE, OPP. J.L.N. HOSPITAL, AJME**

Patient Name Mrs. SUSHILA 29/F

October 22, 2023
Time: 08:47:59

P-QRS-T Axis (192)-(66)-(16) deg

PR Interval: 0.12 sec
QRS Duration: 0.088 Sec

RR Interval: 0.68 sec



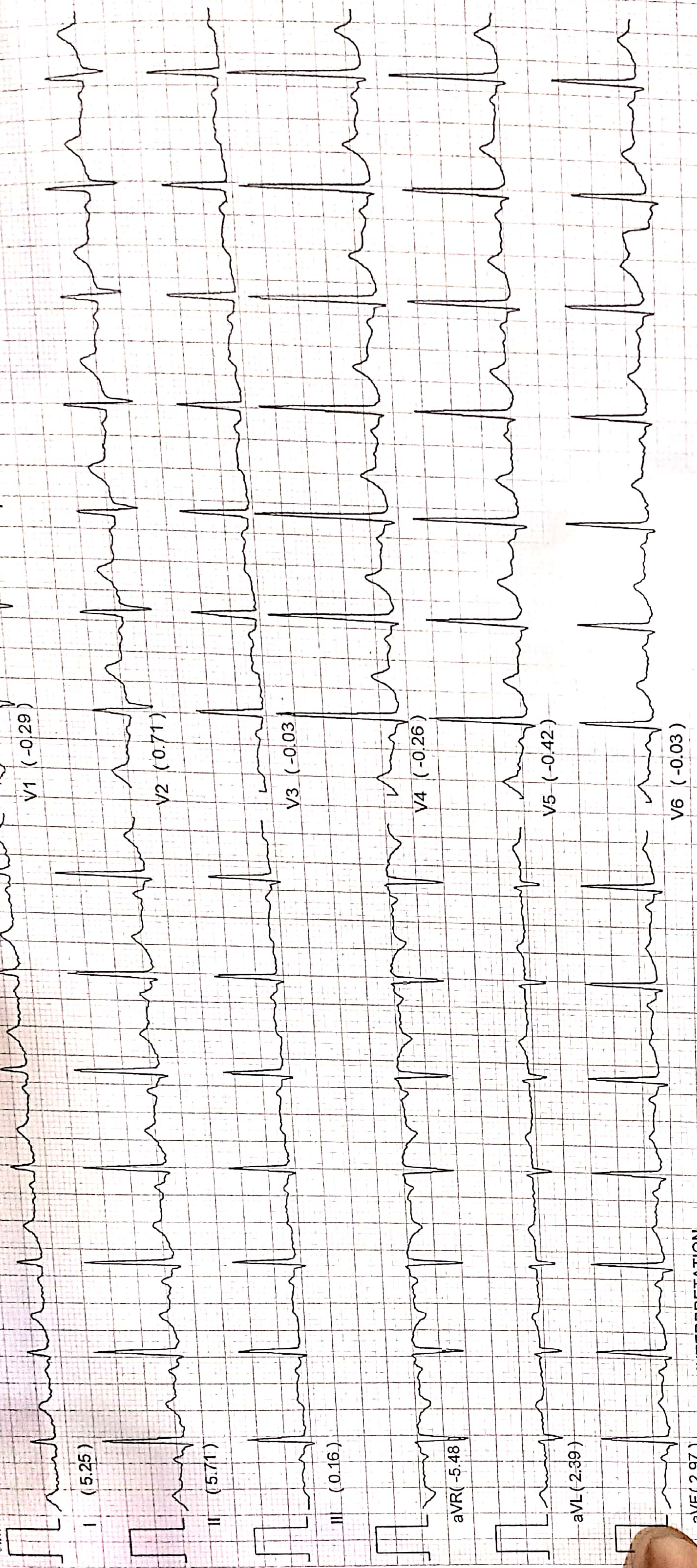

INTERPRETATION

Normal QRS Width, Normal QT interval, QRS Axis is normal,
 Junctional/Non Sinus Rhythm suspected, PR is short, T wave inversion in Lead III, V1,
 ECG not normal

DR
MD

Dr. ROOPA GOYAL (M.B.B.S., M.D.)
 Consultant Radiologist & Sonologist
 RMC No. - 004507/15600

*Unconfirmed Reporting, Refer to Clinician

10mm/mv, 25mm/sec NASAN Simul-G BL U 4.6/1.13