



MD. SHAHID JAMAL

77952



[Signature]

Bank of Baroda



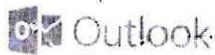

Type here to search Entire Mailbox

Privacy



Options



Sign out

Reply Reply All Forward X Junk Close

Fwd: Health Check up Booking Confirmed Request(bobE31394),Package Code-PKG10000242, Beneficiary Code-9677

Babloo Babloo [mansha8511@gmail.com]

To help protect your privacy, some content in this message has been blocked. If you're sure this message is from a trusted sender and you want to re-enable the blocked features, click here.

Sent: 10 March 2023 10:21

To: Shahid Izrail Mansoori Jamal

****सावधान:** यह मेल बैंक डोमेन के बाहर से आया है. अगर आप प्रेषक को नहीं जानते तो मेल में दी गयी लिंक पर क्लिक ना करें या अटैचमेंट ना खोलें.
****CAUTION:** THIS MAIL IS ORIGINATED FROM OUTSIDE OF THE BANK'S DOMAIN. DO NOT CLICK ON LINKS OR OPEN ATTACHMENTS UNLESS YOU KNOW THE SENDER.

----- Forwarded message -----

From: **Mediwheel** <wellness@mediwheel.in>

Date: Thu, Mar 2, 2023, 10:21 AM

Subject: Health Check up Booking Confirmed Request(bobE31394),Package Code-PKG10000242, Beneficiary Code-9677

To: <mansha8511@gmail.com>

Cc: <mediwheelwellness@gmail.com>

011-41195959

[Email:wellness@mediwheel.in](mailto:wellness@mediwheel.in)

Dear **MR. JAMAL SHAHID IZRAIL MANSOORI**,

Please find the confirmation for following request.

Booking Date : 01-03-2023
Package Name : Medi-Wheel Metro Full Body Health Checkup Male Above 40
Name of Diagnostic/Hospital : Dharamshila Narayana Superspeciality Hospital
Address of Diagnostic/Hospital : Vasundhara Enclave Near Ashok Nagar, Dallupura -110096
Contact Details : 9990840930
City : Delhi
State : DELHI
Pincode : 110096
Appointment Date : 11-03-2023
Confirmation Status : Confirmed
Preferred Time : 8:00am-8:30am
Comment : APPOINTMENT TIME 8:30AM

Instructions to undergo Health Check:

1. Please ensure you are on complete fasting for 10-To-12-Hours prior to check.
2. During fasting time do not take any kind of medication, alcohol, cigarettes, tobacco or any other liquids (except Water) in the morning.
3. Bring urine sample in a container if possible (containers are available at the Health Check centre).
4. Please bring all your medical prescriptions and previous health medical records with you.
5. Kindly inform the health check reception in case if you have a history of diabetes and cardiac problems.

For Women:

1. Pregnant Women or those suspecting are advised not to undergo any X-Ray test.
2. It is advisable not to undergo any Health Check during menstrual cycle.

Request you to reach half an hour before the scheduled time.

In case of further assistance, Please reach out to Team Mediwheel.

DEPARTMENT OF LABORATORY MEDICINE

Final Report

Patient Name : Mr Shahid Jamal MRN : 15050000146835 Gender/Age : MALE , 44y (31/12/1978)

Collected On : 11/03/2023 09:56 AM Received On : 11/03/2023 10:07 AM Reported On : 11/03/2023 04:07 PM

Barcode : Q52303110005 Specimen : Serum Consultant : Dr. Gaurav Jain(GENERAL MEDICINE)

Sample adequacy : Satisfactory Visit No : OP-001 Patient Mobile No : 8511530035

IMMUNOLOGY

Test	Result	Unit	Biological Reference Interval
Prostate Specific Antigen (PSA) (ECLIA/ ELFA)	0.228	ng/mL	<4.0



Dr. Amit Samadhiya
 MBBS, MD Biochemistry
 JUNIOR CONSULTANT

BIOCHEMISTRY

Test	Result	Unit	Biological Reference Interval
Fasting Blood Sugar (FBS) (GOD/POD)	99	mg/dL	74.0-106.0
Post Prandial Blood Sugar (PPBS) (Enzyme Method (GOD POD))	93.7 L	mg/dL	100.0-140.0
LIPID PROFILE (CHOL,TRIG,HDL,LDL,VLDL)			
Cholesterol Total (Non LDL Selective Elimination, CHOD/POD)	206.6 H	mg/dL	<200.0
Triglycerides (LIPASE/GK/GPO/POD)	149.4	mg/dL	<150.0
HDL Cholesterol (HDLC) (Colorimetric (Phosphotungstic Acid Method))	53.1	mg/dL	40.0-60.0
Non-HDL Cholesterol	153.5 H	mg/dL	<130.0
LDL Cholesterol (Turbidometric /Microtip)	135.42 H	mg/dL	<100.0
VLDL Cholesterol (Calculated)	29.9	mg/dL	0.0-40.0

Patient Name : Mr Shahid Jamal MRN : 15050000146835 Gender/Age : MALE , 44y (31/12/1978)

Cholesterol /HDL Ratio (Calculated) 3.9 - <4.5

THYROID PROFILE (T3, T4, TSH)

Tri Iodo Thyronine (T3) (ECLIA/ ELFA) 2.12 nmol/L 1.49-2.6

Thyroxine (T4) (ECLIA/ ELFA) 140 nmol/L 71.2-141.0

TSH (Thyroid Stimulating Hormone) (Electrochemiluminescence (ECLIA)) **4.73 H** uIU/ml 0.465-4.68

LIVER FUNCTION TEST(LFT)

Bilirubin Total (Azobilirubin Dyphylline) 0.55 mg/dL 0.2-1.3

Conjugated Bilirubin (Direct) (Dual Wavelength Reflectance) 0.21 mg/dL 0.0-0.4

Unconjugated Bilirubin (Indirect) (Calculated) 0.34 mg/dL 0.1-1.0

Total Protein (Biuret Method) 7.76 gm/dL 6.3-8.2

Serum Albumin (Bromcresol Green (BCG)) 4.84 gm/dL 3.5-5.0

Serum Globulin (Calculated) 2.93 gm/dL 2.3-3.5

Albumin To Globulin (A/G)Ratio (Calculated) 1.65 - 0.9-2.0

SGOT (AST) (P - Phosphate) 28.2 U/L 17.0-59.0

SGPT (ALT) (P - Phosphate) 22.4 U/L <50.0

Alkaline Phosphatase (ALP) (PNPP With Amp Buffer) 107.8 U/L 38.0-126.0

Gamma Glutamyl Transferase (GGT) (GCNA) 22.8 U/L 15.0-73.0



Dr. Amit Samadhiya
 MBBS, MD Biochemistry
 JUNIOR CONSULTANT

Patient Name : Mr Shahid Jamal MRN : 15050000146835 Gender/Age : MALE , 44y (31/12/1978)

HAEMATOLOGY

Test	Result	Unit	Biological Reference Interval
COMPLETE BLOOD COUNT (CBC)			
Haemoglobin (Hb%) (Spectrophotometry)	14.1	g/dL	13.0-17.0
Red Blood Cell Count (Electrical Impedance)	4.55	10 ⁶ /mm ³	4.5-6.5
PCV (Packed Cell Volume) / Hematocrit (Calculated)	42.6	%	40.0-54.0
MCV (Mean Corpuscular Volume) (Calculated)	94	μm ³	83.0-101.0
MCH (Mean Corpuscular Haemoglobin) (Calculated)	31.0	pg	27.0-32.0
MCHC (Mean Corpuscular Haemoglobin Concentration) (Calculated)	33.1	g/dL	32.0-36.0
Red Cell Distribution Width (RDW) (Calculated)	12.4	%	11.5-14.0
Platelet Count (Electrical Impedance)	110 L	10 ³ /mm ³	150.0-450.0
Total Leucocyte Count(WBC) (Electrical Impedance)	7.1	10 ³ /mm ³	4.0-11.0
DIFFERENTIAL COUNT (DC)			
Neutrophils (DHSS)	65.1	%	40.0-80.0
Lymphocytes (DHSS)	25.8	%	20.0-40.0
Monocytes (DHSS)	5.5	%	2.0-10.0
Eosinophils (DHSS)	3.1	%	1.0-6.0
Basophils (DHSS)	0.5	%	0.0-2.0
Absolute Neutrophil Count (Calculated)	4.63	10 ³ /mm ³	2.0-7.5
Absolute Lymphocyte Count (Calculated)	1.84	x10 ³ cells/μl	1.0-3.0
Absolute Monocyte Count (Calculated)	0.4	x10 ³ cells/μl	0.2-1.0

Patient Name : Mr Shahid Jamal MRN : 15050000146835 Gender/Age : MALE , 44y (31/12/1978)

Absolute Eosinophil Count (Calculated)	0.23	$\times 10^3$ cells/ μ l	0.02-0.5
Absolute Basophil Count (Calculated)	0.04	$\times 10^3$ cells/ μ l	0.02-0.1

As per the recommendation of International Council for Standardization in Hematology, the differential counts are additionally being reported as absolute numbers.

Erythrocyte Sedimentation Rate (ESR) (Modified Westergren Method)	05	mm/hr	0.0-15.0
---	----	-------	----------

--End of Report--



Dr. Prachi
MBBS, MD Pathology
JUNIOR CONSULTANT

Note

- Abnormal results are highlighted.
- Results relate to the sample only.
- Kindly correlate clinically.



DEPARTMENT OF LABORATORY MEDICINE

Patient Name : Mr Shahid Jamal MRN : 15050000146835 Gender/Age : MALE , 44y (31/12/1978)

Collected On : 11/03/2023 09:56 AM Received On : 11/03/2023 10:07 AM Reported On : 11/03/2023 03:22 PM

Barcode : D62303110145 Specimen : Whole Blood Consultant : Dr. Gaurav Jain(GENERAL MEDICINE)

Sample adequacy : Satisfactory Visit No : OP-001 Patient Mobile No : 8511530035

BIOCHEMISTRY

Test	Result	Unit	Biological Reference Interval
HBA1C			
HbA1c (Enzymatic Method)	5.5	%	Normal: 4.0-5.6 Pre Diabetes: 5.7-6.4 Diabetes: => 6.5 ADA Recommendation 2017
Estimated Average Glucose	111.15	-	-

Interpretation:

- HbA1C above 6.5% can be used to diagnose diabetes provided the patient has symptoms. If the patient does not have symptoms with HbA1C>6.5%, repeat measurement on further sample. If the repeat test result is <6.5%, consider as diabetes high risk and repeat measurement after 6 months.
- HbA1C measurement is not appropriate in diagnosing diabetes in children, suspicion of type 1 diabetes, symptoms of diabetes for less than 2 months, pregnancy, hemoglobinopathies, medications that may result sudden increase in glucose, anemia, renal failure, HIV infection, malignancies, severe chronic hepatic, and renal disease.
- Any sample with >15% should be suspected of having a haemoglobin variant.

Interpretation Notes

- HbA1c provides an index of average blood glucose levels over the past 8 - 12 weeks and is a much better indicator of long term glycemic control as compared to blood and urinary glucose determinations. Target goals of < 7.0 % may be beneficial in patients. Please co-relate with Blood Sugar Fasting.

RENAL PACKAGE - 2 (RFT FASTING)

Fasting Blood Sugar (FBS) (GOD/POD)	98.5	mg/dL	74.0-106.0
Blood Urea Nitrogen (BUN) (Urease, UV)	19.0	mg/dL	9.0-20.0

SERUM CREATININE

Serum Creatinine (Enzymatic Two Point Rate - Creatinine Amidohydrolyase)	0.85	mg/dL	0.66-1.25
eGFR (Calculated)	98.0	mL/min/1.73m ²	Indicative of renal impairment < 60 Note:eGFR is inaccurate for Hemodynamically unstable patients eGFR is not applicable for less than 18 years of age.

Patient Name : Mr Shahid Jamal MRN : 15050000146835 Gender/Age : MALE , 44y (31/12/1978)

Serum Sodium (ISE Direct)	140.8	mmol/L	137.0-145.0
Serum Potassium (ISE Direct)	4.32	mmol/L	3.5-5.1
Serum Chloride (ISE Direct)	105.6	mmol/L	98.0-107.0
Serum Bicarbonate Level (Phosphoenolpyruvate Carboxylase /Mdh Enzymatic End Piont Assay)	23.3	mmol/L	22.0-30.0
Serum Calcium (Arsezano III Dye Binding Method)	9.21	mg/dL	8.4-10.2
Serum Magnesium (Formazan Dye)	2.11	mg/dL	1.6-2.3
Serum Uric Acid (Colorimetric - Uricase,Peroxidase)	5.63	mg/dL	3.5-8.5
Serum Phosphorus (Phosphomolybdate Reduction)	2.61	mg/dL	2.5-4.5



Dr. Amit Samadhiya
 MBBS, MD Biochemistry
 JUNIOR CONSULTANT

CLINICAL PATHOLOGY

Test	Result	Unit	Biological Reference Interval
URINE ROUTINE & MICROSCOPY			
PHYSICAL EXAMINATION			
Colour	Pale Yellow	-	-
Appearance	Clear	-	-
CHEMICAL EXAMINATION			
pH(Reaction) (Double Indicator Method)	6.0	-	4.8-7.5
Sp. Gravity (PKa Change Ionic Concentration Method)	1.030	-	1.002-1.030

Patient Name : Mr Shahid Jamal MRN : 15050000146835 Gender/Age : MALE , 44y (31/12/1978)

Protein (Protein Error Method)	Nil	-	Nil
Urine Glucose (GOD/POD)	Nil	-	Nil
Ketone Bodies	Negative	-	-
Blood Urine (Pseudo Peroxidase Method)	Nil	-	-
MICROSCOPIC EXAMINATION			
Pus Cells	1-2	/hpf	1-2
RBC	Nil	/hpf	0 - 3
Epithelial Cells	1-2	/hpf	2-3
Urine For Sugar (Fasting)	Nil	-	-
Urine For Sugar (Post Prandial)	Nil	-	-

Prachi

Dr. Prachi
 MBBS, MD Pathology
 JUNIOR CONSULTANT

BLOOD BANK LAB

Test	Result	Unit
BLOOD GROUP & RH TYPING		
Blood Group	"O"	-
RH Typing	Positive	-

--End of Report--

Patient Name : Mr Shahid Jamal MRN : 15050000146835 Gender/Age : MALE , 44y (31/12/1978)



Dr. Manoj Rawat
Consultant & HOD, Blood Bank Center
Consultant & HOD Blood Center

Note

- Abnormal results are highlighted.
- Results relate to the sample only.
- Kindly correlate clinically.


Patient Name	Shahid Jamal	Requested By	DR. GAURAV JAIN
MRN	15050000146835	Procedure DateTime	2023-03-11 12:13:26
Age/Sex	44Y 2M/Male	Hospital	NH-Dharamshila

Inv. No.: 6607

X-RAY CHEST (PA)

- Increased bronchovascular marking in bilateral middle zone with a nodular opacity in right middle zone ? parenchymal ? Bone island.
- Costophrenic angles are clear.
- Both domes of diaphragm are normal.
- Mediastinum and both hila are within normal limits.
- Cardiac size is normal.



Dr. (Col.)Vikas Rastogi
MBBS,MD
SR. CONSULTANT RADIOLOGIST
DML 89340

Patient Name	Shahid Jamal	Requested By	DR. GAURAV JAIN
MRN	15050000146835	Procedure DateTime	2023-03-11 11:04:11
Age/Sex	44Y 2M/Male	Hospital	NH-Dharamshila

Investigation No. 1973

ULTRASONOGRAPHY WHOLE ABDOMEN

Report:-

- **Liver :** Shows a normal contour & echopattern. Normal sized intrahepatic biliary and vascular channels are seen. No focal lesion. The common bile duct and portal vein are normal.
- **Gall bladder :** Normal in size with normal wall thickness and contents.
- **The pancreas :** The pancreas shows normal contour, echogenicity and size.
- **The spleen :** is normal in size, contour and echopattern.
- **The right kidney :** The right kidney has a normal contour & echopattern in the cortex, medulla and pelvicalyceal system measures 10.5 x 4.54 cm.
- **The left kidney :** The left kidney has a normal contour & echopattern in the cortex, medulla and pelvicalyceal system, measures 9.76 x 5.02 cm.
- Urinary bladder is normal in wall & contents.
- Prostate is normal in size, shape and parenchymal echopattern, measures 12 gm.
- No ascites seen.

Impression : Normal study.



Dr. SHAIENDRA KR. BHARDWAJ
MBBS, DNB (Radiodiagnosis)
CONSULTANT RADIOLOGIST

Transthoracic Echo color Doppler Report

Patient's Name	Mr. Shahid Jamal	Age/Sex	44Years/Male
Ref By:	Dr. Gaurav Jain	Date:	11/03/2023
MRN No.	15050000146835	PVT/MRD/IPD	Mediwheel full body Health Check Up

Final Interpretation

1. Normal sized cardiac chamber dimensions.
2. No Regional wall motion abnormality, LVEF = 55%.
3. MIP - Normal
4. Normal RV systolic function.
5. Trace MR, No AR, No PR, Trace TR (PASP - 20mmHg).
6. No clot/vegetation/pericardial effusion.
7. IVC normal with >50% collapsibility with respiration.

Morphology :-

- ❖ Left Ventricle: It is normal sized.
- ❖ Left Atrium: It is normal sized.
- ❖ Right Atrium: It is normal sized.
- ❖ Right Ventricle: It is normal sized. RV systolic function is normal.
- ❖ Aortic Valve: Aortic valve appears tricuspid & cusps are normal.
- ❖ Mitral Valve: open normally, Subvalvular apparatus appears normal.
- ❖ Tricuspid valve: It appears normal.
- ❖ Pulmonic Valve: It appears normal.
- ❖ Main Pulmonary artery & its branches: Appear normal.
- ❖ Pericardium: There is no pericardial effusion.

DOPPLER/COLOUR FLOW

<u>VALVE</u>	<u>MAX. VELOCITY cm/sec</u>	<u>PG/MG mmHg</u>	<u>REGURGITATION</u>
MITRAL	E- 87cm/sec, A- 77cm/sec		Trace MR
AORTIC	136		No AR
TRICUSPID	197	(PASP – 20mmHg)	Trace TR
PULMONARY	80		No PR

Contd.....

M MODE & 2D Measurements

	Observed values	Normal values
Aortic root diameter	28	20-34(mm)
Left atrium size	34	19-40(mm)
Left Ventricular Size diastole	43	ED 37-56(mm)
Left Ventricular Size systole	28	ES 22-40 (mm)
Inter ventricular Septum diastole	09	ED 6-10(mm)
Posterior Wall thickness diastole	08	ED 6-10(mm)
End Diastolic Volume	86	
End Systolic Volume	31	
LV Ejection Fraction (%)	55%	55%-75%

2D EXAMINATION DESCRIPTION

2D and M Mode examination done in multiple views revealed fair movement of both mitral leaflets. Aortic valve has three cusps & cusps are normal. Tricuspid valve leaflets move normally. Pulmonary valve is normal. Ascending Aorta is normal. Interatrial septum and interventricular septum are intact.

Dimension of left atrium and left ventricle are normal. No regional wall motion abnormality seen. Global LVEF is 55%. No intracardiac mass or thrombus seen.

Dr. Anand PandeySr. Consultant & Head
Cardiologist**Dr. Sajal Gupta**

Consultant Cardiologist

Dr. Amrendra Pandey
Consultant Cardiology**Dr. Rakesh Bachloo**

Consultant - Cardiology

Note:- This is a professional opinion based on imaging finding and not the diagnosis. Not valid for medico-legal purposes. In case of any discrepancy due to machine error or typing error, please get it rectified immediately.