

MRS. MAYA RAJENDRA RATHOR

38 YEARS / FEMALE

BOB

25-11-2023

Height: 154 Cms

Weight: 62 Kg

BP: - 130/80 mmhg

Pulse: - 65/- Regular

BMI: - 26.1 kg/m<sup>2</sup>

EYE: - NORMAL

The Medical Examiner should record the findings under one of the following categories:-  
Overweight



*D.S. Chhabra*  
DR. D.S. CHHABRA  
MBBS, M.D.  
Reg. No. 500

MRS. MAYA RAJENDRA RATHOR

38 Years /F

BANK OF BARODA

25-11-2023

**HEAMOGRAM**

Test Name	Results	Normal Range
Haemoglobin (HB)	13.1	11 - 16 gm%
R.B.C. Count	4.75	3.8 - 4.8 milli./cu.mm
PCV	40.0	36 - 46 %
MCV	84.21	80 - 98 fl
MCH	27.58	27 - 32 pg
MCHC	32.75	31.5 - 34.5 %
TOTAL WBC COUNT	8,100	4,000 to 11,000 /cu.mm
DIFFERENTIAL WBC COUNT	.	
Neutrophils	60	40 - 75 %
Lymphocytes	36	20 - 40 %
Monocytes	02	02 - 08 %
Eosinophils	02	01 - 05 %
Basophils	00	00 - 01 %
PLATELET COUNT	2.74	1.5 - 4 Lacs/cu.mm.
E.S.R	11	M- 0-10 at the end of 1 hr. F- 0-20 at the end of 1 hr

**Dr. POOJA PRAPANNA MD**

DR. POOJA PRAPANNA

M.D.

MRS. MAYA RAJENDRA RATHOR

38 Years /F

BANK OF BARODA

25-11-2023

**LIPID PROFILE**

Test Name	Results	Normal Range
TOTAL LIPIDS	519	400 - 700 mg/dl
CHOLESTROL	186.0	<200 mg/dl- Desirable 200 - 239 mg/dl - Borderline High >240 Mg/dl High
HDL CHOLESTROL	43.0	35- 60 mg/dl
TRIGLYCERIDE	97.0	<150 mg/dl Normal 150 - 199 mg/dl Borderline High 200 - 499 mg/dl High
LDL CHOLESTROL	123.6	<100 mg/dl Optimal 100- 129 mg/dl Borderline high 160 - 189 mg/dl High
VLDL CHOLESTROL	19.4	<40 mg/dl
RISK RATIO	4.33	3 - 6

**Dr. POOJA PRAPANNA**  
DR. POOJA PRAPANNA  
M.D.

MRS. MAYA RAJENDRA RATHOR

38 Years /F

BANK OF BARODA

25-11-2023

Test Name	Results	Normal Range
<b>BIOCHEMISTRY</b>		
FASTING BLOOD SUGAR	71.0	70 - 110 mg/dl
CREATININE	1.02	0.6 - 1.4 mg\dl
BUN	14.0	5 - 21 Mg/dl
URIC ACID	4.40	2.5 - 6.8 mg\dl
TOTAL PROTEIN	7.86	6.0 to 8.0 g/dl
ALBUMIN	3.45	3.2 to 5.0 g/dl
GLOBULIN	4.41	1.9 to 3.5
A:G RATIO	0.78	1.2 TO 2.3
ALKALINE PHOSPHATE	73.0	Adult - 42 - 128 IU/L Child - 150 - 630 IU/L
TOTAL BILIRUBIN	0.78	0 - 1 mg/dl
DIRECT BILIRUBIN	0.11	<0.25 mg/dl
INDIRECT BILIRUBIN	0.67	< 1.0 mg/dl
GAMA GT	19.0	5 - 43 Iu/l
S.G.O.T	22.0	0 - 45 IU/L
S.G.P.T	16.0	0 - 45 IU/L

**Dr. POOJA PRAPANNA**  
DR. POOJA PRAPANNA MD

M.D.

MRS. MAYA RAJENDRA RATHOR

38 Years /F

BANK OF BARODA

25-11-2023

Test Name	Results	Normal Range
-----------	---------	--------------

**HAEMATOLOGY PROFILE**

HBA1C	5.2	Normal 4-6 % Good Control 6-7 % Fair Control 7-8 % Unsatisfactory Control 8-10 % Poor Control Above 10 %
-------	-----	---

BLOOD GROUP

:-

"ABO " GROUP

"A"

Rh (D) Factor

Positive

(Cross matching & recheck of Blood Group is mandatory before any transfusion)

**Dr. POOJA PRAPANNA**Contd...**MD**

DR. POOJA PRAPANNA

M.D.

**MRS. MAYA RAJENDRA RATHOR****38 Years /F****BANK OF BARODA****25-11-2023****URINE EXAMINATION**

<b>Test Name</b>	<b>Results</b>	<b>Normal Range</b>
<b>PHYSICAL EXAMINATION</b>		
Quantity	30 ml	
Colour	Pale Yellow	
Appearance	Clear	
Deposits	Absent	
Specific Gravity	1.015	
Reaction	Acidic	
<b>CHEMICAL EXAMINATION</b>		
Albumin	Nil	
Sugar	Nil	
Ketones	Absent	
Bile Pigments	Negative	
Bile Salt	Negative	
Hematuria	Negative	
<b>MICROSCOPIC EXAMINATION</b>		
Pus Cells	1- 2 /hpf	
Red Blood Cells	Nil/hpf	
Epithelial Cell	1 - 2 /hpf	
Crystals	Nil	
Casts	Absent	

**Dr. POOJA PRAPANNA**  
DR. POOJA PRAPANNA **MD**

Note :- All pathological tests have technical and biological limitations. Please correlate clinically as well as with other investigative findings.  
A review should be requested in case of any disparity. This report is not valid for medicolegal purpose.

M.D.

Pt. Name: **MRS. MAYA RAJENDRA RATHOR**  
Ref. By: **BANK OF BARODA**

Age/Sex: **38 Yrs /F**  
Date: **25/Nov/2023**

---

**CYTOPATHOLOGY**

Material Received :- 1 Pap Smear Prepared.

Smear adequacy :- Satisfactory.

Fair no. clusters of superficial and intermediate squamous epithelial cells

Endocervical cells: Seen, with squamous metaplastic cells

Organism: Mixed flora (lactobacilli and coccobacilli seen)

Inflammatory cells :- Mild Acute inflammatory cells seen.

Reactive cellular changes seen

Negative for intraepithelial lesion or malignancy

Impression: Features are suggestive of Bacterial vaginosis

Advise: Follow up

**DR. POOJA PRAPANNA**  
**MD**  
DR. POOJA PRAPANNA  
M.D.

Note :- All pathological tests have technical and biological limitations. Please correlate clinically as well as with other investigative findings.

4D SONOGRAPHY • COLOR DOPPLER • ECHO • PATHOLOGY • DIGITAL X-RAY & OPG • TMT • ECG • HOLTER

MRS.MAYA RAJENDRA RATHOR

38 Yrs./F.

BANK OF BARODA

25th Nov, 2023

X-RAY CHEST PA VIEW

Bony cage is normal.

Trachea is central. C.P. angles are clear.

Cardiac contour and cardiothoracic ratio are normal.

Lung fields are clear.



**DR.D.S.CHHABRA.**  
M.D.



4D SONOGRAPHY • COLOR DOPPLER • ECHO • PATHOLOGY • DIGITAL X-RAY &amp; OPG • TMT • ECG • HOLTER

MRS. MAYA RAJENDRA RATHOR

38 Yrs/F

BOB

25th Nov, 2023

ABDOMINAL SONOGRAPHY

Liver is of normal size, shape, has smooth margins & regular contours and the parenchyma reveals normal echostructure. No focal lesion.

Gall bladder is of normal size, shape, has thin walls & the contents are clear fluid. No evidence of any calculus. Biliary tree is undilated.

Pancreas is normal, no focal / diffuse pathology. Spleen is normal.

Both kidneys are normal in size [ Rt. about 10 cms. & Lt. 11 cms. in length ] and are normal in shape. The renal outlines are smooth and regular, the cortical thickness is adequate and the parenchyma is normal in echostructure. No evidence of any calculus in both. The collecting system and ureter on both side are undilated.

Urinary bladder is normal in size, shape and has thin walls.

Uterus is of normal size [ measures about 7 x 4 x 2.7 cms. in diam.] and is normal in shape. The uterine outlines are smooth & regular and the myometrial echopattern is normal. Endometrial echoes are 4.5 mms. and are central. Uterine cavity is empty. No obvious mass lesion.

Both ovaries are normal in size, shape and echostructure. The larger follicle in right measures 12 mms. and in left 5 mms. ( 9th day ).

No pelvic mass / cyst or collection.

There is no ascitis. No obvious abdominal lymphadenopathy. No sub / supra diaphragmatic pathology on either side.

IMPRESSION :

Normal study.



DR.D.S.CHHABRA.  
M.D.



## LABORATORY REPORT



Name : Mrs. MAYA RATHORE	Sex/Age : Female / 38 Years	Case ID : 31101605999
Ref. By :	Dis. At :	Pt. ID :
Bill. Loc. : UNIQUE DIAGNOSTIC CENTRE INDORE		Pt. Loc. :
Reg Date and Time : 25-Nov-2023 11:25	Sample Type : Serum	Mobile No. :
Sample Date and Time : 25-Nov-2023 11:25	Sample Coll. By : non	Ref Id1 :
Report Date and Time : 25-Nov-2023 12:37	Acc. Remarks : -	Ref Id2 :

TEST	RESULTS	UNIT	BIOLOGICAL REF RANGE	REMARKS
<b>Thyroid Function Test</b>				
<b>Triiodothyronine (T3)</b> <small>CMIA</small>	<b>114.19</b>	ng/dL	58 - 159	
<b>Thyroxine (T4)</b> <small>CMIA</small>	<b>8.25</b>	µg/dL	5.5 - 11.0	
<b>TSH</b> <small>CMIA</small>	<b>1.56</b>	µIU/mL	0.4 - 4.2	

### INTERPRETATIONS

- Circulating TSH measurement has been used for screening for euthyroidism, screening and diagnosis for hyperthyroidism & hypothyroidism. Suppressed TSH (<0.01 µIU/mL) suggests a diagnosis of hyperthyroidism and elevated concentration (>7 µIU/mL) suggest hypothyroidism. TSH levels may be affected by acute illness and several medications including dopamine and glucocorticoids. Decreased (low or undetectable) in Graves disease. Increased in TSH secreting pituitary adenoma (secondary hyperthyroidism), PRTN and in hypothalamic disease thyrotropin (tertiary hyperthyroidism). Elevated in hypothyroidism (along with decreased T4) except for pituitary & hypothalamic disease.
- Mild to modest elevations in patient with normal T3 & T4 levels indicates impaired thyroid hormone reserves & incipient hypothyroidism (subclinical hypothyroidism).
- Mild to modest decrease with normal T3 & T4 indicates subclinical hyperthyroidism.
- Degree of TSH suppression does not reflect the severity of hyperthyroidism, therefore, measurement of free thyroid hormone levels is required in patient with a suppressed TSH level.

### CAUTIONS

Sick, hospitalized patients may have falsely low or transiently elevated thyroid stimulating hormone. Some patients who have been exposed to animal antigens, either in the environment or as part of treatment or imaging procedure, may have circulating antianimal antibodies present. These antibodies may interfere with the assay reagents to produce unreliable results.

### TSH ref range in pregnancy

First trimester  
Second trimester  
Third trimester

### Reference range (microIU/ml)

0.24 - 2.00  
0.43-2.2  
0.8-2.5

Note:(LL-VeryLow,L-Low,H-High,HH-VeryHigh ,A-Abnormal)

*Soma*

**Dr. Soma Yadav**  
M.D. (Pathology)

**Dr. A Mishra**  
M.D. Microbiology

Printed On : 25-Nov-2023 12:47

**DR. PRIYANK JAIN**

*M.D.,D.M.*

**CONSULTANT CARDIOLOGIST**

**UNIQUE DIAGNOSTIC CENTRE**

45-B, Jaora Compound,  
Opp. M.Y.Hospital, M.Y.H. Road,  
INDORE - 452 001. ( M. P. ).  
Phone : 2704118. 4082228

## **ECHOCARDIOGRAPHY REPORT**

<b>NAME</b>	<b>:</b>	<b>MRS. MAYA RAJENDRA RATHOR</b>	<b>Age</b>	<b>:</b>	<b>38 Yrs./ F</b>
<b>REFERRED BY</b>	<b>:</b>	<b>BANK OF BARODA</b>	<b>Date</b>	<b>:</b>	<b>25th Nov, 2023</b>

### **ECHOCARDIOGRAPHIC OPINION**

**INTERPRETATION :-**

- \*\* Normal sized cardiac chambers.
- \*\* Normal biventricular functions. LVEF : 60 %.
- \*\* Normal cardiac valves.

**DR. PRIYANK JAIN**  
**MBBS, MD, D.M.**  
**Reg. No. 19547**

**DR. PRIYANK JAIN. M.D.,D.M.**

---

## TWO DIMENSIONAL ECHOCARDIOGRAPHY

---

M Mode examination revealed normal movement of both mitral leaflets during diastole.

No SAM or mitral valve prolapse is seen.

Mitral valve opening is normal. No evidence of mitral valve prolapse is seen.

Tricuspid valve is normal, pulmonary valve is normal, aortic root is normal in size, dimensions of left atrium and left ventricle are normal.

Aortic cusps are not thickened and enclosure line is central.

Aortic valve has three cusps and its opening is not restricted.

2 - D imaging in PLAX, SAX and apical views revealed a normal sized left ventricle.

Movement of septum, anterior, posterior, inferior and lateral walls is normal. Global LVEF is 60 %.

Right atrium and right ventricle are normal in size.

Tricuspid valve leaflets move normally.

Pulmonary valve is normal.

Interatrial and interventricular septa are intact.

No intracardiac mass or thrombus is seen.

No pericardial pathology is observed.

## MEASUREMENTS :

[C]	DIMENSIONS	OBSERVED VALUES	Normal Values (For Adults)
1.	Aortic Root diameter	: 2.0 cms.	2.0-3.7 cm < 2.2 cm / M <sup>2</sup>
2.	Aortic Valve Opening	: 1.6 cms.	1.5-2.6 cm
3.	Right Ventricular Dimension	: --	
4.	Left Atrial Dimension	: 2.4 cms.	1.9-4.0 cm < 2.2 cm / M <sup>2</sup>
5.	Left Ventricular ED Dimension	: 4.1 cms.	3.7-5.6 cm < 3.2 cm / M <sup>2</sup>
6.	Left Ventricular ES Dimension	: 2.3 cms.	2.2-4.0 cm
7.	Inter Ventricular ED Septal thickness	: 1.2 cms.	0.6-1.2 cm
8.	Left Ventricular ED PW thickness	: 1.2 cms.	0.5-1.0 cm
9.	IVS / LVPW	: 01	< 1.3

---

[E]	INDICES OF LEFT VENTRICULAR FUNCTION		
1.	Mitral E - Septal Separation	: 0.5	< 0.9- cm
2.	Left Ventricular Ejection Fraction	: 60 %	60 - 80 %

---

---

**DOPPLER**

---

---

Peak Flow Velocity ( M/Sec.)		Peak Gradient ( mmHg.)	Regurgitation
MV	Normal	--	Normal
TV	Normal	--	Normal
AV	Normal	--	Normal
PV	Normal	--	Normal

PASP : Normal

\*\*\*\*\*



भारत सरकार  
Unique Identification Authority of India

संज्ञांक / Enrollment No. : 2046/31803/00189

26/11/2013

To  
Maya Rajendra Rathor  
माया राजेंद्र राठोर  
W/O: Rajendra  
malaharagadh  
malhargarh  
Malhargarh  
Melhargarh, Mandaur  
Madhya Pradesh - 458339  
9406671578

*Dr. D.S. Chhabra*  
M.B.B.S.  
Reg. No.-5007



KL580066965FT

58006696



आपका आधार क्रमांक / Your Aadhaar No. :

**2049 9917 0679**

आधार - आम आदमी का अधिकार



भारत सरकार

माया राजेंद्र राठोर  
Maya Rajendra Rathor



जन्म तिथि/DOB: 15/01/1985  
महिला / Female

**2049 9917 0679**



आधार - आम आदमी का अधिकार

*Maya*  
**Dr. D.S. Chhabra**  
M.B.B.S.  
Reg No.-5007

INDORE  
*Rajendra*

Mrs. Mayya <sup>BP</sup> Rechara

25-11-2023 10:51:40  
aVR

10mm/mV 0.25~35Hz AC50



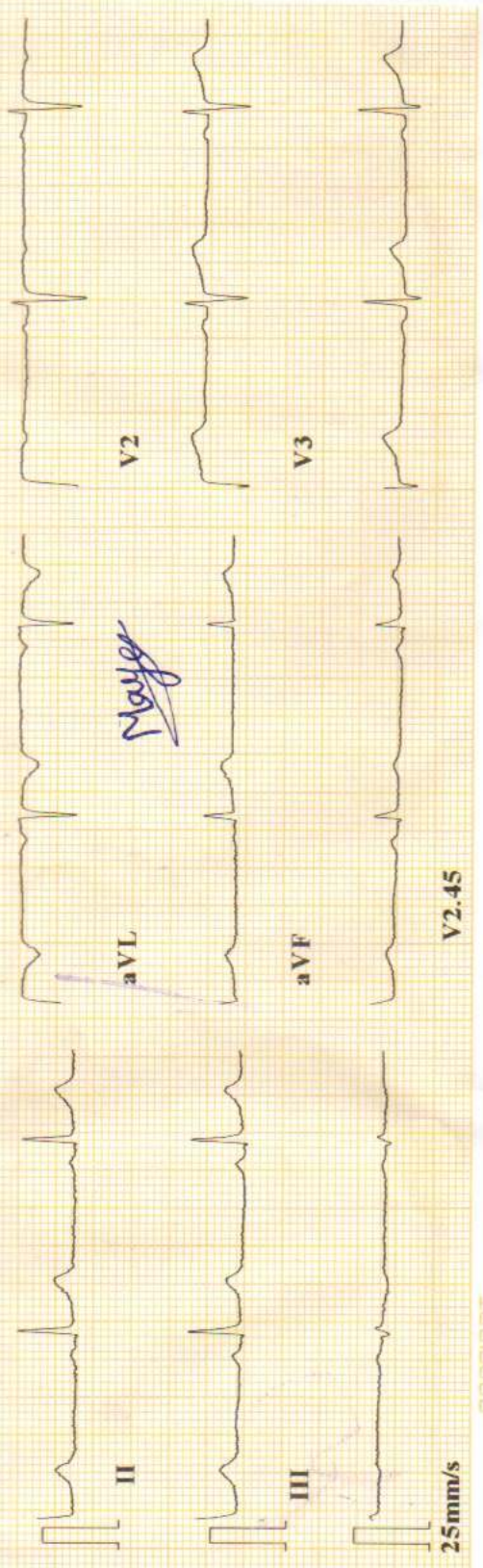

*MNL*

DR. HIRYANK JAIN  
M.B.S., M.D., D.M.  
F. NO. 1954 L

ID : 231125-1051		Minnesota Code:
Name :	38 yr	9-4-1(V3)
Age :	Female	
Sex :	mmHg	
BP :	cm	
Height :	kg	
Weight :		
HR :	59 bpm	Diagnosis Information:
P Dur :	107 ms	800: Sinus Rhythm
PR int :	156 ms	***Normal ECG***
QRS Dur :	92 ms	
QT/QTc int :	381/379 ms	
P/QRS/T axis :	59/34/23 °	
RV5/SV1 amp :	1.020/0.814 mV	
RV5+SV1 amp :	1.834 mV	
RV6/SV2 amp :	0.939/0.587 mV	
Report Confirmed by: DR. HIRYANK JAIN		
		M.B.S., M.D., D.M.
		F. NO. 1954 L

CARDIART



# UNIQUE DIAGNOSTIC CENTRE INDORE

Ref. by : BANK OK BARO  
 Done by : DR. PRIYANK JAIN. M.D.,D.M.

25 Nov 2023  
 Name : MRS. MAYA RAJENDRA RATHORE



