

Age **35** **8** **6**
years months days

Gender **Female**

Heart Rate **70 bpm**

Patient Vitals

BP: NA
Weight: 67 kg
Height: 156 cm
Pulse: NA
Spo2: NA
Resp: NA
Others: _____

Measurements

QSRD: 84 ms
QT: 392 ms
QTc: 423 ms
PR: 130 ms
P-R-T: 38° 64° 35°



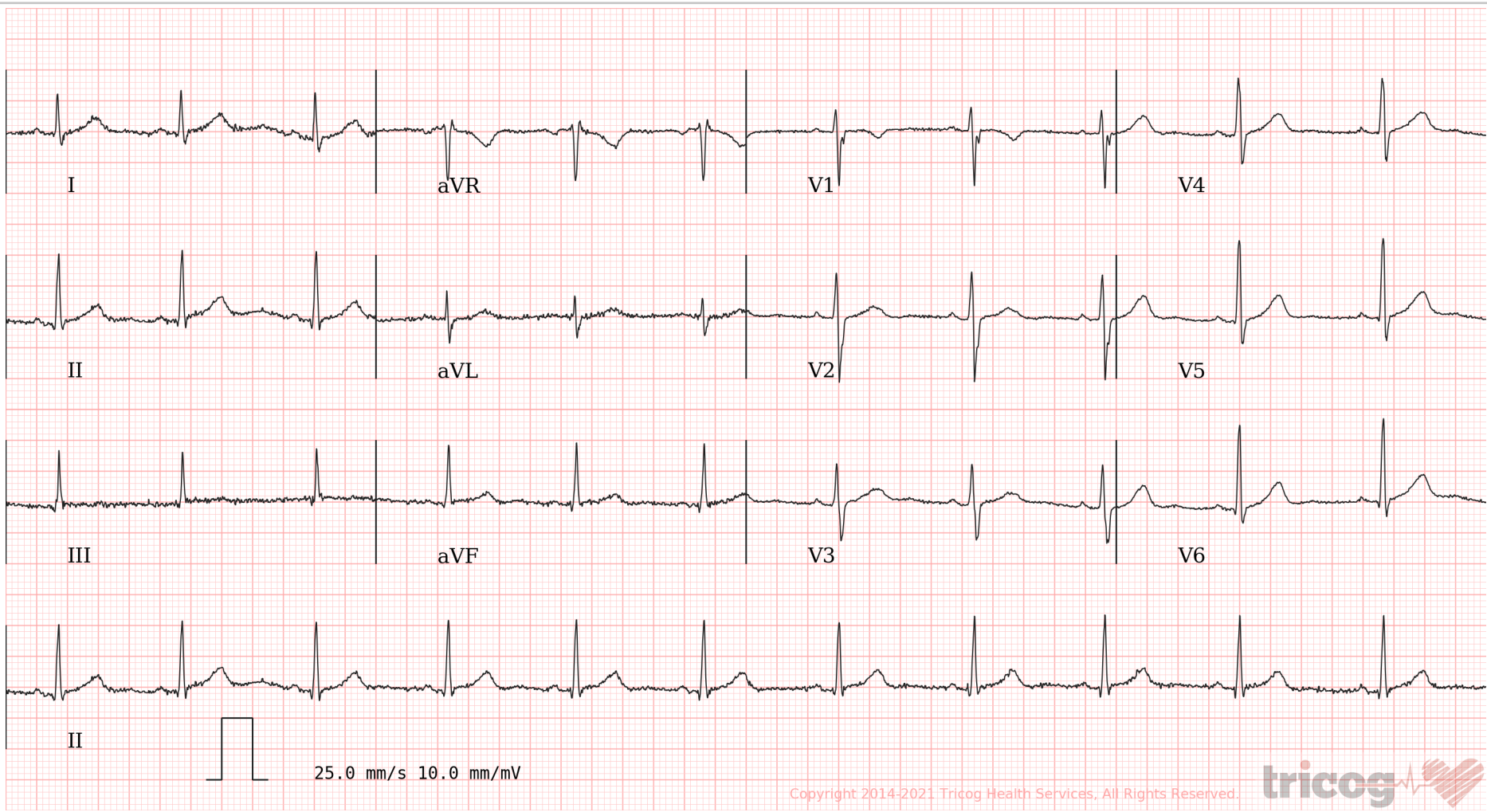

Copyright 2014-2021 Tricog Health Services, All Rights Reserved.



ECG Within Normal Limits: Sinus Rhythm, Normal Axis. Please correlate clinically.

REPORTED BY

Anand Motwani

Dr. Anand N Motwani
M.D (General Medicine)
Reg No 39329 M.M.C