

Patient Name: VINODKUMAR A K

Date and Time: 14th May 22 11:50 AM

Patient ID: 2213422886

Age **34** **8** **27**  
 years months days

Gender **Male**

Heart Rate **77bpm**

**Patient Vitals**

BP: NA

Weight: NA

Height: NA

Pulse: NA

Spo2: NA

Resp: NA

Others: \_\_\_\_\_

**Measurements**

QSRD: 78ms

QT: 368ms

QTc: 416ms

PR: 160ms

P-R-T: 58° 74° 63°



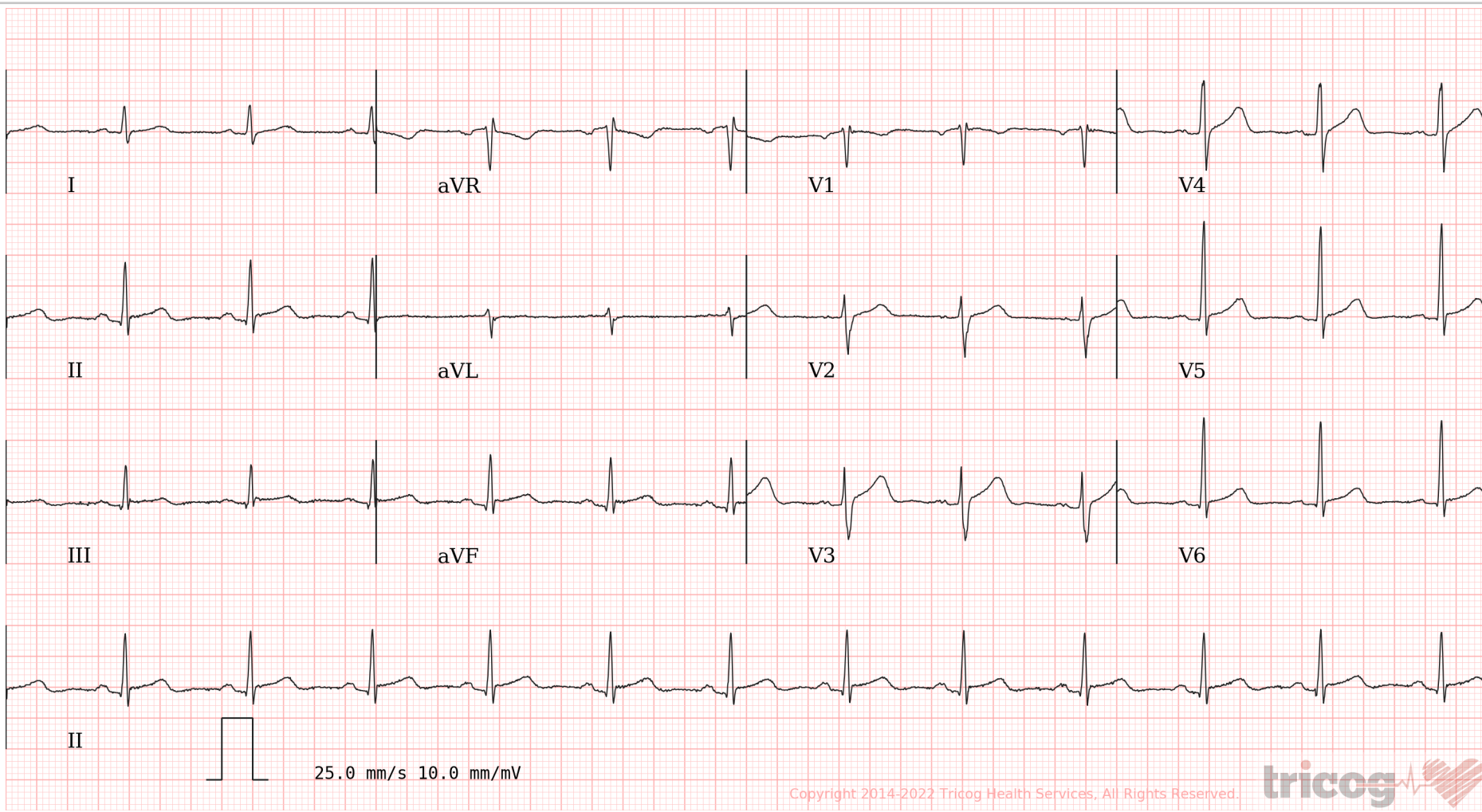

Copyright 2014-2022 Tricog Health Services, All Rights Reserved.



**ECG Within Normal Limits: Sinus Rhythm, Normal Axis. Please correlate clinically.**

REPORTED BY

**DR SHAILAJA PILLAI**  
 MBBS, MD Physican  
 MD Physican  
 49972