## SUBURBAN DIAGNOSTICS

## **SUBURBAN DIAGNOSTICS - ANDHERI WEST**

Patient Name: SREEJITH NAIR Date and Time: 28th Aug 21 10:57 AM

Patient ID: 2124037625

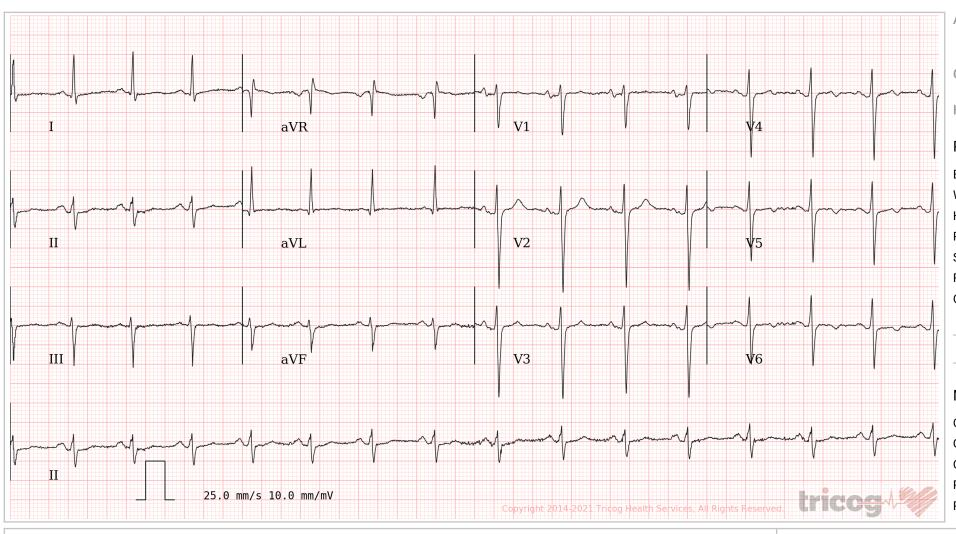

Age 31 8 25 years months days

Gender Male

Heart Rate 95 bpm

## **Patient Vitals**

BP: NA
Weight: NA
Height: NA
Pulse: NA
Spo2: NA
Resp: NA
Others:

## Measurements

QSRD: 86 ms
QT: 342 ms
QTc: 429 ms
PR: 138 ms
P-R-T: 56° -36° 23°

Sinus Rhythm, Left Axis Deviation, LAHB, Nonspecific T wave Abnormality in I, aVL, V4 to V6.Please correlate clinically.

REPORTED BY

DR RAVI CHAVAN MD, D.CARD, D. DIABETES Cardiologist & Diabetologist 2004/06/2468

Disclaimer: 1) Analysis in this report is based on ECG alone and should be used as an adjunct to clinical history, symptoms, and results of other invasive and non-invasive tests and must be interpreted by a qualified physician. 2) Patient vitals are as entered by the clinician and not derived from the ECG.