


UNION OF INDIA Driving Licence
 GUJARAT STATE
 GJ01-20190017442

Date of First Issue: 08-04-2019
 Validity: 07-04-2029
 Date of Birth: 08-04-2019
 Blood Group: O-VE
 Sex: M
 Height: 171-1392

NAME: **FARHANA M SAIED**
 Son/daughter/son of
MORHALI M SAIED

[Handwritten signature]

[Handwritten signature]
Dr. Jinesh M. Shah
 DNB (Medicine) FCCS (USA)
 Reg. No. G-20693



Patient's name : FARHANA M SAIYED
 Referred by : Self
 Date : 11/12/2021
 Patient's Id : FS16

Age/Sex : 29 Years/Female
 Reg. No : 5828
 Mobile : 8460097197
 Ref ID. :

HEMOGRAM REPORT

Performed on 5-Part Fully Auto Hematology Analyzer SIEMENS ADVIA 2120i)

Test	Result	Unit	Biological Reference Interval
Sample Type:	EDTA		
Haemoglobin:	Adequate	gm/dL	12.5 - 16.0
Total WBC Count:	7700	/microlitre	4000 - 10500
Platelets Count:	321000	/microlitre	1,50,000 - 4,50,000
Differential Count:			
Neutrophils:	59	%	40-80
Lymphocytes:	38	%	20-40
Eosinophils:	01	%	Upto 6
Monocytes:	02	%	2-10
Basophils:	00	%	<1-2
RBC indices:			
RBC Count:	5.07	*10 ⁶ /microL	3.8 - 4.8
HCT:	38.7	%	36 - 46
MCV:	76.3	fL	83 - 101
MCH:	23.5	pg	27-32
MCHC:	30.7	%	31.5-34.5
RDW:	13.6	%	11.6 - 14.0
Erythrocytes Sedimentation Rate(ESR): (By AUTO ESR-10, USA)			
ESR 1st Hr:	05	mm	2 - 20 mm in 1Hr.
Thick Smear Preparation:			
Haemoparasite:	Malarial parasites are not seen.		
Peripheral Smear Examination:			
RBCs:	Normocytic & Normochromic.		
Platelet:	Platelet adequate & normal on smear.		

----- End of Report -----

J. Panchal

Dr. Jaimin Panchal

MBBS,MD(Pathology)

This is an electronically authenticated report.
 Note:((LL-Very Low, L-Low, HH-Very High)



Patient's name : FARHANA M SAIYED
Referred by : Self
Date : 11/12/2021
Patient's Id : FS16

Age/Sex : 29 Years/Female
Reg. No : 5828
Mobile : 8460097197
Ref ID. :

Approved On : 13/12/2021 13:15:00
Generated On : 13/12/2021 16:32



Patient's name : FARHANA M SAIYED
 Referred by : Self
 Date : 11/12/2021
 Patient's Id : FS16

Age/Sex : 29 Years/Female
 Reg. No : 5828
 Mobile : 8460097197
 Ref ID. :

LIPID PROFILE

(Performed on Semi Auto Chemistry Analyzer BeneSphera)

Test	Result	Unit	Biological Reference Interval
Sample Type: Fasting Serum			
S.Cholesterol (Oxidase Peroxidase)	138	mg/dL	< 200 Desirable 200-239 Boderline High > 240 High
S.HDLC (Direct) (Phosphotungsstic Acid)	39.9	mg/dL	< 40 Low > 60 High
S.Triglyceride (GPO-POD)	66.07	mg/dL	< 150 mg/dl Normal 150-199 Boderline High 200-499 High > 500 Very High
S.VLDL (Calculated)	13.21	mg/dL	10-40 Normal
S.LDLC (Calculated)	84.89	mg/dL	< 100 Optimal 100-129 Near to above optimal 130-159 Boderline high 160-189 High >190 Very High
S.Cholesterol / HDLC Ratio (Calculated)	3.46		< 4 Normal 4-6 Borderline 6-8 Risklevel > 8 High Risk
S.LDLC / HDLC Ratio (Calculated)	2.13		< 3 Normal 3-4 Borderline 4-6 Risk Level > 6 High Risk
Cholesterol / HDLC Ratio (Calculated)	3.46		< 3.5 Normal
Triglyceride / HDLC Ratio (Calculated)	1.66		< 2 Normal > 4 Risk Level > 6 High Risk
Non HDLC (Calculated)	98.1		< 130 Normal 130 - 159 Near Normal 160 - 189 Borderline 190 - 219 Risklevel > 220 High Risk

End of Report

J. Panchal

Dr. Jaimin Panchal

MBBS,MD(Pathology)

This is an electronically authenticated report.
 Note:((LL-Very Low, L-Low, HH-Very High)

Approved On : 13/12/2021 13:14:00
 Generated On : 13/12/2021 16:32



'B' Block, Mondeal Business Park, Near Gurudwara, Bodakdev, S.C. Highway, Ahmedabad-380054, Gujarat.

Patient's name : FARHANA M SAIYED
 Referred by : Self
 Date : 11/12/2021
 Patient's Id : FS16

Age/Sex : 29 Years/Female
 Reg. No : 5828
 Mobile : 8460097197
 Ref ID. :

LIVER FUNCTION TEST

(Performed on Fully Auto DRY Chemistry Analyzer VITROS-250)

Test	Result	Unit	Biological Reference Interval
Sample Type: Serum			
S.Bilirubin			
Total Bilirubin (Azobilirubin)	0.69	mg/dl	0 - 1.2
Conjugated Bilirubin (Dual Wavelength spectrophotometric)	0.22	mg/dl	0 - 0.4
Unconjugated Bilirubin (Dual Wavelength spectrophotometric)	0.47	mg/dl	0.0 - 1.1
S.G.P.T. (ALT) (Kinetic with Pyridoxal 5-Phosphate)	20.2	IU/L	0 - 49
S.G.O.T. (AST) (Kinetic with Pyridoxal 5-Phosphate)	26.0	IU/L	Up to 46
S.ALP (Alkaline Phosphatase) (4-Nitrophenyl phosphate)	95.9	U/L	64 - 306
S.Protein			
Total Protein (Biuret)	6.76	gm/dl	6.3 - 8.2
Albumin (BCG)	4.27	gm/dl	3.5 - 5.2
Globulin (Calculated)	2.49	gm/dl	1.9 - 3.5
Albumin Globulin Ratio	1.71		
S.GammaGT (L-Gamma Glutamyl-4-Nitroanalide)	33.9	IU/L	12-43

----- End of Report -----



Dr. Jaimin Panchal

MBBS,MD(Pathology)

This is an electronically authenticated report.
 Note:((LL-Very Low, L-Low, HH-Very High)

Approved On : 13/12/2021 13:15:00
 Generated On : 13/12/2021 16:32



Patient's name : FARHANA M SAIYED
Referred by : Self
Date : 11/12/2021
Patient's Id : FS16

Age/Sex : 29 Years/Female
Reg. No : 5828
Mobile : 8460097197
Ref ID. :

BLOOD GROUP

Sample Type: EDTA
ABO Group : "O"
Rh Type : Positive

RENAL FUNCTION TEST

(Performed on Fully Auto DRY Chemistry Analyzer VITROS-250)

Test	Result	Unit	Biological Reference Interval
Sample Type: Serum			
S.Urea (Urease with indicator dye)	13.8	mg/dl	Male: 19.6-43.6 Female: 15.2-37.0
S.Creatinine (Enzymatic)	0.67	mg/dL	0.55 - 1.30
S.Uric Acid (Uricase)	3.18	mg/dL	Male: 3.5-8.5 Female: 2.5-6.2

SERUM LDH LEVEL

Test	Result	Unit	Biological Reference Interval
Sample Type: Serum			
LDH Activity (Lactate Dehydrogenase): Pyruvate to lactate Kinetic Method	174.04	U/L	120 - 246

#Tests Performed on Fully Auto DRY Chemistry Analyzer VITROS-250

Dr. Jaimin Panchal

MBBS,MD(Pathology)

----- End of Report -----

This is an electronically authenticated report.
Note:((LL-Very Low, L-Low, HH-Very High)

Approved On : 13/12/2021 13:15:00
Generated On : 13/12/2021 16:32



Patient's name : FARHANA M SAIYED
Referred by : Self
Date : 11/12/2021
Patient's Id : FS16
Age/Sex : 29 Years/Female
Reg. No : 5828
Mobile : 8460097197
Ref ID. :

GLYCOSYLATED HAEMOGLOBIN (HbA1C) ESTIMATION

Test	Result	Unit	Biological Reference Interval
Sample Type: EDTA			
Glycosylated Haemoglobin (HbA1C)	5.40	%	Pre-Diabetic (Adult): 5.7 - 6.4 Diabetic (Adult): >6.5 Therapeutic goal for glycemic control: <7.0
Mean Blood Glucose Level (An average of 2 -3 Months)	108.28		

Method : HPLC on D-10, Bio-Rad,USA

INTERPRETATION:

- * Blood sample can be drawn at any time. Fasting is not required.
- * Reflects average blood sugar levels for the 2 to 3 months period before the test.
- * Provides information for evaluating diabetic treatment modalities and tracks control of blood glucose of particular value in diabetic children, diabetics in whom the renal threshold for glucose is abnormal, unstable insulin dependent diabetics where blood sugars vary markedly from day to day.
- * High value in poorly controlled DM and moves towards normal in patients with optimal control.

Dr. Jaimin Panchal
MBBS,MD(Pathology)

----- End of Report -----

This is an electronically authenticated report.
Note:(LL-Very Low, L-Low, HH-Very High)

Approved On : 13/12/2021 13:15:00
Generated On : 13/12/2021 16:32



Patient's name : FARHANA M SAIYED
 Referred by : Self
 Date : 11/12/2021
 Patient's Id : FS16

Age/Sex : 29 Years/Female
 Reg. No : 5828
 Mobile : 8460097197
 Ref ID. :

BLOOD GLUCOSE LEVEL

Test	Result	Unit	Biological Reference Interval
Sample Type:	Flouride		
Fasting Blood Glucose (Hexokinase)	91.0	mg/dl	70-110
Collection Time:			
Post Prandial Blood Glucose (2 Hrs) (Hexokinase)	93.4	mg/dl	80-140

Tests Performed on Fully Auto DRY Chemistry Analyzer VITROS-250

THYROID FUNCTION TEST (by CLIA on SIEMENS ADVIA Centaur XP)

Test	Result	Unit	Biological Reference Interval
Sample Type: Serum			
S.T3 (Total Triiodothyronine by CLIA)	1.70	ng/mL	1 - 23 Months: 1.17 - 2.39 2 - 12 Years: 1.05 - 2.07 13 - 20 Years: 0.86 - 1.92 Adult: 0.6 - 1.81
S.T4 (Total Thyroxine by CLIA)	10.50	mcg/dL	3.2 - 12.6
S.TSH (Thyroid Stimulating Hormone by CLIA)	1.860	microU/mL	0 - 12 Yrs: 0.77 - 5.64 12-19 Yrs: 0.75-3.69 19-100 Yrs: 0.35 -5.50

----- End of Report -----



Dr. Jaimin Panchal

MBBS, MD(Pathology)

This is an electronically authenticated report.
 Note:((LL-Very Low, L-Low, HH-Very High)

Approved On : 13/12/2021 13:15:00
 Generated On : 13/12/2021 16:32



'B' Block, Mondeal Business Park, Near Gurudwara, Bodakdev, S.G. Highway, Ahmedabad-380054, Gujarat.

Patient's name : FARHANA M SAIYED
 Referred by : Self
 Date : 11/12/2021
 Patient's Id : FS16

Age/Sex : 29 Years/Female
 Reg. No : 5828
 Mobile : 8460097197
 Ref ID. :

URINE ROUTINE ANALYSIS

Sample Type: Fresh Urine

Physical Examination

(Naked Eye Observation)

	Result	Biological Ref. Value
Amount	15 ml	>10 ml
Colour	Pale Yellow	Pale Yellow
Appearance	Clear	Clear

Chemical Examination

pH (Dip stick)	6	4.5-8.0
Specific Gravity (Bromothymol Blue)	1.030	1.002-1.030
Albumin (Tetrabromophenol)	Absent	Absent
Glucose (Specific Glucose Oxidase/Peroxidase)	Absent	Absent
Bilirubin (Azo-coupling reaction)	Absent	Absent
Acetone (Sodium Nitroprusside Reaction)	Absent	Absent
Urobilinogen (Modified Ehrlich Reaction)	Absent	Absent
Nitrites (Diazotization Reaction)	Absent	Absent

Microscopic Examination

(After centrifugation at 1500 RPM for 10min./hpf)

Pus Cells(WBCs)	2-3	Absent
Red Blood Cells(RBCs)	1-2	Absent
Epithelial cells	Occasional	
T.Vaginals	Absent	Absent
Spermatozoa	Absent	Absent
Casts	Absent	Absent
Crystals	Absent	Absent
Amorphous Material	Absent	Absent

----- End of Report -----



Dr. Jaimin Panchal

MBBS,MD(Pathology)

This is an electronically authenticated report.

Note:((LL-Very Low, L-Low, HH-Very High)

Approved On : 13/12/2021 13:15:00

Generated On : 13/12/2021 16:32



Patient's name : FARHANA M SAIYED
Referred by : Self
Date : 11/12/2021
Patient's Id : FS16

Age/Sex : 29 Years/Female
Reg. No : 5828
Mobile : 8460097197
Ref ID. :

USG ABDOMEN

Liver appears normal in size , show homogenous parenchymal echo. No evidence of focal solid or cystic lesion seen. No evidence of dilatation of intra-hepatic biliary or portal radicals. PV is normal in caliber.

Gall bladder is normally distended. No evidence of calculus or mass seen. Gall bladder wall thickness appears normal.

Pancreas Visualized portion appears normal in size and echopattern. No evidence of focal lesions.

Spleen appears normal in size & echopattern. No evidence of focal lesions.

Both kidney are normal in size, shape and position. C.M. differentiation on both sides is maintained. No evidence of hydronephrosis, calculus or solid mass seen.

Urinary bladder contour is normal, no calculus or wall thickening seen.

Uterus appears normal. No adnexal mass is seen.

No evidence of free fluid in peritoneal cavity.
No evidence of para-aortic lymph adenopathy.
No evidence of dilated small bowel loops,

COMMENTS :

Normal study.

----- End of Report -----

Atul Patel

Dr. Atul Patel

MD Radio-Dignosis

This is an electronically authenticated report.
Note:((LL-Very Low, L-Low, HH-Very High)

Approved On : 11/12/2021 5:23:00 PM
Generated On : 11/12/2021 17:23

CLIENT NAME: - FARHANA SAIYED.

AGE:- 29Y/ F

DATE:- 11/12/2021

AUDIOGRAM



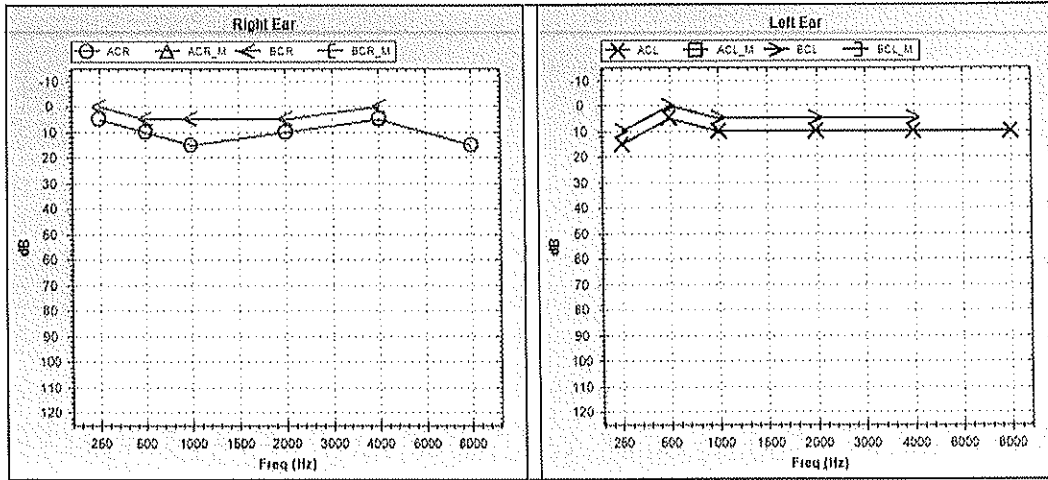

EAR	MODE	Air Conduction		Bone Conduction		Colour Code	Threshold In dB		
		Masked	UnMasked	Masked	UnMasked		RIGHT	LEFT	
LEFT		☐	×	☐	>	Blue	AIR CONDUCTION	10.5	10.5
RIGHT		△	○	☐	<	Red	BONE CONDUCTION		
NO RESPONSE : Add ↓ below the respective symbols							SPEECH		

Comments:-

Bilateral Hearing Sensitivity Within Normal Limits.

