



बैंक ऑफ़ बड़ौदा
Bank of Baroda



नाम / Name - ANUJ
कर्मचारी कूट क्र. / E.C.No. - 110256

रक्त समूह / Blood Group - O+

पहचान चिह्न / Identification Marks - Mole on nose

जारीकर्ता प्राधिकारी (उ.क्ष.प्र.)

Issuing Authority (D.R.M.)

धारक के हस्ताक्षर
Anuj

Signature of Holder

कृपया मिलने पर सूचित करें - वरिष्ठ प्रबन्धक (सुरक्षा) मो 0-8601804408
राष्ट्रीय कार्यालय, मलिकमज, सुल्तानपुर रोड, रायबरेली-229010



Age / Gender: 35/Male
Patient ID: CDCA0144042122
Patient Name: Mr. ANUJ

Date and Time: 6th Aug 21 11:58 AM



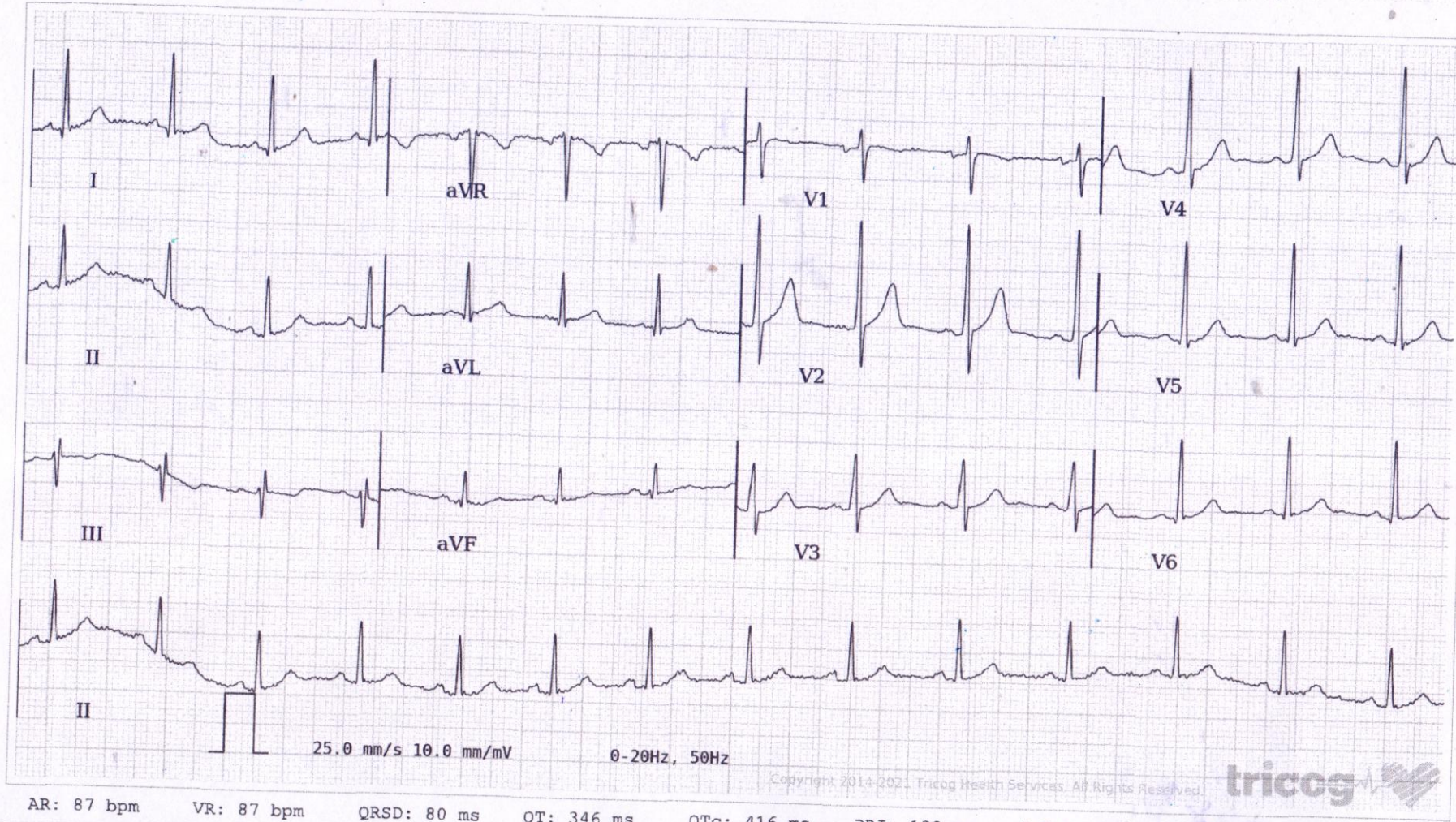

AR: 87 bpm VR: 87 bpm QRSD: 80 ms QT: 346 ms QTc: 416 ms P-R-T: 45° 23° 16°

ECG Within Normal Limits: Sinus Rhythm, Normal Axis. Please correlate clinically.

AUTHORIZED BY

Dr. Charit
MD, DM: Cardiology

REPORTED BY

Dr. Vishwanath. A

Disclaimer: Analysis in this report is based on ECG alone and should only be used as an adjunct to clinical history, symptoms and results of other invasive and non-invasive tests and must be interpreted by a qualified physician.

63382