



भारत सरकार
Government of India

भारतीय विशिष्ट पहचान प्राधिकरण
Unique Identification Authority of India

नामांकन क्रम/ Enrolment No.: 2189/85092/33511

To
राम कुमार
Ram Kumar
NEAR GADO WALI MASGID
BANJARAN
Rampur Maniharan Dehat
Saharanpur Uttar Pradesh - 247451
9719719726

Signature Not Verified
Digitally signed by RS
UNIQUE IDENTIFICATION
AUTHORITY OF INDIA GS
Date: 2022.10.28 11:54:28
UTC



आपका **आधार** क्रमांक / Your **Aadhaar** No. :

8069 2692 0779

VID : 9173 9294 9604 2371

मेरा **आधार**, मेरी पहचान



भारत सरकार
Government of India



राम कुमार
Ram Kumar
जन्म तिथि/DOB: 06/01/1989
पुरुष/ MALE

Issue Date: 12/10/2013

8069 2692 0779

VID : 9173 9294 9604 2371

मेरा **आधार**, मेरी पहचान



Government of India

सूचना

- **आधार** पहचान का प्रमाण है, नागरिकता का नहीं।
- सुरक्षित QR कोड / ऑफलाइन XML / ऑनलाइन ऑथेंटिकेशन से पहचान प्रमाणित करें।
- यह एक इलेक्ट्रॉनिक प्रक्रिया द्वारा बना हुआ पत्र है।

INFORMATION

- **Aadhaar** is a proof of identity, not of citizenship.
- Verify identity using Secure QR Code/ Offline XML/ Online Authentication.
- This is electronically generated letter.

- **आधार** देश भर में मान्य है।
- **आधार** कई सरकारी और गैर सरकारी सेवाओं को पाना आसान बनाता है।
- **आधार** में मोबाइल नंबर और ईमेल ID अपडेट रखें।
- **आधार** को अपने स्मार्ट फोन पर रखें, **mAadhaar App** के साथ।

- **Aadhaar** is valid throughout the country.
- **Aadhaar** helps you avail various Government and non-Government services easily.
- Keep your mobile number & email ID updated in **Aadhaar**.
- Carry Aadhaar in your smart phone – use **mAadhaar App**.



भारतीय विशिष्ट पहचान प्राधिकरण
Unique Identification Authority of India



पता:
नज़दीक गाडो वाली मस्जिद, बन्जारान, रामपुर मनिहारान
देहात, सहारनपुर,
उत्तर प्रदेश - 247451

Address:
NEAR GADO WALI MASGID, BANJARAN,
Rampur Maniharan Dehat, Saharanpur,
Uttar Pradesh - 247451

Download Date: 23/10/2022



8069 2692 0779

VID : 9173 9294 9604 2371

1947 | help@uidai.gov.in | www.uidai.gov.in

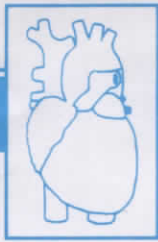

GULATI HOSPITAL

169, Sarojini Colony, Near Bus Stand,
YAMUNA NAGAR - 135 001

Dr. J.K. Gulati

M.D., D.N.B. (AIIMS, New Delhi)
Consultant Physician & Heart Specialist

Dr. Sarita Gulati

D.G.O., DCH (Gynaecologist)
Ex. SMO, Civil Hospital, YNR.

Rom Kumar 32 M

Physician checkup

No r/o cough / dyspnea / Pain chest

Afebrile

Pulm soft

BP = 110/70

JVP - 0

Chest b/l vesicular breaths

a₁, a₂ n.

No abnormalities

Gulati
DR. J.K. GULATI
MD, DNB
GULATI HOSPITAL
Near Bus Stand, Yamuna Nagar

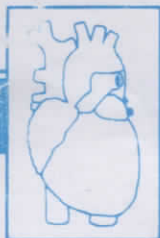

GULATI HOSPITAL

169, Sarojini Colony, Near Bus Stand,
YAMUNA NAGAR - 135 001

Dr. J.K. Gulati

M.D., D.N.B. (AIIMS, New Delhi)
Consultant Physician & Heart Specialist

Dr. Sarita Gulati

D.G.O., DCH (Gynaecologist)
Ex. SMO, Civil Hospital, YNR.

ULTRASONOGRAPHY (WHOLE ABDOMEN)

NAME MR RAM KUMAR

AGE & SEX 32M 26.10.22

LIVER - Liver size is normal and it shows normal echopattern with normal vasculature and normal intrahepatic biliary radical pattern. No mass lesion seen.

GALL BLADDER -It shows normal echopattern with edematous wall. No evidence of hyperechoic shadow or acoustic shadow is seen in the region.

CBD measures within normal limits.

PANCREAS -Part of head visualized- shows normal echo pattern. Rest-obscured.

KIDNEYS- Both kidneys measure within normal limits with normal echogenic Pattern and well maintained corticomedullary distinction. No evidence of hydronephrotic change is seen. No calculus seen.


SPLEEN -No abnormal echoes detected from the splenic area.

URINARY BLADDER -Bladder is well distended and has normal smooth wall. No mass lesion is seen

PROSTATE- No abnormal echoes could be seen from it. Prostatic calculus is seen

No free fluid seen in the peritoneal cavity.

CONCLUSION :- NO ABNORMALITY IN THE PRESENT STUDY.


DR. J.K. GULATI
MD, DNB
GULATI HOSPITAL
Near Bus Stand, Yamuna Nagar

Dray

GULATI HOSPITAL

26/10/2022 12:11:05 AP 100% MI 8.3 MI 0.3

C5-2 Adb Adb

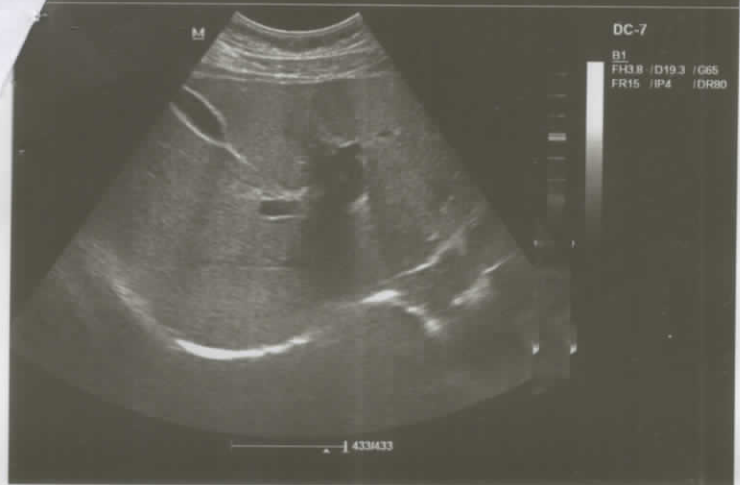

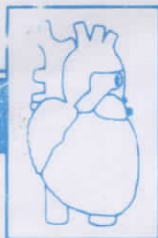

GULATI HOSPITAL

169, Sarojini Colony, Near Bus Stand,
YAMUNA NAGAR - 135 001

Dr. J.K. Gulati

M.D., D.N.B. (AIIMS, New Delhi)
Consultant Physician & Heart Specialist

Dr. Sarita Gulati

D.G.O., DCH (Gynaecologist)
Ex. SMO, Civil Hospital, YNR.

ECHOCARDIOGRAPHY

NAME MR RAM KUMAR

AGE & SEX 32 M

DATED 26.10.22

M-MODE PARAMETERS

		Normal Values
Left Ventricular ED Dimension	4.8 cm	(3.7-5.6cm)
Left Ventricular ES Dimension	3.0 cm	(2.2-4.0cm)
Right Ventricular ED Dimension	2.1 cm	(0.7-2.6cm)
Inter Ven. Septum thickness (D)	0.9 cm	(0.6-1.1cm)
LV Posterior Wall thickness (D)	0.8 cm	(0.6-1.1cm)
Aortic root diameter	3.2 cm	(2.0-3.7cm)
Left Atrial Diameter	3.3 cm	(1.9-4.0cm)

INDICES OF LV SYSTOLIC FUNCTIONS (NORMAL VALUES)

Ejection Fraction	60 %	(54-76%)
Fractional Shortening	35 %	(25-46%)

MITRAL VALVE

Thin, and it moves posteriorly during diastole. No subvalvular pathology, no anterior leaflet pathology, no prolapsed or flutter or systolic anterior motion

TRICUSPID VALVE

Valve is normal looking, no prolapse is seen

AORTIC VALVE

All three cusps seen, opens fully during systole with central closure

PULMONARY VALVE

Thin opens well, Pulmonary Artery not dilated

LEFT VENTRICLE

No hypertrophy, Chamber slightly dilated No segmental wall motion abnormality

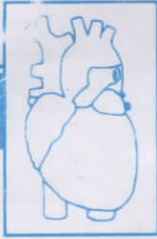

GULATI HOSPITAL

169, Sarojini Colony, Near Bus Stand,
YAMUNA NAGAR - 135 001

Dr. J.K. Gulati

M.D., D.N.B. (AIIMS, New Delhi)

Consultant Physician & Heart Specialist

PULSE & CONTINUOUS WAVE DOPPLER

No mitral regurgitation.

No aortic regurgitation.

No Tricuspid regurgitation .

No pulmonary regurgitation.

Predicted PA pressure (S)=25MM of Hg

Dr. Sarita Gulati

D.G.O., DCH (Gynaecologist)

Ex. SMO, Civil Hospital, YNR.

COLOUR FLOW IMAGING

No Mitral regurgitation.

No aortic regurgitation.

No tricuspid regurgitation.

No pulmonary regurgitation.

COMMENTS

No LA, LAA, LV CLOT seen.

No vegetation on any valve

No intra cardiac mass.

Pericardial effusion.

IAS, IVS intact.

IMPRESION:- Echocardiography Findings are suggestive of

Normal Systolic and diastolic Functions

No Evidence of Hypertrophy

Dr J K Gulati MD, DNB (Medicine)

DR. J.K. GULATI
MD, DNB
GULATI HOSPITAL
Near Bus Stand, Yamuna Nagar,

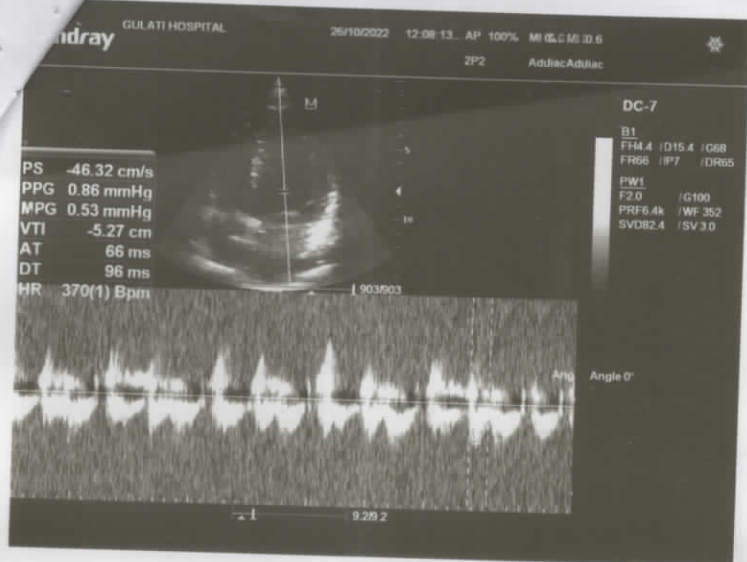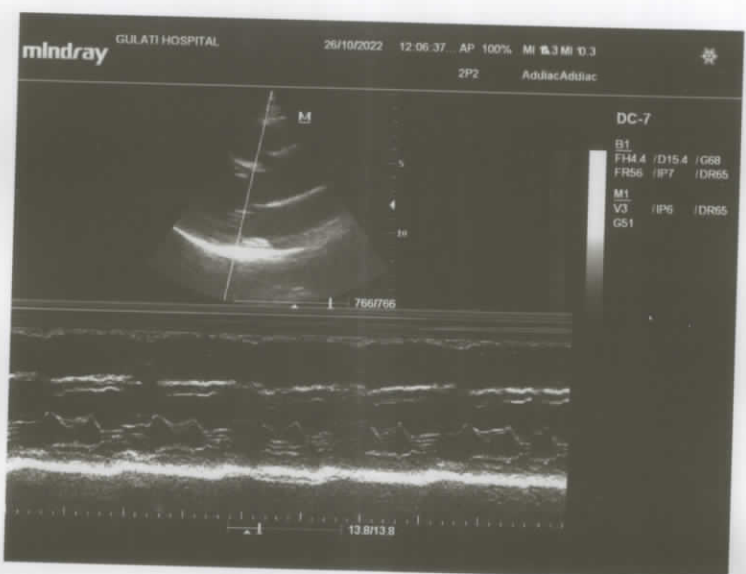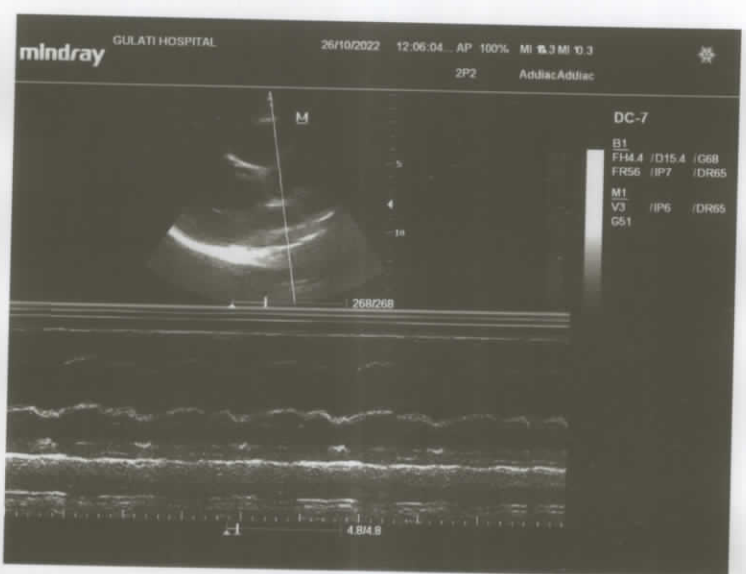



K.V. CLINICAL COMPUTERISED LABORATORY
Inside GULATI HOSPITAL

169, Sarojini Colony, Phase-I, YAMUNA NAGAR - 135 001

Equipped with Latest Computerised Analyzer (CBA-300)

NAME MR.RAM KUMAR	AGE:-27/M	DATE 26.10.2022
COMPLETE HAEMOGRAM		Normal Values
Hb	14.5gm%	12 – 17 gm%
RBC COUNT	5.20 m/cu mm	4 – 5.5 m / cu mm
WBC COUNT	7,600 cu/ mm	4000-11000 /cu mm
PLATELET COUNT	2.36 lac/ cu mm	1.5 –4 lac/ cu mm
DLC Polymorph	64	40-70%
Lymphocytes	31	20-45%
Monocytes	2	2-19%
Eosinophils	3	1-6 %
MCH	33pg	28-35pg/cell
MCV	95fl	86-98 fl
MCHC	34gm%	32- 36 gm%
HAEMATOCRIT	47%	42- 52 %
ESR	06 mm	0 – 10 mm

Achy
DR. J.K. GULATI
MD, DNB
GULATI HOSPITAL
Near Bus Stand, Yamuna Nagar.

Achy
Lab Incharge

THIS REPORT IS STRICTLY NOT VALID FOR MEDICO-LEGAL PURPOSE.

IN CASE ANY MISPRINTING OR ABNORMAL RESULT FOR ANY MISTAKE PLEASE CONTACT TO US IMMEDIATELY
(Wishing for your speedy recovery)



K.V. CLINICAL COMPUTERISED LABORATORY

Inside **GULATI HOSPITAL**

169, Sarojini Colony, Phase-I, YAMUNA NAGAR - 135 001

Equipped with Latest Computerised Analyzer (CBA-300)

NAME MR.RAM KUMAR AGE/SEX:-32/M DATE 26.10.2022

BLOOD PROFILE

TEST	RESULT	NORMAL VALUE
S.CREATININE	0.8 gm%	0.1 - 1.5mg%
S.Uric Acid	5.0mg%	3.0-7.0mg%
B U N	17mg%	10 - 20mg%
B.Group	"O"Positive	
S. Proteins Total	7.2 gm%	6 - 8 gm%
Albumin	3.9 gm%	3.8 - 5.0 gm%
Globulin	3.3 gm%	2.3 - 5.3 gm%
SGOT	24 IU/ML	5 - 40 IU/ML
SGPT	20 IU/ML	5 - 35 IU/ML
GGTP	38 IU/L	M 11-49 IU/L F 7-32 IU/L
S. ALKALINE PHOSPHATASE	88U/L	30 - 120 U/L
S. BILIRUBIN	0.8 mg%	0.2- 1.0mg%
DIRECT	0.1 mg%	0.0 - 0.2 mg%
INDIRECT	0.7 mg%	0.1 - 1.0 mg%
B.Sugar-F	80 mg%	70 - 110 mg%
B.Sugar- R	100 mg%	70 - 140 mg%
HbA1c	4.6.%	<6%
TOTAL CHOLESTROL	175 mg%	(130- 200)
L D L	113 mg%	< 150)
H D L	40 mg%	(30 - 55)
V L D L	22 mg%	(5- 35)
TRIGLYCERIDES	110 mg%	(65- 170)
CHOLESTROL / HDL RATIO	4.3	

Jely
DR. J.K. GULATI
MD, DNB
GULATI HOSPITAL
Near Bus Stand, Yamuna Nagar

k
Lab Incharge

THIS REPORT IS STRICTLY NOT VALID FOR MEDICO-LEGAL PURPOSE.

IN CASE ANY MISPRINTING OR ABNORMAL RESULT FOR ANY MISTAKE PLEASE CONTACT TO US IMMEDIATELY
(Wishing for your speedy recovery)



K.V. CLINICAL COMPUTERISED LABORATORY

Inside GULATI HOSPITAL

169, Sarojini Colony, Phase-I, YAMUNA NAGAR - 135 001

Equipped with Latest Computerised Analyzer (CBA-300)

Patient's Name Mr. Ram Kumar

Age/Sex: 32Y/M

Advised By Dr. J.K. Gulati MD.

Date: 26-10-2022

INVESTIGATION	REPORT	NORMAL
---------------	--------	--------

URINE EXAMINATION

Reaction	Acidic	Acidic
Albumin	Nil	Nil
Sugar-F	Nil	Nil
Sugar-PP	Nil	Nil
Specific gravity	1014	Nil
MICROSCOPI EXAM		1008-1025
Pus cell	Nil	/HPF
RBCs	Nil	/HPF
Epithelial Cell	Nil	/HPF
Crystals	Nil	/HPF
Casts	Nil	/HPF
Any other findings	Nil	/HPF

J.K. Gulati
DR. J.K. GULATI
 MD, DMS
 GULATI HOSPITAL
 Near Bus Stand, Yamuna Nagar

[Signature]
Lab Incharge

THIS REPORT IS STRICTLY NOT VALID FOR MEDICO-LEGAL PURPOSE.

IN CASE ANY MISPRINTING OR ABNORMAL RESULT FOR ANY MISTAKE PLEASE CONTACT TO US IMMEDIATELY

(Wishing for your speedy recovery)



K.V. CLINICAL COMPUTERISED LABORATORY

Inside

GULATI HOSPITAL

169, Sarojini Colony, Phase-I, YAMUNA NAGAR - 135 001

Equipped with Latest Computerised Analyzer (CBA-300)

MR.RAM KUMAR	AGE 32 / MALE		DATE 26.10.2022
TEST NAME	RESULTS	UNITS	BIO.REF.INTERVAL
THYROID PROFILE,TOTAL,SERUM (CLIA)			
T3.TOTAL	1.26	ng/mL	0.60-1.81
T4.TOTAL	9.72	ug/dL	5.01-12.45
TSH	3.26	uIU/mL	0.35-5.50

Dr. J.K. Gulati
DR. J.K. GULATI
MD, DNB
GULATI HOSPITAL
Near Bus Stand, Yamuna Nagar

Lab Incharge
Lab Incharge

THIS REPORT IS STRICTLY NOT VALID FOR MEDICO-LEGAL PURPOSE.

IN CASE ANY MISPRINTING OR ABNORMAL RESULT FOR ANY MISTAKE PLEASE CONTACT TO US IMMEDIATELY
(Wishing for your speedy recovery)

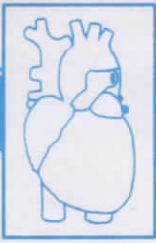

HOS. 260633
RES. 261633

GULATI HOSPITAL

169, Sarojini Colony, Near Bus Stand,
YAMUNA NAGAR - 135 001

Dr. J.K. Gulati

M.D., D.N.B. (AIIMS, New Delhi)
Consultant Physician & Heart Specialist

Dr. Sarita Gulati

D.G.O., DCH (Gynaecologist)
Ex. SMO, Civil Hospital, YNR.

X - RAY Chest PA

Date:-26/10/2022

Name:-Mr.Ram Kumar

Age/Sex:-32 Y/M

Skin and soft tissue normal

Bony and skeleton normal

Trachea is central

Mediastinum is normal

Heart size and shape Normal


DR. J.K. GULATI
MD, DNB
GULATI HOSPITAL
Near Bus Stand, Yamuna Nagar

Ram Kumar

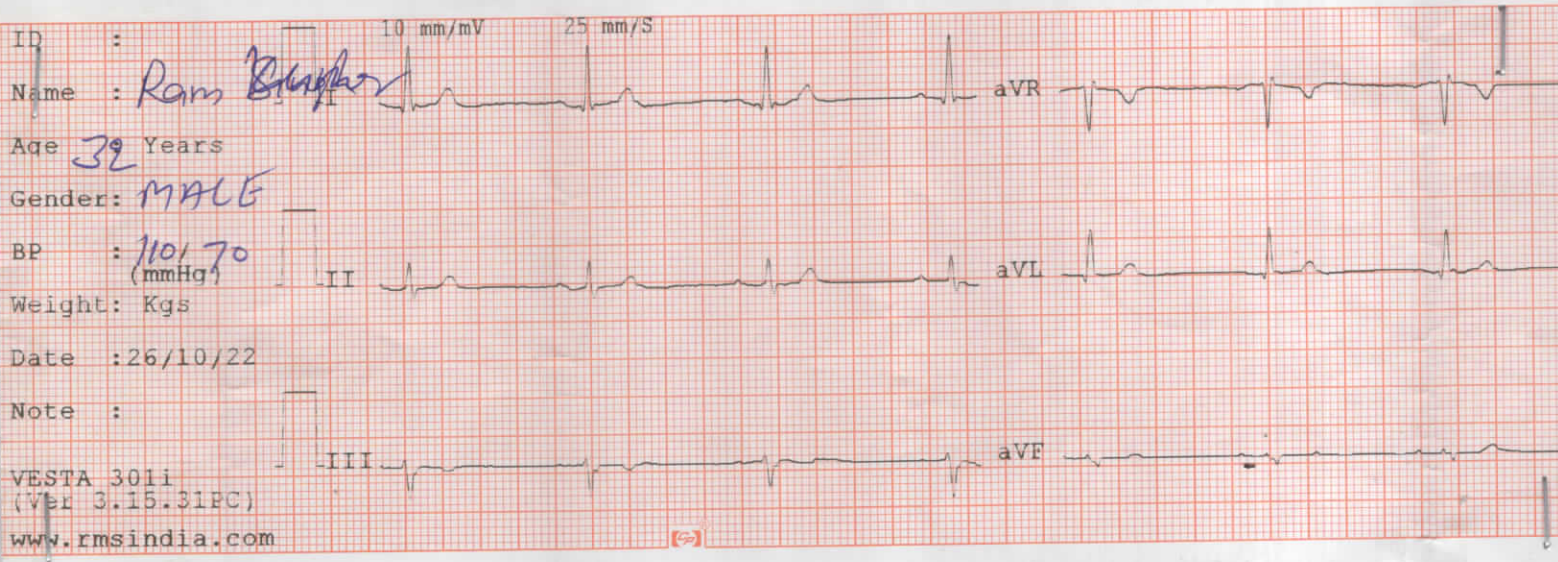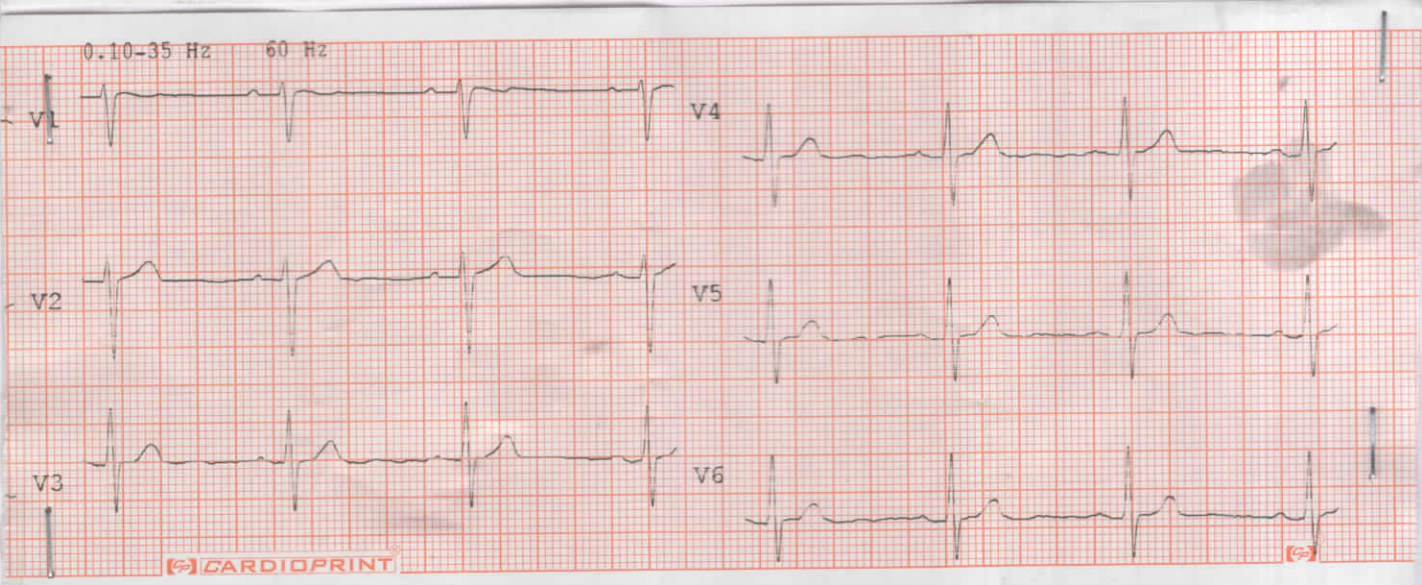

ECG REPORT:-Within Normal Limits

Signature

DR. J.K. GULATI
MD, DNB
GULATI HOSPITAL
Near Bus Stand, Yamuna Nagar



भारत सरकार
Government of India

भारतीय विशिष्ट पहचान प्राधिकरण
Unique Identification Authority of India

नामांकन क्रम/ Enrolment No.: 2189/85092/33511

To
राम कुमार
Ram Kumar
NEAR GADO WALI MASGID
BANJARAN
Rampur Maniharan Dehat
Saharanpur Uttar Pradesh - 247451
9719719726

Signature Not Verified
Digitally signed by
UNIQUE IDENTIFICATION
AUTHORITY OF INDIA
Date: 2022.10.13 11:54:24
UTC



आपका आधार क्रमांक / Your Aadhaar No. :

8069 2692 0779

VID : 9173 9294 9604 2371

मेरा आधार, मेरी पहचान



भारत सरकार
Government of India



राम कुमार
Ram Kumar
जन्म तिथि/DOB: 06/01/1989
पुरुष/ MALE

Issue Date: 12/10/2013

8069 2692 0779

VID : 9173 9294 9604 2371

मेरा आधार, मेरी पहचान



Government of India



सूचना

- आधार पहचान का प्रमाण है, नागरिकता का नहीं।
- सुरक्षित QR कोड / ऑफलाइन XML / ऑनलाइन ऑथेंटिकेशन से पहचान प्रमाणित करें।
- यह एक इलेक्ट्रॉनिक प्रक्रिया द्वारा बना हुआ पत्र है।

INFORMATION

- Aadhaar is a proof of identity, not of citizenship.
- Verify identity using Secure QR Code/ Offline XML/ Online Authentication.
- This is electronically generated letter.

- आधार देश भर में मान्य है।
- आधार कई सरकारी और गैर सरकारी सेवाओं को पाना आसान बनाता है।
- आधार में मोबाइल नंबर और ईमेल ID अपडेट रखें।
- आधार को अपने स्मार्ट फोन पर रखें, mAadhaar App के साथ।

- Aadhaar is valid throughout the country.
- Aadhaar helps you avail various Government and non-Government services easily.
- Keep your mobile number & email ID updated in Aadhaar.
- Carry Aadhaar in your smart phone – use mAadhaar App.



भारतीय विशिष्ट पहचान प्राधिकरण
Unique Identification Authority of India



पता:
नज़दीक गाडो वाली मस्जिद, बन्जारा, रामपुर मनिहारा
देहात, सहारनपुर,
उत्तर प्रदेश - 247451

Address:
NEAR GADO WALI MASGID, BANJARAN,
Rampur Maniharan Dehat, Saharanpur,
Uttar Pradesh - 247451

Download Date: 23/10/2022



8069 2692 0779

VID : 9173 9294 9604 2371



1947



help@uidai.gov.in



www.uidai.gov.in

DR. J.K. GULATI
MD, DNB
GULATI HOSPITAL

Near Bus Stand, Yamuna Nagar

Mr. Ram Kumar 32Y.M.

26-10-2022

PA

L

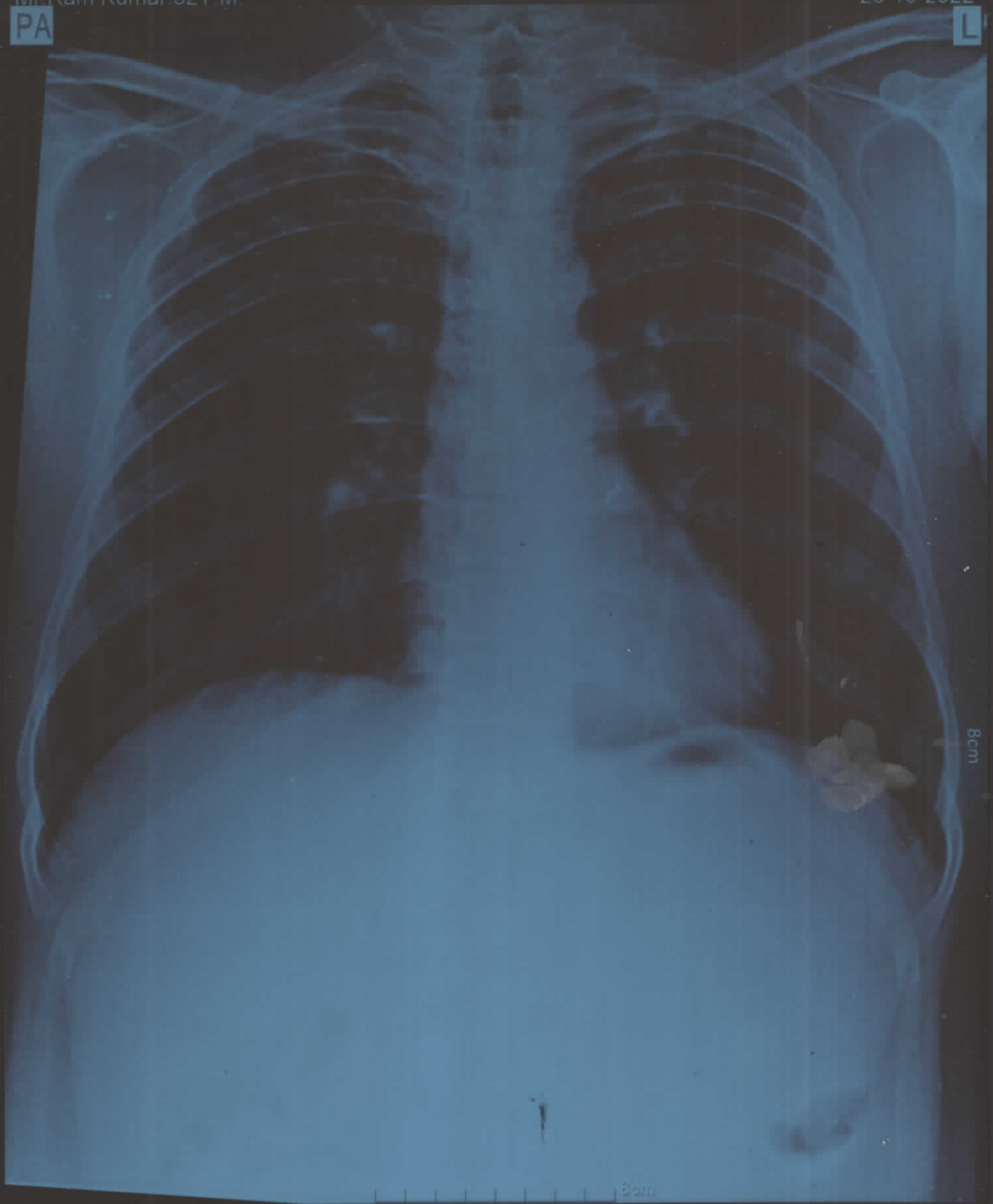

8cm


8cm

Gulati Hospital. Near Bus Stand Yamuna Nagar

Ram Kumar

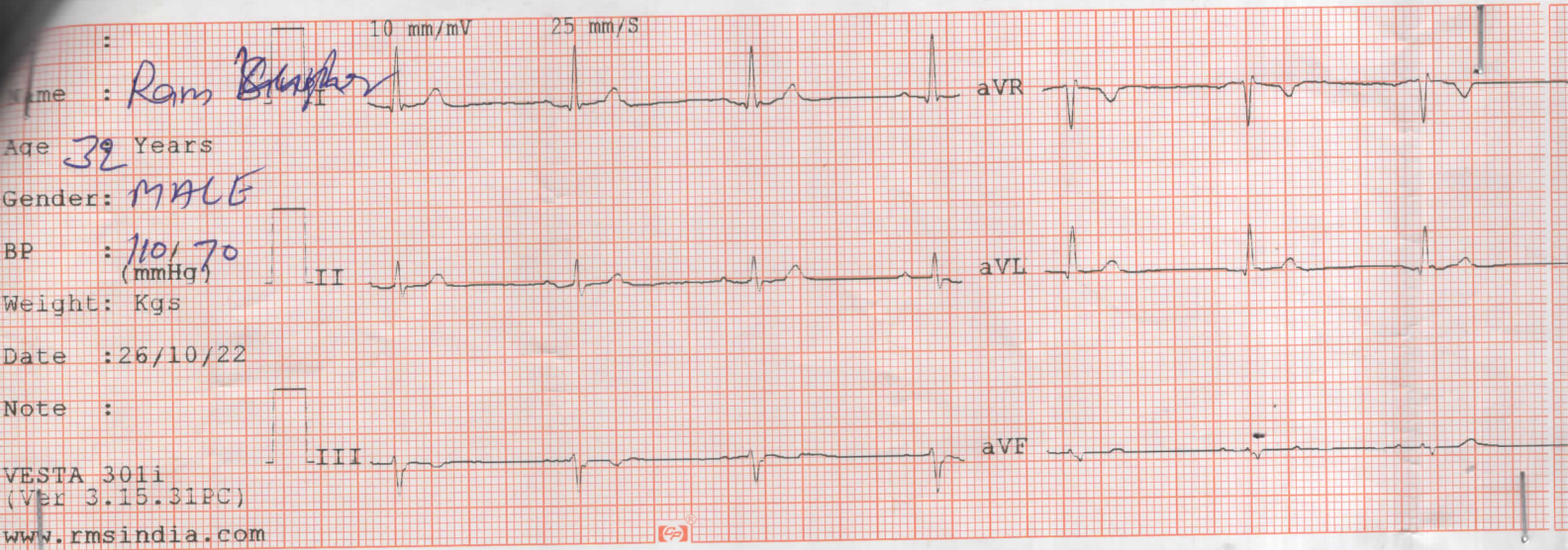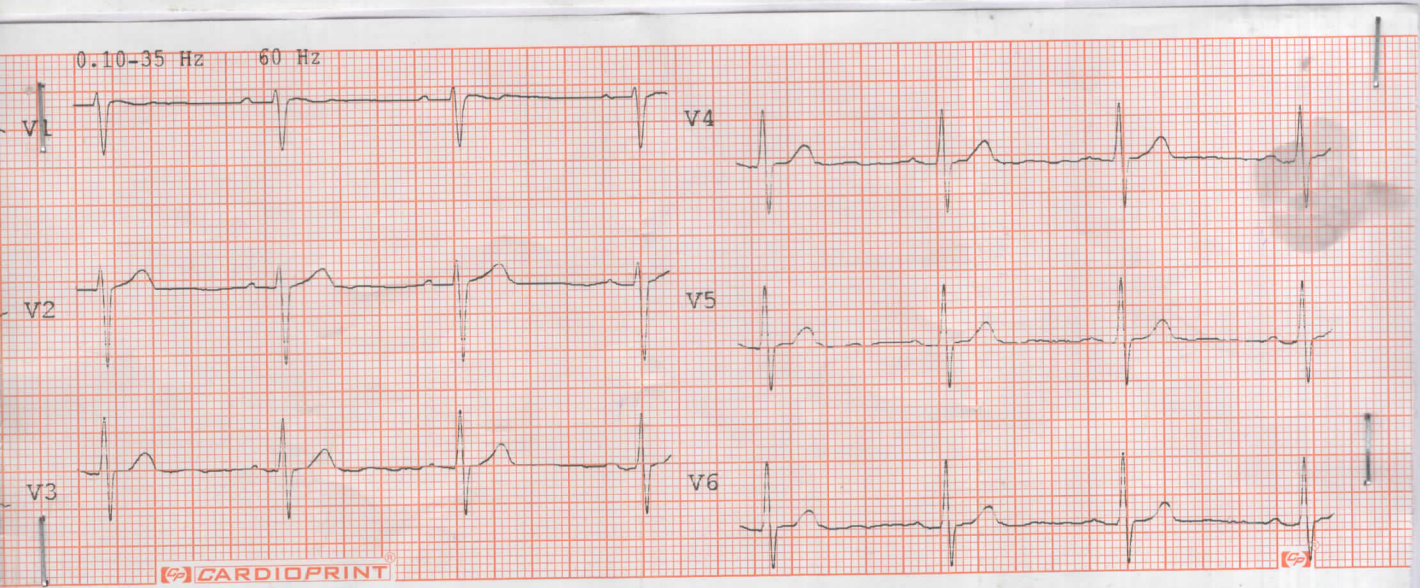

ECG REPORT:- Within Normal Limits


Signature

DR. J.K. GULATI
MD, DNB
GULATI HOSPITAL
Near Bus Stand, Yamuna Nagar