



**EXAMINATION BY DENTAL**

<b>Name :</b>	<b>SUMAN SINGH</b>	<b>Age/Sex:</b>	<b>23/M</b>
<b>Reg No :</b>	<b><u>20230308949</u></b>	<b>DOE:</b>	<b>11/03/23</b>

<b>Presenting Complaint :</b>	<b>NO RELEVANT COMPLAIN</b>
-------------------------------	-----------------------------

<b>Medical History :</b>	<b>NAD</b>
--------------------------	------------

<b>Examination :</b>	<b>CALCULES + STAIN ++</b>
----------------------	--------------------------------

<b>Impression :</b>	<b>NAD</b>
---------------------	------------

<b>Advice :</b>	<b>SCALING</b>
-----------------	----------------



**DR RUSDA MALEK**



# Savita

**Superspecialty Hospital**  
(A Unit of Solace Healthcare Pvt. Ltd.)

Parivar Char Rasta, Waghodia-Dabhoi Ring Road, Vadodara-390019

☎ 0265-2578844 / 2578849 ✉ mh@savitahospital.com 🌐 savitahospital.com

## Examination by GYNAECOLOGIST

Name:	SUMAN SINGH	Age:	44/FEMALE
Reg.No:	20230308949	DOE:	11/03/2023

Presenting Complaint:	NO COMPLAINTS
-----------------------	---------------

Medical History :	
M/H:	LMP:04/03/23 3-5/27-28 REGULAR
O/H:	G2,P2,L2,A0,E0 2FTND (1 BOY 24Y)(1 GIRL 15Y)
OTHER:	NAD

EXAMINATION:	
P/A:	NAD
P/S:	NAD
P/V:	NAD

IMPRESSION:	NAD
ADVICE:	TVS (PELVIS) , PAP SMEAR ,MEMMOGRAPHY, SONOGRAPHY OF BREAST .

DR NIRAV SHAH



### Examination By Ophthalmologist

Name :	SUMAN SINGH	Age :	44/FEMALE
Reg.No :	20230308949	DOE :	11/03/2023
Present Complaints :			
Medical History :			
Examination Of Eye :			
External Examination :			
Ati Seg Examination :			
Schiotz Tonometry IOP :			
Fundus :			
Without Glass	Distant Vision :		
	Near Vision :		
With Glass	Distant Vision :		
	Near Vision :		
Colour Vision (With Ishihara Chart) :			
Advice :			

**(PATIENT PERSONALLY REFUSED CONSULTATION)**

**DR CHETAN CHAUHAN**





# Savita

**Superspecialty Hospital**  
(A Unit of Solace Healthcare Pvt. Ltd.)

Parivar Char Rasta, Waghodia-Dabhoi Ring Road, Vadodara-390019

0265-2578844 / 2578849 ✉ mh@savitahospital.com 🌐 savitahospital.com

## PHYSICIAN EXAMINATION

<b>Name :</b>	SUMAN SINGH	<b>Age :</b>	44/FEMALE
<b>Reg.No :</b>	<u>20230308949</u>	<b>DOE :</b>	11/03/2023

### Physical Examination:

<b>Height:</b>	177CM	<b>Weight:</b>	70 KG	<b>PULSE:</b>	65	<b>Temperature:</b>	NORMAL
----------------	-------	----------------	----------	---------------	----	---------------------	--------

<b>BMI :</b>	22.34	<b>BP :</b>	108/70	<b>SPO2</b>	99%
--------------	-------	-------------	--------	-------------	-----

<b>Chief Complaint :</b>	
<b>Past History :</b>	
<b>General Examination :</b>	
<b>Systemic Examination :</b>	
<b>INVESTIGATION :</b>	
<b>ADVICE :</b>	

**(PATIENT PERSONALLY REFUSED CONSULTATION)**



**DR. SAURABH JAIN**





# Savita

**Superspeciality Hospital**  
(A Unit of Solace Healthcare Pvt. Ltd.)

Parivar Char Rasta, Waghodia-Dabhoi Ring Road, Vadodara-390019

0265-2578844 / 2578849 ✉ mh@savitahospital.com 🌐 savitahospital.com

## 2D ECHO & COLOUR DOPPLER REPORT

**Name :** SUMAN SINGH **Age/sex:** 44 /female **Date :**11/3/23

**Ref by:** Dr SAURABH JAIN

### Observations :

Normal LV size & normal systolic function. LVEF 60% ( Visual )

No RWMA.

No LV diastolic dysfunction.

Mild MR. No MS.

No AR. No AS.

Trivial TR. No PAH. Pasp = 33 mmHg.

Normal sized LA, RA & RV with normal RV systolic function.

Normal MPA. Intact IAS & IVS.

No intracardiac clot & vegetation.

No PDA & Coarctation.

Normal pericardium, no pericardial effusion.

IVC normal.

AO: 23 mm LA: 34 mm IVS:10/14 mm PW:10/15 mm LVID:42/24 mm

### Conclusion :

**Normal LV & RV systolic function. LVEF 60 % (visual)**

**No RWMA.**

**Mild MR. No PAH.**

**Dr Chirag Sheth**

**MD, DM. (CARDIOLOGY)**

**Dr. Krishnakant Sharma**

**MD, DNB. (CARDIOLOGY)**

**Dr. Nirav Bhalani.**

**MD, DNB. (CARDIOLOGY)**





44 Years

SUMAN SINGH  
Female

11-Mar-23 8:59:40 AM

Rate 59

PR 144

QRSD 82

QT 416

QTc 413

--AXIS--

P 72

QRS 64

T 47

12 Lead; Standard Placement



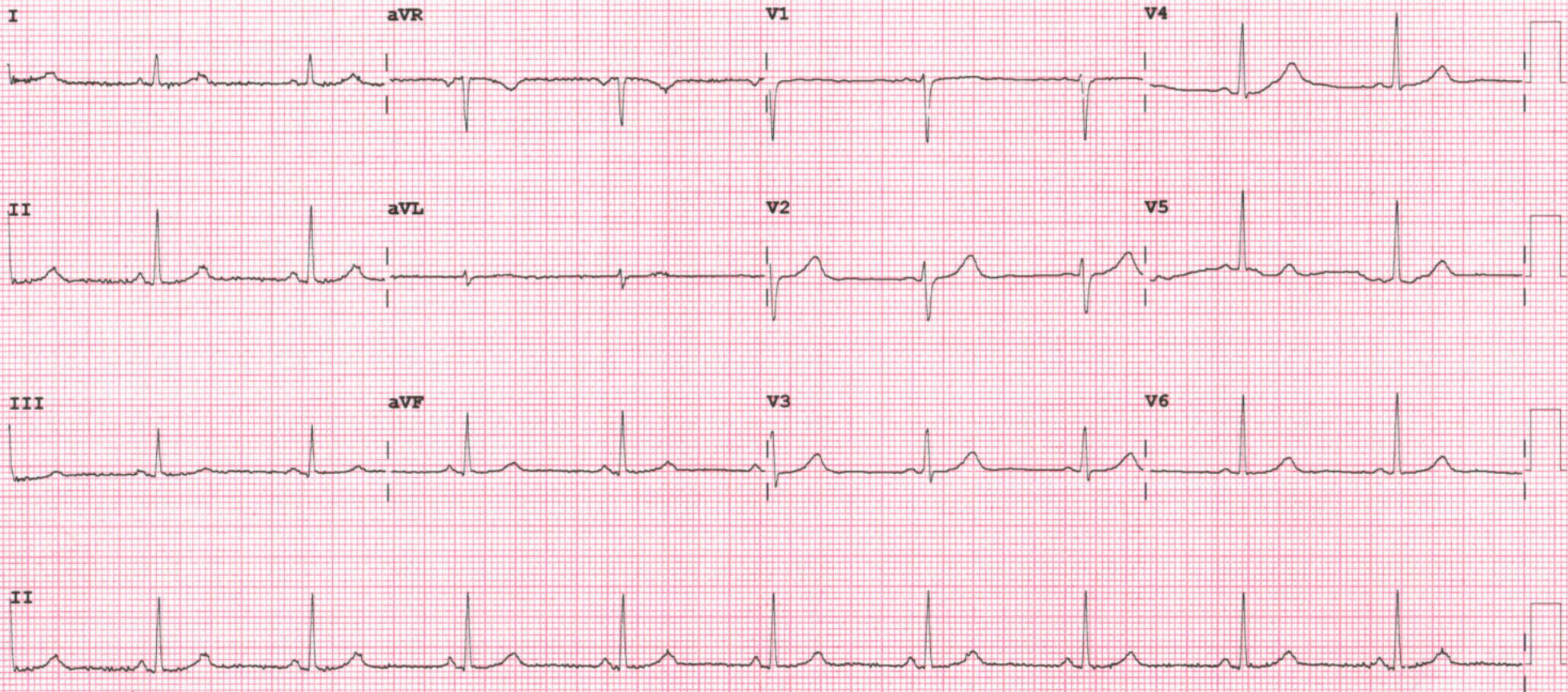

Device:

Speed: 25 mm/sec

Limb: 10 mm/mV

Chest: 10.0 mm/mV

F 50~ 0.50-150 Hz W

PH09

P?





Unipath Specialty Laboratory (Baroda) LLP - Platinum Complex, Opp. HDFC Bank, Nr. Radha Krishna char rasta, Akota, Vadodara - 390020  
Mobile: 7228800500 / 8155028222 | Email: info.baroda@unipathllp.in



### TEST REPORT

<b>Reg. No.</b> : 30301006012	<b>Reg. Date</b> : 11-Mar-2023 12:10	<b>Collected On</b> : 11-Mar-2023 12:10
<b>Name</b> : Ms. SUMAN SINGH		<b>Approved On</b> : 11-Mar-2023 13:53
<b>Age</b> : 43 Years	<b>Gender</b> : Female	<b>Dispatch At</b> :
<b>Ref. By</b> :	<b>Ref. No.</b> :	<b>Tele No.</b> :
<b>Location</b> : SAVITA SUPERSPECIALTY HOSPITAL @ WAGHODIYA ROAD		

Test Name	Results	Units	Bio. Ref. Interval
<b>THYROID FUNCTION TEST</b>			
T3 (triiodothyronine) <i>Method: CLIA</i>	0.99	ng/mL	0.6 - 1.81
T4 (Thyroxine) <i>Method: CLIA</i>	5.20	µg/dL	4.5 - 12.6
TSH ( ultra sensitive) <i>Method: CLIA</i>	3.412	µIU/mL	0.55 - 4.78
Sample Type: Serum			

**Comments:**

Thyroid stimulating hormone (TSH) is synthesized and secreted by the anterior pituitary in response to a negative feedback mechanism involving concentrations of FT3 (free T3) and FT4 (free T4). Additionally, the hypothalamic tripeptide, thyrotropin-releasing hormone (TRH), directly stimulates TSH production. TSH stimulates thyroid cell production and hypertrophy, also stimulate the thyroid gland to synthesize and secrete T3 and T4. Quantification of TSH is significant to differentiate primary (thyroid) from secondary (pituitary) and tertiary (hypothalamus) hypothyroidism. In primary hypothyroidism, TSH levels are significantly elevated, while in secondary and tertiary hypothyroidism, TSH levels are low.

**TSH levels During Pregnancy :**

- First Trimester : 0.1 to 2.5 µIU/mL
- Second Trimester : 0.2 to 3.0 µIU/mL
- Third trimester : 0.3 to 3.0 µIU/mL

Reference : Carl A. Burtis, Edward R. Ashwood, David E. Bruns. Tietz Textbook of Clinical Chemistry and Molecular Diagnostics. 5th Edition. Philadelphia: WB Saunders, 2012:2170

----- End Of Report -----

This is an electronically authenticated report.

Test done from collected sample.

Printed On: 11-Mar-2023 13:55

**Dr. Vishal Jhaveri**  
M.B.B.S, D.C.P  
Reg. G-13041

We are open 24 x 7 & 365 days

Page 1 of 1  
LLP Identification Number: AAN-8932



**Patient Name :** Suman . Singh

**Sample No. :** 20230316110



**Patient ID :** 20230308949

**Visit No. :** OPD20230326836

**Age / Sex :** 44y/Female

**Coll. Date :** 11/03/2023 08:36

**Consultant :** DR SAURABH JAIN

**S. Coll. Date :** 11/03/2023 12:58

**Ward :** -

**Report Date :** 11/03/2023 14:32

### Urine R/M

Investigation	Result	Normal Value
Quantity - :	20 ml	
Colour - :	Straw	
Reaction (pH) :	5.0	4.6-8.0
Turbidity :	Clear	
Deposit :	Absent	Absent
Sp.Gravity :	1.010	1.005-1.010
Protein :	Absent	Absent
Glucose :	Absent	Absent
Bile Salts :	Absent	Absent
Bile pigments :	Absent	Absent
Ketones :	Absent	Absent
Urobilinogen :	Absent	
Blood :	Absent	Absent
Pus Cells :	0-1 /hpf	0-5/hpf
Red Blood Cells :	Absent /hpf	Absent
Epithelial Cells :	1-2 /hpf	

**Dr.Mehul Desai**  
**M.B.D.C.P**  
**Reg.No.G-9521**





**Patient Name :** Suman . Singh

**Sample No. :** 20230316110



**Patient ID :** 20230308949

**Visit No. :** OPD20230326836

**Age / Sex :** 44y/Female

**Coll. Date :** 11/03/2023 08:36

**Consultant :** DR SAURABH JAIN

**S. Coll. Date :** 11/03/2023 12:58

**Ward :** -


**Report Date :** 11/03/2023 17:09

### LFT (Liver Function Test)

Investigation	Result	Normal Value
Total Bilirubin :	0.5 mg/dl	0.2 to 1.0 mg/dl
Direct Bilirubin :	0.2 mg/dl	0.0 to 0.2 mg/dl
Indirect Bilirubin :	0.3 mg/dl	0.0 to 0.8 mg/dl
AST (SGOT) :	17 U/L	5 to 34 U/L
ALT (SGPT) :	28 U/L	0 to 55 U/L
Total Protein (TP) :	6.8 g/dL	6.4 to 8.3, g/dl
Albumin (ALB) :	4.2 g/dl	3.5 to 5.2 g/dl
Globulin :	2.6 g/dl	2.3 to 3.5 g/dl
A/G Ratio :	1.62	
Alkaline Phosphatase (ALP) :	80 U/L	40 to 150 U/L
GAMMA GT. :	32 U/L	7 to 35 U/L

**Dr. Mehul Desai**  
**M.B.D.C.P**  
**Reg.No.G-9521**


<b>Patient Name :</b> Suman . Singh	<b>Sample No. :</b> 20230316110 
<b>Patient ID :</b> 20230308949	<b>Visit No. :</b> OPD20230326836
<b>Age / Sex :</b> 44y/Female	<b>Coll. Date :</b> 11/03/2023 08:36
<b>Consultant :</b> DR SAURABH JAIN	<b>S. Coll. Date :</b> 11/03/2023 12:58
<b>Ward :</b> -	<b>Report Date :</b> 11/03/2023 14:32

### Lipid Profile

Investigation	Result	Normal Value
Sample :	Fasting	
Sample Type :	Normal	
Cholesterol (Chol) :	<b>203 mg/dl [H]</b>	Low risk : < 200 Moderate risk : 200 - 239 High risk : > or = 240
Triglyceride :	113 mg/dl	Normal : < 200.0 High : 200 - 499 Very High : > or = 500
HDL Cholesterol :	57 mg/dl	Low risk: >or = 60 mg/dL High risk : Up to 35 mg/dL
LDL :	<b>123.4 mg/dl [L]</b>	131.0 to 159.0(N) < 130.0(L) > 159.0(H)
VLDL :	22.6 mg/dl	Up to 0 to 34 mg/dl
LDL/HDL Ratio :	2.16	Low risk : 0.5 to 3.0 Moderate risk : 3.0 to 6.0 Elevted level high > 6.0
Total Chol / HDL Ratio :	3.56	Low Risk : 3.3 to 4.4 Average Risk : 4.4 to 7.1 Moderate Risk : 7.1 to 11.0 High Risk : > 11.0
Total Lipids :	673 mg/dl	400 to 700 mg/dl

**Note :-** Lipemic samples give high triglyceride value and falsely low LDL value.



**Dr.Mehul Desai**  
**M.B.D.C.P**  
**Reg.No.G-9521**





**Patient Name :** Suman . Singh

**Sample No. :** 20230316110



**Patient ID :** 20230308949

**Visit No. :** OPD20230326836

**Age / Sex :** 44y/Female

**Coll. Date :** 11/03/2023 08:36

**Consultant :** DR SAURABH JAIN

**S. Coll. Date :** 11/03/2023 12:58

**Ward :** -

**Report Date :** 11/03/2023 14:32

### RENAL FUNCTION TEST

Investigation	Result	Normal Value
Creatinine :	0.8 mg/dl	0.6 - 1.4 mg/dl
Urea :	32 mg/ dl	13 - 45 mg/dl
Uric Acid :	3.8 mg/dl	3.5 - 7.2 mg/dl
Calcium :	9.2 mg/dl	8.5 - 10.5
Phosphorus :	4.2 mg/dl	1.5 - 6.8

**Dr.Mehul Desai**  
**M.B.D.C.P**  
**Reg.No.G-9521**



<b>Patient Name :</b> Suman . Singh	<b>Sample No. :</b> 20230316110 
<b>Patient ID :</b> 20230308949	<b>Visit No. :</b> OPD20230326836
<b>Age / Sex :</b> 44y/Female	<b>Coll. Date :</b> 11/03/2023 08:36
<b>Consultant :</b> DR SAURABH JAIN	<b>S. Coll. Date :</b> 11/03/2023 12:58
<b>Ward :</b> -	<b>Report Date :</b> 11/03/2023 14:32

### Blood Group

Investigation	Result	Normal Value
<b>BLOOD GROUP :</b>		
<b>ABO</b>	AB	
<b>Rh</b>	Positive	


### HBA1C

Investigation	Result	Normal Value
Glycosylated Hb :	5.6 %	Near Normal Glycemia : 6 to 7 Excellent Control : 7 to 8 Good Control : 8 to 9 Fair Control : 9 to 10 Poor Control : > 10

Average Plasma Glucose of Last 3 Months : 114.02

### FBS & PPBS

Investigation	Result	Normal Value
Blood Sugar (FBS) :	92 mg/dl	74 - 100 mg/dl
Urine Sugar ( FUS ) :	Nil	
Blood Sugar (PP2BS) :	98 mg/dl	70 to 120 mg/dl
Urine Sugar ( PP2US ) :	Nil	



**Dr. Mehul Desai**  
**M.B.D.C.P**  
**Reg.No.G-9521**





Patient Name : Suman . Singh

Sample No. : 20230316110



Patient ID : 20230308949

Visit No. : OPD20230326836

Age / Sex : 44y/Female

Coll. Date : 11/03/2023 08:36

Consultant : DR SAURABH JAIN

S. Coll. Date : 11/03/2023 12:58

Ward : -

Report Date : 11/03/2023 14:32

### CBC, ESR

Investigation	Result	Normal Value
Hemoglobin :	11.2 gm/dl [L]	12.5 to 16.0 gm/dl
P.C.V. :	34.5 % [L]	37.0 to 47.0 %
M.C.V. :	83.7 fL	78 to 100 fL
M.C.H. :	27.2 pg	27 to 31 pg
M.C.H.C. :	32.5 g/dl	32 to 36 g/dl
RDW :	11.8 %	11.5 to 14.0 %
RBC Count :	4.12 X 10 <sup>6</sup> / cumm [L]	4.2 to 5.4 X 10 <sup>6</sup> / cumm
Polymorphs :	74 % [H]	38 to 70 %
Lymphocytes :	23 %	15 to 48 %
Eosinophils :	1 %	0 to 6 %
Monocytes :	2 % [L]	3 to 11 %
Basophils :	0 %	0.0 to 1.0 %
Total :	100	< 100 > 100
WBC Count :	5500 /cmm	4000 to 10000 /cmm
Platelets Count :	243000 /cmm	1,50,000 to 4,50,000 /cmm
ESR - After One Hour :	18 mm/hr	1 to 20 mm/hr

**Dr.Mehul Desai**  
**M.B.D.C.P**  
**Reg.No.G-9521**



Patient name	SUMAN SINGH
Age / Sex	44 Y/F
Date	Saturday, 11 March 2023

### ULTRASOUND OF ABDOMEN

**LIVER** appears normal in size (11.0 cm) and shows normal parenchymal echogenicity. No evidence of focal lesion. No evidence of dilated IHBR or portal vein. CBD appears normal.

**GALL BLADDER** is distended. No evidence of abnormal wall thickening or any significant calculus within.

**PANCREAS** appears normal. MPD is WNL

**SPLEEN** appears normal in size (9.1 cm) and shows normal parenchymal echogenicity. No evidence of focal lesion.

**BOTH KIDNEYS** appear normal in size (RK: 8.9 cm & LK: 8.8 cm), shape and position.

Show normal cortical echogenicity. Corticomedullary differentiation is maintained.

No evidence of calculus or hydronephrosis on either side.

**URINARY BLADDER** is partially full. No evidence of abnormal wall thickening or any significant calculus within.

**UTERUS** appears normal in size and position. CET is WNL. No evidence of focal lesion noted.

Bilateral ovaries appear normal in size. No evidence of focal or obvious mass lesion noted.

**BOWEL LOOPS** appear normal and show normal peristalsis

No evidence of LYMPHADENOPATHY noted.

No evidence of ASCITES noted.

### IMPRESSION:

- NO SIGNIFICANT ABNORMALITY AT PRESENT SCAN.

DR SHARAD RUNGTA

MD RADIOLOGY

*Not all pathologies can be detected on radiograph. Further radiographic evaluation is suggested if required.*







NAME: SUMAN SINGH	AGE/SEX: 44 YRS/F
DATE: Saturday, March 11, 2023	

CHEST XRAY (PA)

Both lung fields appear normal.

Both hila appear normal

Bilateral costo-phrenic angles appear grossly clear

Mediastinum and cardiac shadow appear normal

Bony thorax appears unremarkable

No evidence of free gas under domes of diaphragm

IMPRESSION:

- NO SIGNIFICANT ABNORMALITY NOTED IN LUNG FIELDS
- NORMAL CARDIAC SHADOW



DR SHAFIQ RUNGTA  
MD RADIOLOGY

*Not all pathologies can be detected on radiograph. Further radiographic evaluation is suggested if required.*