

Indra Diagnostic Centre Aliganj 1, Lucknow

Date and Time: 16th Jun 21 9:36 AM



Age / Gender: 28/Male CALI0030992122 Patient ID: Patient Name: Mr.DHANANJAY SINGH

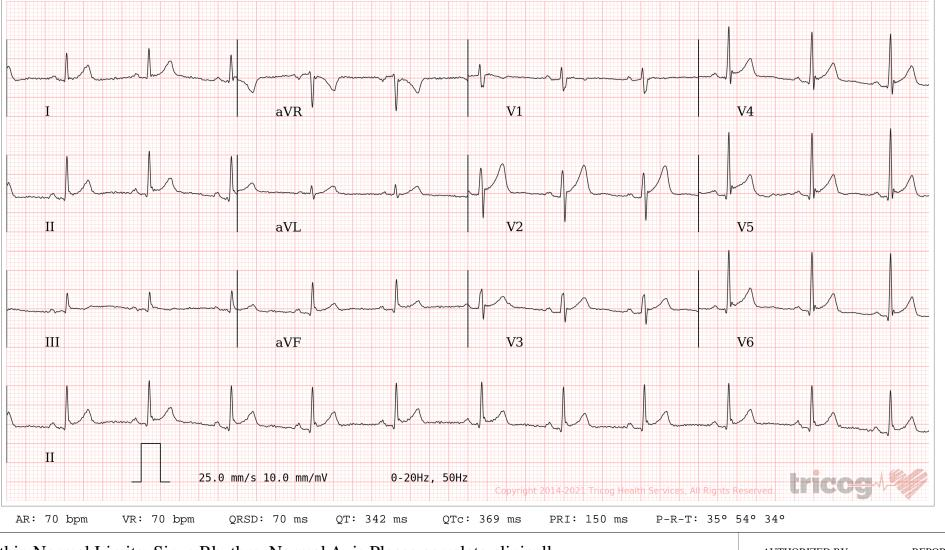

## ECG Within Normal Limits: Sinus Rhythm, Normal Axis.Please correlate clinically.



63382







Dr. Charit MD, DM: Cardiology

122015