

HEALTH CHECKUP REPORT

Patient Name: MES. SHARDA PATEL

DATE: 25/06/2022

Age/Gender: 56/F

Reg. No: 372920

Package: MEDIBUDDY

COMPLAINTS (IF ANY):

- Headache off & on at night
- Recurrent aphtnous in month

HISTORY OF HEALTH STATUS: No

PRESENT MEDICATIONS: No

HYPERSENSITIVITY TO ANY DRUG: No

PERSONAL HISTORY:

- | | | | | | |
|---------------|---|----------|-----------------------------|---|-----|
| - Bowel | : | Regular | Diet | : | Veg |
| - Micturition | : | Normal | Habits | : | No |
| - Sleep | : | Adequate | Physical Activity/Exercise: | : | No |
| - Appetite | : | Adequate | | | |

HISTORY OF ILLNESS (WITH PAST MEDICATIONS):

- LMP : Menopause

FAMILY HISTORY: No

VITAL SIGNS:

- | | | | |
|------------|---------|---------|------------|
| - Height : | 152 cms | Pulse : | 77/min. |
| - Weight : | 47.5Kgs | B.P: | 120/74mmHg |

1) Clinical Impression

- Vitamin D3 deficiency
- Stomatitis
- Dyslipidemia
- Left renal non obstructive calculus

2) Recommendations

- Healthy life style

(Dr. Rashmi Chovatia)

OPHTHALMO CONSULTATION:

RE

LE

Best corrected visual acuity

6/6

6/6

DENTAL CONSULTATION:

Adv:

- X-ray, Cleaning, Filling

(Dr. Parvin Chandarana)

GYNEC CONSULTATION:

M/H: PMP-

LMP: Menopause

O/H: - AML -

- 2 FTND

H/O: TL : Done

P/H: Any other surgeries -

O/E: P/A - Soft

P/S - Cx. NAD

P/V - UT, AV, NS, FMR, Fx. Clear

Adv: USG Pelvis/TVS

Mammography

Pap Smear

(Dr. Devang Patel)

Please take regular medicine as prescribed by the Doctor. (If given)

FOR OFFICE USE ONLY

Reg. No : CIMS/A/2022/372920 VisitNo : HC/250622/8 [HCV]
Patient Name : Mrs. SHARDABEN PATEL Age(Y-M-D)/Sex : 56 Y 0 M 12 D. / Female
Referring Doctor : Dr. CIMS DOCTOR Doctor :
Ward/Room : Bed :

ORD/250622/311 Lab No : 202299256 LSN : 895918 (Whole Blood) Sample Quality : Normal
Collection Time : 25/06/2022 9:20:33 Arrival : 25/06/2022 9:38:34 Validation Time : 25/06/2022 11:08:49AM

FOR PATHOLOGY REPORTS ONLY

	Result	Unit	Reference Range
CBC With ESR			
TOTAL COUNT			
Hemoglobin <i>(SLS Hemoglobin Detection method)</i>	11.9	g/dl	12.5 - 16.0 g/dl
Total RBC Count <i>(Hydro Dynamic Focusing Method)</i>	4.29	mill/Cmm	4.2 - 5.4 mill/Cmm
HCT <i>(Hydro Dynamic Focusing Method)</i>	36	%	37 - 47 %
Total WBC Count <i>(Flow Cytometry)</i>	4900	/Cmm	4000 - 10500 /Cmm
Platelet Count <i>(Hydro Dynamic Focusing Method)</i>	232000	/Cmm	150000 - 450000 /Cmm
DIFFERENTIAL COUNT (by Flow Cytometry)			
Polymorphs	41	%	40 - 70 %
Lymphocytes	52	%	22 - 45 %
Eosinophils	01	%	01 - 04 %
Monocytes	06	%	01 - 06 %
Basophils	00	%	00 - 01 %
Immature Granulocytes	00	%	0 - 2 %
Smear Study	RBCs are Normochromic & Normocytic. Platelets are adequate in number. Malarial Parasites are not seen. No Premature cells are seen.		
BLOOD INDICES (by Calculated Method)			
M.C.V	85.9	fL	78 - 100 fL
M.C.H	27.7	pg	27 - 31 pg
M.C.H.C.	33.1	gm/dl	32 - 36 gm/dl
RDW-CV	11.9	%	11.5 - 14.0 %
ESR (Red Cell Aggregation)			



Dr. Kazumi Gondalia
M.D. (Path)
Consultant Pathologist
Reg. No. : G-21729

Dr. Manisha Shah
MD (Path & Bact)
Consultant Pathologist
Reg. No. : G-15496

Dr. Jitendra Nayak
MD (Path)
Consultant Pathologist
Reg. No. : G-14786

Reg. No : CIMS/A/2022/372920	VisitNo : HC/250622/8 [HCV]
Patient Name : Mrs. SHARDABEN PATEL	Age(Y-M-D)/Sex : 56 Y 0 M 12 D. / Female
Referring Doctor : Dr. CIMS DOCTOR	Doctor :
Ward/Room :	Bed :

ORD/250622/311 Lab No : 202299256 LSN : 895918 (Whole Blood) Sample Quality : Normal
 Collection Time : 25/06/2022 9:20:33 Arrival : 25/06/2022 9:38:34 Validation Time : 25/06/2022 11:08:49AM

After One Hour	13	mm	0 - 19 mm
HbA1c (Glycosylated Haemoglobin)			
TEST			
HbA1c (Glyco Hb) (Immuno Turbidimetric)	5.56	%	4.8-5.9% Normal 5.9-7.0% Good diabetic control 7.0-10.0% Fair diabetic control >10.0% Poor diabetic control
Mean Plasma Glucose	120.7	mg/dL	80 - 140 mg/dL

*** END OF REPORT ***



Dr. Kazumi Gondalia
M.D. (Path)
Consultant Pathologist
Reg. No. : G-21729

Dr. Manisha Shah
MD (Path & Bact)
Consultant Pathologist
Reg. No. : G-15496

Dr. Jitendra Nayak
MD (Path)
Consultant Pathologist
Reg. No. : G-14786

FOR PATHOLOGY REPORTS ONLY

Reg. No : CIMS/A/2022/372920	VisitNo : HC/250622/8 [HCV]
Patient Name : Mrs. SHARDABEN PATEL	Age(Y-M-D)/Sex : 56 Y 0 M 12 D. / Female
Referring Doctor : Dr. CIMS DOCTOR	Doctor :
Ward/Room :	Bed :

ORD/250622/311 Lab No : 202299257 LSN : 895918 (SERUM) Sample Quality : Normal
 Collection Time : 25/06/2022 9:20:33 Arrival : 25/06/2022 9:38:34 Validation Time : 25/06/2022 11:36:38AM

FOR PATHOLOGY REPORTS ONLY

	Result	Unit	Reference Range
Creatinine <i>(Buffered Jaffe Reaction Kinetic Compensated)</i>	0.67	mg/dL	0.5 - 0.9 mg/dL
Estimated GFR	69.56	mL/min/1.73m ²	50 - 102 mL/min/1.73m ²
SGOT (AST) <i>(IFCC without pyridoxal 5 phosphate)</i>	22.6	U/L	0 - 32 U/L
SGPT (ALT) <i>(IFCC without pyridoxal phosphate)</i>	20.4	U/L	0 - 33 U/L
Thyroid Function Test			
TOTAL T3 (T3) * <i>(Electrochemiluminescence Assay)</i>	1.12	ng/ml	0.846 - 2.02 ng/ml
TOTAL T4 (T4) * <i>(Electrochemiluminescence Assay)</i>	8.86	µgm/dl	5.13 - 14.06 µgm/dl
TSH <i>(Electrochemiluminescence Assay)</i>	2.14	µIU/ml	0.27 - 4.20 µIU/ml
Urea <i>(Urease)</i>	25.1	mg/dL	16.6 - 48.5 mg/dL
Uric Acid <i>(Uricase Colorimetric Enzymatic)</i>	3.38	mg/dL	2.4 - 5.7 mg/dL
Vitamin B-12 <i>(Electrochemiluminescence Assay)</i>	311.1	pg/ml	211-946 pg/ml
Vitamin D (25 OH) * <i>(Electrochemiluminescence Assay)</i>	16.83	ng/ml	Deficiency : ≤ 20 ng/ml Insufficiency : 21 - 29 ng/ml Normal : ≥ 30 ng/ml



Dr. Kazumi Gondalia
 M.D. (Path)
 Consultant Pathologist
 Reg. No. : G-21729

Dr. Manisha Shah
 MD (Path & Bact)
 Consultant Pathologist
 Reg. No. : G-15496

Dr. Jitendra Nayak
 MD (Path)
 Consultant Pathologist
 Reg. No. : G-14786



Marengo CIMS
Hospital

PATHOLOGY



JCI (USA)

NABH

www.cims.org

CIMS Hospital

Reg. No : CIMS/A/2022/372920	VisitNo : HC/250622/8 [HCV]
Patient Name : Mrs. SHARDABEN PATEL	Age(Y-M-D)/Sex : 56 Y 0 M 12 D. / Female
Referring Doctor : Dr. CIMS DOCTOR	Doctor :
Ward/Room :	Bed :

ORD/250622/311 Lab No : 202299257 LSN : 895918 (SERUM) Sample Quality : Normal
 Collection Time : 25/06/2022 9:20:33 Arrival : 25/06/2022 9:38:34 Validation Time : 25/06/2022 11:36:39AM
 (Electrochemiluminescence Assay)

*** END OF REPORT ***

FOR PATHOLOGY REPORTS ONLY

Dr. Kazumi Gondalia
M.D. (Path)
Consultant Pathologist
Reg. No. : G-21729

Dr. Manisha Shah
MD (Path & Bact)
Consultant Pathologist
Reg. No. : G-15496

Dr. Jitendra Nayak
MD (Path)
Consultant Pathologist
Reg. No. : G-14786

Reg. No : CIMS/A/2022/372920	VisitNo : HC/250622/8 [HCV]
Patient Name : Mrs. SHARDABEN PATEL	Age(Y-M-D)/Sex : 56 Y 0 M 12 D. / Female
Referring Doctor : Dr. CIMS DOCTOR	Doctor :
Ward/Room :	Bed :

ORD/250622/311 Lab No : 202299257 LSN : 895918 (SERUM) Sample Quality : Normal
Collection : 25/06/2022 9:20:33AM Arrival: 25/06/2022 9:40:19 Validation Time: 25/06/2022 10:52:57

<u>Lipid Profile (With Direct LDL)</u>	<u>Result</u>	<u>Unit</u>	<u>Reference Range</u>
Type of Sample	: Fasting	.	
Cholesterol (Enzymatic/Colorimetric, Cholesterol Oxidase, Esterase, Peroxidase Gen. 2)	: 236.3	mg/dL	Less than 160 mg/dl Excellent Less than 200 mg/dl Desirable 200-239 mg/dl Borderline High 240 mg/dl & over High
Triglyceride (Enzymatic Colorimetric without Glycerol Blank without Serum Blank)	: 97	mg/dL	Less than 150 mg/dl Normal 150 - 199 mg/dl Borderline High 200-499 mg/dl High 500 mg/dl or greater Very High
HDL Cholesterol (Direct Measured Homogenous Technique Modified Enzymatic Colorimetric Gen. 3)	: 48.2	mg/dL	Less than 40 mg/dl Low 60 mg/dl or above Excellent
LDL Cholesterol (DIRECT) (Homogenous Enzymatic colorimetric Assay)	: 175.7	mg/dL	Less than 80 mg/dl Excellent Less than 100 mg/dl Optimal 100 - 129 mg/dl Near or above optimal 130 - 159 mg/dl Borderline High 160 - 189 mg/dl High 190 mg/dl & above Very High
VLDL Cholesterol (Calculated)	: 19.4	mg/dL	15 - 30 mg%
Cholesterol/HDL Ratio (Calculated)	: 4.9		Normal upto 4.5



Dr. Kazumi Gondalia
M.D. (Path)
Consultant Pathologist
Reg. No. : G-21729

Dr. Manisha Shah
MD (Path & Bact)
Consultant Pathologist
Reg. No. : G-15496

Dr. Jitendra Nayak
MD (Path)
Consultant Pathologist
ankita rajput
Reg. No. : G-14786

Print Date/Time: 29/06/2022 7:13:58PM Page 1 of 2



Reg. No : CIMS/A/2022/372920	VisitNo : HC/250622/8 [HCV]
Patient Name : Mrs. SHARDABEN PATEL	Age(Y-M-D)/Sex : 56 Y 0 M 12 D. / Female
Referring Doctor : Dr. CIMS DOCTOR	Doctor :
Ward/Room :	Bed :

ORD/250622/311 Lab No : 202299257 LSN : 895918 (SERUM) Sample Quality : Normal
 Collection : 25/06/2022 9:20:33AM Arrival : 25/06/2022 9:40:19 Validation Time: 25/06/2022 10:52:57

LDL/HDL Ratio : 3.65 Less than 3.5
 (Calculated)

Remarks :

*** END OF REPORT ***

Dr. Kazumi Gondalia
M.D. (Path)
Consultant Pathologist
Reg. No. : G-21729

FOR PATHOLOGY REPORTS ONLY

Dr. Manisha Shah
MD (Path & Bact)
Consultant Pathologist
Reg. No. : G-15496

Dr. Jitendra Nayak
MD (Path)
Consultant Pathologist
Reg. No. : G-14786


Print By: ankitrajput Print Date/Time: 29/06/2022 7:13:59PM Page 2 of 2

Reg. No : CIMS/A/2022/372921	VisitNo : HC/250622/7 [HCV]
Patient Name : MR. PRAVINCHANDRA PATEL	Age(Y-M-D)/Sex : 58 Y 8 M 10 D. / Male
Referring Doctor : Dr. CIMS DOCTOR	Doctor :
Ward/Room :	Bed :

ORD/250622/300 Lab No : 202299259 LSN : 895919 (SERUM) Sample Quality : Normal
Collection : 25/06/2022 9:10:36AM Arrival: 25/06/2022 9:41:10 Validation Time: 25/06/2022 10:53:39

FOR PATHOLOGY REPORTS ONLY

<u>Lipid Profile (With Direct LDL)</u>	<u>Result</u>	<u>Unit</u>	<u>Reference Range</u>
Type of Sample	: Fasting	.	
Cholesterol <i>(Enzymatic/Colorimetric, Cholesterol Oxidase, Esterase, Peroxidase Gen. 2)</i>	: 168.1	mg/dL	Less than 160 mg/dl Excellent Less than 200 mg/dl Desirable 200-239 mg/dl Borderline High 240 mg/dl & over High
Triglyceride <i>(Enzymatic Colorimetric without Glycerol Blank without Serum Blank)</i>	: 87.3	mg/dL	Less than 150 mg/dl Normal 150 - 199 mg/dl Borderline High 200-499 mg/dl High 500 mg/dl or greater Very High
HDL Cholesterol <i>(Direct Mearuse Homogenous Technique Modified Enzymatic Colorimetric Gen. 3)</i>	: 35.5	mg/dL	Less than 40 mg/dl Low 60 mg/dl or above Excellent
LDL Cholesterol (DIRECT) <i>(Homogenous Enzymatic colorimetric Assay)</i>	: 122.1	mg/dL	Less than 80 mg/dl Excellent Less than 100 mg/dl Optimal 100 - 129 mg/dl Near or above optimal 130 - 159 mg/dl Borderline High 160 - 189 mg/dl High 190 mg/dl & above Very High
VLDL Cholesterol <i>(Calculated)</i>	: 17.46	mg/dL	15 - 30 mg/dl
Cholesterol/HDL Ratio <i>(Calculated)</i>	: 4.74		Normal upto 4.5


Dr. Kazumi Gondalia
M.D. (Path)
Consultant Pathologist
Reg. No. : G-21729

Dr. Manisha Shah
MD (Path & Bact)
Consultant Pathologist
Reg. No. : G-15496

Dr. Jitendra Nayak
MD (Path)
Consultant Pathologist
ankita.rajpoot
Reg. No. : G-14786

Print Date/Time: 29/06/2022 7:14:14PM Page 1 of 2

EKG

CIMS Hospital

Name :SHARDABEN PADEL

Sex :Female Age :56 Date :6-25-2022



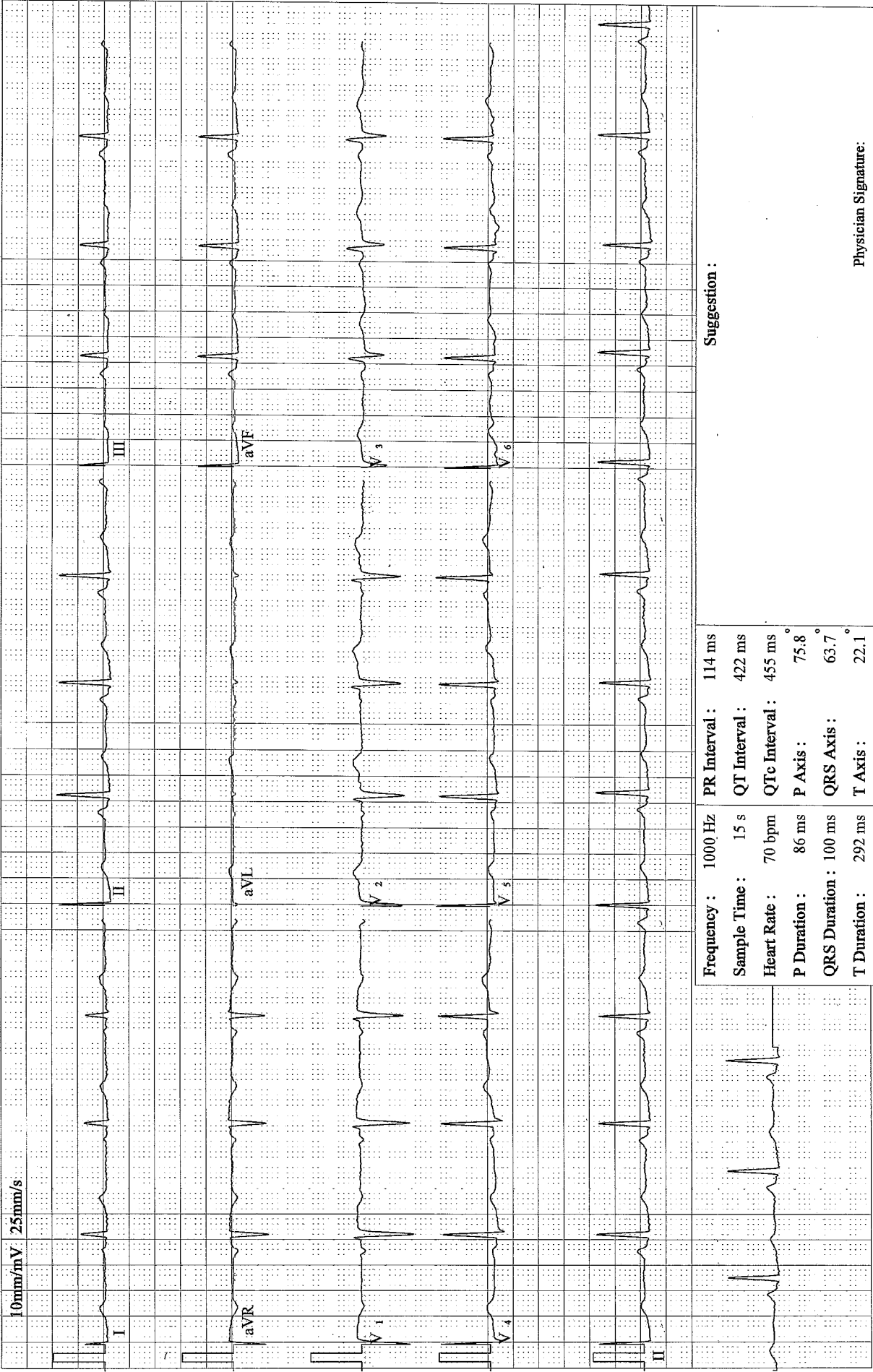

Suggestion :

Frequency :	1000 Hz	PR Interval :	114 ms
Sample Time :	15 s	QT Interval :	422 ms
Heart Rate :	70 bpm	QTc Interval :	455 ms
P Duration :	86 ms	P Axis :	75.8 °
QRS Duration :	100 ms	QRS Axis :	63.7 °
T Duration :	292 ms	T Axis :	22.1 °

Physician Signature:





ECHO Report

Dt : 25/06/2022

Patient Details

Patient ID 313053
Name Mrs. SHARDABEN P PATEL
Age 55 Years
Gender Female
Blood Group
Referral Doctor

ECHO Identification Detail

Doctor Incharge Dr. VIPUL KAPOOR

Clinical Status Of Patient

ECHO Code RP

- Finding Description**
1. Normal cardiac chambers dimensions.
 2. Normal LV systolic function, LVEF: 55%.
 3. No significant RWMA.
 4. Reduced LV compliance.
 6. All cardiac valves are structurally normal.
 7. Grade II MR, Mild TR, Trivial PR, No AR.
 8. No PAH, RVSP:33 mmHg.
 9. No clot/vegetation/pericardial effusion.
 10. No coarctation of aorta.

Dr. VIPUL KAPOOR

FOR OFFICE USE ONLY



Patient's Name : SHARDABEN PATEL
Reg. No. (IP/OP): HC-372920
Referred By Dr. : CIMS

Age, Sex : 56Y/F
Date : 25/06/2022

Plain Skiagram of Chest PA standing view:
(Serial No-2627)

Both lung fields appear borderline vertically hyper expanded, more radiolucent with partial flattening of both domes of diaphragm. P/O Changes of COPD.

Both lung fields show prominent broncho-vascular markings.

No evidence of collapse or consolidation in either lung field.
No evidence of pleural effusion or pneumothorax is seen on either side.

Mediastinal shadow appears normal.

Heart and aorta appear normal.

Hump is seen on right dome of diaphragm.

Osteopenia noted.

Kindly correlate clinically

DR KIRTAN SHAH	DR DEEPA SHAH	DR UMA MEHTA	DR NIMISH SHARMA	DR VRUSHTI GANDHI.	DR RAVINA CHAUHAN
M.D. RADIOLOGIST	M.D., D.M.R.E	D.M.R.D. F.R.C.R	D.M.R.D. (D.N.B.)	M.D. RADIOLOGIST	M.D. RADIOLOGIST
CONS. RADIOLOGIST	CONS. RADIOLOGIST	CONS. RADIOLOGIST	CONS. RADIOLOGIST	CONS. RADIOLOGIST	CONS. RADIOLOGIST

Note: This is only a radiological impression and not the final diagnosis. All diagnostic modalities have their own limitations.
Therefore radiological modality report should be interpreted in correlation with clinical and pathological findings.

Dks/as

FOR OFFICE USE ONLY



Patient's Name : SHARDABEN PATEL
Reg. No. (IP/OP): HC-372920
Referred By Dr. : CIMS

Age, Sex : 56Y/F
Date : 25/06/2022

USG OF ABDOMEN & PELVIS

LIVER: Liver is normal in size and echotexture. No evidence of focal SOL or dilatation of IHBR seen. Porta hepatis appear normal.

GALLBLADDER: Gallbladder appeared normal. No calculus or mass lesion seen.

PANCREAS: Visualized Pancreas appeared normal in size and echotexture. No focal lesion, mass or pancreatitis.

SPLEEN: Spleen appears normal in size and echotexture.

PARAAORTIC REGION: Aorta grossly appeared normal. No paraaortic lymphnodes seen.

KIDNEYS: Both kidneys appear normal in size, shape and in position.

Left kidney shows 4mm size calculus in mid calyx.

No obstructive uropathy on left side.

Cortex and collecting system of right kidney appeared normal.

No calculus or obstructive uropathy on right side.

Right kidney: 89x33mm. Left kidney: 107x38mm.

URINARY BLADDER: Bladder appeared normal. No calculus or mass lesion is seen.

UTERUS: Uterus appears postmenopausal in status

Endometrial thickness appears normal.

No fibroid seen.

No adnexal mass lesion seen on either side.

No evidence of free fluid or collection is seen in peritoneal spaces.

Normal small bowel peristalsis noted.

COMMENTS: Appearance suggests

- Small left renal non-obstructive calculus

Kindly correlate clinically.

DR KIRTAN SHAH

M.D. RADIOLOG.

CONS. RADIOLOGIST

DR DEEPA SHAH

M.C., D.M.R.E

CONS. RADIOLOGIST

DR UMA MENTA

D.M.R.D. F.R.C.R

CONS. RADIOLOGIST

DR NIMISH SHARMA

D.M.R.D. (D.N.B.)

CONS. RADIOLOGIST

DR VRUSHTI GANDHI

M.D. RADIOLOG.

CONS. RADIOLOGIST

DR RAVINA CHAUHAN

M.D. RADIOLOG.

CONS. RADIOLOGIST

Note: This is only a radiological impression and not the final diagnosis. All diagnostic modalities have their own limitations. Therefore radiological modality report should be interpreted in correlation with clinical and pathological findings.

dum

FOR OFFICE USE ONLY



Patient's Name : SHARDABEN PATEL
 Reg. No. (IP/OP): HC-372920
 Referred By Dr. : CIMS

Age, Sex : 56Y/F
 Date : 25/06/2022

BILATERAL MAMMOGRAPHY:

Bilateral mammogram has been obtained using a low radiation dose film screen technique in the craniocaudal and oblique projections. Film markers are in the axillary / lateral portions of both breasts.

Both breasts reveal mixed fatty and fibroglandular parenchyma.

Faint vascular calcifications are noted in right breast

No obvious evidence of focal spiculated mass lesion, retraction of tissues or clusters of micro calcification.

No definite evidence of skin thickening seen.

SONOMAMMOGRAPHY:

- No evidence of any solid or cystic mass lesion in either breast.
- No evidence of axillary lymphadenopathy on either side.

CONCLUSION: Appearance suggests

- Faint vascular calcifications in right breast

BI-RADS Assessment Categories: Category 2: benign findings.

DR KIRTAN SHAH	DR DEEPA SHAH	DR UMA MEHTA	DR NIMISH SHARMA	DR VRUSHTI GANDHI	DR RAVINA CHAUHAN
M.D. RADIODIAG.	M.D., D.M.R.E	D.M.M.D F.R.C.R	D.M.R.D. (D.N.B.)	M.D. RADIODIAG.	M.D. RADIODIAG.
CONS. RADIOLOGIST	CONS. RADIOLOGIST	CONS. RADIOLOGIST	CONS. RADIOLOGIST	CONS. RADIOLOGIST	CONS. RADIOLOGIST

Note: This is only a radiological impression and not the final diagnosis. All diagnostic modalities have their own limitations. Therefore radiological modality report should be interpreted in correlation with clinical and pathological findings.

BI-RADS Assessment Categories: (0-Requires additional evaluation, 1-Negative, 2=Benign findings; 3=Probably benign findings, 4=Suspicious abnormality, 5=Highly suggestive of malignancy)

NOTE: False negative rate of mammography is approximately 10%. Management of a palpable abnormality must be based on clinical grounds. If you detect a lump or any other change in your breast before your next screening mammogram, consult your doctor immediately.

dum

FOR OFFICE USE ONLY