



FOR OFFICE USE ONLY

**Patient ID** .316390  
**Patient Name** Mrs. HARSHABEN S MODI  
**Gender/Age** Female/39  
**Ref Doctor**

**Dt :** 24/08/2022

**Rx**

	Drug Name	Generic Name		Morning	Afternoon	Evening	Night	Duration
Tab.	AUGMENTIN oral	AMOXICILLIN + CLAVULANIC ACID (625 mg )		1	0	0	1	5 Day(s)
Cap.	SOMPRAZ D oral	ESMEPRAZOLE + DOMPERIDONE		1	0	0	0	5 Day(s)
Tab.	NEUROBION FORTE oral	VITAMIN B COMPLEX		1	0	0	0	1 Month(s)

**Dr. Rashmi Chovatia**



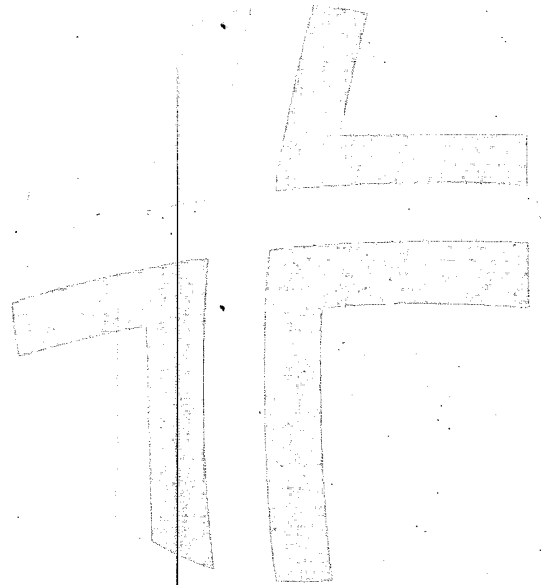

## HEALTH CHECKUP REPORT

**Patient Name:** HARSHBEN S MODI  
**Age/Gender:** 39/F  
**Reg. No:** 380712  
**Package:** MEDIWHEEL

**DATE:** 20/08/2022

### COMPLAINTS (IF ANY):

- Small node occipital region
- Right knee joint pain – Occasionally

**HISTORY OF HEALTH STATUS:** No

**PRESENT MEDICATIONS:** No

**HYPERSENSITIVITY TO ANY DRUG:** No

### PERSONAL HISTORY:

- |               |   |          |                             |    |      |
|---------------|---|----------|-----------------------------|----|------|
| - Bowel       | : | Regular  | Diet                        | :  | Veg, |
| - Micturition | : | Normal   | Habits                      | :  | No   |
| - Sleep       | : | good     | Physical Activity/Exercise: | NO |      |
| - Appetite    | : | Adequate |                             |    |      |

### HISTORY OF ILLNESS (WITH PAST MEDICATIONS):

- LMP :- 5/08/2022

**FAMILY HISTORY:** NO

### VITAL SIGNS:

- |            |          |         |            |
|------------|----------|---------|------------|
| - Height : | 163 cms  | Pulse : | 65/min.    |
| - Weight : | 62.8 Kgs | B.P:    | 100/54mmHg |



**PHYSICIAN CONSULTATION:**

**1) Clinical Impression**

- Subacute hypothyroidism
- Post auricular lymphnode

**2) Recommendations**

- TSH , anti thyroglobin AB , TPO AB
- Healthy life style

**OPHTHALMO CONSULTATION:**

Best corrected visual acuity

RE

6/6

**DENTAL CONSULTATION:**

Adv:

- Cleaning , filling

**GYNEC CONSULTATION:**

M/H: PMP- regular

LMP: 05/08/2022

O/H: - AML -

G 1 P 1 1 FTND

H/O: TL

P/H : Any other surgeries - no medical illness

O/E: P/A - Soft

P/S - Cx. NAD

P/V - UT, RV, NS, FMR, Fx. Clear

Adv: USG Pelvis/TVS :- normal

Mammography :- normal

Pap Smear :- follow-up with reports

(Dr. Rashmi Chovatia )

LE

6/6

(Dr. Jignesh Shah)

(Dr. Parvin Chandarana)





CARE INSTITUTE OF MEDICAL SCIENCES  
Earning Trust with World-Class Practices



JCI (USA)



NABH



NABL  
Certificate No. MC-3849



www.cims.org



CIMS Hospital



**Dr. Sneha Baxi**

M.D. (Obst. & Gynec)

Consultant Gynecologist

Specialist in High Risk Pregnancy & Infertility

Reg. No. : G-10339

Mobile : +91-98255 07370

Email : sneha.baxi@cims.org

24/4/22

Rfn- 380712

Rx,  
For,  
Mrs. Harshaben,

To AF kit - ①

o - 24/4/22

o - 24/4/22

o - 24/4/22

Candid V3

24/4/22

S.Baxi



FOR OPD CONSULTATION ONLY




Reg. No : CIMS/A/2022/380712	VisitNo : HC/240822/6 [HCV]
Patient Name : Mrs. HARSHABEN S MODI	Age(Y-M-D)/Sex : 39 Y 1 M 13 D. / Female
Referring Doctor : Dr. CIMS DOCTOR	Doctor :
Ward/Room :	Bed :

ORD/240822/478 Lab No : 2022127930 LSN :911498 ( Whole Blood ) Sample Quality : Normal  
 Collection Time :24/08/2022 10:00:24 Arrival : 24/08/2022 10:28:25 Validation Time: 24/08/2022 12:34:56PM

	<u>Result</u>	<u>Unit</u>	<u>Reference Range</u>
<b>CBC With ESR</b>			
<b>TOTAL COUNT</b>			
Hemoglobin <i>(SLS Hemoglobin Detection method)</i>	11.8	g/dl	12.5 - 16.0 g/dl
Total RBC Count <i>(Hydro Dynamic Focusing Method)</i>	4.21	mill/Cmm	4.2 - 5.4 mill/Cmm
HCT <i>(Hydro Dynamic Focusing Method)</i>	36.4	%	37 - 47 %
Total WBC Count <i>(Flow Cytometry)</i>	6200	/Cmm	4000 - 10500 /Cmm
Platelet Count <i>(Hydro Dynamic Focusing Method)</i>	252000	/Cmm	150000 - 450000 /Cmm
<b>DIFFERENTIAL COUNT (by Flow Cytometry)</b>			
Polymorphs	39	%	40 - 70 %
Lymphocytes	48	%	22 - 45 %
Eosinophils	05	%	01 - 04 %
Monocytes	08	%	01 - 06 %
Basophils	00	%	00 - 01 %
Immature Granulocytes	00	%	0 - 2 %
Smear Study	RBCs shows Hypochromia(+). Platelets are adequate in number. Malarial Parasites are not seen. No Premature cells are seen.		
<b>BLOOD INDICES (by Calculated Method)</b>			
M.C.V	86.5	fl	78 - 100 fl
M.C.H	28	pg	27 - 31 pg
M.C.H.C.	32.4	gm/dl	32 - 36 gm/dl
RDW-CV	12.8	%	11.5 - 14.0 %

**ESR (Red Cell Aggregation)**

  
**Dr. Kazumi Gondalia**  
**M.D. (Path)**  
**Consultant Pathologist**  
**Reg. No. : G-21729**

Dr. Manisha Shah  
 MD (Path & Bact)  
 Consultant Pathologist  
 Reg. No. : G-15496

Dr. Jitendra Nayak  
 MD (Path)  
 Consultant Pathologist  
 Reg. No. : G-14786




Reg. No : CIMS/A/2022/380712	VisitNo : HC/240822/6 [HCV]
Patient Name : Mrs. HARSHABEN S MODI	Age(Y-M-D)/Sex : 39 Y 1 M 13 D. / Female
Referring Doctor : Dr. CIMS DOCTOR	Doctor :
Ward/Room :	Bed :

ORD/240822/478 Lab No : 2022127930 LSN : 911498 ( Whole Blood ) Sample Quality : Normal  
 Collection Time : 24/08/2022 10:00:24 Arrival : 24/08/2022 10:28:25 Validation Time : 24/08/2022 12:34:56PM

After One Hour	02	mm	0 - 12 mm
<b>Blood Group Rh</b>			
ABO	"O"		
Rh	NEGATIVE		
<b>HbA1c (Glycosylated Haemoglobin )</b>			
TEST			
HbA1c (Glyoco Hb) (Immuno Turbidimetric)	5.54	%	4.8-5.9% Normal 5.9-7.0% Good diabetic control 7.0-10.0% Fair diabetic control >10.0% Poor diabetic control
Mean Plasma Glucose	120.1	mg/dL	80 - 140 mg/dL

\*\*\* END OF REPORT \*\*\*



**Dr. Kazumi Gondalia**  
 M.D. (Path)  
 Consultant Pathologist  
 Reg. No. : G-21729

Dr. Manisha Shah  
 MD (Path & Bact)  
 Consultant Pathologist  
 Reg. No. : G-15496

Dr. Jitendra Nayak  
 MD (Path)  
 Consultant Pathologist  
 Reg. No. : G-14786

Print By : ankita.raiput




Reg. No : CIMS/A/2022/380712	VisitNo : HC/240822/6 [HCV]
Patient Name : Mrs. HARSHABEN S MODI	Age(Y-M-D)/Sex : 39 Y 1 M 13 D. / Female
Referring Doctor : Dr. CIMS DOCTOR	Doctor :
Ward/Room :	Bed :

ORD/240822/478 Lab No : 2022127931 LSN : 911498 ( SERUM ) Sample Quality : Normal  
 Collection Time : 24/08/2022 10:00:24 Arrival : 24/08/2022 10:28:25 Validation Time : 24/08/2022 12:29:51PM

**Liver Function Test**

	<u>Result</u>	<u>Unit</u>	<u>Reference Range</u>
Alkaline Phosphatase (PNPP, AMP Buffer Method, Colorimetric)	69.3	U/L	35 - 104 U/L
<b>Billirubin</b>			
Total Billirubin (Diazospecial Iazonium Iron with Blank)	0.39	mg/dL	0.0 - 1.0 mg/dL
Direct Billirubin (Diazo, Evelyn Malloy) with Blank)	0.15	mg/dL	0.0 - 0.2 mg/dL
Indirect Billirubin (Calculated from Total and Direct Billirubin)	0.24	mg/dL	0.0 - 0.8 mg/dL
SGPT (ALT) (IFCC without pyridoxal phosphate)	19.5	U/L	0 - 33 U/L
SGOT (AST) (IFCC without pyridoxal 5 phosphate)	23.6	U/L	0 - 32 U/L
<b>Total Protein</b>			
Total Proteins (Biuret Method)	7.59	gm/dl	6.4 - 8.3 gm/dl
Albumin (Bromocresol Green Colorimetric)	4.64	gm/dl	3.97 - 4.95 gm/dl
Globulin	2.95	gm/dl	2.2 - 3.5 gm/dl
A/G Ratio	1.57		0.9 - 2.1



**Dr. Kazumi Gondalia**  
M.D. (Path)  
Consultant Pathologist  
Reg. No. : G-21729


Dr. Manisha Shah  
MD (Path & Bact)  
Consultant Pathologist  
Reg. No. : G-15496

Dr. Jitendra Nayak  
MD (Path)  
Consultant Pathologist  
Reg. No. : G-14786




Reg. No : CIMS/A/2022/380712	VisitNo : HC/240822/6 [HCV]
Patient Name : Mrs. HARSHABEN S MODI	Age(Y-M-D)/Sex : 39 Y 1 M 13 D. / Female
Referring Doctor : Dr. CIMS DOCTOR	Doctor :
Ward/Room :	Bed :

ORD/240822/478 Lab No : 2022127931 LSN : 911498 ( SERUM ) Sample Quality : Normal  
 Collection Time : 24/08/2022 10:00:24 Arrival : 24/08/2022 10:28:25 Validation Time : 24/08/2022 12:29:49PM

	Result	Unit	Reference Range
 Creatinine (Buffered Jaffe Reaction Kinetic Compensated)	0.59	mg/dL	0.5 - 0.9 mg/dL
Estimated GFR	-	mL/min/1.73m <sup>2</sup>	71 - 121 mL/min/1.73m <sup>2</sup>
Fasting Glucose (Hexokinase)	82.8	mg/dL	70 - 100 mg/dL
<b>Thyroid Function Test</b>			
TOTAL T3 (T3) * (Electrochemiluminescence Assay)	1.06	ng/ml	0.846 - 2.02 ng/ml
TOTAL T4 (T4) * (Electrochemiluminescence Assay)	7.51	µg/dl	5.13 - 14.06 µg/dl
TSH (Electrochemiluminescence Assay)	6.56	µIU/ml	0.27 - 4.20 µIU/ml
Uric Acid (Uricase Colorimetric Enzymatic)	3.93	mg/dL	2.4 - 5.7 mg/dL

\*\*\* END OF REPORT \*\*\*



**Dr. Kazumi Gondalia**  
 M.D. (Path)  
 Consultant Pathologist  
 Reg. No. : G-21729

Dr. Manisha Shah  
 MD (Path & Bact)  
 Consultant Pathologist  
 Reg. No. : G-15496

Dr. Jitendra Nayak  
 MD (Path)  
 Consultant Pathologist  
 Reg. No. : G-14786

Print By : ankita.raiput

Print Date/Time : 24/08/2022 13:11:04 (USA) Page 2/2



MC-3049




Reg. No : CIMS/A/2022/380712	VisitNo : HC/240822/6 [HCV]
Patient Name : Mrs. HARSHABEN S MODI	Age(Y-M-D)/Sex : 39 Y 1 M 13 D. / Female
Referring Doctor : Dr. CIMS DOCTOR	Doctor :
Ward/Room :	Bed :

ORD/240822/478 Lab No : 2022127932 LSN : 911498 ( SERUM ) Sample Quality : Normal  
 Collection Time : 24/08/2022 10:00:24 Arrival : 24/08/2022 10:28:25 Validation Time : 24/08/2022 12:41:37PM

	<u>Result</u>	<u>Unit</u>	<u>Reference Range</u>
BUN * (Ureas with UV)	6.4	mg/dL	6 - 20 mg/dL

\*\*\* END OF REPORT \*\*\*

FOR PRACTICE PURPOSES ONLY

  
**Dr. Kazumi Gondalia**  
 M.D. (Path)  
 Consultant Pathologist  
 Reg. No. : G-21729

Dr. Manisha Shah  
 MD (Path & Bact)  
 Consultant Pathologist  
 Reg. No. : G-15496

Dr. Jitendra Nayak  
 MD (Path)  
 Consultant Pathologist  
 Reg. No. : G-14786

Print By : ankita.raiput



Reg. No : CIMS/A/2022/380712	VisitNo : HC/240822/6 [HCV]
Patient Name : Mrs. HARSHABEN S MODI	Age(Y-M-D)/Sex : 39 Y 1 M 13 D. / Female
Referring Doctor : Dr. CIMS DOCTOR	Doctor :
Ward/Room :	Bed :

ORD/240822/478 Lab No: 2022127931 LSN:911498 ( SERUM ) Sample Quality : Normal  
 Collection : 24/08/2022 10:00:24AM Arrival: 24/08/2022 10:28:54 Validation Time 24/08/2022 12:17:21

**Lipid Profile (With Direct LDL)**

Type of Sample	Result	Unit	Reference Range
Type of Sample	: Fasting		
Cholesterol (Enzymatic/Colorimetric, Cholesterol Oxidas, Esterase, Peroxidase Gen.2)	: 160.6	mg/dL	Less than 160 mg/dl Excellent Less than 200 mg/dl Desirable 200-239 mg/dl Borderline High 240 mg/dl & over High
Triglyceride (Enzymetic Colorimetric without Glycerol Blank without Serum Blank)	: 58.7	mg/dL	Less than 150 mg/dl Normal 150 - 199 mg/dl Borderline High 200-499 mg/dl High 500 mg/dl or greater Very High
H D L Cholesterol (Direct Mearuse Homogenous Technique Modified Enzymatic Colorimetric Gen. 3)	: 46.2	mg/dL	Less than 40 mg/dl Low 60 mg/dl or above Excellent
L D L Cholesterol (DIRECT) (Homogenous Enzymatic colorimetric Assay)	: 106.9	mg/dL	Less than 80 mg/dl Excellent Less than 100 mg/dl Optimal 100 - 129 mg/dl Near or above optimal 130 - 159 mg/dl Borderline High 160 - 189 mg/dl High 190 mg/dl & above Very High
VLDL Cholesterol (Calculated)	: 11.74	mg/dL	15 - 30 mg%
Cholesterol/HDL Ratio (Calculated)	: 3.48		Normal upto 4.5



**Dr. Kazumi Gondalia  
M.D. (Path)  
Consultant Pathologist  
Reg. No. : G-21729**

Dr. Manisha Shah  
MD (Path & Bact)  
Consultant Pathologist  
Reg. No. : G-15496

Dr. Jitendra Nayak  
MD (Path)  
Consultant Pathologist  
Reg. No. : G-14786

Print Date/Time: 24/08/2022 1:13:06PM



Reg. No : CIMS/A/2022/380712	VisitNo : HC/240822/6 [HCV]
Patient Name : Mrs. HARSHABEN S MODI	Age(Y-M-D)/Sex : 39 Y 1 M 13 D. / Female
Referring Doctor : Dr. CIMS DOCTOR	Doctor :
Ward/Room :	Bed :


ORD/240822/478 Lab No : 2022127931 LSN :911498 ( SERUM ) Sample Quality : Normal  
 Collection : 24/08/2022 10:00:24AM Arrival: 24/08/2022 10:28:54 Validation Time 24/08/2022 12:17:21

LDL/HDL Ratio : 2.31 Less than 3.5  
 (Calculated)

**Remarks :**

\*\*\* END OF REPORT \*\*\*

FOR PATHOLOGY TESTS



**Dr. Kazumi Gondalia  
M.D. (Path)  
Consultant Pathologist  
Reg. No. : G-21729**

Dr. Manisha Shah  
MD (Path & Bact)  
Consultant Pathologist  
Reg. No. : G-15496

Dr. Jitendra Nayak  
MD (Path)  
Print By: **ankita.raiput**  
Consultant Pathologist  
Reg. No. : G-14786

Print Date/Time: 24/08/2022 1:13:06PM

Page 2 of 2



Reg. No : CIMS/A/2022/380712	VisitNo : HC/240822/6 [HCV]
Patient Name : Mrs. HARSHABEN S MODI	Age(Y-M-D)/Sex : 39 Y 1 M 13 D. / Female
Referring Doctor : Dr. CIMS DOCTOR	Doctor :
Ward/Room :	Bed :

ORD/240822/478 Lab No : 2022127955 LSN : 911498 ( Urine ) Sample Quality : Normal  
 Collection Time : 24/08/2022 10:51:33 Arrival : 24/08/2022 10:51:33 Validation Time : 24/08/2022 11:37:29AM

	Result	Unit	Reference Range
<b>Urine R &amp; M</b>			
<b>PHYSICAL EXAMINATION</b>			
Quantity	20 cc		
Colour	Pale Yellow		
Transperancy	Clear		
Reaction	6.5		
(QDS-10 Strip)			
Sp. Gravity	1.010		1.005 - 1.035
(QDS-10 Strip)			
<b>CHEMICAL EXAMINATION</b>			
U. Albumin	Nil		
(QDS-10 Strip/Manual)			
U. Glucose	Nil		
(QDS-10 Strip/Manual)			
U. Acetone	Absent		
(QDS-10 Strip/Manual)			
BS/BP	Absent		
(QDS-10 Strip/Manual)			
<b>MICROSCOPIC EXAMINATION</b>			
Pus Cell	Occasional	/H.P.F.	/H.P.F.
Red Blood Cell	Nil	/H.P.F.	/H.P.F.
Epithelial Cell	1-2	/H.P.F.	/H.P.F.
Cast	Not Seen		
Crystals	Not Seen		
Amorphous	Absent		
Monilia	Absent		
*** END OF REPORT ***			



**Dr. Shreya Patel**  
**MD(Path)**  
**Consultant Pathologist**

Dr. Manisha Shah  
 MD (Path & Bact)  
 Consultant Pathologist  
 Reg. No. : G-15496

Dr. Jitendra Nayak  
 MD (Path)  
 Consultant Pathologist  
 Reg. No. : G-14786

Print By : ankita.raiput



Name : Mrs. HARSHABEN S MODI

Reg No : CIMS/A/2022/380712

DoB /Sex: 11/07/1983 / Female

**ECHO Report**

Dt : 24/08/2022

**Patient Details**

**Patient ID** 316390  
**Name** Mrs. HARSHABEN S MODI  
**Age** 39 Years  
**Gender** Female  
**Blood Group**  
**Referral Doctor**

**ECHO Identification Detail**

**Doctor Incharge** Dr. TEJAS V PATEL  
**Clinical Status Of Patient**  
**ECHO Code** RP  
**Finding Description**

1. Normal cardiac chambers dimensions.
2. Normal LV systolic function, LVEF: 60%.
3. No RWMA.
4. Normal LV diastolic function.
6. All cardiac valves are structurally normal.
7. Trivial MR, Trivial TR, Trivial PR, No AR.
8. No PAH.
9. Normal RV systolic function.
10. No clot/vegetation/pericardial effusion.

**Dr. TEJAS V PATEL**

FOR ECHO / TMT REPORTS ONLY

47



Patient's Name : HARSHABEN MODI	Age, Sex : 39Y/F
Reg. No. (IP/OP): HC-380712	Date : 24/08/2022
Referred By Dr. : CIMS	

**Plain Skiagram of Chest PA standing view:**  
(Serial No-4117)

Both lung fields appear normal.

No evidence of pleural effusion or pneumothorax is seen on either side.

Mediastinal shadow appears normal.

Heart and aorta appear normal.

Domes of diaphragm appear normal.

Bones under view appears normal.

Kindly correlate clinically

*YS*

DR KIRTAN SHAH  
M.D. RADIODIAG.  
CONS. RADIOLOGIST

DR DEEPA SHAH  
M.D., D.M.R.E  
CONS. RADIOLOGIST

DR UMA MEHTA  
D.M.R.D. F.R.C.R  
CONS. RADIOLOGIST

DR NIMISH SHARMA  
D.M.R.D. (D.N.B.)  
CONS. RADIOLOGIST

DR RAVINA CHAUHAN  
M.D. RADIODIAG.  
CONS. RADIOLOGIST

DR YASH PATEL  
M.D., D.N.B.  
CONS. RADIOLOGIST

Note: This is only a radiological impression and not the final diagnosis. All diagnostic modalities have their own limitations. Therefore radiological modality report should be interpreted in correlation with clinical and pathological findings.

FOR OFFICE USE ONLY



Patient's Name : HARSHABEN MODI	Age, Sex : 39Y/F
Reg. No. (IP/OP): HC-380712	Date : 24/08/2022
Referred By Dr. : CIMS	

**USG OF ABDOMEN & PELVIS**

**LIVER:** Liver is normal in size and echotexture. No evidence of focal SOL or dilatation of IHBR seen. Porta hepatis appear normal.

**GALLBLADDER:** Gallbladder appeared normal. No calculus or mass lesion seen.

**PANCREAS:** Visualised pancreas appeared normal in size and echotexture. No focal lesion, mass or pancreatitis.

**SPLEEN:** Spleen appears normal in size and echotexture.

**PARAAORTIC REGION:** Aorta grossly appeared normal. No paraaortic lymphnodes seen.

**KIDNEYS:** Both kidneys appear normal in size, shape and in position. Cortex and collecting system of both kidneys appeared normal. No evidence of calculus or obstructive uropathy on either side. Right kidney: 104x38mm. Left kidney: 108x57mm.

**URINARY BLADDER:** Bladder appeared normal. No calculus or mass lesion is seen.

**UTERUS:** Uterus appears normal in size and measures 80x40x52mm. Uterus shows homogenous endometrial and myometrial echotexture. Endometrial thickness appears normal and measures 9mm. No fibroid or GS seen.


**OVARIES:** Both ovaries appear normal. No adnexal mass lesion seen on either side.

No evidence of free fluid or collection is seen in peritoneal spaces. Normal small bowel peristalsis noted.

**COMMENTS:** Appearance suggests

➤ No significant abnormality detected.

Kindly correlate clinically.

  
 DR KIRTAN SHAH    DR DEEPA SHAH    DR UMA MEHTA    DR NIMISH SHARMA    DR RAVINA CHAUHAN    DR YASH PATEL  
 M.D. RADIODIAG.    M.D., D.M.R.E    D.M.R.D. F.R.C.R    D.M.R.D. (D.N.B.)    M.D. RADIODIAG.    M.D., D.N.B.  
 CONS. RADIOLOGIST    CONS. RADIOLOGIST    CONS. RADIOLOGIST    CONS. RADIOLOGIST    CONS. RADIOLOGIST    CONS. RADIOLOGIST

Note: This is only a radiological impression and not the final diagnosis. All diagnostic modalities have their own limitations. Therefore radiological modality report should be interpreted in correlation with clinical and pathological findings.

FOR OFFICE USE ONLY



# ECG

CIMS Hospital

Name : Mrs. HARSHABENDS MODI

Sex : Male

Age : 39 Date : 8-24-2022



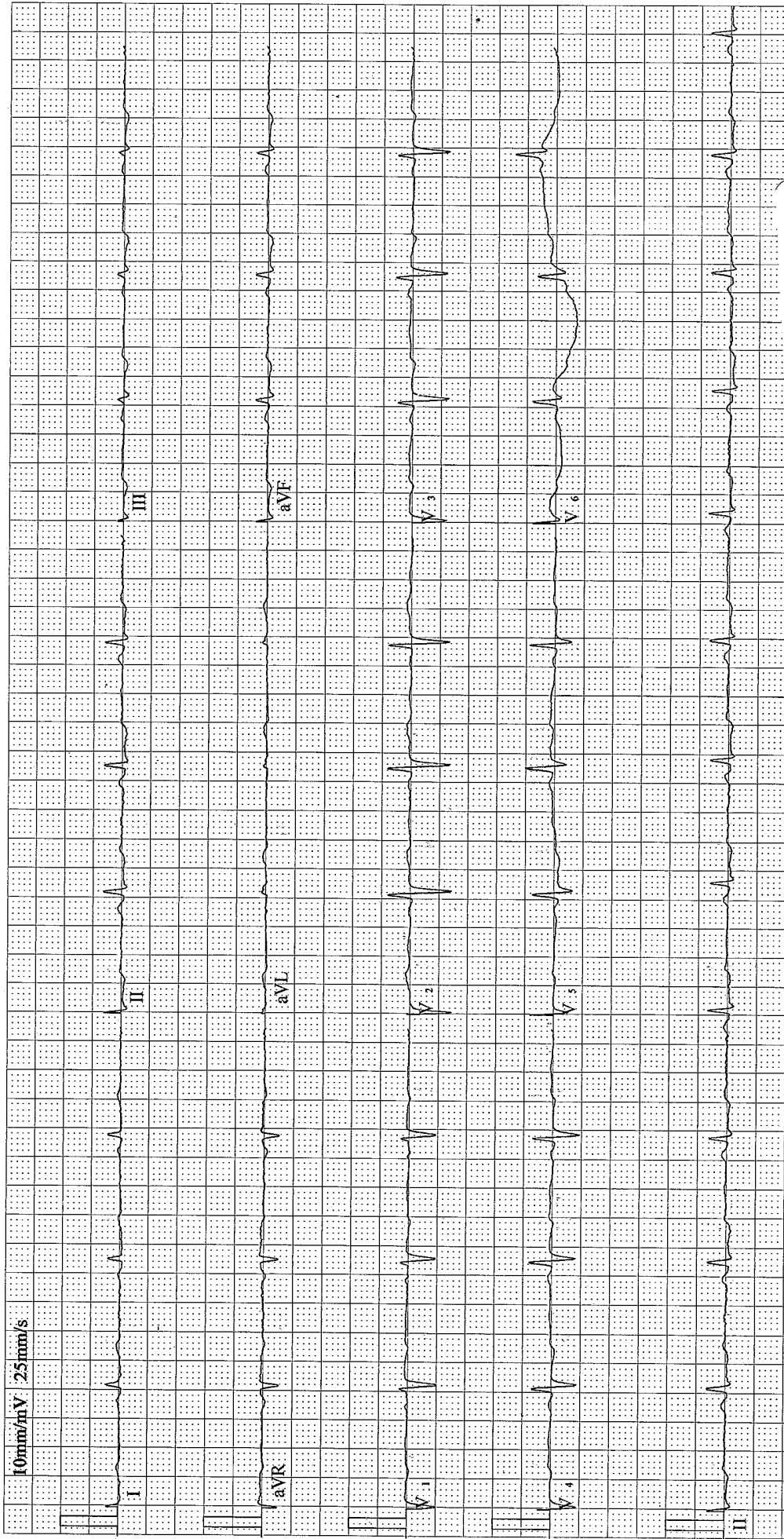

Name : Mrs. HARSHABEN S MODI  
Reg No : CIMS/A/2022/380712  
DoB / Sex : 11/07/1983 / Female

Frequency :	1000 Hz	PR Interval :	108 ms
Sample Time :	17 s	QT Interval :	358 ms
Heart Rate :	71 bpm	QTc Interval :	389 ms
P Duration :	85 ms	P Axis :	59.7°
QRS Duration :	90 ms	QRS Axis :	42.6°
T Duration :	258 ms	T Axis :	-33.1°

NSR/LOW  
T ↓ V3-V6