

DAKSH HOSPITAL

396 - 397, Gandhi Nagar, Scheme No. 8, ALWAR - 301001

Ref. No.

Date.....

MEDICAL EXAMINATION REPORT

Mediwheel (BOB)

Name: Mrs. Madhu Sharma

Age: 36 yrs Sex: Female

Date: 27/11/2023

General Physical Examination

Height : 161 cm
 Pulse : 86 /mt
 Respiration : 18 /mt

Weight : 66.2 kg
 BP : 100/70 mm/hg
 BMI : 25.5 kg/m²

Systemic Exam:-

NORMAL

Dental Check up :-

NORMAL

Eye check-up :-

NORMAL

Skin Check up:-

NORMAL

ENT Check up:-

NORMAL

Gvnae Check up:-

NORMAL

Impression:-

Mn 3-5 d # Mx
 20-25-26

m-h pressure
 LD - 5y

Plumman

Pap's smear done

Recommendation:-

NO



Dr. Mukesh Kumar Gupta

MD Gen. Medicine

Reg. No 5423/16262

डॉ० मुकेश गुप्ता

M.D.F.C.C.S.

फिजिशियन एवं मधुमेह रोग विशेषज्ञ

दक्ष हॉस्पिटल, अलवर

रजि० नं०-5423/16262

Results

Run Date 27/11/2023 09:30:02 AM

Operator DAKSH

Last Name

Sample ID 4

First Name MRS MADHU SHARMA

Department

Gender Female Age

Physician DR. MUKESH GUPTA M.D

Patient ID AUTO_PID17962

Type Woman

Date of birth

Sample comments

			Range
RBC	4.19	10 ⁶ /μL	3.80 - 5.50
HGB	11.9	g/dL	11.5 - 15.2
HCT	34.3	%	35.0 - 46.0
MCV	81.9	μm ³	77.0 - 97.0
MCH	28.5	pg	26.0 - 34.0
MCHC	34.8	g/dL	32.0 - 35.0
RDW-CV	14.6	%	11.0 - 17.0
RDW-SD	46.9	μm ³	37.0 - 49.0



			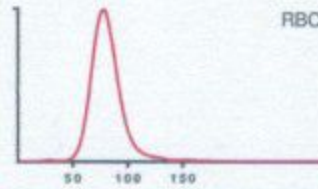 Range
PLT	219	10 ³ /μL	150 - 450
PCT	0.24	%	0.15 - 0.40
MPV	10.9	μm ³	8.0 - 11.0
PDW	18.6	μm ³	11.0 - 22.0
P-LCC	81	10 ³ /μL	44 - 140
P-LCR	37.1	%	18.0 - 50.0



			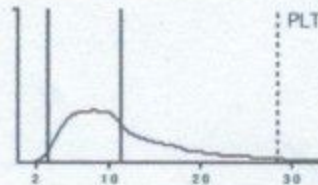 Range		Range
WBC	6.22	10 ³ /μL	3.50 - 10.00		
	#		Range	%	Range
NEU	3.51		1.60 - 7.00	56.7	40.0 - 75.0
LYM	2.26		1.00 - 3.00	36.4	20.0 - 45.0
MON	0.13		0.20 - 0.80	2.1	2.0 - 10.0
EOS	0.21		0.00 - 0.50	3.4	1.0 - 6.0
BAS	0.09		0.00 - 0.15	1.4	0.0 - 1.0
LIC	0.02		0.00 - 0.10	0.3	0.0 - 1.0



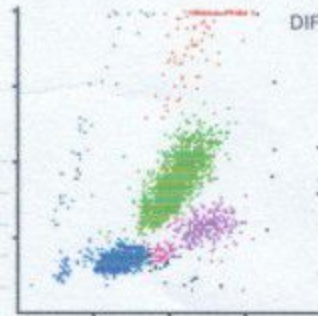

Dr. R.S. Gupta
Dr. R.S. GUPTA
 MD (Pathology) (MAHE)
 RMC No. 7924/19778

Date :-27/11/2023

Name :- MRS. MADHU SHARMA

Age & Sex :- - 36Yrs/ female

Refd. :- Dr Mukesh Gupta M.D.

	TEST NAME	RESULT	REFERENCE RANGE	
	ESR	12	00 -20 mm/hrs	
	Blood Group & Rh Factor	B * NEGATIVE		
	HbA1C	4.83	4 - 5.6%	
	Blood Sugar (F)	88.1	< 70 - 100 mg/dl	
	Blood Sugar (PP)	102.2	< 140 mg/dl	
	Urine Sugar (F)	NIL	-	
	Urine Sugar (PP)	NIL	-	
LIVER	S.Bilirubin Total	1.20	0.30 - 1.20 mg/dl	
	S.Bilirubin Direct	0.40	0.10 - 0.30 mg/dl	
	S.Bilirubin Indirect	0.80	0.30 - 0.90 mg/dl	
	S.G.O.T.	15	> 37 u/l	
	S.G.P.T.	21	> 40 u/l	
	S.Alk. Phosp.	191	80 - 306 u/l	
	G.G.T.	23	5 -40 u/l	
	Total Protein	6.9	6.5 - 8.5 gm/dl	
	Albumin	3.9	3.8 - 5.4 gm/dl	
	Globulin	3.0	2.3 - 3.5 gm/dl	
	A/G Ratio	1.2	-	
AST/ALT Ratio	0.7	-		
KIDNEY	Blood Urea	28.1	15 -45 mg/dl	
	S.Creatinine	0.92	0.60 - 1.30 mg/dl	
	BUN	18.1	6 -24 mg/dl	
	S.Uric Acid	4.9	M 3.1 - 7.0, F 2.5 - 5.6 mg/dl	
	BUN/Creatinine Ratio	19.1	-	
LIPID PROFILE	Total Cholesterol	140.1	Up to 200 mg/dl	
	S.HDL	43.1	30 - 70 mg/dl	
	S.LDL	73.1	Up to 170 mg/dl	
	S.VLDL	24.1	5.0 - 40 mg/dl	
	S. Triglycerides	120.1	Up to 170 mg/dl	
	LDL/HDL Ratio	1.6	-	
	Total Cholesterol/ HDL Ratio	3.3	-	
THYROID	T3	117.1	40 - 181 ng/dL	
	T4	7.0	4.6 - 10.5 µg/dL	
	TSH	1.2	0.30 - 5.0 mIU/L	
URINE EXAMINATION		<i>Microscopic Examination :</i>		
General/Chemical Examination:	Colour	Pale Yellow	RBC	4 -5
	Reaction	Acidic	WBC	1 -2
	Specific Gravity	QNS	Epithelial Cells	0- 1
	Appearance	s.turbid	Cast	Absent
	Albumin	Nil	Crystal	Absent
	Sugar	Nil	Spermatozoa	Absent
			Amorphous Sediments	Absent
			Other	Absent
X-RAY CHEST		NORMAL STUDY		
STOOL EXAMINATION		<i>Microscopic Examination :</i>		
General/Chemical Examination:	Colour	Pale Yellow	RBC	nil
	Consistency	semi solid	WBC	0 -1
		Acidic	Ova & Parasites	nil
	Reducing Substances	nil		

TECHNOLOGIST

All investigations have their own limitations regarding the sensitivity & specificity of individual assay procedures, isolated laboratory investigations never confirm the final diagnosis of the disease. They only help in arriving at a diagnosis in conjunction with clinical presentation and other related investigations. Report is not valid for medico-legal purpose subject to ALWAR jurisdiction only.

Date :- 27/11/2023

Name :- Mrs. Madhu Sharma

Refd. :- Dr Mukesh Gupta MD


Age & Sex :- 36Yrs/ Female

CYTO-PATHOLOGY

PAP SMEAR

1. Specimen type	Received two conventional smears.
2. Specimen adequacy	Smears are satisfactory for evaluation.
3. Microscopic finding	Smears are moderately cellular comprises of predominantly intermediate with mature superficial squamous epithelial cells arranged in clusters & scattered singly.
4. Inflammation	Not seen
5. Bacilli	Not seen
6. Endocervical cells	Not seen
7. Koilocytic changes	Not seen
8. Trichomonas	Not seen
9. Dysplasia	Nil
10. Neoplasia	Nil
11. Endometrial cells	Nil

Impression:- Negative for intraepithelial lesion or malignancy


Dr. R.S. GUPTA
MD (Pathology) (MAHE)
RMC No. 7924/19778
Doctor


TECHNOLOGIST

All investigation have their own limitations regarding the sensitivity & specificity of individual assay procedures, isolated laboratory investigations never confirm the final diagnosis of the disease. They only help in arriving at a diagnosis in conjunction with clinical presentation and other related investigations. Report is not valid for medico-legal purpose subject to ALWAR jurisdiction only.



दक्ष हॉस्पिटल

396, गाँधी नगर स्कीम नं.8, अलवर (राज०) ☎ 0144-2703340

Sonography / 2D Echo Cardiography / Doppler Report

2D/ ECHO REPORT

Name: - Mrs Madhu Sharma

Age: - 36 Yrs

Date: - 27-Nov-23

Reg. No.: - Alw/2009/04
BOB health checkup

PROCEDURES: M-MODE/2D/DOPPLER/COLOR/CONTRAST B.A.S. M²

MEASUREMENT:		DOPPLER:	
		NORMAL	NORMAL (cm/sec.)
AOD	20	(20- 37mm)	MV 1.3 (0.8- 1.3)
LA	23	(19- 40mm)	AV 2.0 (1.2- 1.8)
AVO	15	(12- 25mm)	TV 0.6 (0.3- 0.8)
RVDd.	14.9	(03- 09mm)	PV 0.8 (0.7- 1.1)
LVDd	45	(37- 56mm)	MITRAL VALVE-
LVDs	29.7	(22- 40mm)	AML Normal
IVS d	9	(06- 12mm)	PML Normal
IVS s	11		
PWd	3.9	(05- 10mm)	AORTIC VALVE Normal
LV FUNCTION		TV & PV are normal.	
M- E- S Separation		<0.9cm	
Minor		24.42%	
LV Ejection Fraction	63%	65 +/- 12%	

LV WALL MOTION: NO RWMA
ALL CARDIAC CHAMBERS ARE NORMAL
ALL VALVES ARE NORMAL
NO CLOT, VEGETATION, PERICARDIAL EFFUSION

FINAL DIAGNOSIS: NORMAL STUDY

Adv: - Follow up/ review at higher center for confirmation

Note:- Please Correlate clinically. Due to technical limitations as well as inaccuracies inherent in the laboratory and statistical analysis of biological process. Diagnostic accuracy of ECHO is up to 95% only.
Report is not valid for medico-legal purpose.


DR. MUKESH GUPTA
PHYSICIAN & Sonologist
RM 5423/16262



"भ्रूण लिंग परीक्षण की शिकायत
104 टोल फ्री सेवा पर भी की
जा सकती है"

भ्रूण लिंग परीक्षण की शिकायत 104 टोल फ्री सेवा पर भी की जा सकती है।



दक्ष हॉस्पिटल

396, गाँधी नगर स्कीम नं.8, अलवर (राज०) ☎ 0144-2703340

Sonography / 2D Echo Cardiography / Doppler Report

NAME :- MRS MADHU SHARMA/F/36 YRS

27-Nov-23

BOB HEALTH CHECKUP

U.S.G. OF ABDOMEN & PELVIS

LIVER

Liver is 14.0 cm at MCL with normal echo-texture. Intra hepatic biliary radicals are not dilated. No evidence of focal or diffuse lesion. Portal vein normal.

GALL BLADDER

Operated. CBD normal.

PANCREAS

Pancreas is normal in size, shape & echo-texture. No evidence of focal or diffuse lesion. MPD not dilated.

SPLEEN

8 cm in size with normal shape & echo- texture. Spleen vein is normal. No evidence of focal or diffuse lesion.

KIDNEY

Right kidney measures 10.6x3.7 cm. CMD maintained.
Left kidney measures 11.3x4.5 cm. CMD maintained

URINARY BLADDER

UB is well distended, lumen appear clear. Wall thickness normal.

UTERUS:

Uterus is normal in size (8.3x3.5x4.5cm) with homogenous echo-texture. Endometrial 8 mm in thickness & echo genicity

OVARIES:

Both ovaries are normal.

Advice- follow up/ hormonal study review at higher center for confirmation

Please correlate clinically. USG accuracy is 95 % due to technical limitations as well as inaccuracies inherent in the laboratory and statistical analysis biological process.
This report is not valid for medico-legal cases

DR. MUKESH GUPTA
SONOLOGIST

Dr. Mukesh Kumar Gupta
Physician & Sonologist
RM 5423/16262



"भ्रूण लिंग परीक्षण की शिकायत
104 टोल फ्री सेवा पर भी की
जा सकती है"

भ्रूण लिंग परीक्षण की शिकायत 104 टोल फ्री सेवा पर भी की जा सकती है।

ID: 130

27-11-2023 12:10:00
 HR : 65 bpm
 P : 104 ms
 PR : 154 ms
 QRS : 72 ms
 QT/QTcBz : 402/418 ms
 PQRST : 8/42/42 °
 RV5/SVI : 1.298/0.302 mV

Diagnosis Information:

Sinus rhythm
Normal ECG

Female Years
Req. No. :

Report Confirmed by:



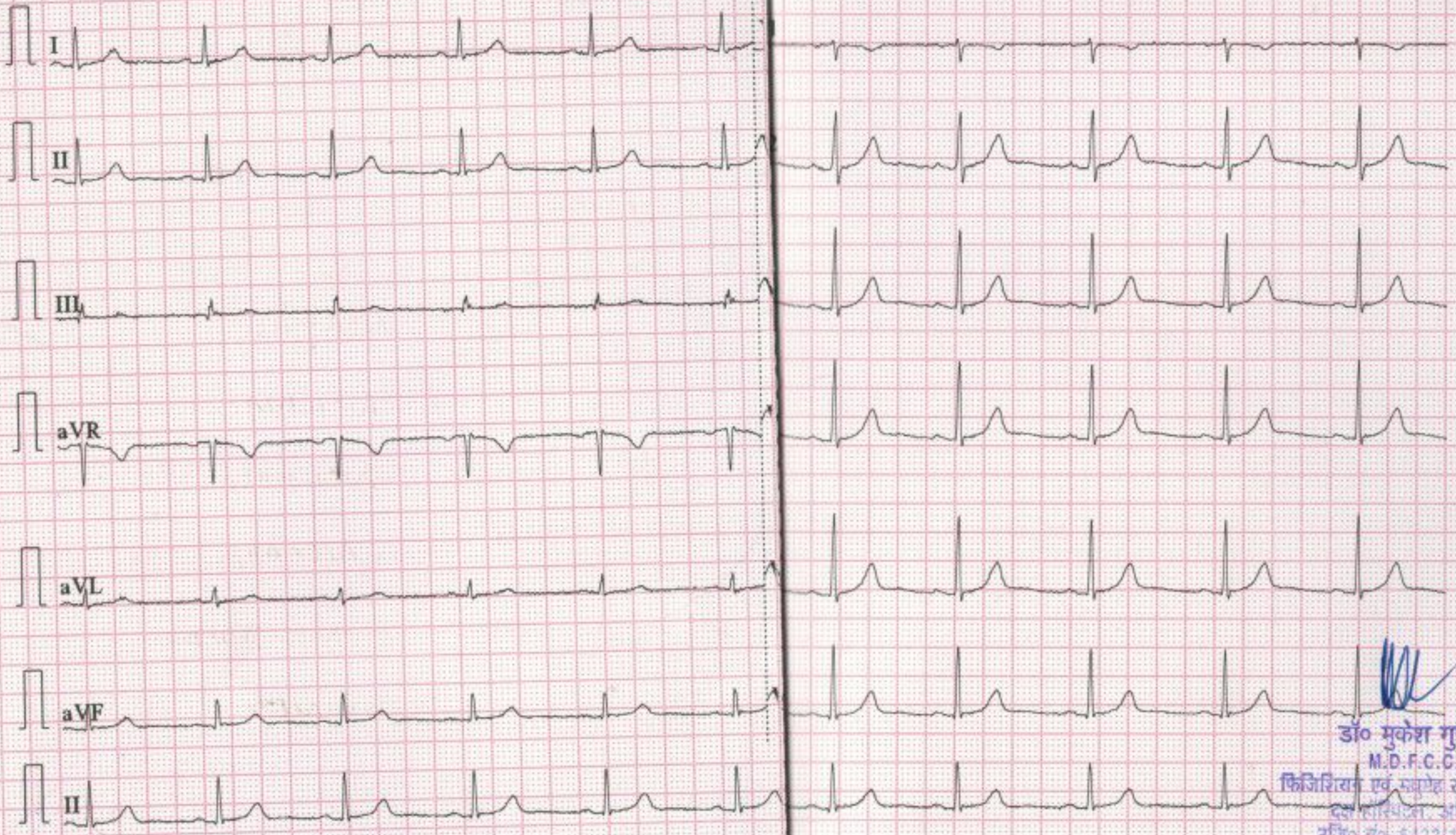

(Signature)
 डॉ० मुकेश गुप्ता
 M.D.F.C.C.S.
 फिजिशियन एवं एम्बुलेंस रोग विशेषज्ञ
 दक्ष हॉस्पिटल, अलवर
 रजि. नं०-5423/16/2013

R

