

PHYSICIAN CONSULTATION

DATE:- 11-03-23
NAME:- Aslak Lawrence
DOB: AGE:- 36 SEX:- m
HEIGHT:- 178
WEIGHT:- 58
BMI:- - 28
BP READING:- 130/90 mmHg
Heart Rate:- 89/min
Eye Exam :- ⊕
Ear Exam :- ⊕


KICU - nil,

(15) clear

Soft

CVS
clear




Dr. Bhargav Patel
M.D. Physician
Reg. No. G-52845

ASHOK KUMAR

11-03-23



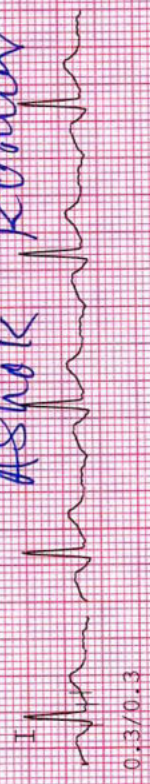

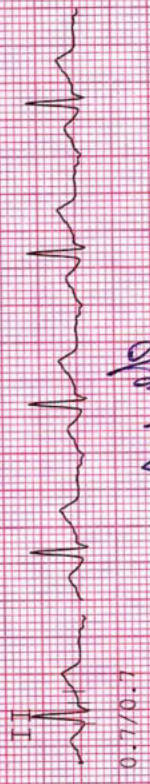

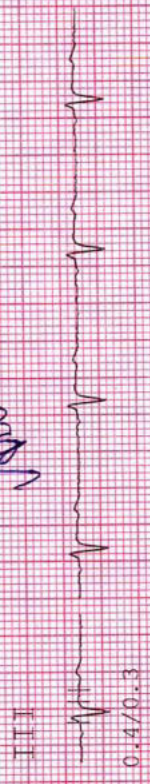

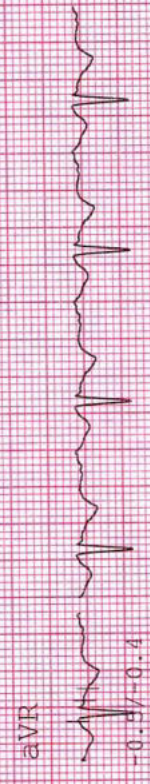

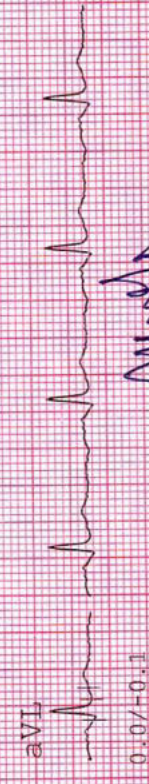

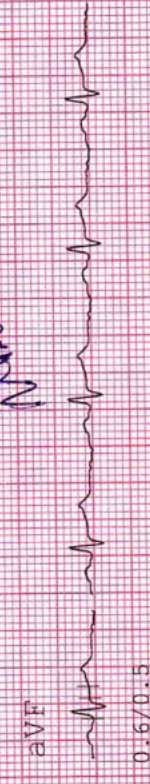

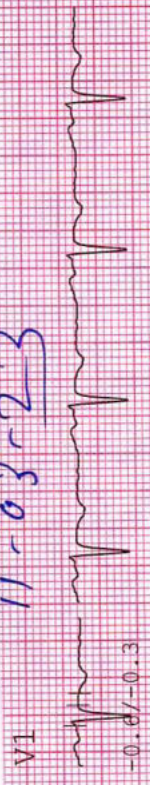

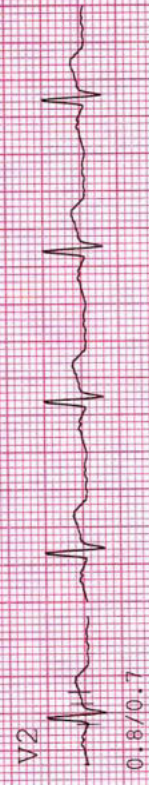

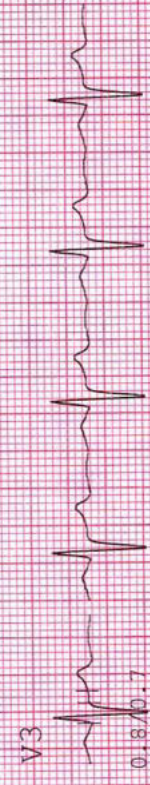

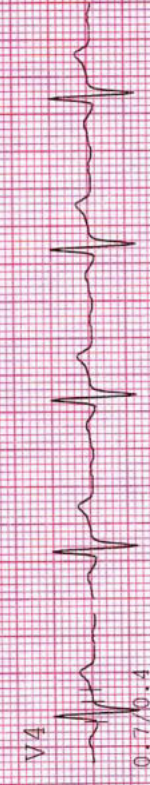

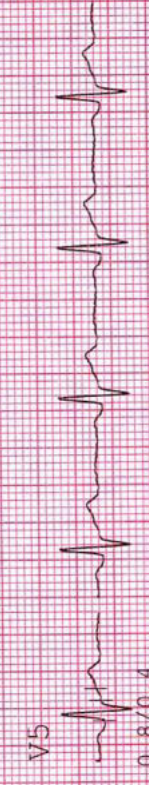

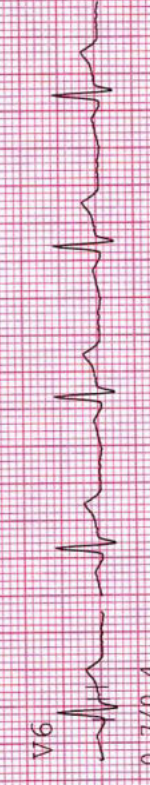

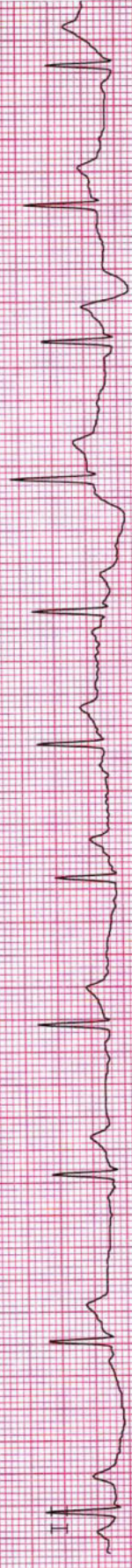

Normal

Normal

Dr. Bhargav Patel
M.D. Physician
Reg. No. G-52845

WSD

Patient's name : ASHOK KUMAR Age/Sex : 36 Years/Male
Referred by : C/o. CITY PLUS HOSPITAL Reg. Dt : 11/03/2023
Pat ID. : 832

INVESTIGATION: USG ABDOMEN AND PELVIS

LIVER: Normal in size & shows **bright** echotexture. No evidence of dilated IHBR. No evidence of focal or diffuse lesion. CBD & Portal vein appears normal.

GALL BLADDER: Normal, No evidence of Gall Bladder calculi.

PANCREAS: Appears normal in size & echotexture, No evidence of peripancreatic fluid collection.

SPLEEN: Normal in size & shows normal echogenicity.

KIDNEYS: Normal in size & shows normal echotexture. No evidence of calculi on either side. No evidence of mass lesion on either side. No evidence of hydronephrosis or hydroureter on either side.

URINARY BLADDER: Appears normal and shows normal distension. No evidence of calculus or mass lesion. Wall thickness appears normal.

PROSTATE: Normal in size & echotexture.

USG WITH HIGH FREQUENCY SOFT TISSUE PROBE

Bowel loops appears normal in caliber. No evidence of focal or diffuse wall thickening. No evidence of Ascites. No evidence of lymphadenopathy.

OPINION:

Mild changes of fatty liver.

DR. HARSHI AKALARIA
Consultant Radiologist

DR. DIVYESH PATEL
Consultant Radiologist

DR. PRIYANK KAMDAR DR. DEVARSH PATEL
Consultant Radiologist Consultant Radiologist

DR. CHIRAG SHAH
Consultant Radiologist

DR. SAMBHAV SHAH
Consultant Radiologist

DR. PALAK PATEL
Consultant Radiologist

DR. JAY VIKARM SHAH
Consultant Radiologist

Pts Name	ASHOK KUMAR
Date	11/03/2023
Age	36Yr/MALE
Ref By	MEDIWHEEL

X-Ray Chest pa view

Lungs appear normal.

Heart size and mediastinal shadow appears normal.

Both CP angles appear normal.

Domes of diaphragm and bony thorax appears normal.

Dr. Harshika Kalaria

Radiologist



Computerised Stress Test Report

NAME: ASHOK KUMAR ID: 601 Summary report PROTOCOL: Bruce REF. BY: MEDIWHEEL
AGE/GENDER: 36 yrs/MALE HEIGHT: 178 cm, WEIGHT: 88 Kg. DATE/TIME: 11-03-2023 10:40 SMOKER: Non Smoker

Test Results

Protocol : Bruce
Target HR : 184(156)bpm
Maximum HR : 169(92 %) bpm
Max Work load : 8.3
Exer. Time : 7:18min
Recov. Time : 6:12min
BMI : 28
Max RPP(1000) : 27.04
Max BP : 160/94 mmHg

Reason for termination :
Target heart rate achieved

Indication :
To assess the exercise tolerance capacity

HR Response to Exercise :
Normal appropriate response

BP Response to Exercise :
Resting normal BP - normal response

Overall Impression :
Normal stress test

Comment :
TEST NEGATIVE FOR EXERCISE INDUCIBLE ISCHEMIA

Resting ECG :
Normal

Chest Pain :
None

ST Changes :
None

Arrhythmias :
None

History : None

Medication :
None

Approved

Dr. Bipin Kumar Patel
M.D. Physician
Reg. No. G-552845

Computerised Stress Test Report

NAME: ASHOK KUMAR
AGE/GENDER: 36 yrs/MALE

ID: 601
HEIGHT: 178 cm, WEIGHT: 88 Kg.

Summary report
PROTOCOL: Bruce
DATE/TIME: 11-03-2023 10:40

REF. BY: MEDDIVEHLL
SMOKER: Non Smoker

Stage	Time Min:Sec	HR bpm	BP mmHg	Speed (mph) / G rate (%)	Load METS	RPP 1000	II	V2	V5
Supine	00:12	74	124/80	0.00/0.0	1.0	9.176	0.7/0.7	0.8/0.7	0.8/0.4
Standing	00:12	76	124/80	0.00/0.0	1.0	9.424	2.5/0.8	0.8/0.5	1.6/0.8
Hyperly	00:18	75	124/80	0.00/0.0	1.0	9.3	1.3/0.5	0.7/0.3	1.4/0.7
Exer : 1/7	03:00	117	132/84	1.70/10.0	4.5	15.444	1.6/1.2	0.7/0.4	1.2/0.9
Exer : 2/7	03:00	148	146/90	2.50/12.0	7.0	21.608	-0.1/0.4	0.2/0.0	0.6/0.9
Exer : 3/7	01:18	166	160/94	3.40/14.0	8.3	26.56	-0.4/0.4	-0.1/0.0	-0.5/0.8
Peak	07:18	169	160/94	3.40/14.0	8.3	27.04	-0.7/0.3	-0.3/0.1	-1.0/1.1
Recovery	01:00	146	154/90	0.00/0.0	1.0	22.484	1.3/2.0	0.1/0.1	1.5/2.0
Recovery	02:00	128	142/88	0.00/0.0	1.0	18.176	0.7/1.3	0.1/0.1	0.7/1.2
Recovery	03:00	114	140/88	0.00/0.0	1.0	15.96	1.5/0.7	-0.2/0.0	0.2/0.5
Recovery	04:00	106	130/84	0.00/0.0	1.0	13.78	0.5/0.5	0.0/0.0	0.5/0.4
Recovery	05:00	109	128/82	0.00/0.0	1.0	13.952	0.4/0.3	0.1/0.1	0.4/0.3
Recovery	06:00	98	128/82	0.00/0.0	1.0	12.544	0.7/0.4	0.1/0.0	0.6/0.4
Recovery	06:12	94	128/82	0.00/0.0	1.0	12.032	0.6/0.3	0.1/0.0	0.6/0.1

Approved

NAME : ASHOK KUMAR
AGE/GENDER : 36 YRS/MALE
DATE/TIME : 11-03-2023 10:40

ID : 601
BP : 124/80mmHg
HR : 75bpm

PROTOCOL : Bruce
STAGE : Supine
STAGE TIME : 00:12

Linked Median Report
SPEED/GRADE : 0.00/0.0
POST J at 80 msec

GAIN : 1X
STL in mm
STS in mm/sec



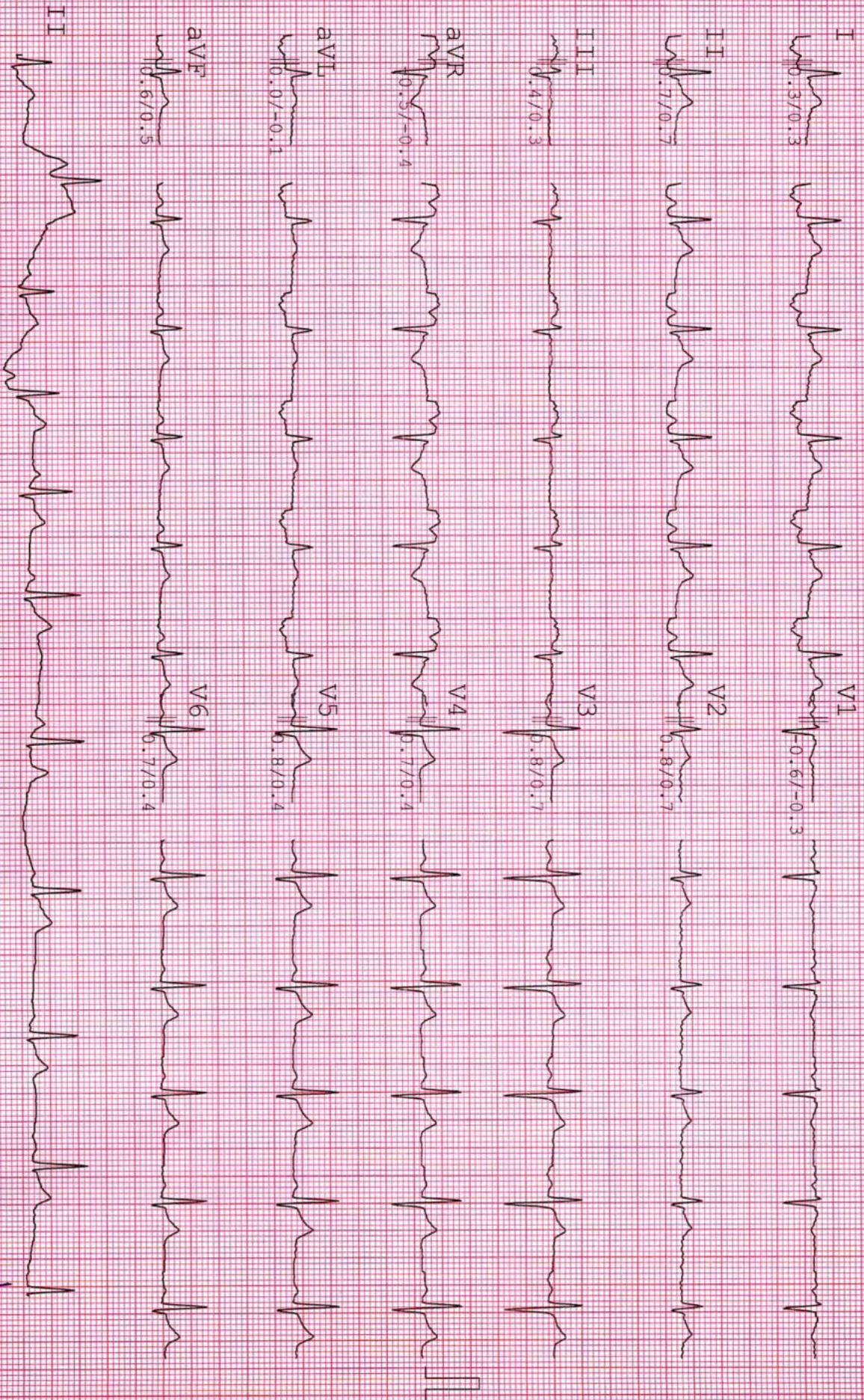

ASHOK

NAME : ASHOK KUMAR
AGE/GENDER : 36 YRS/MALE
DATE/TIME : 11-03-2023 10:40

ID : 601
BP : 124/80mmHg
HR : 73bpm

PROTOCOL : Bruce
STAGE : Standing
STAGE TIME : 00:12

Linked Median Report
SPEED/GRADE : 0.00/0.0
POST J at 80 msec

GAIN : 1X
STL in mm
ST5 in mm/sec



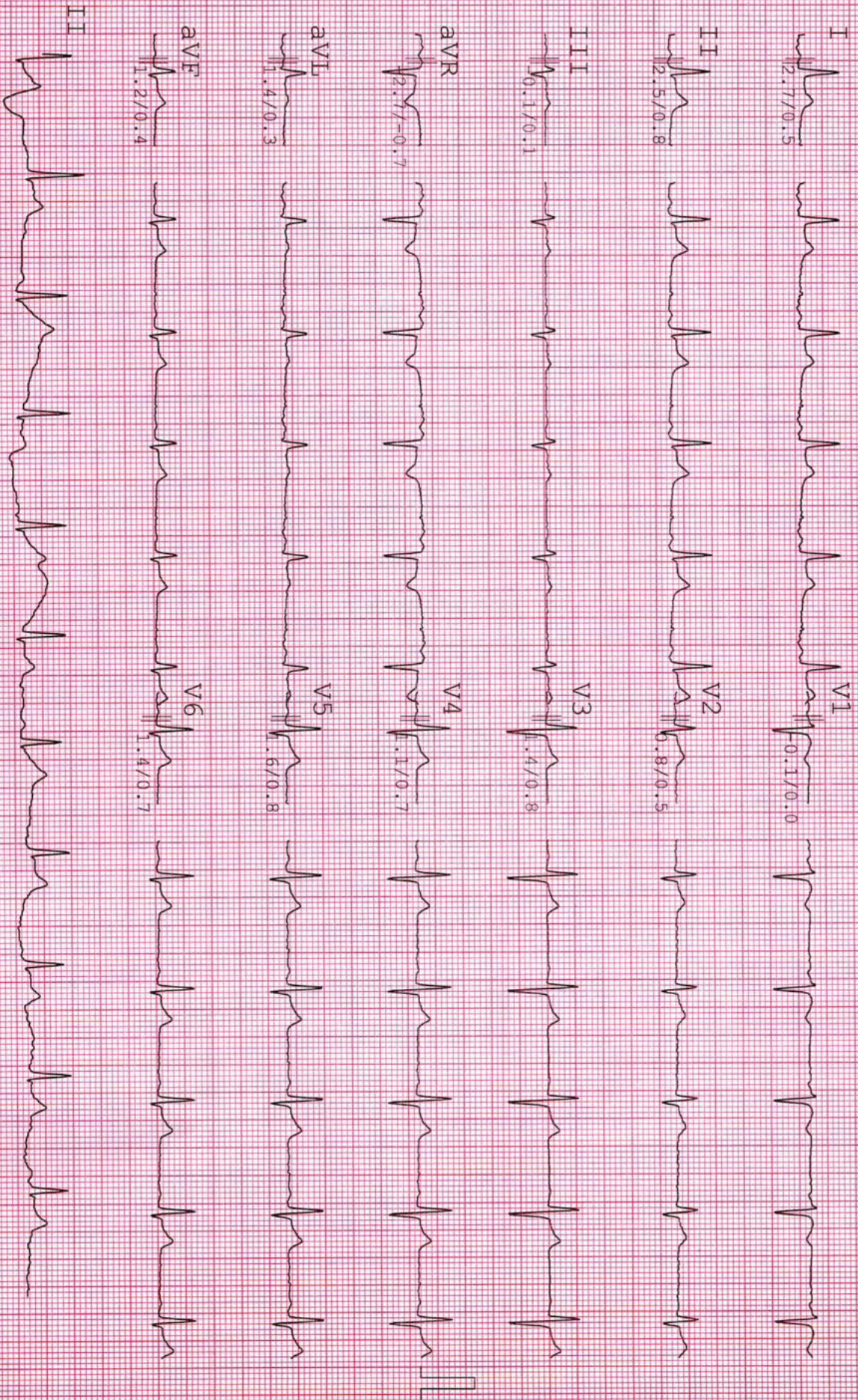

NAME : ASHOK KUMAR
AGE/GENDER : 36 YRS/MALE
DATE/TIME : 11-03-2023 10:40

ID : 601
BP : 124/80mmHg
HR : 73bpm

PROTOCOL : Bruce
STAGE : Hypertv
STAGE TIME : 00:18

Linked Median Report
SPEED/GRADE : 0.00/0.0
POST J at 80 msec

GAIN : 1X
STL, in mm
SFS in mm/sec



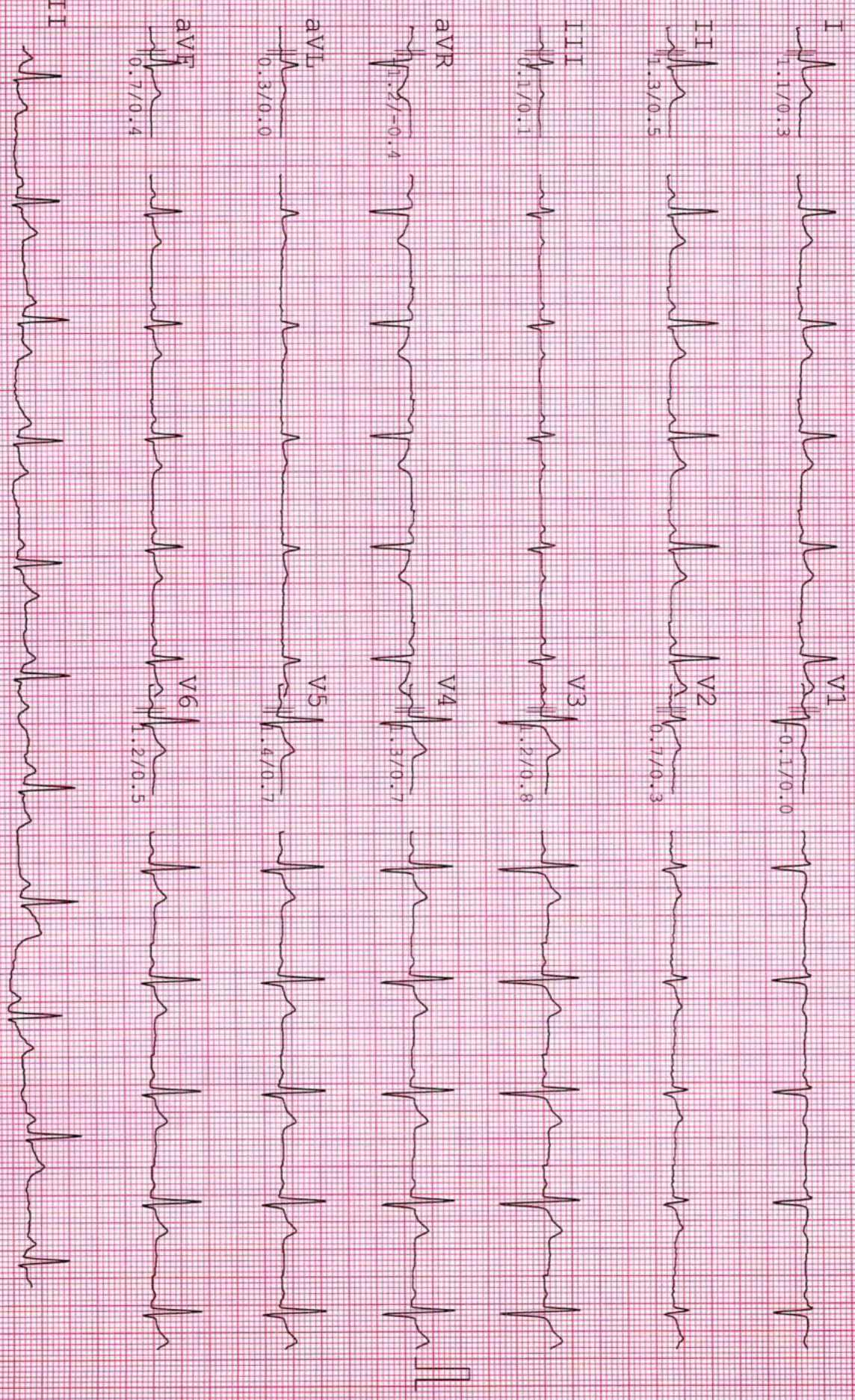

NAME : ASHOK KUMAR
AGE/GENDER : 36 yrs/Male
DATE/TIME : 11-03-2023 10:40

ID: 601
BP: 132/84mmHg
HR: 115bpm

PROTOCOL : Bruce
STAGE : Exer : 1/7
STAGE TIME : 03:00

Linked Median Report
SPEED/GRADE : 1.70/10.0
POST J at 80 msec

GAIN: 1X
STL in mm
ST5 in mm/sec



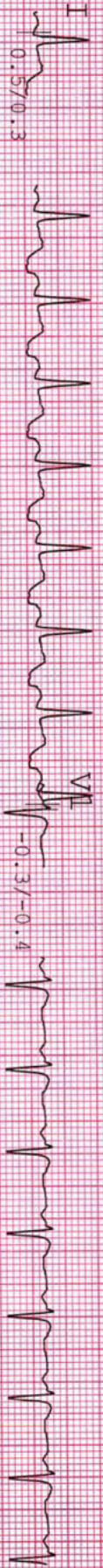

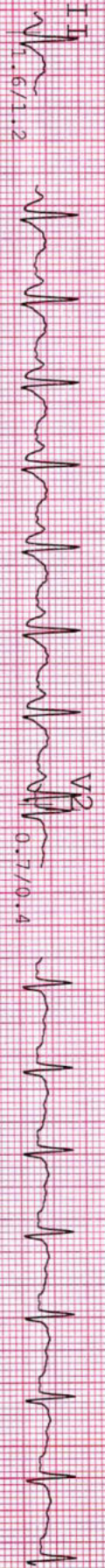

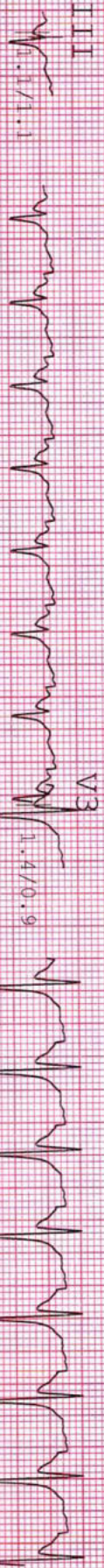

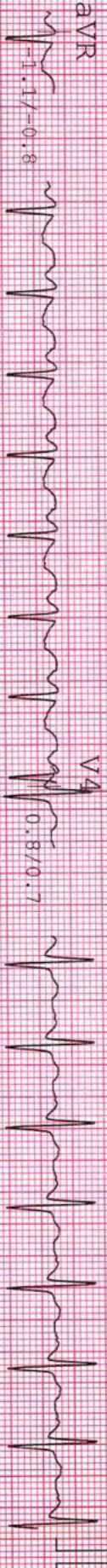

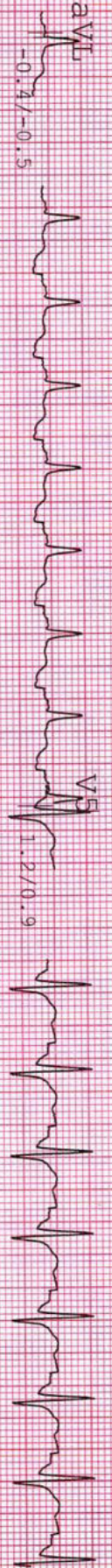

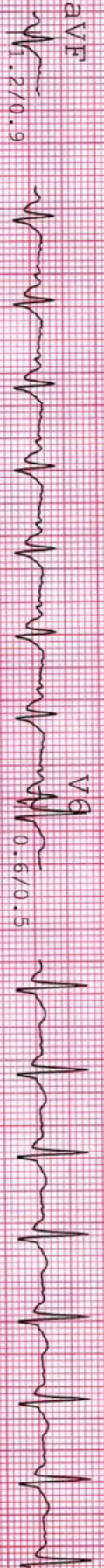

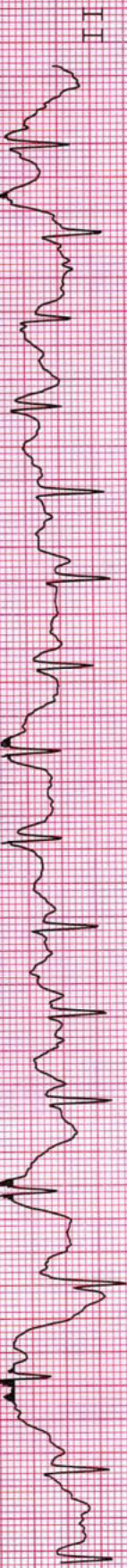

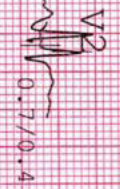

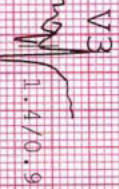

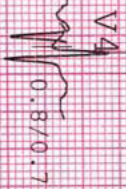

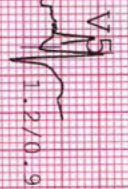

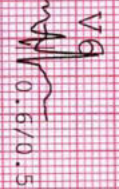

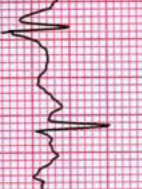

NAME : ASHOK KUMAR
AGE/GENDER : 36 yrs/MALE
DATE/TIME : 11-03-2023 10:40

ID : 601
BP : 146/90mmHg
HR : 149bpm

PROTOCOL : Bruce
STAGE : Exer : 2/7
STAGE TIME : 03:00

Linked Median Report
SPEED/GRADE : 2.50/12.0
POST J at 80 msec

GAIN : 1X
STL in mm
STL in mm/sec



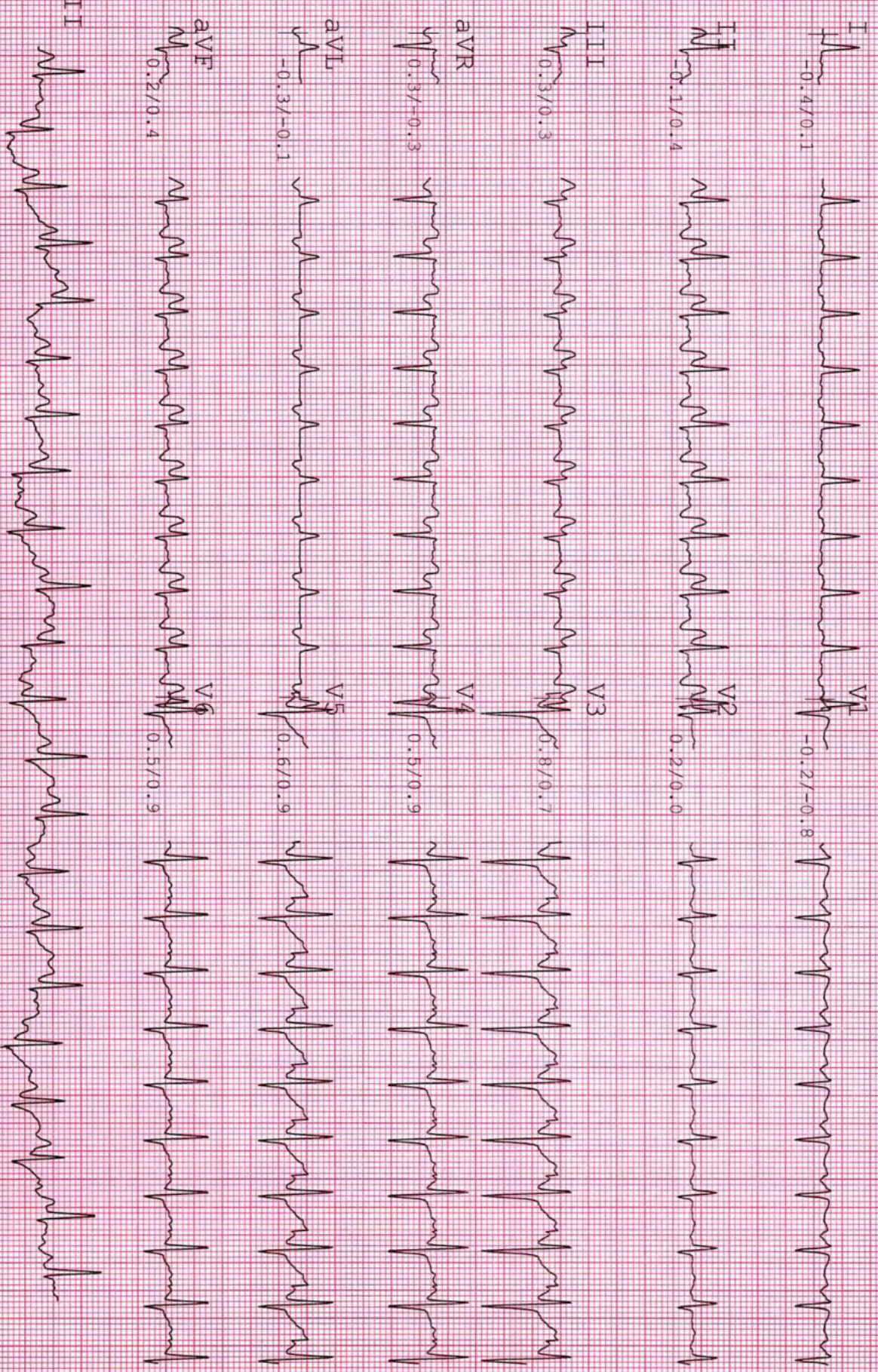

NAME : ASHOK KUMAR
AGE/GENDER : 36 YRS/MALE
DATE/TIME : 11-03-2023 10:40

ID : 601
BP : 160/94mmHg
HR : 169bpm

PROTOCOL : Bruce
STAGE : Exer : 3/7
STAGE TIME : 01:18

Linked Median Report
SPEED/GRADE : 3.40/14.0
POST J at 80 msec

GAIN : 1X
STL in mm
STS in mm/sec



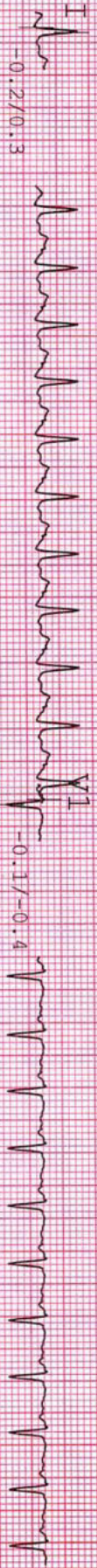

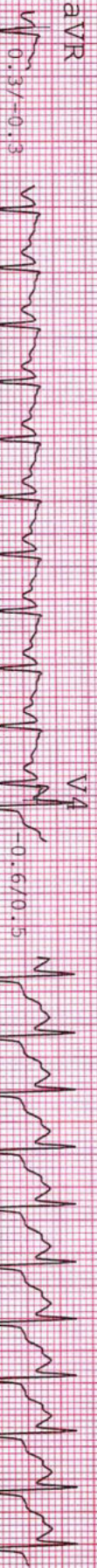

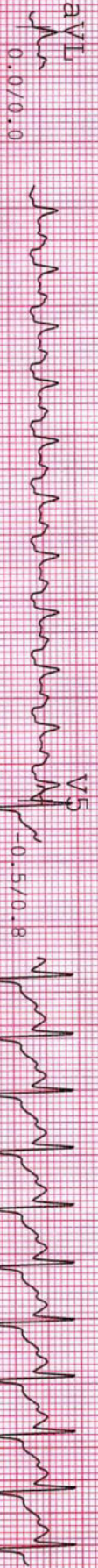

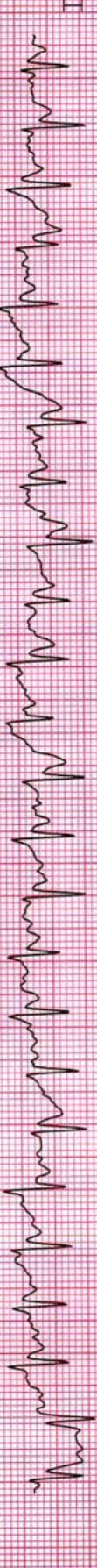

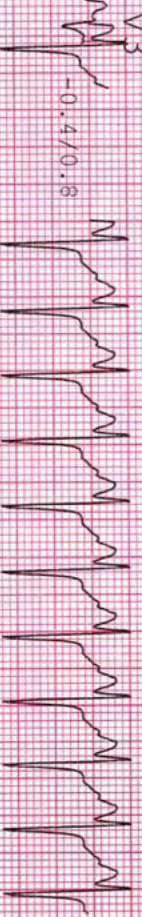

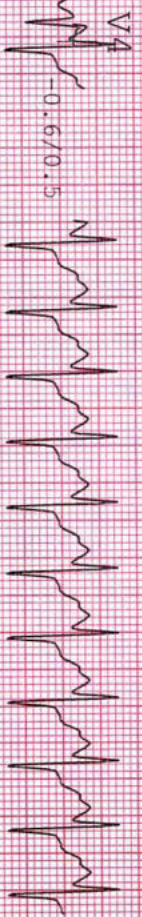

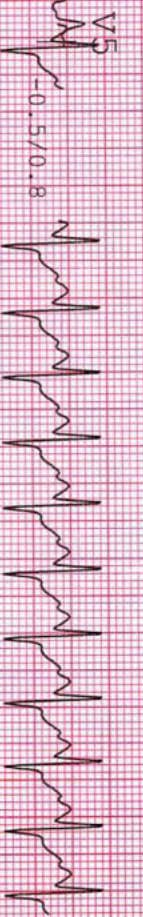

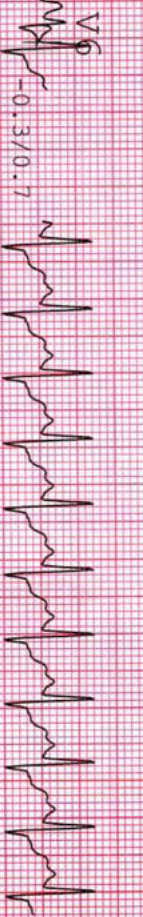

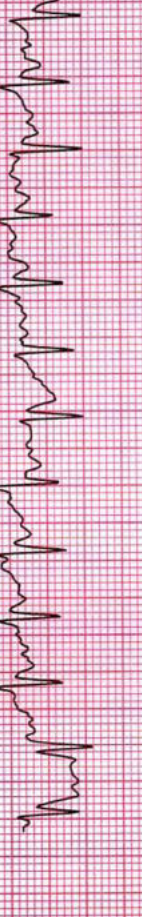

PATIENT NAME : ASHOK KUMAR
AGE/GENDER : 36 YRS/MALE
DATE/TIME : 11-03-2023 10:40

ID : 601
BP : 160/94mmHg
HR : 172bpm

PROTOCOL : Bruce
STAGE : Peak
STAGE TIME : 00:06

Linked Median Report
SPEED/GRADE : 3.40/14.0
POST J at 80 msec

GAIN : 1X
STL in mm
STs in mm/sec



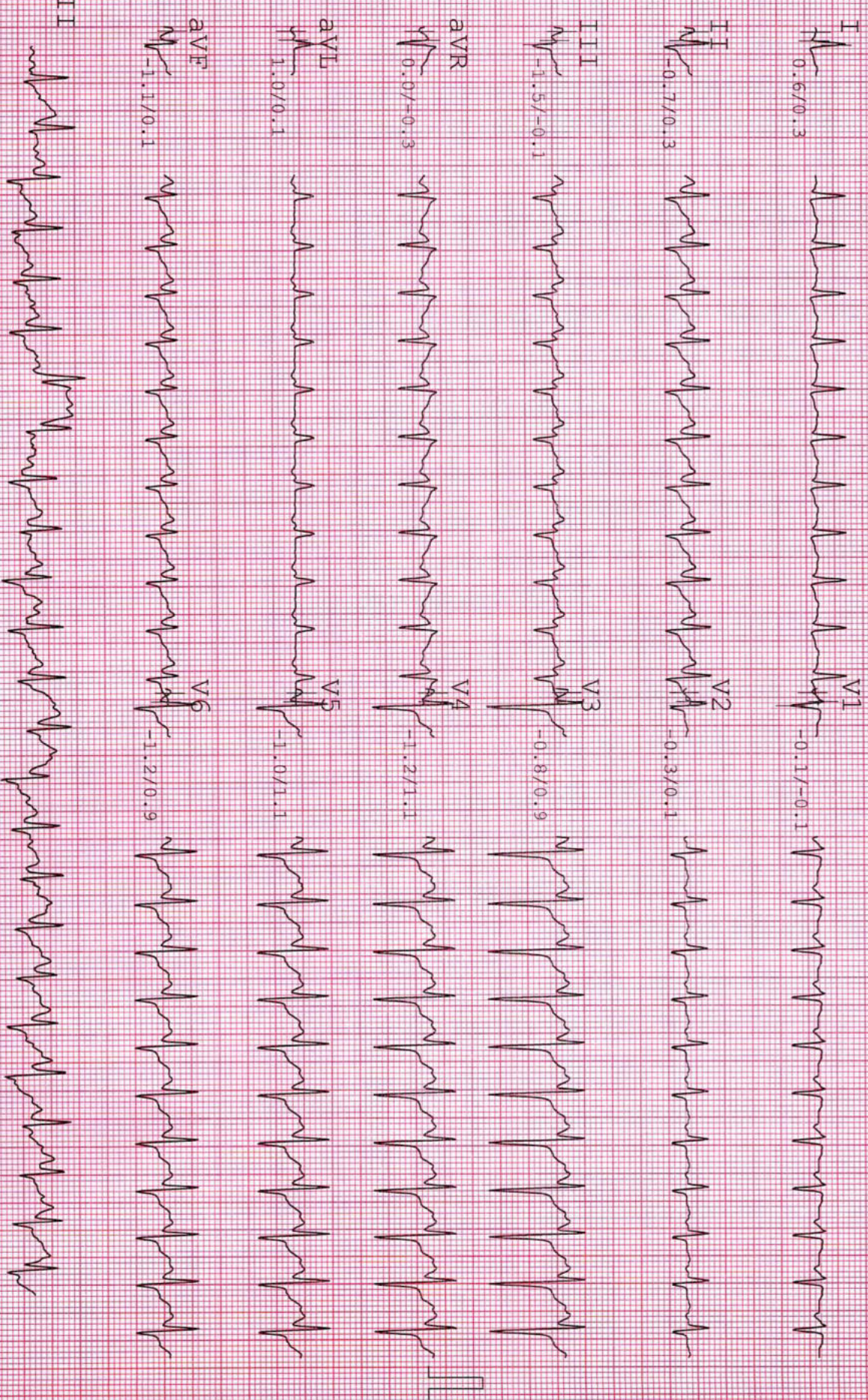

NAME : ASHOK KUMAR
AGE/GENDER : 36 YRS/MALE
DATE/TIME : 11-03-2023 10:40

ID : 601
BP : 140/88mmHg
HR : 112bpm

PROTOCOL : Bruce
STAGE : Recovery
STAGE TIME : 03:00

Linked Median Report
SPEED/GRADE : 0.00/0.0
POST J at 80 msec

GAIN : 1X
STL in mm
STS in mm/sec



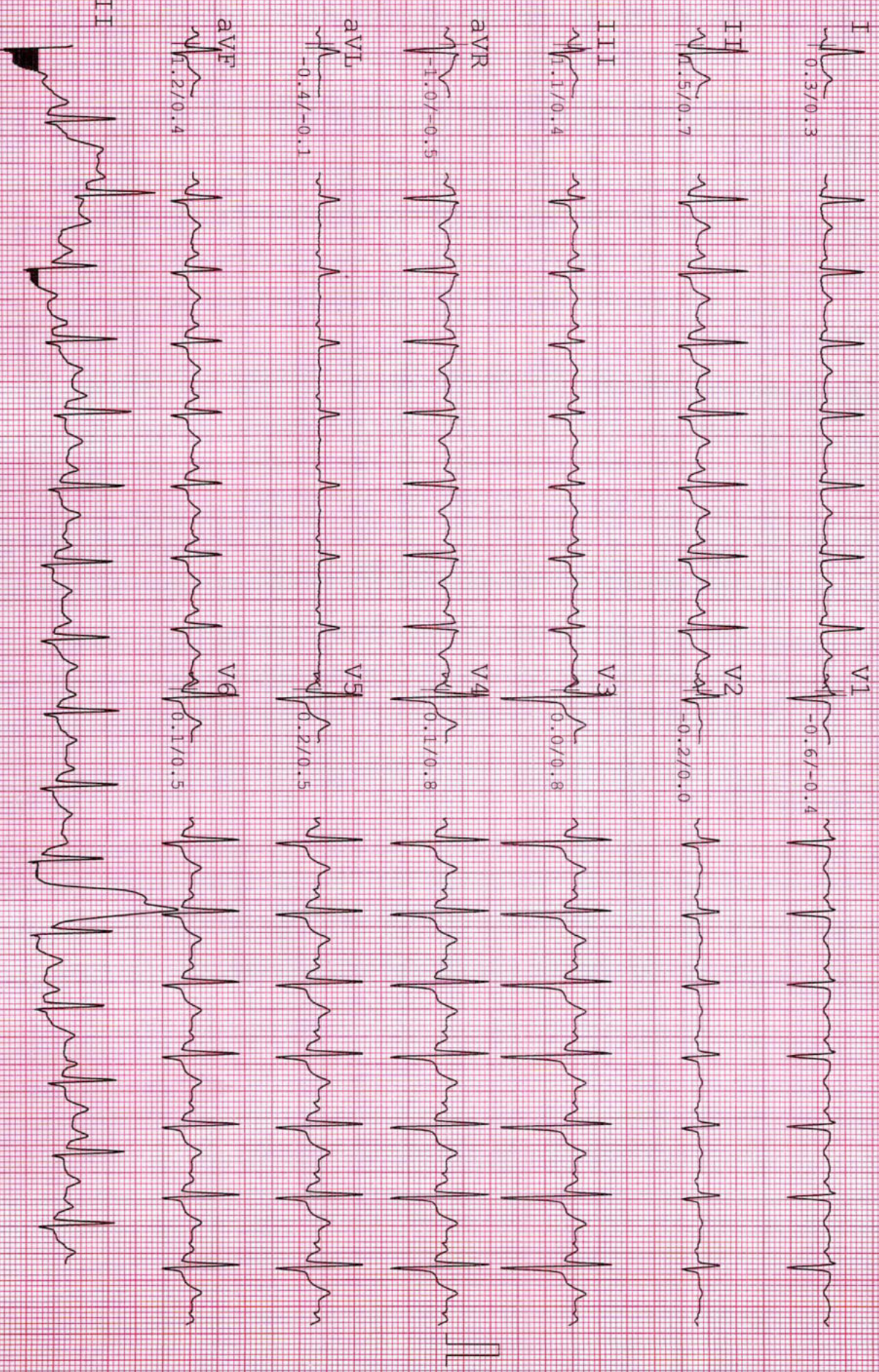

NAME : ASHOK KUMAR
AGE/GENDER : 36 YRS/MALE
DATE/TIME : 11-03-2023 10:40

ID : 601
BP : 128/82mmHg
HR : 98bpm

PROTOCOL : Bruce
STAGE : Recovery
STAGE TIME : 06:00

Linked Median Report
SPEED/GRADE : 0.00/0.0
POST J at 80 msec

GAIN : 1X
STL in mm
STS in mm/sec





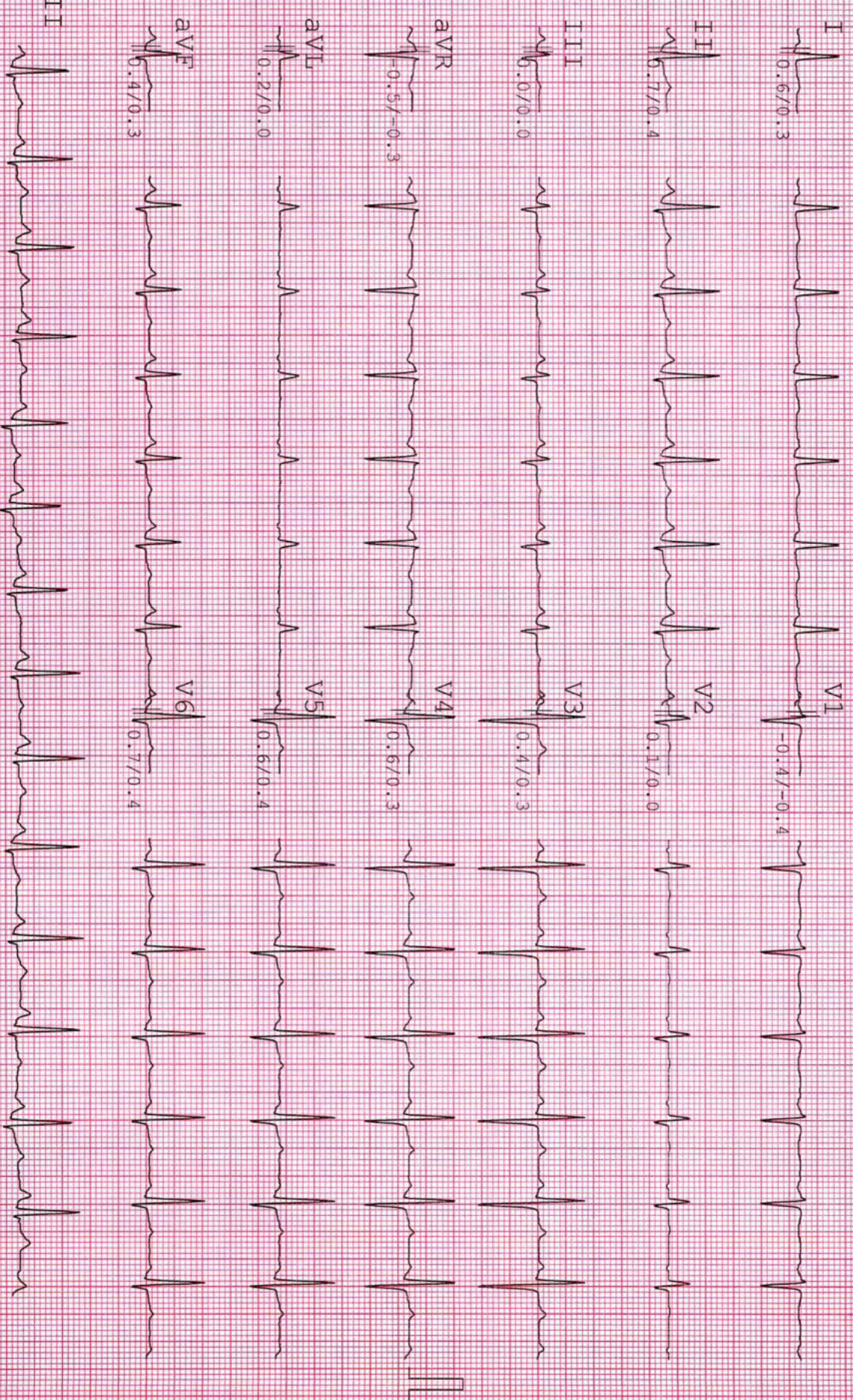

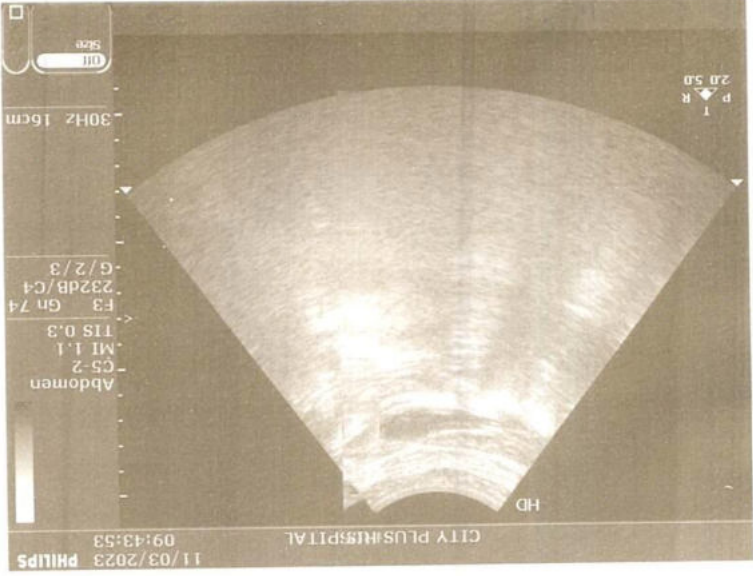

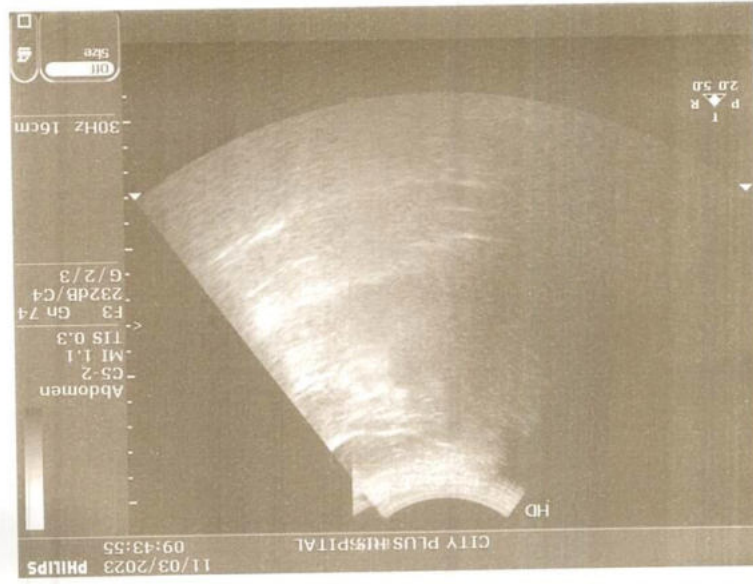

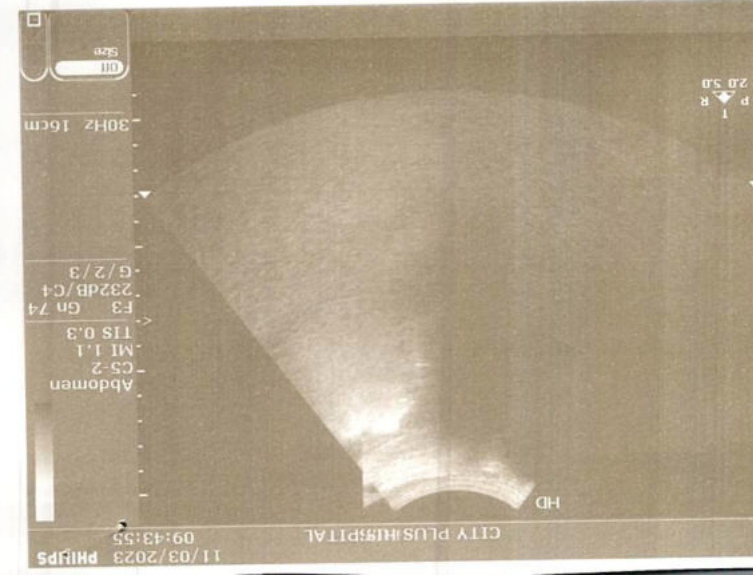

HD

T
P R
2.0 5.0

Abdomen
C5-2
MI 1.1
TIS 0.3
F3 Gn 48
232dB/C4
G/2/3

30Hz 16cm

Off
Size

AshwK

HD

T
P R
2.0 5.0

Abdomen
C5-2
MI 1.1
TIS 0.3
F3 Gn 48
232dB/C4
G/2/3

30Hz 16cm

Off
Size

HD

T
P R
2.0 5.0

Abdomen
C5-2
MI 1.1
TIS 0.3
F3 Gn 74
232dB/C4
G/2/3

30Hz 16cm

Off
Size

HD

T
P R
2.0 5.0

Abdomen
C5-2
MI 1.1
TIS 0.3
F3 Gn 74
232dB/C4
G/2/3

30Hz 16cm

Off
Size



ભારત સરકાર
Government of India



અશોક કુમાર
Ashok Kumar
જન્મ તારીખ/DOB: 04/04/1986
પુરુષ/ MALE




2576 8376 7286

VID: 9113 2198 9814 0729

મારો આધાર, મારી ઓળખ



  **GPS Map Camera**

Ahmedabad, Gujarat, India

303/B Parishram Elegant Nr. Sola Over Bridge, Science City Rd, Sola, Ahmedabad, Gujarat 380060, India

Lat 23.070714°

Long 72.521453°

11/03/23 09:58 AM GMT +05:30



R



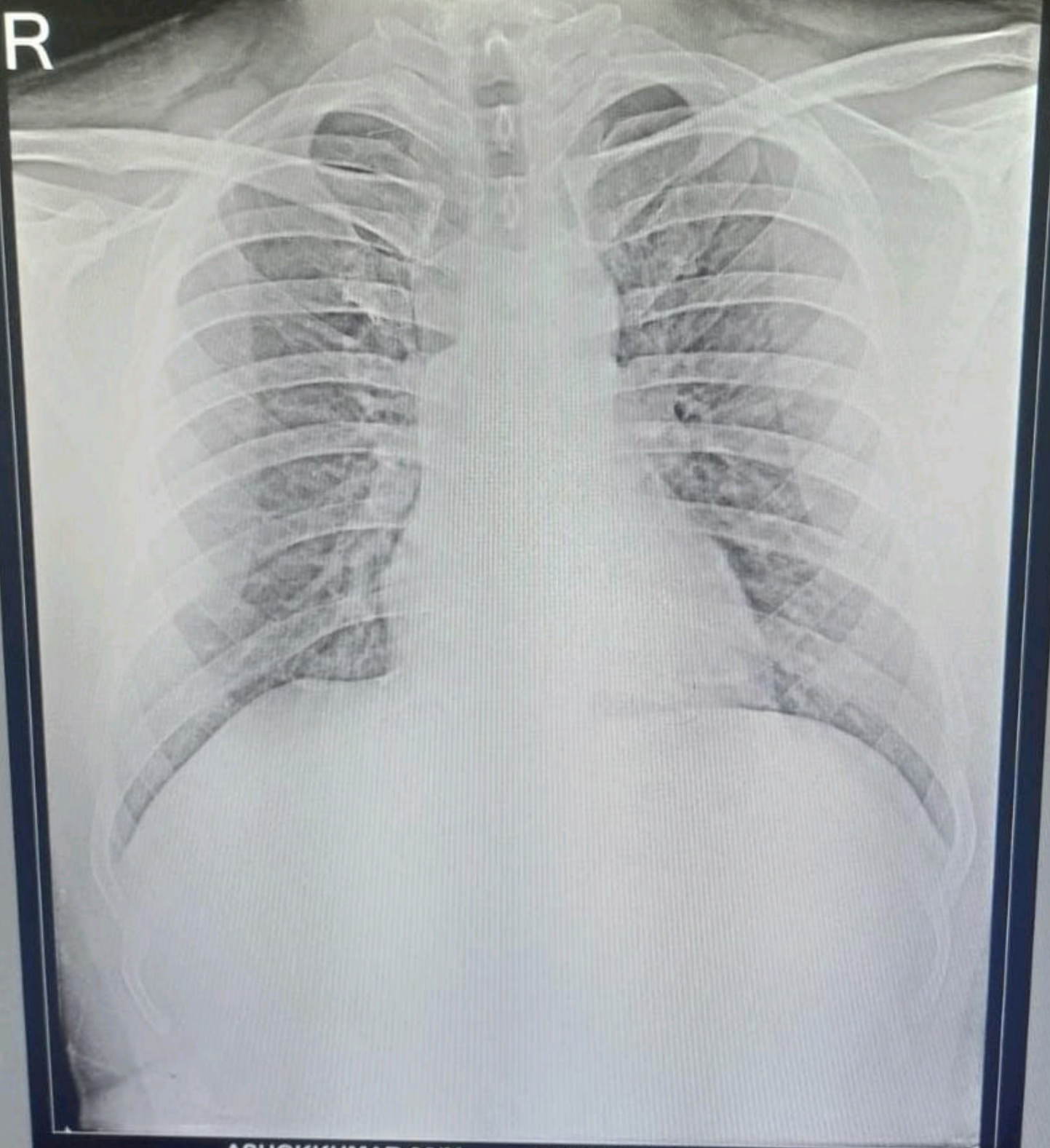

ASHOKKUMAR 36/M CHEST PA 11-Mar-23
CITY PLUS HOSPITAL, AHMEDABAD.

Patient Name : Ashok Kumar
Sample No.. : 4578
Referred : Bank Of Baroda

Age/Sex : 36 Years/Male
Registration On:11/03/2023/13:32

BLOOD SUGAR LEVEL

Specimen :

<u>Test</u>	<u>Result</u>	<u>Unit</u>	<u>Biological Ref. Interval</u>
Post Prandial Blood Glucose: <u>91.8</u> (GOD-POD)		mg/dl	100 - 150

American Diabetes Association Reference Range :

Normal : < 100 mg/dl

Impaired fasting glucose(Prediabetes) : 100 - 126 mg/dl

Diabetes : >= 126 mg/dl

Conditions that can result in an elevated blood glucose level include: Acromegaly, Acute stress (response to trauma, heart attack, and stroke for instance), Chronic kidney disease, Cushing syndrome, Excessive consumption of food, Hyperthyroidism, Pancreatitis. A low level of glucose may indicate hypoglycemia, a condition characterized by a drop in blood glucose to a level where first it causes nervous system symptoms (sweating, palpitations, hunger, trembling, and anxiety), then begins to affect the brain (causing confusion, hallucinations, blurred vision, and sometimes even coma and death). A low blood glucose level (hypoglycemia) may be seen with: Adrenal insufficiency, Drinking excessive

alcohol, Severe liver disease, Hypopituitarism, Hypothyroidism, Severe infections, Severe heart failure, Chronic kidney (renal) failure, Insulin overdose, Tumors that produce insulin (insulinomas), Starvation.



Pathologist
DR. P.M.SHAH
G-12779