

Patient's name : HEMANGIBEN J PATEL	Age/Sex : 30 Years/Female
Referred by : Self	Reg. No : 4425
Date : 02/10/2021	Mobile : 9428341499
Patient's Id : HP393	Ref ID. :

Fitness Certificate

GENERAL EXAMINATION

Height (cms) : 157

Weight (kgs) : 80.3

Blood Pressure : 110/70mmHg

Pulse :62/Min

No Clubbing/Cynosis/Pallor/Pedel Oedem

Systemic Examination:

Cardio vascular System - S1,S2 Normal, No Murmur

Respiratory system - AEBE

Central Nervous System - No FND

Abdomen - Soft, Non Tender, No Organomegaly

Comments : She is clinically fit on examination

----- End of Report -----

This is an electronically authenticated report.
Note:((LL-Very Low, L-Low, HH-Very High)

Approved On : 02/10/2021 3:25:00 PM
Generated On : 02/10/2021 15:31




Dr Jinen M Shah
DNB (Medicine)FCCS (USA)

Patient's name : HEMANGIBEN J PATEL	Age/Sex : 30 Years/Female
Referred by : Self	Reg. No : 4425
Date : 02/10/2021	Mobile : 9428341499
Patient's Id : HP393	Ref ID. :

HEMOGRAM REPORT

Performed on 5-Part Fully Auto Hematology Analyzer SIEMENS ADVIA 2120i)

Test	Result	Unit	Biological Reference Interval
Sample Type:	EDTA		
Haemoglobin:	12.2	gm/dL	12.5 - 16.0
Total WBC Count:	4800	/microlitre	4000 - 10500
Platelets Count:	266000	/microlitre	1,50,000 - 4,50,000
Differential Count:			
Neutrophils:	53	%	40-80
Lymphocytes:	43	%	20-40
Eosinophils:	02	%	Upto 6
Monocytes:	02	%	2-10
Basophils:	00	%	<1-2
RBC indices:			
RBC Count:	4.25	*10 ⁶ /microL	3.8 - 4.8
HCT:	37.9	%	36 - 46
MCV:	89.2	fL	83 - 101
MCH:	28.7	pg	27-32
MCHC:	32.2	%	31.5-34.5
RDW:	12.3	%	11.6 - 14.0
Erythrocytes Sedimentation Rate(ESR): (By AUTO ESR-10, USA)			
ESR 1st Hr:	06	mm	2 - 20 mm in 1Hr.
Thick Smear Preparation:			
Haemoparasite:	Malarial parasites are not seen.		
Peripheral Smear Examination:			
RBCs:	Normocytic & Normochromic.		
Platelet:	Platelet adequate & normal on smear.		

This is an electronically authenticated report.
Note:((LL-Very Low, L-Low, HH-Very High)

Approved On : 02/10/2021 15:53:00
Generated On : 04/10/2021 14:25




Dr. KEYUR Patel
M.B.DCP

Patient's name : HEMANGIBEN J PATEL Age/Sex : 30 Years/Female
Referred by : Self Reg. No : 4425
Date : 02/10/2021 Mobile : 9428341499
Patient's Id : HP393 Ref ID. :

GLYCOSYLATED HAEMOGLOBIN (HbA1C) ESTIMATION

Test	Result	Unit	Biological Reference Interval
Sample Type: EDTA			
Glycosylated Haemoglobin (HbA1C)	5.20	%	Pre-Diabetic (Adult): 5.7 - 6.4 Diabetic (Adult): >6.5 Therapeutic goal for glycemic control: <7.0
Mean Blood Glucose Level (An average of 2 -3 Months)	102.54		

Method : HPLC on D-10, Bio-Rad,USA

INTERPRETATION:

- * Blood sample can be drawn at any time. Fasting is not required.
- * Reflects average blood sugar levels for the 2 to 3 months period before the test.
- * Provides information for evaluating diabetic treatment modalities and tracks control of blood glucose of particular value in diabetic children, diabetics in whom the renal threshold for glucose is abnormal, unstable insulin dependent diabetics where blood sugars vary markedly from day to day.
- * High value in poorly controlled DM and moves towards normal in patients with optimal control.

-----End of Report-----



Dr. KEYUR Patel
M.B.DCP

This is an electronically authenticated report.
Note:(LL-Very Low, L-Low, HH-Very High)

Approved On : 02/10/2021 15:53:00
Generated On : 04/10/2021 14:25



Patient's name : HEMANGIBEN J PATEL
Referred by : Self
Date : 02/10/2021
Patient's Id : HP393
Age/Sex : 30 Years/Female
Reg. No : 4425
Mobile : 9428341499
Ref ID. :

BLOOD GROUP

Sample Type: EDTA
ABO Group : "B"
Rh Type : Negative

BLOOD GLUCOSE LEVEL

Test	Result	Unit	Biological Reference Interval
Sample Type:	Flouride		
Fasting Blood Glucose (Hexokinase) Collection Time:	96.6	mg/dl	70-110
Collection Time: Post Prandial Blood Glucose (2 Hrs) (Hexokinase)	107.2	mg/dl	80-140

Tests Performed on Fully Auto DRY Chemistry Analyzer VITROS-250

----- End of Report -----

Dr. KEYUR Patel
M.B.DCP

This is an electronically authenticated report.
Note:((LL-Very Low, L-Low, HH-Very High)

Approved On : 04/10/2021 13:11:00
Generated On : 04/10/2021 14:25



Patient's name : HEMANGIBEN J PATEL
Referred by : Self
Date : 02/10/2021
Patient's Id : HP393
Age/Sex : 30 Years/Female
Reg. No : 4425
Mobile : 9428341499
Ref ID. :

LIPID PROFILE

(Performed on Semi Auto Chemistry Analyzer BeneSphera)

Test	Result	Unit	Biological Reference Interval
Sample Type: Fasting Serum			
S.Cholesterol (Oxidase Peroxidase)	168	mg/dL	< 200 Desirable 200-239 Boderline High > 240 High
S.HDLC (Direct) (Phosphotungsstic Acid)	61.9	mg/dL	< 40 Low > 60 High
S.Triglyceride (GPO-POD)	79.2	mg/dL	< 150 mg/dl Normal 150-199 Boderline High 200-499 High > 500 Very High
S.VLDL (Calculated)	15.84	mg/dL	10-40 Normal
S.LDLC (Calculated)	90.26	mg/dL	< 100 Optimal 100-129 Near to above optimal 130-159 Boderline high 160-189 High >190 Very High
S.Cholesterol / HDLC Ratio (Calculated)	2.71		< 4 Normal 4-6 Borderline 6-8 Risklevel > 8 High Risk
S.LDLC / HDLC Ratio (Calculated)	1.46		< 3 Normal 3-4 Borderline 4-6 Risk Level > 6 High Risk
Cholesterol / HDLC Ratio (Calculated)	2.71		< 3.5 Normal
Triglyceride / HDLC Ratio (Calculated)	1.28		< 2 Normal > 4 Risk Level > 6 High Risk
Non HDLC (Calculated)	106.1		< 130 Normal 130 - 159 Near Normal 160 - 189 Borderline 190 - 219 Risklevel > 220 High Risk

End of Report

Dr. KEYUR Patel
M.B.DCP

This is an electronically authenticated report.
Note: (LL-Very Low, L-Low, HH-Very High)

Approved On : 02/10/2021 15:54:00
 Generated On : 04/10/2021 14:25



Patient's name : HEMANGIBEN J PATEL
 Referred by : Self
 Date : 02/10/2021
 Patient's Id : HP393

Age/Sex : 30 Years/Female
 Reg. No : 4425
 Mobile : 9428341499
 Ref ID. :

LIVER FUNCTION TEST

(Performed on Fully Auto DRY Chemistry Analyzer VITROS-250)

Test	Result	Unit	Biological Reference Interval
Sample Type: Serum			
S.Bilirubin			
Total Bilirubin (Azobilirubin)	0.35	mg/dl	0 - 1.2
Conjugated Bilirubin (Dual Wavelength spectrophotometric)	0.10	mg/dl	0 - 0.4
Unconjugated Bilirubin (Dual Wavelength spectrophotometric)	0.25	mg/dl	0.0 - 1.1
S.G.P.T. (ALT) (Kinetic with Pyridoxal 5-Phosphate)	17.7	IU/L	0 - 49
S.G.O.T. (AST) (Kinetic with Pyridoxal 5-Phosphate)	14.0	IU/L	Up to 46
S.ALP (Alkaline Phosphatase) (4-Nitrophenyl phosphate)	146.1	U/L	64 - 306
S.Protein			
Total Protein (Biuret)	6.11	gm/dl	6.3 - 8.2
Albumin (BCG)	4.12	gm/dl	3.5 - 5.2
Globulin (Calculated)	1.99	gm/dl	1.9 - 3.5
Albumin Globulin Ratio	2.07		
S.GammaGT (L-Gamma Glutamyl-4-Nitroanalide)	14.6	IU/L	12-43

SERUM LDH LEVEL

Test	Result	Unit	Biological Reference Interval
Sample Type: Serum			
LDH Activity (Lactate Dehydrogenase): Pyruvate to lactate Kinetic Method	152.99	U/L	120 - 246

#Tests Performed on Fully Auto DRY Chemistry Analyzer VITROS-250

End of Report

Dr. KEYUR Patel
M.B.DCP

This is an electronically authenticated report.
 Note:((LL-Very Low, L-Low, HH-Very High)

Approved On : 02/10/2021 15:53:00
 Generated On : 04/10/2021 14:25



Patient's name : HEMANGIBEN J PATEL	Age/Sex : 30 Years/Female
Referred by : Self	Reg. No : 4425
Date : 02/10/2021	Mobile : 9428341499
Patient's Id : HP393	Ref ID. :

RENAL FUNCTION TEST

(Performed on Fully Auto DRY Chemistry Analyzer VITROS-250)

Test	Result	Unit	Biological Reference Interval
Sample Type: Serum			
S.Urea (Urease with indicator dye)	15.1	mg/dl	Male: 19.6-43.6 Female: 15.2-37.0
S.Creatinine (Enzymatic)	0.87	mg/dL	0.55 - 1.30
S.Uric Acid (Uricase)	3.94	mg/dL	Male: 3.5-8.5 Female: 2.5-6.2

THYROID FUNCTION TEST

(by CLIA on SIEMENS ADVIA Centaur XP)

Test	Result	Unit	Biological Reference Interval
Sample Type: Serum			
S.T3 (Total Triiodothyronine by CLIA)	1.98	ng/mL	1 - 23 Months: 1.17 - 2.39 2 - 12 Years: 1.05 - 2.07 13 - 20 Years: 0.86 - 1.92 Adult: 0.6 - 1.81
S.T4 (Total Thyroxine by CLIA)	12.60	mcg/dL	3.2 - 12.6
S.TSH (Thyroid Stimulating Hormone by CLIA)	1.063	microU/mL	0 - 12 Yrs: 0.77 - 5.64 12-19 Yrs: 0.75-3.69 19-100 Yrs: 0.35 -5.50

End of Report


Dr. KEYUR Patel
M.B.DCP

This is an electronically authenticated report.
Note: (LL-Very Low, L-Low, HH-Very High)

Approved On : 02/10/2021 15:53:00
Generated On : 04/10/2021 14:25



Patient's name : HEMANGIBEN J PATEL
Referred by : Self
Date : 02/10/2021
Patient's Id : HP393

Age/Sex : 30 Years/Female
Reg. No : 4425
Mobile : 9428341499
Ref ID. :

URINE ROUTINE ANALYSIS

Sample Type: Fresh Urine

Physical Examination

(Naked Eye Observation)

	Result	Biological Ref. Value
Amount	20 ml	>10 ml
Colour	Pale Yellow	Pale Yellow
Appearance	Clear	Clear

Chemical Examination

pH (Dip stick)	7.0	4.5-8.0
Specific Gravity (Bromothymol Blue)	1.010	1.002-1.030
Albumin (Tetrabromophenol)	Absent	Absent
Glucose (Specific Glucose Oxidase/Peroxidase)	Absent	Absent
Bilirubin (Azo-coupling reaction)	Absent	Absent
Acetone (Sodium Nitroprusside Reaction)	Absent	Absent
Urobilinogen (Modified Ehrlich Reaction)	Absent	Absent
Nitrites (Diazotization Reaction)	Absent	Absent

Microscopic Examination

(After centrifugation at 1500 RPM for 10min./hpf)

Pus Cells(WBCs)	Absent	Absent
Red Blood Cells(RBCs)	Absent	Absent
Epithelial cells	Absent	
T.Vaginals	Absent	Absent
Spermatozoa	Absent	Absent
Casts	Absent	Absent
Crystals	Absent	Absent
Amorphous Material	Absent	Absent

----- End of Report -----


Dr. KEYUR Patel
 M.B.DCP

This is an electronically authenticated report.
 Note:(LL-Very Low, L-Low, HH-Very High)

Approved On : 02/10/2021 15:53:00
Generated On : 04/10/2021 14:25



'B' Block, Mondeal Business Park, Near Gunpowara, Bodakdev, S.G. Highway, Ahmedabad-380054, Gujarat.

Patient's name	: HEMANGIBEN J PATEL	Age/Sex	: 30 Years/Female
Referred by	: Self	Reg. No	: 4425
Date	: 02/10/2021	Mobile	: 9428341499
Patient's Id	: HP393	Ref ID.	:

Electrocardiogram

Findings

Normal Sinus Rhythm.

Within Normal Limit.

----- End of Report -----



Dr Jinen M Shah
DNB (Medicine) FCCS (USA)

This is an electronically authenticated report.
Note:((LL-Very Low, L-Low, HH-Very High)

Approved On : 02/10/2021 3:25:00 PM
Generated On : 02/10/2021 15:31



Hemangi

Patel

5

.....

30 years

157 cm / 80 kg

Female

HR 62/min

RR 963 ms

P 112 ms

PR 148 ms

QR5 78 ms

QT 376 ms

QTc 384 ms

(Bazett)

10 mm/mV

Rxixi: 31 °

P 62 °

T 41 °

P (II) 0.07 mV

S (U1) -0.42 mV

R (U5) 0.75 mV

Sokol. 1.59 mV

10 mm/mV



10 mm/mV

CURVITS HEALTHCARE

Patient's name : HEMANGIBEN J PATEL	Age/Sex : 30 Years/Female
Referred by : Self	Reg. No : 4425
Date : 02/10/2021	Mobile : 9428341499
Patient's Id : HP393	Ref ID. :

2D Echo Colour Doppler

OBSERVATION:

2 D Echo and color flow studies were done in long and short axis, apical and Sub costal views.

1. Normal LV size. No RWMA at rest.
2. Normal RV and RA. No Concentric LVH.
3. All Four valves are structurally normal.
4. Good LV systolic function. LVEF = 60%.
5. Normal LV Compliance.
6. Trivial TR. Mild MR. No AR.
7. No PAH. RVSP = 32 mmHG.
8. Intact IAS and IVS.
9. No Clot, No Vegetation.
10. No pericardial effusion.

CONCLUSION

1. Normal LV size with Good LV systolic function.
2. No Concentric LVH . Normal LV Compliance
3. Trivial TR with No PAH. Mild MR. No AR
4. No RWMA at rest.

This echo doesn't rule out any kind of congenital cardiac anomalies.

End of Report

This is an electronically authenticated report.
Note:((LL-Very Low, L-Low, HH-Very High)


Dr Jinen M Shah
DNB (Medicine)FCCS (USA)

Approved On : 02/10/2021 3:25:00 PM
Generated On : 02/10/2021 15:31



Patient's name : HEMANGIBEN J PATEL
Referred by : Self
Date : 02/10/2021
Patient's Id : HP393

Age/Sex : 30 Years/Female
Reg. No : 4425
Mobile : 9428341499
Ref ID. :

X RAY CHEST PA

Both lung fields appear clear.

No evidence of any active infiltrations or consolidation.

Cardiac size appears within normal limits.

Both costo-phrenic angles appear free of fluid.

Both domes of diaphragm appear normal.

Bony thorax appears normal.

COMMENT: No significant abnormality is detected.

----- End of Report -----

Jms

Dr. Jalmin Shah
DMRD
Consultant Radiologist

This is an electronically authenticated report.
Note:((LL-Very Low, L-Low, HH-Very High)

Approved On : 02/10/2021 2:58:00 PM
Generated On : 02/10/2021 14:58



Patient's name	: HEMANGIBEN J PATEL	Age/Sex	: 30 Years/Female
Referred by	: Self	Reg. No	: 4425
Date	: 02/10/2021	Mobile	: 9428341499
Patient's Id	: HP393	Ref ID.	:

USG ABDOMEN

Liver appears normal in size , show homogenous parenchymal echo. No evidence of focal solid or cystic lesion seen. No evidence of dilatation of intra-hepatic biliary or portal radicals. PV is normal in caliber.

Gall bladder is normally distended. No evidence of calculus or mass seen. Gall bladder wall thickness appears normal.

Pancreas Visualized portion appears normal in size and echopattern. No evidence of focal lesions.

Spleen appears normal in size & echopattern. No evidence of focal lesions.

Both kidney are normal in size, shape and position. C.M. differentiation on both sides is maintained. No evidence of hydronephrosis, calculus or solid mass seen.

Urinary bladder contour is normal, no calculus or wall thickening seen.

Uterus appears normal. No adnexal mass is seen.

No evidence of free fluid in peritoneal cavity.
No evidence of para-aortic lymph adenopathy.
No evidence of dilated small bowel loops,

COMMENTS :

Normal study.

----- End of Report -----

Dr. Jaimin Shah
DMRD
Consultant Radiologist

This is an electronically authenticated report.
Note:((LL-Very Low, L-Low, HH-Very High)

Approved On : 02/10/2021 2:58:00 PM
Generated On : 02/10/2021 14:58



Patient's name : HEMANGIBEN J PATEL
Referred by : Self
Date : 02/10/2021
Patient's Id : HP393
Age/Sex : 30 Years/Female
Reg. No : 4425
Mobile : 9428341499
Ref ID. :

Eye Check - Up

RIGHT EYE

SP: +0.00
CY: -0.50
AX: 153

LEFT EYE

SP: +0.00
CY: -0.75
AX: 15

	Without Glasses	With Glasses
Right Eye	6/5	N.A
Left Eye	6/5	N.A

Near Vision: Right Eye -N/6, Left Eye - N/6

Fundus Examination: Within Normal Limits.

Colour Vision: Normal

Comments: Laser Surgery in RT and LT eye

Dr.Kejal Patel
MB,DO(Ophth)

Approved On : 02/10/2021 3:27:00 PM
Generated On : 02/10/2021 15:31

CLIENT NAME: - HEMANGIBEN PATEL.

AGE:- 30Y / F

DATE:- 02/10/2021

AUDIOGRAM



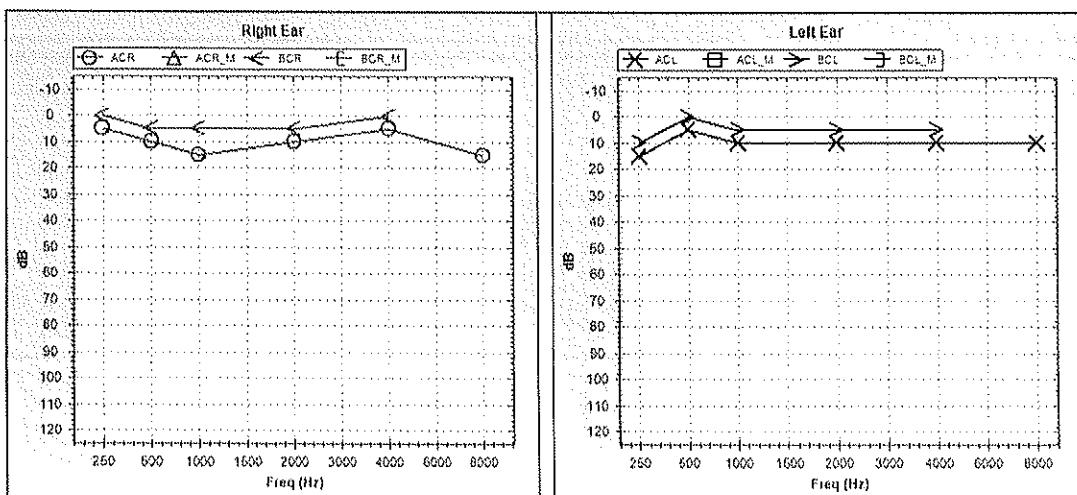

EAR	MODE	Air Conduction		Bone Conduction		Colour Code	Threshold In dB	RIGHT	LEFT
		Masked	UnMasked	Masked	UnMasked				
LEFT		□	×	⊠	>	Blue	AIR CONDUCTION	10	10.5
RIGHT		△	○	⇐	<	Red	BONE CONDUCTION		
NO RESPONSE : Add ↓ below the respective symbols							SPEECH		

Comments:-

Bilateral Hearing Sensitivity Within Normal Limits.





LABORATORY REPORT

Name	: Ms. Hemangi Patel	Reg. No	: 110100039
Sex/Age	: Female/30 Years	Histo ID	: C1100200
Ref. By	:	Reg. Date	: 02-Oct-2021 04:44 PM
Client Name	: Northstar Pathology Labs	Collected On	: 02-Oct-2021 04:44 PM
		Report Date	: 02-Oct-2021 05:09 PM

Cytology Report

Specimen :
PAP smear :-

Gross Examination :

Two unstained slides are received. PAP stain is done.

Microscopic Examination :

Smears are satisfactory for evaluation.
Metaplastic squamous cells are seen.
Many superficial, intermediate cells and few parabasal cells are seen.
Mild inflammation with predominance of neutrophils are seen.
Many lactobacilli are seen.
No evidence of intraepithelial lesion / malignancy.

Impression :

Cervical smear - Mild inflammation and negative for intraepithelial lesion or malignancy.

(The Bethesda System for the reporting of cervical cytology, 2014).

Note - The PAP test is a screening procedure to aid in the detection of cervical cancer and its precursors.

Because false negative results may occur, regular PAP tests are recommended.

Cervical cancer screening guideline for average risk woman.

This is an Electronically Authenticated Report.

Northstar Pathology Labs

A DIVISION OF NORTHSTAR DIAGNOSTICS PVT. LTD.

Office: 8th Floor, Shri Krishna Centre, Above Crossword, Mithakali Six Roads, Navrangpura, Ahmedabad - 380009

Supath Lab : 104, Supath Apartment, Near Vihar Cross Road, Navarangpura, Ahmedabad-380009

Mondal Lab : 2nd Floor, N Tower, Bopal Business Park, Near Chivdara, S G Highway, Ahmedabad 380054

MD Pathology +91 8488014015 DCP DNR Pathology MD Pathology
Bellary: northstarlabs.in www.northstarlabs.in



LABORATORY REPORT

Name : Ms. Hemangi Patel Reg. No : 110100039
Sex/Age : Female/30 Years Histo ID : C1100200 Reg. Date : 02-Oct-2021 04:44 PM
Ref. By : Collected On : 02-Oct-2021 04:44 PM
Client Name : Northstar Pathology Labs Report Date : 02-Oct-2021 05:09 PM

American Cancer Society (ACS) /American Cancer Society for Colposcopy and Cervical pathology/American Society for Clinical Pathology (ASCP) Guidelines, 2012.

Population	ACS/ASCCP/ASCPS
Younger than 21 years	No screening.
21-29 years	Screening with cytology alone every 3 years is recommended.
30-65 years	Cytology and HPV testing ("co-testing") every 5 years (preferred) or Cytology alone every 3 years (acceptable) is recommended.
Older than 65 years	Stop screening with adequate screening history.

Note - Women who have a history of cervical cancer, HIV infection, weakened immune system should not follow these routine guidelines.

If you have an abnormal cervical cancer screening test result, you may have additional testing/treatment. Your doctor will recommend when you can resume routine screening.

----- End Of Report -----

All stained slides returned along with report. Please preserve them carefully.

This is an Electronically Authenticated Report.

Northstar Pathology Labs

A DIVISION OF NORTHSTAR DIAGNOSTICS PVT. LTD.

Office : 8th Floor, Shri Krishna Centre, Above Crossword, Mithakali Six Roads, Navrangpura, Ahmedabad - 380009

Supath Lab : 104, Supath Apartment, Near Vijar Cross Road, Navarangpura, Ahmedabad-380009

Mondeval Labs : 2nd Floor, N Tower, Mondeval Business Park, Near Ujwal, Mad G Highway, Ahmedabad 380054

MD Pathology +91 8488014015 | BCP DNI Pathology | northstarlabs.in | www.northstarlabs.in