

Patient: SERENG TOPNO

14 year / M

HR 62/min

Axis: p 36°

QRS 43°

T 31°

SINUS RHYTHM
R-S TRANSITION ZONE IN V LEADS DISPLACED TO THE RIGHT
OTHERWISE NORMAL ECG

UNCONFIRMED REPORT

..... cm / kg

Intervals:
RR 965 ms
P 106 ms
PR 152 ms
QRS 88 ms
QT 370 ms
QTc 378 ms

P (IT) 0.10 mV
S (V1) -0.50 mV
R (V5) 1.65 mV
Sokol. 2.15 mV

10 mm/mV

10 mm/mV



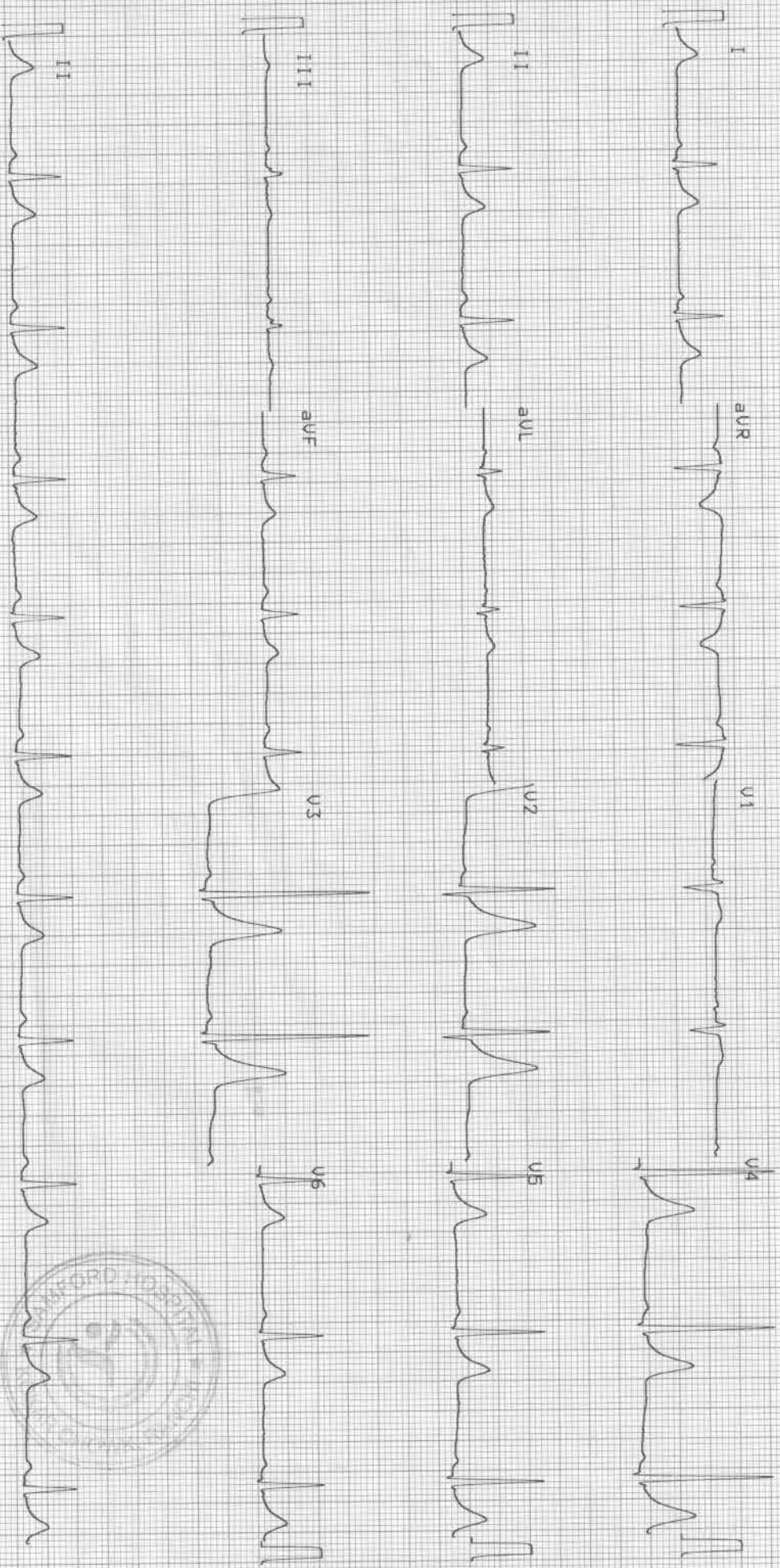

25 mm/s

0.05-35Hz

F50 S5F S85

Sa 11-NOV-23 11:00:47

RT-2plus 4.14

(C) SCHILLER AG

RT-2plus 4:14 CM

SCHILLER

Part No.2.157017M (E 0123

080



Laboratory Report

Patient	Mr. Sereng Topno	UHID	202312703	Age/sex	44 yr / M
Refer By	Dr. Self.	Order Date	11/11/2023	Done Date	12/11/2023
Date	11/11/2023				

Haematology

Report	Value	Unit	Bio. Ref. Interval
ESR(ERYTHROCYTE SEDIMENTATION RATE)(1392) (Westergren)	<u>15</u>	mm at 1st hr	0-10
Complete Blood Count(CBC) (Hematology analyzer and microscopy)			
RBC Count	<u>5.91</u>	million/cumm	4.5-5.5
Hb Haemoglobin (1389)	12.7	gm/dl	12.0-17.0
HCT	<u>40.0</u>	%	40-50
MCV	<u>67.7</u>	Fl	80-100
MCH	<u>21.5</u>	Pg	27-32
MCHC	<u>31.8</u>	g/dl	32-36
Platelet Count (1395)	<u>1.50</u>	lac/cumm	1.50-4.50
RDW	<u>15.8</u>	%	11-14
TLC (Total Leucocyte Count)(1390)	5600	/cumm	4000 - 11000
DLC (Differential Leucocyte Count)(1391)			
Neutrophils	65	%	45-75
Lymphocytes	22	%	20-45
Eosinophils	03	%	1-6
Monocytes	10	%	2-10
Basophils	00	%	0-1
:-			

Mr. Akash Ghosh

Mr. Anand Kumar

Dr. Rajeev .

Typed By

Technician

(M.D Pathologist)
Doctor

**This is computer generated report, Hence does not require signature.



Department Of Haematology Haematology Report

Investigation No	2023118935	UHID	202312703	Age/Sex	44 yr /M
Patient Name	Mr. Sereng Topno	Wife	Mrs.Sweta Vinita Tigga	Request Date	11/11/2023 10:32AM
Department	General Medicine	Report Date	11/11/2023	Done Date	11/11/2023 12:44PM
Sample	BLOOD	Sample Date	11/11/2023 11:14AM	Status	Done
Requested By	Dr. Self	Reported By	Ms. Madhu Kumari		

Blood Grouping(ABO ,RH)

TEST NAME	RESULT
ABO	'A'
RH	POSITIVE

Mr. Akash Ghosh

Typed By

Ms. Madhu Kumari

Technician

Dr. Rajeev .

(M.D Pathologist)
Doctor

**This is computer generated report, Hence does not require signature.

Laboratory Report

Patient	Mr. Sereng Topno	UHID	202312703	Age/sex	44 yr / M
Refer By	Dr. Self.	Order Date	11/11/2023	Done Date	11/11/2023
Date	11/11/2023				

Biochemistry

Report	Value	Unit	Bio. Ref. Interval
Blood Sugar (F)	87	mg/dl	70-110
<u>KFT (Kidney Function Test)</u>			
Blood Urea(1446)	26	mg/dL	15-45
Creatinine(1447)	1.0	mg/dl	0.6-1.5
Uric Acid	5.2	mg/dl	3.6 - 7.2
Sodium (Na)	141	mmol/L	135 - 150
Potassium (K)	3.9	mmol/L	3.5 - 5.0
Chloride (1531)	110	mmol/L	95 - 110
Calcium(1466)	9.0	mg/dL	8.4 - 10.4
Blood Urea Nitrogen (BUN) (1446)	12.14	mg/dl	5-25
<u>LFT (Liver Function Test)(1513)</u>			
Serum Bilirubin (Total) (1456)	0.9	mg/dL	0.3-1.0
Serum Bilirubin (Direct)	0.4	mg/dL	0.0-0.3
Serum Bilirubin (Indirect)	0.5	mg/dL	0.2-0.8
SGPT (1475)	27	U/L	0-45
SGOT (1476)	30	U/L	5-40
Alkaline Phosphate (ALP) (1494)	75	U/L	39-137
Total Protein	7.9	g/dl	6.0 - 8.0
Albumin (1461)	4.8	g/dl	3.7-5.3
Globulin	3.1	g/dl	2.3-3.6
A/G Ratio	1.5		1.2-1.8
GGT	37	U/L	1-94
<u>Lipid Profile (1514)</u>			
(CHOD-POD)			
Cholesterol	195	mg/dl	< 200
Triglycerides (1487)	85	mg/dl	< 150
HDL Cholesterol	45	mg/dl	40 - 60
LDL Cholesterol (1526)	133	mg/dL	< 100
VLDL Cholesterol	17	mg/dL	< 30

Mr. Akash Ghosh

Typed By

Mr. Sudeep Oraon

Technician

Dr. Rajeev .

(M.D Pathologist)
Doctor

**This is computer generated report, Hence does not require signature.

1. This report is related to the item tested.

2. This is a professional opinion and should not be used for legal purposes.

3. Laboratory result should be interpreted with clinical/radiological correlation.

4. In case of unexpected/abnormal result, contact the laboratory immediately.



Department Of Pathology
Immunology Report

Investigation No	2023118933	UHID	202312703	Age/Sex	44 yr /M
Patient Name	Mr. Serang Topno	Wife	Mrs. Sweta Vinita Tigga	Request Date	11/11/2023 10:32AM
Department	General Medicine	Report Date	11/11/2023	Done Date	11/11/2023 01:49PM
Sample	Serum	Sample Date	11/11/2023 11:14AM	Status	Done
Requested By	Dr. Self	Reported By	Mr. Sudeep Oraon		

THYROID PROFILE(Chemiluminescence Assay(C.L.I.A))

Report	Value	Unit	Bio. Ref. Interval
T3	0.91	ng/mL	0.58 - 1.59
T4 (1561)	110.47	nmol/l	60 - 120
TSH (1562)	1.88	uIU/ml	0.50 - 5.50

Mr. Akash Ghosh

Typed By

Mr. Sudeep Oraon
Technician

Dr. Rajeev
(M.D Pathologist)
Doctor

**This is computer generated report, Hence does not require signature.

Department Of Haematology
Haematology Report

Investigation No	2023118939	UHID	202312703		
Patient Name	Mr. Sereng Topno	Wife	Mrs.Sweta Vinita Tigga	Age/Sex	44 yr /M
Department	General Medicine	Report Date	11/11/2023	Request Date	11/11/2023 10:32AM
Sample	Whole Blood	Sample Date	11/11/2023 11:14AM	Done Date	11/11/2023 12:13PM
Requested By	Dr. Self .	Reported By	Ms. Reshma Kumari	Status	Done

HbA1C(Glycosylated Haemoglobin)(HPLC)

Test Name	Result	Unit	Reference Range
HbA1c	5.7		4.5-6.5
Mean Plasma Glucose* Calculated	116.8	mg/dL	

Mean Plasma Glucose is based on estimated Average Glucose (eAG) value calculated according to National Glycohemoglobin Standardization Program (NGSP) criteria.

Reference Range (HBA1c)

Good control	: 4.5 - 6.4 %
Fair control	: 6.5 - 7.4 %
Poor control	: Above - 7.5 %

Mr. Akash Ghosh

Typed By

Ms. Reshma Kumari

Technician

Dr. Rajeev .

(M.D Pathologist)
Doctor

**This is computer generated report, Hence does not require signature.

OPD

SAMFORD

SUPER SPECIALITY HOSPITAL

STATE OF THE ART STRAIGHT FROM THE HEART

Organisation Name : **SAMFORD**

Org Address :

CIN NO. : U85320JH2017PTC010722

1st Floor, Manjusha Complex, H.B Road,
Lalpur, Ranchi, Jharkhand 834001.

Contact No.: 7763802009/7763802010



HEALTHCARE DIAGNOSTIC

a job with accuracy, speed and reliability



Patient Name : **SERENG TOPNO 202312703**

Patient ID : **156171**

Ref Doctor : **SELF**

Status : **Final Report**

Age / Sex : 44 years/Male

DOB :

Accession No : **0042111123**

Drawn : 11/11/2023

Received : 11/11/2023

Reported : 11/11/2023

Test Description	Result(s)	Reference Range	Unit(s)
IMMUNOASSAY			
PROSTATE SPECIFIC ANTIGEN (PSA)			
PROSTATE SPECIFIC ANTIGEN (PSA)	0.607	0 - 4	ng/mL

****END OF REPORT****



0042111123

BM

DR. BHASHWATI MUKHERJEE
CONSULTANT PATHOLOGIST
M.D. (Pathology)



Department Of Pathology Urine Examination Report

Investigation No : 2023112538	UHD	202312103	Related To	Seneng Topno
Patient Name Mr. Seneng Topno	Wife	Mrs. Sweta Vinita Tigga	Age/Sex	44 yr / M
Request Date 11/11/2023 10:32AM	Report Date	12/11/2023	Department	General Medicine
Requested By Dr. Self	Reported By	Ms. Sunita Barla	Status	Done

Urine Routine Examination (Strip / Microscopy)

TEST NAME	RESULT	UNIT	REFERENCE RANGE
VOLUME	30 ml		
COLOUR	Straw		
APPEARANCE	Clear		
SP GRAVITY	1.010		1.003 - 1.035
PH	6.0		4.7 - 7.5
PROTEIN	NOT DETECTED		NOT DETECTED
GLUCOSE	NOT DETECTED		NOT DETECTED
KETONE BODIES	NOT DETECTED		NOT DETECTED
BLOOD	NOT DETECTED		NOT DETECTED
BILIRUBIN	NOT DETECTED		NOT DETECTED
UROBILINOGEN	NOT DETECTED		NOT DETECTED
NITRITE	NOT DETECTED		NOT DETECTED
PUS CELLS	1 - 2	/HPF	NOT DETECTED
EPITHELIAL CELLS	0 - 1	/HPF	0-5
RBC	NOT DETECTED	/HPF	0-5
CAST	NOT DETECTED		NOT DETECTED
CRYSTAL	NOT DETECTED		NOT DETECTED
BACTERIA	NOT DETECTED		NOT DETECTED

Mr. Akash Ghosh

Ms. Sunita Barla

Dr. Rajeev .

Typed By

Technician

(M.D Pathologist)
Doctor

**This is computer generated report, Hence does not require signature.

1. This report is related to the item tested.

2. This is a professional opinion and should not be used for legal purpose.

3. Laboratory result should be interpreted with clinico radiological correlation.

4. In case of unexpected/abnormal result contact the laboratory immediately.

2016

R

PA



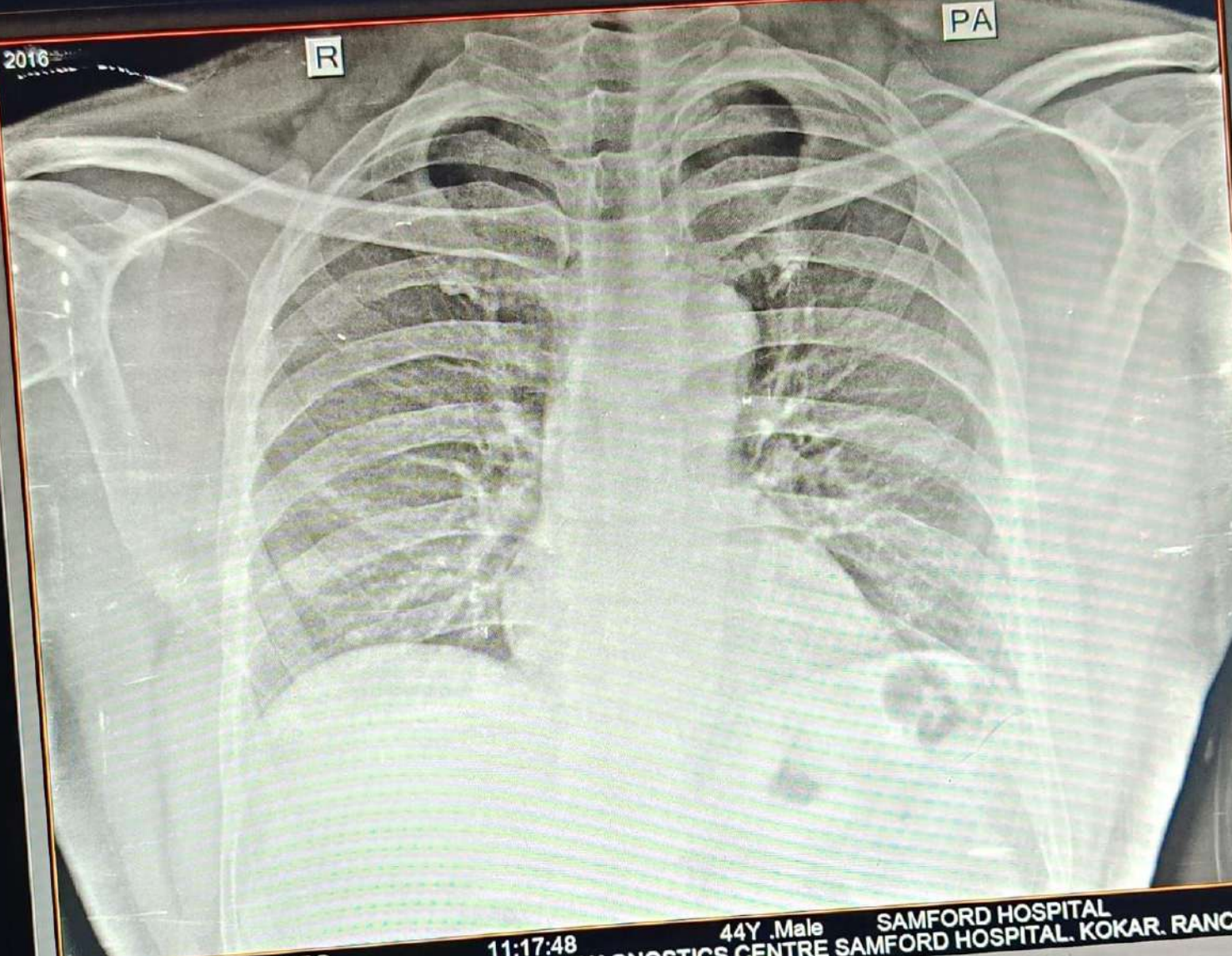

37268 SERENG TOPPO.,
11/11/2023 CHEST

11:17:48

44Y .Male

SAMFORD HOSPITAL
V AND L DIAGNOSTICS CENTRE SAMFORD HOSPITAL, KOKAR, RANCHI



PATIENT NAME : SERENG TOPPO

AGE / SEX

: 044Y / Male

PATIENT ID : 37268

DATE

: 11-Nov-2023

X RAY CHEST PA VIEW

FINDINGS:

Both lung fields are clear.

Both costophrenic angles appear normal.

The tracheal lucency is centrally placed.

The mediastinal and diaphragmatic outlines appear normal.

The heart shadow is normal.

The bony thoracic cage and soft tissues are normal.

IMPRESSION:

1. The study is within normal limits.



Dr Mallika Gupta
Consultant Radiologist
MBBS, MD
Regn No: 20629

