# Chandan Diagnostic Centre, Haldwani - 1



Age / Gender: 29/Male  
Patient ID: CHLD0077402223  
Patient Name: ANSHUL VISHNOI ECG

Date and Time: 29th Aug 22 12:29 PM



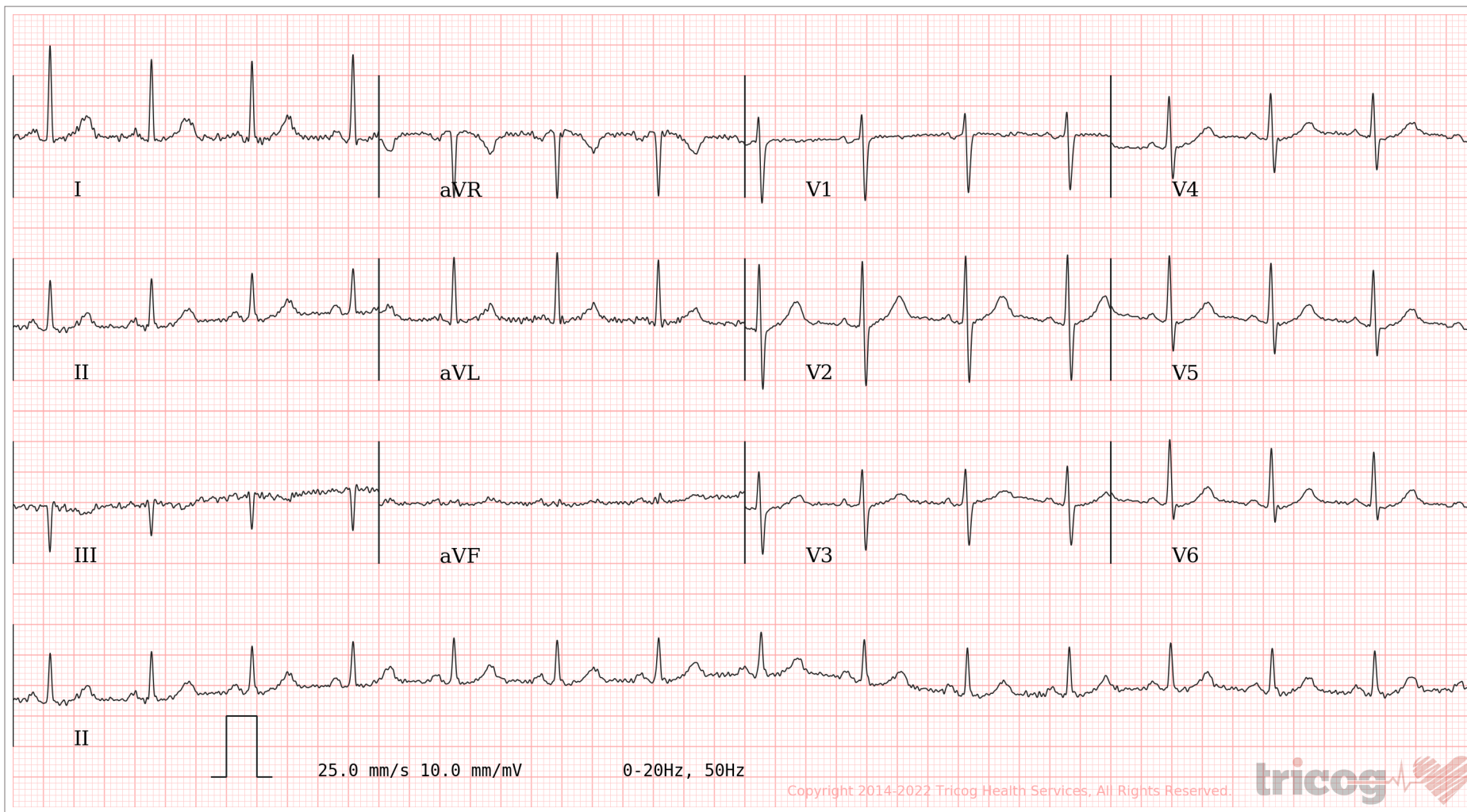

AR: 90bpm    VR: 90bpm    QRSD: 74ms    QT: 368ms    QTc: 450ms    PRI: 122ms    P-R-T: 32° 2° 11°

ECG Within Normal Limits: Sinus Rhythm, Normal Axis. Please correlate clinically.

AUTHORIZED BY

Dr. Charit  
MD, DM: Cardiology

63382

REPORTED BY

Dr Ponnambalam

47596

Disclaimer: Analysis in this report is based on ECG alone and should only be used as an adjunct to clinical history, symptoms and results of other invasive and non-invasive tests and must be interpreted by a qualified physician.