Siddhivinayak Hospital

Hosp. Reg. No.: TMC - Zone C - 386

INDUSTRIAL HEALTH SERVICES

Mr. Alok. Vinay Kumar. 14/10/2023

42/M.

No any major illness in past.

No any allergy to any medicine.

ECG. Norm.

B.p. 110/70.

~~No any surgery.~~

(Rt) cataract operated. 2020

Adv

Total. Chol. 218.

S.TG - 477.

Consult c physician for cholesterol.

Adv

Blood invst

- Cxr

Pt fit & he can perform his normal duties.

ECHOCARDIOGRAM

NAME	MR. ALOK VINAYKUMAR
AGE/SEX	42 YRS/M
REFERRED BY	SIDDHIVINAYAK HOSPITAL
DOCTOR	DR. ANANT MUNDE, DNB, DM (CARDIOLOGY)
DATE OF EXAMINATION	14/10/2023

2D/M-MODE ECHOCARDIOGRAPHY

VALVES:

MITRAL VALVE:
- **AML:** Normal
- **PML:** Normal
- **Sub-valvular deformity:** Absent

AORTIC VALVE: Normal
- **No. of cusps:** 3

PULMONARY VALVE: Normal
TRICUSPID VALVE: Normal

CHAMBERS:

LEFT ATRIUM: Normal
LEFT VENTRICLE: Normal
- **RWMA:** No
- **Contraction:** Normal

RIGHT ATRIUM: Normal
RIGHT VENTRICLE: Normal
- **RWMA:** No
- **Contraction:** Normal

GREAT VESSELS:
- **AORTA:** Normal
- **PULMONARY ARTERY:** Normal

SEPTAE:
- **IAS:** Intact
- **IVS:** Intact

CORONARIES: Proximal coronaries normal

CORONARY SINUS: Normal

VENACAVAE:
- **SVC:** Normal
- **IVC:** Normal and collapsing >20% with respiration

PULMONARY VEINS: Normal

PERICARDIUM: Normal

MEASUREMENTS:

AORTA		LEFT VENTRICLE STUDY		RIGHT VENTRICLE STUDY	
PARAMETER	OBSERVED VALUE	PARAMETER	OBSERVED VALUE	PARAMETER	OBSERVED VALUE
Aortic annulus	19 mm	Left atrium	36 mm	Right atrium	mm
Aortic sinus	mm	LVIDd	49.7 mm	RVd (Base)	mm
Sino-tubular junction	mm	LVIDs	31.5 mm	RVEF	%
Ascending aorta	mm	IVSd	7.4 mm	TAPSE	mm
Arch of aorta	mm	LVPWd	7.4 mm	MPA	mm
Desc. thoracic aorta	mm	LVEF	66 %	RVOT	mm
Abdominal aorta	mm	LVOT	mm	IVC	13.2 mm

ID: 15 Alok vinay kumar

Male Years 42Y/M

Req. No. :

B.P – 110/80

SPO2 95

PR – 93

14-10-2023 11:01:55 AM

HR	: 91	bpm
P	: 99	ms
PR	: 183	ms
QRS	: 81	ms
QT/QTcBz	: 347/428	ms
P/QRS/T	: 50/21/46	°
RV5/SV1	: 1.589/0.547	mV

Diagnosis Information: NSR

Sinus Rhythm

Normal ECG No specific ST-T changes

Adv - No active intervention required right Now

Report Confirmed by:

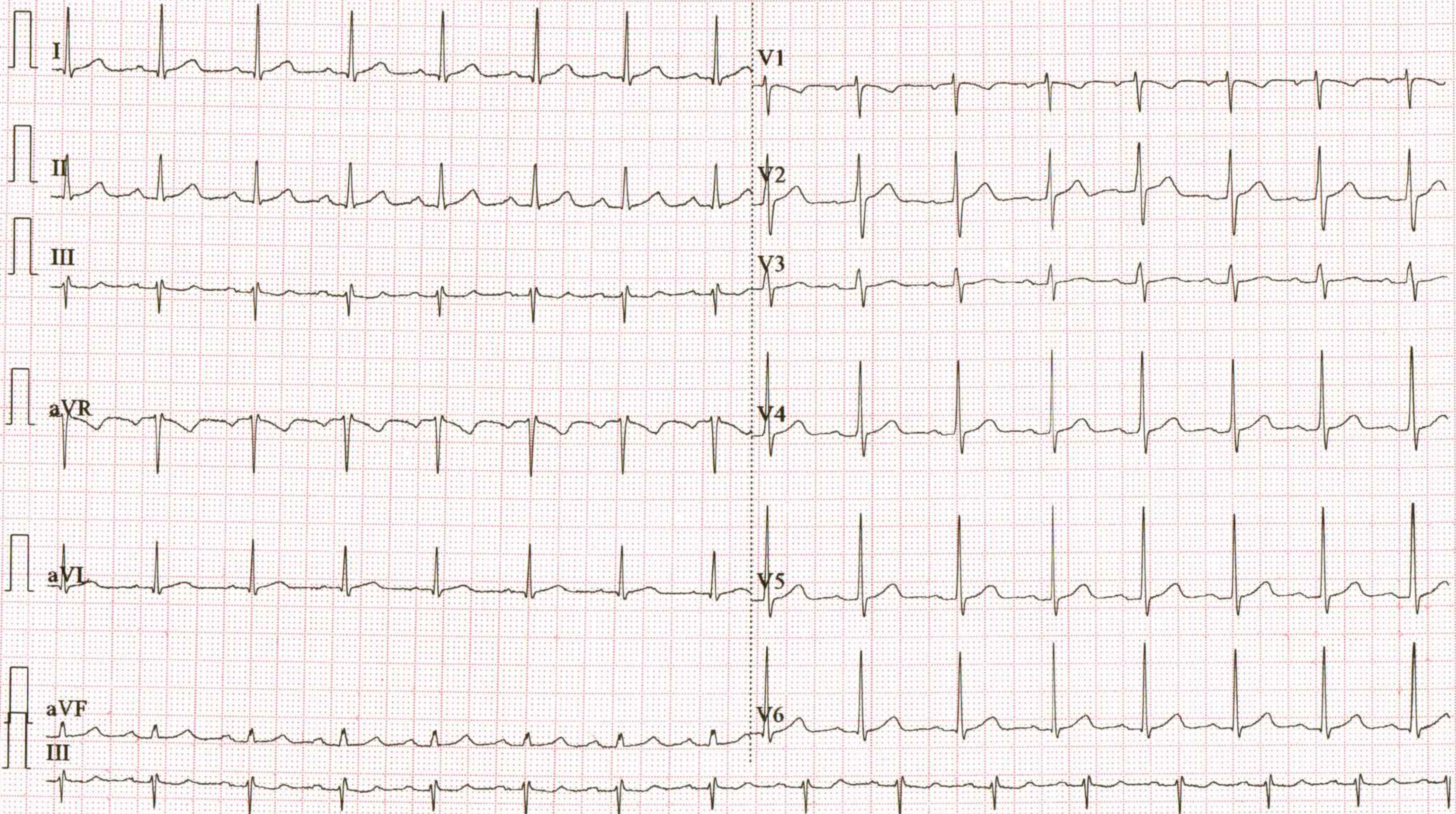

0.15~45Hz AC50 25mm/s 10mm/mV 2*5.0s+1r V2.21 SEMIP V1.92 Siddhivinayak Hospital

Name – Mr. Alok Vinaykumar	Age – 42 Y/M
Ref by Dr.- Siddhivinayak Hospital	Date 14/10/2023

USG ABDOMEN & PELVIS

Clinical details: - Routine

The Liver is normal in size and shows raised echogenicity. There is no obvious abnormal focal lesion seen. There is no IHBR dilatation seen in both the lobes of the liver.
The CBD and the Portal vein appear normal.
The Gall bladder is well distended & appears normal. No calculi or filling defects are seen. No evidence of Pericholecystic collection. The wall thickness is normal.

Right Kidney measures 11.5 x 4.5 cm & appears normal in shape and position. There is no evidence of hydronephrosis or any calculi seen. Cortico-medullary differentiation is maintained.

Left Kidney measures 11.4 x 4.9 cm & appears normal in shape and position. There is no evidence of hydronephrosis or any calculi seen. Cortico-medullary differentiation is maintained.

The Pancreas is normal in size & shows homogenous echopattern. It shows no focal lesion.
The Spleen is normal in size. With homogenous echotexture.
The urinary bladder is adequately distended and appears normal. There is no evidence of any obvious calculi or any mass lesion seen. Both Uretero-vesical junctions appear clear. No abnormal intraluminal lesion noted.

Prostate appears normal in size. The echotexture pattern is normal. There is no obvious focal lesion seen.
No free fluid or obvious lymphadenopathy is seen in abdomen and pelvis.

IMPRESSION:

- **Fatty liver.**

Adv.: Clinical and lab correlation.

DR. MOHAMMAD SOHAIB
MBBS; DMRE
CONSULTANT RADIOLOGIST

Note: The above report represents interpretation of various radiographic / sonographic shadows, and hence has its own limitations. This report has to be co-related clinic-pathologically by the referring / physician and it does NOT represent the sole diagnosis. Second opinion is always advisable.

Siddhivinayak Hospital
Imaging Department
Sonography | Colour Doppler | 3D / 4D USG

HELPLINE
022 - 2588 3531

Name – Mr. Alok Kumar	Age - 42 Y/M
Ref by Dr.- Siddhivinayak Hospital	Date – 14/10/2023

X- Ray chest (PA VIEW)

No obvious active parenchymal lesion seen in both lungs.

Cardiac and aortic shadows appear normal

No evidence of pleural of effusion is seen.

Both domes of diaphragm appear normal.

No obvious bony lesion is seen.

IMPRESSION:

- **No significant abnormality seen.**

Adv.: Clinical and lab correlation.

DR. MOHAMMAD SOHAIB
MBBS; DMRE
CONSULTANT RADIOLOGIST

Note: The above report represents interpretation of various radiographic / sonographic shadows, and hence has its own limitations. This report has to be co-related clinic-pathologically by the referring / physician and it does NOT represent the sole diagnosis.

Siddhivinayak Hospital

Hosp. Reg. No.: TMC - Zone C - 386

INDUSTRIAL HEALTH SERVICES

OPTHAL CHECK UP SCREENING

NAME OF EMPLOYEE ALOK VINAY KUMAR

AGE 42 **DATE -** 14.10.2023

Spects : With Glasses

	RT Eye	Lt Eye
NEAR	N/18	N/18
DISTANT	6/6	6/6
Color Blind Test	NORMAL	

SIDDHIVINAYAK HOSPITALS

COLOR - FLOW & DOPPLER ECHOCARDIOGRAPHY

NAME	MR. ALOK VINAYKUMAR
AGE/SEX	42 YRS/M
REFERRED BY	SIDDHIVINAYAK HOSPITAL
DOCTOR	DR. ANANT MUNDE, DNB, DM (CARDIOLOGY)
DATE OF EXAMINATION	14/10/2023

	MITRAL	TRICUSPID	AORTIC	PULMONARY
FLOW VELOCITY (m/s)			1.19	0.92
PPG (mmHg)				
MPG (mmHg)				
VALVE AREA (cm^2)				
DVI (ms)				
PR END DIASTOLIC VELOCITY (m/s)				
ACCELERATION/ DECELERATION TIME (ms)				
PHT (ms)				
VENA CONTRACTA (mm)				
REGURGITATION		TRJV= m/s PASP= mmHg		
E/A	1.5			
E/E'	7.0			

FINAL IMPRESSION: NORMAL STUDY

- No RWMA
- Normal LV systolic function (LVEF: 66 %)
- Good RV systolic function
- Normal diastolic function
- All cardiac valves are normal
- All cardiac chambers are normal
- IAS/IVS intact
- No pericardial effusion/ clot/vegetations

ADVICE: Nil

ECHOCARDIOGRAPHER:

Dr. ANANT MUNDE

INTERVENTIONAL CARDIOLOGIST

Dr. Anant Ramkishanrao Munde
MBBS, DNB, DM (Cardiology)
Reg. No. 2005021228

Dr. Smita Ranveer`s

Radiance

CLINICAL DIAGNOSTIC CENTRE
COMPLETE PATHOLOGICAL SOLUTION

Name	: **Mr. ALOKVINAY KUMAR**	**Collected On**	: **14/10/2023 10:26 am**
Lab ID.	: **170950**	**Received On**	: **14/10/2023 10:36 am**
Age/Sex	: **42 Years / Male**	**Reported On**	: **15/10/2023 6:30 pm**
Ref By	: **SIDDHIVINAYAK HOSPITAL CGHS /ESIS /**	**Report Status**	: **INTERIM**

*LIPID PROFILE

TEST NAME	RESULTS	UNIT	REFERENCE RANGE
TOTAL CHOLESTEROL (CHOLESTEROL OXIDASE,ESTERASE,PEROXIDASE)	**218.0**	mg/dL	Desirable blood cholesterol: - <200 mg/dl. Borderline high blood cholesterol: - 200 - 239 mg/dl. High blood cholesterol: - >239 mg/dl.
S.HDL CHOLESTEROL (DIRECT MEASURE - PEG)	46.0	mg/dL	Major risk factor for heart :<30 mg/dl. Negative risk factor for heart disease: >=80 mg/dl.
S. TRIGLYCERIDE (ENZYMATIC, END POINT)	**477.0**	mg/dL	Desirable level : <161 mg/dl. High :>= 161 - 199 mg/dl. Borderline High :200 - 499 mg/dl. Very high :>499mg/dl.
VLDL CHOLESTEROL (CALCULATED VALUE)	**95**	mg/dL	UPTO 40
S.LDL CHOLESTEROL (CALCULATED VALUE)	77	mg/dL	Optimal:<100 mg/dl. Near Optimal: 100 - 129 mg/dl. Borderline High: 130 - 159 mg/dl. High : 160 - 189mg/dl. Very high :>= 190 mg/dl.
LDL CHOL/HDL RATIO (CALCULATED VALUE)	1.67		UPTO 3.5
CHOL/HDL CHOL RATIO (CALCULATED VALUE)	4.74		<5.0

Above reference ranges are as per ADULT TREATMENT PANEL III recommendation by NCEP (May 2015).

Result relates to sample tested, Kindly correlate with clinical findings.

---------------- END OF REPORT ------------------

Checked By
pooja_jadhav

DR. SMITA RANVEER.
M.B.B.S.M.D. Pathology(Mum)
Consultant Histocytopathologist

Main Center :- 2-3, 'Silver Plaza' E.S.I.S. Hospital Road, Opp. Suryadarshan Tower, Thane (W)-400 604. ☎ +91 91363 56284
Collection Center 1 :- Dr. Ajay Vijay Singh, Clinic : Shop No. 19, Jupiter 3, Cosmos Regency CHS Ltd. Waghbil Road, G. B. Road, Thane (W)-400 615.
Collection Center 2 :- Dantazone, Shop No. 6, Wadhawa Elite Platina 19, Kolshet Road, Thane (W) ☎ : +91 91363 56284
E-mail : radiancediagnosticcentre@gmail.com • Web : www.radianceclinicaldiagnostic.com

Name	: Mr. ALOKVINAY KUMAR	Collected On	: 14/10/2023 10:26 am
Lab ID.	: 170950	Received On	: 14/10/2023 10:36 am
Age/Sex	: 42 Years / Male	Reported On	: 15/10/2023 6:30 pm
Ref By	: SIDDHIVINAYAK HOSPITAL CGHS /ESIS /	Report Status	: INTERIM

COMPLETE BLOOD COUNT

TEST NAME	RESULTS	UNIT	REFERENCE RANGE
HEMOGLOBIN	14.2	gm/dl	13 - 18
HEMATOCRIT (PCV)	42.6	%	42 - 52
RBC COUNT	5.12	x10^6/uL	4.70 - 6.50
MCV	83	fl	80 - 96
MCH	27.7	pg	27 - 33
MCHC	33	g/dl	33 - 36
RDW-CV	13.0	%	11.5 - 14.5
TOTAL LEUCOCYTE COUNT	7150	/cumm	4000 - 11000
DIFFERENTIAL COUNT			
NEUTROPHILS	59	%	40 - 80
LYMPHOCYTES	26	%	20 - 40
EOSINOPHILS	06	%	0 - 6
MONOCYTES	09	%	2 - 10
BASOPHILS	00	%	0 - 1
PLATELET COUNT	196000	/ cumm	150000 - 450000
MPV	**12.7**	fl	6.5 - 11.5
PDW	16.5	%	9.0 - 17.0
PCT	0.250	%	0.200 - 0.500
RBC MORPHOLOGY	Normocytic Normochromic		
WBC MORPHOLOGY	Normal		
PLATELETS ON SMEAR	Adequate		

Method : EDTA Whole Blood- Tests done on Automated Six Part Cell Counter.RBC and Platelet count by Electric Impedance ,WBC by SF Cube method and Differential by flow cytometry . Hemoglobin by Cyanide free reagent for hemoglobin test (Colorimetric Method).Rest are calculated parameters.

Result relates to sample tested, Kindly correlate with clinical findings.

---------------- END OF REPORT ------------------

Checked By
pooja_jadhav

DR. SMITA RANVEER.
M.B.B.S.M.D. Pathology(Mum)
Consultant Histocytopathologist

Dr. Smita Ranveer`s

Radiance

CLINICAL DIAGNOSTIC CENTRE

COMPLETE PATHOLOGICAL SOLUTION

Name	: Mr. ALOKVINAY KUMAR	Collected On	: 14/10/2023 10:26 am
Lab ID.	: 170950	Received On	: 14/10/2023 10:36 am
Age/Sex	: 42 Years / Male	Reported On	: 15/10/2023 6:30 pm
Ref By	: SIDDHIVINAYAK HOSPITAL CGHS /ESIS /	Report Status	: INTERIM

HEMATOLOGY

TEST NAME	RESULTS	UNIT	REFERENCE RANGE
ESR			
ESR	18	mm/1hr.	0 - 20

METHOD - WESTERGREN

Result relates to sample tested, Kindly correlate with clinical findings.

---------------- END OF REPORT ------------------

Checked By

pooja_jadhav

DR. SMITA RANVEER.
M.B.B.S.M.D. Pathology(Mum)
Consultant Histocytopathologist

Name	: Mr. ALOKVINAY KUMAR	Collected On	: 14/10/2023 10:26 am
Lab ID.	: 170950	Received On	: 14/10/2023 10:36 am
Age/Sex	: 42 Years / Male	Reported On	: 15/10/2023 6:30 pm
Ref By	: SIDDHIVINAYAK HOSPITAL CGHS /ESIS /	Report Status	: INTERIM

URINE ROUTINE EXAMINATION

TEST NAME	RESULTS	UNIT	REFERENCE RANGE
URINE ROUTINE EXAMINATION			
PHYSICAL EXAMINATION			
VOLUME	20 ml		
COLOUR	Pale Yellow	Text	Pale Yellow
APPEARANCE	Clear		CLEAR
CHEMICAL EXAMINATION			
REACTION	Acidic		Acidic
(methyl red and Bromothymol blue indicator)			
SP. GRAVITY	1.010		1.005 - 1.022
(Bromothymol blue indicator)			
PROTEIN	Absent		Absent
(Protein error of PH indicator)			
BLOOD	Absent		Absent
(Peroxidase Method)			
SUGAR	Absent		Absent
(GOD/POD)			
KETONES	Absent		Absent
(Acetoacetic acid)			
BILE SALT & PIGMENT	Absent		Absent
(Diazonium Salt)			
UROBILINOGEN	Absent		Normal
(Red azodye)			
LEUKOCYTES	Absent	Text	Absent
(pyrrole amino acid ester diazonium salt)			
NITRITE	Absent		Negative
(Diazonium compound With tetrahydrobenzo quinolin 3-phenol)			
MICROSCOPIC EXAMINATION			
RED BLOOD CELLS	Absent	Text	Absent
PUS CELLS	1-2	/ HPF	0 - 5
EPITHELIAL	0-2	/ HPF	0 - 5
CASTS	Absent		

Checked By
pooja_jadhav

DR. SMITA RANVEER.
M.B.B.S.M.D. Pathology(Mum)
Consultant Histocytopathologist

Main Center :- 2-3, 'Silver Plaza' E.S.I.S. Hospital Road, Opp. Suryadarshan Tower, Thane (W)-400 604. ☎ +91 91363 56284
Collection Center 1 :- Dr. Ajay Vijay Singh, Clinic : Shop No. 19, Jupiter 3, Cosmos Regency CHS Ltd. Waghbil Road, G. B. Road, Thane (W)-400 615.
Collection Center 2 :- Dantazone, Shop No. 6, Wadhawa Elite Platina 19, Kolshet Road, Thane (W) ☎ : +91 91363 56284
E-mail : radiancediagnosticcentre@gmail.com • Web : www.radianceclinicaldiagnostic.com

Dr. Smita Ranveer`s

Radiance

CLINICAL DIAGNOSTIC CENTRE

COMPLETE PATHOLOGICAL SOLUTION

Name	: **Mr. ALOKVINAY KUMAR**	**Collected On**	: **14/10/2023 10:26 am**
Lab ID.	: **170950**	**Received On**	: **14/10/2023 10:36 am**
Age/Sex	: **42 Years / Male**	**Reported On**	: **15/10/2023 6:30 pm**
Ref By	: **SIDDHIVINAYAK HOSPITAL CGHS /ESIS /**	**Report Status**	: **INTERIM**

* 1 7 0 9 5 0 *

URINE ROUTINE EXAMINATION

TEST NAME	RESULTS	UNIT	REFERENCE RANGE
CRYSTALS	Absent		
BACTERIA	Absent		Absent
YEAST CELLS	Absent		Absent
ANY OTHER FINDINGS	Absent		
REMARK	Result relates to sample tested. Kindly correlate with clinical findings.		

Result relates to sample tested, Kindly correlate with clinical findings.

---------------- END OF REPORT ------------------

Checked By

pooja_jadhav

DR. SMITA RANVEER.
M.B.B.S.M.D. Pathology(Mum)
Consultant Histocytopathologist

Main Center :- 2-3, 'Silver Plaza' E.S.I.S. Hospital Road, Opp. Suryadarshan Tower, Thane (W)-400 604. ☎ +91 91363 56284
Collection Center 1 :- Dr. Ajay Vijay Singh, Clinic : Shop No. 19, Jupiter 3, Cosmos Regency CHS Ltd. Waghbil Road, G. B. Road, Thane (W)-400 615.
Collection Center 2 :- Dantazone, Shop No. 6, Wadhawa Elite Platina 19, Kolshet Road, Thane (W) ☎ : +91 91363 56284
E-mail : radiancediagnosticcentre@gmail.com • Web : www.radianceclinicaldiagnostic.com

Name	: **Mr. ALOKVINAY KUMAR**	**Collected On**	: **14/10/2023 10:26 am**
Lab ID.	: **170950**	**Received On**	: **14/10/2023 10:36 am**
Age/Sex	: **42 Years / Male**	**Reported On**	: **15/10/2023 6:30 pm**
Ref By	: **SIDDHIVINAYAK HOSPITAL CGHS /ESIS /**	**Report Status**	: **INTERIM**

* 1 7 0 9 5 0 *

HAEMATOLOGY

TEST NAME	RESULTS	UNIT	REFERENCE RANGE
BLOOD GROUP			
SPECIMEN	WHOLE BLOOD EDTA & SERUM		
* ABO GROUP	'O'		
RH FACTOR	POSITIVE		

Method: Slide Agglutination and Tube Method (Forward grouping & Reverse grouping)

Result relates to sample tested, Kindly correlate with clinical findings.

---------------- END OF REPORT ------------------

Checked By
pooja_jadhav

DR. SMITA RANVEER.
M.B.B.S.M.D. Pathology(Mum)
Consultant Histocytopathologist

Main Center :- 2-3, 'Silver Plaza' E.S.I.S. Hospital Road, Opp. Suryadarshan Tower, Thane (W)-400 604. ☎ +91 91363 56284
Collection Center 1 :- Dr. Ajay Vijay Singh, Clinic : Shop No. 19, Jupiter 3, Cosmos Regency CHS Ltd. Waghbil Road, G. B. Road, Thane (W)-400 615.
Collection Center 2 :- Dantazone, Shop No. 6, Wadhawa Elite Platina 19, Kolshet Road, Thane (W) ☎ : +91 91363 56284
E-mail : radiancediagnosticcentre@gmail.com • Web : www.radianceclinicaldiagnostic.com

Name	: **Mr. ALOKVINAY KUMAR**	**Collected On**	: **14/10/2023 10:26 am**
Lab ID.	: **170950**	**Received On**	: **14/10/2023 10:36 am**
Age/Sex	: **42 Years / Male**	**Reported On**	: **15/10/2023 6:30 pm**
Ref By	: **SIDDHIVINAYAK HOSPITAL CGHS /ESIS /**	**Report Status**	: **INTERIM**

*BIOCHEMISTRY

TEST NAME	RESULTS	UNIT	REFERENCE RANGE
BLOOD UREA (Urease UV GLDH Kinetic)	31.6	mg/dL	19 - 45
BLOOD UREA NITROGEN (Calculated)	14.77	mg/dL	5 - 20
S. CREATININE (Enzymatic)	0.81	mg/dL	0.6 - 1.4
S. URIC ACID (Uricase)	**8.20**	mg/dL	3.5 - 7.2
S. SODIUM (ISE Direct Method)	138.0	mEq/L	137 - 145
S. POTASSIUM (ISE Direct Method)	4.27	mEq/L	3.5 - 5.1
S. CHLORIDE (ISE Direct Method)	103.4	mEq/L	98 - 110
S. PHOSPHORUS (Ammonium Molybdate)	4.30	mg/dL	2.5 - 4.5
S. CALCIUM (Arsenazo III)	9.30	mg/dL	8.6 - 10.2
PROTEIN (Biuret)	7.27	g/dl	6.4 - 8.3
S. ALBUMIN (BGC)	4.25	g/dl	3.2 - 4.6
S.GLOBULIN (Calculated)	3.02	g/dl	1.9 - 3.5
A/G RATIO calculated	1.41		0 - 2

NOTE — BIOCHEMISTRY TEST DONE ON FULLY AUTOMATED (EM 200) ANALYZER.

Result relates to sample tested, Kindly correlate with clinical findings.

---------------- END OF REPORT ------------------

Checked By
pooja_jadhav

DR. SMITA RANVEER.
M.B.B.S.M.D. Pathology(Mum)
Consultant Histocytopathologist

Main Center :- 2-3, 'Silver Plaza' E.S.I.S. Hospital Road, Opp. Suryadarshan Tower, Thane (W)-400 604. ☎ +91 91363 56284
Collection Center 1 :- Dr. Ajay Vijay Singh, Clinic : Shop No. 19, Jupiter 3, Cosmos Regency CHS Ltd. Waghbil Road, G. B. Road, Thane (W)-400 615.
Collection Center 2 :- Dantazone, Shop No. 6, Wadhawa Elite Platina 19, Kolshet Road, Thane (W) ☎ : +91 91363 56284
E-mail : radiancediagnosticcentre@gmail.com • Web : www.radianceclinicaldiagnostic.com

Name	: **Mr. ALOKVINAY KUMAR**	**Collected On**	: **14/10/2023 10:26 am**
Lab ID.	: **170950**	**Received On**	: **14/10/2023 10:36 am**
Age/Sex	: **42 Years / Male**	**Reported On**	: **15/10/2023 6:30 pm**
Ref By	: **SIDDHIVINAYAK HOSPITAL CGHS /ESIS /**	**Report Status**	: **INTERIM**

Peripheral smear examination

TEST NAME	RESULTS
SPECIMEN RECEIVED	Whole Blood EDTA
RBC	Normocytic Normochromic
WBC	Total leucocyte count is normal on smear. Neutrophils:59 % Lymphocytes:25 % Monocytes:10 % Eosinophils:06 % Basophils:00 %
PLATELET	Adequate on smear.
HEMOPARASITE	No parasite seen.

Result relates to sample tested, Kindly correlate with clinical findings.

---------------- END OF REPORT ------------------

Checked By
pooja_jadhav

DR. SMITA RANVEER.
M.B.B.S.M.D. Pathology(Mum)
Consultant Histocytopathologist

Name	: Mr. ALOKVINAY KUMAR	Collected On	: 14/10/2023 10:26 am
Lab ID.	: 170950	Received On	: 14/10/2023 10:36 am
Age/Sex	: 42 Years / Male	Reported On	: 15/10/2023 6:30 pm
Ref By	: SIDDHIVINAYAK HOSPITAL CGHS /ESIS /	Report Status	: INTERIM

LIVER FUNCTION TEST

TEST NAME	RESULTS	UNIT	REFERENCE RANGE
TOTAL BILLIRUBIN (Method-Diazo)	1.02	mg/dL	0.0 - 2.0
DIRECT BILLIRUBIN (Method-Diazo)	0.37	mg/dL	0.0 - 0.4
INDIRECT BILLIRUBIN Calculated	0.65	mg/dL	0 - 0.8
SGOT(AST) (UV without PSP)	19.6	U/L	0 - 37
SGPT(ALT) UV Kinetic Without PLP (P-L-P)	29.3	U/L	UP to 40
ALKALINE PHOSPHATASE (Method-ALP-AMP)	64.0	U/L	53 - 128
S. PROTIEN (Method-Biuret)	7.27	g/dl	6.4 - 8.3
S. ALBUMIN (Method-BCG)	4.25	g/dl	3.5 - 5.2
S. GLOBULIN Calculated	3.02	g/dl	1.90 - 3.50
A/G RATIO Calculated	1.41		0 - 2

Result relates to sample tested, Kindly correlate with clinical findings.

---------------- END OF REPORT ------------------

Checked By
pooja_jadhav

DR. SMITA RANVEER.
M.B.B.S.M.D. Pathology(Mum)
Consultant Histocytopathologist

Main Center :- 2-3, 'Silver Plaza' E.S.I.S. Hospital Road, Opp. Suryadarshan Tower, Thane (W)-400 604. ☎ +91 91363 56284
Collection Center 1 :- Dr. Ajay Vijay Singh, Clinic : Shop No. 19, Jupiter 3, Cosmos Regency CHS Ltd. Waghbil Road, G. B. Road, Thane (W)-400 615.
Collection Center 2 :- Dantazone, Shop No. 6, Wadhawa Elite Platina 19, Kolshet Road, Thane (W) ☎ : +91 91363 56284
E-mail : radiancediagnosticcentre@gmail.com • Web : www.radianceclinicaldiagnostic.com

Name	: **Mr. ALOKVINAY KUMAR**	**Collected On**	: **14/10/2023 10:26 am**
Lab ID.	: **170950**	**Received On**	: **14/10/2023 10:36 am**
Age/Sex	: **42 Years / Male**	**Reported On**	: **15/10/2023 6:30 pm**
Ref By	: **SIDDHIVINAYAK HOSPITAL CGHS /ESIS /**	**Report Status**	: **INTERIM**

BIOCHEMISTRY

TEST NAME	RESULTS	UNIT	REFERENCE RANGE
GAMMA GT	30.0	U/L	13 - 109
BLOOD GLUCOSE FASTING & PP			
BLOOD GLUCOSE FASTING	96.8	mg/dL	70 - 110
BLOOD GLUCOSE PP	119.6	mg/dL	70 - 140

Method (GOD-POD). DONE ON FULLY AUTOMATED ANALYSER (EM200).
1. Fasting is required (Except for water) for 8-10 hours before collection for fasting speciman. Last dinner should consist of bland diet.
2. Don't take insulin or oral hypoglycemic agent until after fasting blood sample has been drawn

INTERPRETATION
- Normal glucose tolerance : 70-110 mg/dl
- Impaired Fasting glucose (IFG) : 110-125 mg/dl
- Diabetes mellitus : >=126 mg/dl

POSTPRANDIAL/POST GLUCOSE (75 grams)
- Normal glucose tolerance : 70-139 mg/dl
- Impaired glucose tolerance : 140-199 mg/dl
- Diabetes mellitus : >=200 mg/dl

CRITERIA FOR DIAGNOSIS OF DIABETES MELLITUS
- Fasting plasma glucose >=126 mg/dl
- Classical symptoms +Random plasma glucose >=200 mg/dl
- Plasma glucose >=200 mg/dl (2 hrs after 75 grams of glucose)
- Glycosylated haemoglobin > 6.5%

***Any positive criteria should be tested on subsequent day with same or other criteria.

GLYCOCELATED HEMOGLOBIN (HBA1C)			
HBA1C (GLYCOSALATED HAEMOGLOBIN)	5.8	%	Hb A1c > 8 Action suggested < 7 Goal < 6 Non - diabetic level
AVERAGE BLOOD GLUCOSE (A. B. G.)	119.8	mg/dL	NON - DIABETIC : <=5.6 PRE - DIABETIC : 5.7 - 6.4 DIABETIC : >6.5
METHOD	Particle Enhanced Immunoturbidimetry		

Checked By
pooja_jadhav

DR. SMITA RANVEER.
M.B.B.S.M.D. Pathology(Mum)
Consultant Histocytopathologist

Main Center :- 2-3, 'Silver Plaza' E.S.I.S. Hospital Road, Opp. Suryadarshan Tower, Thane (W)-400 604. ☎ +91 91363 56284
Collection Center 1 :- Dr. Ajay Vijay Singh, Clinic : Shop No. 19, Jupiter 3, Cosmos Regency CHS Ltd. Waghbil Road, G. B. Road, Thane (W)-400 615.
Collection Center 2 :- Dantazone, Shop No. 6, Wadhawa Elite Platina 19, Kolshet Road, Thane (W) ☎ : +91 91363 56284
E-mail : radiancediagnosticcentre@gmail.com • Web : www.radianceclinicaldiagnostic.com

Name	: Mr. ALOKVINAY KUMAR	Collected On	: 14/10/2023 10:26 am
Lab ID.	: 170950	Received On	: 14/10/2023 10:36 am
Age/Sex	: 42 Years / Male	Reported On	: 15/10/2023 6:30 pm
Ref By	: SIDDHIVINAYAK HOSPITAL CGHS /ESIS /	Report Status	: INTERIM

BIOCHEMISTRY

TEST NAME	RESULTS	UNIT	REFERENCE RANGE

HbA1c : Glycosylated hemoglobin concentration is dependent on the average blood glucose concentration which is formed progressively and irreversibly over a period of time and is stable till the life of the RBC/erythrocytes.Average Blood Glucose (A.B.G) is calculated value from HbA1c : Glycosylated hemoglobin concentration in whole Blood.It indicates average blood sugar level over past three months.

Result relates to sample tested, Kindly correlate with clinical findings.

---------------- END OF REPORT ------------------

Checked By
pooja_jadhav

DR. SMITA RANVEER.
M.B.B.S.M.D. Pathology(Mum)
Consultant Histocytopathologist

Main Center :- 2-3, 'Silver Plaza' E.S.I.S. Hospital Road, Opp. Suryadarshan Tower, Thane (W)-400 604. ☎ +91 91363 56284
Collection Center 1 :- Dr. Ajay Vijay Singh, Clinic : Shop No. 19, Jupiter 3, Cosmos Regency CHS Ltd. Waghbil Road, G. B. Road, Thane (W)-400 615.
Collection Center 2 :- Dantazone, Shop No. 6, Wadhawa Elite Platina 19, Kolshet Road, Thane (W) ☎ : +91 91363 56284
E-mail : radiancediagnosticcentre@gmail.com • Web : www.radianceclinicaldiagnostic.com