



 
 Juran Chapra, Main Road  
 (Near Apex Hospital), Muzaffarpur  
 9334191831, 8936818153  
 Sunrise pathology2018@gmail.com

<b>PATIENT ID</b>	PTR-006248	<b>COLLECTED ON</b>	14-10-2023
<b>PATIENT NAME</b>	Mrs. MANDAVI KUMARI	<b>RECEIVED ON</b>	14-10-2023/
<b>AGE / SEX</b>	30 Year-Female	<b>REPORTING ON</b>	25-10-2023/11:50AM
<b>MOBILE NO.</b>		<b>BARCODE</b>	231014003
<b>SPECIMEN</b>			
<b>REF. BY</b>			
<b>REF. DOCTOR</b>	DR.SELF	<b>[COMPLETE BLOOD COUNT ]</b>	


TEST NAME	VALUE	UNITS	NORMAL RANGE
HEMOGLOBIN	11.4	g/dL	12.0-16.0
PCV	35.0	%	35.00 - 55.00
RED BLOOD CELLS	3.89	10 <sup>12</sup> /L	4.0-5.5
MCV (METHOD : Electrical Impedance)	89.97	fL	76.0-96.0
MCH (METHOD : CALCULATED)	29.31	pq	27.0-32.0
MCHC (METHOD : CALCULATED)	32.57	gm%	32.0-36.0
RED CELL DISTRIBUTION WIDTH	11.9	%	11.5-15.0
TOTAL LEUCOCYTES COUNT	4.6	X 10 <sup>3</sup> / uL	4-10.5
<b>DIFF. LYMPHO COUNT</b>		%	
NEUTROPHILLS.	62	%	40-75
LYMPHOCYTES.	33	%	20-40
MONOCYTES.	2	%	2-10
EOSNOPHILLS.	3	%	1-6
BASOPHILLS.	0	%	0.00 - 2.00
<b>ABSOLUTE COUNT</b>			
NEUTROPHILS – ABSOLUTE COUNT	2.85	X 10 <sup>3</sup> / uL	2.00 - 7.00
LYMPHOCYTES – ABSOLUTE COUNT	1.52	X 10 <sup>3</sup> / uL	1.00 - 3.00
MONOCYTES – ABSOLUTE COUNT	0.09	X 10 <sup>3</sup> / uL	0.20 - 1.00
EOSINOPHILS – ABSOLUTE COUNT	0.14	X 10 <sup>3</sup> / uL	0.00 - 0.50
BASOPHILS – ABSOLUTE COUNT	0.00	X 10 <sup>3</sup> / uL	0.00 - 0.10
PLATELATE COUNT	246	X 10 <sup>3</sup> / uL	150-450

If platelet count does not correlate clinically, it should be repeated with fresh sample, Platelet result is very sensitive to collection method, if blood does not flow freely out of vein due to any reason, it may give false result.

**\*PLEASE CORRELATE WITH CLINICAL CONDITIONS.**



**DR. V. TIWARI (MBBS, MD), LAB  
HEAD**



**DR. M.D. ALI MUZAFFAR  
MBBS, MD (PATH)  
CONSULTANT PATHOLOGIST.**

\* This test has been Processed at this Lab , . \*This test Results are to used for help in diagnosing medical disease



 


 Juran Chapra, Main Road  
 (Near Apex Hospital), Muzaffarpur  
 9334191831, 8936818153  
 Sunrisepathology2018@gmail.com

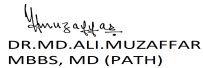
<b>PATIENT ID</b>	PTR-006248	<b>COLLECTED ON</b>	14-10-2023
<b>PATIENT NAME</b>	Mrs. MANDAVI KUMARI	<b>RECEIVED ON</b>	14-10-2023/
<b>AGE / SEX</b>	30 Year-Female	<b>REPORTING ON</b>	25-10-2023/11:50AM
<b>MOBILE NO.</b>		<b>BARCODE</b>	231014003
<b>SPECIMEN</b>			
<b>REF. BY</b>			
<b>REF DOCTOR</b>	DR. SELF	[EXAMINATION OF URINE ROUTINE]	

TEST NAME	VALUE	UNITS	NORMAL RANGE
<b>PHYSICAL .</b>			
QUANTITY	25	ml	
COLOUR.	Pale yellow		
APPEARANCE	Clear		CLEAR
SEDIMENT	Nil		ABSENT
SPECIFIC GRAVITY	1.015		1.01 - 1.030
<b>CHEMICAL.</b>			
REACTION PH	6.5		4.50 - 8.00
PROTEIN .	NOT DETECTED		NOT DETECTED
GLUCOSE	NOT DETECTED		NOT DETECTED
BLOOD	NOT DETECTED		NOT DETECTED
KETONE	NOT DETECTED		NOT DETECTED
NITRITE	NOT DETECTED		NOT DETECTED
BILIRUBIN	NOT DETECTED		NOT DETECTED
UROBILINOGEN	NOT DETECTED		NOT DETECTED
<b>MICROSCOPY .</b>			
PUS CELLS	1-2	/hpf	0-4/HPF
R.B.C.	NOT DETECTED	/hpf	
<b>EPITHELIAL CELLS</b>	2-3	/hpf	0-3/HPF
<b>CAST</b>	NOT DETECTED		NOT DETECTED
<b>CREASTAL</b>	NOT DETECTED		NOT DETECTED
<b>BACTERIA</b>	NOT DETECTED		NOT DETECTED
<b>OTHERS</b>	-		NOT DETECTED

\*PLEASE CORRELATE WITH CLINICAL CONDITIONS.



**DR. V. TIWARI (MBBS, MD), LAB  
HEAD**



**CONSULTANT PATHOLOGIST.**



 Juran Chapra, Main Road  
 (Near Apex Hospital), Muzaffarpur  
 9334191831, 8936818153  
 Sunrisepathology2018@gmail.com

<b>PATIENT ID</b>	PTR-006248	<b>COLLECTED ON</b>	14-10-2023	
<b>PATIENT NAME</b>	Mrs. MANDAVI KUMARI	<b>RECEIVED ON</b>	14-10-2023/	
<b>AGE / SEX</b>	30 Year-Female	<b>REPORTING ON</b>	25-10-2023/11:50AM	
<b>MOBILE NO.</b>		<b>BARCODE</b>	231014003	
<b>SPECIMEN</b>				
<b>REF. BY</b>				
<b>REFERRING DOCTOR</b>	DR.SELF	<b>VALUE</b>	<b>UNITS</b>	<b>NORMAL RANGE</b>



BLOOD GROUP				
BLOOD GROUP		"B"		
RH TITRATION		Positive		

**DR. V. TIWARI (MBBS, MD), LAB  
HEAD**

**DR. M.D. ALI MUZAFFAR  
MBBS, MD (PATH)  
CONSULTANT PATHOLOGIST.**


\* This test has been Processed at this Lab , . \*This test Results are to used for help in diagnosing medical disease



 
 Juran Chapra, Main Road  
 (Near Apex Hospital), Muzaffarpur  
 9334191831, 8936818153  
 Sunrisepathology2018@gmail.com

<b>PATIENT ID</b>	PTR-006248	<b>COLLECTED ON</b>	14-10-2023
<b>PATIENT NAME</b>	Mrs. MANDAVI KUMARI	<b>RECEIVED ON</b>	14-10-2023/
<b>AGE / SEX</b>	30 Year-Female	<b>REPORTING ON</b>	25-10-2023/11:50AM
<b>MOBILE NO.</b>		<b>BARCODE</b>	231014003
<b>SPECIMEN</b>			
<b>REF. BY</b>			
<b>REPORTING DOCTOR</b>	DR.SELF	<b>VALUE</b>	<b>UNITS</b> <b>NORMAL RANGE</b>

REPORTING DOCTOR	DR.SELF	VALUE	UNITS	NORMAL RANGE
STOOL EXAMINATION ROUTINE				
COLOUR		Yellowish		
Form and Consistency		Semi Solid		Semi Solid
mucus		Absent		ABSENT
VISIBLE BLOOD		Absent		ABSENT
REACTION		Alkaline		ALKALINE
PUS CELLS		0-1	/hpf	0-5
RBC		NOT DETECTED	/hpf	NOT DETECTED
CYSTS		NOT SEEN		NOT SEEN
Occult Blood		-		NOT SEEN
OTHER OBSERVATIONS		-		NOT SEEN
OVA		NOT SEEN		NOT SEEN
REDUCING SUGAR		NOT DETECTED		NOT DETECTED
UNDIGESTED FOOD PARTICLES		Present		



**DR. V. TIWARI (MBBS, MD), LAB  
HEAD**



DR. M.D. ALI MUZAFFAR  
MBBS, MD (PATH)

**CONSULTANT PATHOLOGIST.**



 Juran Chapra, Main Road  
(Near Apex Hospital), Muzaffarpur

 9334191831, 8936818153

 Sunrisepathology2018@gmail.com


<b>PATIENT ID</b>	PTR-006248	<b>COLLECTED ON</b>	14-10-2023	
<b>PATIENT NAME</b>	Mrs. MANDAVI KUMARI	<b>RECEIVED ON</b>	14-10-2023/	
<b>AGE / SEX</b>	30 Year-Female	<b>REPORTING ON</b>	25-10-2023/11:50AM	
<b>MOBILE NO.</b>		<b>BARCODE</b>	231014003	
<b>SPECIMEN</b>				
<b>REF. BY</b>				
<b>TESTING DOCTOR</b>	DR.SELF	<b>VALUE</b>	<b>UNITS</b>	<b>NORMAL RANGE</b>
ERYTHROCYTE SEDIMENTATION RATE		9	mm / hr	0 - 20

**COMMENTS :-**


An ESR does not specifically diagnose any diseases, but it can provide information about whether or not there is inflammation in your body.

If your results are not in the normal range, it doesn't necessarily mean you have a medical condition that requires treatment. A moderate ESR may indicate pregnancy, menstruation, or anemia, rather than an inflammatory disease. Certain medicines and supplements can also affect your results. These include birth control, contraceptives, aspirin, cortisone, and vitamin A. Be sure to tell your health care provider about any drugs or supplements you are taking.

**(METHOD : DONE BY AUTOMETED ESR ANYLAZER )**



**DR. V. TIWARI (MBBS, MD), LAB  
HEAD**




DR. M.D. ALI MUZAFFAR  
MBBS, MD (PATH)

**CONSULTANT PATHOLOGIST.**



 Juran Chapra, Main Road  
(Near Apex Hospital), Muzaffarpur  
 9334191831, 8936818153  
 Sunrise pathology2018@gmail.com

<b>PATIENT ID</b>	PTR-006248	<b>COLLECTED ON</b>	14-10-2023	
<b>PATIENT NAME</b>	Mrs. MANDAVI KUMARI	<b>RECEIVED ON</b>	14-10-2023/	
<b>AGE / SEX</b>	30 Year-Female	<b>REPORTING ON</b>	25-10-2023/11:50AM	
<b>MOBILE NO.</b>		<b>BARCODE</b>	231014003	
<b>SPECIMEN</b>				
<b>REF. BY</b>				
<b>REPORTING DOCTOR</b>	DR.SELF	<b>VALUE</b>	<b>UNITS</b>	<b>NORMAL RANGE</b>
BLOOD GLUCOSE (F)		96	mg/dL	70.00 - 110.00
(METHOD : PHOTOMETRY )				

  
**DR. V. TIWARI (MBBS, MD), LAB  
HEAD**

  
DR. M.D. ALI MUZAFFAR  
MBBS, MD (PATH)  
**CONSULTANT PATHOLOGIST.**

\* This test has been Processed at this Lab , . \* This test Results are to used for help in diagnosing medical disease



Juran Chapra, Main Road  
(Near Apex Hospital), Muzaffarpur



9334191831, 8936818153



Sunrisepathology2018@gmail.com

<b>PATIENT ID</b>	PTR-006248	<b>COLLECTED ON</b>	14-10-2023	
<b>PATIENT NAME</b>	Mrs. MANDAVI KUMARI	<b>RECEIVED ON</b>	14-10-2023/	
<b>AGE / SEX</b>	30 Year-Female	<b>REPORTING ON</b>	25-10-2023/11:50AM	
<b>MOBILE NO.</b>		<b>BARCODE</b>	231014003	
<b>SPECIMEN</b>				
<b>REF. BY</b>				
<b>REFERRING DOCTOR</b>	DR.SELF	<b>VALUE</b>	<b>UNITS</b>	<b>NORMAL RANGE</b>
BLOOD UREA		20	mg/dl	10.00 - 45.00

**DR. V. TIWARI (MBBS, MD), LAB  
HEAD**

DR. M.D. ALI MUZAFFAR  
MBBS, MD (PATH)

**CONSULTANT PATHOLOGIST.**

\* This test has been Processed at this Lab , . \* This test Results are to used for help in diagnosing medical disease



 Juran Chapra, Main Road  
(Near Apex Hospital), Muzaffarpur  
 9334191831, 8936818153  
 Sunrisepathology2018@gmail.com

<b>PATIENT ID</b>	PTR-006248	<b>COLLECTED ON</b>	14-10-2023	
<b>PATIENT NAME</b>	Mrs. MANDAVI KUMARI	<b>RECEIVED ON</b>	14-10-2023/	
<b>AGE / SEX</b>	30 Year-Female	<b>REPORTING ON</b>	25-10-2023/11:50AM	
<b>MOBILE NO.</b>		<b>BARCODE</b>	231014003	
<b>SPECIMEN</b>				
<b>REF. BY</b>				
<b>REPORTING DOCTOR</b>	DR.SELF	<b>VALUE</b>	<b>UNITS</b>	<b>NORMAL RANGE</b>

SERUM CREATININE	0.73	mg/dl	0.50-1.40
------------------	------	-------	-----------

(METHOD : PHOTOMETRY )

**DR. V. TIWARI (MBBS, MD), LAB  
HEAD**

**DR. M.D. ALI MUZAFFAR  
MBBS, MD (PATH)  
CONSULTANT PATHOLOGIST.**

\* This test has been Processed at this Lab , . \*This test Results are to used for help in diagnosing medical disease





📍 Juran Chapra, Main Road  
(Near Apex Hospital), Muzaffarpur  
☎ 9334191831, 8936818153  
✉ Sunrisepathology2018@gmail.com

<b>PATIENT ID</b>	PTR-006248	<b>COLLECTED ON</b>	14-10-2023	
<b>PATIENT NAME</b>	Mrs. MANDAVI KUMARI	<b>RECEIVED ON</b>	14-10-2023/	
<b>AGE / SEX</b>	30 Year-Female	<b>REPORTING ON</b>	25-10-2023/11:50AM	
<b>MOBILE NO.</b>		<b>BARCODE</b>	231014003	
<b>SPECIMEN</b>				
<b>REF. BY</b>				
<b>REFERRING DOCTOR</b>	DR.SELF	<b>VALUE</b>	<b>UNITS</b>	<b>NORMAL RANGE</b>
SGPT		28	U/l	0 - 45

  
**DR. V. TIWARI (MBBS, MD), LAB  
HEAD**

  
DR. M.D. ALI MUZAFFAR  
MBBS, MD (PATH)  
**CONSULTANT PATHOLOGIST.**

\* This test has been Processed at this Lab , . \*This test Results are to used for help in diagnosing medical disease



 Juran Chapra, Main Road  
(Near Apex Hospital), Muzaffarpur  
 9334191831, 8936818153  
 Sunrisepathology2018@gmail.com

<b>PATIENT ID</b>	PTR-006248	<b>COLLECTED ON</b>	14-10-2023	
<b>PATIENT NAME</b>	Mrs. MANDAVI KUMARI	<b>RECEIVED ON</b>	14-10-2023/	
<b>AGE / SEX</b>	30 Year-Female	<b>REPORTING ON</b>	25-10-2023/11:50AM	
<b>MOBILE NO.</b>		<b>BARCODE</b>	231014003	
<b>SPECIMEN</b>				
<b>REF. BY</b>				
<b>TESTING DOCTOR</b>	DR.SELF	<b>VALUE</b>	<b>UNITS</b>	<b>NORMAL RANGE</b>
TOTAL CHOLESTEROL		104	mg/dl	50 - 200

\*PLEASE CORRELATE WITH CLINICAL CONDITIONS.  
(METHOD : PHOTOMETRY )

**DR. V. TIWARI (MBBS, MD), LAB  
HEAD**

DR. M.D. ALI MUZAFFAR  
MBBS, MD (PATH)

**CONSULTANT PATHOLOGIST.**

\* This test has been Processed at this Lab , . \*This test Results are to used for help in diagnosing medical disease

# SUNRISE PATHOLOGY ECG report

ID : 20231014125829 HR : 97 bpm  
Name : MANDAVI KUMARI PR : 150 ms  
Gender : F QRS : 74 ms  
Age : 31 Years QT/QTc : 336/401 ms  
Dept : P/QRS/T : 54/43/40 °  
Bed No. : RV5/SV1 : 0.907/0.380 mv  
RV5+SV1 : 1.287 mv

<<Interpretations >>  
Sinus rhythm  
Normal ECG

Confirm and sign:

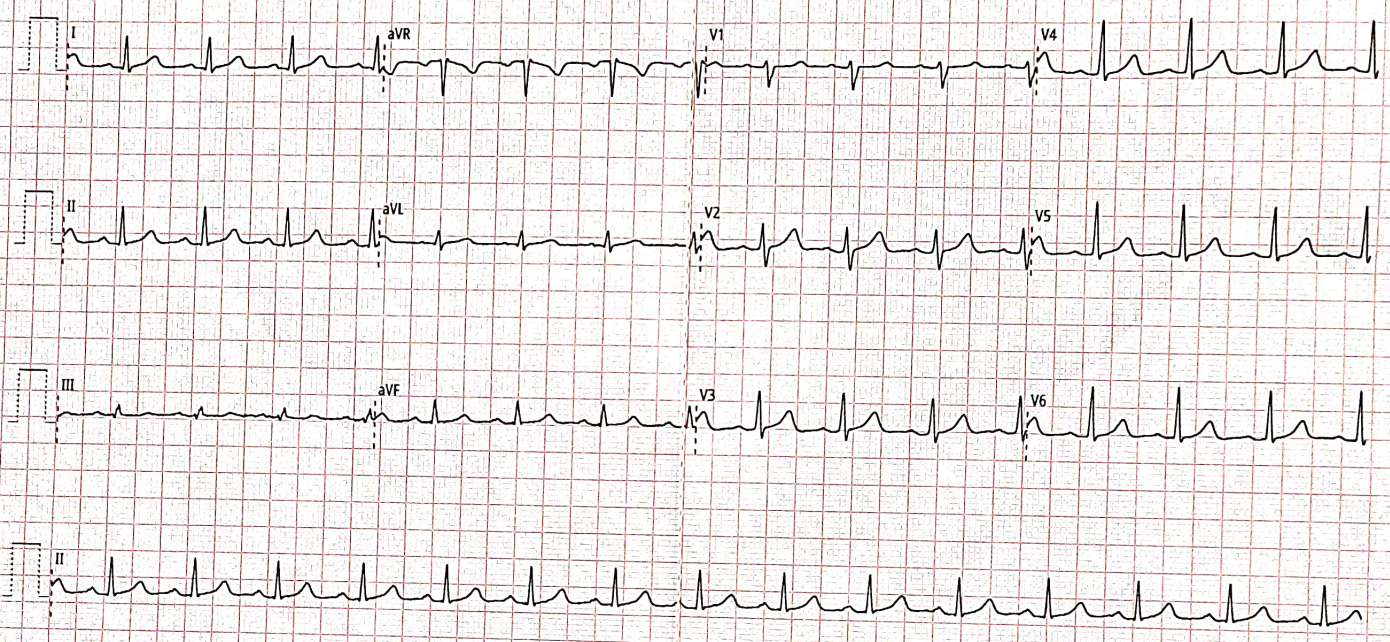

0.3Hz - 35Hz - AC 50Hz - 25mm/s - 10mm/mv - ECG-12S 1.0.25 Simultaneous

Examination time - 2023-10-14 12:59:49

**MAA DIGITAL X-RAY E.E.G&E.C.G**  
**CENTAR JURAN CHHAPRA ROD NO 2**  
**OPP.K.D.K.M.HOSPITALMUZAFFARPUR**

Name: MRS. MANDAVI KUMARI	AGE/Sex: 31YRS/F
Ref By: DR.SELF	Date:14/10/23

**DIGITAL RADIOGRAPH CHEST PA VIEW**

**REPORT:**

Minimal lung infiltrations are noted in right lower zone.

Bilateral hila are clear

Trachea in central.

Cardiac shadow is within normal limit.

Both the CP angle are clear.

Both the domes of diaphragm are normal in contour and position.

Soft tissue and bony cage appears normal.

**IMPRESSION:-**

Minimal lung infiltration.....Infective etiology.

**ADV:-** Kindly Review with clinical findings.



DR. ABHISHEK JAISWAL  
MBBS (BMC, BANGALORE)  
MD. RADIODIAGNOSIS (G.S.V.M. KANPUR)  
Ex. SENIOR RESIDENT (AIIMS NEW DELHI)  
Reg No: 78896

**Disclaimer:**

It is an online interpretation of medical imaging based on clinical data. All modern machines/procedures have their own limitation. If there is any clinical discrepancy, this investigation may be repeated or reassessed by other tests. Patient's identification in online reporting is not established, so in no way can this report be utilized for any medico legal purpose. In case of any discrepancy due to typing error or machinery error please get it rectified immediately. For Any Query please call us at +91-9569874264, +0532-4034840



**IAS**

ACCREDITED™  
Management Systems  
Certification Body  
MSCB-174



Juran Chapra, Main Road  
(Near Apex Hospital), Muzaffarpur

9334191831, 8936818153

sunrisepathology2018@gmail.com

Reg. No.: 700 / ISO 9001:2015

### MEDICAL FITNESS CERTIFICATE

(To be signed by a registered medical practitioner holding a Medical degree)

This is to certify that Mr./Ms\*. MANDAVI KUMARI son/daughter of  
Shri \_\_\_\_\_ of aged 30 years. Based on the examination, I certify  
that he/she is in good mental and physical health and is free from any physical  
defects such a deafness, colour blindness, and any chronic or contagious diseases.

Signature of the Candidate: \_\_\_\_\_ .

Place:

Date:

Dr. MD. Ali Muzffar  
M.D. Path.  
Reg. No. -34765

Dr.MD.Ali.Muzaffar

MD.Path.  
Name & Signature of the Medical Officer

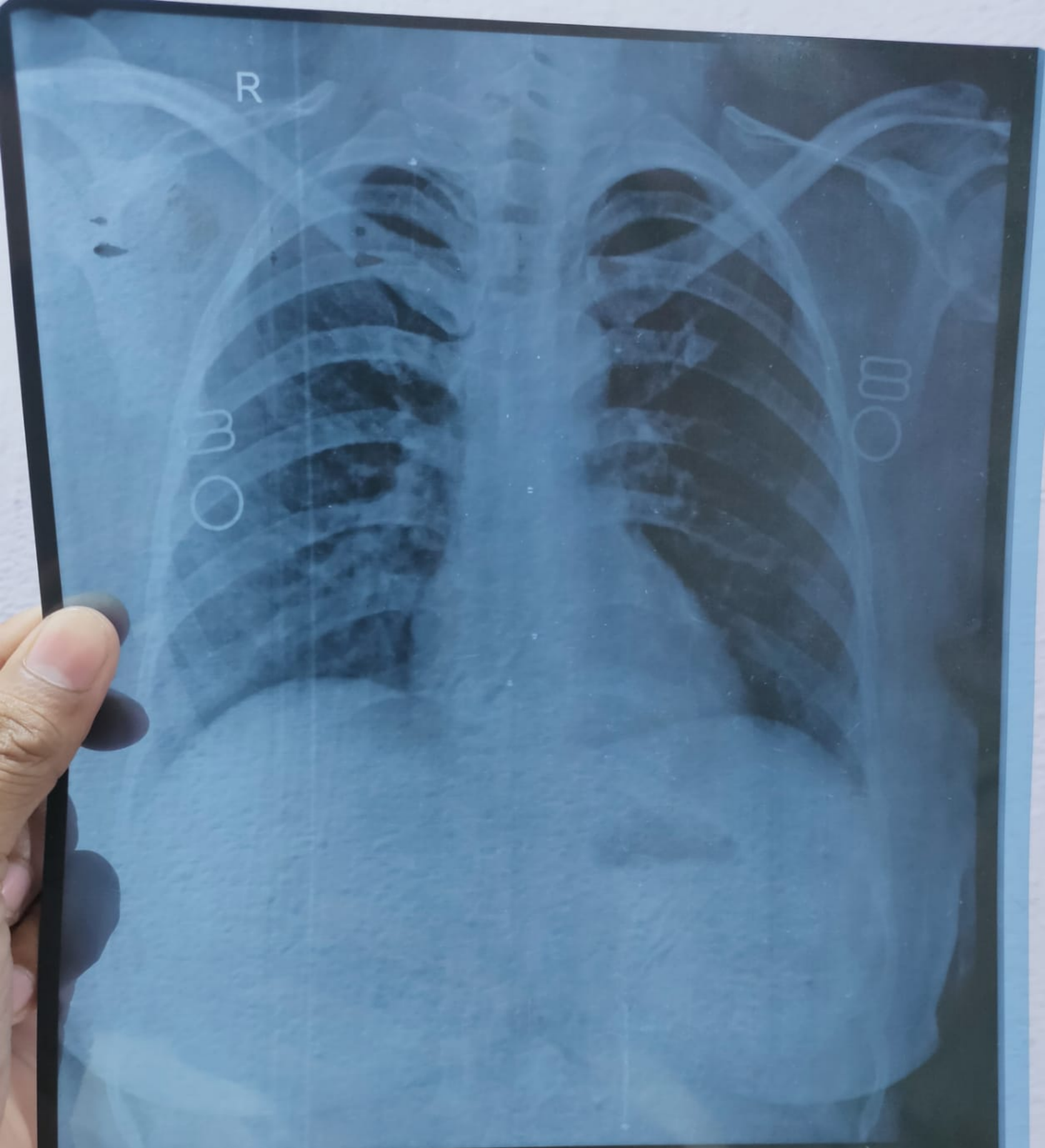

23101400305 MANDAVI KUMARI 31Y CHEST PA DR.SELF  
MA DIGITAL X-RAY EEG & ECG CENTER

F