PRATIKBHAI PARMAR
39 Years Male

17-Feb-24 9:59:08 AM

Rate 99

PR 124
QRSD 102
QT 352
QTc 452

--AXIS--
P 54
QRS 71
T 52
12 Lead; Standard Placement

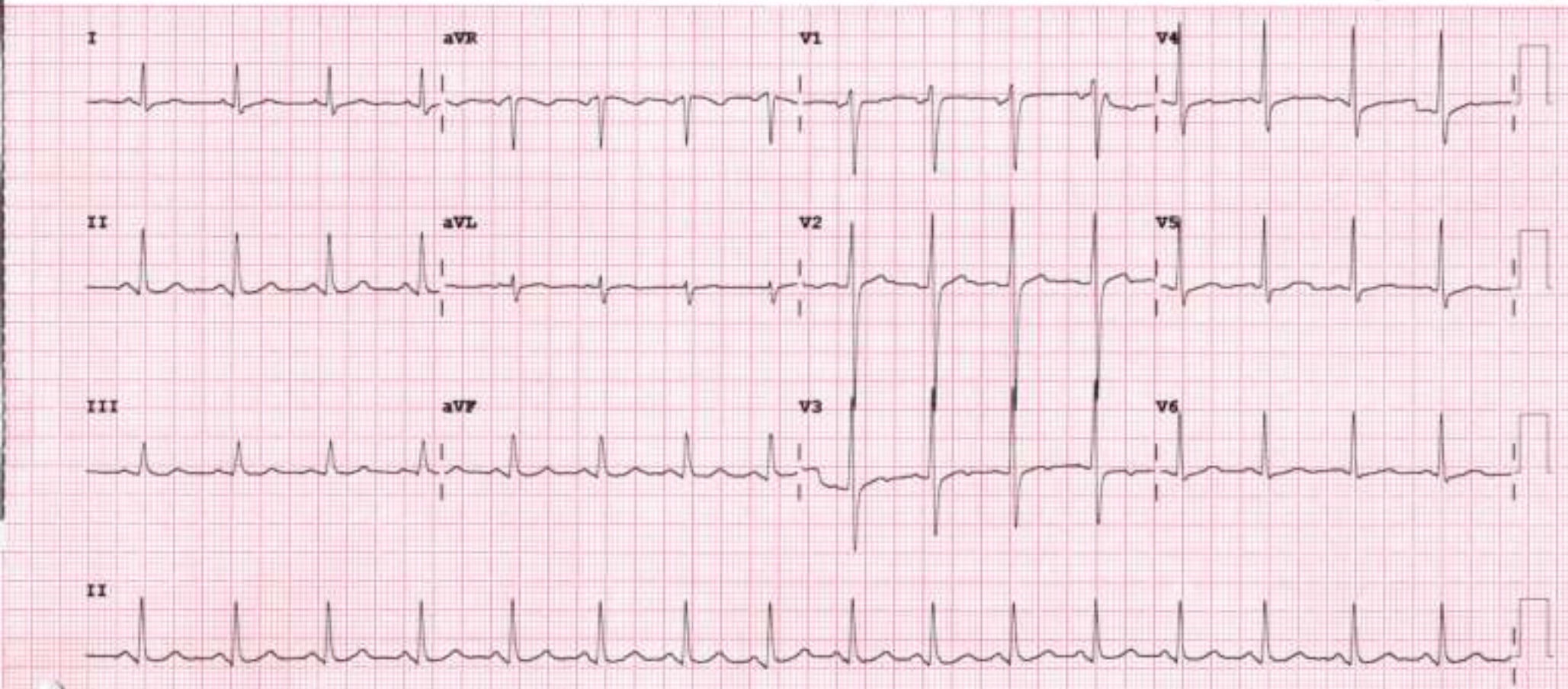

Device: Speed: 25 mm/sec Limb: 10 mm/mV Chest: 10.0 mm/mV F 50~ 0.50-150 Hz W PH09 P?

Savita
Superspeciality Hospital
(A Unit of Solace Healthcare Pvt. Ltd.)
Parivar Char Rasta, Waghodia-Dabhoi Ring Road, Vadodara-390019
0265-2578844 / 2578849 63596 88442
mh@savitahospital.com savitahospital.com

2D-ECHOCARDIOGRAPHY AND COLOR DOPPLER REPORT

NAME: PRATIKKUMAR PARMAR **AGE/SEX: 39 YRS/MALE**

DATE: 17/02/2024 **REF BY: DIRECT**

OBSERVATION:

- NORMAL LV SIZE AND NORMAL LV SYSTOLIC FUNCTION. LVEF = 60% (VISUAL).
- NO RWMA AT REST.
- MILD CONCENTRIC LEFT VENTRICULAR HYPERTROPHY.
- GRADE I LV DIASTOLIC DYSFUNCTION.
- TRIVIAL MR. NO MS.
- NO AR. NO AS.
- TRIVIAL TR. NO PAH.
- NORMAL SIZED LA, RA & RV WITH NORMAL RV SYSTOLIC FUNCTION.
- NORMAL SIZED MPA, RPA & LPA.
- INTACT IAS & IVS.
- NO E/O INTRACARDIAC CLOT/VEGETATION/PE.
- NORMAL IVC.
- NORMAL PERICARDIUM.

LA: 27MM **AO: 31MM** **IVS: 14/19MM** **LVPW: 13/17MM** **LVID: 39/19MM**

CONCLUSION:

- **MILD CONCENTRIC LEFT VENTRICULAR HYPERTROPHY**
- **NORMAL LV/RV SIZE AND SYSTOLIC FUNCTION.**
- **NO RWMA AT REST.**
- **LVEF = 60% (VISUAL).**

DR.NIRAV BHALANI
[CARDIOLOGIST]

DR.ARVIND SHARMA
[CARDIOLOGIST]

Savita
Superspeciality Hospital
(A Unit of Solace Healthcare Pvt. Ltd.)
Parivar Char Rasta, Waghodia-Dabhoi Ring Road, Vadodara-390019
0265-2578844 / 2578849 63596 88442
mh@savitahospital.com savitahospital.com

PATIENT NAME: PRATIKKUMAR S. PARMAR	
AGE/SEX: 39Y/M	DATE:17 February 2024

ULTRASOUND OF ABDOMEN & PELVIS

LIVER appears normal in size and shows normal parenchymal echogenicity. No evidence of focal lesion.
No evidence of dilated IHBR or portal vein. CBD appears normal.

GALL BLADDER is distended. No e/o wall thickening, pericholecystic edema or calculus within.

VISUALIZED PART OF PANCREAS appears normal. MPD is WNL.

SPLEEN appears normal in size and shows normal parenchymal echogenicity. No evidence of focal lesion.

BOTH KIDNEYS appear normal in size and position.
Show normal cortical echogenicity. Corticomedullary differentiation is maintained.
No calculus or hydronephrosis on either side.

URINARY BLADDER is full. Mucosal surface appears smooth with no e/o obvious wall thickening or calculus within.

PROSTATE appears normal in size (16.6 cc). No evidence of focal lesion noted.

BOWEL LOOPS appear normal and show normal peristalsis
No evidence of LYMPHADENOPATHY noted.
No evidence of ASCITES or PLEURAL EFFUSION noted.

IMPRESSION:

- **NO SIGNIFICANT ABNORMALITY NOTED IN PRESENT SCAN.**

DR HARIKRUSHNA PATEL (MD)
CONSULTANT RADIOLOGIST
Not all pathologies can be detected on ultrasound in each scan. Further radiographic evaluation is suggested if required.

Savita
Superspeciality Hospital
(A Unit of Solace Healthcare Pvt. Ltd.)
Parivar Char Rasta, Waghodia-Dabhoi Ring Road, Vadodara-390019
0265-2578844 / 2578849 63596 88442
mh@savitahospital.com savitahospital.com

PATIENT NAME: PRATIKKUMAR S. PARMAR	
AGE/SEX: 39Y/M	DATE:17 February 2024

CHEST X-RAY (PA)

Both lung fields appear normal.

Both hila appear normal

Bilateral costo-phrenic angles appear grossly clear

Mediastinum and cardiac shadow appear normal

Bony thorax appears unremarkable

No evidence of free gas under domes of diaphragm

IMPRESSION:

- **NO SIGNFICANT ABNORMALITY NOTED IN LUNG FIELDS**
- **NORMAL CARDIAC SHADOW**

DR HARIKRUSHNA PATEL (MD)
CONSULTANT RADIOLOGIST

Not all pathologies can be detected on ultrasound in each scan. Further radiographic evaluation is suggested if required.

Savita
Superspeciality Hospital
(A Unit of Solace Healthcare Pvt. Ltd.)
Parivar Char Rasta, Waghodia-Dabhoi Ring Road, Vadodara-390019
0265-2578844 / 2578849 63596 88442
mh@savitahospital.com savitahospital.com

Patient Name :	Pratikkumar Sardarbhai Parmar	**Sample No. :**	20240213231
Patient ID :	2022080412 2	**Visit No. :**	OPD20240225967
Age / Sex :	36y 5m/Male	**Coll. Date :**	17/02/2024 09:13
Consultant :	DR SAURABH JAIN	**S. Coll. Date :**	17/02/2024 09:30
Ward :	-	**Report Date :**	17/02/2024 14:36

CBC, ESR

Investigation	Result	Normal Value
Hemoglobin :	15 gm/dl	13.5 to 18.0 gm/dl
P.C.V. :	46.2 %	42.0 to 52.0 %
M.C.V. :	92.2 fL	78 to 100 fL
M.C.H. :	29.9 pg	27 to 31 pg
M.C.H.C. :	32.5 g/dl	32 to 36 g/dl
RDW :	13 %	11.5 to 14.0 %
RBC Count :	5.01* X 10^6/ cumm	4.7 to 6.0 X 10^6/ cumm
Polymorphs :	67 %	38 to 70 %
Lymphocytes :	31 %	15 to 48 %
Eosinophils :	1 %	0 to 6 %
Monocytes :	1 % [L]	3 to 11 %
Total :	100	< 100 > 100
WBC Count :	7800 /cmm	4000 to 10000 /cmm
Platelets Count :	298000 / cmm	1,50,000 to 4,50,000 /cmm
ESR - After One Hour :	8 mm/hr	1 to 13 mm/hr

Dr.Mehul Desai
M.B.D.C.P
Reg.No.G-9521

Savita
Superspeciality Hospital
(A Unit of Solace Healthcare Pvt. Ltd.)
Parivar Char Rasta, Waghodia-Dabhoi Ring Road, Vadodara-390019
0265-2578844 / 2578849 63596 88442
mh@savitahospital.com savitahospital.com

Patient Name :	Pratikkumar Sardarbhai Parmar	**Sample No. :**	20240213231
Patient ID :	20220804122	**Visit No. :**	OPD20240225967
Age / Sex :	39y 5m/Male	**Call. Date :**	17/02/2024 09:13
Consultant :	DR SAURABH JAIN	**S. Coll. Date :**	17/02/2024 09:31
Ward :	-	**Report Date :**	17/02/2024 14:36

Blood Group

Investigation	Result	Normal Value
BLOOD GROUP :		
ABO	B	
Rh	Positive	

RENAL FUNCTION TEST

Investigation	Result	Normal Value
Creatinine :	1 mg/dl	0.6 - 1.4 mg/dl
Urea :	25 mg/ dl	13 - 45 mg/dl
Uric Acid :	5.2 mg/dl	3.5 - 7.2 mg/dl
Calcium :	9 mg/dl	8.5 - 10.5
Phosphorus :	5.2 mg/dl	1.5 - 6.8

Dr.Mehul Desai
M.B.D.C.P
Reg.No.G-9521

Savita
Superspeciality Hospital
(A Unit of Solace Healthcare Pvt. Ltd.)
Parivar Char Rasta, Waghodia-Dabhoi Ring Road, Vadodara-390019
0265-2578844 / 2578849 63596 88442
mh@savitahospital.com savitahospital.com

Patient Name :	Pratikkumar Sardarbhai Parmar	**Sample No. :**	20240213231
Patient ID :	20220804122	**Visit No. :**	OPD20240225967
Age / Sex :	39y 5m/Male	**Coll. Date :**	17/02/2024 09:13
Consultant :	DR SAURABH JAIN	**S. Coll. Date :**	17/02/2024 09:31
Ward :	-	**Report Date :**	17/02/2024 14:36

FBS & PPBS

Investigation	Result	Normal Value
Blood Sugar (FBS) :	80 mg/dl	74 - 100 mg/dl
Urine Sugar (FUS) :	Nil	
Blood Sugar (PP2BS) :	103 mg/dl	70 to 120 mg/dl
Urine Sugar (PP2US) :	Nil	

HBA1C

Investigation	Result	Normal Value
Glycosylated Hb :	5.8 %	Near Normal Glycemia : 6 to 7 Excellent Control : 7 to 8 Good Control : 8 to 9 Fair Control : 9 to 10 Poor Control : > 10
Average Plasma Glucose of Last 3 Months :	119.76	

Dr.Mehul Desai
M.B.D.C.P
Reg.No.G-9521

Savita
Superspeciality Hospital
(A Unit of Solace Healthcare Pvt. Ltd.)
Parivar Char Rasta, Waghodia-Dabhoi Ring Road, Vadodara-390019
0265-2578844 / 2578849 63596 88442
mh@savitahospital.com savitahospital.com

Patient Name :	Pratikkumar Sardarbhai Parmar	**Sample No. :**	20240213231
Patient ID :	20220804122	**Visit No. :**	OPD20240225967
Age / Sex :	39y 5m/Male	**Call. Date :**	17/02/2024 09:13
Consultant :	DR SAURABH JAIN	**S. Coll. Date :**	17/02/2024 09:31
Ward :	-	**Report Date :**	17/02/2024 14:36

Lipid Profile

Investigation	Result	Normal Value
Sample :	Fasting	
Sample Type :	Normal	
Cholesterol (Chol) :	197 mg/dl	Low risk : < 200 Moderate risk : 200 - 239 High risk : > or = 240
Triglyceride :	145 mg/dl	Normal : < 200.0 High : 200 - 499 Very High : > or = 500
HDL Cholesterol :	32 mg/dl [L]	Low risk: >or = 60 mg/dL High risk : Up to 35 mg/dL
LDL :	**136 mg/dl [N]**	131.0 to 159.0(N) < 130.0(L) > 159.0(H)
VLDL :	29 mg/dl	Up to 0 to 34 mg/dl
LDL/HDL Ratio :	4.25	Low risk : 0.5 to 3.0 Moderate risk : 3.0 to 6.0 Elevted level high > 6.0
Total Chol / HDL Ratio :	6.16	Low Risk : 3.3 to 4.4 Average Risk : 4.4 to 7.1 Moderate Risk : 7.1 to 11.0 High Risk : > 11.0
Total Lipids :	674 mg/dl	400 to 700 mg/dl

Note :- Lipemic samples give high triglyceride value and falsely low LDL value.

Dr.Mehul Desai
M.B.D.C.P
Reg.No.G-9521

Savita
Superspeciality Hospital
(A Unit of Solace Healthcare Pvt. Ltd.)
Parivar Char Rasta, Waghodia-Dabhoi Ring Road, Vadodara-390019
0265-2578844 / 2578849 63596 88442
mh@savitahospital.com savitahospital.com

Patient Name :	Pratikkumar Sardarbhai Parmar	**Sample No. :**	20240213231
Patient ID :	20220804122	**Visit No. :**	OPD20240225967
Age / Sex :	39y 5m/Male	**Coll. Date :**	17/02/2024 09:13
Consultant :	DR SAURABH JAIN	**S. Coll. Date :**	17/02/2024 09:31
Ward :	-	**Report Date :**	17/02/2024 14:36

LFT (Liver Function Test)

Investigation	Result	Normal Value
Total Bilirubin :	0.5 mg/dl	0.2 to 1.0 mg/dl
Direct Bilirubin :	0.2 mg/dl	0.0 to 0.2 mg/dl
Indirect Bilirubin :	0.3 mg/dl	0.0 to 0.8 mg/dl
AST (SGOT) :	15 U/L	5 to 34 U/L
ALT (SGPT) :	34 U/L	0 to 55 U/L
Total Protein (TP) :	6.2 g/dL [L]	6.4 to 8.3, g/dl
Albumin (ALB) :	3.9 g/dl	3.5 to 5.2 g/dl
Globulin :	2.3 g/dl	2.3 to 3.5 g/dl
A/G Ratio :	1.7	
Alkaline Phosphatase (ALP) :	142 U/L	40 to 150 U/L
GAMMA GT. :	40 U/L [H]	7 to 35 U/L

Dr.Mehul Desai
M.B.D.C.P
Reg.No.G-9521

Savita
Superspeciality Hospital
(A Unit of Solace Healthcare Pvt. Ltd.)
Parivar Char Rasta, Waghodia-Dabhoi Ring Road, Vadodara-390019
0265-2578844 / 2578849 63596 88442
mh@savitahospital.com savitahospital.com

Patient Name :	Pratikkumar Sardarbhai Parmar	**Sample No. :**	20240213231
Patient ID :	20220804122	**Visit No. :**	OPD20240225967
Age / Sex :	39y 5m/Male	**Coll. Date :**	17/02/2024 09:13
Consultant :	DR SAURABH JAIN	**S. Coll. Date :**	17/02/2024 09:31
Ward :	-	**Report Date :**	17/02/2024 14:36

Urine R/M

Investigation	Result	Normal Value
Quantity - :	20 ml	
Colour - :	Pale Yellow	
Reaction (pH) :	5.0	4.6-8.0
Turbidity :	Clear	
Deposit :	Absent	Absent
Sp.Gravity :	1.025	1.005-1.010
Protein :	Absent	Absent
Glucose :	Absent	Absent
Bile Salts :	Absent	Absent
Bile pigments :	Absent	Absent
Ketones :	Absent	Absent
Urobilinogen :	Absent	
Blood :	Absent	Absent
Pus Cells :	0-1 /hpf	0-5/hpf
Red Blood Cells :	0-1 /hpf	Absent
Epithelial Cells :	3-4 /hpf	

Dr.Mehul Desai
M.B.D.C.P
Reg.No.G-9521

Savita
Superspeciality Hospital
(A Unit of Solace Healthcare Pvt. Ltd.)
Parivar Char Rasta, Waghodia-Dabhoi Ring Road, Vadodara-390019
0265-2578844 / 2578849 63590 88442
mh@savitahospital.com savitahospital.com

Examination by Physician

Name: PRATIK PARMAR

Reg. No: 20220804122

Age/ Sex: 39/MALE

DOE: 17/02/2024

Physical Examination

Height: 179 Cm Weight: 81. Kg BMI: 25.28

Temperature: N Pulse: 110 BP: 130/82

ChiefComplaints: SPO2-99%.

NO complaints.

PastHistory:

NAD

Examination:

General Examination:

NAD

Systemic Examination:

NAD.

Investigation:

RBS

ECG

Others

Advice: FFD | daily exercise

Signature

SAVITA SUPERSPECIALITY HOSPITAL • VADODARA •

Savita
Superspeciality Hospital
(A Unit of Solace Healthcare Pvt. Ltd.)
Parivar Chai Rasta, Waghodia-Dabhoi Ring Road, Vadodara-390019
0265-2578844 / 2578849 63596 88442
mh@savitahospital.com savitahospital.com

Examination by Ophthaimologist

Name: PRATIK PARMAR Reg. No: 20220804122

Age/ Sex: 39/MALE DOE: 17/02/2024

Came for routine checking

Medical History:

nil

Examination of Eye:	Right	LEFT
External Examination:	WNL	WNL
Anti seg Examination:	WNL	WNL
Schiot Tonometry IOP:	21	19
Fundus:	WNL	WNL
Without Glass Distant Vision:	6/6	6/6
Near Vision:	N/6	N/6
With Glass Distant Vision:	—	—
Near Vision:	—	—
Colour Vision (With Ishinara Chart)	WNL	WNL

Impression:

Normal

Advice:

Signature:

SAVITA SUPERSPECIALITY HOSPITAL • VADODARA •

Savita
Superspeciality Hospital
(A Unit of Solace Healthcare Pvt. Ltd.)
Parivar Char Rasta, Waghodia-Dabhoi Ring Road, Vadodara-390019
0265-2578844 / 2578849 63596 88442
mhs@savitahospital.com savitahospital.com

Bill of Supply (Interim Bill)

Patient ID : 20220804122
Age / Sex : 39y 5m / M
Patient Name : PRATIKKUMAR SARDARBHAI PARMAR
Dr. Name : DR SAURABH JAIN
Referred By : self
City/Village : Vadodara
Class : Contract
PAN Card : AAQCS5566G

Visit No. : OPD/2024/0225967(OPD)
Bill No. : OPD/20240225967
Bill Date : N/A
Speciality : INTERNAL MEDICINE
Company Name : Mediwheel Health Check Up
GSTIN : 24AAQCS5566G2ZW
SAC : 999312 "Medical Service covered under healthcare service"
Mobile No. : 7574820083

Expense Details		Qty	Rate	Net Amount
Visit Charge				
17/02/2024	Physician First Consultation OPD	1.0	0.0	0.00
	Opthalmologist First Consultation OPD	1.0	0.0	0.00
	Visit Charge (Subtotal)			0.00
PATHOLOGY				
17/02/2024	CBC, ESR	1.0		
	Urine R/M	1.0		
	STOOL EXAMINATION	1.0		
	Blood Group	1.0		
	TFT (Thyroid Function Test)	1.0		
	Lipid Profile	1.0		
	RENAL FUNCTION TEST	1.0		
	LFT (Liver Function Test)	1.0		
	FBS & PPBS	1.0		
	HBA1C	1.0		
	MediWheel Full Body Health Check-Up(Male Below 40)	1.0	2000.0	2000.00
	PATHOLOGY (Subtotal)			2000.00
Radiology				
17/02/2024	X-RAY CHEST PA	1.0		
	USG WHOLE ABDOMEN SCREENING	1.0		
	X-RAY CHEST PA	1.0	0.0	0.00
	USG WHOLE ABDOMEN SCREENING	1.0	0.0	0.00
	Radiology (Subtotal)			0.00
Non Invasive Cardiology				
17/02/2024	ECG Charge(OPD Base)	1.0	0.0	0.00
	ECHO COLOUR DOPPLER SCREENING	1.0	0.0	0.00
	Non Invasive Cardiology (Subtotal)			0.00

Total Bill Amount	**2000.00**
Net payable amount	**2000.00**
Bill Outstanding	**2000.00**

Received With Thanks From PRATIKKUMAR SARDARBHAI PARMAR of Rs 0.0 /-
(Rs Zero Only)

Printed By : Vidhyut Sahay

SAVITA SUPERSPECIALITY HOSPITAL • VADODARA •


પરમાર પ્રતીકકુમાર સરદારભાઈ
Parmar Pratikkumar Sardarbhai
જન્મ તારીખ / DOB : 24/02/1984
પુરુષ / Male
6837 3772 0941
मेरा आधार, मेरी पहचान


भारतीय विशिष्ट पहचान प्राधिकरण
સરનામું : S/O પરમાર સરદારભાઈ, બી-48,
સાઈદીપ નગર, ન્યુ વીઆઈપી રોડ, વડોદરા,
વડોદરા, ગુજરાત, 390022
Address: S/O Parmar Sardarbhai, b-48,
saideep nagar, new vip road, Vadodara,
Vadodara, Gujarat, 390022
6837 3772 0941
www.uidai.gov.in