

I am not willing to do
Stool Routine test.


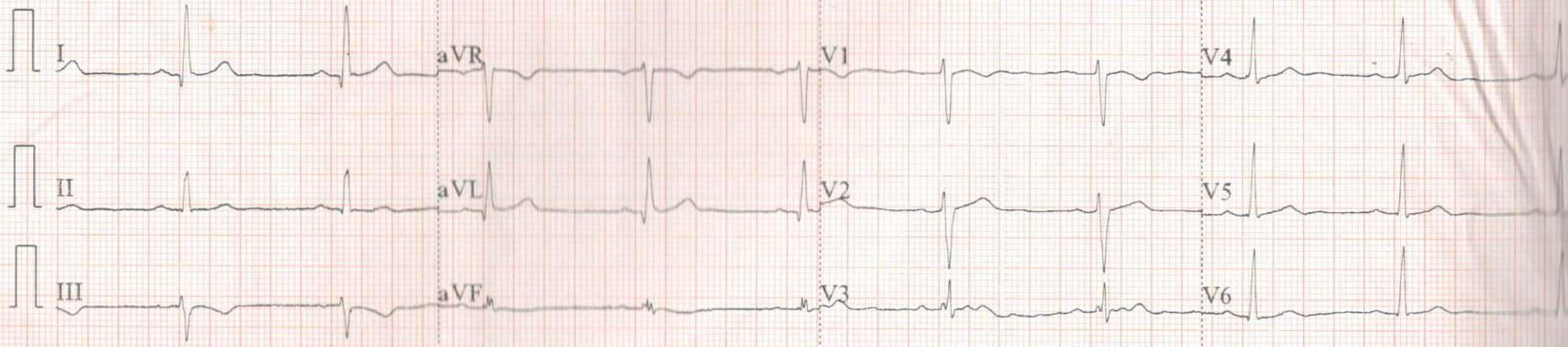

PARTH NAIR

Mediwheel

Parth M Nair

4053/B001150



Standard	L I	L II	L III	L III Inspiration
<p data-bbox="369 686 817 718">ID: 10-02-2024 11:15:44 AM</p>  <p data-bbox="369 1189 1243 1220">0.5~100Hz AC50 25mm/s 10mm/mV ♥57 V1.0 SEMIP V1.7</p> <p data-bbox="268 1228 414 1252">ARROW CE</p>				

V1

V2

V3

V4

ID:
 PARTH_M NAIR
 Male / mmHg
 30 Years
 cm kg

Dr. INDUSARATH. S MBBS, MD, DNB
 Reg. No: 41964
 DDRC Agilus Pathlabs Limited, Kannur

*TR is II & V1
 Sinus rhythm*

HR : 60 bpm
 P : 111 ms
 PR : 179 ms
 QRS : 87 ms
 QT/QTc : 376/377 ms
 P/QRS/T : 33/9/-20 °
 RV5/SV1 : 1.077/0.828 mV

ARROW CE

V6

Standard



GUJARAT STATE DRIVING LICENCE

DL No. : GJ18 20110006049 DOI : 23/05/2011
 CDOI : 23/05/2011

VALID THROUGHOUT INDIA

COV	VALID FROM	VALID TILL
LMV	23/05/2011	22/05/2031(NT)
MCWG	23/05/2011	




NAME : PARTH M NAIR
 S/o : MADHU
 D.O.B : 05/04/1993 B.G. : Unk
 ADDRESS : C-12 AMBIKADHAM-2 SECTOR-15
 GANDHINAGAR 382015

Holder's Sign Licencing Authority
GANDHINAGAR

INDIAN UNION MOTOR DRIVING LICENCE

ગુજરાત રાજ્ય GUJARAT STATE




Ports and Transport Department
Government of Gujarat

Part
PARTH NAIR
 9645761383



If the examinee is suffering from an acute life threatening situation, you may be obliged to disclose the result of the medical examination to the examinee.

1. Name of the examinee	: Mr./Mrs./Ms. PARTH. M. NAIR
2. Mark of Identification	: (Mole/Scar/any other (specify location)):
3. Age/Date of Birth	: 30yr. 5.4.1993 Gender: F/M
4. Photo ID Checked	: (Passport/Election Card/PAN Card/Driving Licence/Company ID)

PHYSICAL DETAILS:

a. Height 179 (cms)	b. Weight 97 (Kgs)	c. Girth of Abdomen 104 (cms)
d. Pulse Rate 60 (/Min)	e. Blood Pressure: 120 Systolic 80 Diastolic	
	1 st Reading	120 80
	2 nd Reading	120 80

FAMILY HISTORY:

Relation	Age if Living	Health Status	If deceased, age at the time and cause
Father	61	Dm, HTN, CKD	
Mother	54	Dm, HTN	
Brother(s)			
Sister(s)			

HABITS & ADDICTIONS: Does the examinee consume any of the following?

Tobacco in any form	Sedative	Alcohol
no	no	occasionally

PERSONAL HISTORY

- a. Are you presently in good health and entirely free from any mental or Physical impairment or deformity. If No, please attach details. **Y/N**
- b. Have you undergone/been advised any surgical procedure? **Y/N**
- c. During the last 5 years have you been medically examined, received any advice or treatment or admitted to any hospital? **Y/N**
no ever - last year
- d. Have you lost or gained weight in past 12 months? **Y/N**

Have you ever suffered from any of the following?

- Psychological Disorders or any kind of disorders of the Nervous System? **Y/N**
- Any disorders of Respiratory system? **Y/N**
- Any Cardiac or Circulatory Disorders? **Y/N**
- Enlarged glands or any form of Cancer/Tumour? **Y/N**
- Any Musculoskeletal disorder? **Y/N**
- Any disorder of Gastrointestinal System? **Y/N**
no Hepatitis B - 10 years back
- Unexplained recurrent or persistent fever, and/or weight loss **Y/N**
- Have you been tested for HIV/HBsAg / HCV before? If yes attach reports **Y/N**
no Hep. B - 10 years back
- Are you presently taking medication of any kind? **Y/N**

• Any disorders of Urinary System?

Y/N

• Any disorder of the Eyes, Ears, Nose, Throat or Mouth & Skin

Y/N

FOR FEMALE CANDIDATES ONLY

a. Is there any history of diseases of breast/genital organs?

Y/N

d. Do you have any history of miscarriage/abortion or MTP

Y/N

b. Is there any history of abnormal PAP Smear/Mammogram/USG of Pelvis or any other tests? (If yes attach reports).

Y/N

e. For Parous Women, were there any complication during pregnancy such as gestational diabetes, hypertension etc

Y/N

c. Do you suspect any disease of Uterus, Cervix or Ovaries?

Y/N

f. Are you now pregnant? If yes, how many months?

Y/N

CONFIDENTAIL COMMENTS FROM MEDICAL EXAMINER

- Was the examinee co-operative? Y/N
- Is there anything about the examine's health, lifestyle that might affect him/her in the near future with regard to his/her job? Y/N
- Are there any points on which you suggest further information be obtained? Y/N
- Based on your clinical impression, please provide your suggestions and recommendations below;

.....
.....

➤ Do you think he/she is **MEDICALLY FIT** or UNFIT for employment.

medically fit

MEDICAL EXAMINER'S DECLARATION

I hereby confirm that I have examined the above individual after verification of his/her identity and the findings stated above are true and correct to the best of my knowledge.

Name & Signature of the Medical Examiner :

[Signature]
Dr. INDUSARATH. S MBBS, MD, DNB
Reg. No: 41964

Seal of Medical Examiner :

DDRC Agilus Pathlabs Limited, Kannur

Name & Seal of DDRC SRL Branch :

Date & Time :

10/2/24



OPHTHALMOLOGY REPORT

TO WHOM-SO-EVER IT MAY CONCERN

This is to certify that I have examined **Mr. PARTH . M . NAIR**, 30 years Male on 10.02.2024 and his visual standards are as follows:

	OD	OS
UNCORRECTED DISTANCE VISUAL ACUITY	6/18(P)	6/24(P)
UNCORRECTED NEAR VISUAL ACUITY	N6	N6
VISION WITH PRESENT GLASS (s/v)	6/6 , N6	6/6(P) , N6
BEST CORRECTED VISUAL ACUITY	6/6 , N6	6/6(P) , N6
COLOUR VISION	NORMAL	NORMAL

NOTE :

- HISTORY OF SPECS USING SINCE 13 YEARS , LAST CHANGED 3 YEARS BACK .
- MEDICAL HISTORY OF HTN SINCE 3 YEARS , UNDER RX .
- NO H/O ALLERGY .


 SHEHZIYA V P
 OPTOMETRIST



DATE : 10.02.2024

Name	Mr. PARTH .M. NAIR	Age/Sex	30Y/Male
Ref: By:	MEDI WHEEL	Date	10.02.2024

ULTRASOUND SCAN OF ABDOMEN AND PELVIS

(With relevant image copies)

LIVER: Normal in size and **shows diffusely increased echotexture**. No e/o focal parenchymal lesions / IHBD. PV, HV & IVC are within normal limits.

GB: Well distended, normal wall thickness. No e/o calculi/polyps/ pericholecystic collections.

CBD: Normal

PANCREAS: Head and body visualized, and are of normal size and echotexture. No e/o focal/diffuse parenchymal lesions/ductal dilatation/calculi. Tail could not be visualized due to poor acoustic window.

SPLEEN: Normal in size and echotexture. Splenic vein shows normal diameter.

KIDNEYS: Both kidneys are normal in size and echotexture. No e/o calculi/ hydronephrosis/ focal lesions/ perinephric collections.

RIGHT KIDNEY: Measures 110 x 48mms

LEFT KIDNEY: Measures 112 x 55mms

UB: Moderately distended, shows normal wall thickness. No e/o calculi/ growth/ diverticulae. Both UV junctions are within normal limits.

PROSTATE: 20 cc, normal in size and echotexture.

No e/o intraperitoneal free fluid/ abdominal lymphadenopathy /mass lesion.

IMPRESSION:

- **GRADE I FATTY LIVER.**
- **NO OTHER SONOLOGICALLY DETECTED ABNORMALITY.**



Dr. P.NIYAZI NASIR
MBBS, DMRD

(Because of technical and technological limitation complete diagnosis cannot be assured on imaging sonography. Clinical correlation, consultation if required repeat imaging required in the event of controversies. This document is not for legal purposes).

Dr. P. NIYAZI NASIR, MBBS, DMRD
 REG. No. 41419
CONSULTANT RADIOLOGIST
DDRC Agilus Pathlabs Limited
KANNUR

PATIENT NAME : PARTH M NAIR
REF. DOCTOR : DR. MEDIWHEEL ARCOFEMI HEALTHCARE LIMITED
CODE/NAME & ADDRESS : CA00010147 -
 MEDIWHEEL ARCOFEMI HEALTHCARE LIMITED
 F701A, LADO SARAI, NEW DELHI,SOUTH DELHI,
 DELHI,
 SOUTH DELHI 110030
 8800465156

ACCESSION NO : 4053XB001150
PATIENT ID : PARTM1901944053
CLIENT PATIENT ID:
ABITA NO :
AGE/SEX : 30 Years Male
DRAWN :
RECEIVED : 10/02/2024 10:41:37
REPORTED : 10/02/2024 15:35:13

Test Report Status	Preliminary	Results	Biological Reference Interval	Units
--------------------	-------------	---------	-------------------------------	-------

MEDIWHEEL HEALTH CHEKUP BELOW 40(M)TMT
OPHTHAL

OPTHAL COMPLETED

TREADMILL TEST

RESULT PENDING

PHYSICAL EXAMINATION

PHYSICAL EXAMINATION COMPLETED


**DR.INDUSARATH.S , MBBS, MD,
 DNB (Reg.No:41964)
 CONSULTANT PATHOLOGIST**

Page 1 Of 9



View Details



View Report

PERFORMED AT :

DDRC AGILUS PATHLABS LIMITED

 KANNUR
 KERALA, INDIA
 Tel : 93334 93334
 Email : customercare.ddrc@agilus.in

Patient Ref. No. 66600007812736

PATIENT NAME : PARTH M NAIR

REF. DOCTOR : DR. MEDIWHEEL ARCOFEMI HEALTHCARE LIMITED

CODE/NAME & ADDRESS : CA00010147 - MEDIWHEEL ARCOFEMI HEALTHCARE LIMITED F701A, LADO SARAI, NEW DELHI,SOUTH DELHI, DELHI, SOUTH DELHI 110030 8800465156	ACCESSION NO : 4053XB001150	AGE/SEX : 30 Years Male
	PATIENT ID : PARTM1901944053	DRAWN :
	CLIENT PATIENT ID: ABITA NO :	RECEIVED : 10/02/2024 10:41:37 REPORTED : 10/02/2024 15:35:13

Test Report Status	Preliminary	Results	Units
--------------------	-------------	---------	-------

MEDIWHEEL HEALTH CHEKUP BELOW 40(M)TMT

**ECG WITH REPORT
REPORT
COMPLETED**

**USG ABDOMEN AND PELVIS
REPORT
COMPLETED**

**CHEST X-RAY WITH REPORT
REPORT
COMPLETED**

HAEMATOLOGY

MEDIWHEEL HEALTH CHEKUP BELOW 40(M)TMT

GLYCOSYLATED HEMOGLOBIN(HBA1C), EDTA WHOLE BLOOD

HBA1C	5.3	Normal	: 4.0 - 5.6%.	%
		Non-diabetic level	: < 5.7%.	
		Diabetic	: >6.5%	
		Glycemic control goal More stringent goal : < 6.5 %. General goal : < 7%. Less stringent goal : < 8%.		
		Glycemic targets in CKD :- If eGFR > 60 : < 7%. If eGFR < 60 : 7 - 8.5%.		
MEAN PLASMA GLUCOSE	105.4	< 116.0		mg/dL

**SREENA A
LAB TECHNOLOGIST**

**DR.INDUSARATH.S , MBBS, MD,
DNB (Reg.No:41964)
CONSULTANT PATHOLOGIST**

**DR.HARI SHANKAR, MBBS MD
(Reg No - TCMC:62092)
HEAD - Biochemistry &
Immunology**



View Details



View Report

PERFORMED AT :
DDRC AGILUS PATHLABS LIMITED

KANNUR
KERALA, INDIA
Tel : 93334 93334
Email : customercare.ddrc@agilus.in



Patient Ref. No. 66600007812736

PATIENT NAME : PARTH M NAIR

REF. DOCTOR : DR. MEDIWHEEL ARCOFEMI HEALTHCARE LIMITED

CODE/NAME & ADDRESS : CA00010147 -
MEDIWHEEL ARCOFEMI HEALTHCARE LIMITED
F701A, LADO SARAI, NEW DELHI, SOUTH DELHI,
DELHI,
SOUTH DELHI 110030
8800465156

ACCESSION NO : **4053XB001150**
PATIENT ID : PARTM1901944053
CLIENT PATIENT ID:
ABITA NO :

AGE/SEX : 30 Years Male
DRAWN :
RECEIVED : 10/02/2024 10:41:37
REPORTED : 10/02/2024 15:35:13

Test Report Status	Preliminary	Results	Units
--------------------	-------------	---------	-------

BLOOD COUNTS, EDTA WHOLE BLOOD

HEMOGLOBIN	13.9	13.0 - 17.0	g/dL
RED BLOOD CELL COUNT	4.49 Low	4.5 - 5.5	mil/ μ L
WHITE BLOOD CELL COUNT	7.08	4.0 - 10.0	thou/ μ L
PLATELET COUNT	294	150 - 410	thou/ μ L

RBC AND PLATELET INDICES

HEMATOCRIT	40.9	40 - 50	%
MEAN CORPUSCULAR VOL	91.1	83 - 101	fL
MEAN CORPUSCULAR HGB.	31.0	27.0 - 32.0	pg
MEAN CORPUSCULAR HEMOGLOBIN CONCENTRATION	34.0	31.5 - 34.5	g/dL
RED CELL DISTRIBUTION WIDTH	12.7	11.6 - 14.0	%
MENTZER INDEX	20.3		
MEAN PLATELET VOLUME	8.4	6.8 - 10.9	fL

WBC DIFFERENTIAL COUNT

SEGMENTED NEUTROPHILS	55	40 - 80	%
LYMPHOCYTES	38	20 - 40	%
MONOCYTES	2	2 - 10	%
EOSINOPHILS	4	1 - 6	%
BASOPHILS	1	0 - 2	%
ABSOLUTE NEUTROPHIL COUNT	3.89	2.0 - 7.0	thou/ μ L
ABSOLUTE LYMPHOCYTE COUNT	2.69	1 - 3	thou/ μ L
ABSOLUTE MONOCYTE COUNT	0.14 Low	0.20 - 1.00	thou/ μ L
ABSOLUTE EOSINOPHIL COUNT	0.28	0.02 - 0.50	thou/ μ L
NEUTROPHIL LYMPHOCYTE RATIO (NLR)	1.5		



SREENA A
LAB TECHNOLOGIST



DR. INDUSARATH.S , MBBS, MD,
DNB (Reg.No:41964)
CONSULTANT PATHOLOGIST



DR. HARI SHANKAR, MBBS MD
(Reg No - TCMC:62092)
HEAD - Biochemistry &
Immunology



View Details



View Report

PERFORMED AT :
DDRC AGILUS PATHLABS LIMITED

KANNUR
KERALA, INDIA
Tel : 93334 93334
Email : customercare.ddrc@agilus.in



Patient Ref. No. 66600007812736

PATIENT NAME : PARTH M NAIR

REF. DOCTOR : DR. MEDIWHEEL ARCOFEMI HEALTHCARE LIMITED

CODE/NAME & ADDRESS : CA00010147 -
MEDIWHEEL ARCOFEMI HEALTHCARE LIMITED
F701A, LADO SARAI, NEW DELHI,SOUTH DELHI,
DELHI,
SOUTH DELHI 110030
8800465156

ACCESSION NO : **4053XB001150**
PATIENT ID : PARTM1901944053
CLIENT PATIENT ID:
ABITA NO :

AGE/SEX : 30 Years Male
DRAWN :
RECEIVED : 10/02/2024 10:41:37
REPORTED : 10/02/2024 15:35:13

Test Report Status	Preliminary	Results	Units
--------------------	-------------	---------	-------

ERYTHROCYTE SEDIMENTATION RATE (ESR),EDTA BLOOD

SEDIMENTATION RATE (ESR)	12	0 - 14	mm at 1 hr
--------------------------	----	--------	------------

SUGAR URINE - POST PRANDIAL

SUGAR URINE - POST PRANDIAL	NOT DETECTED	NOT DETECTED
-----------------------------	--------------	--------------

SUGAR URINE - FASTING

SUGAR URINE - FASTING	NOT DETECTED	NOT DETECTED
-----------------------	--------------	--------------

IMMUNOHAEMATOLOGY**MEDIWHEEL HEALTH CHEKUP BELOW 40(M)TMT****ABO GROUP & RH TYPE, EDTA WHOLE BLOOD**

ABO GROUP	TYPE O
RH TYPE	POSITIVE

Interpretation(s)

ABO GROUP & RH TYPE, EDTA WHOLE BLOOD-Blood group is identified by antigens and antibodies present in the blood. Antigens are protein molecules found on the surface of red blood cells. Antibodies are found in plasma. To determine blood group, red cells are mixed with different antibody solutions to give A,B,O or AB.

Disclaimer: "Please note, as the results of previous ABO and Rh group (Blood Group) for pregnant women are not available, please check with the patient records for availability of the same."

The test is performed by both forward as well as reverse grouping methods.

BIO CHEMISTRY


DR.HARI SHANKAR, MBBS MD
(Reg No - TCMC:62092)
HEAD - Biochemistry &
Immunology



JINSHA KRISHNAN
LAB TECHNOLOGIST



DR.INDUSARATH.S , MBBS, MD,
DNB (Reg.No:41964)
CONSULTANT PATHOLOGIST



View Details



View Report

Page 4 Of 9

PERFORMED AT :
DDRC AGILUS PATHLABS LIMITED

KANNUR
KERALA, INDIA
Tel : 93334 93334
Email : customercare.ddrc@agilus.in



Patient Ref. No. 666000007812736

PATIENT NAME : PARTH M NAIR

REF. DOCTOR : DR. MEDIWHEEL ARCOFEMI HEALTHCARE LIMITED

CODE/NAME & ADDRESS : CA00010147 - MEDIWHEEL ARCOFEMI HEALTHCARE LIMITED F701A, LADO SARAI, NEW DELHI,SOUTH DELHI, DELHI, SOUTH DELHI 110030 8800465156	ACCESSION NO : 4053XB001150	AGE/SEX : 30 Years Male
	PATIENT ID : PARTM1901944053	DRAWN :
	CLIENT PATIENT ID : ABITA NO :	RECEIVED : 10/02/2024 10:41:37 REPORTED : 10/02/2024 15:35:13

Test Report Status	Preliminary	Results	Units
--------------------	-------------	---------	-------

MEDIWHEEL HEALTH CHEKUP BELOW 40(M)TMT

BUN/CREAT RATIO

BUN/CREAT RATIO **16.25 High** 5.00 - 15.00

CREATININE, SERUM

CREATININE 0.80 18 - 60 yrs : 0.9 - 1.3 mg/dL

GLUCOSE, POST-PRANDIAL, PLASMA

GLUCOSE, POST-PRANDIAL, PLASMA 99 Diabetes Mellitus : > or = 200. mg/dL
 Impaired Glucose tolerance/
 Prediabetes : 140 - 199.
 Hypoglycemia : < 55.

GLUCOSE FASTING,FLUORIDE PLASMA

FBS (FASTING BLOOD SUGAR) 96 Diabetes Mellitus : > or = 126. mg/dL
 Impaired fasting Glucose/
 Prediabetes : 101 - 125.
 Hypoglycemia : < 55.

LIVER FUNCTION TEST WITH GGT

BILIRUBIN, TOTAL 0.70 General Range : < 1.1 mg/dL
 BILIRUBIN, DIRECT 0.19 General Range : < 0.3 mg/dL
 BILIRUBIN, INDIRECT 0.51 0.00 - 0.90 mg/dL
 TOTAL PROTEIN 7.3 Ambulatory : 6.4 - 8.3 g/dL
 Recumbant : 6 - 7.8
 ALBUMIN 4.3 20-60yrs : 3.5 - 5.2 g/dL
 GLOBULIN 3.0 General Range : 2 - 3.5 g/dL
 Premature Neonates : 0.29 -

DR.HARI SHANKAR, MBBS MD
 (Reg No - TCMC:62092)
 HEAD - Biochemistry &
 Immunology

JINSHA KRISHNAN
 LAB TECHNOLOGIST



View Details



View Report

PERFORMED AT :
 DDRC AGILUS PATHLABS LIMITED

KANNUR
 KERALA, INDIA
 Tel : 93334 93334
 Email : customercare.ddrc@agilus.in



Patient Ref. No. 666000007812736

PATIENT NAME : PARTH M NAIR

REF. DOCTOR : DR. MEDIWHEEL ARCOFEMI HEALTHCARE LIMITED

CODE/NAME & ADDRESS : CA00010147 -
MEDIWHEEL ARCOFEMI HEALTHCARE LIMITED
F701A, LADO SARAI, NEW DELHI, SOUTH DELHI,
DELHI,
SOUTH DELHI 110030
8800465156

ACCESSION NO : 4053XB001150
PATIENT ID : PARTM1901944053
CLIENT PATIENT ID:
ABITA NO :

AGE/SEX : 30 Years Male
DRAWN :
RECEIVED : 10/02/2024 10:41:37
REPORTED : 10/02/2024 15:35:13

Test Report Status	Preliminary	Results	Units
--------------------	-------------	---------	-------

ALBUMIN/GLOBULIN RATIO	1.4	1.04 1.0 - 2.0	RATIO
ASPARTATE AMINOTRANSFERASE (AST/SGOT)	22	Adults : < 40	U/L
ALANINE AMINOTRANSFERASE (ALT/SGPT)	32	Adults : < 45	U/L
ALKALINE PHOSPHATASE	90	Adult(<60yrs) : 40 - 130	U/L
GAMMA GLUTAMYL TRANSFERASE (GGT)	17	Adult(male) : < 60	U/L

TOTAL PROTEIN, SERUM

TOTAL PROTEIN	7.3	Ambulatory : 6.4 - 8.3 Recumbant : 6 - 7.8	g/dL
---------------	-----	---	------

URIC ACID, SERUM

URIC ACID	5.9	Adults : 3.4-7	mg/dL
-----------	-----	----------------	-------

BLOOD UREA NITROGEN (BUN), SERUM

BLOOD UREA NITROGEN	13	Adult(<60 yrs) : 6 to 20	mg/dL
---------------------	----	--------------------------	-------

BIOCHEMISTRY - LIPID

MEDIWHEEL HEALTH CHEKUP BELOW 40(M)TMT

LIPID PROFILE, SERUM

CHOLESTEROL	157	Desirable : < 200 Borderline : 200-239 High : >or= 240	mg/dL
TRIGLYCERIDES	123	Normal : < 150 High : 150-199 Hypertriglyceridemia : 200-499	mg/dL

DR. HARI SHANKAR, MBBS MD
(Reg No - TCMC:62092)
HEAD - Biochemistry & Immunology

JINSHA KRISHNAN
LAB TECHNOLOGIST



View Details



View Report

PERFORMED AT :
DDRC AGILUS PATHLABS LIMITED

KANNUR
KERALA, INDIA
Tel : 93334 93334
Email : customercare.ddrc@agilus.in



Patient Ref. No. 66600007812736

PATIENT NAME : PARTH M NAIR

REF. DOCTOR : DR. MEDIWHEEL ARCOFEMI HEALTHCARE LIMITED

CODE/NAME & ADDRESS : CA00010147 - MEDIWHEEL ARCOFEMI HEALTHCARE LIMITED F701A, LADO SARAI, NEW DELHI,SOUTH DELHI, DELHI, SOUTH DELHI 110030 8800465156	ACCESSION NO : 4053XB001150	AGE/SEX : 30 Years Male
	PATIENT ID : PARTM1901944053	DRAWN :
	CLIENT PATIENT ID: ABITA NO	RECEIVED : 10/02/2024 10:41:37 REPORTED : 10/02/2024 15:35:13

Test Report Status	Preliminary	Results	Units
--------------------	-------------	---------	-------

HDL CHOLESTEROL	25 Low	Very High : > 499 General range : 40-60	mg/dL
LDL CHOLESTEROL, DIRECT	107	Optimum : < 100 Above Optimum : 100-129 Borderline High : 130-159 High : 160-189 Very High : >or= 190	mg/dL
NON HDL CHOLESTEROL	132 High	Desirable-Less than 130 Above Desirable-130-159 Borderline High-160-189 High-190-219 Very High- >or =220	mg/dL
VERY LOW DENSITY LIPOPROTEIN CHOL/HDL RATIO	24.6 6.3 High	</= 30.0 3.3 - 4.4 Low Risk 4.5 - 7.0 Average Risk 7.1 - 11.0 Moderate Risk > 11.0 High Risk	mg/dL
LDL/HDL RATIO	4.3 High	0.5-3 Desirable/Low risk 3.1-6 Borderline/Moderate risk >6.0 High Risk	

SPECIALISED CHEMISTRY - HORMONE

MEDIWHEEL HEALTH CHEKUP BELOW 40(M)TMT

THYROID PANEL, SERUM

T3	113.80	80.0 - 200.0	ng/dL
T4	7.92	5.10 - 14.10	µg/dl
TSH 3RD GENERATION	1.900	21-50 yrs : 0.4 - 4.2	µIU/mL

NIMISHA K
LAB TECHNOLOGIST

JINSHA KRISHNAN
LAB TECHNOLOGIST

DR.INDUSARATH S
CONSULTANT PATHOLOGIST



View Details



View Report

PERFORMED AT :
DDRC AGILUS PATHLABS LIMITED

KANNUR
KERALA, INDIA
Tel : 93334 93334
Email : customercare.ddrc@agilus.in



PATIENT NAME : PARTH M NAIR

REF. DOCTOR : DR. MEDIWHEEL ARCOFEMI HEALTHCARE LIMITED

CODE/NAME & ADDRESS : CA00010147 - MEDIWHEEL ARCOFEMI HEALTHCARE LIMITED F701A, LADO SARAI, NEW DELHI,SOUTH DELHI, DELHI, SOUTH DELHI 110030 8800465156	ACCESSION NO : 4053XB001150	AGE/SEX : 30 Years Male
	PATIENT ID : PARTM1901944053	DRAWN :
	CLIENT PATIENT ID: ABITA NO	RECEIVED : 10/02/2024 10:41:37 REPORTED : 10/02/2024 15:35:13

Test Report Status	Preliminary	Results	Units
--------------------	-------------	---------	-------

CLINICAL PATH - URINALYSIS

MEDIWHEEL HEALTH CHEKUP BELOW 40(M)TMT

PHYSICAL EXAMINATION, URINE

COLOR	PALE YELLOW
APPEARANCE	CLEAR

CHEMICAL EXAMINATION, URINE

PH	5.0	4.7 - 7.5
SPECIFIC GRAVITY	1.020	1.003 - 1.035
PROTEIN	DETECTED (SMALL)	NOT DETECTED
GLUCOSE	NOT DETECTED	NOT DETECTED
KETONES	NOT DETECTED	NOT DETECTED
BILIRUBIN	NOT DETECTED	NOT DETECTED
UROBILINOGEN	NORMAL	NORMAL

MICROSCOPIC EXAMINATION, URINE

RED BLOOD CELLS	1 - 2	NOT DETECTED	/HPF
WBC	3-5	0-5	/HPF
EPITHELIAL CELLS	DETECTED (OCCASIONAL)	NOT DETECTED	/HPF
CASTS	NOT DETECTED		
CRYSTALS	NOT DETECTED		
BACTERIA	NOT DETECTED	NOT DETECTED	

CLINICAL PATH - STOOL ANALYSIS

MEDIWHEEL HEALTH CHEKUP BELOW 40(M)TMT RESULT PENDING



View Details



View Report

PERFORMED AT :
 DDRC AGILUS PATHLABS LIMITED

KANNUR
 KERALA, INDIA
 Tel : 93334 93334
 Email : customercare.ddrc@agilus.in



Patient Ref. No. 66600007812736

PATIENT NAME : PARTH M NAIR

REF. DOCTOR : DR. MEDIWHEEL ARCOFEMI HEALTHCARE LIMITED

CODE/NAME & ADDRESS : CA00010147 -
MEDIWHEEL ARCOFEMI HEALTHCARE LIMITED
F701A, LADO SARAI, NEW DELHI,SOUTH DELHI,
DELHI,
SOUTH DELHI 110030
8800465156

ACCESSION NO : 4053XB001150
PATIENT ID : PARTM1901944053
CLIENT PATIENT ID:
ABITA NO :

AGE/SEX : 30 Years Male
DRAWN :
RECEIVED : 10/02/2024 10:41:37
REPORTED : 10/02/2024 15:35:13

Test Report Status	Preliminary	Results	Units
--------------------	-------------	---------	-------

PHYSICAL EXAMINATION,STOOL	RESULT PENDING
CHEMICAL EXAMINATION,STOOL	RESULT PENDING
MICROSCOPIC EXAMINATION,STOOL	RESULT PENDING



View Details



View Report

PERFORMED AT :
DDRC AGILUS PATHLABS LIMITED

KANNUR
KERALA, INDIA
Tel : 93334 93334
Email : customercare.ddrc@agilus.in



Patient Ref. No. 66600007812736

Name	Mr. PARTH. M. NAIR	Age/Sex	30Y/Male
Ref: By:	MEDIWHEEL	Date	10.02.2024

Thanks for referral

CHEST X-RAY – PA VIEW

Trachea is central. Carina and principal bronchi are normal.

Cardio-thoracic ratio is within normal limits.

Both lungs show normal Broncho-vascular markings. No definite focal opacities noted.

No volume loss in either hemithorax.

No definite mediastinal widening or other abnormalities noted.

CP angles, diaphragm, bony cage and soft tissue shadows - not remarkable.

IMPRESSION:

- Normal X-ray chest



**DR. P. NIYAZI NASIR,
MBBS, DMRD**

(Because of technical and technological limitation complete diagnosis cannot be assured on imaging sonography. Clinical correlation, consultation if required repeat imaging required in the event of controversies. This document is not for legal purposes).

**Dr. P. NIYAZI NASIR, MBBS, DMRD
REG. No. 41419
CONSULTANT RADIOLOGIST
DDRC Agilus Pathlabs Limited
KANNUR**

R

PARTH.M.NAIR 30Y/M MEDIWHEEL CHEST ,P-A 10-Feb-24 10:54 AM

DDRC agilus Kannur