

Patient's name : NARENDRA PARMAR  
Referred by : Self  
Date : 28/02/2022  
Patient's Id : NP418

Age/Sex : 40 Years/Male  
Reg. No : 7483  
Mobile : 9879667714  
Ref ID. :

**Fitness Certificate**

**GENERAL EXAMINATION**

Height (cms) : 164

Weight (kgs) : 59.2

Blood Pressure : 120/80 mmHg

Pulse : 74/Min

No Clubbing/Cynosis/Pallor/Pedel Oedem

Systemic Examination:

Cardio vascular System - S1,S2 Normal, No Murmur

Respiratory system - AEBE

Central Nervous System - No FND

Abdomen - Soft, Non Tender, No Organomegaly

----- End of Report -----



This is an electronically authenticated report.  
Note:((LL-Very Low, L-Low, HH-Very High))

  
Dr Jinen M Shah  
DNB (Medicine)FCCS (USA)

Approved On : 28/02/2022 3:55:00 PM  
Generated On : 28/02/2022 16:02



40/m

  
 ગુજરાત સરકાર  
 GOVERNMENT OF GUJARAT  
 નરેન્દ્ર પારમાર  
 Narendra Parmar  
 જન્મ તારીખ/ DOB: 27/03/1981  
 લિંગ/ GENDER: MALE  
  
 Issue Date: 30/10/2013

**8893 5489 2247**  
 VID : 9192 8212 7582 2527  
 મારી આધાર નંબર મારી આધાર

9879667714

*N. S. Parmar*

Dr. Jinen M. Shah  
 DNB (Medicine) FCCS (USA)  
 Reg. No. G-20693



<b>Patient's name</b> : NARENDRA PARMAR	<b>Age/Sex</b> : 40 Years/Male
<b>Referred by</b> : Self	<b>Reg. No</b> : 7483
<b>Date</b> : 28/02/2022	<b>Mobile</b> : 9879667714
<b>Patient's Id</b> : NP418	<b>Ref ID.</b> :

**HEMOGRAM REPORT**

Performed on 5-Part Fully Auto Hematology Analyzer SIEMENS ADVIA 2120i

Test	Result	Unit	Biological Reference Interval
Sample Type:	EDTA		
<b>Haemoglobin:</b>	15.3	gm/dL	13.5 - 18.0
<b>Total WBC Count:</b>	6100	/microlitre	4000 - 10500
<b>Platelets Count:</b>	261000	/microlitre	1,50,000 - 4,50,000
<b>Differential Count:</b>			
Neutrophils:	64	%	40-80
Lymphocytes:	32	%	20-40
Eosinophils:	02	%	Upto 6
Monocytes:	02	%	2-10
Basophils:	00	%	<1-2
<b>RBC indices:</b>			
RBC Count:	5.47	*10 <sup>6</sup> /microl	4.5 - 5.5
HCT:	47.2	%	40 - 50
MCV:	86.3	fL	83-101
MCH:	28.0	pg	27-32
MCHC:	32.4	%	31.5-34.5
RDW:	14.0	%	11.6 - 14.0
<b>Erythrocytes Sedimentation Rate(ESR):</b> (By AUTO ESR-10, USA)			
ESR 1st Hr:	06	mm	2 - 15 mm in 1Hr.
<b>Thick Smear Preparation:</b>			
Haemoparasite:	Malarial parasites are not seen.		
<b>Peripheral Smear Examination:</b>			
RBCs:	Normocytic & Normochromic.		
Platelet:	Platelet adequate & normal on smear.		

This is an electronically authenticated report.  
Note:((LL-Very Low, L-Low, HH-Very High)



*J.P. Panchal*

Dr. Jaimin Panchal  
MBBS, MD(Pathology)

Patient's name : NARENDRA PARMAR  
Referred by : Self  
Date : 28/02/2022  
Patient's Id : NP418

Age/Sex : 40 Years/Male  
Reg. No : 7483  
Mobile : 9879667714  
Ref ID. :

Approved On : 28/02/2022 5:42:00 PM  
Generated On : 28/02/2022 18:09

Patient's name : NARENDRA PARMAR  
Referred by : Self  
Date : 28/02/2022  
Patient's Id : NP418  
Age/Sex : 40 Years/Male  
Reg. No : 7483  
Mobile : 9879667714  
Ref ID. :


## GLYCOSYLATED HAEMOGLOBIN (HbA1C) ESTIMATION

Test	Result	Unit	Biological Reference Interval
Sample Type: EDTA			
Glycosylated Haemoglobin (HbA1C)	6.00	%	Pre-Diabetic (Adult): 5.7 - 6.4 Diabetic (Adult): >6.5 Therapeutic goal for glycemic control: <7.0
Mean Blood Glucose Level (An average of 2 -3 Months)	125.5		

Method : HPLC on D-10, Bio-Rad,USA

### INTERPRETATION:

- \* Blood sample can be drawn at any time. Fasting is not required.
- \* Reflects average blood sugar levels for the 2 to 3 months period before the test.
- \* Provides information for evaluating diabetic treatment modalities and tracks control of blood glucose of particular value in diabetic children, diabetics in whom the renal threshold for glucose is abnormal, unstable insulin dependent diabetics where blood sugars vary markedly from day to day.
- \* High value in poorly controlled DM and moves towards normal in patients with optimal control.

  
Dr. Jaimin Panchal  
MBBS,MD(Pathology)



This is an electronically authenticated report.  
Note:((LL-Very Low, L-Low, HH-Very High)

Approved On : 28/02/2022 5:42:00 PM  
Generated On : 28/02/2022 18:09

<b>Patient's name</b> : NARENDRA PARMAR	Age/Sex	: 40 Years/Male
<b>Referred by</b> : Self	Reg. No	: 7483
<b>Date</b> : 28/02/2022	Mobile	: 9879667714
<b>Patient's Id</b> : NP418	Ref ID.	:

### SERUM LDH LEVEL

Test	Result	Unit	Biological Reference Interval
Sample Type:	Serum		
<b>LDH Activity</b> ( Lactate Dehydrogenase ):	189.66	U/L	120 - 246
Pyruvate to lactate Kinetic Method			

#Tests Performed on Fully Auto **DRY Chemistry Analyzer VITROS-250**  
**THYROID FUNCTION TEST**  
 (by CLIA on SIEMENS ADVIA Centaur XP)

Test	Result	Unit	Biological Reference Interval
Sample Type: Serum			
<b>S.T3</b> (Total Triiodothyronine by CLIA)	1.38	ng/mL	1 - 23 Months: 1.17 - 2.39 2 - 12 Years: 1.05 - 2.07 13 - 20 Years: 0.86 - 1.92 Adult: 0.6 - 1.81
<b>S.T4</b> (Total Thyroxine by CLIA)	9.70	mcg/dL	3.2 - 12.6
<b>S.TSH</b> (Thyroid Stimulating Hormone by CLIA)	4.575	microU/mL	0 -12 Yrs: 0.77 - 5.64 12-19 Yrs: 0.75-3.69 19-100 Yrs: 0.35 -5.50



*J. Panchal*  
 Dr. Jaimin Panchal  
 MBBS, MD(Pathology)

This is an electronically authenticated report.  
 Note:((LL-Very Low, L-Low, HH-Very High)

Approved On : 28/02/2022 5:43:00 PM  
 Generated On : 28/02/2022 18:09

Patient's name : NARENDRA PARMAR Age/Sex : 40 Years/Male  
Referred by : Self Reg. No : 7483  
Date : 28/02/2022 Mobile : 9879667714  
Patient's Id : NP418 Ref ID. :

### Prostate Specific Antigen (Carried out on miniVIDAS, Biomerieux)


Test	Result	Unit	Reference Interval
S.PSA : (Prostate Specific Antigen)	2.150	ng/ml	M : Healthy Male upto 4.00

### BLOOD GLUCOSE LEVEL

Test	Result	Unit	Biological Reference Interval
Sample Type:	Flouride		
Fasting Blood Glucose (Hexokinase) Collection Time: Collection Time:	102.3	mg/dl	70-110
Post Prandial Blood Glucose (2 Hrs) (Hexokinase)	116.9	mg/dl	80-140

Tests Performed on Fully Auto DRY Chemistry Analyzer VITROS-250



  
Dr. Jaimin Panchal  
MBBS, MD(Pathology)

This is an electronically authenticated report.  
Note:((LL-Very Low, L-Low, HH-Very High)

Approved On : 28/02/2022 5:43:00 PM  
Generated On : 28/02/2022 18:09

**Patient's name** : NARENDRA PARMAR  
**Referred by** : Self  
**Date** : 28/02/2022  
**Patient's Id** : NP418

**Age/Sex** : 40 Years/Male  
**Reg. No** : 7483  
**Mobile** : 9879667714  
**Ref ID.** :

## LIPID PROFILE

(Performed on Semi Auto Chemistry Analyzer BeneSphera)

Test	Result	Unit	Biological Reference Interval
Sample Type: Fasting Serum			
<b>S.Cholesterol</b> (Oxidase Peroxidase)	247	mg/dL	< 200 Desirable 200-239 Boderline High > 240 High
<b>S.HDLC (Direct)</b> (Phosphotungsstic Acid)	51.3	mg/dL	< 40 Low > 60 High
<b>S.Triglyceride</b> (GPO-POD)	81.4	mg/dL	< 150 mg/dl Normal 150-199 Boderline High 200-499 High > 500 Very High
<b>S.VLDL</b> (Calculated)	16.28	mg/dL	10-40 Normal
<b>S.LDLC</b> (Calculated)	179.42	mg/dL	< 100 Optimal 100-129 Near to above optimal 130-159 Boderline high 160-189 High >190 Very High
<b>S.Cholesterol / HDLC Ratio</b> (Calculated)	4.81		< 4 Normal 4-6 Boderline 6-8 Risklevel > 8 High Risk
<b>S.LDLC / HDLC Ratio</b> (Calculated)	3.5		< 3 Normal 3-4 Boderline 4-6 Risk Level > 6 High Risk
<b>Cholesterol / HDLC Ratio</b> (Calculated)	4.81		< 3.5 Normal
<b>Triglyceride / HDLC Ratio</b> (Calculated)	1.59		< 2 Normal > 4 Risk Level > 6 High Risk
<b>Non HDLC</b> (Calculated)	195.7		< 130 Normal 130 - 159 Near Normal 160 - 189 Boderline 190 - 219 Risklevel > 220 High Risk



*J.P. Panchal*

Dr. Jaimin Panchal

MBBS,MD(Pathology)

This is an electronically authenticated report.  
 Note:((LL-Very Low, L-Low, HH-Very High)

Approved On : 28/02/2022 5:42:00 PM  
 Generated On : 28/02/2022 18:09



**Patient's name** : NARENDRA PARMAR  
**Referred by** : Self  
**Date** : 28/02/2022  
**Patient's Id** : NP418

**Age/Sex** : 40 Years/Male  
**Reg. No** : 7483  
**Mobile** : 9879667714  
**Ref ID.** :

**LIVER FUNCTION TEST**

(Performed on Fully Auto DRY Chemistry Analyzer VITROS-250)

Test	Result	Unit	Biological Reference Interval
Sample Type: Serum			
<b>S.Bilirubin</b>			
Total Bilirubin (Azobilirubin)	0.82	mg/dl	0 - 1.2
Conjugated Bilirubin (Dual Wavelength spectrophotometric)	0.13	mg/dl	0 - 0.4
Unconjugated Bilirubin (Dual Wavelength spectrophotometric)	0.69	mg/dl	0.0 - 1.1
<b>S.G.P.T. (ALT)</b> (Kinetic with Pyridoxal 5-Phosphate)	40.9	IU/L	0 - 49
<b>S.G.O.T. (AST)</b> (Kinetic with Pyridoxal 5-Phosphate)	29.1	IU/L	Up to 46
<b>S.ALP</b> (Alkaline Phosphatase) (4-Nitrophenyl phosphate)	203.5	U/L	80 - 306
<b>S.Protein</b>			
Total Protein (Biuret)	7.26	gm/dl	6.3 - 8.2
Albumin (BCG)	4.71	gm/dl	3.5 - 5.2
Globulin (Calculated)	2.55	gm/dl	1.9 - 3.5
Albumin Globulin Ratio	1.85		
<b>S.GammaGT</b> (L-Gamma Glutamyl-4-Nitroanalide)	55.4	IU/L	15-73



*[Signature]*  
Dr. Jaimin Panchal  
MBBS, MD(Pathology)

This is an electronically authenticated report.  
Note: (LL-Very Low, L-Low, HH-Very High)

Approved On : 28/02/2022 5:42:00 PM  
Generated On : 28/02/2022 18:09

Patient's name : NARENDRA PARMAR Age/Sex : 40 Years/Male  
Referred by : Self Reg. No : 7483  
Date : 28/02/2022 Mobile : 9879667714  
Patient's Id : NP418 Ref ID. :

### BLOOD GROUP

Sample Type: EDTA  
ABO Group : "A"  
Rh Type : Negative

### RENAL FUNCTION TEST

(Performed on Fully Auto DRY Chemistry Analyzer VITROS-250)

Test	Result	Unit	Biological Reference Interval
Sample Type: Serum			
<b>S.Urea</b> (Urease with indicator dye)	25.9	mg/dl	Male: 19.6-43.6 Female: 15.2-37.0
<b>S.Creatinine</b> (Enzymatic)	0.97	mg/dL	0.55 - 1.30
<b>S.Uric Acid</b> (Uricase)	4.68	mg/dL	Male: 3.5-8.5 Female: 2.5-6.2



*J.P. Panchal*

Dr. Jaimin Panchal

MBBS,MD(Pathology)

This is an electronically authenticated report.  
Note:(LL-Very Low, L-Low, HH-Very High)

Approved On : 28/02/2022 5:42:00 PM  
Generated On : 28/02/2022 18:09

**Patient's name** : NARENDRA PARMAR  
**Referred by** : Self  
**Date** : 28/02/2022  
**Patient's Id** : NP418  
**Age/Sex** : 40 Years/Male  
**Reg. No** : 7483  
**Mobile** : 9879667714  
**Ref ID.** :

**URINE ROUTINE ANALYSIS**

Sample Type: Fresh Urine

**Physical Examination**  
(Naked Eye Observation)

	<b>Result</b>	<b>Biological Ref. Value</b>
Amount	20 ml	>10 ml
Colour	Pale Yellow	Pale Yellow
Appearance	Clear	Clear

**Chemical Examination**

pH (Dip stick )	6.0	4.5-8.0
Specific Gravity (Bromothymol Blue)	1.005	1.002-1.030
Albumin (Tetrabromophenol)	Absent	Absent
Glucose (Specific Glucose Oxidase/Peroxidase)	Absent	Absent
Bilirubin (Azo-coupling reaction)	Absent	Absent
Acetone (Sodium Nitroprusside Reaction)	Absent	Absent
Urobilinogen (Modified Ehrlich Reaction)	Absent	Absent
Nitrites (Diazotization Reaction)	Absent	Absent

**Microscopic Examination**

(After centrifugation at 1500 RPM for 10min./hpf)

Pus Cells(WBCs)	1-2	Absent
Red Blood Cells(RBCs)	Occasional	Absent
Epithelial cells	Absent	
T.Vaginals	Absent	Absent
Spermatozoa	Absent	Absent
Casts	Absent	Absent
Crystals	Absent	Absent
Amorphous Material	Absent	Absent



*J. Panchal*

Dr. Jaimin Panchal

MBBS,MD(Pathology)

This is an electronically authenticated report.  
 Note:((LL-Very Low, L-Low, HH-Very High)

Approved On : 28/02/2022 5:42:00 PM  
 Generated On : 28/02/2022 18:09

Patient's name : NARENDRA PARMAR  
Referred by : Self  
Date : 28/02/2022  
Patient's Id : NP418

Age/Sex : 40 Years/Male  
Reg. No : 7483  
Mobile : 9879667714  
Ref ID. :

**Electrocardiogram**

**Findings**

Normal Sinus Rhythm.

Within Normal Limit.

----- End of Report -----

This is an electronically authenticated report.  
Note:((LL-Very Low, L-Low, HH-Very High)



Dr Jinen M Shah  
DNB (Medicine)FCCS (USA)

Approved On : 28/02/2022 3:55:00 PM  
Generated On : 28/02/2022 16:02





Narendra  
Parmar  
18  
Male  
40 years / 59 kg  
164 cm

HR 74/min  
P axis: 45°  
Intervals:  
RR 816 ms  
PR 132 ms  
QR5 88 ms  
QT 356 ms  
QTc 396 ms (Bazett)  
P (II) 0.11 mV  
S (V1) -0.47 mV  
R (V5) 1.67 mV  
Sokol. 2.25 mV  
10 mm/mV



25 mm/s  
10 mm/mV

0.05-25 Hz F50 SSF SBS 28.02.2022 11:15:33

CUROVIS HEALTHCARE

*[Handwritten signature]*

RT-102plus 1.24 C

<b>Patient's name</b> : NARENDRA PARMAR	<b>Age/Sex</b> : 40 Years/Male
<b>Referred by</b> : Self	<b>Reg. No</b> : 7483
<b>Date</b> : 28/02/2022	<b>Mobile</b> : 9879667714
<b>Patient's Id</b> : NP418	<b>Ref ID.</b> :

**X RAY CHEST PA**

Both lung fields appear clear.

No evidence of any active infiltrations or consolidation.

Cardiac size appears within normal limits.

Both costo-phrenic angles appear free of fluid.

Both domes of diaphragm appear normal.

**COMMENT: No significant abnormality is detected.**

----- End of Report -----

*atulpatel*

**Dr. Atul Patel**

MD Radio-Dignosis

This is an electronically authenticated report.

Note:((LL-Very Low, L-Low, HH-Very High)

Approved On : 28/02/2022 3:34:00 PM

Generated On : 28/02/2022 15:34



<b>Patient's name</b> : NARENDRA PARMAR	<b>Age/Sex</b> : 40 Years/Male
<b>Referred by</b> : Self	<b>Reg. No</b> : 7483
<b>Date</b> : 28/02/2022	<b>Mobile</b> : 9879667714
<b>Patient's Id</b> : NP418	<b>Ref ID.</b> :

**USG ABDOMEN**

**Liver** appears normal in size, show homogenous parenchymal echo. No evidence of focal solid or cystic lesion seen. No evidence of dilatation of intra-hepatic biliary or portal radicals. PV is normal in caliber.

**Gall bladder** is normally distended. No evidence of calculus or mass seen. Gall bladder wall thickness appears normal.

**Pancreas** Visualized portion appears normal in size and echopattern. No evidence of focal lesions.

**Spleen** appears normal in size & normal in echopattern. No evidence of focal lesions.

**Both kidneys** are normal in size, shape and position. C.M. differentiation on both sides is maintained. No evidence of hydronephrosis, or solid mass on either side. Both kidneys show 3 mm to 5 mm calyceal calculi. Right kidney show 15 mm cortical cyst.

**Urinary bladder** contour is normal, No evidence of calculus or mass.

**Prostate** is normal in size and show homogenous echo, outline is smooth.

*No evidence of para-aortic lymph adenopathy.*

*No evidence of dilated small bowel loops.*

*No evidence of free fluid in peritoneal cavity.*

**COMMENTS :**

**Bil. renal calculi. Right renal cortical cyst.**

----- End of Report -----

*Atul Patel*

**Dr. Atul Patel**

MD Radio-Dignosis

This is an electronically authenticated report.  
Note: ((LL-Very Low, L-Low, HH-Very High))

Approved On : 28/02/2022 3:35:00 PM  
Generated On : 28/02/2022 15:35



Patient's name : NARENDRA PARMAR  
Referred by : Self  
Date : 28/02/2022  
Patient's Id : NP418

Age/Sex : 40 Years/Male  
Reg. No : 7483  
Mobile : 9879667714  
Ref ID. :

### Eye Check - Up

#### RIGHT EYE

SP: -0.25  
CY: -0.25  
AX: 75

#### LEFT EYE

SP: -0.50  
CY: -0.25  
AX: 123

	Without Glasses	With Glasses
Right Eye	6/6	N.A
Left Eye	6/6	N.A

Near Vision: Right Eye -N/6, Left Eye - N/6

Fundus Examination: Within Normal Limits.

Colour Vision: Normal

Comments: Normal

Dr.Kejal Patel  
MB,DO(Ophth)

Approved On : 28/02/2022 2:31:00 PM  
Generated On : 28/02/2022 16:02



CLIENT NAME: NARENDRA PARAMAR.

AGE:- 40Y/ M

DATE:- 28/02/2022.

## AUDIOGRAM



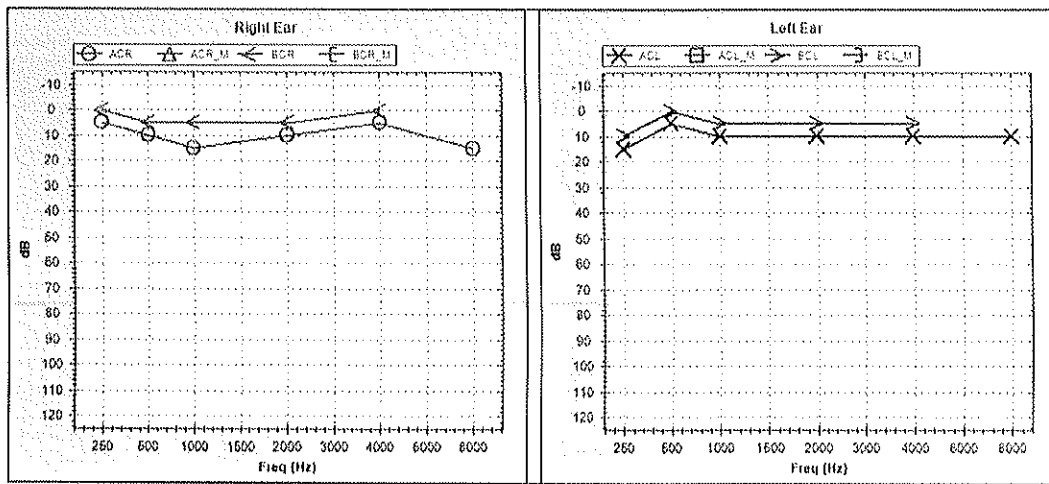

EAR	MODE	Air Conduction		Bone Conduction		Colour Code	Threshold In dB	RIGHT	LEFT
		Masked	UnMasked	Masked	UnMasked				
LEFT		□	×	□	>	Blue		10.5	11
RIGHT		△	○	□	<	Red			
NO RESPONSE : Add ↓ below the respective symbols									
							SPEECH		

Comments:-

Bilateral Hearing Sensitivity Within Normal Limits.

