

Patient's name	: BABULAL BARANDA	Age/Sex	: 42 Years/Male
Referred by	: Self	Reg. No	: 3421
Date	: 05/08/2021	Mobile	: 9558489554
Patient's Id	: BB66	Ref ID.	:

Fitness Certificate

GENERAL EXAMINATION

Height (cms) : 163

Weight (kgs) : 51.0

Blood Pressure : 120/82 mmHg

Pulse : 60/Min

No Clubbing/Cynosis/Pallor/Pedel Oedem

Systemic Examination:

Cardio vascular System - S1,S2 Normal, No Murmur

Respiratory system - AEBE

Central Nervous System - No FND

Abdomen - Soft, Non Tender, No Organomegaly

----- End of Report -----

This is an electronically authenticated report.
Note:((LL-Very Low, L-Low, HH-Very High)

Approved On : 05/08/2021 11:59:00 AM
Generated On : 05/08/2021 12:02



Dr Jinen M Shah
DNB (Medicine) FCCS (USA)

नाम: गुरुगान हलियाजी बरान्दा
 Name: BABULAL HALEYAJI BARANDA
 कार्यकारी कोड नं.: 169626
 Employee Code No.

जारीकर्ता यंत्रिका
 Issuing Authority

जारीकर्ता का हस्ताक्षर
 Signature of Holder



Babulal



Dr. Jinesh M. Shah
 DNB (Medical) FICS (USA)
 Reg. No.: G-20693

Patient's name : BABULAL BARANDA	Age/Sex : 42 Years/Male
Referred by : Self	Reg. No : 3421
Date : 05/08/2021	Mobile : 9558489554
Patient's Id : BB66	Ref ID. :

HEMOGRAM REPORT

Performed on 5-Part Fully Auto Hematology Analyzer SIEMENS ADVIA 2120i

Test	Result	Unit	Biological Reference Interval
Sample Type:	EDTA		
Haemoglobin:	13.2	gm/dL	13.5 - 18.0
Total WBC Count:	5900	/microlitre	4000 - 10500
Platelets Count:	235000	/microlitre	1,50,000 - 4,50,000
Differential Count:			
Neutrophils:	63	%	40-80
Lymphocytes:	32	%	20-40
Eosinophils:	02	%	Upto 6
Monocytes:	03	%	2-10
Basophils:	00	%	<1-2
RBC indices:			
RBC Count:	4.96	*10 ⁶ /microL	4.5 - 5.5
HCT:	40.9	%	40 - 50
MCV:	82.5	fL	83-101
MCH:	26.6	pg	27-32
MCHC:	32.3	%	31.5-34.5
RDW:	13.9	%	11.6 - 14.0
Erythrocytes Sedimentation Rate(ESR): (By AUTO ESR-10, USA)			
ESR 1st Hr:	05	mm	2 - 15 mm in 1Hr.
Thick Smear Preparation:			
Haemoparasite:	Malarial parasites are not seen.		
Peripheral Smear Examination:			
RBCs:	Normocytic & Normochromic.		
Platelet:	Platelet adequate & normal on smear.		

This is an electronically authenticated report.
Note: (LL-Very Low, L Low, HH-Very High)

Approved On : 05/08/2021 17:04:00
Generated On : 05/08/2021 17:19




Dr. KEYUR Patel
M.B.DCP

Patient's name : **BABULAL BARANDA**
Referred by : **Self**
Date : **05/08/2021**
Patient's Id : **BB66**

Age/Sex : **42 Years/Male**
Reg. No : **3421**
Mobile : **9558489554**
Ref ID. :

LIPID PROFILE

(Performed on Semi Auto Chemistry Analyzer BeneSphera)

Test	Result	Unit	Biological Reference Interval
Sample Type: Fasting Serum			
S.Cholesterol (Oxidase Peroxidase)	185	mg/dL	< 200 Desirable 200-239 Boderline High > 240 High
S.HDLC (Direct) (Phosphotungsstic Acid)	64.2	mg/dL	< 40 Low > 60 High
S.Triglyceride (GPO-POD)	52.8	mg/dL	< 150 mg/dl Normal 150-199 Boderline High 200-499 High > 500 Very High
S.VLDL (Calculated)	10.56	mg/dL	10-40 Normal
S.LDLC (Calculated)	110.24	mg/dL	< 100 Optimal 100-129 Near to above optimal 130-159 Boderline high 160-189 High >190 Very High
S.Cholesterol / HDLC Ratio (Calculated)	2.88		< 4 Normal 4-6 Boderline 6-8 Risklevel > 8 High Risk
S.LDLC / HDLC Ratio (Calculated)	1.72		< 3 Normal 3-4 Boderline 4-6 Risk Level > 6 High Risk
Cholesterol / HDLC Ratio (Calculated)	2.88		< 3.5 Normal
Triglyceride / HDLC Ratio (Calculated)	0.82		< 2 Normal > 4 Risk Level > 6 High Risk
Non HDLC (Calculated)	120.8		< 130 Normal 130 - 159 Near Normal 160 - 189 Boderline 190 - 219 Risklevel > 220 High Risk



(Signature)

Dr. KEYUR Patel
M.B.DCP

This is an electronically authenticated report.
Note:((LL-Very Low, L-Low, HH-Very High)

Approved On : 05/08/2021 17:04:00
Generated On : 05/08/2021 17:19

Patient's name : **BABULAL BARANDA**
Referred by : **Self**
Date : 05/08/2021
Patient's Id : BB66

Age/Sex : 42 Years/Male
Reg. No : 3421
Mobile : 9558489554
Ref ID. :

LIVER FUNCTION TEST

(Performed on Fully Auto DRY Chemistry Analyzer VITROS-250)

Test	Result	Unit	Biological Reference Interval
Sample Type: Serum			
S.Bilirubin			
Total Bilirubin (Azobilirubin)	0.65	mg/dl	0 - 1.2
Conjugated Bilirubin (Dual Wavelength spectrophotometric)	0.20	mg/dl	0 - 0.4
Unconjugated Bilirubin (Dual Wavelength spectrophotometric)	0.45	mg/dl	0.0 - 1.1
S.G.P.T. (ALT) (Kinetic with Pyridoxal 5-Phosphate)	18.5	IU/L	0 - 49
S.G.O.T. (AST) (Kinetic with Pyridoxal 5-Phosphate)	16.4	IU/L	Up to 46
S.ALP (Alkaline Phosphatase) (4-Nitrophenyl phosphate)	180.7	U/L	80 - 306
S.Protein			
Total Protein (Biuret)	7.13	gm/dl	6.3 - 8.2
Albumin (BCG)	4.73	gm/dl	3.5 - 5.2
Globulin (Calculated)	2.4	gm/dl	1.9 - 3.5
Albumin Globulin Ratio	1.97		
S.GammaGT (L-Gamma Glutamyl-4-Nitroanalide)	26.6	IU/L	15-73

SERUM LDH LEVEL

Test	Result	Unit	Biological Reference Interval
Sample Type: Serum			
LDH Activity (Lactate Dehydrogenase): Pyruvate to lactate Kinetic Method	156.7	U/L	120 - 246

#Tests Performed on Fully Auto DRY Chemistry Analyzer VITROS-250

This is an electronically authenticated report.
Note:(LL-Very Low, L-Low, HH-Very High)

Approved On : 05/08/2021 17:04:00
Generated On : 05/08/2021 17:19




Dr. KEYUR Patel
M.B.DCP

Patient's name : **BABULAL BARANDA** Age/Sex : 42 Years/Male
Referred by : **Self** Reg. No : 3421
Date : 05/08/2021 Mobile : 9558489554
Patient's Id : BB66 Ref ID. :

GLYCOSYLATED HAEMOGLOBIN (HbA1C) ESTIMATION

Test	Result	Unit	Biological Reference Interval
Sample Type: EDTA			
Glycosylated Haemoglobin (HbA1C)	5.40	%	Pre-Diabetic (Adult): 5.7 - 6.4 Diabetic (Adult): >6.5 Therapeutic goal for glycemic control: <7.0
Mean Blood Glucose Level (An average of 2 -3 Months)	108.28		

Method : **HPLC on D-10, Bio-Rad,USA**

INTERPRETATION:

- * Blood sample can be drawn at any time. Fasting is not required.
- * Reflects average blood sugar levels for the 2 to 3 months period before the test.
- * Provides information for evaluating diabetic treatment modalities and tracks control of blood glucose of particular value in diabetic children, diabetics in whom the renal threshold for glucose is abnormal, unstable insulin dependent diabetics where blood sugars vary markedly from day to day.
- * High value in poorly controlled DM and moves towards normal in patients with optimal control.

----- End of Report -----


Dr. KEYUR Patel
M.B.DCP

This is an electronically authenticated report.
Note:((LL-Very Low, L-Low, HH-Very High)

Approved On : 05/08/2021 17:04:00
Generated On : 05/08/2021 17:19



Patient's name : BABULAL BARANDA	Age/Sex : 42 Years/Male
Referred by : Self	Reg. No : 3421
Date : 05/08/2021	Mobile : 9558489554
Patient's Id : BB66	Ref ID. :

Prostate Specific Antigen
(Carried out on miniVIDAS, Biomerieux)

Test	Result	Unit	Reference Interval
S.PSA : (Prostate Specific Antigen)	0.420	ng/ml	M : Healthy Male upto 4.00

THYROID FUNCTION TEST
(by CLIA on SIEMENS ADVIA Centaur XP)

Test	Result	Unit	Biological Reference Interval
Sample Type: Serum			
S.T3 (Total Triiodothyronine by CLIA)	1.09	ng/mL	1 - 23 Months: 1.17 - 2.39 2 - 12 Years: 1.05 - 2.07 13 - 20 Years: 0.86 - 1.92 Adult: 0.6 - 1.81
S.T4 (Total Thyroxine by CLIA)	10.60	mcg/dL	3.2 - 12.6
S.TSH (Thyroid Stimulating Hormone by CLIA)	1.286	microU/mL	0-12 Yrs: 0.77 - 5.64 12-19 Yrs: 0.75-3.69 19-100 Yrs: 0.35 -5.50

This is an electronically authenticated report.
Note:((LL-Very Low, L-Low, HH-Very High)

Approved On : 05/08/2021 17:04:00
Generated On : 05/08/2021 17:19



Dr. KEYUR Patel
M.B.DCP

Patient's name : BABULAL BARANDA Age/Sex : 42 Years/Male
Referred by : Self Reg. No : 3421
Date : 05/08/2021 Mobile : 9558489554
Patient's Id : BB66 Ref ID. :

BLOOD GROUP

Sample Type: EDTA
ABO Group : "O"
Rh Type : Positive

BLOOD GLUCOSE LEVEL

Test	Result	Unit	Biological Reference Interval
Sample Type:	Flouride		
Fasting Blood Glucose (Hexokinase)	82.8	mg/dl	70-110
Fasting Urine Glucose	Nil		
Collection Time:			
Collection Time:			
Post Prandial Blood Glucose (2 Hrs) (Hexokinase)	86.9	mg/dl	80-140
Post Prandial Urine Glucose (2 Hrs)	Nil		

Tests Performed on Fully Auto **DRY Chemistry Analyzer VITROS-250**

----- End of Report -----


Dr. KEYUR Patel
M.B.DCP

This is an electronically authenticated report.
Note:((LL-Very Low, L-Low, HH-Very High)

Approved On : 05/08/2021 17:04:00
Generated On : 05/08/2021 17:20



Patient's name : **BABULAL BARANDA**
Referred by : **Self**
Date : 05/08/2021
Patient's Id : BB66

Age/Sex : 42 Years/Male
Reg. No : 3421
Mobile : 9558489554
Ref ID. :

RENAL FUNCTION TEST

(Performed on Fully Auto DRY Chemistry Analyzer VITROS-250)

Test	Result	Unit	Biological Reference Interval
Sample Type: Serum			
S.Urea (Urease with indicator dye)	19.6	mg/dl	Male: 19.6-43.6 Female: 15.2-37.0
S.Creatinine (Enzymatic)	0.92	mg/dL	0.55 - 1.30
S.Uric Acid (Uricase)	3.59	mg/dL	Male: 3.5-8.5 Female: 2.5-6.2

----- End of Report -----


Dr. KEYUR Patel
M.B.DCP

This is an electronically authenticated report.
Note:((LL-Very Low, L-Low, HH-Very High)

Approved On : 05/08/2021 17:04:00
Generated On : 05/08/2021 17:20



Patient's name : **BABULAL BARANDA**
Referred by : **Self**
Date : 05/08/2021
Patient's Id : BB66

Age/Sex : 42 Years/Male
Reg. No : 3421
Mobile : 9558489554
Ref ID.

URINE ROUTINE ANALYSIS

Sample Type: Fresh Urine

Physical Examination

(Naked Eye Observation)

	Result	Biological Ref. Value
Amount	20 ml	>10 ml
Colour	Pale Yellow	Pale Yellow
Appearance	Clear	Clear

Chemical Examination

pH (Dip stick)	6.5	4.5-8.0
Specific Gravity (Bromothymol Blue)	1.015	1.002-1.030
Albumin (Tetrabromophenol)	Absent	Absent
Glucose (Specific Glucose Oxidase/Peroxidase)	Absent	Absent
Bilirubin (Azo-coupling reaction)	Absent	Absent
Acetone (Sodium Nitroprusside Reaction)	Absent	Absent
Urobilinogen (Modified Ehrlich Reaction)	Absent	Absent
Nitrites (Diazotization Reaction)	Absent	Absent

Microscopic Examination

(After centrifugation at 1500 RPM for 10min./hpf)

Pus Cells(WBCs)	Absent	Absent
Red Blood Cells(RBCs)	Absent	Absent
Epithelial cells	Absent	
T.Vaginals	Absent	Absent
Spermatozoa	Absent	Absent
Casts	Absent	Absent
Crystals	Absent	Absent
Amorphous Material	Absent	Absent

End of Report

This is an electronically authenticated report.
Note:(LL-Very Low, L-Low, HH-Very High)

Approved On : 05/08/2021 17:04:00
Generated On : 05/08/2021 17:19




Dr. KEYUR Patel
M.B.DCP

Patient's name : **BABULAL BARANDA**
Referred by : **Self**
Date : 05/08/2021
Patient's Id : BB66

Age/Sex : 42 Years/Male
Reg. No : 3421
Mobile : 9558489554
Ref ID. :

Electrocardiogram

Findings

Normal Sinus Rhythm.

Within Normal Limit.

This is an electronically authenticated report.
Note:(LL-Very Low, L-Low, HH-Very High)

Approved On : 05/08/2021 4:30:00 PM
Generated On : 05/08/2021 16:32




Dr Jinen M Shah
DNB (Medicine)FCCS (USA)

Babulal
 Baranda
 9
 42 years
 163 cm / 51 kg
 Male

HR 60/min
 Axis: P - QRS - T
 Intervals: RR 997 ms
 PR - ms
 QR5 102 ms
 QT 358 ms
 QTc 362 ms
 (Bazett)
 10 mm/mV



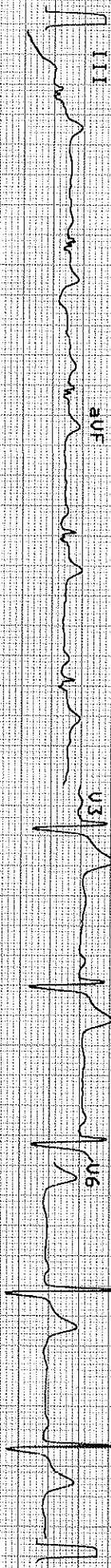

Patient's name : **BABULAL BARANDA**
Referred by : **Self**
Date : 05/08/2021
Patient's Id : BB66

Age/Sex : 42 Years/Male
Reg. No : 3421
Mobile : 9558489554
Ref ID. :

X RAY CHEST PA

Both lung fields appear clear.

No evidence of any active infiltrations or consolidation.

Cardiac size appears within normal limits.

Both costo-phrenic angles appear free of fluid.

Both domes of diaphragm appear normal.

Bony thorax appears normal.

COMMENT: No significant abnormality is detected.

----- End of Report -----

This is an electronically authenticated report.
Note:((LL-Very Low, L-Low, HH-Very High)

Jms
Dr. Jaimin Shah
DMRD
Consultant Radiologist

Approved On : 05/08/2021 2:38:00 PM
Generated On : 05/08/2021 14:38



Patient's name : BABULAL BARANDA
Referred by : Self
Date : 05/08/2021
Patient's Id : BB66

Age/Sex : 42 Years/Male
Reg. No : 3421
Mobile : 9558489554
Ref ID. :

USG ABDOMEN

Liver appears normal in size & echogenicity. No evidence of focal solid or cystic lesion seen. No evidence of dilatation of intra-hepatic biliary or portal radicals. PV is normal in caliber.

Gall bladder is normally distended. No evidence of calculus or mass seen. Gall bladder wall thickness appears normal.

Pancreas Visualized portion appears normal in size and echopattern. No evidence of focal lesions.

Spleen appears normal in size & echopattern. No evidence of focal lesions.

Both kidneys are normal in size, shape and position. C.M. differentiation on both sides is maintained. No evidence of hydronephrosis, calculus or solid mass on either side.

Urinary bladder is partially distended. No evidence of calculus or mass.

Prostate appears normal in size and echopattern. No evidence of focal lesions.

No evidence of free fluid in peritoneal cavity.

No evidence of para-aortic lymph adenopathy.

No evidence of dilated small bowel loops.

COMMENTS :

NO SIGNIFICANT ABNORMALITY DETECTED.

----- End of Report -----

This is an electronically authenticated report.
Note:((LL-Very Low, L-Low, HH-Very High)


Dr. Jaimin Shah
DMRD
Consultant Radiologist

Approved On : 05/08/2021 2:39:00 PM
Generated On : 05/08/2021 14:39



Patient's name : **BABULAL BARANDA**
Referred by : **Self**
Date : **05/08/2021**
Patient's Id : **BB66**

Age/Sex : **42 Years/Male**
Reg. No : **3421**
Mobile : **9558489554**
Ref ID. :

Eye Check - Up

RIGHT EYE

SP: +1.00
CY: -1.50
AX: 85

LEFT EYE

SP: +0.75
CY: -1.25
AX: 94

	Without Glasses	With Glasses
Right Eye	6/9	N.A
Left Eye	6/9	N.A

Near Vision: Right Eye -N/6, Left Eye - N/6

Fundus Examination: Within Normal Limits.

Colour Vision: Multi colour blindness.

Comments: Normal

Dr.Kejal Patel
MB,DO(Ophth)

Approved On : 05/08/2021 12:00:00 PM
Generated On : 05/08/2021 12:02

