

LETTER OF APPROVAL / RECOMMENDATION

To,

The Coordinator,  
Mediwheel (Arcofemi Healthcare Limited)  
Helpline number: 011- 41195959

Dear Sir / Madam,

**Sub: Annual Health Checkup for the employees of Bank of Baroda**

This is to inform you that the following employee wishes to avail the facility of Cashless Annual Health Checkup provided by you in terms of our agreement.

PARTICULARS	EMPLOYEE DETAILS
NAME	MR. RAM RADHEY SHYAM
EC NO.	55705
DESIGNATION	HEAD CASHIER "E" _II
PLACE OF WORK	FAIZABAD, FATEHGANJ ROAD
BIRTHDATE	26-10-1962
PROPOSED DATE OF HEALTH CHECKUP	12-03-2022
BOOKING REFERENCE NO.	21M55705100014298E

This letter of approval / recommendation is valid if submitted along with copy of the Bank of Baroda employee id card. This approval is valid from **09-03-2022** till **31-03-2022**. The list of medical tests to be conducted is provided in the annexure to this letter. Please note that the said health checkup is a **cashless facility** as per our tie up arrangement. We request you to attend to the health checkup requirement of our employee and accord your top priority and best resources in this regard. The EC Number and the booking reference number as given in the above table shall be mentioned in the invoice, invariably.

We solicit your co-operation in this regard.

Yours faithfully,

Sd/-

  
**Chief General Manager**  
**HRM Department**  
**Bank of Baroda**



(Note: This is a computer generated letter. No Signature required. For any clarification, please contact Mediwheel (Arcofemi Healthcare Limited))



भारत सरकार

Government of India



Issue Date: 27/11/2014



राधे श्याम राम

Radhey Shyam Ram

जन्म तिथि / DOB : 26/10/1962

पुरुष / MALE



7393 8307 3408



7393 8307 3408

मेरा आधार, मेरी पहचान

*Radhey Shyam Ram*

www.uidai.gov.in



help@uidai.gov.in



1947



7393 8307 3408



पता: एम.आई.जी. 27, कौशलपुरी कॉलोनी फेज  
1, कौशलपुरी कॉलोनी फेज, कौशलपुरी  
Address: M.I.G. 27, KAUSHALPURI  
COLONY PHASE 1, Faizabad, Faizabad,  
Uttar Pradesh, 224001

Print Date: 12/01/2021



Unique Identification Authority of India

भारतीय विशिष्ट पहचान प्राधिकरण





Age / Gender: 59/Male  
Patient ID: CHFD0546732122  
Patient Name: Mr.RADHEY SHYAM RAM

Date and Time: 12th Mar 22 11:48 AM



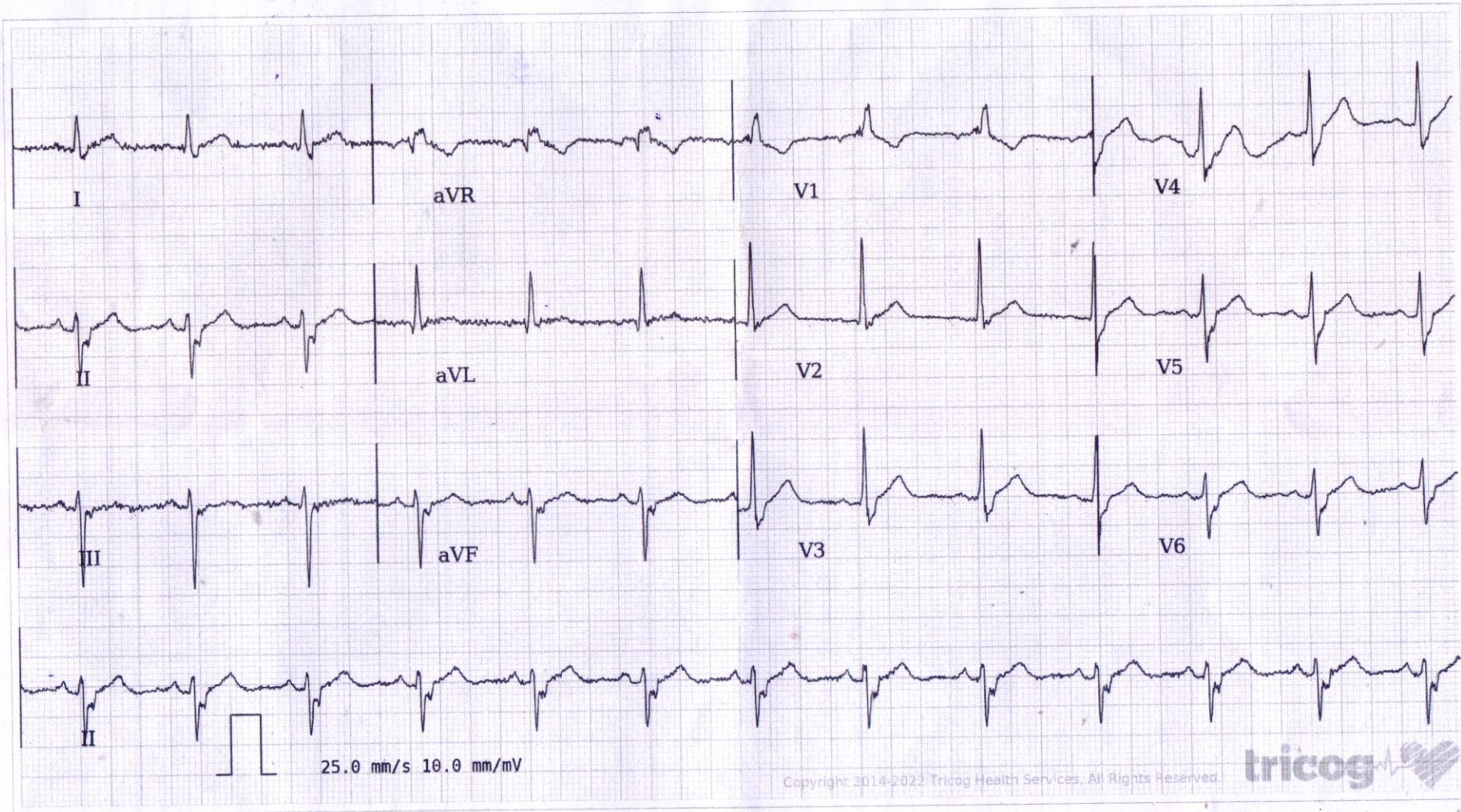

AR: 80bpm VR: 80bpm QRSD: 118ms QT: 380ms QTc: 438ms PRI: 150ms P-R-T: 72° -64° 41°

Sinus Rhythm, Right Bundle Branch Block, Left Axis Deviation. Concordant T waves noted in anterior leads. Rule out IHD. Please correlate clinically.

AUTHORIZED BY

Dr. Charit  
MD, DM: Cardiology

REPORTED BY

Dr. Vishwanath. A

63382