

CLUMAX DIAGNOSTICS



--- A MEDALL COMPANY ---

Date 22-Nov-2021 7:59 AM

Customer Name : **MRS.MARIA RASHMI PUNITHA D**DOB : **23 Oct 1988**Ref Dr Name : **MediWheel**Age : **33Y/FEMALE**Customer Id : **MED110725983**Visit ID : **421088901**

Email Id :

Phone No : **7204815339**Corp Name : **MediWheel**

Address :

Package Name : **Mediwheel Full Body Health Checkup Female Below 40**

S.No	Modality	Study	Accession No	Time	Seq	Signature
1	LAB	BLOOD UREA NITROGEN (BUN)				
2	LAB	CREATININE				
3	LAB	GLUCOSE - FASTING				
4	LAB	GLUCOSE - POSTPRANDIAL (2 HRS)				
5	LAB	GLYCOSYLATED HAEMOGLOBIN (HbA1c)				
6	LAB	URIC ACID				
7	LAB	LIPID PROFILE				
8	LAB	LIVER FUNCTION TEST (LFT)				
9	LAB	THYROID PROFILE/ TFT(T3, T4, TSH)				
10	LAB	URINE GLUCOSE - FASTING				
11	LAB	URINE GLUCOSE - POSTPRANDIAL (2 Hrs)				
12	LAB	COMPLETE BLOOD COUNT WITH ESR				
13	LAB	STOOL ANALYSIS - ROUTINE				
14	LAB	URINE ROUTINE				
15	LAB	BUN/CREATININE RATIO				
16	LAB	BLOOD GROUP & RH TYPE (Forward Reverse)				
17	OTHERS	Treadmill / 2D Echo	IND126889814690			

19	US	ULTRASOUND ABDOMEN	IND126889815292				<i>done</i>
20	OTHERS	EYE CHECKUP <i>→ Not Done.</i>	IND126889817756				
21	X-RAY	X RAY CHEST	IND126889818659				
22	ECHO	ELECTROCARDIOGRAM ECG	IND126889818721				<i>done</i>
23	OTHERS	Consultation Physician	IND126889818736				

Registered By

(PREETHA.R)

*HR - 160
wt - 67.4
BP - 110/80
pulse - 89
waist - 85
Hip - 100*

Customer Name	MRS.MARIA RASHMI PUNITHA D	Customer ID	MED110725983
Age & Gender	33Y/FEMALE	Visit Date	22/11/2021
Ref Doctor	MediWheel		

ABDOMINO-PELVIC ULTRASONOGRAPHY

LIVER shows normal in shape, size and has uniform echopattern. No evidence of focal lesion or intrahepatic biliary ductal dilatation. Hepatic and portal vein radicals are normal.

GALL BLADDER is moderately distended. Phrygian cap noted. No evidence of intraluminal calculi or calculi within the phrygian cap. Gall bladder wall is of normal thickness. CBD is of normal calibre.

PANCREAS has normal shape, size and uniform echopattern. No evidence of ductal dilatation or calcification.

SPLEEN shows normal shape, size and echopattern. Spleen measures 11.7cms in long axis and 4.4cms in short axis. No demonstrable Para -aortic lymphadenopathy.

KIDNEYS move well with respiration and have normal shape, size and echopattern. Cortico- medullary differentiations are well madeout. No evidence of calculus or hydronephrosis.

The kidney measures as follows:

	Bipolar length (cms)	Parenchymal thickness (cms)
Right Kidney	11.5	1.2
Left Kidney	10.7	1.1

URINARY BLADDER shows normal shape and wall thickness. It has clear contents. No evidence of diverticula.

UTERUS is anteverted and retroflexed, normal in size. It has uniform myometrial echopattern.

Endometrial thickness measures 8mm

Uterus measures as follows: LS: 7.8cms AP: 3.1cms TS: 4.9cms.

OVARIES are normal in size, shape and echotexture. No focal lesion seen.

Left ovary shows a large follicle measuring about 18 x 18mm.

Ovaries measure as follows: Right ovary: 3.3 x 1.6cms Left ovary: 3.8 x 2.1cms

Minimal free fluid is noted in the pelvis.

No evidence of pleural effusion.

IMPRESSION:

➤ NO SIGNIFICANT ABNORMALITY.

DR. H.K. ANAND
CONSULTANT RADIOLOGISTS

MS/ up


DR. MEERA S



CE 0537 LOT D 89 bpm

226 166 05

Vital Signs™

22.11.2021 9:16:47

ARIA RASHMI
D110725983

89 bpm
-- / -- mmHg

CLUMAX DIAGNOSTICS
THIPPASANDRA
BANGALORE

Female

QRS : 72 ms
QT / QTcBaz : 370 / 450 ms
PR : 142 ms
P : 62 ms
RR / PP : 676 / 674 ms
P / QRS / T : 88 / 66 / 35 degrees

CLUMAX DIAGNOSTICS
CONSULTANT
KMC
CLUMAX DIAGNOSTICS

Ischemic ST-T changes

14

V1
V2
V3
V4
V5
V6

aVR
aVL
aVF

II
III
aVF
II



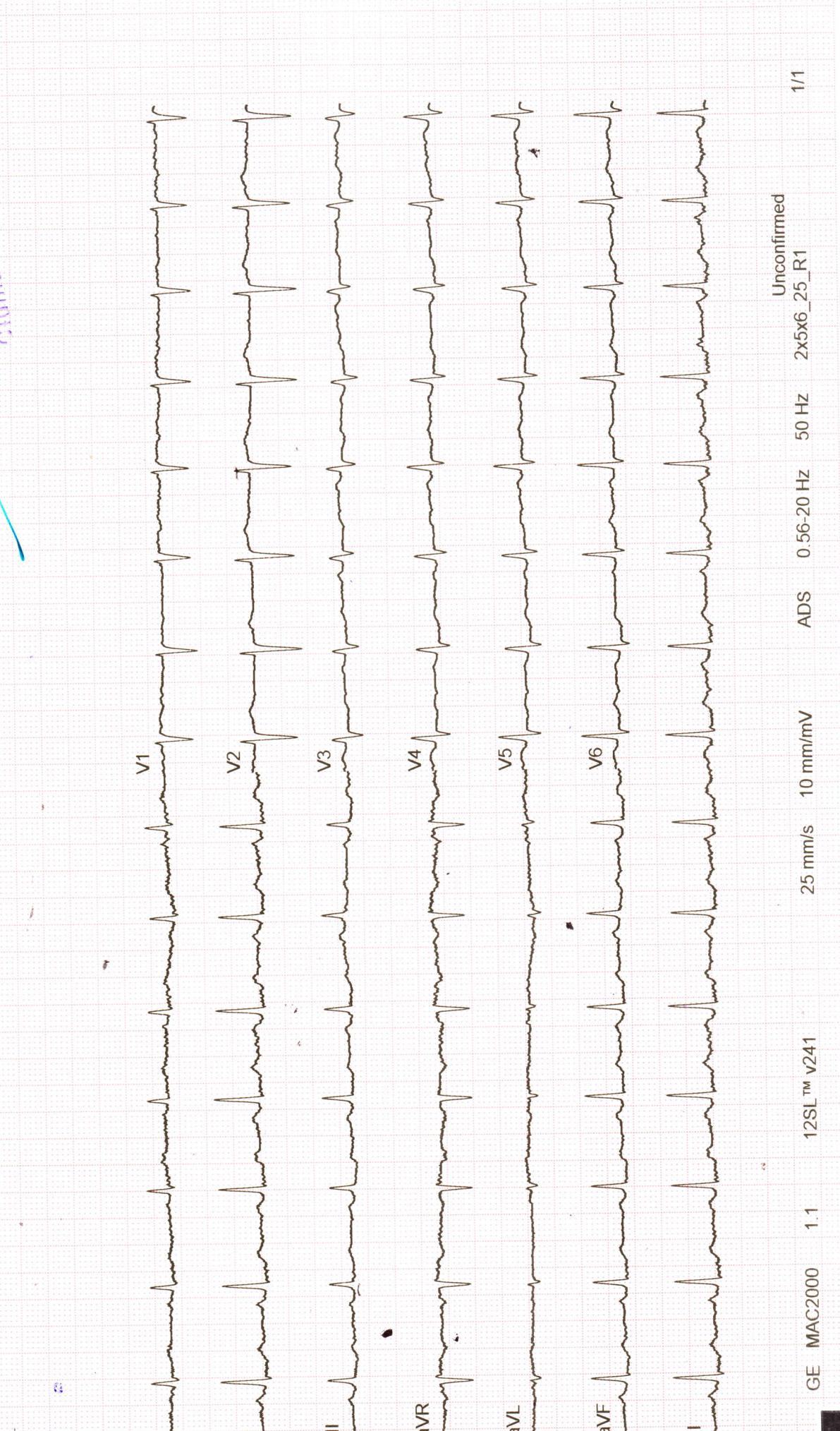

Customer Name	MRS.MARIA RASHMI PUNITHA D	Customer ID	MED110725983
Age & Gender	33Y/FEMALE	Visit Date	22/11/2021
Ref Doctor	MediWheel		

2 D ECHOCARDIOGRAPHIC STUDY

M mode measurement:

AORTA		: 2.5cms
LEFT ATRIUM		: 2.7cms
AVS		: ----
LEFT VENTRICLE	(DIASTOLE)	: 4.7cms
	(SYSTOLE)	: 3.2cms
VENTRICULAR SEPTUM	(DIASTOLE)	: 0.9cms
	(SYSTOLE)	: 1.2cms
POSTERIOR WALL	(DIASTOLE)	: 1.1cms
	(SYSTOLE)	: 1.3cms
EDV		: 104ml
ESV		: 40ml
FRACTIONAL SHORTENING		: 33%
EJECTION FRACTION		: 62%
EPSS		: ---
RVID		: 1.7cms

DOPPLER MEASUREMENTS:

MITRAL VALVE	: 'E' 0.83 m/s	'A' 0.64 m/s	NO MR
AORTIC VALVE	: 1.12 m/s		NO AR
TRICUSPID VALVE	: 'E' 1.86 m/s	'A' – m/s	NO TR
PULMONARY VALVE	: 0.90 m/s		NO PR



Customer Name	MRS.MARIA RASHMI PUNITHA D	Customer ID	MED110725983
Age & Gender	33Y/FEMALE	Visit Date	22/11/2021
Ref Doctor	MediWheel		

2D ECHOCARDIOGRAPHY FINDINGS:

Left ventricle : Normal size, Normal systolic function.
No regional wall motion abnormalities.

Left Atrium : Normal.

Right Ventricle : Normal.

Right Atrium : Normal.

Mitral valve : Normal, No mitral valve prolapsed.

Aortic valve : Normal, Trileaflet.

Tricuspid valve : Normal.

Pulmonary valve : Normal.

IAS : Intact.

IVS : Intact.

Pericardium : No pericardial effusion.

IMPRESSION:

- NORMAL SIZED CARDIAC CHAMBERS.
- NORMAL LV SYSTOLIC FUNCTION. EF: 62%.
- NO REGIONAL WALL MOTION ABNORMALITIES.
- NORMAL VALVES.
- NO CLOTS / PERICARDIAL EFFUSION / VEGETATION.

DR. K.S. SUBRAMANI. MBBS, MD, DM (CARDIOLOGY) FESC, FICC
SENIOR CONSULTANT INTERVENTIONAL CARDIOLOGIST
Kss/vp

Note:

- * Report to be interpreted by qualified medical professional.
- * To be correlated with other clinical findings.
- * Parameters may be subjected to inter and intra observer variations.

SUBRAMANI.K.S
MD, DM (CARDIOLOGY)
Consultant Cardiologist
KMC REG No : 46604
Glumax Diagnostics

