



भारत सरकार
Government of India



देवेश कुमार बाजपेई
Devesh Kumar Bajpai
जन्म तिथि/ DOB: 08/07/1983
पुरुष / MALE



5361 9817 7029

मेरा आधार, मेरी पहचान

Indra Diagnostic Centre Alambagh, Lucknow



Age / Gender: 37/Male
Patient ID: CDCA0103592122
Patient Name: Mr.DEVESH KUMAR BAJPAI

Date and Time: 18th Jun 21 9:30 AM



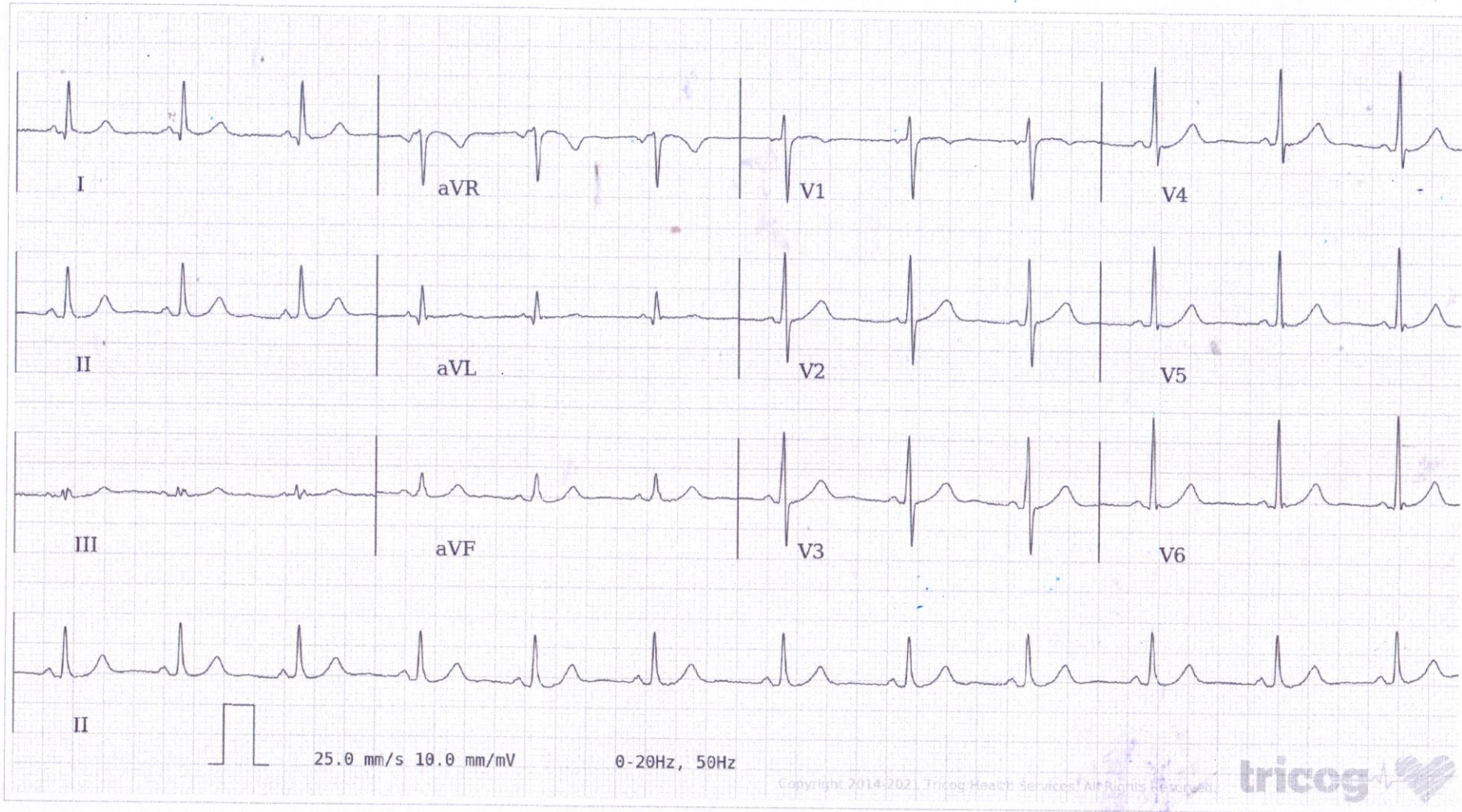

AR: 75 bpm VR: 75 bpm QRSD: 86 ms QT: 386 ms QTc: 431 ms PRI: 116 ms P-R-T: 42° 32° 51°

ECG Within Normal Limits: Sinus Rhythm, Normal Axis. Please correlate clinically.

AUTHORIZED BY

Charit

Dr. Charit
MD, DM: Cardiology

63382

REPORTED BY

H.L. Deepak

Dr Deepak

94933

Disclaimer: Analysis in this report is based on ECG alone and should only be used as an adjunct to clinical history, symptoms and results of other invasive and non-invasive tests and must be interpreted by a qualified physician.