D:626 CASE:1 KUMAR NILESH 08/06/2021 11:11:26
GE: 35Y 05M 23D MALE ALC ADVANCE IMAGING DIAGNOSTICS
65Cms 82Kg E95 PC COLONY KANKARBAGH PATNA

ATE : 92 bpm SINUS RHYTHM
-R : 651 ms
-R : 122 ms
RS : 102 ms
T : 352 ms
Tc : 408 ms
--AXIS--
: 60°
RS : 50° NORMAL ECG
: 41°

2 SL: REPORT FORMAT:3x4+1L SQ REF:DR MEDI WHEEL T P A B O B Dr.DR ABHISHEK KUMAR MBBS MD

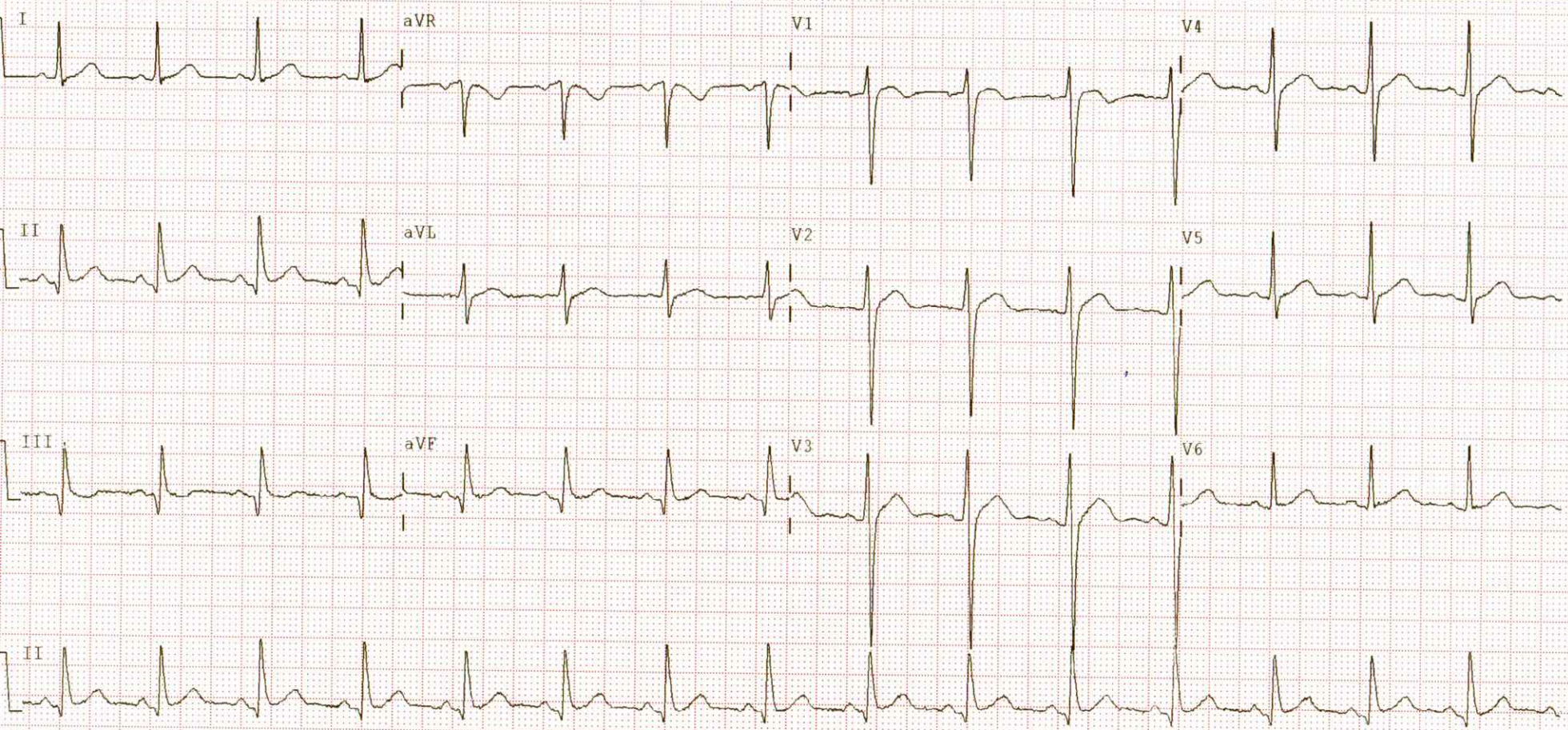

25mm/sec 10mm/mV Notch: ON BLC:ON 0.05- 35Hz ALLENGERS PISCES 1012(VER.--- 1.8) CLINICALLY CORRELATE THE FINDINGS.