



# PARKLINE DIAGNOSTICS PVT. LTD.

L.G. 3, 4 & 5, Bhuvana Towers, S.D. Road, Secunderabad - 500 003.


Tel : +91 40-2784 5852, 6649 1787, 7995421787, 7093445852, Fax : +91 40 2784 7864

Email parklinediagnostics@gmail.com www.parklinediagnostics.com



NABL Accredited  
Certificate No.MC-2566

## MEDICAL EXAMINATION REPORT

Name	P. RANJITH KUMAR		Date : 06/11/2021
Company	BANK OF BARODA		Reg. No. : 1478005
Contact No.	9490455388		Sex <input checked="" type="checkbox"/> M Age : <input type="checkbox"/> 35
Type	Pre-Emp		Emp. No.: RPI71055
	Overseas		Height 165 cm
	Annual	<input checked="" type="checkbox"/>	Weight 65 kg
Remarks	- Clinical & Lab. Parameters are WNL.		
Fitness Status	Medically Fit / Unfit		 Dr. K. VIKRAM Physician's Signature Reg.No. 8693

# COMPREHENSIVE MEDICAL EXAMINATION REPORT

NAME Mr. P. Rajith Kumar

AGE 35 yrs.

MARITAL STATUS Married CHILDREN : M  F

IDENTIFICATION (IF ANY) \_\_\_\_\_

## PAST HISTORY

Any family H/o : High Blood Pressure, Heart Disease, Tuberculosis, Diabetes, Asthma, Cancer

Any personal H/o Major illness like : Typhoid.....Jaundice.....Etc.

Any H/o STD.....Skin infection.....

H/o Blood Transfusion.....Recent Vaccination Covid 19 - 2 doses.

H/o Epilepsy.....Giddiness.....

H/o Surgery.....Fracture in the past.....

/NIL.  
2 doses.  
/NIL.

### Any Personal H/O.

High Blood Pressure, Heart Disease Tuberculosis, Diabetes, Asthma, Cancer

Drug Abuse, Drug Allergy, Micturition, Bowels, Alcohol, Smoking, Sleep, MC, Wt. Loss/Wt. Gain

Present illness / Medication NIL -

## GENERAL EXAMINATION

Conjunctiva :  
Skin :  
Ears :  
Nose :  
Throat & Oral Cavity :

N.A.D

Bone, Joints : N.A.D  
Nutritional Status : well nourished.  
Lymph Nodes : N.P.  
Edema Feet : /NIL  
Varicose Veins :

**Distant Vision : Near Vision :**

Right Eye: 6/6

With glasses / Without glasses

left Eye : 6/6

with glasses / without glasses

Colour Vision : BE normal

Right Eye: NG

With glasses / Without glasses

left Eye : NG

with glasses / without glasses

**Ophthalmologist's Signature**

*DR. KATTA*  
*(as)*  
*M.B.B.S., D.O., F.R.F.*  
*Regd. 55 (AMC)*

**Right Ear**

Hearing : in (N) limit

Rinee's Test ; +ve

Weber Test : Centralised

Discharge : No active ear discharge.

**Left Ear**

- do -

+ve.

(S) H. Reddy

**SYSTEMIC EXAMINATION**

Pulse : 72/min.

B.P. : 120 / 80 mmHg.

**Lungs :**

A. Shape of Chest

B. Breath Sounds +

C. Adventitious Sounds NIL

Bil. symmetrical

**Heart :**

A. Sounds S<sup>1</sup>S<sup>2</sup>

B. Murmurs NIL

**Abdomen : A. Liver**

B. Spleen N.P

C. Piles NIL

D. Any Lump NIL

**General :**

A. Hernia /

B. Hydrocele /NIL

C. Varicocele /

**Nervous System**

A. Higher Function :

B. Cranial Nerves :

C. Sensory System :

D. Motor System :

E. Jerks :

/  
(i)

**Breast :**

Rt -

Lt. -

## CANDIDATE'S DECLARATION

I hereby solemnly declare that I am not suffering from Asthma, Hypertension, Diabetes, Occult Psychological disorders or any other ailment which can be suppressed without my voluntary declaration.

**Date :**

**Place :**

P. Rajith Kumar,  
**Signature**

Note : General Physical Examination and Investigation included in the health check-up  
Have certain limitations and may not be able to detect all latent and asymptomatic diseases.  
Any new symptoms developing after the health check-up or persisting thereafter should be  
brought to the attention of the treating physician.

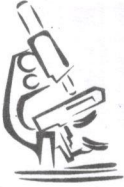

# PARKLINE DIAGNOSTICS PVT. LTD.

L.G. 3, 4 & 5, Bhuvana Towers, S.D. Road, Secunderabad - 500 003. Tel : +91 40-2784 5852, 6649 1787, 7995421787, 7093445852, Fax : +91 40 2784 7864 Email parklinediagnostics@gmail.com www.parklinediagnostics.com



NABL Accredited  
Certificate No.MC-2566

## ENT CONSULTATION

S.No. 1478445  
 Name Mr. P. Rangith Kumar  
 Emp.No.  
 Age 25 Yrs  
 Date  
 Sex M/F

### EARS :

Right

Left

EAC : patent no Cerumen - do -

TM : Intact, pearly white, - do -  
Cone of light (+)

TFT : Rinne's +ve  
Weber's - central

NOSE : Septum = (N). Bil. T's symmetrical (N). Pass - (N) not tender

THROAT : Oropharynx (N). Bil. V.C's & } (N) moving  
Arytenoids } bil

NECK : (N)

IMPRESSION: ENT clinically NAD.

Dr. D. Hari Krishna Reddy  
 MS (ENT)  
 Head & Neck Surgeon  
 Reg. No: 88379

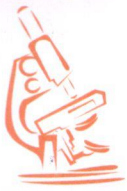

# PARKLINE DIAGNOSTICS PVT. LTD.

L.G. 3, 4 & 5, Bhuvana Towers, S.D. Road, Secunderabad - 500 003 Tel :+91 40-2784 5852, 6649 1787  
Fax : +91 40 2784 7864 Email parklinediagnostics@gmail.com www.parklinediagnostics.com



NABL Accredited  
Certificate No.MC-2566

## TEST REPORT

Name : Mr . P RANJITH KUMAR [171055]  
Age / Gender : 35 Years / Male  
Ref.By : Medi Wheel  
Req. No : BIL1478445

TID : UMR0577907  
Registered on : 06-Nov-2021 09:49 AM  
Reported On : 06-Nov-2021 12:32 PM

### DEPARTMENT OF ULTRASOUND Ultrasound Whole Abdomen

**LIVER** : Normal in size and echotexture. No focal lesions.  
No IHBD /CBD dilatation. Portal vein is normal in size.

**SPLEEN**: Normal in size and echotexture. No focal lesion seen.

**GALL BLADDER**: Well distended. No sludge / gall stones / sol.  
Gall bladder -Wall thickness is normal.  
No pericholecystic oedema.

**PANCREAS** : Normal in size and echotexture.No calcification / sol.  
Pancreatic duct is normal. No peripancreatic fluid collection.

**RIGHT KIDNEY** : 9.10 x 3.90 cms.  
Normal in size and echotexture.  
Cortical thickness is normal.  
No evidence of calculi / sol.  
Pelvi calyceal system is normal.

**LEFT KIDNEY** : 9.84 x 4.45 cms.  
Normal in size and echotexture.  
Cortical thickness is normal.  
No evidence of calculi / sol.  
Pelvi calyceal system is normal.

**URINARY BLADDER** : Well distended. Normal in contour.  
Wall thickness is normal. No calculus / sol.

**PROSTATE** : Normal in size and echotexture.  
No calcification / sol.  
No pre or para aortic adenopathy / ascites noted.

**IMPRESSION** : Normal Study.  
Clinical correlation

Dr.  MOHAN  
MD DMRD  
(Reg No. 8995)  
Consultant Radiologist

The Test marked with \*are not accredited by NABL

Lab Timings (Weekdays) : 7.00 am to 8.30 pm

Sundays & Holidays : 7.00 am to 1.00 pm

Radiologists Timings(Weekdays) : 7.30 am to 1.30 pm

& 5.30 pm to 7.30 pm  
Sundays & Holidays : 7.30 am to 9.30 am



# PARKLINE DIAGNOSTICS PVT. LTD.

L.G. 3, 4 & 5, Bhuvana Towers, S.D. Road, Secunderabad - 500 003 Tel : +91 40-2784 5852, 6649 1787  
Fax : +91 40 2784 7864 Email parklinediagnostics@gmail.com www.parklinediagnostics.com



NABL Accredited  
Certificate No.MC-

## TEST REPORT

Name : MR.P RANJITH KUMAR [171055]

Age / Gender : 35 Years / Male

Ref.By : -

Req.No



BIL1478445

TID/SID : UMR0577907/

Registered on : 06-Nov-2021 / 09:49 AM

Collected on : 06-Nov-2021 / 09:49 AM

Reported on : 06-Nov-2021 / 10:48 AM

Reference : Medi Wheel

### DEPARTMENT OF CARDIOLOGY

### 2D Echo/Doppler Study\*

Mitral Valve	Normal
Aortic valve	Normal
Tricuspid valve	Normal
Pulmonary valve	Normal
Aorta	2.27 cm
Left Atrium	2.69 cm
Left Ventricle	LVDD: 4.41 cm IVSd : 1.0 cm EF: 61 % LVDs: 2.98 cm LVPwd: 1.0 cm FS: 32 %
RWMA	Nil
Right Atrium	Normal
Right Ventricle	Normal
Pulmonary Artery	Normal
IAS	Intact
IVS	Intact
Pericardium	Normal
Svc / Ivc	Normal
Intracardiac Masses	Nil
Doppler Study	Mitral flow: E: 0.73 m/sec A: 0.4 m/sec E/A ratio : 1.69 Aortic flow : 0.9 m/sec Pulmonary flow : 0.6 m/sec
Colour Doppler	No MR / AR / TR / PR
Conclusion	No RWMA. Normal valves/ Normal chambers. No MR/ AR/ TR / PR Good LV/ RV function. No PE/ clot/ vegetation.

\* Sample processed at Parkline

--- End Of Report ---

Dr PANDURANGA  
MD., DM  
Consultant Interventional Cardiologist  
Reg No TSMC/FMR/09054

The Test marked with \*are not accredited by NABL

Lab Timings (Weekdays) : 7.00 am to 8.30 pm

Sundays & Holidays : 7.00 am to 1.00 pm

Radiologists Timings(Weekdays) : 7.30 am to 1.30 pm

Sundays & Holidays

& 5.30 pm to 7.30 pm

: 7.30 am to 9.30 am



# PARKLINE DIAGNOSTICS PVT. LTD.

L.G. 3, 4 & 5, Bhuvana Towers, S.D. Road, Secunderabad - 500 003 Tel : +91 40-2784 5852, 6649 1787

Fax : +91 40 2784 7864 Email parklinediagnostics@gmail.com www.parklinediagnostics.com



NABL Accredited  
Certificate No.MC-2566

## TEST REPORT

Name : Mr . P RANJITH KUMAR [171055]

TID : UMR0577907

Age / Gender : 35 Years / Male

Registered on : 06-Nov-2021 09:49 AM

Ref.By : Medi Wheel

Reported On : 06-Nov-2021 11:28 AM

Req. No : BIL1478445

### DEPARTMENT OF X-RAY X-Ray Chest PA View

Lung fields are clear.

Cardia is normal.

Hila are normal.

C P angles are free.

Bony cage is normal.

Soft tissues are normal.

**IMPRESSION** : NORMAL CHEST XRAY.

12

Dr. D.J. MOHAN  
MD DMRD  
(Reg No. 8995)  
Consultant Radiologist

The Test marked with \*are not accredited by NABL

Lab Timings (Weekdays) : 7.00 am to 8.30 pm

Radiologists Timings(Weekdays) : 7.30 am to 1.30 pm  
& 5.30 pm to 7.30 pm

Sundays & Holidays : 7.00 am to 1.00 pm

Sundays & Holidays : 7.30 am to 9.30 am

Free Home Visit for Sample Collection.

Call : 7995421787, 7093445852, 8121147282, 9885202212



ID: 1478445 06-11-2021 10:15:55 AM

BPL

MR.P.RANJITH KUMAR

Male 35Years

HR : 58 bpm  
P : 123 ms  
PR : 179 ms  
QRS : 85 ms  
QT/QTc : 376/371 ms  
P/QRS/T : 65/48/39 °  
RV5/SV1 : 1.224/0.652 mV

*hcm*  
Dr. M. SUDHIA  
MBBS, MD, DNB (Med), DNB (Cardiol), FICP  
PHYSICIAN & CARDIOLOGIST  
Regd. No. 0375  
2-239, Somasundaram Street,  
Secunderabad - 500 003.

Diagnosis Information:  
Sinus Bradycardia  
Poor R Wave Progression(V3,V4)

Report Confirmed by: