

Name : _____
Yrs _____ cm _____ Kg BP _____

Nishal Vishwakar

WNL

Heart Rate : 66 bpm

INTERVAL (ms)
PR: 122 QRS: 55
QT: 415 QTc: 439
ST: 25

AXIS (deg)
P : 23 QRS: 59
T : 28



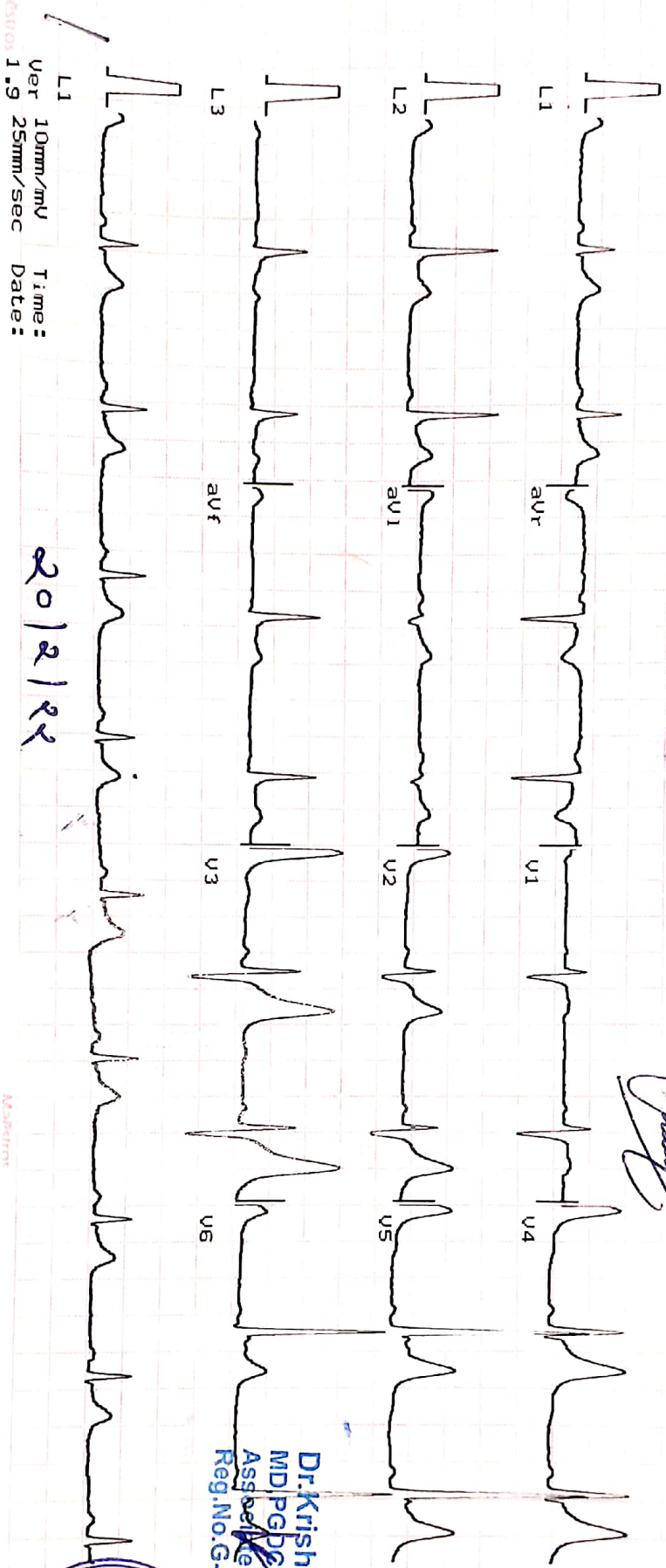

Ver 1.9
10mm/mV
25mm/sec
Time:
Date:

20/2/22

Dr. Krish P. Vaidya
MD PGDCC
Associate Consultant-Cardiology
Reg. No. G-50518





Heart & General Clinic

iCure Heart & Diet Clinic, 402, Epsilon tower, opp Pasha bhai park, Race course, Vadodara

:: PERSONAL HEALTH REPORT ::

NAME <i>Vishal Virulkar</i>		DATE <i>20/2/22</i>
		SR. NO. SEX. <i>M</i> AGE <i>29/M</i> HEIGHT <i>169cm</i> WEIGHT <i>63 k.g.</i>

HISTORY

Present History : *NO*
 Past Illness History : *NO* Diabetes/Hypertension/Tuberculosis/Asthma/Epilepsy
 Past Occupational History : *NO*
 Family History : *Father was paralysed since years ago*
 Personal History : *NO*
 Addiction : *NO* Tobacco/Gutkha/Smoking/Alcohol

GENERAL EXAMINATION

T.P.R. : *18* B.P. : *120/80* mm Hg :
 Pallor/Icterus/Cyanosis/Varicosity/Lymph Nodes/Thyroid/Oedema/NVE/Other : *NAD*

SYSTEMIC EXAMINATION

R.S. : *NAD*
 C.V.S. : *NAD*
 C.N.S. : *NAD*
 A.S. : *NAD*
 Musculo-skelet System : *NAD*

E.N.T. Ex. <i>NAD</i>	ACUITY OF VISION		RTE EYE	LT EYE
	Without Glass	DISTANT	<i>6/ 6</i>	<i>6/ 6</i>
Near		<i>6/ 6</i>	<i>6/ 6</i>	
Dental Ex.	With Glass	DISTANT	<i>6/</i>	<i>6/</i>
		Near	<i>6/</i>	<i>6/</i>
Skin Ex. <i>Rashes on the back</i>	COLOUR BLINDNESS <i>NAD</i>			
Psychic Ex. <i>NAD</i>				

REMARK

ADVICE

The Worker is FIT/UNFIT for the assigned job.



Dr. Krish P. Vaidya
 MD, *DR. KRISH VAIDYA*
 Associate Consultant-Cardiology
 Reg. No. *G-50510*

भारत सरकार
Government of India
विशाल आनंदराव विरुकर
Vishal Anandrao Virulkar



जन्म तारीख / DOB: 27/07/1992
पुरुष / Male
8454 9072 2062



माझे आधार, माझी ओळख





J K V LABORATORY



Name : VISHAL VIRULKAR
Ref By : ICURE HEART & DIET CLINIC

Age/Sex : 29 Yrs./M
Date : 20/02/2022
Report ID. : 7

BIOCHEMISTRY

<u>TEST</u>	<u>RESULT</u>	<u>UNIT</u>	<u>REFERENCE INTERVAL</u>
<u>FASTING (FBS)</u>			
Blood Glucose	: 72.0	mg/dL	70 - 110 mg/dL
<u>POST-PRANDIAL</u>			
Blood Glucose	: 101.0	mg/dL	80 - 140 mg/dL

Done By Fully Auto Analyzer MIURA, A-1004

EXAMINATION OF URINE

Sample	: FASTING
<u>PHYSICAL EXAMINATION</u>	
Quantity	: 10 mL
Colour	: PALE YELLOW
Transperancy	: CLEAR
Specific Gravity	: 1.030
Reaction	: ACIDIC
Deposits	: ABSENT
<u>CHEMICAL EXAMINATION</u>	
Albumin	: NIL
Sugar	: NIL
Acetone	: ABSENT
Bile Salts	: ABSENT
Bile Pigments	: ABSENT
Urobilinogen	: NORMAL : ~ < 1.0 mg/dL
Occult Blood	: ABSENT
Nitrate	: ABSENT
<u>MICROSCOPIC EXAMINATION</u>	
Pus Cells	: 0-1 / hpf
RBC	: NIL
Epithelial Cells	: NIL
Crystals	: NIL
Amorphous Phosphate	: NIL
Cast	: NIL



DR JIGAR SHAH (G23327)
M.D. Pathologist

Time : 7 a.m. to 9.00 p.m. • Emergency 24 Hrs.

FF-5, Pancham Elite, Khodiyar Nagar, New V.I.P. Road, Vadodara-390 022.
8320343731 / 9601969303 jkvlaboratory2021@gmail.com

Test Report are subject to technical limitations & should be clinically correlated. Laboratory may be contacted whenever required.



JKV LABORATORY



Name : VISHAL VIRULKAR
Ref By : ICURE HEART & DIET CLINIC

Age/Sex : 29 Yrs./M
Date : 20/02/2022
Report ID. : 7

HAEMOGRAM PROFILE

TEST

RESULT

Blood Group : "O"
Rh Factor : " POSITIVE "
(Anti D.)

END OF REPORT



DR JIGAR SHAH (G23327)
M.D. Pathologist


Heart & General Clinic

Ajanta Co-Operative Society, Nr. Fident Complex, Elora Park, Crossing Chhapra Road, Vadodra
390023 PH: 8758530074 EMAIL: sunnydigitalxray@yahoo.com [24 x 7 EMERGENCY SERVICE]



PATIENT'S NAME:	VISHAL	REF.BY	ICURE HEART & DIET CLINIC
AGE/SEX:	29/MALE	DATE:	20-02-22

X-RAY OF CHEST PA VIEW:

FINDING

BOTH LUNG FIELDS APPEAR CLEAR.

NO CONSOLIDATION OR MASS LESION IS SEEN.

BOTH CP ANGLES ARE CLEAR. CARDIAC SIZE APPEARS WITHIN

NORMAL LIMIT. TRACHEA IS CENTRAL IN POSITION. MEDIASTINAL SHADOW IS NORMAL.

BOTH DOMES OF DIAPHRAGM ARE NORMAL.

BONY THORAX UNDER VISION APPEARS NORMAL.

IMPRESSIONS : NO SIGNIFICANT ABNORMALITY DETECTED



DR. HIMANI VIRAPARA
Regn. No: G.28771
M.D. [Radiodiagnosis]
(CONSULTANT RADIOLOGIST)





J K V LABORATORY



FF-5, Pancham Elite, Khodiyar Nagar, New V.I.P. Road, Vadodara-390 022.
8320343731 / 9601969303M jkvlaboratory2021@gmail.com

Patient's Name : VISHAL VIRULKAR
Referred by : I Cure Heart & Diet Clinic
Date : 20/02/2022 11:06

Ref. No. : 9755
Age : 29 Years
Sex : Male

BIOCHEMICAL TESTS

Test Name	Result	Units	Biological Reference Interval
Uric Acid :	3.69	mg/dl	3.4 - 7.0

DR K K PATEL

MD (G-20476)

CONSULTANT PATHOLOGIST





J K V LABORATORY

FF-5, Pancham Elite, Khodiyar Nagar, New V.I.P. Road, Vadodara-390 022.
8320343731 / 9601969303M jkvlaboratory2021@gmail.com



Patient's Name : VISHAL VIRULKAR
Referred by : I Cure Heart & Diet Clinic
Date : 20/02/2022 11:06

Ref. No. : 9755
Age : 29 Years
Sex : Male

THYROID FUNCTION TEST

Test Name	Result	Units	Biological Reference Interval
Serum T3 :	1.12	ng/ml	[0.60 - 1.81]
Serum T4 :	6.7	µg/dl	[4.50 - 10.90]
Serum TSH : (CHEMILUMINESCENCE)	3.520	µIU/ml	[0.55 - 4.78]

Thyroid stimulating hormone (TSH) is synthesized and secreted by the anterior pituitary in response to a negative feedback mechanism involving concentrations of FT3 (free T3) and FT4 (free T4). Additionally, the hypothalamic tripeptide, thyrotropin-releasing hormone (TRH), directly stimulates TSH production. TSH stimulates thyroid cell production and hypertrophy, also stimulate the thyroid gland to synthesize and secrete T3 and T4. Quantification of TSH is significant to differentiate primary (thyroid) from secondary (pituitary) and tertiary (hypothalamus) hypothyroidism. In primary hypothyroidism, TSH levels are significantly elevated, while in secondary and tertiary hypothyroidism, TSH levels are low.

TSH levels During Pregnancy :

- First Trimester : 0.1 to 2.5 µIU/mL
- Second Trimester : 0.2 to 3.0 µIU/mL
- Third trimester : 0.3 to 3.0 µIU/mL

Reference : Carl A.Burtis,Edward R.Ashwood,David E.Bruns. Tietz Textbook of Clinical Chemistry and Molecular Diagnostics. 5th Edition. Philadelphia: WB Saunders,2012:2170

DR K K PATEL

MD (G-20476)

CONSULTANT PATHOLOGIST





J K V LABORATORY



FF-5, Pancham Elite, Khodiyar Nagar, New V.I.P. Road, Vadodara-390 022.
8320343731 / 9601969303 M jkvlaboratory2021@gmail.com

Patient's Name : VISHAL VIRULKAR
Referred by : I Cure Heart & Diet Clinic
Date : 20/02/2022 11:06

Ref. No. : 9755
Age : 29 Years
Sex : Male

LIVER FUNCTION TEST

Test Name	Result	Units	Biological Reference Interval
S.G.P.T. (ALT) :	28.6	U/L	30- 65
S.G.O.T. (AST) :	24.5	IU/L	[Female: 0 - 31] [Male: 0 - 35]
S. Alkaline Phosphatase :	91	IU/L	[upto 15 yrs Female 50-162] [>20 yrs Female 42 - 141] [>20 yrs Male 53 - 119]
S. Bilirubin (Total) :	0.87	mg/dl	[0.1 to 1.2]
S. Bilirubin (Direct) :	0.33	mg/dl	[0.0 to 0.3]
S. Bilirubin (Indirect) :	0.54	mg/dl	[0.0 to 0.9]
S. Proteins: (Total) :	7.01	gm/dl	[6.6 to 8.8]
S. Albumin :	4.12	gm/dl	[3.5 to 5.2]
S. Globulin :	2.89	gm/dl	[2.5 to 3.0]
A/G Ratio :	1.4		
G.G.T. : (Gamma-Glutamyl Transferase)	32.5	IU/L	[8 to 78]


DR. K. K. PATEL
MD (G-20476)
G-23327
CONSULTANT PATHOLOGIST



JKV LABORATORY

FF-5, Pancham Elite, Khodiyar Nagar, New V.I.P. Road, Vadodara-390 022.
8320343731 / 9601969303M jkvlaboratory2021@gmail.com



Patient's Name : VISHAL VIRULKAR
Referred by : I Cure Heart & Diet Clinic
Date : 20/02/2022 11:06

Ref. No. : 9755
Age : 29 Years
Sex : Male

RENAL FUNCTION TEST

Test Name	Result	Units	Biological Reference Interval
Blood Urea :	30.1	mg/dl	[12.6 to 42.6]
Blood Urea Nitrogen :	14.0	mg/dl	[8 to 23]
Serum Creatinine :	0.78	mg/dl	[Male : 0.6 to 1.1] [Female : 0.5 to 0.9]


DR K K PATEL
Reg. G-20476
CONSULTANT PATHOLOGIST
(Pathology)



JKV LABORATORY

FF-5, Pancham Elite, Khodiyar Nagar, New V.I.P. Road, Vadodara-390 022.
8320343731 / 9601969303M jkvlaboratory2021@gmail.com



Patient's Name : **VISHAL VIRULKAR**
Referred by : I Cure Heart & Diet Clinic
Date : 20/02/2022 11:06

Ref. No. : 9755
Age : 29 Years
Sex : Male

LIPID PROFILE

Test Name	Result	Units	Biological Reference Interval
Cholesterol :	148.6	mg/dl	Desirable level/low risk : < 200 Borderline level/moderate risk : 200-250 Elevated level/ high risk : > 250
Triglyceride :	114.3	mg/dl	Normal : <150 Borderline high :150-200 High : > 200
HDL Cholesterol :	55.0	mg/dl	Desirable level/low risk : >60 Borderline level/moderate risk : 35-60 Elevated level/ high risk : <35
LDL Cholesterol :	70.74	mg/dl	Desirable level/low risk : <130 Borderline level/moderate risk : 130-159 Elevated level/ high risk : >159
VLDL :	22.86	mg/dl	Upto 34
Chol./HDL Ratio :	2.7		
LDL/HDL Ratio :	1.3		Desirable level/low risk : 0.5-3.0 Borderline level/moderate risk : 3.0-6.0 Elevated level/ high risk : >6.0
Total Lipids :	611.5	mg/dl	400 - 1000


DR K K PATEL
G-23327
MD (G-20476)
CONSULTANT PATHOLOGIST



J K V LABORATORY

FF-5, Pancham Elite, Khodiyar Nagar, New V.I.P. Road, Vadodara-390 022.
8320343731 / 9601969303 M jkvlaboratory2021@gmail.com



Patient's Name : VISHAL VIRULKAR
Referred by : I Cure Heart & Diet Clinic
Date : 20/02/2022 11:06

Ref. No. : 9755
Age : 29 Years
Sex : Male

HEMOGRAM

Test Name	Result	Units	Biological Reference Interval
Hemoglobin :	13.8	g/dl	[13.0-18.0]
Total RBC Count :	4.87	mill/cmm	[4.7-6.0]
<u>Blood Indices</u>			
P.C.V :	43.6	%	[42-52]
M.C.V. :	89.53	femtolitre	[78-100]
M.C.H. :	28.34	pg	[27-31]
M.C.H.C. :	31.7	g/dl	[32-36]
R.D.W. :	13.0	%	[11.5-14.0]
Total WBC Count :	5900	/cmm	[4000-10000]
Platelet Count :	211000	/cmm	150000-450000
<u>Differential WBC Count</u>			
Polymorphs :	55	%	[60 - 70]
Lymphocytes :	38	%	[20 - 40]
Eosinophils :	02	%	[1 - 4]
Monocytes :	05	%	[2 - 6]
Basophils :	00	%	[0 - 1]
MPV :	9.0		
PDW-CV :	12.3		
PDW-SD :	13.2		
PCT :	0.28		
P-LCR :	27.4		
<u>Erythrocyte Sedimentation Rate</u> [Modified Westergren]			
After 1 hour :	05	mm	[M: 1 - 7 / F: 3 - 12]


DR K K PATEL
Reg. No. 23207
MD (G-20476)
CONSULTANT PATHOLOGIST


Heart & General Clinic

2D Echocardiography & Color Doppler Report

iCure Hear care, 402, Epsilon tower, opp Pasha bhai park, Race course, Vadodara

Name :Mr Vishal Virulkar Age/ Sex : 29yrs/MALE		Date: 20/02/2022
MEASUREMENTS		OBSERVED
AORTIC ROOT	[22-33]	29
LEFT ATRIUM	[29-40]	31
LEFT VENTRICLE [ES]	[22-37]	28
LEFT VENTRICLE [ED]	[39-51]	42
RIGHT VENTRICLE [ED]	[13-24]	21
I.V.S THICKNESS	[8 - 10]	09
L.V.P.WALL THICKNESS[ED]	[8 - 10]	09
I.V.S / L.V.P.W RATIO		-
L V EJECTION FRACTION	[50-70]	60%
FRACTIONAL SHORTENING	[27- 43]	40%

MOTION:

I.V.S.: Normal

L.V.P.W: Normal

VALVES:

ANTERIOR MITRAL

POSTERIOR MITRAL

LEAFLET : NORMAL

LEAFLET : NORMAL

EF - SLOPE : NORMAL

STRUCTURE : NORMAL

DE EXCN : NORMAL

MOTION : NORMAL

EPSS : NORMAL

SUB VAL FUSION : NORMAL

AORTIC VALVE : NORMAL

TRICUSPID VALVE : NORMAL

PULMONARY VALVE : NORMAL

RVOT : NORMAL

OTHER ABNORMALITIES : NIL

CALCIFICATION: NIL

DOPPLER EVALUATION:

Structure	Flow Velocity	
MV	E - 1.96	A- 2.15
AV	1.4	
TV	1.8	
PV	1.9	
SHUNT	NIL	



Dr. Krish P. Vaidya
MD, PGCC
Associate Consultant-Cardiology
Reg. No. G-50510
Dr. Krish Vaidya
MD. G-50510

 **icure™**
Heart & General Clinic

CONCLUSION:

Fair LV systolic function. [LV EF – 60%]
No RWMA
Normal Cardiac Chambers
NO LVDD
No MR, No MS
No AR, No AS
Normal values & blood flow velocities.
No TR, NO PAH
No e/o PE / PAH / clot / shunt.



Dr. Krish P. Vaidya
MD, FC (CC)
Associate Consultant - Cardiology
Reg. No. G-50510

NAME : Mr Vishal Virulkar	AGE: 29 Y/M	DATE : 20/02/2022
---------------------------	-------------	-------------------

ULTRASOUND WHOLE ABDOMEN
(Screening Only)

Liver is normal in size and shows normal parenchymal reflectivity. No focal lesion is seen. Hepatic veins appear normal. There is no evidence of any dilated intra hepatic biliary radicals.

Portal Vein appears normal in diameter. **Common Bile Duct** is of normal diameter.

Gallbladder is distended with normal wall thickness. There is no evidence of gallstones. No evidence of peri-cholecystic fluid or probe tenderness.

Pancreas is normal in size and shows homogenous reflectivity. There is no evidence of any calcification or ductal dilatation.

Spleen is normal size and shows a homogenous echotexture. There is no evidence of any focal lesion.

Both Kidneys are normal in position and size. They show normal cortical reflectivity and cortico-medullary distinction. Right kidney measures 95x48mm. Left kidney measures 90x51mm. There is no evidence of renal calculi, hydronephrosis or mass seen.

Bladder is well distended and shows normal wall thickness. No evidence of intra-luminal mass or calculi.

Prostate gland is normal in size. It has smooth outlines and normal reflectivity. There is no evidence of ascites.

No evidence of any gross bowel mass seen.

No evidence of any aorto-caval or mesenteric root lymphadenopathy.

Appendix cannot be imaged. No mass or collection in right iliac fossa.

CONCLUSION: No sonographic abnormality is seen.

Mehul Prajapati

DR. MEHUL PRAJAPATI
CONSULTANT RADIOLOGIST

