



भारत सरकार

Government of India



दयावंती पुष्पद

Dayavanti Pushpad

जन्म तिथि/DOB: 12/05/1986

महिला/ FEMALE



7517 2408 7193

VID : 9110 9221 1984 7975

मेरा आधार, मेरी पहचान





भारतीय विशिष्ट पहचान प्राधिकरण

Unique Identification Authority of India

पता:  
मनीष श्रीमली, 210, बाग फूटी बॉडी हनुमानजी मंदिर के  
पास, भोपाल, रेलवे स्टेशन मार्ग, हुजुर, भोपाल,  
मध्य प्रदेश - 462010

**Address:**

C/O MANISH SHRIMALI, 210, BAGH  
FOOTI BOADI NEAR HANUMANJI  
MANDIR, Bhopal, RAILWAY STATION  
ROAD, Huzur, Bhopal,  
Madhya Pradesh - 462010



QR Code with Photograph

7517 2408 7193

VID : 9110 9221 1984 7975



1947



help@uidai.gov.in

www

www.uidai.gov.in



Scanned with OKEN Scanner



# CITI MULTI SPECIALITY HOSPITAL

MIG -215 216, Gautam Nagar, Govindpura, Bhopal-462023 (M.P.)  
Phone No. : 0755-4272669, 4250134



Patient Name : MRS DAYAWANTI PUSHPAD



CMSH23/23901

Age/Gender : 37 Yrs/Female

Registration Date : 14/10/2023 10:15 AM

Ref. Dr. : Dr. APOLLO CLINIC

Collection Date : 14/10/2023 10:19 AM

Center : INSURANCE

Report Date : 15/10/2023 01:44 PM



## BIOCHEMISTRY REPORT

Test Description	Result	Unit	Biological Reference Ranges
Post-Prandial Blood Sugar After Taking Method : Hexokinase	101.3 Meal	mg/dl	70 - 140

### Interpretation:-

Normal: 70-140

Impaired Glucose Tolerance: 140-200

Diabetes mellitus:  $\geq 200$

(on more than one occasion)

\*\*\*\* End of the report\*\*\*\*

*This report is not valid for medico legal aspects. This is just a professional opinion not the final. Kindly correlate clinically because of technical, lack of clinical information and physical findings, if any disparity noted please inform.*

Dr. Subhash Parmar  
Consultant Pathologist

MER- MEDICAL EXAMINATION REPORT

Date of Examination	14-10-2023		
NAME	MRS. DAYAVANTI PUSHPAD		
AGE	37	Gender	F
HEIGHT(cm)	152	WEIGHT (kg)	52-1 kg
B.P.	110/70 mm/Hg		
ECG	WNL		
X Ray	NORMAL		
Vision Checkup	Color Vision : NORMAL		
	Far Vision Ratio : NORMAL		
	Near Vision Ratio : NORMAL		
Present Ailments	NO ACTIVE COMPLAINTS		
Details of Past ailments (If Any)	H/O - MIGRAINE		
Comments / Advice : She /He is Physically Fit	SHE IS PHYSICALLY FIT		

CITI MULTISPECIALITY HOSPITAL  
MIG- 216, Gautam Nagar,  
Govindpura, Bhopal (M.P.)  
Ph.: 0755-4250134, 4272669

Dr. OUJWAL GUPTA  
MBBS  
Reg. No: MP-23369

Signature with Stamp of Medical Examiner



# CERTIFICATE OF MEDICAL FITNESS

This is to certify that I have conducted the clinical examination

of MRS. DAYAVANTI PUSHPAD on 14-10-2023

After reviewing the medical history and on clinical examination it has been found that he/she is

	Tick
<ul style="list-style-type: none"> <li>• Medically Fit</li> </ul>	✓
<ul style="list-style-type: none"> <li>• Fit with restrictions/recommendations</li> </ul> <p>Though following restrictions have been revealed, in my opinion, these are not impediments to the job.</p> <p>1.....</p> <p>2.....</p> <p>3.....</p> <p>However the employee should follow the advice/medication that has been communicated to him/her.</p> <p>Review after _____</p>	✗
<ul style="list-style-type: none"> <li>• Currently Unfit. Review after _____ recommended</li> </ul>	✗
<ul style="list-style-type: none"> <li>• Unfit</li> </ul>	✗

**CITI MULTISPECIALTY HOSPITAL**  
MIG- 216, Gayam Nagar,  
Govindpura, Bhopal (M.P.)  
Ph.: 0755-4250134, 4272669

**Dr. OUJWAL GUPTA**  
MBBS  
Reg. No.: MP-23369  
Dr. Oujwal Gupta  
**Medical Officer**  
**The Apollo Clinic, (Location)**

*This certificate is not meant for medico-legal purposes*



# CITI MULTI SPECIALITY HOSPITAL

MIG -215 216, Gautam Nagar, Govindpura, Bhopal-462023 (M.P.)  
Phone No. : 0755 - 4250134  
Mobile No. : 7222909795, 7222909796, 9303135719



o/c  
NO-GLC COMPLAINT

MRS. DALAVANTI  
PUSHPAD  
37/AC

14/10/23



o/c  
VA { (R) - HAS  
(L) - HAS

NO-WAZHAR-DISCHARGE IN BOTH EYE  
CLEAR-VISION IN GLC



Empanelled with : State Government, M.P.Police, ESIC, HPCL, Punjab National Bank, Indian Bank Food Corporation of India, Ayushman Bharat



# CITI MULTI SPECIALITY HOSPITAL

MIG -215 216, Gautam Nagar, Govindpura, Bhopal-462023 (M.P.)  
Phone No. : 0755 - 4250134  
Mobile No. : 7222909795, 7222909796, 9303135719



MRS. DAYAVANTI PUSHPAD 37 IF 14-10-2023

NO ANY ACTIVE COMPLAINTS

H/O. MIGRANE

EAR /  
NOSE / NORMAL EXAMINATION  
THROAT /

O/E

BP-110/70 MM/HG  
PULSE- 75/MIN  
SPO2- 96%  
RR- 21/MIN  
CUS - S<sub>1</sub>S<sub>2</sub> PRESENT  
CNS - CONSCIOUS  
ORIENTED  
PIA - SOFT  
PIS - BIL - CLEAR

CANDIDATE ZS FJT

*[Signature]*

Empanelled with : State Government, M.P. Police, ESIC, HPCL, Punjab National Bank, Indian Bank  
Food Corporation of India, Ayushman Bharat



# CITI MULTI SPECIALITY HOSPITAL

MIG -215 216, Gautam Nagar, Govindpura, Bhopal-462023 (M.P.)  
Phone No. : 0755 - 4250134  
Mobile No. : 7222909795, 7222909796, 9303135719



Name of Patient : MRS. DAYAVANTI

Age/Sex : 37Y/ F

Date : 14/10/2023

## USG ABDOMEN & PELVIS

Liver ; : Normal in size shape and echopattern .

Gall Bladder : Normal in size shape and echopattern .

Spleen : Normal in size, shape and echotexture.

Pancreas : Normal in size, shape and echotexture.

Kidneys :Both kidney is normal in size, shape axis and position. Cortico medullary differentiation are normal.

Uterus & Ovaries : Normal size, shape and echotexture

Urinary bladder : Urinary bladder is empty.

IVC & ABDOMINAL AORTA:-IVC and abdominal aorta are normal.

Retroperitoneum ; No lymphadenopathy seen .No free fluid or ascites

IMPRESSION; :

**NORMAL STUDY**

**CONSULTANT RADIOLOGIST**

For Emergency Contact: 7771008660  
Sister Concern: Citi Hospital, 115 Zone II MP Nagar, Bhopal 462011, Ph: 0755-487772- 73

**Empanelled with** : State Government, M.P.Police, ESIC, HPCL, Punjab National Bank, Indian Bank  
Food Corporation of India, Ayushman Bharat









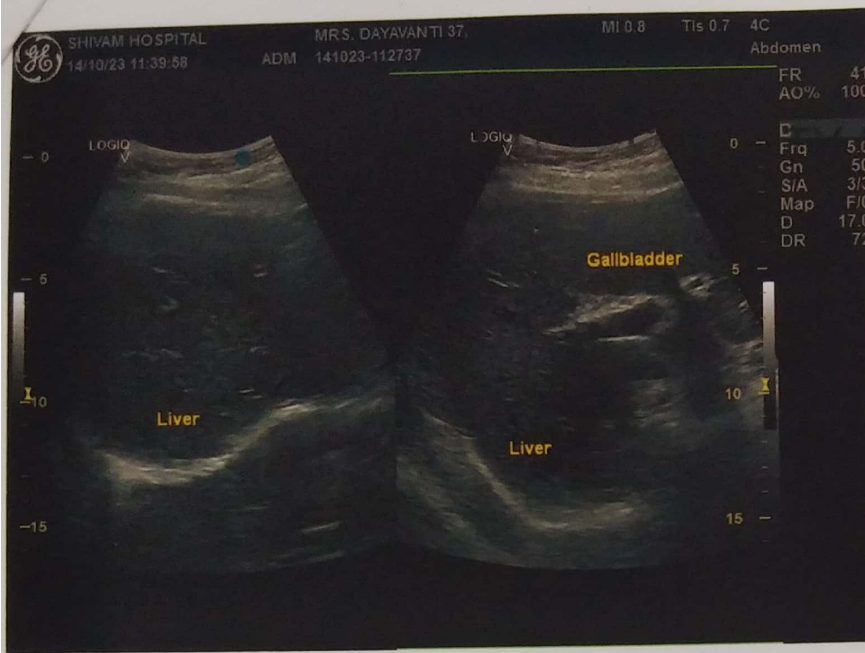

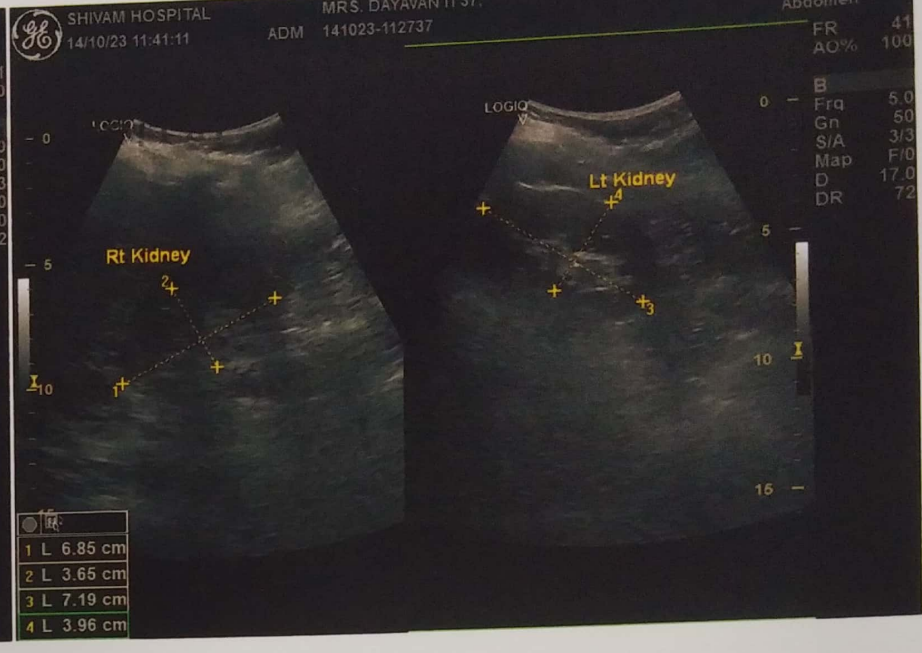

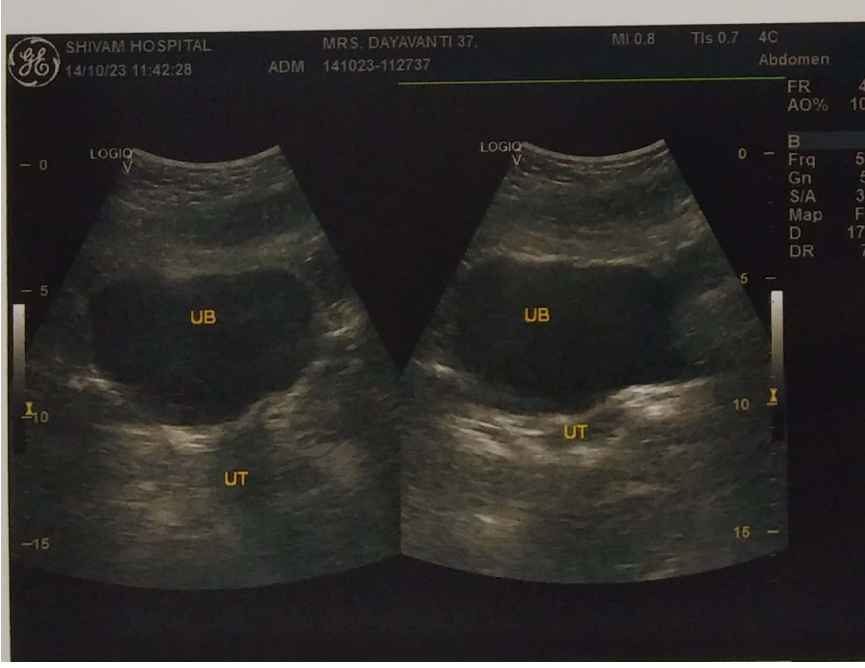

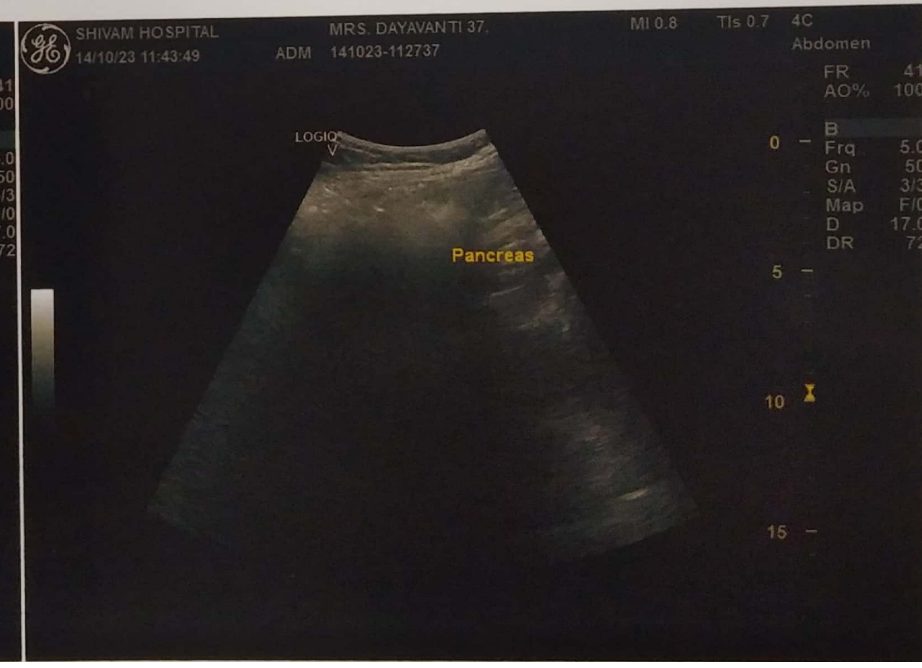

# CITI MULTI SPECIALITY HOSPITAL

MIG -215 216, Gautam Nagar, Govindpura, Bhopal-462023 (M.P.)  
Phone No. : 0755 - 4250134  
Mobile No. : 7222909795, 7222909796, 9303135719



NAME: MRS. DAYAVANTI

AGE : 37Y/F

REF: DR. S. S. GUPTA

DATE-14/10/23

## 2D- ECHO COLOUR DOPPLER EVALUATION:-

- ❖ All cardiac valves are normal
- ❖ Normal great vessel relationship
- ❖ Normal Four chambered heart
- ❖ No intracardiac shunt.
- ❖ Normal LV size with normal LV function LVEF-65%
- ❖ No LV thrombus or clot seen
- ❖ No pericardium effusion.

### ❖ FINAL IMPRESSION

Normal LV size with normal LV function LVEF-65%

Dr. S S Gupta, MD

Consultant Echocardiologis

For Emergency Contact: 7771008660

Sister Concern: Citi Hospital, 115 Zone II MP Nagar, Bhopal 462011, Ph: 0755-487772- 73

Empanelled with : State Government, M.P.Police, ESIC, HPCL, Punjab National Bank, Indian Bank  
Food Corporation of India, Ayushman Bharat



Scanned with OKEN Scanner

**CITI MULTI SPECIALITY HOSPITAL**  
**MIG-215-216 GAUTAM NAGAR GOVINDPURA, BHOPAL**  
**MOB-7987913713**

Name: MRS. DAYAVANTI 37

Patient Id: 141023-112737

Date: 14/10/2023

Birthdate: 01/01/1986

Sex: Female

Accession #:

Perf.Physician:

Ref.Physician:

Operator: ADM

**M-MODE & PW**

D-E Excursion	1.66 cm
E-F Slope	0.09 m/s
EPSS	0.70 cm
Ao Diam	1.82 cm
LA Diam	2.19 cm
AV Cusp	0.80 cm
LA/Ao	1.21
Ao/LA	0.83
RVIDd	2.46 cm
IVSd	1.02 cm
LVIDd	3.53 cm
LVPWd	1.07 cm
IVSs	1.18 cm
LVIDs	2.30 cm
LVPWs	1.18 cm
EDV(Teich)	51.99 ml
ESV(Teich)	18.14 ml
EF(Teich)	65.10 %
%FS	34.85 %
SV(Teich)	33.85 ml
Time	743.72 ms
HR	81 BPM
CO(Teich)	0.00 l/min

Print Date



Scanned with OKEN Scanner



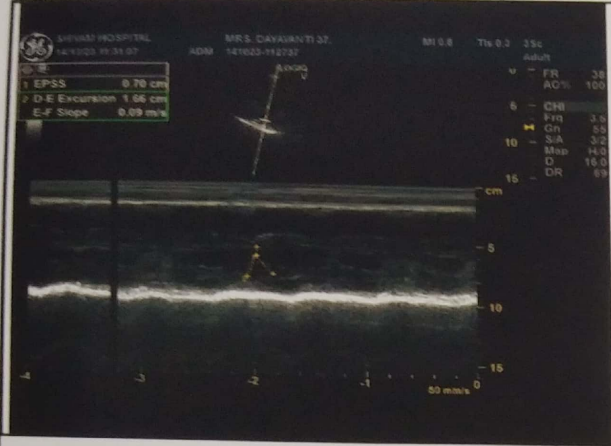

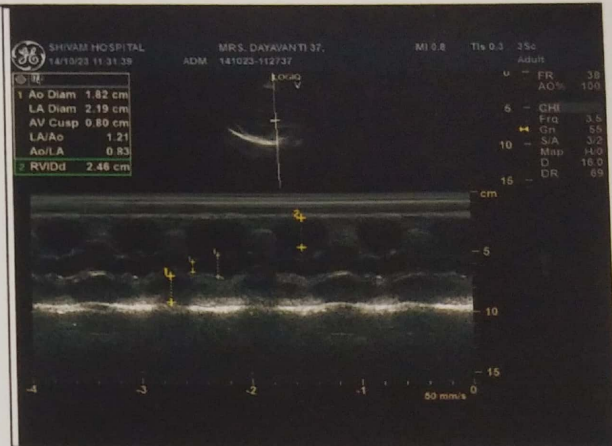

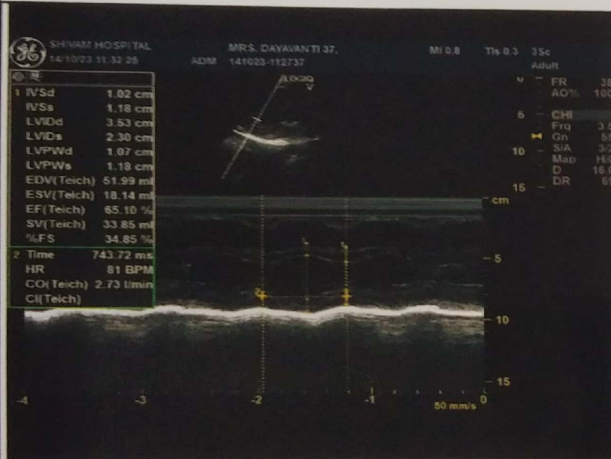

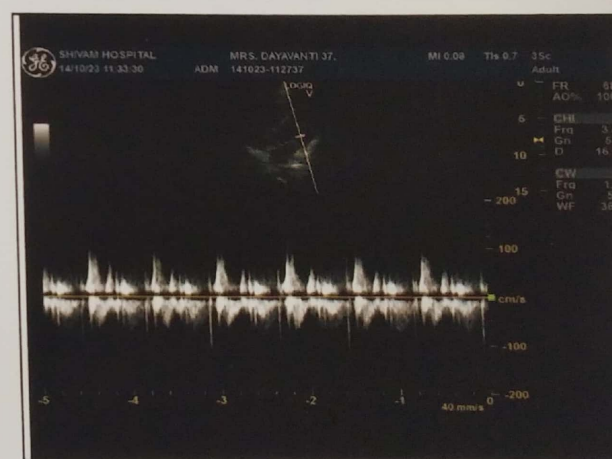

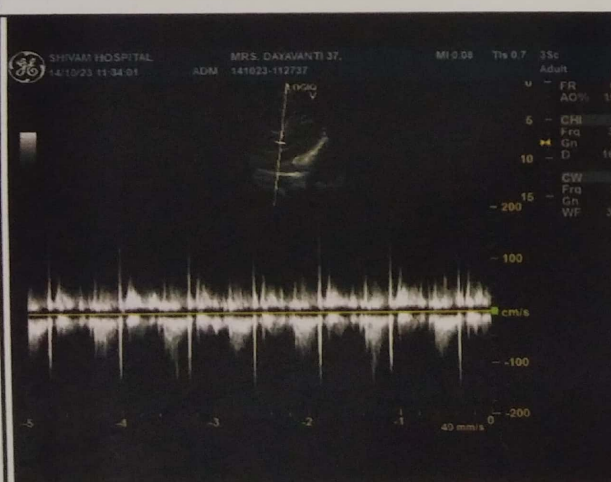

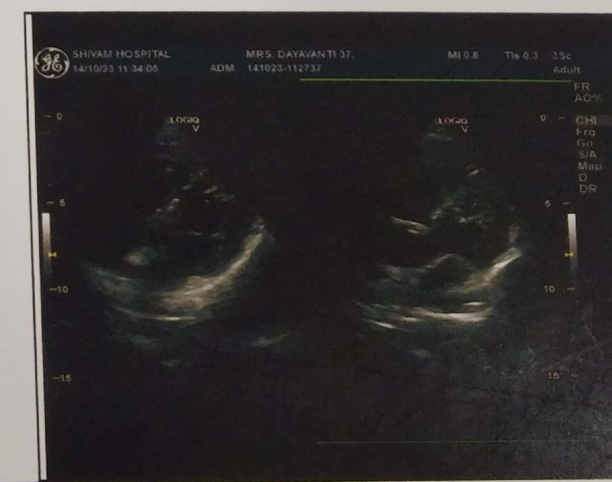

RT

PA

14.10.023

Name: MRS. DAYAVANTI PUSHPAD 37 Y/F

Sex: F





# CITI MULTI SPECIALITY HOSPITAL

MIG -215 216, Gautam Nagar, Govindpura, Bhopal-462023 (M.P.)  
Phone No. : 0755 - 4250134  
Mobile No. : 7222909795, 7222909796, 9303135719



Patient- Name:	MRS.DAYAVANTI PUSHPAD	Age/Sex:	37Y/F
Referred. By:	INS	Date:	14-10-2023

## X-RAY CHEST PA VIEW

- Bilateral Lungs Fields Appear Clear
- Bilateral Hilar Shadows Appear Clear.
- Bilateral CP Angels Appear Clear.
- Both The Domes Of Diaphragm Appear normal in shape and position.
- Visualized bony cage and soft tissue appear normal.

## IMPRESSION

No Significant Abnormality.

Dr. SANJAY..  
CONSULTANT RADIOLOGIST

Empanelled with : State Government, M.P.Police, ESIC, HPCL, Punjab National Bank, Indian Bank  
Food Corporation of India, Ayushman Bharat



ID: 20231014150702 Name: Mr. s. dayavan 25mm/s 0.5-35Hz AC: 50Hz 10mm/mv



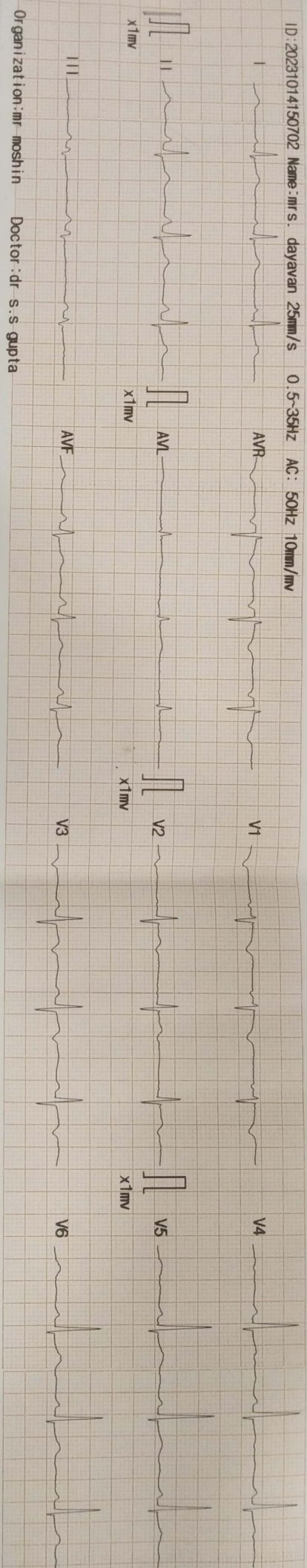

Organization: Mr. moshin Doctor: Dr. S. S. Gupta



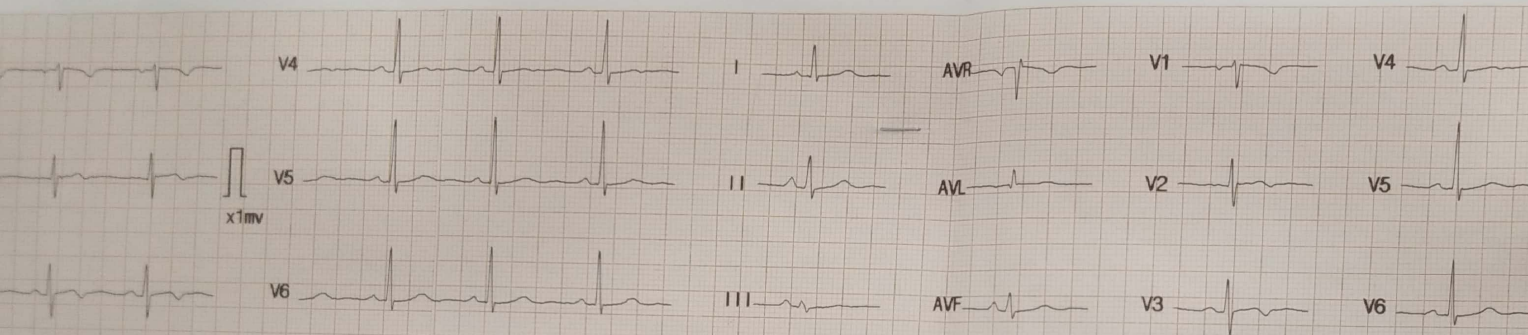

ID : 20231014150702  
 Name : mrs. dayavan  
 Sex : Female  
 Age : 37  
 HR : 71  
 R-R : 868  
 P-R : 159  
 QRS : 79  
 QT/QTc : 392/427  
 P/QRS/T : 68/ 30/ 53 °  
 RV5/SV1 : 1.158/-0.386 mV  
 RV5+SV1 : 0.772 mV  
 QTcF : 0.451

001: Sinus Rhythm  
 175: Maybe Abnormal ECG

CITI MULTISPECIALITY HOSPITAL  
 MIG-01, Bhatam Nagar,  
 Govindpur, Bhopal (M.P.)  
 Ph.: 0755-4250134, 4272669

Reference Report Confirmed by:  
 Reg. No. MP-23369

10-14-2023 15:07:21  
 Dayavan  
 14.10.23





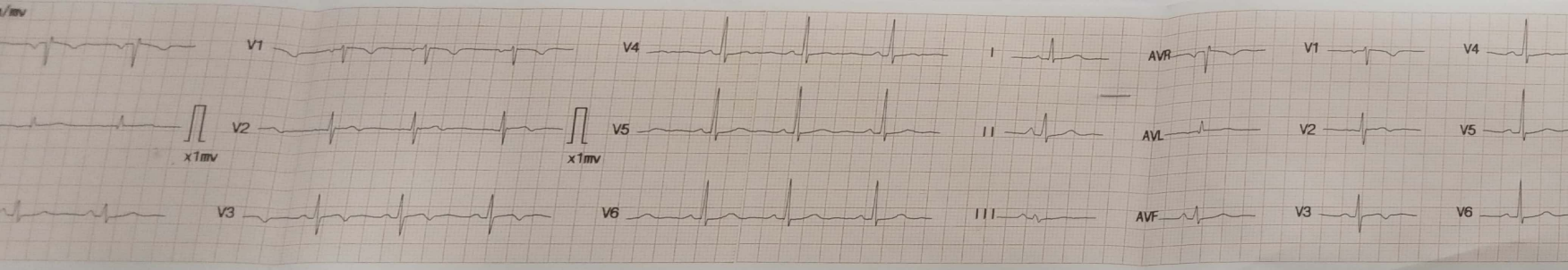

ID : 20231014150702  
 Name : mrs. dayavan  
 Sex : Female  
 Age : 37  
 HR : 71  
 R-R : 868  
 P-R : 159  
 QRS : 79  
 QT/QTc : 392/427  
 P/QRS/T : 68/ 30/ 53  
 RV5/SV1 : 1.158/-0.386 mV  
 RV5+SV1 : 0.772 mV  
 QTcF : 0.451

001: Sinus Rhythm  
 175: Maybe Abnormal ECG  
 CITI MULTISPECIALITY HOSPITAL  
 MIG- Bhat Bhatam Nagar,  
 Govindpur, Bhopal (M.P.)  
 Ph.: 0755-4250134, 4272866  
 Reference Report Confirmed by:  
 10-14-2023 15:07:21  
 Dayavan  
 14.10.23


DISASTER	MS/ ADMINISTRATOR/ NURSE/ OPERATION MANAGER/ GUARD/ MAINTENANCE	CODE YELLOW ACTIVATE CENTRAL COMMAND CENTRE
GRIEVANCE/ DISCIPLINARY ACTION	MS/ ADMINISTRATOR/ HR MANAGER/DNS	CODE PURPLE - ACTIVATE IMMEDIATE
CHILD ABDUCTION	ADMINISTRATOR/ NURSE/ OPERATION MANAGER/ GUARD/ MAINTENANCE	CODE PINK - ACTIVATE IMMEDIATE
BOMB THREAT	MS/ ADMINISTRATOR/ NURSE/ OPERATION MANAGER/ GUARD/ MAINTENANCE	CODE BLACK - ACTIVATE CENTRAL COMMAND CENTRE

4. Get treated • Get your hepatitis B vaccines.

5. ID source ...arp related injuries to your ...insure appropriate follow-

6. Get follow ...ram information ,contact ...ccupational health and



  **GPS Map Camera**



**Bhopal, Madhya Pradesh, भारत**  
M-160, M-160, Gautam Nagar, Housing Board Colony, Gautam  
Nagar, Housing Board Colony, Bhopal, Madhya Pradesh 462023,  
भारत  
Lat 23.235095°  
Long 77.441179°  
14/10/23 03:35 PM GMT +05:30

# DENTAL DEN

AN INTERNATIONAL DENTAL SPA

## Dr. Prashant Tripathi

Professor, MDS (Endodontist) College of Dental Sciences  
Implantologist, Digital & LASER Smile Design Expert,  
Motivational Speaker, Social Influencer, Celebrity Dentist.  
# +91 8120202052

## Dr. Pooja Tripathi

MDS (Pedodontist) Child Dental Specialist  
Director (Admin.) Denasia | Reader - R.K.D.F. Dental College  
# +91 8120202014



# Denasia

Central India's Biggest Dental Chain

Reg. No. CL/3631/DEC-2016

Empaneled with CGHS, CAPF, ESIS, ECHS, BSNL & CPRI

CBCT / OPG Diagnostic Centre  
For Appointment : # +91 9111111023

www.denasia.org | www.denasia.in

Time : 9.00 am to 10.00 pm

BEST MEDICAL STUDENT AWARD BY MAHARASHTRA GOVERNMENT



BEST DENTIST AWARD BY SHRI PRAMOD SAWANT HON. CHIEF MINISTER, GOA

Bhopal • Raissen • Narsinghgarh • Blaora • Rajgarh • Indore

Name : *Manish Sharmali* Age / Sex : *29/M* Date : *14/07/23* O.P.D. No. : *0182*

C/I/C : *pt want oral checkup done.*

M / DH

C/E : *Stain, calculus  
cervical Recession 4*

### INVESTIGATION ADVISE

X-Ray / OPG / CBCT

### DENTAL TREATMENT PLANNING

Oral Prophylaxis

Filling

Extraction

R.P.D. or F.P.D.

RCT

Scaling or Flap Surgery

Ortho Treatment

Denture

Implant

LASER

Teeth Whitening

### AESTHETIC TREATMENT

PRP

Peeling

Botox

Filler

LASER

*Adv scaling 4  
filling 4*

*Dr. Pooja*

Emergency No. : +91 9200200300

Denasia  
BHOPAL

RATNAGIRI : MIG-2, Ratnagiri Square, Above Canara Bank, Infront of Ratnagiri Petrol Pump, Raissen Road, Bhopal M. : +91 8120202032  
CHUNA BHATTI : 45-A, Janki Nagar, Suyash Hospital Chuna Bhatti Kolar Road, Bhopal Ph. : +91 755-2443949, M. : +91 8120404084  
INDRAPURI : MIG-1, B-Sector, Indrapuri Ayodhya Bypass, Bhopal Ph. : 0755-4221119, 8120205858  
PATEL MARKET : Plot No. 1, Infront of Patel Market Bhanpur-Vidisha Road, Bhopal M. : +91 9111111024  
GAUTAM NAGAR : City Multispeciality Hospital, Gautam Nagar, Bhopal, M. : +91 8120203012  
Bawadiya Kalan : Pushpanjali Hospital, Zone-13, Ward 52, Aakriti Eco City Road, Opposite of Shubhalaya Vihar, Bawadiya Kalan Salaya, Bhopal -462038 M. : +91 8120909047  
J.K. Road : 35-36, Omni Bakery, Minala Rasidancy near Gate No.1, J.K. Road, Chankyapuri, Bhopal M. : +91 8120404034

\*Not for Medico legal Purpose

A Unit of Vijay Iaxmi Group



Scanned with OKEN Scanner