



# Medicover Hospitals

VENKOJIPALAM VISAKHAPATNAM - 530017  
ANDHRA PRADESH - INDIA  
PHONE NO : 0891-6829999



# MEDICOVER HOSPITALS

A UNIT OF SAHRUDAYA HEALTHCARE PVT LTD.

**Dr. RAKESH P  
MD  
GENERAL PHYSICIAN**

NAME : V. Rakesh AGE \_\_\_\_\_

WT: 66 kgs

HT: 171 cms

BP: 130/90 mmHg

PR: 77 mt

No Rashes

**Medicover Unit - I**  
# 18-1-3, KGH Down, Maharani-peta,  
Jagadamba Junction, Visakhapatnam  
Andhrapradesh - 530 002.  
Ph: +91 96526 69351

**Medicover Unit - III**  
Sry. No.27, Plot No.05, BRTS Road,  
Health City, Arilova, Chinnagadhili Mandal,  
Visakhapatnam, Andhrapradesh - 530 040.  
Ph: +91 0891 6677888

**Medicover - MVP**  
# 1-1-83, Sector-6, Venkojipalem,  
MVP Colony, Visakhapatnam,  
Andhrapradesh-530017.  
Ph: +91 8886655677



**MEDICOVER  
HOSPITALS**

A UNIT OF SAHRUDAYA HEALTHCARE PVT LTD.

## MEDICOVER HOSPITALS

VENKOJIPALEM VISAKHAPATNAM -530017  
ANDHRA PRADESH -INDIA  
PHOpppNE NO ; 0891-6829999

### Dr. DENTAL CONSULTATION CONSULTANT DENTAL

NAME : \_\_\_\_\_ AGE : \_\_\_\_\_

c/c : Pt c/o food lodgement in the  
lower back both region



stein +  
calculus +

Adv

Scaling

Adv Extraction

*Law*



# Medicover Hospitals

VENKOJIPALAM VISKHAPATNAM -530017

ANDHRA PRADESH -INDIA

PHONO NO : 0891-6829999



# MEDICOVER HOSPITALS

A UNIT OF SAHRUDAYA HEALTHCARE PVT LTD.

## OPHTHALMOLOGIST CONSULTATION

NAME: \_\_\_\_\_

AGE: \_\_\_\_\_

DATE : \_\_\_\_\_

~~AD~~  
Uu 6/6  
Uu 6/6

no of red  
interf

Answer

two of odw/h

h

(BE) MAX MU 18-  
eye dust

—————

h

### Medicover Unit - I

# 18-1-3, KGH Down, Maharanieta,  
Jagadamba Junction, Visakapatnam,  
Andhrapradesh - 530 002.  
Ph: +91 96526 69351

### Medicover Unit - III

Sry. No. 27, Plot No. 05, BRTS Road,  
Health City, Arilova, Chinnagadalu Mandal,  
Visakhapatnam, Andhrapradesh - 530 040.  
Ph: +91 08916677888

### Medicover - MVP

# 1-1-83, Sector -6, Venkojipalem,  
MVP Colony, Visakapatnam,  
Andhrapradesh-530017.  
Ph: +91 8886655677



Medicover Hospitals  
VENKOJIPALAM VISKHAPATNAM -530017  
ANDHRA PRADESH -INDIA  
PHONO NO : 0891-6829999



DIETICIAN CONSULTATION  
CONSULTANT DIETICIAN

NAME : V. Lokesh

AGE : 28 / Male

DATE : 13/4/24

clo - IBS - Irritable Bowel syndrome.

① limited oil foods / fried foods / fatty foods.

① less intake of spicy foods.

① Suggested Bland Diet.

① Reduce citrus fruits

① Requiselements.

Energy: 1600 kcal  
Protein: 60 gms.

O. Paul  
13/4/24





# Medicover Hospitals

VENKOJIPALAM VISAKHAPATNAM - 530017  
ANDHRA PRADESH - INDIA



# MEDICOVER HOSPITALS

A UNIT OF SAHRUDAYA HEALTHCARE PVT LTD.

## Lab Report

Patient Name	: Mr. VARADA LOKESH	Age /Gender	: 28 Y(s)/Male
Bill No/ UMR No	: V4BC224217/V4U180803	Referred By	: Dr. CMO
Received Dt	: 13-Apr-24 09:14 am	Report Date	: 13-Apr-24 10:14 am
Lab No	: 120000603415		

<u>Parameter</u>	<u>Result Values</u>	<u>Biological Reference</u>
------------------	----------------------	-----------------------------

### CBC(COMPLETE BLOOD COUNT)

#### RBC

HAEMOGLOBIN	14.5	13.0 - 17.0 g/dl
R B C COUNT	4.8	4.5 - 5.5 10 <sup>6</sup> /μL
PCV/HCT	42	40 - 50 %
MCV	86	83 - 101 fl
MCH	30	27 - 32 pg
<b>MCHC</b>	<b>* 35</b>	31.5 - 34.5 g/dL
<b>RDW(cv)</b>	<b>* 15.0</b>	11.6 - 14.0 %

#### WBC

TC (TOTAL LEUCOCYTE COUNT)	7100	4000 - 11000 cells/cumm
----------------------------	------	-------------------------

#### DIFFERENTIAL COUNT

NEUTROPHILS	60	40 - 80 %
LYMPHOCYTES	32	20 - 40 %
MONOCYTES	05	02 - 10 %
EOSINOPHILS	03	00 - 06 %
BASOPHILS	00	00 - 01 %

#### PLATELET COUNT

PLATELET COUNT	2.12	1.50 - 4.50 Lakhs/cumm
ESR	10	0 - 10 mm/1st hour

#### BLOOD GROUPING AND RH

BLOOD GROUP	" B "
RH TYPE	POSITIVE

\*\*\* End Of Report \*\*\*

### Doctor Incharge

**Dr.MUDUGANTI SRINIVAS**  
MBBS, MD  
CONSULTANT PATHOLOGIST

**Dr.SRUJANA**  
MBBS, MD PATHOLOGY  
CONSULTANT PATHOLOGIST

**Dr.MOHAMMAD SIMI IQBAL**  
M.B.B.S, M.D  
CONSULTANT BIOCHEMIST

#### Medicover Unit - I

# 18-1-3, KGH Down, MaharaniPeta,  
Jagadamba Junction, Visakapatnam,  
Andhrapradesh - 530 002.  
Ph: +91 96526 69351

#### Medicover Unit - III

Sry. No. 27, Plot No. 16, Road,  
Health City, Arilova, Chinnagadalu Mandal,  
Visakhapatnam, Andhrapradesh - 530 040.  
Ph: +91 08916677888

System Name : 0.

#### Medicover - MVP

# 1-1-83, Sector -6, Venkojipalem,  
MVP Colony, Visakapatnam,  
Andhrapradesh-530017.  
Ph: +91 8886655677



# Medicover Hospitals

VENKOJIPALAM VISAKHAPATNAM - 530017  
ANDHRA PRADESH - INDIA



# MEDICOVER HOSPITALS

A UNIT OF SAHRUDAYA HEALTHCARE PVT LTD.

## Lab Report

Patient Name	: Mr. VARADA LOKESH	Age /Gender	: 28 Y(s)/Male
Bill No/ UMR No	: V4BC224217/V4U180803	Referred By	: Dr. CMO
Received Dt	: 13-Apr-24 09:14 am	Report Date	: 13-Apr-24 11:09 am
Lab No	: 120000603416		

<u>Parameters</u>	<u>Result</u>	<u>Biological Reference Intervals</u>
<b>LIPID PROFILE</b>		
TOTAL CHOLESTEROL	138	No risk : < 200 mg/dL Moderate risk : 200 - 239 High risk : > 240
HDL CHOLESTEROL	27	<40 Low >60 High
LDL CHOLESTEROL	* 78	Border line : 100 - 130 mg/dL High : > 130 mg/dL Desirable : < 100 mg/dL 100 - 130 mg/dL
VLDL	33	
SERUM TRYGLYCERIDES	166	Very High : > 500 mg/dL High : >= 200 - 499 mg/dL Border line High : >= 150 - 199 mg/dL Normal : < 150 mg/dL
CHO/HDL RATIO	5.11	Normal : < 4.0 Low risk : 4.0 - 6.0 High risk : > 6.0
LDL/HDL RATIO	2.89	
<b>FBS (FASTING BLOOD GLUCOSE)</b>		
FASTING BLOOD GLUCOSE	80	Normal : 70-99 mg/dL Impaired : 100-125 mg/dL Diabetic : >= 126 mg/dL
CREATININE	1.0	0.9 - 1.3 mg/dL
<b>GAMMA GT</b>		
GAMMA GLUTAMYL TRANSFERASE(GGT)	11	10 - 71 U/L
<b>LFT(LIVER FUNCTION TEST)</b>		
TOTAL BILIRUBIN	0.8	< 1.2 mg/dL
DIRECT BILIRUBIN	0.2	<= 0.20 mg/dL
INDIRECT BILIRUBIN	0.6	<= 1.0 mg/dL
SGPT (ALT)	10	<= 41 U/L
SGOT (AST)	13	<= 40 U/L
ALKALINE PHOSPHATASE (ALP)	56	40 - 129 U/L
TOTAL PROTEINS	7.8	1-2 years : 5.6-7.5 g/dL > 3 years : 6.0-8.0 g/dL Adults : 6.4-8.3 g/dL

System Name : 0.

**Medicover Unit - I**  
# 18-1-3, KGH Down, Maharani-peta,  
Jagadamba Junction, Visakapatnam,  
Andhrapradesh - 530 002.  
Ph: +91 96526 69351

**Medicover Unit - III**  
Sry. No. 27, Plot No. 6, Road,  
Health City, Arilova, Chinnagadalu Mandal,  
Visakhapatnam, Andhrapradesh - 530 040.  
Ph: +91 08916677888

**Medicover - MVP**  
# 1-1-83, Sector -6, Venkojipalem,  
MVP Colony, Visakapatnam,  
Andhrapradesh-530017.  
Ph: +91 8886655677



# Medicover Hospitals

VENKOJIPALAM VISAKHAPATNAM - 530017  
ANDHRA PRADESH - INDIA



# MEDICOVER HOSPITALS

A UNIT OF SAHRUDAYA HEALTHCARE PVT LTD.

## Lab Report

Patient Name	: Mr. VARADA LOKESH	Age /Gender	: 28 Y(s)/Male
Bill No/ UMR No	: V4BC224217/V4U180803	Referred By	: Dr. CMO
Received Dt	: 13-Apr-24 09:14 am	Report Date	: 13-Apr-24 11:09 am
Lab No	: 120000603416		

Parameters	Result	Biological Reference In Method
SERUM ALBUMIN	4.6	NewBorn: 0-4 days : 2.8 - 4.4 g/dL Children: 4 days - 14 years : 3.8 - 5.4 g/dL 14-18 years : 3.2 - 4.5 g/dL Adults : 3.5- 5.2 g/dL
GLOBULINS A/G RATIO	3.2 1.44	2.5 - 3.5 g/dL 1.2 - 2.5
<b>TOTAL PROTEIN</b> TOTAL PROTEINS	7.8	1-2 years : 5.6-7.5 g/dL > 3 years : 6.0-8.0 g/dL Adults : 6.4-8.3 g/dL
<b>HBA1C (GLYCOSYLATED HAEMOGLOBIN)</b> HBA1C	5.5	Non -Diabetic : <= 5.6 % Pre Diabetic : 5.7 - 6.4 % Diabetic : >= 6.5 %
<b>PLBS (POST LUNCH BLOOD GLUCOSE)</b> PLBS (POST LUNCH BLOOD GLUCOSE)	86	Normal : 70- 139 mg/dL Impaired : 140 - 199 mg/dL Diabetic : >= 200 mg/dL

\*\*\* End Of Report \*\*\*

Suggested Clinical Correlation \* If necessary, Please discuss

Verified By : : 14561

Test results related only to the item tested.

No part of the report can be reproduced without written permission of the laboratory.

Dr. MOHAMMAD SIMI IQBAL, M.B.B.S, M.D

**Dr.MUDUGANTI SRINIVAS**  
MBBS, MD  
CONSULTANT PATHOLOGIST

**Dr.SRUJANA**  
MBBS, MD PATHOLOGY  
CONSULTANT PATHOLOGIST

**Dr.MOHAMMAD SIMI IQBAL**  
M.B.B.S, M.D  
CONSULTANT BIOCHEMIST

### Medicover Unit - I

# 18-1-3, KGH Down, Maharani-peta,  
Jagadamba Junction, Visakapatnam,  
Andhrapradesh - 530 002.  
Ph: +91 96526 69351

### Medicover Unit - III

Sry. No. 27, Plot No. 606 B Road,  
Health City, Arilova, Chinnagadalu Mandal,  
Visakhapatnam, Andhrapradesh - 530 040.  
Ph: +91 08916677888

### System Name : 0.

### Medicover - MVP

# 1-1-83, Sector -6, Venkojipalem,  
MVP Colony, Visakapatnam,  
Andhrapradesh-530017.  
Ph: +91 8886655677





**Lab Report**

Patient Name	: Mr. VARADA LOKESH	Age /Gender	: 28 Y(s)/Male
Bill No/ UMR No	: V4BC224217/V4U180803	Referred By	: Dr. CMO
Received Dt	: 13-Apr-24 09:14 am	Report Date	: 13-Apr-24 12:04 pm
Lab No	: 240401958		

<u>Parameters</u>	<u>Result</u>	<u>Biological Reference Intervals</u>
-------------------	---------------	---------------------------------------

**CUE (COMPLETE URINE EXAMINATION)**

**CHEMISTRY TEST**

UROBILINOGEN	NIL	Negative
BILIRUBIN	Neagative	Negative
KETONE BODIES	Neagative	Negative
BLOOD	Neagative	Negative
PROTEIN	NIL	NIL
NITRITE	Neagative	Negative
LEUCOCYTES	Neagative	
GLUCOSE	NIL	NIL
SPECIFIC GRAVITY	1.010	1.005 - 1.030
PH	6.0	5.0 - 8.0

**MICROSCOPY MORPHOLOGY**

RBC	NIL	0 - 3 /HPF
WBC (WHITE BLOOD CELL)	2-4	0 - 5 /HPF
SQEP ( SQUAMOUS EPITHELIAL CELL)	1-2	0 - 5 /HPF
UNCC ( PATHOLOGICAL CAST)	NIL	0 - 0 /HPF
UNCX (UNCLASSIFIED CRYSTALS)	NIL	0 - 5 /HPF

\*\*\* End Of Report \*\*\*

**Doctor Incharge**

**Dr.MUDUGANTI SRINIVAS**  
MBBS, MD  
CONSULTANT PATHOLOGIST

**Dr.SRUJANA**  
MBBS, MD PATHOLOGY  
CONSULTANT PATHOLOGIST

**Dr.MOHAMMAD SIMI IQBAL**  
M.B.B.S, M.D  
CONSULTANT BIOCHEMIST

**Medicover Unit - I**

# 18-1-3, KGH Down, Maharani-peta,  
Jagadamba Junction, Visakapatnam,  
Andhrapradesh - 530 002.  
Ph: +91 96526 69351

**Medicover Unit - III**

Page 3 of 6  
Sry.No. 27, Plot No. 6, Road,  
Health City, Arilova, Chinnagadalu Mandal,  
Visakhapatnam, Andhrapradesh - 530 040.  
Ph: +91 08916677888

System Name : 0.

**Medicover - MVP**

# 1-1-83, Sector -6, Venkojipalem,  
MVP Colony, Visakapatnam,  
Andhrapradesh-530017.  
Ph: +91 8886655677





## Medicover Hospitals

VENKOJIPALAM VISAKHAPATNAM - 530017  
ANDHRA PRADESH - INDIA



# MEDICOVER HOSPITALS

A UNIT OF SAHRUDAYA HEALTHCARE PVT LTD.

### DEPARTMENT OF RADIOLOGY

<b>Patient Name</b> : Mr. VARADA LOKESH	<b>Age / Gender</b> : 28 Y(s)/Male
<b>Bill No/ UMR No</b> : V4BC224217/V4U180803	<b>Referred By</b> : Dr. CMO
<b>Received Dt</b> : 13-Apr-24 09:04 am	<b>Report Date</b> : 13-Apr-24 11:57 am

### X-RAY CHEST PA VIEW

#### FINDINGS

The cardiac size & configuration appear normal.  
The Aorta and pulmonary vasculature appear normal.  
There is no evidence of mediastinal widening.  
Both the lungs and CP angles are clear.  
The soft tissues and the bones of the rib cage displayed no abnormality.

#### IMPRESSION

\* Normal study.

- Kindly correlate clinically.

\*\*\* End Of Report \*\*\*

**Dr. DEVARA ANIL K V, MD,DNB,DMRE  
CONSULTANT INTERVENTIONAL  
RADIOLOGIST**

1. This report is not valid for medico-legal purpose.

~~Medicover Unit II~~ discrepancy due to machine ~~Medicover Unit II~~ error. please get it rectified immediately.  
# 18-1-3, KGH Down, Maharanipecta,  
Jagadamba Junction, Visakapantam,  
Andhrapradesh - 530 002.  
Ph: +91 96526 69351

~~Medicover Unit II~~  
Sry. No. 27, Plot No. 05, BRTS Road,  
Health City, Arilova, Chinnagadalu Mandal,  
Visakhapatnam, Andhrapradesh - 530 040.  
Ph: +91 08916677888

~~Medicover - MVP~~

# 1-1-83, Sector -6, Venkojipalem,  
MVP Colony, Visakapatnam,  
Andhrapradesh-530017.  
Ph: +91 8886655677



## Medicover Hospitals

VENKOJIPALAM VISAKHAPATNAM - 530017  
ANDHRA PRADESH - INDIA



# MEDICOVER HOSPITALS

A UNIT OF SAHRUDAYA HEALTHCARE PVT LTD.

### DEPARTMENT OF RADIOLOGY

<b>Patient Name</b> : Mr. VARADA LOKESH	<b>Age / Gender</b> : 28 Y(s)/Male
<b>Bill No/ UMR No</b> : V4BC224217/V4U180803	<b>Referred By</b> : Dr. CMO
<b>Received Dt</b> : 13-Apr-24 09:04 am	<b>Report Date</b> : 13-Apr-24 11:24 am

### USG ABDOMEN (MALE)

#### LIVER

Measuring 12.5cm. Normal in size with normal homogeneous echotexture. There is no evidence of IHBR/EHBR dilatation seen.

The portal and hepatic vessels are normal. No S.O.L. noted.

#### GALL BLADDER

Distended. Wall thickness is normal.

No evidence of intraluminal calculi/ masses seen.

Common bile duct appears normal with no intraluminal mass/ calculi.

#### PANCREAS

Head, Body & Tail are identified with normal echopattern & smooth outlines. The pancreatic duct system appears normal. The peri pancreatic fat planes are well preserved.

#### SPLEEN

Normal in size ( 10.1cm) with homogenous echotexture.

#### RIGHT KIDNEY

Measuring 8.8cm. Normal in size and echopattern.

Cortico-Medullary differentiation maintained.

No evidence of mass / calculi / hydroureteronephrosis seen.

#### LEFT KIDNEY

Measuring 9.5cm. Normal in size and echopattern.

Cortico-Medullary differentiation maintained.

No evidence of mass / calculi / hydroureteronephrosis seen.

No evidence of suprarenal / retroperitoneal mass noted.

#### URINARY BLADDER

Partially distended. Wall thickness is normal.

No intraluminal mass / calculi noted.

#### PROSTATE

Normal in size and echopattern.

No evidence of ascites/ pleural effusion seen.

No detectable bowel pathology seen.

#### IMPRESSION

\* Normal study

#### Medicover Unit - I

# 18-1-3, KGH Down, Maharanipecta,  
Jagadamba Junction, Visakapantam,  
Andhrapradesh - 530 002.  
Ph: +91 96526 69351

#### Medicover Unit - III

Sry. No. 27, Plot No. 05, BRTS Road,  
Health City, Arilova, Chinnaadatu Mandal,  
Visakhapatnam, Andhrapradesh - 530 040.  
Ph: +91 08916677888

#### Medicover - MVP

# 1-1-83, Sector -6, Venkojipalem,  
MVP Colony, Visakapatnam,  
Andhrapradesh-530017.  
Ph: +91 8886655677



## Medicover Hospitals

VENKOJIPALAM VISAKHAPATNAM - 530017  
ANDHRA PRADESH - INDIA



**MEDICOVER**  
**HOSPITALS**

A UNIT OF SAHRUDAYA HEALTHCARE PVT LTD.

### DEPARTMENT OF RADIOLOGY

<b>Patient Name</b> : Mr. VARADA LOKESH	<b>Age /Gender</b> : 28 Y(s)/Male
<b>Bill No/ UMR No</b> : V4BC224217/V4U180803	<b>Referred By</b> : Dr. CMO
<b>Received Dt</b> : 13-Apr-24 09:04 am	<b>Report Date</b> : 13-Apr-24 11:24 am

\* Normal study.

\*\*\* End Of Report \*\*\*

**Dr. VENKATA SUMAN KUNA, MBBS, M.D,**  
**PDCC(MSK)**  
CONSULTANT RADIOLOGIST

1. This report is not valid for medico-legal purpose.

Medicover Unit  
# 18-1-3, KGH Down, Maharani-peta,  
Jagadamba Junction, Visakapatnam,  
Andhrapradesh - 530 002.  
Ph: +91 96526 69351

Medicover Unit  
Sry. No. 27, Plot No. 05, BRIS Road,  
Health City, Arilova, Chinthagadafu Mandal,  
Visakhapatnam, Andhrapradesh - 530 040.  
Ph: +91 08916677888

Medicover - MVP  
# 1-1-83, Sector -6, Venkojipalem,  
MVP Colony, Visakapatnam,  
Andhrapradesh-530017.  
Ph: +91 8886655677



**Medicover Hospitals**  
VENKOJIPALAM VISAKHAPATNAM - 530017  
ANDHRA PRADESH - INDIA



### Lab Report

Patient Name	: Mr. VARADA LOKESH	Age /Gender	: 28 Y(s)/Male
Bill No/ UMR No	: V4BC224217/V4U180803	Referred By	: Dr. CMO
Received Dt	: 13-Apr-24 09:04 am	Report Date	: 13-Apr-24 11:47 am
Lab No	: 0		

### 2D ECHO WITH COLOUR DOPPLER

#### MEASUREMENTS

LVID(D)	4.0 Cms
LVID(s)	2.7 Cms
LVEF	64 %
IVS (d)	1.0 Cms
PWD (d)	1.0 Cms

#### VALVES

MITRAL VALVE	NORMAL
AORTIC VALVE	NORMAL
TRICUSPID VALVE	NORMAL
PULMONARY VALVE	NORMAL

#### CHAMBER

RIGHT ATRIUM	NORMAL
RIGHT VENTRICLE	NORMAL
LEFT ATRIUM	2.9 Cms
LEFT VENTRICLE	NORMAL
RWMA	NO
SYSTOLIC FUNCTION	GOOD
DIASTOLIC DYSFUNCTION	NO
CLOT	NO

#### SEPTAE

INTER ATRIAL SEPTUM	INTACT
INTER VENTRICULAR SEPTUM	INTACT

#### GREAT ARTERY AND OTHERS

AORTA	2.8 Cms
PULMONARY ARTERY	NORMAL
PERICARDIUM	NORMAL
IVC/SVC/CS	NORMAL

#### DOPPLER STUDY

MITRAL FLOW	E > A
AORTIC FLOW	1.3 M/sec
PULMONARY FLOW	1.1 M/sec
TRICUSPID FLOW	NORMAL
OTHER FLOWS	NIL

#### COLOUR DOPPLER

MR	NO
AR	NO
TR	NO
PR	NO

#### FINAL IMPRESSION

#### Medicover Unit - I

# 18-1-3, KGH Down, Maharaniipeta,  
Jagadamba Junction, Visakapatnam,  
Andhrapradesh - 530 002.  
Ph: +91 96526 69351

#### Medicover Unit - III

Sry. No. 27, Plot No. 05, BR 16 Road,  
Health City, Arilova, Chinnagadalu Mandal,  
Visakhapatnam, Andhrapradesh - 530 040.  
Ph: +91 08916677888

System Name : 0.

#### Medicover - MVP

# 1-1-83, Sector - 6, Venkojipalem,  
MVP Colony, Visakapatnam,  
Andhrapradesh-530017.  
Ph: +91 8886655677





## Medicover Hospitals

VENKOJIPALAM VISAKHAPATNAM - 530017  
ANDHRA PRADESH - INDIA



# MEDICOVER HOSPITALS

A UNIT OF SAHRUDAYA HEALTHCARE PVT LTD.

### Lab Report

Patient Name	: Mr. VARADA LOKESH	Age /Gender	: 28 Y(s)/Male
Bill No/ UMR No	: V4BC224217/V4U180803	Referred By	: Dr. CMO
Received Dt	: 13-Apr-24 09:04 am	Report Date	: 13-Apr-24 11:47 am
Lab No	: 0		

- \* NO RWMA OF LV
- \* GOOD LV SYSTOLIC FUNCTION ( EF : 64 % )
- \* NO MR / AR / TR/ PAH

\*\*\* End Of Report \*\*\*

### Doctor Incharge

**Dr.ARCHANA BEHRA**  
MD.,DNB(CARDIOLOGY)  
CONSULTANT CARDIOLOGIST

**Dr.BODEPUDI SRIKANTH**  
MD DM  
CONSULTANT CARDIOLOGIST

**Dr.K P RANGANAYAKULU**  
MD., DM.  
INTERVENTIONAL CARDIOLOGIST

**Dr.S.SRIKARA SAMIR NANDAN**  
MD., DM.  
INTERVENTIONAL CARDIOLOGIST

**Dr.RAVIKUMAR GURUGUBELLI**  
MD, DM  
CONSULTANT CARDIOLOGIST

**Dr.A.SURESH**  
MBBS,MD(GM),DM-CARDIOLOGY,  
SENIOR CONSULTANT

#### Medicover Unit - I

# 18-1-3, KGH Down, Maharanipecta,  
Jagadamba Junction, Visakapatnam,  
Andhrapradesh - 530 002.  
Ph: +91 96526 69351

#### Medicover Unit - III

Sry. No. 27, Plot No. 27, Road,  
Health City, Arilova, Chinnagadalu Mandal,  
Visakhapatnam, Andhrapradesh - 530 040.  
Ph: +91 08916677888

#### System Name : 0.

#### Medicover - MVP

# 1-1-83, Sector -6, Venkojipalem,  
MVP Colony, Visakapatnam,  
Andhrapradesh-530017.  
Ph: +91 8886655677

V LOKESH  
Male

13/04/2024 09:02:11  
MEDCOVER HOSPITALS MVP VZAG

28 Years

WELLNESS

Rate 76 . SINUS RHYTHM.....normal P axis, V-rate 50- 99

PR 148  
QRSD 76  
QT 388  
QTc 437

--AXIS--

P 62  
QRS 37  
T 35

12 Lead; Standard Placement

- - NORMAL ECG - -

Unconfirmed Diagnosis

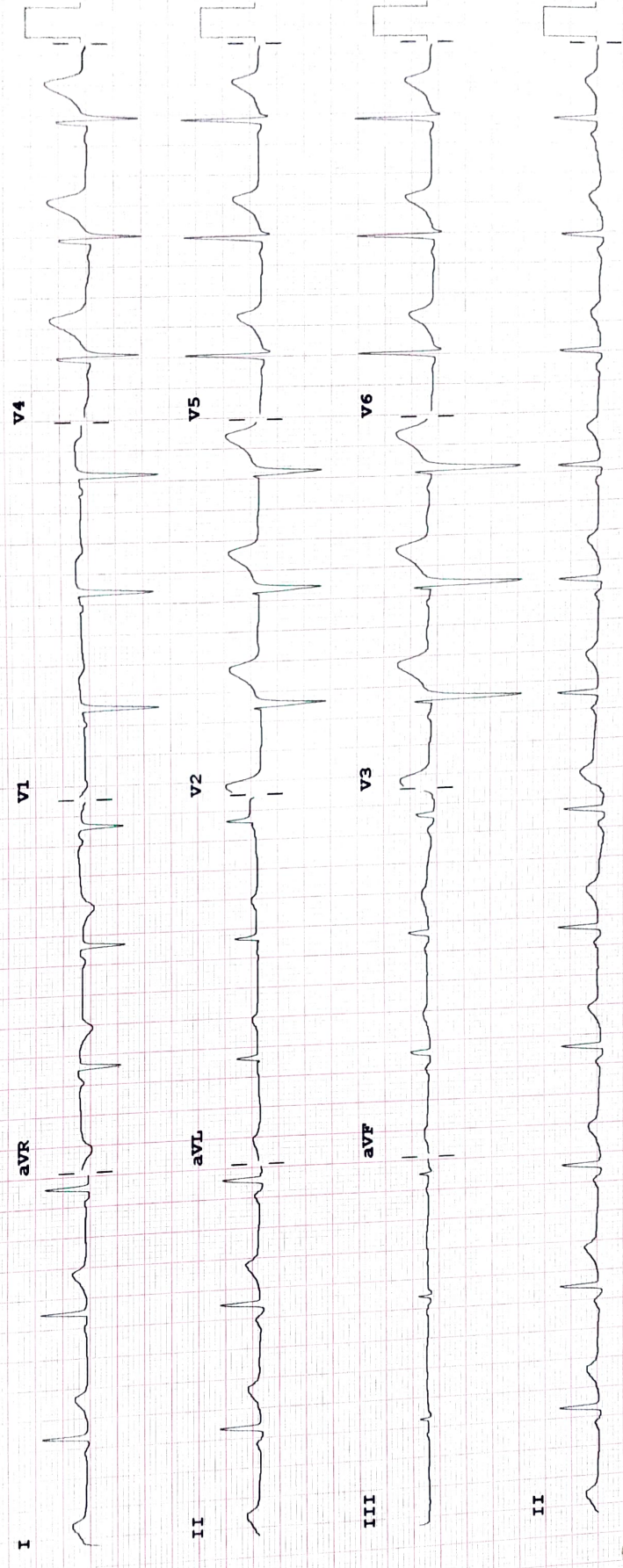

Device:

Speed: 25 mm/sec

Limb: 10 mm/mV

Chest: 10.0 mm/mV

F 50~ 0.50- 40 Hz W

PH090A CL?