

Name : Mr. SOMATHATI UDAY KUMAR **Age:** 34 Y
Address : MANDYA **Sex:** M
Plan : ARCOFEMI MEDIWHEEL MALE AHC CREDIT PAN INDIA OP AGREEMENT
UHID: CMYS.0000059993

OP Number: CMYSOPV123249
Bill No : CMYS-OCR-22621
Date : 09.03.2024 09:41

no	Service Type/ServiceName	Department
1	ARCOFEMI - MEDIWHEEL - FULL BODY ANNUAL PLUS MALE - 2D ECHO - PAN INDIA - FY2324	
1	GAMMA GLUTAMYL TRANSFERASE (GGT)	
2	2D ECHO → P	
3	LIVER FUNCTION TEST (LFT)	
4	GLUCOSE, FASTING	
5	HEMOGRAM + PERIPHERAL SMEAR	
6	DIET CONSULTATION → P	
7	COMPLETE URINE EXAMINATION	
8	URINE GLUCOSE (POST PRANDIAL)	Hb 157
9	PERIPHERAL SMEAR	Wb 86.1
10	ECC	
11	RENAL PROFILE/RENAL FUNCTION TEST (RFT/KFT)	130/90
12	DENTAL CONSULTATION	
13	GLUCOSE, POST PRANDIAL (PP), 2 HOURS (POST MEAL)	
14	URINE GLUCOSE (FASTING)	
15	HbA1c, GLYCATED HEMOGLOBIN	
16	X-RAY CHEST PA	
17	ENT CONSULTATION → P	
18	FITNESS BY GENERAL PHYSICIAN → P	
19	BLOOD GROUP ABO AND RH FACTOR	
20	LIPID PROFILE	
21	BODY MASS INDEX (BMI)	
22	OPHTHAL BY GENERAL PHYSICIAN	
23	ULTRASOUND - WHOLE ABDOMEN	
24	THYROID PROFILE (TOTAL T3, TOTAL T4, TSH)	

Pending Report: RFT, LFT, Lipid Profile, etc

CERTIFICATE OF MEDICAL FITNESS

This is to certify that I have conducted the clinical examination

of Somachari Uday Kumar on 09/03/24

After reviewing the medical history and on clinical examination it has been found that he/she is

	Tick
<ul style="list-style-type: none"> • Medically Fit 	✓
<ul style="list-style-type: none"> • Fit with restrictions/recommendations <p>Though following restrictions have been revealed, in my opinion, these are not impediments to the job.</p> <p>1.....</p> <p>2.....</p> <p>3.....</p> <p>However the employee should follow the advice/medication that has been communicated to him/her.</p> <p>Review after _____</p>	
<ul style="list-style-type: none"> • Currently Unfit. <p>Review after _____ recommended</p>	
<ul style="list-style-type: none"> • Unfit 	

Dr. *[Signature]*
 Medical Officer
 The Apollo Clinic, Mysore.

This certificate is not meant for medico-legal purpose.

Apollo Clinic
 # 23, 1st Floor,
 Kalidasa Road, Mysore - 02
 Ph : 0821-4006040/41

Apollo Health and Lifestyle Limited

(CIN - U85110TG2000PLC115819)

Regd. Office: 1-10-60/62, Ashoka Raghupathi Chambers, 5th Floor, Begumpet, Hyderabad, Telangana - 500 016.

Ph No: 040-4904 7777, Fax No: 4904 7744 | Email ID: enquiry@apollohl.com | www.apollohl.com

APOLLO CLINICS NETWORK KARNATAKA

Bangalore (Basavanagudi | Bellandur | Electronic City | Fraser Town | HSR Layout | Indira Nagar | JP Nagar | Kundalahalli | Koramangala | Sarjapur Road) Mysore (VV Mohalla)

Online appointments: www.apolloclinic.com

TO BOOK AN APPOINTMENT

1860 500 7788

Date : 09-03-2024

Department : GENERAL

MR NO : CMYS.0000059993

Doctor : Dr. Venen HB

Name : Mr. SOMATHATI UDAY KUMAR

Registration No : 67064

Age/ Gender : 34 Y / Male

Qualification :

Consultation Timing: 09:40

Height : 157	Weight : 86.1	BMI :	Waist Circum :
Temp :	Pulse :	Resp :	B.P : 130/90

General Examination /
Allergies History

Clinical Diagnosis & Management Plan

W3
R4
RA/mms

Go IPM

Adv
T- ORCA-MET- 10/500
T- 0-0. (20)

T- Bentamun plus (15)
010

RIA - 15 days

Follow up date :

[Signature]
Doctor Signature

Apollo Clinic
23, 1st Floor,
Kalidasa Road, Mysore - 02
Ph : 0821-4006740/41

Date : 09-03-2024 Department : GENERAL [Ophthal]
 MR NO : CMYS.0000059993 Doctor :
 Name : Mr. SOMATHATI UDAY KUMAR Registration No :
 Age/ Gender : 34 Y / Male Qualification :

Consultation Timing: 09:40

Height: 157	Weight: 86.1	BMI:	Waist Circum:
Temp:	Pulse:	Resp:	B.P: 130/90

General Examination /
Allergies History

Clinical Diagnosis & Management Plan

Vision - RT LT
 Near ✓ N-10 N-6
 N-5 + glass -
 Far - 6/18 6/6 + glasses 6/9 6/6 + glass
 Color - (N) (N)

Follow up date :

[Signature]
Doctor Signature

Apollo Clinic
 # 23, 1st Floor,
 Kalidasa Road, Mysore - 02
 Ph : 0821-4006040/41

Patient Name	: Mr. SOMATHATI UDAY KUMAR	Age	: 34 Y M
UHID	: CMYS.0000059993	OP Visit No	: CMYSOPV123249
Reported on	: 09-03-2024 15:57	Printed on	: 09-03-2024 15:57
Adm Consult Doctor	:	Ref Doctor	: SELF

DEPARTMENT OF RADIOLOGY

X-RAY CHEST PA

Both lung fields and hila are normal .

No obvious active pleuro-parenchymal lesion seen .

Both costophrenic and cardiophrenic angles are clear .

Both diaphragms are normal in position and contour .

Thoracic wall and soft tissues appear normal.

IMPRESSION :NORMAL STUDY .

Pradeep

Printed on:09-03-2024 15:57

---End of the Report---

Dr. PRADEEP KUMAR C N
MBBS DNB(RADIOLOGY)
Radiology

Apollo Health and Lifestyle Limited

ICIN: U85110TG2000PLC115879

Regd Office: 1, 10-60-62, Aynova Raghupathi Chambers, 5th Floor, Begumpet, Hyderabad, Telangana - 500 016
Ph No: 040 4904 7777 Fax No: 4904 7744 | Email ID: enquiry@apollohl.com | www.apollohl.com

APOLLO CLINICS NETWORK KARNATAKA

Bangalore: Banashanajudi | Bellandur | Electronic City | Fraser Town | HSR Layout | Indira Nagar | JP Nagar | Kundalahalli |
Koramangala | Marjapur Road | Mysore (VV Mohalla)

Online appointments: www.apolloclinic.com

TO BOOK AN APPOINTMENT

1860 500 7788

Patient Name: Mr. Somatathi Uday Kumar	Date:09.03.2024	Doctor:Dr. Self
Age / Sex: 34yrs /Male	UHID No :59993	OP:
ULTRASONOGRAPHY – ABDOMEN & PELVIS		

LIVER: It is normal in size and echotexture. No focal lesions seen. IHBR are not dilated. CBD and Portal vein are normal.

GALL BLADDER: It is well distended and normal. No e/o calculi.

SPLEEN: It is normal in size, outline and echopattern. No e/o focal lesions.

PANCREAS: It is normal in size, outline and echopattern.

RIGHT KIDNEY: It Measures 102x50 mm with parenchymal thickness of 12 mm. It is normal in size, outline and echotexture. No e/o calculus or hydronephrosis seen.

LEFT KIDNEY: It measures 106x49 mm with parenchymal thickness of 19 mm. It is normal in size, outline and echotexture. No e/o calculus or hydronephrosis seen.

URINARY BLADDER: It is well distended. The UB wall is normal. No e/o calculi.

PROSTATE: It measures 22x24x25 mm with a volume of 7 cc. It is normal in size, outline and echotexture. The vascularity of prostate is normal.

RIF: No evidence of focal collection or mass lesion seen. Appendix is not visualized.

OTHERS: No e/o free fluid in the abdomen. No e/o lymphadenopathy. No e/o gut wall thickening. No mass lesion seen in the abdomen.

IMPRESSION: NORMAL STUDY.


Dr. Pradeep Kumar C N, DNB
Consultant Radiologist.

Apollo Health and Lifestyle Limited

ICDN: UR5110T020X00PLC115R191

Kings Office 1 | 10/10/12, Ashoka Kashiapathi Chambers, 5th Floor, Begumpet, Hyderabad, Telangana - 500 016

Ph: +91 984 4164 7777 | Fax: +91 404 7744 | Email ID: enquiry@apolloh.com | www.apolloh.com

APOLLO CLINICS NETWORK KARNATAKA

Bangalore | Basavantheguda | Bellandur | Electronic City | Fraser Town | HSR Layout | Indra Nagar | JP Nagar | Kundalahalli |

Rameshwaryasa | Sarjapur Road | Mysore (VV Mohalla)

Online appointments: www.apolloclinic.com

TO BOOK AN APPOINTMENT

 **1860 500 7788**

Patient's Name : Mr. Somatathi Uday Kumar	Age & Sex; 34Yrs /Male
Date : 09.03.2024	UHID No:059993

2D ECHOCARDIOGRAPHY STUDY

Impression:

- Normal chambers and valves
- No regional wall motion abnormality
- Normal left ventricular systolic function. EF 66 %
- No clots. No pericardial effusion
-

Findings

Left Ventricle:	No RWMA
Right Ventricle	Normal
Left Atrium	Normal
Right Atrium	Normal
Aorta	Normal
Pulmonary Artery	Normal
IAS	Intact
IVS	Intact
Valves	Normal
Pericardium	Normal
Doppler	Normal

Apollo Health and Lifestyle Limited

<P> UBS110TG2000PLC1158191
Kings Office 1, 10-60 62, Ashoka Raghupathi Chambers, 5th Floor, Begumpet, Hyderabad, Telangana - 500 016
Ph: No. 080 4904 7777 Fax No. 4904 7744 | Email ID: enquiry@apolloh.com | www.apolloh.com

APOLLO CLINICS NETWORK KARNATAKA

Bangalore: Banashanbagudi | Bellandur | Electronic City | Fraser Town | HSR Layout | Indira Nagar | JP Nagar | Kundalahalli |

Koramangala | Sarjapur Road | Mysore (VV Mohalla)

Online appointments: www.apolloh.com

TO BOOK AN APPOINTMENT

 **1860 500 7788**

Patient's Name : Mr. Somatathi Uday Kumar	Age & Sex: 34Yrs /Male
Date : 09.03.2024	UHID No:059993

Measurements

AO : 2.8 cm
 LA : 2.6 cm

 RV : 2.6 cm
 LVIDd : 4.79 cm
 LVIDs : 3.02 cm
 IVSd : 0.95 cm
 IVSs : 1.40 cm
 PWd : 1.18 cm
 PWs : 1.33 cm
 EF : 66.0 %
 FS : 37.0 %

Doppler

MV	TV	AV	PV
E 0.86 m/s	E --- m/s	V max 1.10 m/s	V max 1.07 m/s
A: 0.66 m/s	A --- m/s		

Dr. GURU PRASAD. B. V, MBBS, PGDCC
CONSULTANT – NON-INVASIVE CARDIOLOGY

Apollo Health and Lifestyle Limited

ICR# UB5110TG2000PLC115R19
 Regd Office: 1-10-62-62, Ashoka Raghupathi Chambers, 5th Floor, Begumpet, Hyderabad, Telangana - 500 016
 Ph: No: 040 4904 7777 Fax No: 4904 7744 | Email ID: enquiry@apollohl.com | www.apollohl.com

APOLLO CLINICS NETWORK KARNATAKA

Bangalore (Basavanagudi) | Bellandur | Electronic City | Fraser Town | HSR Layout | Indira Nagar | JP Nagar | Kundalahalli |
 Adarshnagar | Sarjapur Road | Mysore (VV Mohalla)

Online appointments: www.apolloclinic.com

TO BOOK AN APPOINTMENT

1860 500 7788

MR SOMATHATI UDAY KUMAR

Male 34Years

157cm 86kg 130/90 mmHg

Diagnosis Information:

Apollo Clinic
23, 1st Floor,
Kalidasa Road, Mysore - 02
Ph : 0821-406600/41

Unconfirmed Report.

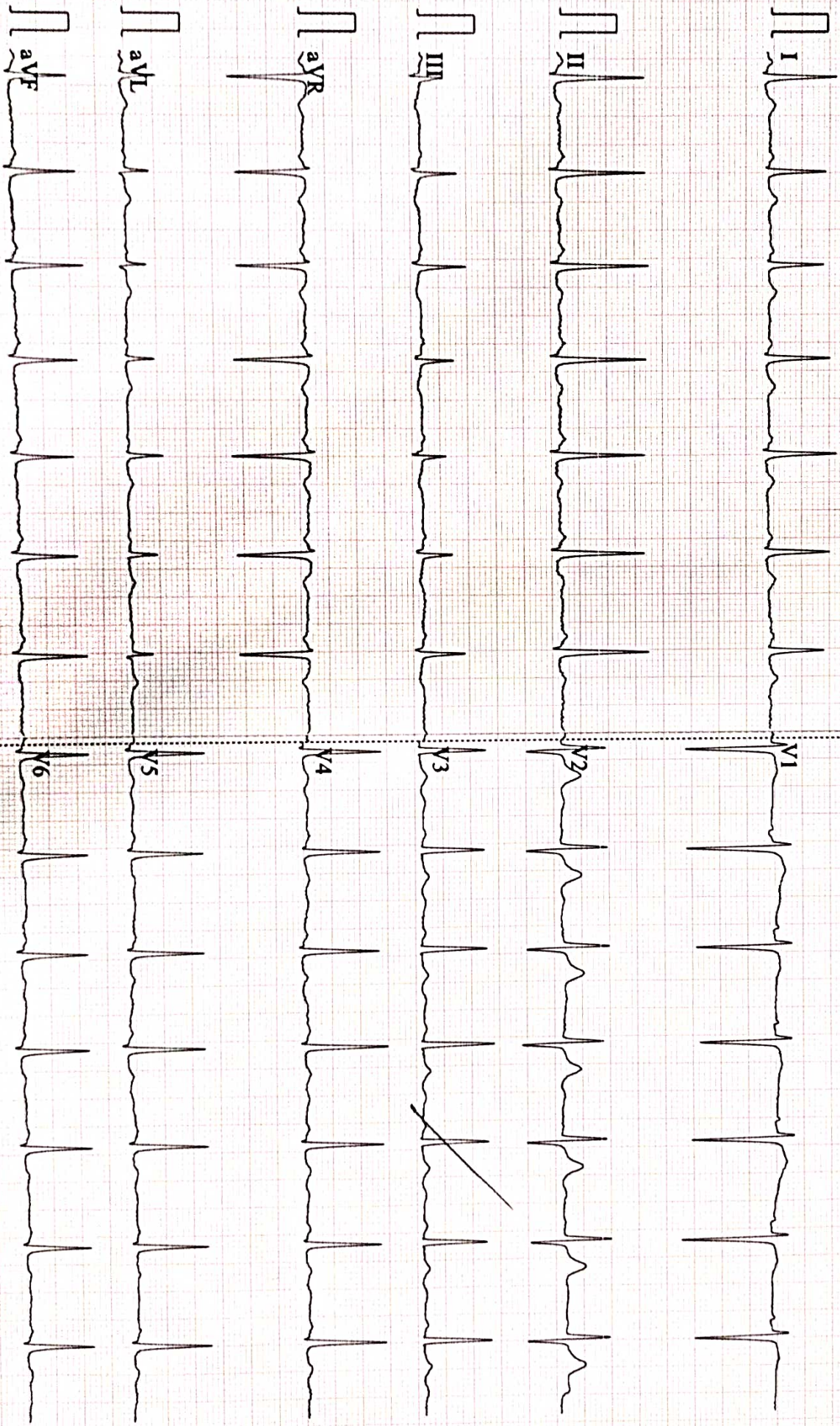

Informed Consent/Declaration For Test Exclusion

Patient Name: Somathati Uday Kumar Age: 34 year Male

UHID Number: 59993

Please tick and sign the relevant part

I certify that I will skip Diet + ENT Test from my own.

No refund is provided for the above excluded test and i have been informed about the same.

Patient signature  Date 9/4/23

Witness signature: Vedal Date: 9/4/23