

Name : Mr. Ravi H M

Age: 50 Y

Sex: M

UHID:CMYS.0000060170



OP Number:CMYSOPV123743

Bill No :CMYS-OCR-22765

Date : 23.03.2024 07:34

Address : mysore  
Plan : ARCOFEMI MEDIWHEEL MALE AHC CREDIT PAN  
INDIA OP AGREEMENT

Sno	Service Type/ServiceName	Department
1	ARCOFEMI - MEDIWHEEL - FULL BODY ANNUAL PLUS ABOVE 50Y MALE - 2D ECHO - PAN INDIA - FY2324	
<del>1</del>	<del>GAMMA GLUTAMYL TRANSFERASE (GGT)</del>	
<del>2</del>	<del>PROSTATIC SPECIFIC ANTIGEN (PSA TOTAL)</del>	
<del>3</del>	<del>2D ECHO → P</del>	
<del>4</del>	<del>LIVER FUNCTION TEST (LFT)</del>	
<del>5</del>	<del>GLUCOSE, FASTING</del>	HC → 162
<del>6</del>	<del>HEMOGRAM + PERIPHERAL SMEAR</del>	
<del>7</del>	<del>DIET CONSULTATION → P</del>	wt → 85.8
<del>8</del>	<del>COMPLETE URINE EXAMINATION</del>	
<del>9</del>	<del>URINE GLUCOSE (POST PRANDIAL)</del>	Bp → 140/90
<del>10</del>	<del>PERIPHERAL SMEAR</del>	
<del>11</del>	<del>ECG</del>	
<del>12</del>	<del>RENAL PROFILE/RENAL FUNCTION TEST (RFT/KFT)</del>	
<del>13</del>	<del>DENTAL CONSULTATION</del>	
<del>14</del>	<del>GLUCOSE, POST PRANDIAL (PP), 2 HOURS (POST MEAL)</del>	
<del>15</del>	<del>URINE GLUCOSE (FASTING)</del>	
<del>16</del>	<del>HbA1c, GLYCATED HEMOGLOBIN</del>	
<del>17</del>	<del>X-RAY CHEST PA</del>	
<del>18</del>	<del>ENT CONSULTATION → P</del>	
<del>19</del>	<del>FITNESS BY GENERAL PHYSICIAN → P</del>	
<del>20</del>	<del>BLOOD GROUP ABO AND RH FACTOR</del>	
<del>21</del>	<del>LIPID PROFILE</del>	
<del>22</del>	<del>BODY MASS INDEX (BMI)</del>	
<del>23</del>	<del>OPHTHAL BY GENERAL PHYSICIAN</del>	
<del>24</del>	<del>ULTRASOUND - WHOLE ABDOMEN</del>	
<del>25</del>	<del>THYROID PROFILE (TOTAL T3, TOTAL T4, TSH)</del>	

01/10

23-03-2024 08:56:35 AM

MR RAVI H M  
Male 50 Years  
162cm 85kg 140/90 mmHg

Diagnosis Information:

Unconfirmed Report.

**Apollo Clinic**  
# 23, 1st Floor,  
Kalladasa Road, Mysore - 02  
Ph : 0821-4006040/41



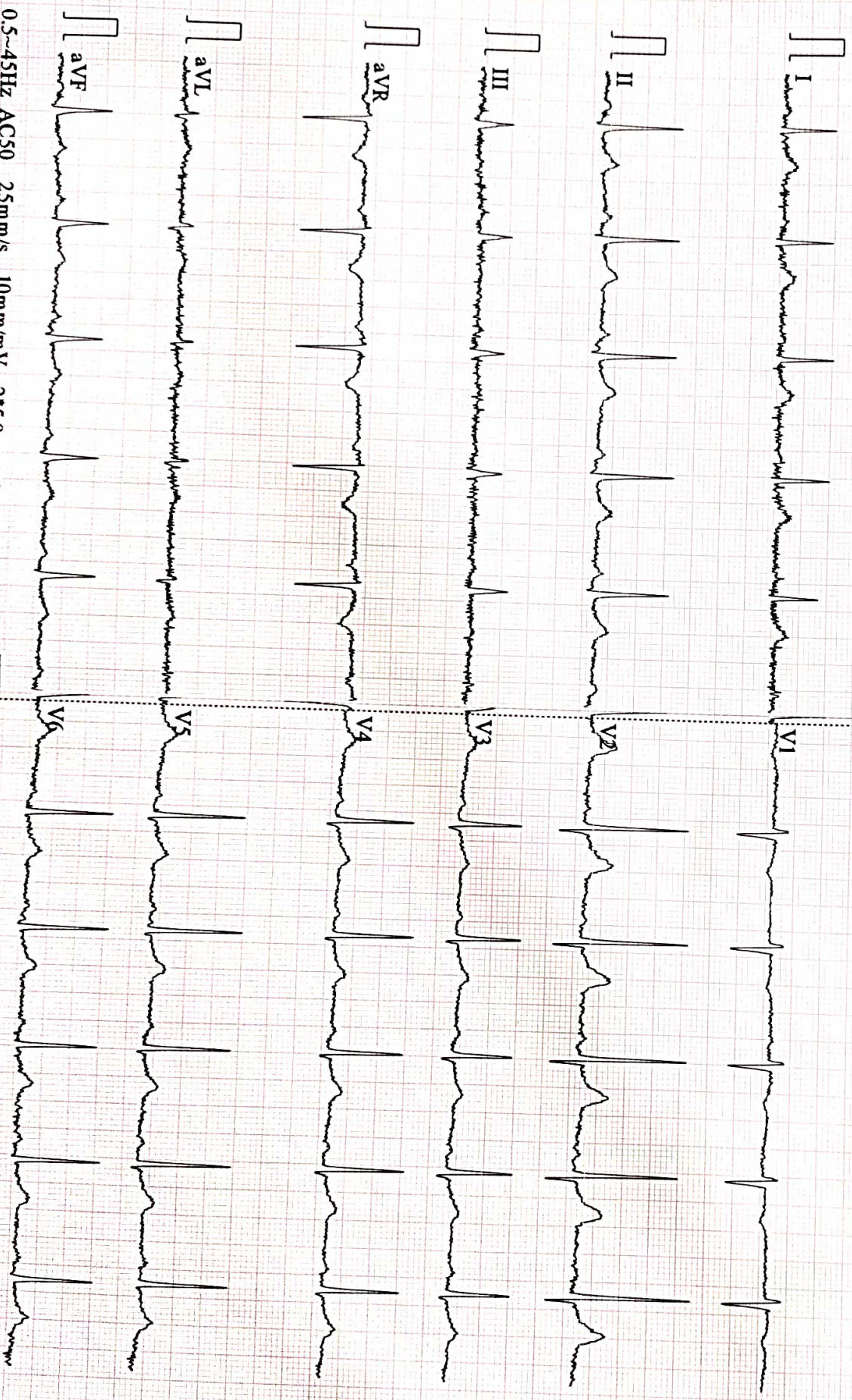

0.5-45Hz AC50 25mm/s 10mm/mV 2\*5.0s 67 CARDIART

D VI43 Glasgow V28.6.0 APOLLO CLINIC MYSURU

Patient Name : Mr. Ravi H M  
UHID : CMYS.0000060170  
Reported on : 23-03-2024 14:58  
Adm/Consult Doctor :

Age : 50 Y M  
OP Visit No : CMYSOPV123743  
Printed on : 23-03-2024 14:59  
Ref Doctor : SELF

**DEPARTMENT OF RADIOLOGY**

**X-RAY CHEST PA**

Both lung fields and hila are normal .  
No obvious active pleuro-parenchymal lesion seen .  
Both costophrenic and cardiophrenic angles are clear .  
Both diaphragms are normal in position and contour .  
Thoracic wall and soft tissues appear normal.

**IMPRESSION :NORMAL STUDY .**

Printed on:23-03-2024 14:58

---End of the Report---

  
**Dr. CHETAN HOLEPPAGOL**  
**MBBS, DNB(RADIO DIAGNOSIS)**  
Radiology

**Apollo Health and Lifestyle Limited**

(CIN: UH5110TG2000PLC115R19)

Regd Office: 11D-60 G2, Ashoka Raghupathi Chambers, 5th Floor, Begumpet, Hyderabad, Telangana - 500 016

Ph. No: (040) 4904 7777 Fax No: 4904 7744 | Email ID: enquiry@apollohl.com | www.apollohl.com

**APOLLO CLINICS NETWORK KARNATAKA**

Bangalore (Basavanagudi) | Bellandur | Electronic City | Fraser Town | HSR Layout | Indira Nagar | JP Nagar | Kundalahalli |  
Koramangala | Sarjapur Road | Mysore (VV Mohalla)

Online appointments: www.apolloclinic.com

TO BOOK AN APPOINTMENT

 **1860 500 7788**

Scanned with CamScanner

Patient Name: Mr. Ravi H M	Date:23.03.2024	Referring Doctor: Self
Age / Sex :40yrs /Male	UHID :	
<b>ULTRASONOGRAPHY – ABDOMEN &amp; PELVIS</b>		

**LIVER:** It is normal in size, outline and echotexture. No focal lesions seen. IHBR are not dilated. CBD and Portal vein are normal.

**GALL BLADDER:** It is distended and normal. No evidence of calculi.

**SPLEEN:** It is normal in size, outline and echopattern. No e/o focal lesions.

**PANCREAS:** It is normal in size, outline and echopattern.

**RIGHT KIDNEY:** It measures 9.8x4.3 cm with parenchymal thickness of 1.6 cm. It is normal in size, outline and echotexture. No e/o calculus or hydronephrosis seen.

**LEFT KIDNEY:** It measures 9.4x5.3 cm with parenchymal thickness of 1.6 cm. It is normal in size, outline and echotexture. No e/o calculus or hydronephrosis seen.

**URINARY BLADDER:** It is well distended. The UB wall is normal. No e/o calculi.

**PROSTATE:** It is normal in size, outline and echotexture.

No e/o free fluid in the abdomen.

**IMPRESSION:** NORMAL STUDY.



**Dr. Chetan H, DNB**  
Consultant Radiologist.

**Apollo Health and Lifestyle Limited**

(CIN: UBS110TG2000PLC115819)

Regd. Office: 1, 10-60 62, Ashoka Raghupathi Chambers, 5th Floor, Begumpet, Hyderabad, Telangana - 500 016

Ph. No: 040 4904 7777 Fax No: 4904 7744 | Email ID: enquiry@apollohl.com | www.apollohl.com

**APOLLO CLINICS NETWORK KARNATAKA**

Bangalore: Basavanagudi | Bellandur | Electronic City | Fraser Town | MSR Layout | Indira Nagar | JP Nagar | Kundalahalli |  
Kumarangala | Sarjapur Road | Mysore (VV Mohalla)

Online appointments: www.apolloclinic.com

TO BOOK AN APPOINTMENT

**1860 500 7788**

Patient's Name : Mr.Ravi H M	Age & sex :50 Yrs /Male
Date : 23.03.2024	UHID No :

**2D ECHOCARDIOGRAPHY STUDY**

**Impression:**

- Normal chamber volumes
- Normal left ventricular systolic function. EF 61%
- LV diastolic dysfunction
- No regional wall motion abnormality
- Normal valves
- No clots. No pericardial effusion

**Findings**

Left Ventricle:	Normal
Right Ventricle	Normal
Left Atrium	Normal
Right Atrium	Normal
Aorta	Normal
Pulmonary Artery	Normal
IAS	Intact
IVS	Intact
Valves	Normal
Pericardium	Normal
Doppler	LV diastolic dysfunction

Apollo Health and Lifestyle Limited

Regd. Office: 1-10-60/02, Ashoka Raghupathi Chambers, 5th Floor, Begumpet, Hyderabad, Telangana - 500 016

Dr. C.B. KESHAVAMURTHY MD, DM, DNB

CONSULTANT CARDIOLOGIST

APOLLO CLINICS NETWORK KARNATAKA  
Koramangala | Sarjapur Road | Mysore (VV Mohalla)

Online appointments: www.apolloclinic.com

TO BOOK AN APPOINTMENT

**1860 500 7788**

**Patient's Name : Mr.Ravi H M**

**Age & sex :50 Yrs /Male**

**Date : 23.03.2024**

**UHID No :**

Measurements

AO : 2.74 cm  
LA : 3.40 cm

RV : 1.80 cm  
LVIDd : 4.92 cm  
LVIDs : 3.30 cm  
IVSd : 1.11 cm  
IVSs : 1.27 cm  
PWd : 1.14 cm  
PWs : 1.49 cm  
EF : 61.0 %  
FS : 33.0 %

Doppler

MV	TV	AV	PV
E: 0.54 m/s	E 0.46 m/s	V max 1.07 m/s	V max 0.75 m/s
A: 0.70 m/s	A 0.34 m/s		
MR Nil	TR Nil	AR Nil	PR Nil

**Dr. C.B. KESHAVAMURTHY MD, DM, DNB**  
**CONSULTANT CARDIOLOGIST**

Regd. Office: 1-10-60-62, Ashoka Nagar, Apollo Clinic, 5th Floor, Begumpet, Hyderabad, Telangana - 500 016  
Ph: (040) 4964 7777 Fax No: 4964 7744 | Email: enquiry@apollohosp.com | www.apollohosp.com

**APOLLO CLINICS NETWORK KARNATAKA**

Bangalore: Basavanagudi | Bellandur | Electronic City | Fraser Town | HSR Layout | Indra Nagar | JP Nagar | Kundalahalli |  
Koramangala | Sarajpet (Basti) Mysore (VV Mohalla)

Online appointments: www.apolloclinic.com

TO BOOK AN APPOINTMENT

**1860 500 7788**

**Informed Consent/Declaration For Test Exclusion**

Patient Name: Ms Ravi-Hm Age: 50Y

UHID Number: 60170

Please tick and sign the relevant part

I certify that I will skip Diet+ent+Phytoptical Test from my own.

No refund is provided for the above excluded test and i have been informed about the same.

Patient signature R. Nindetta Date 23/03/2024

Witness signature: Veddy Date: 23/3/24