

Name : Mr. VARUNRAJ HM	Age: 33 Y	UHID:CMYS.0000060186
	Sex: M	
Address : MYSORE		OP Number:CMYSOPV123767
Plan : ARCOFEMI MEDIWHEEL MALE AHC CREDIT PAN		Bill No :CMYS-OCR-22785
INDIA OP AGREEMENT		Date : 23.03.2024 08:41

SNo	Service Type/ServiceName	Department
1	ARCOFEMI - MEDIWHEEL - FULL BODY ANNUAL PLUS MALE - 2D ECHO - PAN INDIA - FY2324	
	1 GAMMA GLUTAMYL TRANSFERASE (GGT)	
	2 2D ECHO ——— P	
	3 LIVER FUNCTION TEST (LFT)	
	4 GLUCOSE, FASTING	173
	5 HEMOGRAM - PERIPHERAL SMEAR	75.9
	6 DIET CONSULTATION — P	120/80
	7 COMPLETE URINE EXAMINATION	
	8 URINE GLUCOSE (POST PRANDIAL)	
	9 PERIPHERAL SMEAR	
	10 ECG	
	11 RENAL PROFILE RENAL FUNCTION TEST (RFT/KFT)	
	12 DENTAL CONSULTATION	
	13 URINE GLUCOSE, POST PRANDIAL (PP), 2 HOURS (POST MEAL)	
	14 URINE GLUCOSE (FASTING)	
	15 HBA1C GLYCATED HEMOGLOBIN	
	16 XRAY CHEST PA	
	17 DENT CONSULTATION	
	18 FITNESS BY GENERAL PHYSICIAN ——— P	
	19 BLOOD GROUP ABO AND RH FACTOR	
	20 LIPID PROFILE	
	21 BODY MASS INDEX (BMI)	
	22 OPHTHAL BY GENERAL PHYSICIAN ——— P	
	23 ULTRASOUND - WHOLE ABDOMEN ——— P	
	24 THYROID PROFILE (TOTAL T3, TOTAL T4, TSH)	

CERTIFICATE OF MEDICAL FITNESS

This is to certify that I have conducted the clinical examination

of Mr. Varunkaj. H.M on 23/03/24

After reviewing the medical history and on clinical examination it has been found that he/she is

	Tick
<ul style="list-style-type: none"> • Medically Fit 	<input checked="" type="checkbox"/>
<ul style="list-style-type: none"> • Fit with restrictions/recommendations <p>Though following restrictions have been revealed, in my opinion, these are not impediments to the job.</p> <p>1.....</p> <p>2.....</p> <p>3.....</p> <p>However the employee should follow the advice/medication that has been communicated to him/her.</p> <p>Review after _____</p>	
<ul style="list-style-type: none"> • Currently Unfit. <p>Review after _____ recommended</p>	
<ul style="list-style-type: none"> • Unfit 	

Dr. [Signature]
Dr. Ravi Chethan Kumar A.N.
 Medical Officer, M.B.S., MD (General Medicine)
 KMC Reg. No. 82089
 The Apollo Clinic, K.D. Road, Mysore.

Apollo Health and Lifestyle Limited

CIN: URS1107G2000PLC115819
 Ringd Office 1 ID NO 62, Ashoka Road, Bangalore
 Ph. No (081) 4904 7777 Fax No 4904 7744 | Email ID enquiry@apolloh.com | www.apolloh.com

APOLLO CLINICS NETWORK KARNATAKA
 Bangalore (Basavanagudi) | Bellandur | Electronic City | Fraser Town | MSR Layout | Indira Nagar | JP Nagar | Kumbalangi
 Kuvempur (Sargapur Road) | Mysore (VV Mohalla)

Online appointments www.apolloclinic.com

Apollo Clinic
 # 23, 1st Floor
 Kalidasa Road, Mysore
 Book an Appointment
 No: 0821-401860 500 7788

Date : 23-03-2024
 MR NO : CMYS.0000060186
 Name : Mr. VARUNRAJ H M
 Age/ Gender : 33 Y / Male

Department : GENERAL
 Doctor :
 Registration No :
 Qualification :

Consultation Timing: 08:40

Height : 173	Weight : 75.9	BMI :	Waist Circum :
Temp :	Pulse :	Resp :	B.P : 120/80

General Examination /
 Allergies History

Clinical Diagnosis & Management Plan

AHC

No Comorb

of 82

ap

PL

2.

ADR

- life style modification

- P/A 3 months
 lipid profile



Dr. Ravi Chethan Kumar A
 M.B.B.S., MD (General Medicine)
 KMC Reg. No. 82089
 Apollo Clinic, K.D. Road, Mysore.

Follow up date :

Doctor Signature

Apollo Clinic
 # 23, 1st Floor,
 Kalldasa Road, Mysore - 02
 Ph : 0821-4006040/41

Date : 23-03-2024
MR NO : CMYS.0000060186
Name : Mr. VARUNRAJ H M
Age/ Gender : 33 Y / Male

Department : GENERAL
Doctor :
Registration No : RNT
Qualification :

Consultation Timing: 08:40

Height : 173	Weight : 75.9	BMI :	Waist Circum :
Temp :	Pulse :	Resp :	B.P : 120/80

General Examination /
Allergies History

Clinical Diagnosis & Management Plan

S shaped bow
Throat - normal
Ears - bl ear canal - normal
TM - Intact & retracted



Creeth

Follow up date :

Doctor Signature
Apollo Clinic
23, 1st Floor,
Kalidasa Road, Mysore - 02
Ph : 0821-4006040/41

Date : 23-03-2024
MR NO : CMYS.0000060186
Name : Mr. VARUNRAJ H M
Age/ Gender : 33 Y / Male

Department : GENERAL Dietetics
Doctor : Pradhyana . B.P
Registration No :
Qualification : M.Sc Nutrition & Dietetics
PhD

Consultation Timing: 08:40

ID No - 6969

Height : 1.5	Weight : 75.9	BMI : 32.9	Waist Circum : 102
Temp :	Pulse :	Resp :	B.P : 170/80

General Examination /
Allergies History

HDL - 36
Non HDL - 163
LDL - 134.8
Chol/HDL - 5.59

Clinical Diagnosis & Management Plan

→ Advised low fat diet with fiber rich foods.
→ Regular physical exercise is must.

Follow up date :


Doctor Signature 23/2/2024

Apollo Clinic
23, 1st Floor,
Kalidasa Road, Mysore - 02
Ph : 0821-4006040/41

Date : 23-03-2024
 MR NO : CMYS.0000060186
 Name : Mr. VARUNRAJ H M
 Age/ Gender : 33 Y / Male

Department : GENERAL [dental] ophthal
 Doctor :
 Registration No :
 Qualification :

Consultation Timing: 08:40

Height : 173	Weight : 75.9	BMI :	Waist Circum :
Temp :	Pulse : 92/min	Resp : 20/min	B.P : 120/80

General Examination /
 Allergies History
 NO-

Clinical Diagnosis & Management Plan
 Not wearing Spectacle.
 Wearing protective glan.
 No H/o Ty II DM / HTN.

Vision	(R)	(L)
Far	N6	N6
Near	6/6	6/6
Colour	Not affected	

Follow up date :

Doctor Signature

Regular checks.

Apollo Clinic
 # 23, 1st Floor,
 Kalidasa Road, Mysore
 Ph : 0821-4006040/41

ID: 60186
MR VARUNRAJ H M
Male 33Years
173cm 75kg 120/80 mmHg

23-03-2024 09:07:00 AM

Diagnosis Information:

Unconfirmed Report.

Apollo Clinic
23, 1st Floor, - 02
Kallidasa Road, Mysore - 02
ph : 0821-4006040/41

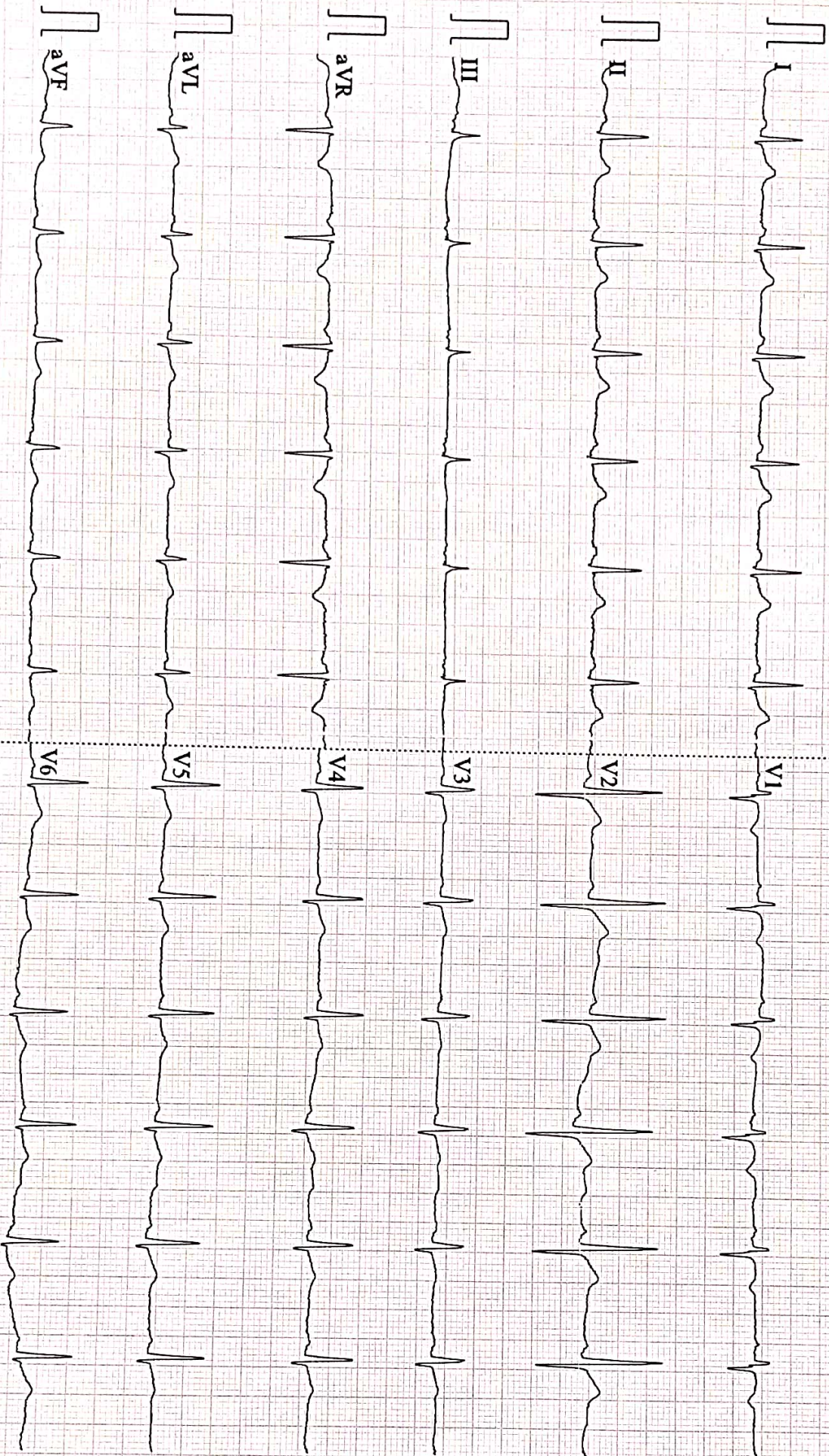

0.5~45Hz ACS0 25mm/s 10mm/mV 2*5.0s 75 CARDIART

8 D V143 Glasgow V28.6.0 APOLLO CLINIC MYSURU

Patient Name : Mr. VARUNRAJ H M
UHID : CMYS.0000060186
Reported on : 23-03-2024 15:16
Adm/Consult Doctor :

Age : 33 Y M
OP Visit No : CMYSOPV123767
Printed on : 23-03-2024 15:16
Ref Doctor : SELF

DEPARTMENT OF RADIOLOGY

X-RAY CHEST PA

Both lung fields and hila are normal .
No obvious active pleuro-parenchymal lesion seen .
Both costophrenic and cardiophrenic angles are clear .
Both diaphragms are normal in position and contour .
Thoracic wall and soft tissues appear normal.

IMPRESSION :NORMAL STUDY .

Printed on:23-03-2024 15:16

---End of the Report---


Dr. CHETAN HOLEPPAGOL
MBBS, DNB(RADIO DIAGNOSIS)
Radiology

Apollo Health and Lifestyle Limited

(CIN: U85110TG2000PLC115819)
Regd. Office: 1-10-60-62, Ashoka Raghupathi Chambers, 5th Floor, Begumpet, Hyderabad, Telangana - 500 016
Ph. No: (04) 4904 7777 Fax No: 4904 7744 | Email ID: enquiry@apollohl.com | www.apollohl.com

APOLLO CLINICS NETWORK KARNATAKA

Bangalore | Basavanagudi | Bellandur | Electronic City | Fraser Town | HSR Layout | Indira Nagar | JP Nagar | Kundalahalli |
Koramangala | Sarjapur Road | Mysore (VV Mohalla)

Online appointments: www.apolloclinic.com

TO BOOK AN APPOINTMENT

 **1860 500 7788**

Scanned with CamScanner

Patient Name: Mr. VARUNRAJ H M	Date: 23.03.2024	Referring Doctor: Self
Age / Sex : 33yrs /Male	UHID :060186	
ULTRASONOGRAPHY – ABDOMEN & PELVIS		

LIVER: It is normal in size, outline and echotexture. No focal lesions seen. IHBR are not dilated. CBD and Portal vein are normal.

GALL BLADDER: It is distended and normal. No evidence of calculi.

SPLEEN: It is normal in size, outline and echopattern. No e/o focal lesions.

PANCREAS: It is normal in size, outline and echopattern.

RIGHT KIDNEY: It measures 10x3.7 cm with parenchymal thickness of 1.3 cm. It is normal in size, outline and echotexture. No e/o calculus or hydronephrosis seen.

LEFT KIDNEY: It measures 11.1x4.5 cm with parenchymal thickness of 1.0 cm. It is normal in size, outline and echotexture. No e/o calculus or hydronephrosis seen.

URINARY BLADDER: It is well distended. The UB wall is normal. No e/o calculi.

PROSTATE: It is normal in size, outline and echotexture.

No e/o free fluid in the abdomen.

IMPRESSION: NORMAL STUDY.


Dr. Chetan H, DNB
Consultant Radiologist.

Apollo Health and Lifestyle Limited

(CIN: URS110TG2000PLC115819)
Regd. Office: T-10-6D-62, Ashoka Raghupathi Chambers, 5th Floor, Begumpet, Hyderabad, Telangana - 500 016
Ph. No: (040) 4904 7777 Fax No: 4904 7744 | Email ID: enquiry@apollohl.com | www.apollohl.com

APOLLO CLINICS NETWORK KARNATAKA
Bangalore | Basavanahalli | Bellandur | Electronic City | Fraser Town | MSR Layout | Indra Nagar | JP Nagar | Kundalahalli |
Koramangala | Sarjapur Road | Mysore (VV Mohalla)

Online appointments: www.apolloclinic.com

TO BOOK AN APPOINTMENT

 **1860 500 7788**

Patient's Name : Mr. VARUNRAJ H M	Age & Sex; 33Yrs /Male
Date : 23.03.2024	UHID No:0060186

2D ECHOCARDIOGRAPHY STUDY

Impression:

- Normal chambers and valves
- No regional wall motion abnormality
- Normal left ventricular systolic function. EF 60 %
- No clots. No pericardial effusion

Findings

Left Ventricle:	No RWMA
Right Ventricle	Normal
Left Atrium	Normal
Right Atrium	Normal
Aorta	Normal
Pulmonary Artery	Normal
IAS	Intact
IVS	Intact
Valves	Normal
Pericardium	Normal
Doppler	Normal

Apollo Health and Lifestyle Limited

(CIN: U85110TG2000PLC115819)

Regd Office: TTD-62, Ashoka Raghupathi Chambers, 5th Floor, Begumpet, Hyderabad, Telangana - 500 016
Ph. No: 040 4004 7777, Fax No: 4904 7744 | Email: enquiry@apollohl.com | www.apollohl.com

APOLLO CLINICS NETWORK KARNATAKA

Bangalore: Basavanagudi | Bellandur | Electronic City | Fraser Town | HSR Layout | Indira Nagar | JP Nagar | Kundalahalli | Koramangala | Sarjapur Road | Mysore: (VV Mohalla)

Online appointments: www.apolloclinic.com

TO BOOK AN APPOINTMENT

1860 500 7788

Patient's Name : Mr. VARUNRAJ H M	Age & Sex: 33Yrs / Male
Date : 23.03.2024	UHID No:0960186

Measurements

AO : 3.0 cm
 LA : 2.9 cm

RV : 2.9 cm

LVIDd : 5.10 cm
 LVIDs : 3.23 cm
 IVSd : 0.96 cm
 IVSs : 1.25 cm
 PWd : 0.96 cm
 PWs : 1.16 cm
 EF : 60.0 %
 FS : 33.0 %

Doppler

MV	TV	AV	PV
E 0.81 m/s	E --- m/s	V max 0.93 m/s	V max 0.98 m/s
A: 0.67 m/s	A --- m/s		

Dr. GURU PRASAD. B. V, MBBS, PGDCC
CONSULTANT – NON-INVASIVE CARDIOLOGY

Dr. GURU PRASAD. B. V
 MBBS, PGDCC, CCARDI
 CCARDIO, PGCC, CCESD
 Non Invasive Cardiology
 UMC, No. 0960186

Apollo Health and Lifestyle Limited

REGD. MEMBERSHIP NO. 114819

Head Office: 1, 2nd floor, K. N. Reddy Nagar, K. N. Reddy Nagar, Bangalore, Karnataka, India - 560 016

PH: 080-26101111 Fax: 080-26101112 | Mail: enquiry@apolloh.com | www.apolloh.com

APOLLO CLINICS NETWORK KARNATAKA

Bangalore: Koramangala | Indiranagar | Electronic City | Frazer Town | MSR Layout | Indira Nagar | JP Nagar | Rumbalagalli |
 Mysore: Mysore | Mysore | Mysore

Online: apolloh.com | www.apolloh.com

TO BOOK AN APPOINTMENT

1860 500 7788