

1947 help@uidai.gov.in www.uidai.gov.in

3955 1891 7167



Print Date: 04/06/2022
 Pun, East Delhi, Delhi, 110091
 Address: House No. 298, Block 24, Near
 Dream Rose Play School, Triokpun, Triok
 दिल्ली, दिल्ली, 110091
 पता: राजम अ. २९८, ब्लॉक २४, ड्रीम रोज प्ले
 स्कूल के पास, त्रिकपुनी, दिल्ली, दिल्ली

भारतीय पहचान प्राधिकरण
 Unique Identification Authority of India

Ashish

MALIK RADIX HEALTH CARE PVT. LTD.
 C-217, C-218, Nirman Vihar,
 Delhi-110092
 Ph.: 011-49267456, 011-61381379
 Regd. No. 607

भारत सरकार
 Government of India

आधार

आशीष कुमार
 ASHISH KUMAR
 जन्म तिथि / DOB : 08/06/1993
 पुरुष / Male




Issue Date: 07/01/2013

3955 1891 7167

मेरा आधार, मेरी पहचान

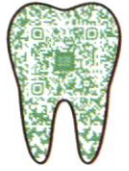

CONSULTANTS ON PANEL

PAEDIATRICS

Dr Ravi Malik (MBBS, MD)
Dr Harit Prasad (MBBS, MD, Pfd)
Dr Rituu Jain (MBBS, MD)

GYNAECOLOGY

Dr Renu Malik (MBBS, MD)
Dr Meena Malhotra (MBBS, MD)
Dr Rajni (MBBS, MD)
Dr Manju Gupta (MBBS, MS)
Dr Vaishali Saini (MBBS, DGO)
Dr Rupam Arora (MBBS, MD)

DENTAL

Dr Shruti Malik (BDS, MDS)
Dr Annu Saini (BDS, MDS)
Dr Rachit Thukral (BDS, MDS)
Dr Mohit Mangla (BDS, MDS)
Dr Tarun Mittal (BDS, MDS)
Dr Geetika Sharma (BDS)
Dr Shilpa Verma (BDS)

CHILD GASTROENTEROLOGY

Dr S. K Mittal (MBBS, MD)

MEDICINE

Dr A S Talwar (MBBS, MD)
Dr Sunny Uppal (MBBS, MD)
Dr Surendra Rajpal (MBBS, MD)

RESPIRATORY MEDICINE / PULMONOLOGY

Dr Abhinav Bhanot (MBBS, DNB)

LAPAROSCOPY SURGERY

Dr Ajay Jain (MBBS, MS)
Dr Deepak Saran (MBBS, MS)
Dr Pradeep Saini (MBBS, MS)
Dr G. S Garg (MBBS, MS)

ORTHOPAEDICS

Dr Vikas Bhardwaj (MBBS, MS ORTHO, DNB)
Dr Prabhat Aggarwal (MBBS, MS ORTHO)
Dr KB Tiwari (MBBS, MS ORTHO)
Dr Deepak Kumar Arora (MBBS, MS ORTHO)

EYE/OPTHALMOLOGY

Dr Nidhi Gupta (MBBS, MS, DNB, PGDM)
Dr Himanshu Singh Pundir (MBBS, MS)

ENT

Dr Sharad Kumar Singhi (MBBS, MS)
Dr Prateek Sharma (MBBS, MS)
Dr Ashok Singh (MBBS, MS)
Dr A K Lahiri (MBBS, MS)

RADIOLOGY (ULTRASOUND)

Dr K K Sinha (MBBS DNB)
Dr T K Vohra (MBBS, MD)
Dr Rajesh Malhotra (MBBS, MD)
Dr Ashish Tomar (MBBS, MD)

PATHOLOGY

Dr Reema Dahiya (MBBS, MD PATH)
Dr Meenu Aggarwal (MBBS, MD PATH)

ANAESTHESIA

Dr Rajesh Dhall (MBBS, MD)
Dr Rakesh Atrey (MBBS, MD)
Dr R K Arora (MBBS, MD)
Dr Swaraj Garg (MBBS, MD)

DERMATOLOGY

Dr Nihanka Jha (MBBS, MD)

PLASTIC & COSMETIC SURGERY

Dr Ayush Jain (MBBS, MS, MCh)

PAEDIATRIC SURGERY

Dr Dharmendra Singh (MBBS, MS, M.Ch)
Dr Satish Aggarwal (MBBS, MS, M.Ch)

PAEDIATRIC NEPHROLOGY

Dr A S Vasudev (MD, Dip.in. Paed.)

NEPHROLOGY

Dr Javed (MBBS, MD, Nephro)

CARDIOLOGY

Dr Nishant Tyagi (MBBS, MD)

NEUROLOGY

Dr Amit Batra (MBBS, MD)

GASTROENTEROLOGY

Dr Deepak Lahoti (MBBS, MD)
Dr Naresh Aggarwal (MBBS, MD)
Dr Ashok Goyal (MBBS, MD)
Dr Ankur Singhal (MBBS, MD)

UROLOGY

Dr Nikhil Sharma (MBBS, Mch)
Dr Ankur Singhal (MBBS, MD)

PSYCHIATRY

Dr Mohit Sharma (MBBS, MD)

PHYSIOTHERAPY

Dr Kirti Dwivedi

Dr Ravi Kumar

NUTRITIONIST

Dr Deepika Kohli

Dr Sakshi Rana

CLINICAL PSYCHOLOGIST

Dr. Sarika Singh

Dr. Shruti Malik

BDS, MDS (Endodontics)

☎ +91-9899561092

**Timings : 10:00 am. to 2:00 pm.
6:00 pm. to 8:30 pm.**

CLINICAL EXAMINATION:-

1. TMJ:-

Routine checkup

2. DENTAL STATUS:

- a. Caries Teeth :
- b. Fracture Teeth :
- c. Root Stumps :
- d. Gingivitis :
- e. Periodontitis :
- f. Impacted Teeth :
- g. Malaligned Teeth :

O/E

- Stains +

- Calculus +

- Lower Ant. crowding

Adv.

- Oral Prophylaxis

3. ORAL LESIONS:-

4. DIAGNOSIS:-

- P-kit

5. TREATMENT PLANNING:

6. FOLLOW UP:-

Referral To Other Consultant: Yes/ No

If Yes, please mention the Name:

Doctor's Signature

Anny

Facilities Available :

- ★ MULTI-SPECIALITY HOSPITAL ★ MODULAR FULLY EQUIPPED OT ★ NURSERY ★ LAPROSCOPIC SURGERY
- ★ 24X7 EMERGENCY ★ OPG ★ DENTAL ★ 24X7 DIAGNOSTICS ★ LABOUR ROOM ★ ECHO ★ EEG ★ DIGITAL X-RAY ★ CT SCAN
- ★ ECG ★ ULTRASOUND ★ RICU/ICU ★ ALL SPECIALITY OPD ★ PLASTIC & COSMETIC SURGERY ★ DIALYSIS ★ PHARMACY

Eye, Dental, BMI

Malik Radix Healthcare
C/217, C/218, Vikas Marg, Nirman Vihar, New Delhi-110092
A Unit of Malik Radix Healthcare
Toll Free - 1800-120-5457, Tel.: 011 49287456, 61381379
Whatsapp No. - 9811550650
E-mail: info@radixhealthcare.org
Website: www.radixhealthcare.org



Mr. Ashish Kumar
Age - 30

(Pre-insurance)

29/03/24

Route Checkup

VA 6/6 ~~20/20~~
6/6 ~~20/20~~

BOB

16
17

Near 20/20
20/20

Adv

9 hypermetropia

BS

Cap Benfornage

[Signature]

Dr. Vidhi Gupta
MBBS, MS, DNB
Casualtant Ophthalmologist
Malik Radix Healthcare Pvt. Ltd.
DMC No. 121661

Facilities Available

- Multispeciality Hospital - 24 Hours Emergency - X-Ray/ ECG/ Ultrasound/ CT Scan - Dental- Fully Equipped Operation Theatre
- Fully Functional Lab - 24/7 Casualty/ ICU-Nursery 24/7 Pharmacy - Labour Room - All Speciality OPD - Laproscopic Surgery - ECHO - Plastic Surgery

MALIK RADIX HEALTHCARE PVT LTD

UNI-EMIC-217/218 NIRMAN VIHAR VIKAS MARG
DELHI 110092

ASHISH KUMAR

I.D. : 3095
AGE/SEX : 30 Yr/M
HT/WT : /
DATE : 29-03-2024 02:28:02 PM
REF BY : Dr.

MACHINE INTERPRETATION : Short PR Interval. Sinus Rhythm.

RATE : 88 bpm
BP : N/A
P Axis : 80 deg.
QRS Axis : 84 deg.
T Axis : 56 deg.

P Duration : 66 ms
PR Duration : 102 ms
QRS Duration : 89 ms
QT Interval : 330 ms
QTc Interval : 366 ms

Linked Median
Speed : 25 mm/s
Sensitivity : 10 mm/mV

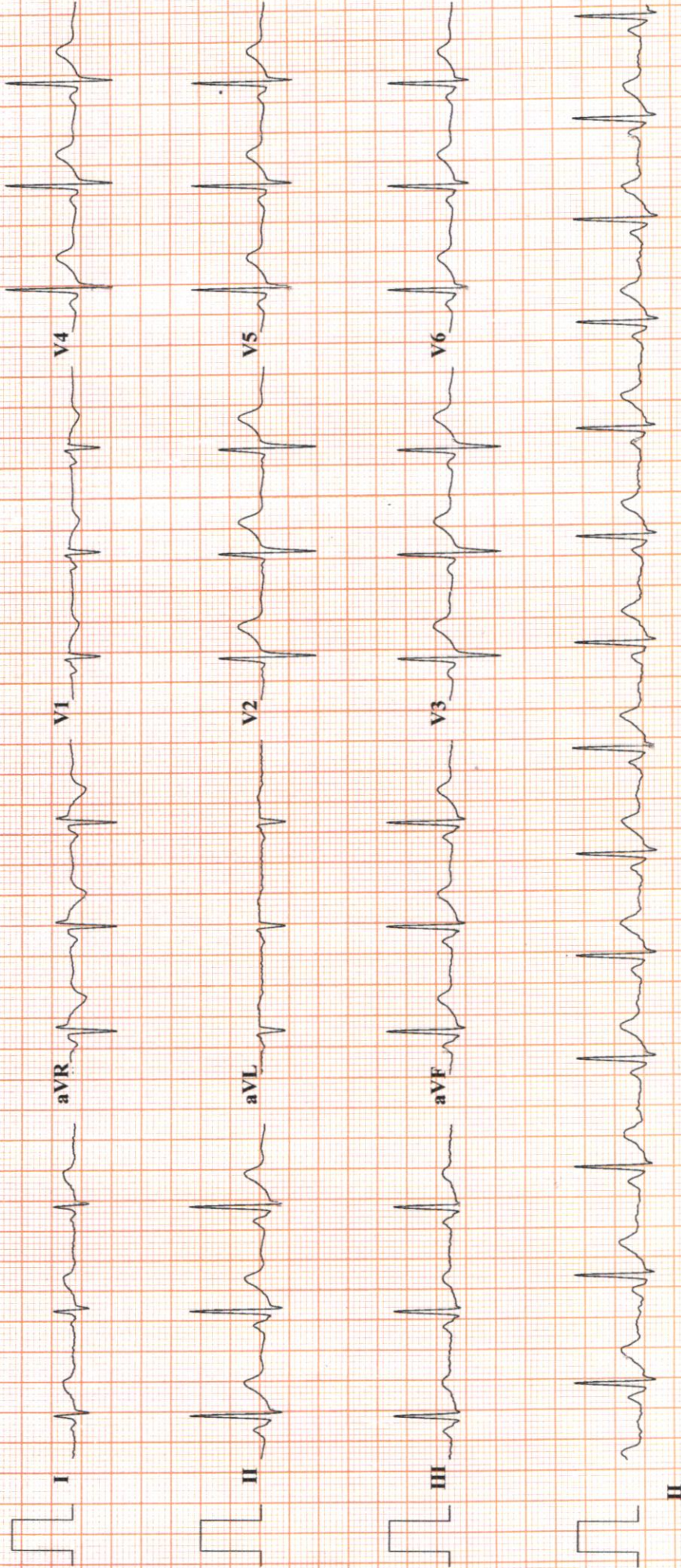

Imp :- Normal ECG.

Dr. SHEIKH NAZIR AHMED
M.D. "Physician"
PGDCC

RADIX MALIK HOSPITAL
RADIX MALIK HOSPITAL
NIRMAN VIHAR DELHI 110092

TREADMILL TEST REPORT

ASHISH KUMAR

ID : 2581
 DATE : 29-03-2024
 AGE/SEX : 30 / M
 HT/WT : 0 / 0
 REF. BY :

PROTOCOL : Bruce
 HISTORY :
 INDICATION :
 MEDICATION :

PHASE	TOTAL TIME	STAGE TIME	SPEED Km/Hr	GRADE %	H. R. bpm	B. P. mmHg	RPP x100	ST LEVEL (MM)			METS
								II	V1	V5	
SUPINE						110 / 70	99	1.1	-0.3	1	1
STANDING						110 / 70	100	0.9	-0.1	0.8	0.8
HYPERTENT						110 / 70	99	1	-0.3	0.9	0.9
Stage 1	0:16		2.7	10	123	114 / 70	140	1.1	0	0.9	4.67
Stage 2	2:55		4	12	138	118 / 70	162	0.7	-0.3	0.9	7.04
Stage 3	5:55		5.4	14	157	122 / 70	191	0.6	-0.5	0.8	9.92
PK-EXERCISE	8:55		6.7	16	166	130 / 70	215	0.2	-0.1	1.1	10.36
RECOVERY	9:16				109	130 / 70	141	0	0.1	0.1	0.1
RECOVERY	12:21				102	126 / 70	128	0.1	0	-0.1	-0.1
	15:21										

RESULTS

EXERCISE DURATION : 9:16
 MAX HEART RATE : 166 bpm
 MAX BLOOD PRESSURE : 130 / 70 mm Hg
 REASON OF TERMINATION : **THR Achieved**
 BP RESPONSE : **None**
 ARRHYTHMIA : **None**
 H.R. RESPONSE : **None**

MAX WORK LOAD : 10.36 METS

IMPRESSIONS
 : TMT is Negative for Provocable myocardial Ischemia.

Dr. SHEIKH NAZIR AHMED
 M.D. "Physician"
 PGDCC
 DMC-46499

Technician :

RADIX MALIK HOSPITAL

ASHISH KUMAR

I.D. 2581
Age 30/M
Date 29-03-2024

RATE 90bpm
B.P. 110/70

PRETEST
SUPINE

ST @ 10mm/mV
80ms PostJ

LINKED MEDIAN

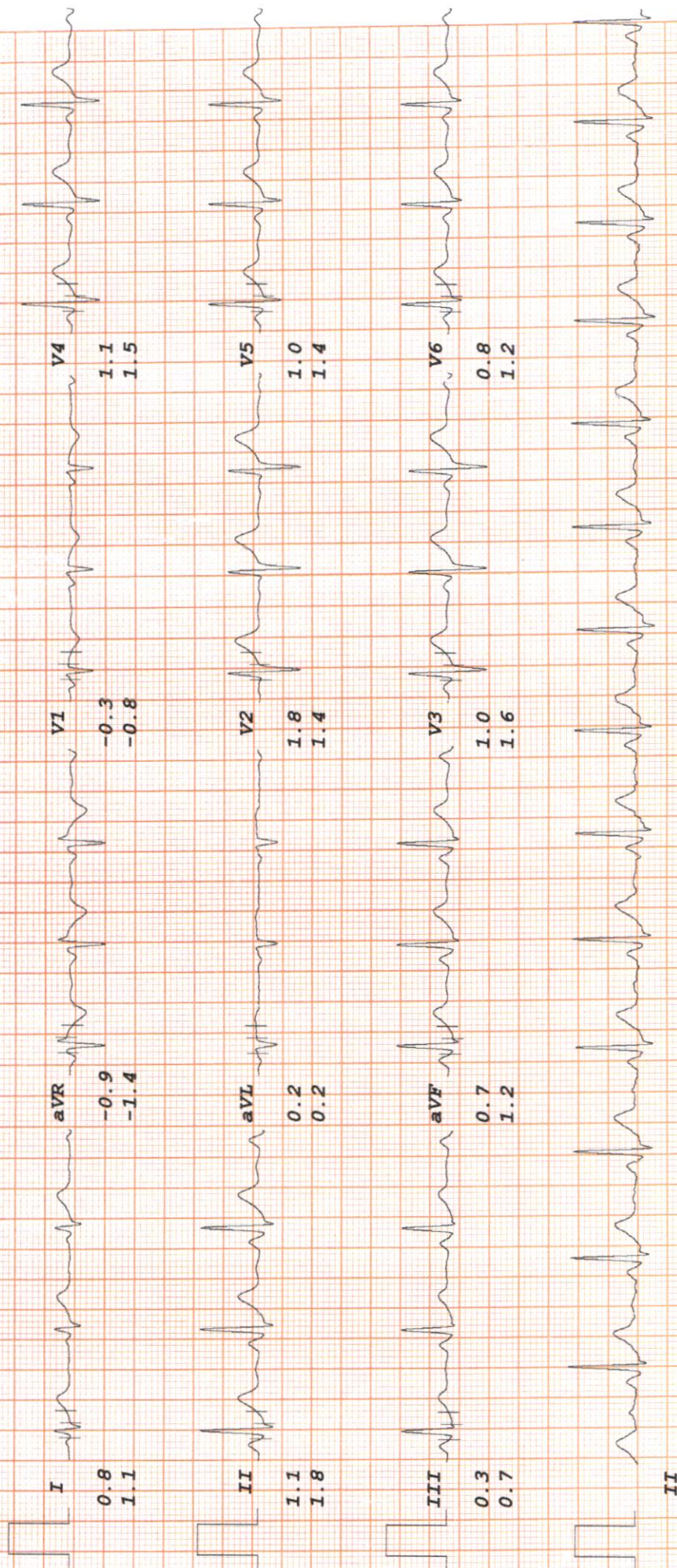

RADIX MALIK HOSPITAL

ASHISH KUMAR

I.D. 2581

Age 30/M

Date 29-03-2024

RATE 91bpm

B.P. 110/70

PRETEST

STANDING

ST @ 10mm/mV

80ms PostJ

LINKED MEDIAN

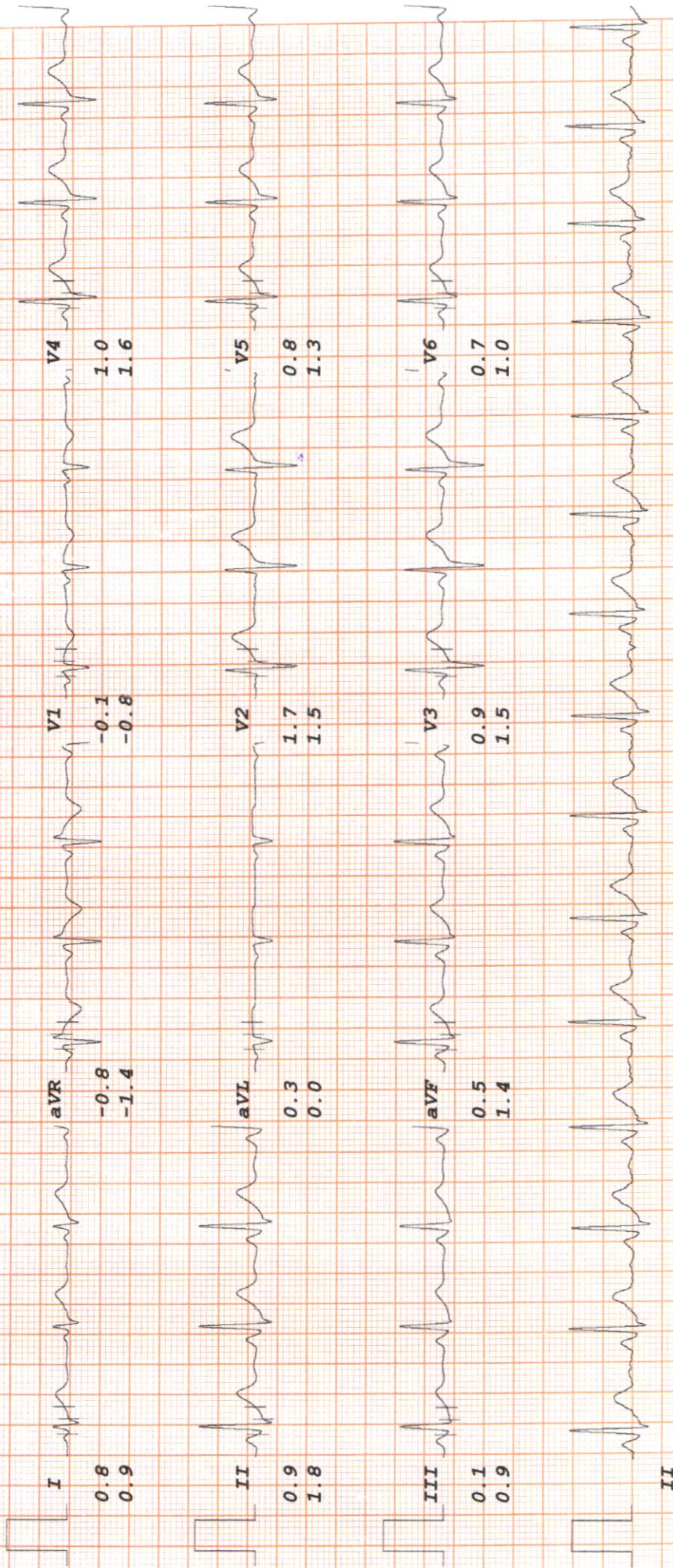

RADIX MALIK HOSPITAL

ST @ 10mm/mV
80ms PostJ

ASHISH KUMAR

I.D. 2581
Age 30/M
Date 29-03-2024

PRETEST
HYPERVENT

RATE 90bpm
B.P. 110/70

PHASE TIME 0:16

LINKED MEDIAN

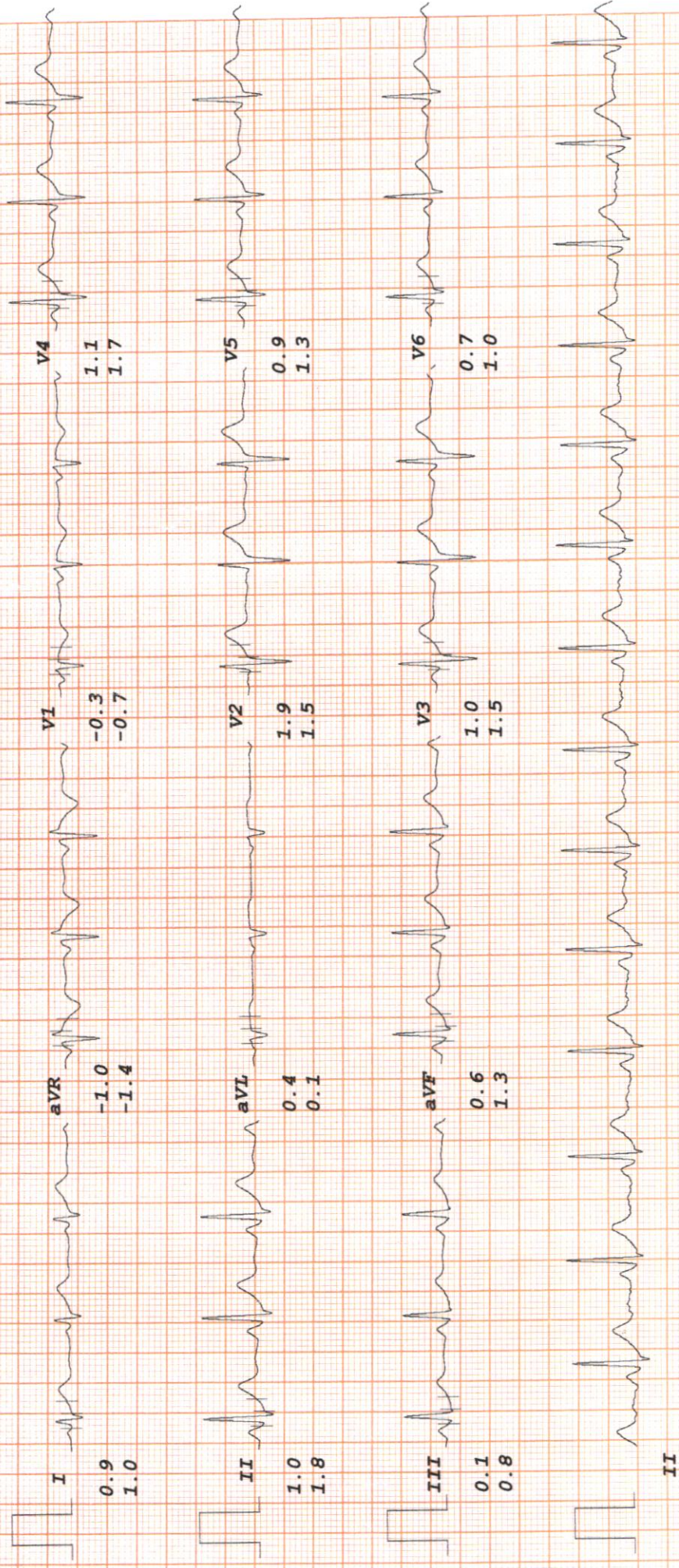

RADIX MALIK HOSPITAL

ST @ 10mm/mV
80ms PostJ

LINKED MEDIAN

Bruce
Stage 1

TOTAL TIME 2:55
PHASE TIME 2:55

RATE 123bpm
B.P. 114/70

ASHISH KUMAR

I.D. 2581
Age 30/M
Date 29-03-2024

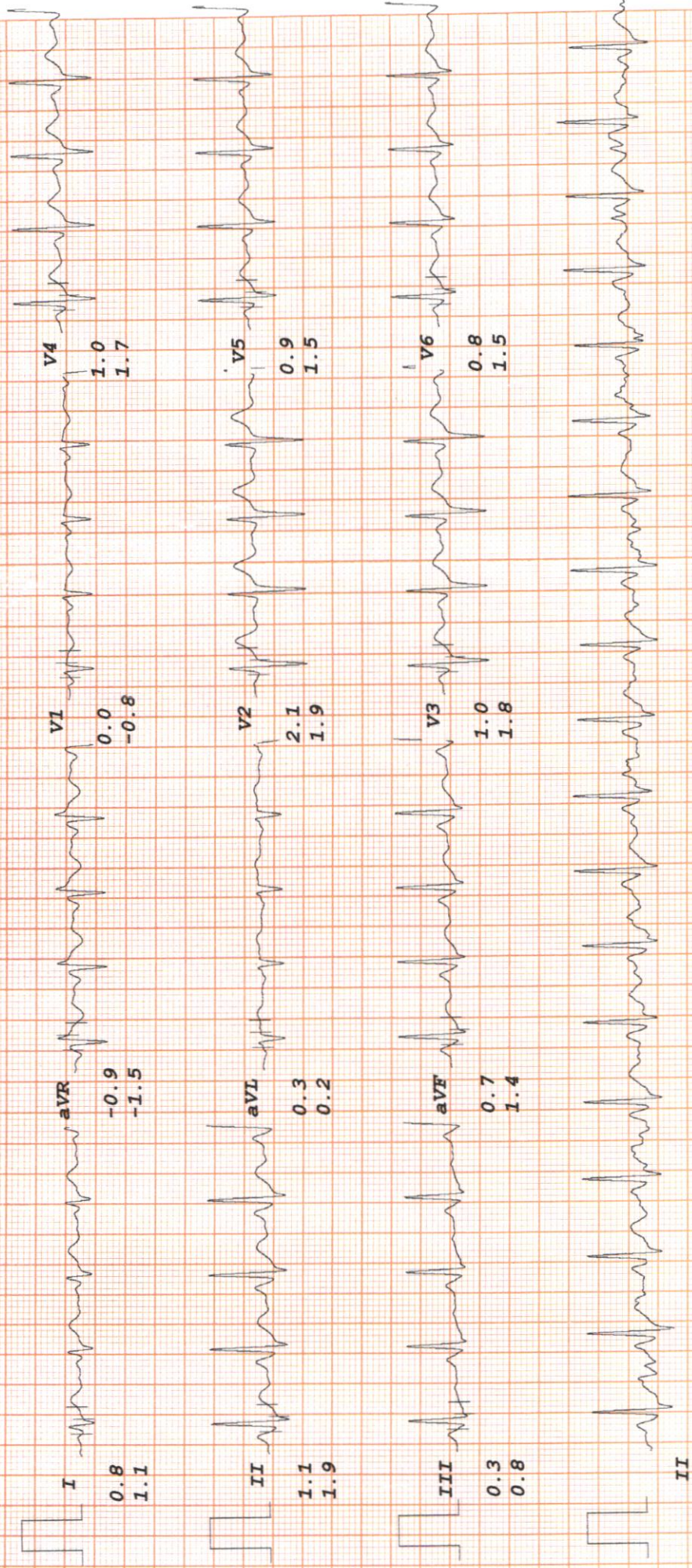

RADIX MALIK HOSPITAL

ST @ 10mm/mV
80ms PostJ

Bruce

Stage 3

RATE 157bpm
B.P. 122/70

Speed 5.4 km/hr
SLOPE 14 %

TOTAL TIME 8:55
PHASE TIME 2:55

ASHISH KUMAR

I.D. 2581
Age 30/M
Date 29-03-2024

LINKED MEDIAN

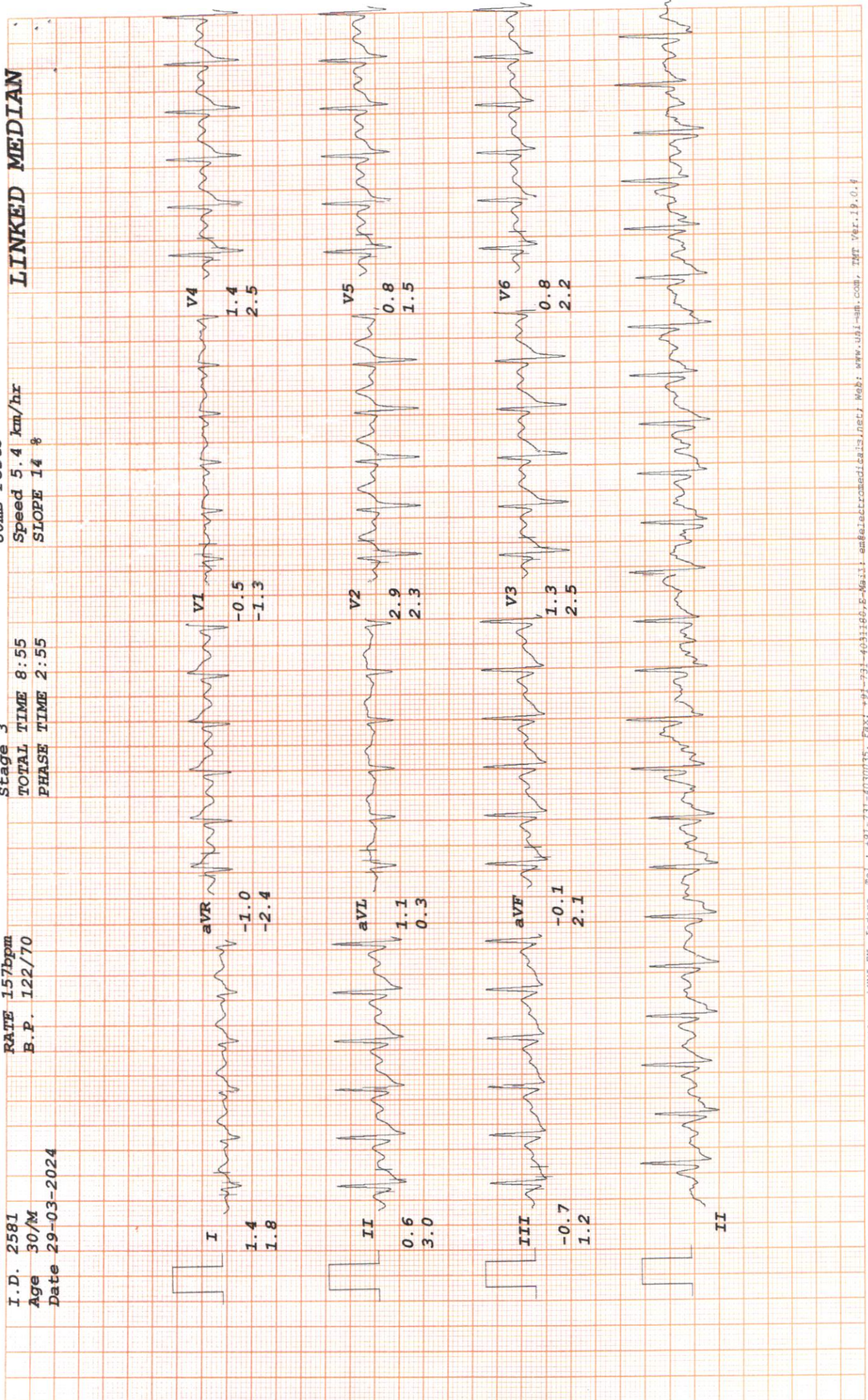

RADIX MALIK HOSPITAL

ST @ 10mm/mV
80ms PostJ

LINKED MEDIAN

Bruce

Stage 2

Speed 4 km/hr
SLOPE 12 %

TOTAL TIME 5:55
PHASE TIME 2:55

RATE 138bpm
B.P. 118/70

ASHISH KUMAR

I.D. 2581
Age 30/M
Date 29-03-2024

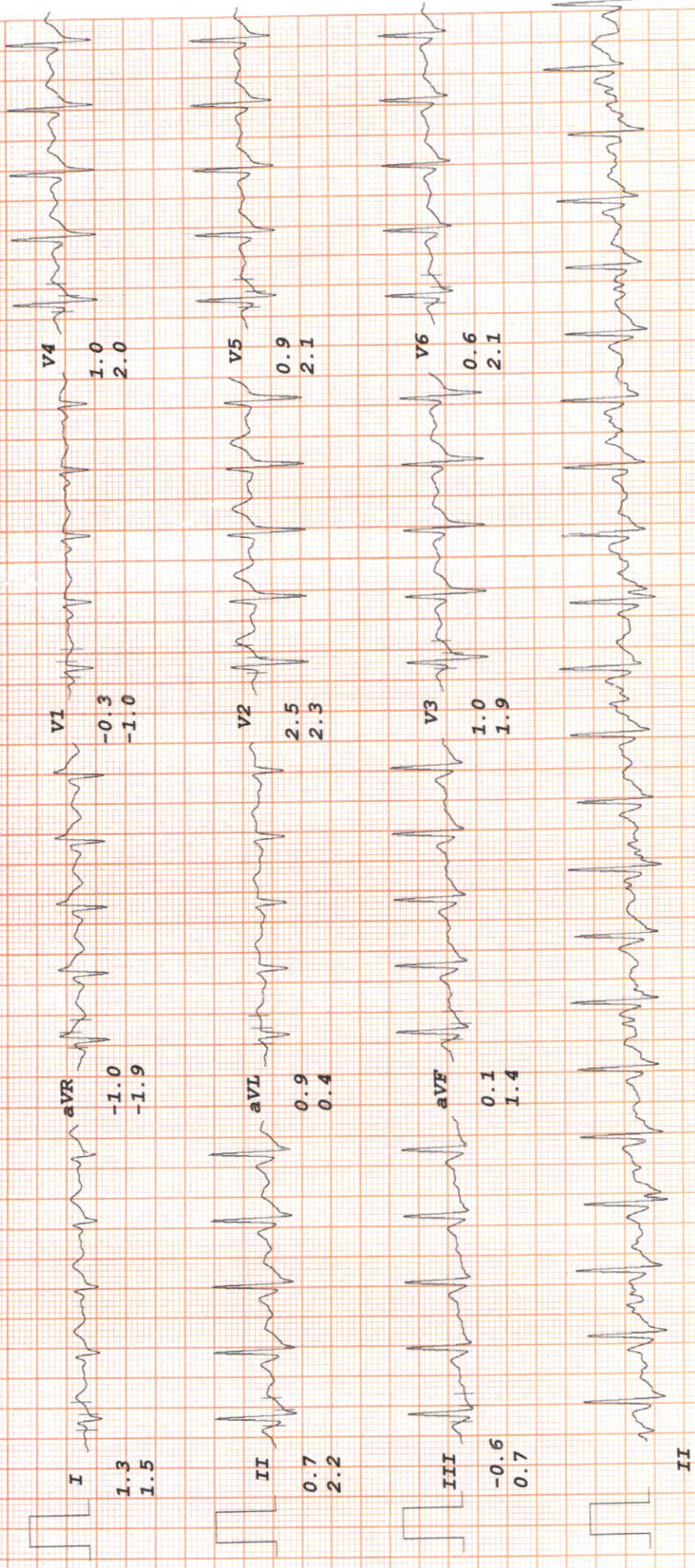

RADIX MALIK HOSPITAL

ST @ 10mm/mV
80ms PostJ

Bruce

PK-EXERCISE

Speed 6.7 km/hr
SLOPE 16 %

TOTAL TIME 9:16
PHASE TIME 0:16

RATE 166bpm
B.P. 130/70

ASHISH KUMAR

I.D. 2581
Age 30/M
Date 29-03-2024

LINKED MEDIAN

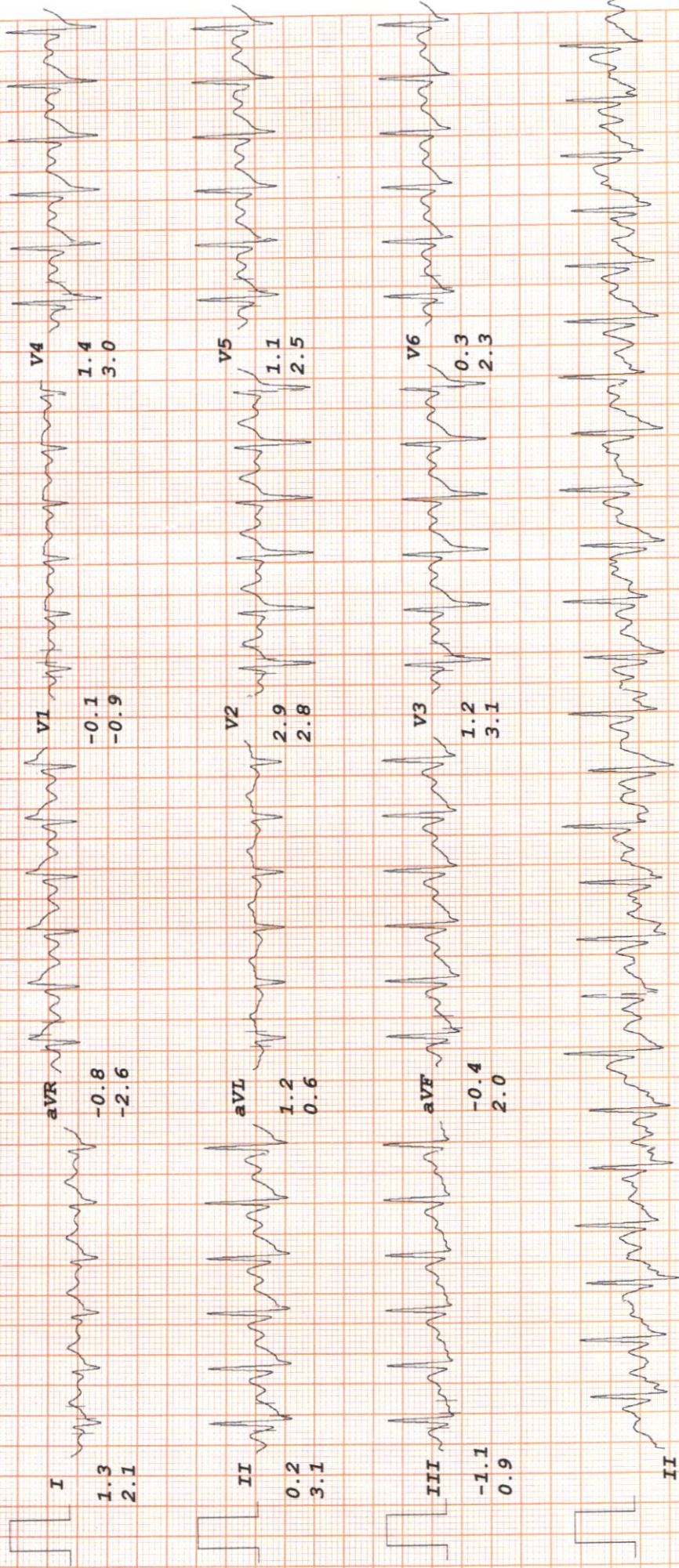

RADIX MALIK HOSPITAL

ST @ 10mm/mV
80ms PostJ

ASHISH KUMAR

I.D. 2581
Age 30/M
Date 29-03-2024

RATE 109bpm
B.P. 130/70

Bruce
RECOVERY
TOTAL TIME 12:21
PHASE TIME 2:55

LINKED MEDIAN

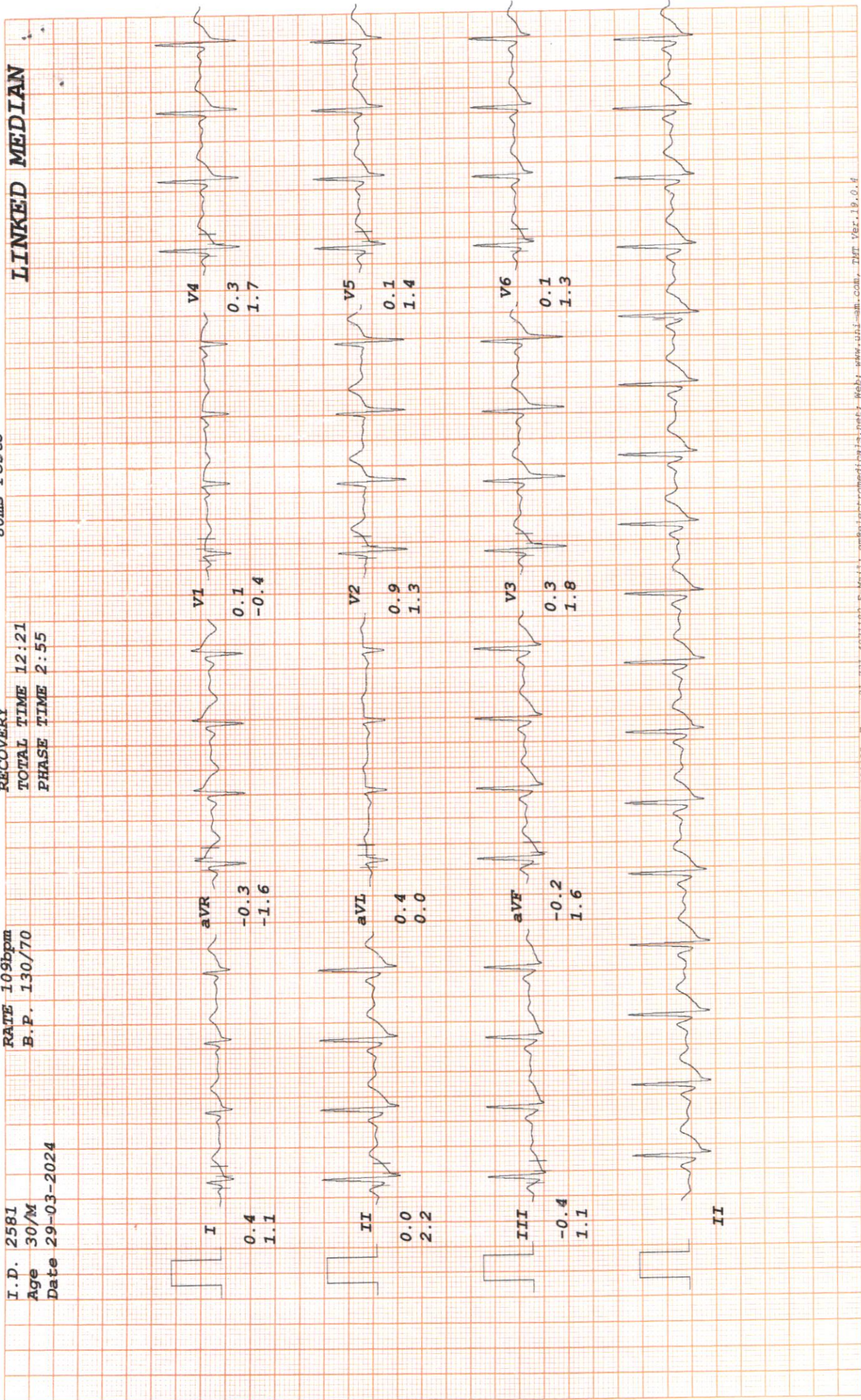

RADIX MALIK HOSPITAL

ST @ 10mm/mV
80ms PostJ

ASHISH KUMAR

I.D. 2581

Age 30/M

Date 29-03-2024

RATE 102bpm

B.P. 126/70

Bruce

RECOVERY

TOTAL TIME 15:21

PHASE TIME 5:55

LINKED MEDIAN

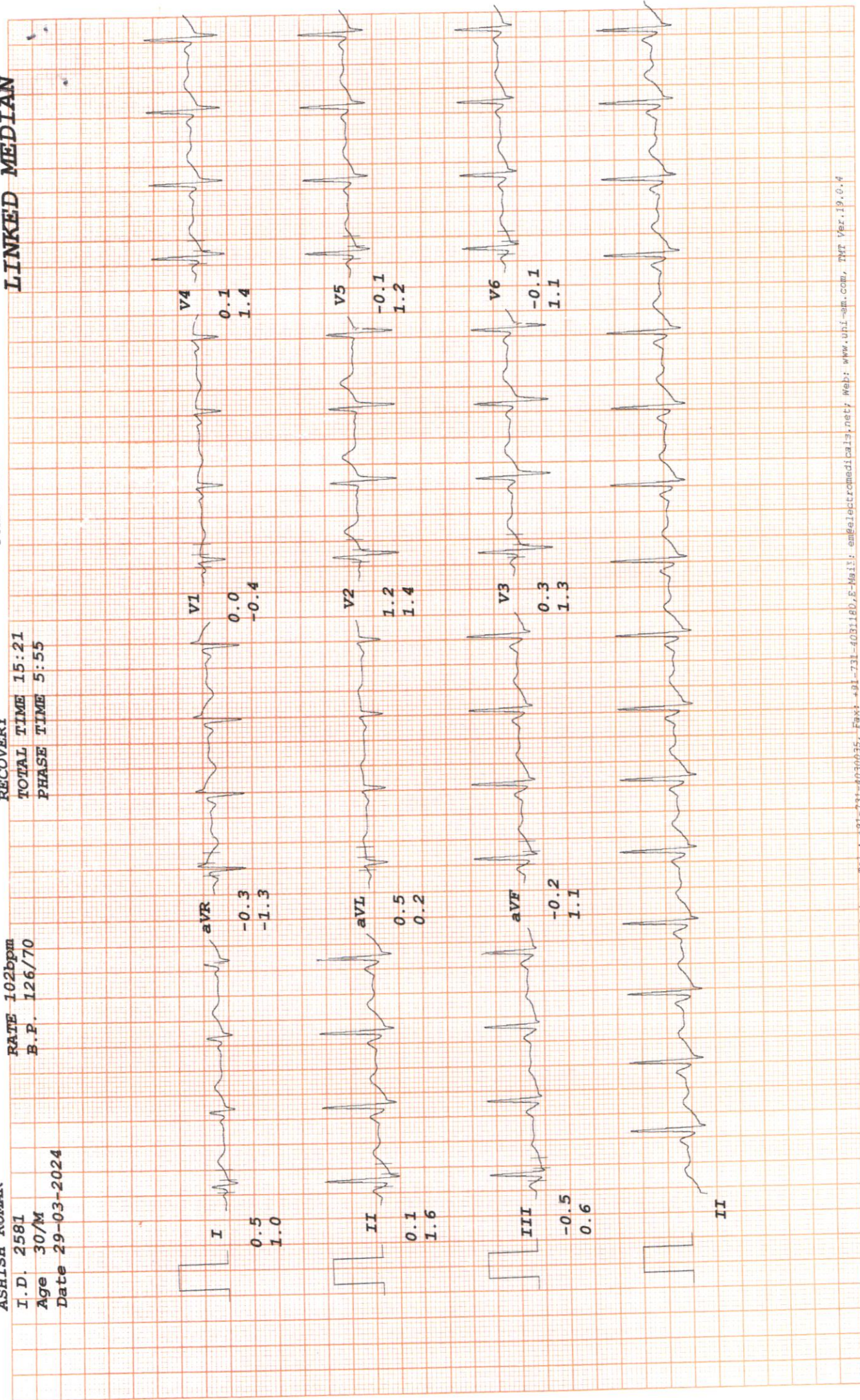

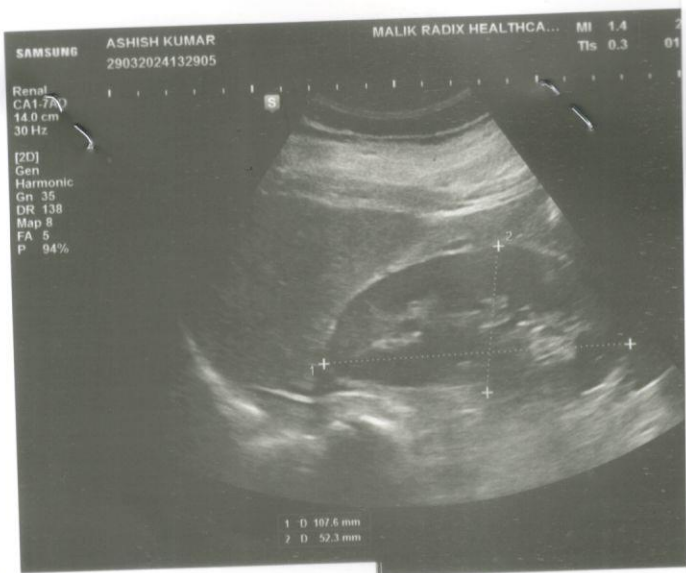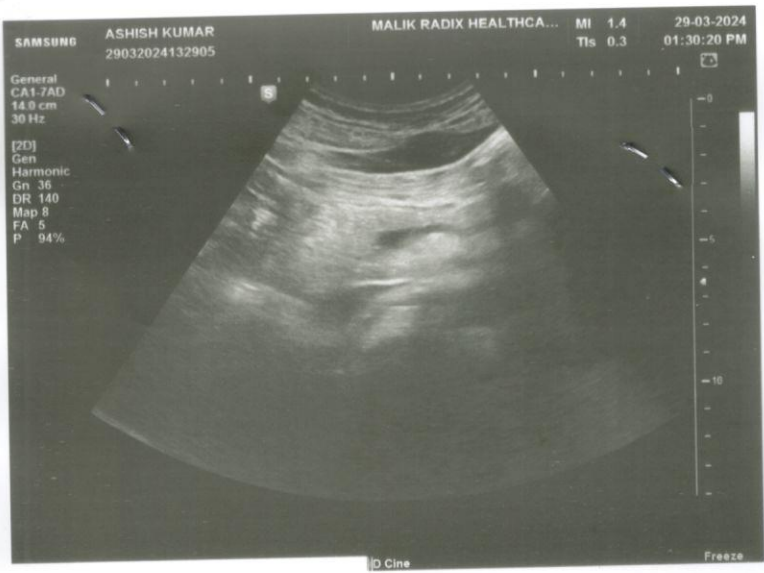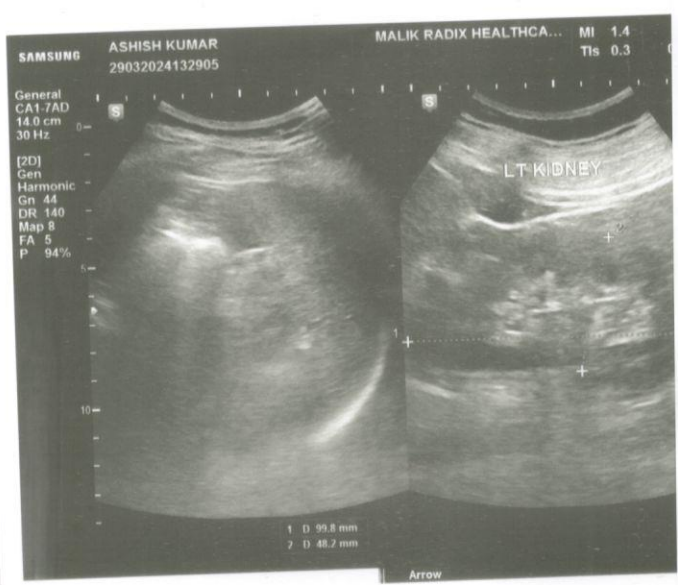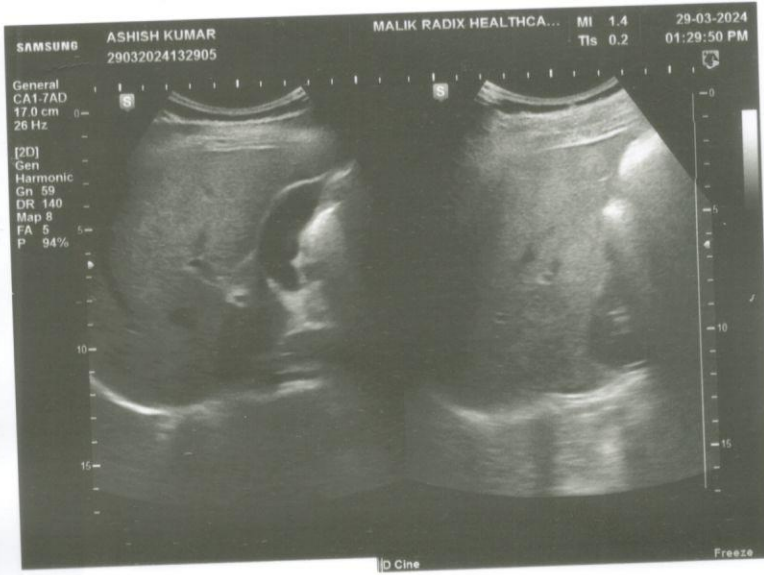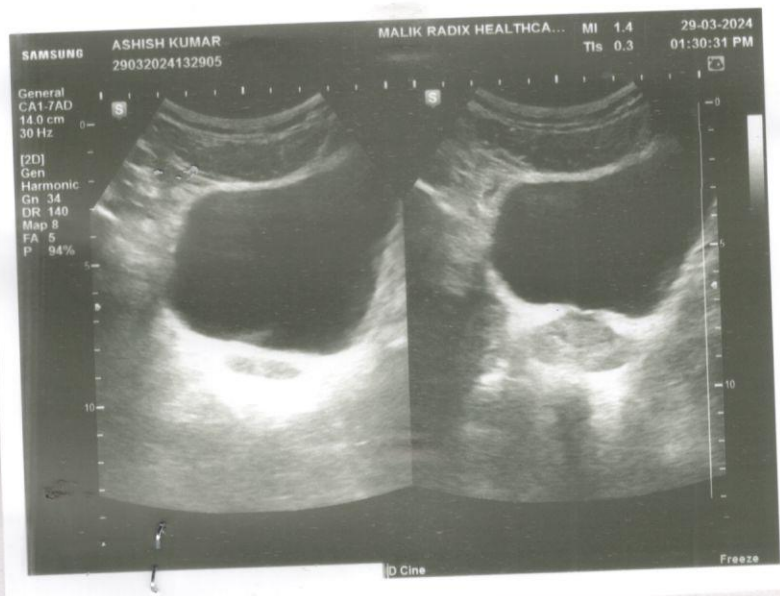



UHID	PT209780	LAB No.	ULC2309476
Name	Mr. ASHISH KUMAR	Regn. No.	GEN2344415
Age / Sex	30 Yrs / M	Receiving Dt/Time	29-Mar-2024 13:30
		Reporting Dt/Time	29-Mar-2024 01:30 PM



U/S WHOLE ABDOMEN

Liver appears normal in size and shows normal echotexture No focal lesion seen. IHBR and portal vein normal.

Gall bladder is normally distended showing no calculi and cholecystitis.

Wall thickness normal.

CBD is normal..

Pancreas para aortic appear normal.

Both kidneys are normal in size, shape and normal echotexture.

No evidence of calculus or hydronephrosis seen.

Size of right kidney – 107 x 52 mm

Size of left kidney - 99 x 48 mm

Ureter is not dilated.

Spleen is normal in size with normal echotexture.

U B shows normal distension No calculi or mass seen.

No evidence of ascites or pleural effusion seen.

No significant lymphadenopathy seen.

IMP— NORMAL USG SCAN.

[Signature]
 DR. K.K. SINHA
 M.B.B.S., D.M.R.D.
 SENIOR CONSULTANT
 Reg. No. 25437 (DMC)

DR. RAJESH MALHOTRA
 MBBS, MD (RADIOLOGY)
 CONSULTANT RADIOLOGY
 Reg.No.DMC9299

DR. T. K VOHRA
 MD (RADIODIAGNOSIS)
 SENIOR CONSULTANT
 Reg. No. 3272 (DMC)

DR. MUKESH KOSHAL
 MBBS, MD (RADIOLOGY)
 CONSULTANT RADIOLOGY
 Reg.No.DMC10407

DR. SHREYASH TIWARY
 MBBS, MD (RADIOLOGY)
 CONSULTANT RADIOLOGY
 Reg.No.DMC85802