Medicover Hospitals
VENKOJIPALAM VISAKHAPATNAM - 530017
ANDHRA PRADESH - INDIA
PHONE NO : 0891-6829999

MEDICOVER HOSPITALS
A UNIT OF SAHRUDAYA HEALTHCARE PVT LTD

Dr. RAKESH P
MD
GENERAL PHYSICIAN

NAME : AGE

WT: 67 kg's

HT: 166 cms

BP: 120/80 mm Hg

PR 71 /min

Medicover Hospitals

VENKOJIPALAM VISKHAPATNAM -530017
ANDHRA PRADESH -INDIA
PHONO NO : 0891-6829999

MEDICOVER HOSPITALS
A UNIT OF SAHRUDAYA HEALTHCARE PVT LTD.

OPTHALMOLOGIST CONSULTATION

NAME: AGE:

DATE :

AR < +0.25 sph / +0.25 sph

No H/O DM HTN

SV < 6/6 NAG 6/6 / 6/6 NAG 6/6

A/S WNL

Add +1.25 sph

0.24
0.24

Adv
glasses for Reading

MEDICOVER HOSPITALS
A UNIT OF SAHRUDAYA HEALTHCARE PVT LTD

MEDICOVER HOSPITALS

VENKOJIPALEM VISAKHAPATNAM -530017
ANDHRA PRADESH -INDIA
PHOpppNE NO ; 0891-6829999

Dr. DENTAL CONSULTATION
CONSULTANT DENTAL

NAME : **AGE :**

c/c: Pt c/o general checkup

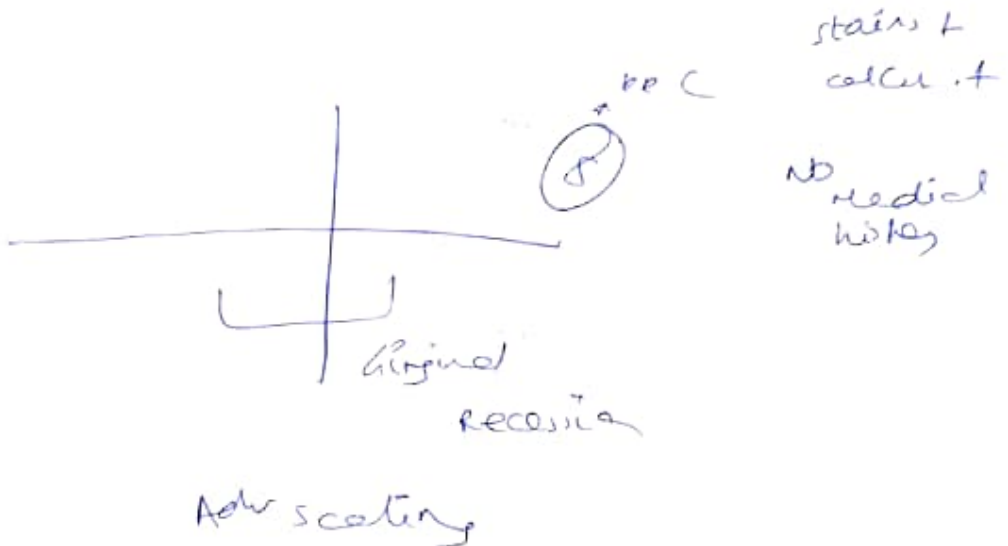

stains +
calculus +

No medical history

Adv scaling

Medicover Unit - I
18-1-3, KGH Down, Maharanipeta,
Jagadamba Junction, Visakhapatnam,
Andhrapradesh - 530 002.
Ph: +91 96526 69351

Medicover Unit - III
Sry. No. 27, Plot No. 05, BRTS Road,
Health City, Anilova, Chinnagadili Mandal,
Visakhapatnam, Andhrapradesh - 530 040.
Ph: +91 0891-6677888

Medicover - MVP
1-1-83, Sector-6, Venkojipalem,
MVP Colony, Visakhapatnam,
Andhrapradesh-530017.
Ph: +91 8886655677

Medicover Hospitals
VENKOJIPALAM VISAKHAPATNAM - 530017
ANDHRA PRADESH - INDIA

MEDICOVER HOSPITALS
A UNIT OF SAHRUDAYA HEALTHCARE PVT LTD

Lab Report

Patient Name	: Mr. P RAMBABU	Age /Gender	: 42 Y(s)/Male
Bill No/ UMR No	: V4BC224200/V4U180794	Referred By	: Dr. CMO
Received Dt	: 13-Apr-24 08:40 am	Report Date	: 13-Apr-24 09:57 am
Lab No	: 120000603347		

Parameter	Result Values	Biological Reference
CBC(COMPLETE BLOOD COUNT)		
RBC		
HAEMOGLOBIN	14.6	**13.0 - 17.0 g/dl**
R B C COUNT	5.0	4.5 - 5.5 10^6/µL
PCV/HCT	42	**40 - 50 %**
MCV	85	83 - 101 fl
MCH	29	27 - 32 pg
MCHC	34	31.5 - 34.5 g/dL
RDW(cv)	**16.1**	11.6 - 14.0 %
WBC		
TC (TOTAL LEUCOCYTE COUNT)	5000	**4000 - 11000 cells/cumm**
DIFFERENTIAL COUNT		
NEUTROPHILS	55	40 - 80 %
LYMPHOCYTES	38	20 - 40 %
MONOCYTES	05	02 - 10 %
EOSINOPHILS	02	00 - 06 %
BASOPHILS	00	00 - 01 %
PLATELET COUNT		
PLATELET COUNT	1.87	**1.50 - 4.50 Lakhs/cumm**
BLOOD GROUPING AND RH		
BLOOD GROUP	" O "	
RH TYPE	POSITIVE	
ESR	08	0 - 10 mm/1st hour

*** End Of Report ***

Doctor Incharge

Dr.MUDUGANTI SRINIVAS
MBBS, MD
CONSULTANT PATHOLOGIST

Dr.SRUJANA
MBBS, MD PATHOLOGY
CONSULTANT PATHOLOGIST

Dr.MOHAMMAD SIMI IQBAL
M.B.B.S, M.D
CONSULTANT BIOCHEMIST

Medicover Unit - I
18-1-3, KGH Down, Maharanipeta,
Jagadamba Junction, Visakapantam,
Andhrapradesh - 530 002.
Ph : +91 96526 69351

Medicover Unit - III
Srv. No. 27, Plot No. 05, BRTS Road,
Health City, Anilova, Chinnagadalu Mandal,
Visakhapatnam, Andhrapradesh - 530040.
Ph : +91 08916677888

Medicover - MVP
1-1-83, Sector -6, Venkojipalem,
MVP Colony, Visakapatnam,
Andhrapradesh-530017.
Ph : +91 8886655677

Medicover Hospitals
VENKOJIPALAM VISAKHAPATNAM - 530017
ANDHRA PRADESH - INDIA

MEDICOVER HOSPITALS
A UNIT OF SAHRUDAYA HEALTHCARE PVT LTD

Lab Report

Patient Name	: **Mr. P RAMBABU**	Age /Gender	: **42 Y(s)/Male**
Bill No/ UMR No	: **V4BC224200/V4U180794**	Referred By	: **Dr. CMO**
Received Dt	: **13-Apr-24 08:40 am**	Report Date	: **13-Apr-24 10:28 am**
Lab No	: **120000603348**		

Parameters	Result	Biological Reference Intervals
LIPID PROFILE		
TOTAL CHOLESTEROL	193	No risk : < 200 mg/dL Moderate risk : 200 - 239 High risk : > 240
HDL CHOLESTEROL	38	<40 Low >60 High
LDL CHOLESTEROL	122	Border line : 100 - 130 mg/dL High : > 130 mg/dL Desirable : < 100 mg/dL 100 - 130 mg/dL
VLDL	34	
SERUM TRYGLYCERIDES	172	Very High : > 500 mg/dL High : >= 200 - 499 mg/dL Border line High : >= 150 - 199 mg/dL Normal : < 150 mg/dL
CHO/HDL RATIO	5.08	Normal : < 4.0 Low risk : 4.0 - 6.0 High risk : > 6.0
LDL/HDL RATIO	3.21	
FBS (FASTING BLOOD GLUCOSE)		
FASTING BLOOD GLUCOSE	90	**Normal : 70-99 mg/dL** **Impaired : 100-125 mg/dL** **Diabetic : >= 126 mg/dL**
CREATININE	1.1	0.9 - 1.3 mg/dL
GAMMA GT		
GAMMA GLUTAMYL TRANSFERASE(GGT)	21	10 - 71 U/L
LFT(LIVER FUNCTION TEST)		
TOTAL BILIRUBIN	0.5	< 1.2 mg/dL
DIRECT BILIRUBIN	0.1	<= 0.20 mg/dL
INDIRECT BILIRUBIN	0.4	<= 1.0 mg/dL
SGPT (ALT)	19	<= 41 U/L
SGOT (AST)	21	<= 40 U/L
ALKALINE PHOSPHATASE (ALP)	74	40 - 129 U/L
TOTAL PROTEINS	7.3	1-2 years : 5.6-7.5 g/dL > 3 years : 6.0-8.0 g/dL Adults : 6.4-8.3 g/dL

Medicover Unit - I
18-1-3, KGH Down, Maharanipeta,
Jagadamba Junction, Visakapantam,
Andhrapradesh - 530 002.
Ph : +91 96526 69351

Medicover Unit - III
Sry. No. 27, Plot No. 05, RRTS Road,
Health City, Arilova, Chinnagadalu Mandal,
Visakhapatnam, Andhrapradesh - 530 040.
Ph : +91 08916677888

Medicover - MVP
1-1-83, Sector - 6, Venkojipalem,
MVP Colony, Visakapatnam,
Andhrapradesh-530017.
Ph : +91 8886655677

Medicover Hospitals
VENKOJIPALAM VISAKHAPATNAM 530017
ANDHRA PRADESH INDIA

MEDICOVER HOSPITALS
A UNIT OF SAHRUDAYA HEALTHCARE PVT LTD

Lab Report

Patient Name	: **Mr. P RAMBABU**	Age /Gender	: **42 Y(s)/Male**
Bill No/ UMR No	: **V4BC224200/V4U180794**	Referred By	: **Dr. CMO**
Received Dt	: **13-Apr-24 08:40 am**	Report Date	: **13-Apr-24 10:28 am**
Lab No	: **120000603348**		

Parameters	Result	Biological Reference In Method
SERUM ALBUMIN	4.7	NewBorn: 0-4 days : 2.8 - 4.4 g/dL Children: 4 days - 14 years : 3.8 - 5.4 g/dL 14-18 years : 3.2 - 4.5 g/dL Adults : 3.5- 5.2 g/dL
GLOBULINS	2.6	2.5 - 3.5 g/dL
A/G RATIO	1.81	1.2 - 2.5
HBA1C (GLYCOSYLATED HAEMOGLOBIN)		
HBA1C	**5.8**	Non -Diabetic : <= 5.6 % Pre Diabetic : 5.7 - 6.4 % Diabetic : >= 6.5 % %
PLBS (POST LUNCH BLOOD GLUCOSE)		
PLBS (POST LUNCH BLOOD GLUCOSE)	102	Normal : 70- 139 mg/dL Impaired : 140 - 199 mg/dL Diabetic : >= 200 mg/dL
T3,T4 AND TSH		
T3	1.06	0.8 - 2.0 ng/mL
T4	8.26	5.1 - 14.1 ug/dL
TSH(THYROID STIMULATING HORMONE)	2.08	0.270 - 4.20 uIU/mL
PSA (PROSTATE SPECIFIC ANTIGEN).		
PROSTATE SPECIFIC ANTIGEN TOTAL (TPSA)	1.27	**0.21 - 6.77 ng/mL**
BUN(BLOOD UREA NITROGEN)	12.74	7.0 - 21.0 mg/dL
BUN(BLOOD UREA NITROGEN)	14.01	

*** End Of Report ***

Suggested Clinical Correlation * If neccessary, Please discuss

Verified By : : 14561

Test results related only to the item tested.

Md. Simi Iqbal

Dr. MOHAMMAD SIMI IQBAL M.B.B.S, M.D
Senior Consultant Biochemist

Dr.MUDUGANTI SRINIVAS
MBBS, MD
CONSULTANT PATHOLOGIST

Dr.SRUJANA
MBBS, MD PATHOLOGY
CONSULTANT PATHOLOGIST

Dr.MOHAMMAD SIMI IQBAL
M.B.B.S, M.D
CONSULTANT BIOCHEMIST

Medicover Unit - I
18-1-3, KGH Down, Maharanipeta,
Jagadamba Junction, Visakapatnam,
Andhrapradesh - 530 002
Ph : +91 96526 69351

Medicover Unit - III
Sry. No. 27, Plot No. 05, BRTS Road,
Health City, Arilova, Chinnagadalu Mandal,
Visakhapatnam, Andhrapradesh - 530 040.
Ph : +91 08916677888

Medicover - MVP
1-1-83, Sector -6, Venkojipalem,
MVP Colony, Visakapatnam,
Andhrapradesh-530017.
Ph : +91 8886655677

Medicover Hospitals

VENKOJIPALAM VISAKHAPATNAM - 530017
ANDHRA PRADESH - INDIA

MEDICOVER HOSPITALS
A UNIT OF SAHRUDAYA HEALTHCARE PVT LTD.

Lab Report

Patient Name	: **Mr. P RAMBABU**	Age /Gender	: **42 Y(s)/Male**
Bill No/ UMR No	: **V4BC224200/V4U180794**	Referred By	: **Dr. CMO**
Received Dt	: **13-Apr-24 08:40 am**	Report Date	: **13-Apr-24 11:28 am**
Lab No	: **240401940**		

Parameter	Result Values	Biological Reference
URINE ROUTINE		
CHEMICAL EXAMINATION		
ALBUMIN	NIL	**Negative**
SUGAR	NIL	**Negative**
BLOOD	NIL	**Absent**
MICROSCOPIC EXAMINATION		
PUS CELLS	2-4	**/HPF**
RBC	NIL	**/HPF**
EPITHELIAL CELLS	1-2	**/HPF**
CRYSTALS	NIL	
CASTS	NIL	
OTHERS	NIL	

*** End Of Report ***

Doctor Incharge

Dr.MUDUGANTI SRINIVAS
MBBS, MD
CONSULTANT PATHOLOGIST

Dr.SRUJANA
MBBS, MD PATHOLOGY
CONSULTANT PATHOLOGIST

Dr.MOHAMMAD SIMI IQBAL
M.B.B.S, M.D
CONSULTANT BIOCHEMIST

Medicover Unit - I
18-1-3, KGH Down, Maharanipeta,
Jagadamba Junction, Visakapantam,
Andhrapradesh - 530 002.
Ph : +91 96526 69351

Medicover Unit - III
Sry. No. 27, Plot No. 05, BRTS Road,
Health City, Arilova, Chinnagadalu Mandal,
Visakhapatnam, Andhrapradesh - 530 040.
Ph : +91 08916677888

Medicover - MVP
1-1-83, Sector -6, Venkojipalem,
MVP Colony, Visakapatnam,
Andhrapradesh-530017.
Ph : +91 8886655677

Medicover Hospitals
VENKOJIPALAM VISAKHAPATNAM - 530017
ANDHRA PRADESH - INDIA

MEDICOVER HOSPITALS
A UNIT OF SAHRUDAYA HEALTHCARE PVT LTD

DEPARTMENT OF RADIOLOGY

Patient Name	: Mr. P RAMBABU	**Age /Gender**	: 42 Y(s)/Male
Bill No/ UMR No	: V4BC224200/V4U180794	**Referred By**	: Dr. CMO
Received Dt	: 13-Apr-24 08:32 am	**Report Date**	: 13-Apr-24 11:31 am

USG ABDOMEN (MALE)

LIVER

Measuring 14.3 cm. Normal in size with increased echotexture.
There is no evidence of IHBR/EHBR dilatation seen.
The portal, hepatic vessels are normal. No S.O.L. noted.

GALL BLADDER

Normal in volume and wall thickness.
No evidence of intraluminal calculi/ masses seen.
C.B.D appears normal with no intraluminal mass/ calculi.

PANCREAS

Head, Body & Tail are identified with normal echopattern & smooth outlines. The pancreatic duct system appears normal. The peri pancreatic fat planes are well preserved.

SPLEEN

Measuring 8.8 cm in cranio caudal directions with normal homogenous echotexture.

RIGHT KIDNEY

Measuring 9.2 x 4.5 cm. Normal in location, size with echopattern
Cortico Medullary differentiation is normal
No evidence of mass / calculi / hydroureteronephrosis seen.

LEFT KIDNEY

Measuring 9.5 x 5.0 cm. Normal in location, size, echopattern.
Cortico Medullary differentiation is normal
No evidence of mass / calculi / hydroureteronephrosis seen.
No evidence of suprarenal / retroperitoneal mass noted.

URINARY BLADDER

Normal in volume and wall thickness.
No intraluminal mass / calculi noted.

PROSTATE

Measuring 28 cc. Mildly enlarged in size.

No evidence of ascites/ pleural effusion seen.
No detectable bowel pathology seen.

IMPRESSION

* **Fatty liver.**

* **Grade I prostatomegaly.**

Medicover Unit - I
18-1-3, KGH Down, Maharanipeta,
Jagadamba Junction, Visakapantam
Andhrapradesh - 530 002
Ph: +91 96526 69351

Medicover Unit - III
Sry. No. 27, Plot No. 05, BRTS Road
Health City, Arilova, Chinnagadalu Mandal
Visakhapatnam, Andhrapradesh - 530 040
Ph: +91 0891 6677888

Medicover - MVP
1-1-83, Sector - 6, Venkojipalem,
MVP Colony, Visakapatnam,
Andhrapradesh-530017
Ph: +91 8886655677

Medicover Hospitals

VENKOJIPALAM VISAKHAPATNAM - 530017
ANDHRA PRADESH - INDIA

MEDICOVER HOSPITALS
A UNIT OF SAHRUDAYA HEALTHCARE PVT LTD.

DEPARTMENT OF RADIOLOGY

Patient Name	: Mr. P RAMBABU	**Age /Gender**	: 42 Y(s)/Male
Bill No/ UMR No	: V4BC224200/V4U180794	**Referred By**	: Dr. CMO
Received Dt	: 13-Apr-24 08:32 am	**Report Date**	: 13-Apr-24 11:31 am

*** Grade I prostatomegaly.**

*** End Of Report ***

Dr. VULAPU CHENNAKRISHNA RAO, .
MBBS, DNB
CONSULTANT RADIOLOGIST

Medicover Unit - I
18-1-3, KGH Down, Maharanipeta,
Jagadamba Junction, Visakapatnam,
Andhrapradesh - 530 002.
Ph : +91 96526 69351

Medicover Unit - II
Sry. No. 27, Plot No. 05, RRTS Road,
Health City, Arilova, Chinnagadalu Mandal,
Visakhapatnam, Andhrapradesh - 530 040.
Ph : +91 08916677888

Medicover - MVP
1-1-83, Sector - 6, Venkojipalem,
MVP Colony, Visakapatnam,
Andhrapradesh-530017.
Ph : +91 8886655677

Medicover Hospitals
VENKOJIPALAM VISAKHAPATNAM - 530017
ANDHRA PRADESH - INDIA

MEDICOVER HOSPITALS
A UNIT OF SAHRUDAYA HEALTHCARE PVT LTD

DEPARTMENT OF RADIOLOGY

Patient Name	: Mr. P RAMBABU	**Age /Gender**	: 42 Y(s)/Male
Bill No/ UMR No	: V4BC224200/V4U180794	**Referred By**	: Dr. CMO
Received Dt	: 13-Apr-24 08:32 am	**Report Date**	: 13-Apr-24 11:44 am

X-RAY CHEST PA VIEW

FINDINGS

The cardiac size & configuration appear normal.

The Aorta and pulmonary vasculature appear normal.

There is no evidence of mediastinal widening.

Both the lungs and CP angles are clear.

The soft tissues and the bones of the rib cage displayed no abnormality.

IMPRESSION

*** Normal study.**

- Kindly correlate clinically.

*** End Of Report ***

Dr. DEVARA ANIL K V, MD,DNB,DMRE
CONSULTANT INTERVENTIONAL RADIOLOGIST

MEDICOVER HOSPITAL

VENKOJIPALEM,VISAKHAPATNAM

Summary Report

PATIENT ID 180794
PATIENT NAME MR P RAMBABU 42/M

Report time 09:33 am
April 13, 2024 09:32 am

PROTOCOL BRUCE
PATIENT HEIGHT 166 Cm PATIENT WEIGHT 67.00 Kg
PATIENT ADD

Ref By DR SRINIVAS VISHNU VARDHAN YEDLA
(MD)

OBJECT OF TEST	Routine check up
RISK FACTOR	
ACTIVITY	
MEDICATION	
BRIEF HISTORY	
OTHER INVESTIGATION	
REASON FOR TERMINATION	ACHIVED THR
EXERCISE TOLERANCE	
EXERCISE INDUCED ARRHYTHMIA	
HAEMO RESPONSE	
CHRONO RESPONSE	
FINAL IMPRESSION	EXCELLENT EXERCISE TOLERANCE NO SIGIFICANT ST/TCHANGES NO ANGINA,ARRYHTMIAS NEGATIVE FOR RMI

DR ASHWIN KUMAR PANDA
DNB(NEW DELHI),DM(NIMS,HYD)

P RAMBABU
42 Years Male

13/04/2024 08:29:47
MEDCOVER HOSPITALS MVP VZAG
WELLNESS

Rate 70 . SINUS RHYTHM.....normal P axis, V-rate 50- 99

PR 144
QRSD 98
QT 384
QTc 415

--AXIS--
P 39
QRS 30
T 1

- NORMAL ECG -

12 Lead; Standard Placement

Unconfirmed Diagnosis

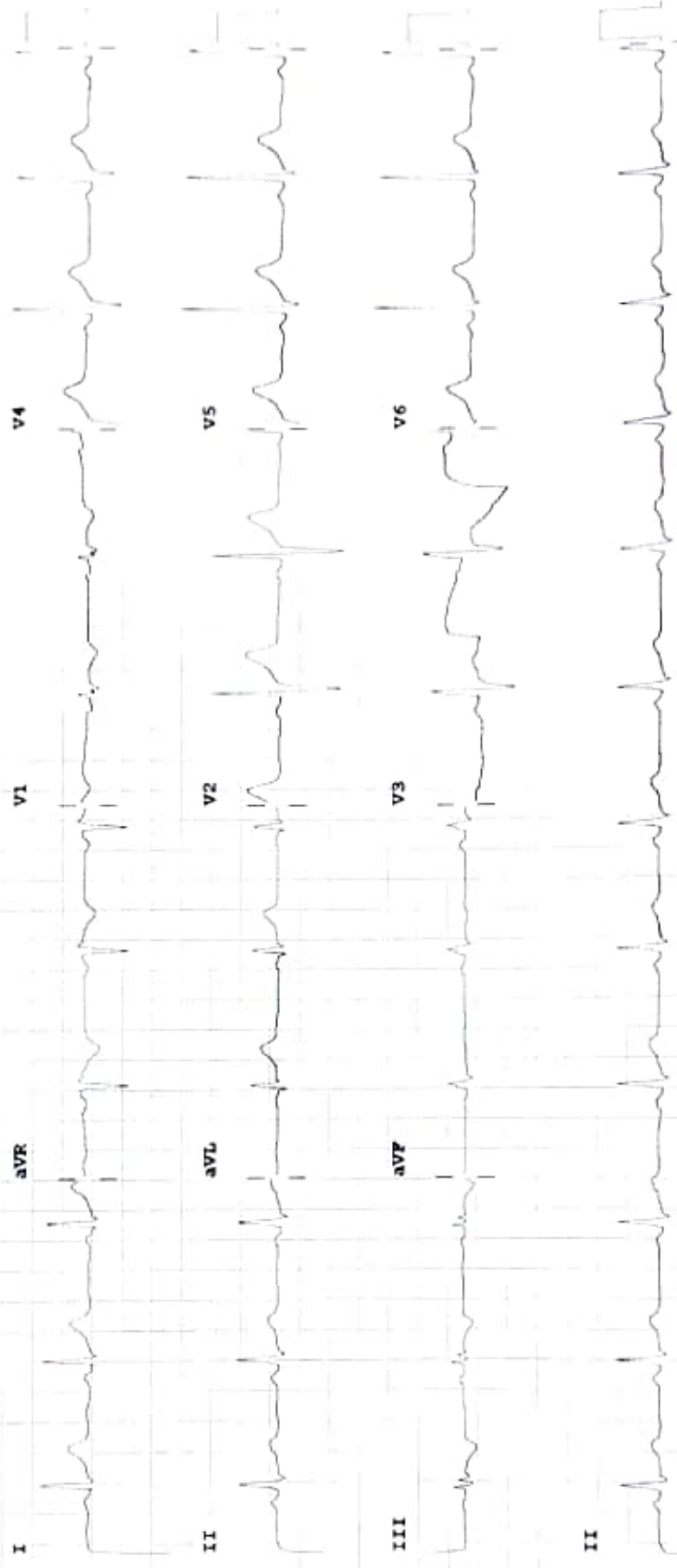

Device: Speed: 25 mm/sec Limb: 10 mm/mV Chest: 10.0 mm/mV

F 50~ 0.50~ 40 Hz W PH090A CL