

37 Years

KUMAR, SUBODH
Male

27-Apr-24 8:21:53 AM

Rate 66

PR 152

QRSD 92

QT 388

QTc 407

--AXIS--

P 5

QRS 43

T 47

12 Lead; Standard Placement



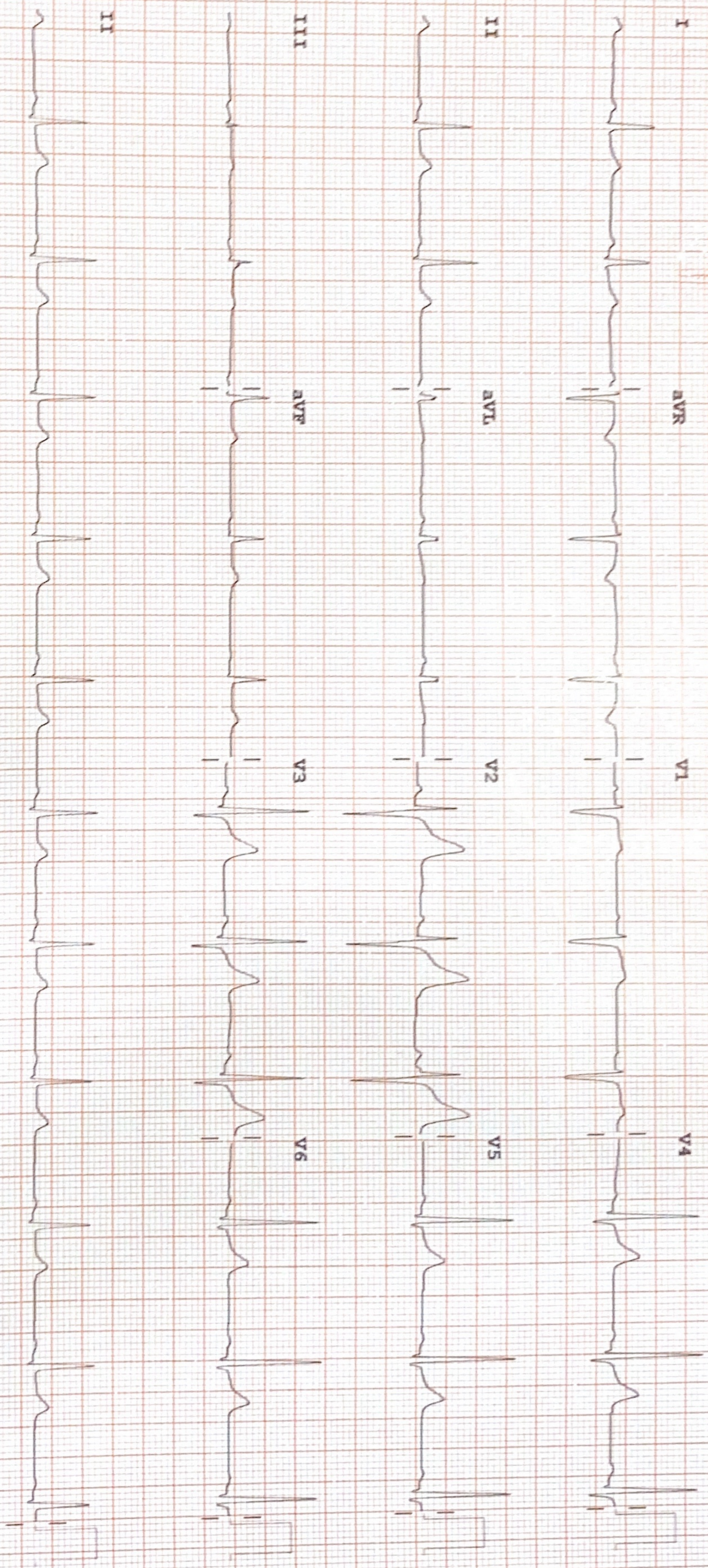

Device:

speed: 25 mm/sec

Limb: 10 mm/mV

Chest: 10.0 mm/mV

F 50~ 0.50-150 Hz W

PH09

P?

605

PHILIPS

REORDER M22428



2D-ECHOCARDIOGRAPHY AND COLOR DOPPLER REPORT

NAME: SUBODH KUMAR

AGE/SEX: 37 YRS/MALE

DATE: 27/04/2024

REF BY: DIRECT

OBSERVATION:

- NORMAL LV SIZE AND NORMAL LV SYSTOLIC FUNCTION. LVEF = 60% (VISUAL).
- NO RWMA AT REST.
- CONCENTRIC LEFT VENTRICULAR HYPERTROPHY.
- GRADE I LV DIASTOLIC DYSFUNCTION.
- TRIVIAL MR. NO MS.
- NO AR. NO AS.
- TRIVIAL TR. NO PAH.
- NORMAL SIZED LA, RA & RV WITH NORMAL RV SYSTOLIC FUNCTION.
- NORMAL SIZED MPA, RPA & LPA.
- INTACT IAS & IVS.
- NO E/O INTRACARDIAC CLOT/VEGETATION/PE.
- NORMAL IVC.
- NORMAL PERICARDIUM.

LA: 32MM

AO: 28MM

IVS:14/16MM

LVPW: 13/15MM

LVID: 45/27MM

CONCLUSION:

- CONCENTRIC LEFT VENTRICULAR HYPERTROPHY
- NORMAL LV/RV SIZE AND SYSTOLIC FUNCTION.
- NO RWMA AT REST.
- LVEF = 60% (VISUAL).

DR.NIRAV BHALANI
[CARDIOLOGIST]

DR.ARVID SHARMA
[CARDIOLOGIST]



PATIENT NAME: SUBODH KUMAR

AGE/SEX: 37 YEARS /M

DATE: Saturday, 27 April 2024

CHEST X-RAY (PA)

Both lung fields appear normal.

Both hila appear normal

Bilateral costo-phrenic angles appear grossly clear


Mediastinum and cardiac shadow appear normal

Bony thorax appears unremarkable

No evidence of free gas under domes of diaphragm

IMPRESSION:

- NO SIGNIFICANT ABNORMALITY NOTED IN LUNG FIELDS
- NORMAL CARDIAC SHADOW


DR SHARAD RUNGTA (MD & DNB)
CONSULTANT RADIOLOGIST

Not all pathologies can be detected on ultrasound in each scan. Further radiographic evaluation is suggested if required.



PATIENT NAME: SUBODH KUMAR	
AGE/SEX: 37 YRS/M	DATE: Saturday, 27 April 2024

ULTRASOUND OF ABDOMEN & PELVIS

LIVER appears normal in size and shows mildly raised parenchymal echogenicity. No evidence of focal lesion. No evidence of dilated IHBR or portal vein. CBD appears normal.

GALL BLADDER is distended. No e/o wall thickening, pericholecystic edema or calculus within.

VISUALIZED PART OF PANCREAS appears normal. MPD is WNL.

SPLEEN appears normal in size and shows normal parenchymal echogenicity. No evidence of focal lesion.

BOTH KIDNEYS appear normal in size and position.

Show normal cortical echogenicity. Corticomedullary differentiation is maintained.

Right kidney shows 5.3 mm sized calculus at lower pole calyx. No hydronephrosis on either side.

URINARY BLADDER is full. Mucosal surface appears smooth with no e/o obvious wall thickening or calculus within.

PROSTATE appears normal in size. No evidence of focal lesion noted.

BOWEL LOOPS appear normal and show normal peristalsis

No evidence of LYMPHADENOPATHY noted.

No evidence of ASCITES or PLEURAL EFFUSION noted.

IMPRESSION:

- Non-obstructive right intrarenal calculus.
- Grade I Fatty Liver.

DR SHARAD RUNGTA (MD & DNB)
CONSULTANT RADIOLOGIST

Not all pathologies can be detected on ultrasound in each scan. Further radiographic evaluation is suggested if required.



Patient Name : Subodh . Kumar

Sample No. : 20240400855



Patient ID : 20240400678

Visit No. : OPD20240402217

Age / Sex : 37y/Male

Call Date : 27/04/2024 09:08

Consultant : DR KANCHI DESAI

S. Coll. Date : 27/04/2024 12:52

Ward : -

Report Date : 27/04/2024 14:30

CBC, ESR

Investigation	Result	Normal Value
Hemoglobin :	12.9 gm/dl [L]	13.5 to 18.0 gm/dl
P.C.V. :	43.5 %	42.0 to 52.0 %
M.C.V. :	91.6 fL	78 to 100 fL
M.C.H. :	27.2 pg	27 to 31 pg
M.C.H.C. :	29.7 g/dl [L]	32 to 36 g/dl
RDW :	12.5 %	11.5 to 14.0 %
RBC Count :	4.75 X 10 ⁶ / cumm	4.7 to 6.0 X 10 ⁶ / cumm
Polymorphs :	52 %	38 to 70 %
Lymphocytes :	30 %	15 to 48 %
Eosinophils :	12 % [H]	0 to 6 %
Monocytes :	6 %	3 to 11 %
Basophils :	0 %	0.0 to 1.0 %
Total :	100	< 100 > 100
WBC Count :	10900 /cmm	4000 to 10000 /cmm
Platelets Count :	237000 / cmm	1,50,000 to 4,50,000 /cmm
ESR - After One Hour :	11 mm/hr	1 to 13 mm/hr

Dr.Mehul Desai
M.B.D.C.P
Reg.No.G-9521



Patient Name :	Subodh . Kumar	Sample No. :	20240400855
Patient ID :	20240400678	Visit No. :	OPD20240402217
Age / Sex :	37y/Male	Call. Date :	27/04/2024 09:08
Consultant :	DR KANCHI DESAI	S. Coll. Date :	27/04/2024 12:52
Ward :	-	Report Date :	27/04/2024 14:30

Blood Group

Investigation	Result	Normal Value
BLOOD GROUP :		
ABO	A	
Rh	Positive	

FBS & PPBS

Investigation	Result	Normal Value
Blood Sugar (FBS) :	89 mg/dl	74 - 100 mg/dl
Urine Sugar (FUS) :	Nil	
Blood Sugar (PP2BS) :	133 mg/dl [H]	70 to 120 mg/dl
Urine Sugar (PP2US) :	Nil	

HBA1C

Investigation	Result	Normal Value
Glycosylated Hb :	6.3 % [H]	Near Normal Glycemia : 6 to 7 Excellent Control : 7 to 8 Good Control : 8 to 9 Fair Control : 9 to 10 Poor Control : > 10
Average Plasma Glucose of Last 3 Months :	134.11	

Dr.Mehul Desai
M.B.D.C.P
Reg.No.G-9521



Patient Name :	Subodh . Kumar	Sample No. :	20240400855
Patient ID :	20240400678	Visit No. :	OPD20240402217
Age / Sex :	37y/Male	Call. Date :	27/04/2024 09:08
Consultant :	DR KANCHI DESAI	S. Coll. Date :	27/04/2024 12:52
Ward :	-	Report Date :	27/04/2024 14:30

RENAL FUNCTION TEST

Investigation	Result	Normal Value
Creatinine :	1.3 mg/dl	0.6 - 1.4 mg/dl
Urea :	22 mg/ dl	13 - 45 mg/dl
Uric Acid :	5.6 mg/dl	3.5 - 7.2 mg/dl
Calcium :	9.3 mg/dl	8.5 - 10.5

Dr.Mehul Desai
M.B.D.C.P
Reg.No.G-9521



Patient Name :	Subodh . Kumar	Sample No. :	20240400855
Patient ID :	20240400678	Visit No. :	OPD20240402217
Age / Sex :	37y/Male	Call. Date :	27/04/2024 09:08
Consultant :	DR KANCHI DESAI	S. Coll. Date :	27/04/2024 12:52
Ward :	-	Report Date :	27/04/2024 14:30

Lipid Profile

Investigation	Result	Normal Value
Sample :	Fasting	
Sample Type :	Normal	
Cholesterol (Chol) :	200 mg/dl	Low risk : < 200 Moderate risk : 200 - 239 High risk : > or = 240
Triglyceride :	95 mg/dl	Normal : < 200.0 High : 200 - 499 Very High : > or = 500
HDL Cholesterol :	44 mg/dl	Low risk: >or = 60 mg/dL High risk : Up to 35 mg/dL
LDL :	137 mg/dl [N]	131.0 to 159.0(N) < 130.0(L) > 159.0(H)
VLDL :	19 mg/dl	Up to 0 to 34 mg/dl
LDL/HDL Ratio :	3.11	Low risk : 0.5 to 3.0 Moderate risk : 3.0 to 6.0 Elevted level high > 6.0
Total Chol / HDL Ratio :	4.55	Low Risk : 3.3 to 4.4 Average Risk : 4.4 to 7.1 Moderate Risk : 7.1 to 11.0 High Risk : > 11.0
Total Lipids :	639 mg/dl	400 to 700 mg/dl

Note :- Lipemic samples give high triglyceride value and falsely low LDL value.

Dr.Mehul Desai
M.B.D.C.P
Reg.No.G-9521



Patient Name : Subodh . Kumar

Sample No. : 20240400855



Patient ID : 20240400678

Visit No. : OPD20240402217

Age / Sex : 37y/Male

Call. Date : 27/04/2024 09:08

Consultant : DR KANCHI DESAI

S. Coll. Date : 27/04/2024 12:52

Ward : -

Report Date : 27/04/2024 14:30

LFT (Liver Function Test)

Investigation	Result	Normal Value
Total Bilirubin :	0.9 mg/dl	0.2 to 1.0 mg/dl
Direct Bilirubin :	0.4 mg/dl	0.0 to 0.2 mg/dl
Indirect Bilirubin :	0.5 mg/dl	0.0 to 0.8 mg/dl
AST (SGOT) :	26 U/L	5 to 34 U/L
ALT (SGPT) :	24 U/L	0 to 55 U/L
Total Protein (TP) :	6.7 g/dL	6.4 to 8.3, g/dl
Albumin (ALB) :	3.9 g/dl	3.5 to 5.2 g/dl
Globulin :	2.8 g/dl	2.3 to 3.5 g/dl
A/G Ratio :	1.39	
Alkaline Phosphatase (ALP) :	94 U/L	40 to 150 U/L
GAMMA GT. :	24 U/L	7 to 35 U/L

Dr.Mehul Desai
M.B.D.C.P
Reg.No.G-9521



Unipath Specialty Laboratory (Baroda) LLP - Platinum Complex, Opp. HDFC Bank, Nr. Radha Krishna char rasta, Akota, Vadodara - 390020
 Unipath Specialty Laboratory (Baroda) LLP - Platinum Complex, Opp. HDFC Bank, Nr. Radha Krishna char rasta, Akota, Vadodara - 390020
 Phone: 0265-2354433 / 2326260 | Mobile: 7228800500 / 8155028222 | Email: info.baroda@unipathlp.in
 Home Visit / OPD Reception : 9998724579



TEST REPORT

Reg. No. : 40401014054 Reg. Date : 27-Apr-2024 12:14 Collected On : 27-Apr-2024 12:15
 Name : Mr. SUBODH KUMAR Approved On : 27-Apr-2024 13:47
 Age : 37 Years Gender : Male Ref. No. : Dispatch At :
 Ref. By : Tele No. :
 Location : SAVITA SUPERSPECIALTY HOSPITAL @ WAGHODIYA ROAD

Test Name	Results	Units	Bio. Ref. Interval
THYROID FUNCTION TEST			
T3 (triiodothyronine) <i>Method CLIA</i>	1.03	ng/mL	0.6 - 1.81
T4 (Thyroxine) <i>Method CLIA</i>	5.20	µg/dL	4.5 - 12.6
TSH (ultra sensitive) <i>Method CLIA</i>	2.570	µIU/mL	0.55 - 4.78
Sample Type: Serum			

Comments:

Thyroid stimulating hormone (TSH) is synthesized and secreted by the anterior pituitary in response to a negative feedback mechanism involving concentrations of FT3 (free T3) and FT4 (free T4). Additionally, the hypothalamic tripeptide, thyrotropin-releasing hormone (TRH), directly stimulates TSH production. TSH stimulates thyroid cell production and hypertrophy, also stimulate the thyroid gland to synthesize and secrete T3 and T4. Quantification of TSH is significant to differentiate primary (thyroid) from secondary (pituitary) and tertiary (hypothalamus) hypothyroidism. In primary hypothyroidism, TSH levels are significantly elevated, while in secondary and tertiary hypothyroidism, TSH levels are low.

TSH levels During Pregnancy :

- First Trimester : 0.1 to 2.5 µIU/mL
- Second Trimester : 0.2 to 3.0 µIU/mL
- Third trimester : 0.3 to 3.0 µIU/mL

Reference : Carl A.Burtis,Edward R.Ashwood,David E.Bruns. Tietz Textbook of Clinical Chemistry and Molecular Diagnostics. 5th Edition. Philadelphia: WB Saunders,2012:2170

----- End Of Report -----

This is an electronically authenticated report."Please verify the authenticity of this report by scanning the QR code to ensure data integrity."

Test done from collected sample.

Printed On: 27-Apr-2024 13:47

Dr Mitesh Rathwa
 MD PATHOLOGY
 Reg No : 624196
 Page 1 of 1

We are open 24 x 7 & 365 days

LLP identification Number: AAN-8932

We are open 24 x 7 & 365 days

LLP Identification Number: AAN-8932



Patient Name :	Subodh . Kumar	Sample No. :	20240400855 
Patient ID :	20240400678	Visit No. :	OPD20240402217
Age / Sex :	37y/Male	Call. Date :	27/04/2024 09:08
Consultant :	DR KANCHI DESAI	S. Coll. Date :	27/04/2024 12:52
Ward :	-	Report Date :	27/04/2024 14:30

Urine R/M

Investigation	Result	Normal Value
Quantity - :	20 ml	
Colour - :	Pale Yellow	
Reaction (pH) :	5.0	4.6-8.0
Turbidity :	Clear	
Deposit :	Absent	Absent
Sp.Gravity :	1.010	1.005-1.010
Protein :	Absent	Absent
Glucose :	Absent	Absent
Bile Salts :	Absent	Absent
Bile pigments :	Absent	Absent
Ketones :	Absent	Absent
Urobilinogen :	Absent	
Blood :	Absent	Absent
Pus Cells :	20-25 /hpf	0-5/hpf
Red Blood Cells :	4-7 /hpf	Absent
Epithelial Cells :	5-7 /hpf	



Dr.Mehul Desai
M.B.D.C.P
Reg.No.G-9521



Examination by Ophthalmologist

Name: SUBODH KUMAR

Reg. No: 20240400678

Age/ Sex: 37/MALE

DOE: 27/04/2024

no straining x (BE)

Medical History:

Nil

HBsAg +ve

Examination of Eye:

Right

LEFT

External Examination:

(BE) dry eyes

Anti seg Examination:

Schiot Tonometry IOP:

} mm

Fundus:

Without Glass Distant Vision: _____

Near Vision: _____

(With Glass) Distant Vision: 6/6 6/6

Near Vision: N6 N6

Colour Vision (With Ishihara Chart): mm

Impression:

(BE) dry eyes

Advice:

(BE) Ecotear gel eye drop - BD

Signature: _____





Examination by Physician

Name: SUBODH KUMAR

Reg. No: 20240400678

Age/ Sex: 37/MALE

DOE: 27/04/2024

Physical Examination

Height: 169 cm Weight: 88 kg BMI: 30.81
Temperature: N Pulse: 74/min BP: 140/96 SpO2: 99%

Chief Complaints:

No fresh complaints 13u/92 mmHg

Past History:

No recurrent renal stone, lithotripsy done

Examination:

General Examination:

NAD

Systemic Examination:

RS - clear

CVS - S₂S₂ +tr.

Investigation:

RBS _____

ECG _____

Others USG - Nonobstructive Rt intrarenal calculus - 5.3mm
Urine - 20-25 pus cells

Advice:

Stop Smoking

Exercise

BP Monitoring x monthly

- Urine - 5

Signature



Health Check up Booking Confirmed Request(22E29067),Package Code-PKG10000474, Beneficiary Code-311676

Wellness : Mediwheel : New Delhi <wellness@mediwheel.in>

Sat 20-04-2024 12:40

To:subodh.kumar5@bankofbaroda.com <subodh.kumar5@bankofbaroda.com>

Cc:Customer Care :Mediwheel : New Delhi <customercare@mediwheel.in>



Mediwheel
...Your wellness partner

011-41195959

Dear **MR. KUMAR SUBODH,**

We are pleased to confirm your health checkup booking request with the following details.

Hospital Package Name : Mediwheel Full Body Health Checkup Male Below 40

Patient Package Name : Mediwheel Full Body Health Checkup Male Below 40

Name of Diagnostic/Hospital : Savita Superspeciality Hospital

Address of Diagnostic/Hospital- : Parivar Char Rasta, Dabhoi - Waghodia Ring Rd, Sarthi Nagar 2, Kendranagar, Vadodara - 390019

City : Vadodara

State : Gujarat

Pincode : 390019

Appointment Date : 27-04-2024

Confirmation Status : Booking Confirmed

Preferred Time : 8:30am

Booking Status : Booking Confirmed

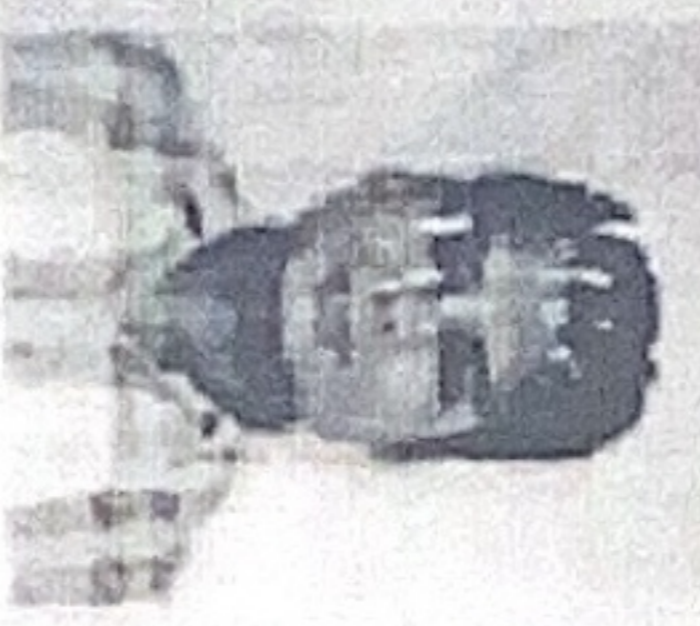
Member Information		
Booked Member Name	Age	Gender
MR. KUMAR SUBODH	37 year	Male


Note - Please note to not pay any amount at the center.

Instructions to undergo Health Check:

- Please ensure you are on complete fasting for 10-To-12-Hours prior to check.
- During fasting time do not take any kind of medication, alcohol, cigarettes, tobacco or any other liquids (except Water) in the morning.
- Bring urine sample in a container if possible (containers are available at the Health Check centre).
- Please bring all your medical prescriptions and previous health medical records with you.
- Kindly inform the health check reception in case if you have a history of diabetes and cardiac problems.


भारत सरकार
GOVERNMENT OF INDIA


सुबोध कुमार
Subodh Kumar
जन्म तिथि/ DOB: 18/09/1986
पुरुष / MALE


3464 5478 8298

भारत-समय कार्दवी का अधिकार