

Location:
F yr:
Order No. ar:
Indication:
Medication 1:
Medication 2:
Medication 3:

Male
Years

Normal sinus rhythm
Normal ECG

QRS : 100 ms
QT / QTcBaz : 350 / 378 ms
PR : 114 ms
P : 82 ms
RR / PP : 860 / 857 ms
P / QRS / T : 37 / 73 / 54 degrees

Technician:
Ordering Ph:
Referring Ph:
Attending Ph:



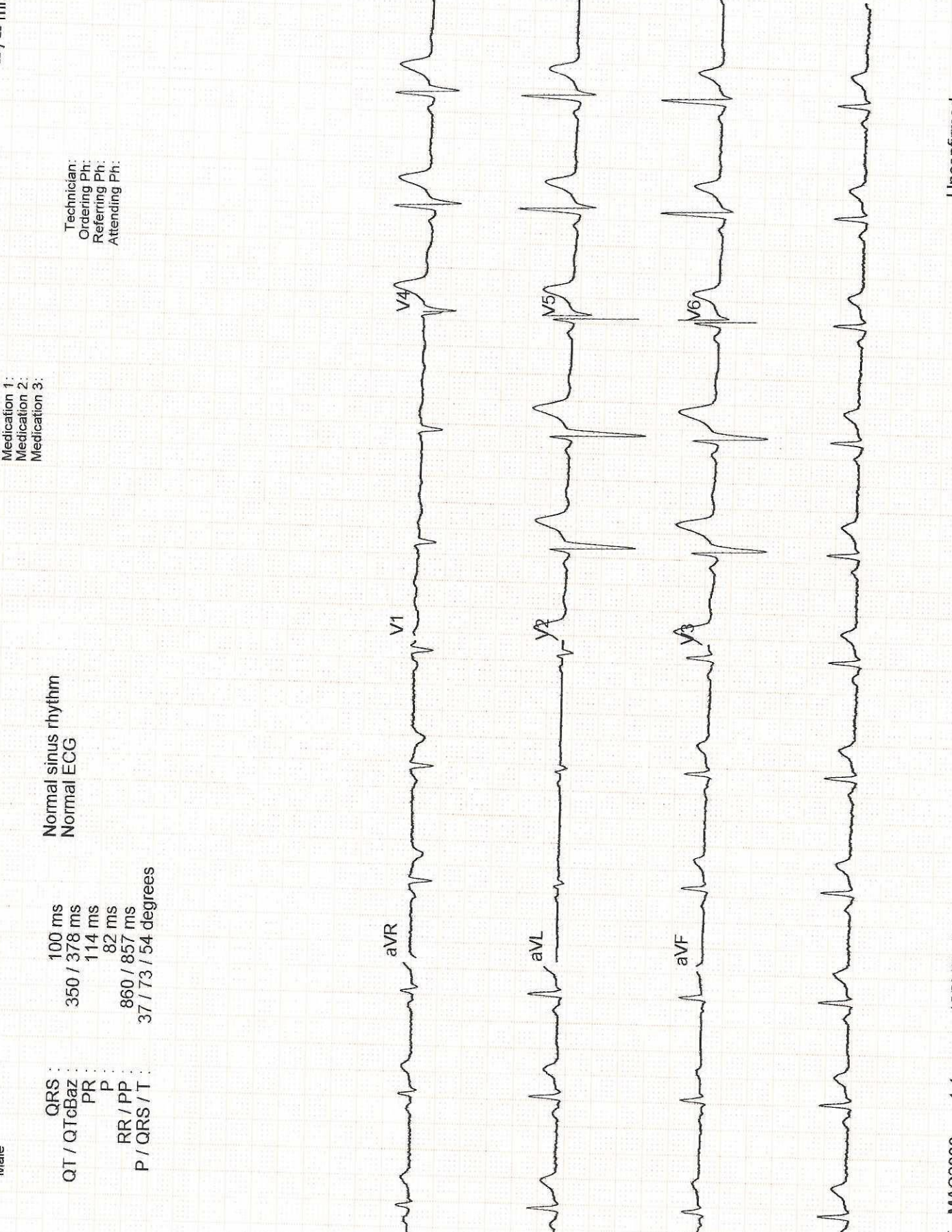

ECHOCARDIOGRAPHY REPORT

Patient's Name	Amit Singh Kushwaha	Date	14/09/2024
Age/Sex	26Y/M	UHID	HC-48512
Referred By	Health Check Up	Done By	Dr. Akhil Tiwari

-Left Ventricle : Normal Left Ventricular Size, Wall Thickness & Function.

-Left Ventricular Ejection Fraction is within Normal Limits (LVEF : 60%)

-Left Atrium : Normal Left Atrial Size & Functions.

-Right Ventricle : Normal Right Ventricular Size & Functions.

-Right Atrium : Normal Right Atrial Size & Function.

-Valvular Structures : Normal Mitral, Tricuspid, Pulmonic & Aortic Valve Structures.

-Trivial MR, Trivial TR

-Aortic Root is Normal.

-No Evidence of Pericardial Effusion.

-No LA / LV Clot


DR. AKHIL KUMAR TIWARI

MD, FRCP (UK)

**Senior Consultant, Internal Medicine
Clinical Cardiology**

ULTRA SONOGRAPHY ABDOMEN



NAME	Mr. Amit Singh Kushwaha	UHID NUMBER:-	ASHB.0000048512	
REF. BY	AHC	DATE	14.09.2024	AGE/SEX:- 26 y/M

Liver:- is normal in size and echotexture. Portal and hepatic venous system appears normal. Intra and extra hepatic biliary radicals are not dilated.

Gall Bladder:- is normal in size and shape. Its lumen is echofree.

Pancreas is normal in size outline and echopattern.

Spleen is normal in size and echopattern.

Both kidneys are normal in size, shape and echogenicity. Central pelvicalyceal sinus and corticomedullary ratio are normal.

Right kidney measures:- 9.6x4.0cm

Left kidney measures:- 9.5x4.5cm

Urinary bladder is empty.

Prostate is normal in size and shape and echotexture. Estimated volume is- 15cc.

No evidence of ascites is seen.

IMPRESSION:- Sonography Study Reveals:-

- No other significant abnormality detected.

ADV:- Clinical Correlation.

DR. HARI SANTOSH
CONSULTANT RADIOLOGIST



Patient Name:	AMIT SINGH KUSHWAHA	Patient ID:	ASHB.0000048512
Age:	26 Years	Sex:	M
Accession Number:	17101.124015347	Modality:	DX
Referring Physician:	Akhil Kumar Tiwari	Study:	CHEST
Study Date:	14-Sep-2024		

X-RAY CHEST (PA VIEW)

Both lung fields are clear. No active pleural or parenchymal lesion is seen.

The hila, mediastinum, bony thoracic cage and the diaphragmatic domes are normal.

The costophrenic and cardiophrenic angles are clear.

The cardiac silhouette is unremarkable.

IMP:- RADIOGRAPHIC IMAGE REVEALS:-

No significant abnormality detected.

Thanks for Ref

Nohi-tas

DR. HARI SANTOSH
CONSULTANT RADIOLOGIST

Date: 14-Sep-2024 15:49:35



Name : Mr. AMIT SINGH KUSHWAHA Age : 26Yr 10Mth 10Days Gender : Male
 UHID : ASHB.0000048512 / BPLAH9982 W/BNo/RefNo : AHC
 SIN \ LRN : 168654 \ 168653 \ 168655 \ 66265
 Specimen : Blood
 Ref Doctor : Dr. Akhil Kumar Tiwari



Collected on : 14-SEP-2024 11:39:26 AM Received on : 14-SEP-2024 12:39:54 PM Reported on : 14-SEP-2024 04:52:40 PM

MEDIWHEEL FULL BODY HEALTH PLUS BELOW 40 ADVANCED-MALE

<u>TEST NAME</u>	<u>RESULT</u>	<u>BIOLOGICAL REFERENCE INTERVALS</u>	<u>UNITS</u>
GLUCOSE - SERUM / PLASMA (FASTING)			
GLUCOSE - PLASMA (FASTING)	81	70-100	mg/dL
GLUCOSE - SERUM / PLASMA (POST PRANDIAL)			
GLUCOSE - PLASMA - (POST PRANDIAL)	123	70-140	mg/dL
CHOLESTEROL - SERUM / PLASMA	149	Desirable: <200 Borderline High: 200-239 High >240	mg/dL
HDL CHOLESTEROL - SERUM / PLASMA	31 *	>40	mg/dL
LDL CHOLESTEROL - SERUM / PLASMA	126 *	Optimal: <100 Above optimal: 100-129 Borderline high: 130-159 High: 160-189 Very high: >190	mg/dL
TRIGLYCERIDES - SERUM / PLASMA	126	Normal<150 Borderline high 150-199 High 200-499 Very high: ≥ 500	mg/dL
VLDL CHOLESTEROL - SERUM	25	15-30	
TOTAL CHOLESTEROL AND HDL RATIO			
INTERPRETATIVE[2]TOTAL CHOLESTEROL/HDL CHOLESTEROL RATIO (Calculated)	4.9	3.5-5.0	

Name : Mr. AMIT SINGH KUSHWAHA Age : 26Yr 10Mth 10Days Gender : Male
 UHID : ASHB.0000048512 / BPLAH9982 W/BNo/RefNo : AHC
 SIN \ LRN : 168654 \ 168653 \ 168655 \ 66265
 Specimen : Blood
 Ref Doctor : Dr. Akhil Kumar Tiwari



Collected on : 14-SEP-2024 11:39:26 AM Received on : 14-SEP-2024 12:39:54 PM Reported on : 14-SEP-2024 04:52:40 PM

PROTEIN TOTAL - SERUM / PLASMA			
PROTEIN TOTAL - SERUM	7.2	6.6-8.3	g/dL
ALBUMIN - SERUM	4.3	3.5-5.2	g/dL
GLOBULIN - SERUM			
GLOBULIN	2.9	2.6 - 4.6	g/dL
ALBUMIN/GLOBULIN RATIO			
ALBUMIN AND GLOBULIN RATIO	1.5	0.9-2.0	
AST (SGOT) - SERUM	21	< 50	U/L
ALT(SGPT) - SERUM / PLASMA			
ALT(SGPT) - SERUM	28	<50	U/L
BILIRUBIN, TOTAL - SERUM			
BILIRUBIN TOTAL	0.6	0.3-1.2	mg/dL
BILIRUBIN CONJUGATED (DIRECT) - SERUM			
BILIRUBIN CONJUGATED (DIRECT)	0.1	<0.2	mg/dL
BILIRUBIN UNCONJUGATED (INDIRECT) - SERUM			
BILIRUBIN UNCONJUGATED (INDIRECT)	0.5	0.1-1.2	mg/dL
ALKALINE PHOSPHATASE - SERUM/PLASMA			
ALKALINE PHOSPHATASE - SERUM	96	30-120	U/L
GGTP: GAMMA GLUTAMYL TRANSPEPTIDASE - SERUM			
GAMMA GLUTAMYL TRANSPEPTIDASE - SERUM	18	0 - 55	U/L
CREATININE - SERUM / PLASMA	0.71 *	0.72 - 1.18	mg/dL
URIC ACID - SERUM / PLASMA	4.9	3.5-7.2	mg/dL
BUN (BLOOD UREA NITROGEN)	11.7	Male: <50yrs 8.87-20.5 mg/dl Male:>50yrs 8.41-25.7 mg/dl	mg/dL
TOTAL T3: TRI IODOTHYRONINE - SERUM	1.1	0.60-1.81	ng/ml

Name : Mr. AMIT SINGH KUSHWAHA Age : 26Yr 10Mth 10Days Gender : Male
UHID : ASHB.0000048512 / BPLAH9982 W/BNo/RefNo : AHC
SIN \ LRN : 168654 \ 168653 \ 168655 \ 66265
Specimen : Blood
Ref Doctor : Dr. Akhil Kumar Tiwari



Collected on : 14-SEP-2024 11:39:26 AM Received on : 14-SEP-2024 12:39:54 PM Reported on : 14-SEP-2024 04:52:40 PM

TOTAL T4: THYROXINE - SERUM	9.08	5.01 - 12.45	µg/dL
TSH: THYROID STIMULATING HORMONE - SERUM	5.11	0.35-5.50	µIU/mL

Report Status:Final

* END OF REPORT *

CHECKED BY 154493
727938

First Report Printed On : 16-SEP-2024 11:04:39 AM
Printed On : 19-SEP-2024 10:25:37 AM

Dr. Shubhra Prasad
Consultant Pathologist

Name : **Mr. AMIT SINGH KUSHWAHA** Age : **26Yr 10Mth 10Days** Gender : **Male**
UHID : ASHB.0000048512 / BPLAH9982 **W/BNo/RefNo** : AHC
SIN \LRN : 168656 \ 168657 \ 66265
Specimen : Urine
Ref Doctor : Dr. Akhil Kumar Tiwari



Collected on : 14-SEP-2024 11:39:26 AM **Received on** : 14-SEP-2024 12:07:38 PM **Reported on** : 14-SEP-2024 02:56:40 PM

MEDIWHEEL FULL BODY HEALTH PLUS BELOW 40 ADVANCED-MALE

<u>TEST NAME</u>	<u>RESULT</u>	<u>BIOLOGICAL REFERENCE INTERVALS</u>	<u>UNITS</u>
CBC			
HAEMOGLOBIN	16.0	13.0-17.0	g/dL
Packed cell volume (Calculated)	47.8	38.3-48.6	%
RBC COUNT(Impedance)	5.36	4.50-5.90	Million/ul
MCV-	89.1	80-100	fl
MCH-	29.9	27-32	pg
MCHC-	33.6	32-36	g/dL
RDW (Derived from RBC histogram)	14.5	11.8 - 14.5	%
TLC COUNT	5.37	4.0-11.0	10 ³ /mm ³
DIFFERENTIAL COUNT			
Neutrophils	49	40-80	%
Lymphocytes	44 *	20-40	%
Monocytes	5	2-10	%
Eosinophils	2	1-6	%
Basophils	0	0-2	%
Platelet Count(Impedance)	229.6	150-450	10 ³ /mm ³
Mean Platelet Volume	7.1	6.5-12.0	fl
ERYTHROCYTE SEDIMENTATION RATE (ESR)	2	0-15	mm/1st hr
URINE ROUTINE (CUE)			
MACROSCOPIC EXAMINATION			
Specific Gravity(Automated – Reflectance Spectrometer)	1.020	1.005 - 1.025	
Colour:(Naked Eye Examination)	Pale-Yellow		

Name : **Mr. AMIT SINGH KUSHWAHA** Age : **26Yr 10Mth 10Days** Gender : **Male**
 UHID : ASHB.0000048512 / BPLAH9982 W/BNo/RefNo : AHC
 SIN \LRN : 168656 \ 168657 \ 66265
 Specimen : Urine
 Ref Doctor : Dr. Akhil Kumar Tiwari



Collected on : 14-SEP-2024 11:39:26 AM Received on : 14-SEP-2024 12:07:38 PM Reported on : 14-SEP-2024 02:56:40 PM

Transparency:(Naked Eye Examination)	Clear		
pH(Automated – Reflectance Spectrometer)	Acidic		
Protein :(Automated – Reflectance Spectrometer/Sulpho salicylic acid method)	Nil		
Sugar:(Automated - Reflectance Spectrometer/ Benedict's Test)	Nil		
Ketone(Automated – Reflectance Spectrometer/Rothera's test)	Nil		
Bilirubin: (Automated – Reflectance Spectrometer/Fouchet's method)	Nil		
Cells:			
RBC(Automated - Reflectance spectrometer/Microscopy/Flow cytometric)	Nil		
Pus Cells(Automated – Reflectance spectrometer/Microscopy/Flow cytometric)	1-2	0.0 - 5.0/HPF	/hpf
Epithelial Cells(Microscopic /Flow cytometric)	1-2	<20	/hpf
Yeast Cells	Absent		
Bacteria:	Absent		
Casts:(Microscopic /Flow cytometric)	Absent	ABSENT	
Crystals:(Microscopic /Flow cytometric)	Absent		

Name : Mr. AMIT SINGH KUSHWAHA Age : 26Yr 10Mth 10Days Gender : Male
UHID : ASHB.0000048512 / BPLAH9982 W/BNo/RefNo : AHC
SIN \LRN : 168656 \ 168657 \ 66265
Specimen : Urine
Ref Doctor : Dr. Akhil Kumar Tiwari



Collected on : 14-SEP-2024 11:39:26 AM Received on : 14-SEP-2024 12:07:38 PM Reported on : 14-SEP-2024 02:56:40 PM

Report Status:Final

* END OF REPORT *

CHECKED BY : 154234
727938

First Report Printed On : 19-SEP-2024 10:26:00 AM
Printed On : 19-SEP-2024 10:26:01 AM

A handwritten signature in black ink, appearing to read 'Dr. Shubhra Prasad', written over a light blue rectangular background.

Dr. Shubhra Prasad
Consultant Pathologist

Name : **Mr. AMIT SINGH KUSHWAHA** Age : **26Yr 10Mth 10Days** Gender : **Male**
UHID : ASHB.0000048512 / BPLAH9982 W/BNo/RefNo : AHC
SIN \LRN : 168652 \ 66265
Specimen : Blood
Ref Doctor : Dr. Akhil Kumar Tiwari



Collected on : 14-SEP-2024 11:39:26 AM Received on : 14-SEP-2024 12:30:59 PM Reported on : 14-SEP-2024 12:45:17 PM

MEDIWHEEL FULL BODY HEALTH PLUS BELOW 40 ADVANCED-MALE

TEST NAME **RESULT**

BLOOD GROUPING AND TYPING (ABO and Rh)

ABO Group: **A**
Rh (D) Type: **Positive**

Report Status:Final

* END OF REPORT *

CHECKED BY : 154612
725449

First Report Printed On : 16-SEP-2024 11:05:48 AM

Printed On : 19-SEP-2024 10:26:16 AM



Dr. Samir Singh
Consultant Blood Bank