

Name: Mr. KARUNAKAR RIKKAMALLE
Age/Gender: 38 Y/M
Address: PLOT NO.76, MARUTHI NAGAR, KHAIRATHABAD.
Location: HYDERABAD, TELANGANA
Doctor:
Department: GENERAL
Rate Plan: NIZAMPET_06042023
Sponsor: ARCOFEMI HEALTHCARE LIMITED

MR No: CSRN.0000016408
Visit ID: CNIZOPV195215
Visit Date: 29-03-2024 09:03
Discharge Date:
Referred By: SELF

Vitals:

Date	Pulse (Beats/min)	B.P (mmHg)	Resp (Rate/min)	Temp (F)	Height (cms)	Weight (Kgs)	Body Fat Percentage (%)	Visceral Fat Level (%)	Body Age (Years)	BMI	Waist Circum (cms)	Hip (cms)	Waist (cms)	Waist & Hip Ratio	User
29-03-2024 14:48	106 Beats/min	130/80 mmHg	20 Rate/min	98.6 F	162 cms	73.2 Kgs	%	%	Years	27.89	cms	cms	cms		AHLL08482

GLASS PRESCRIPTION

DATE: 29/03/24

UHID: CSRN 016408

PATIENT NAME: Kaminakar

AGE/ GENDER: 38/M

	UAVA	SPH	CYL	AXIS	ADD	BCVA
OD	6/9	0.50		—	—	6/6
OS	6/9	0.50		—	—	6/6

COLOR VISION: Normal

INSTRUCTIONS:


SIGNATURE

Patient Name : Mr. KARUNAKAR RIKKAMALLE
UHID : CSRN.0000016408
Conducted By: : Dr. VIKASH KUMAR SHUKLA
Referred By : SELF

Age : 38 Y/M
OP Visit No : CNIZOPV195215
Conducted Date : 30-03-2024 13:01

2D-ECHO WITH COLOUR DOPPLER

Dimensions:

Ao (ed)	2.8 CM
LA (es)	2.5 CM
LVID (ed)	4.4 CM
LVID (es)	2.4 CM
IVS (Ed)	0.9 CM
LVPW (Ed)	0.9 CM
EF	69.00%
%FD	39.00%

MITRAL VALVE :	NORMAL
AML	NORMAL
PML	NORMAL
AORTIC VALVE	NORMAL
TRICUSPID VALVE	NORMAL
RIGHT VENTRICLE	NORMAL
INTER ATRIAL SEPTUM	NORMAL
INTER VENTRICULAR SEPTUM	INTACT
AORTA	NORMAL
RIGHT ATRIUM	NORMAL
LEFT ATRIUM	NORMAL
Pulmonary Valve	NORMAL
PERICARDIUM	NORMAL
LEFT VENTRICLE:	

NO REGIONAL WALL MOTION ABNORMALITY

NORMAL LEFT VENTRICULAR SYSTOLIC FUNCTION

COLOUR AND DOPPLER STUDIES

PJV: 0.6 M/SEC AJV: 1.2 M/SEC

E/A-E: 0.7m/sec A: 0.5m/sec

VELOCITY ACROSS THE PULMONIC VALVE UPTO
1.0m/sec

VELOCITY ACROSS THE AV UPTO 1.3m/sec

TR VELOCITY UPTO 1.9m/sec 8.6mmHg

IMPRESSION:

NORMAL SIZED CARDIAC CHAMBERS

NO RWMA AT REST

GOOD LV/RV FUNCTION

NO MR/AR/TR/PR

NO PE/PAH



A

Name <u>Mr. Kagesunabari.</u>	Date
Age <u>38 y</u>	UHID No. <u>CBRN. 16408</u>
<input checked="" type="checkbox"/> Male <input type="checkbox"/> Female	Ref. Physician
Ref. Diagnosis	

Echocardiogram Report

Echogenicity Poor Adequate Good Ht. _____ Wt. _____ BSA _____

DIMENSIONS	NORMAL	DIMENSIONS	NORMAL
Ao (ed) <u>2.8</u> cm	(1.5cm / m2)	IVS (Ed) <u>0.9</u> cm	(0.6 - 1.2 cm)
LA (es) <u>2.5</u> cm	(1.5cm / m2)	LVPW (Ed) <u>0.8</u> cm	(0.6 - 1.1 cm)
RVID (ed) _____ cm	(0.9 cm / m2)	EF <u>69%</u>	(0.62 - 0.85)
LVID (ed) <u>4.4</u> cm	(2.6 - 3.4 cm / m2)	% FD <u>39%</u>	(2.8% - 42%)
LVID (es) <u>2.7</u>			

MORPHOLOGICAL DATA

Mitral Valve	AML _____	Interatrial septum _____
	PML <u>/v</u>	Interventricular septum <u>/Intact</u>
Aortic Valve	_____	Pulmonary artery _____
Tricuspid valve	_____	Aorta <u>/v</u>
Pulmonary valve	_____	Right atrium _____
Right ventricle	_____	Left atrium _____

Patient Name	: Mr. KARUNAKAR RIKKAMALLE	Age	: 38 Y/M
UHID	: CSRN.0000016408	OP Visit No	: CNIZOPV195215
Reported By:	: Dr. VIKASH KUMAR SHUKLA	Conducted Date	: 29-03-2024 20:09
Referred By	: SELF		

ECG REPORT

Observation :-

- 1.SINUS TACHYCADIA.
2. Heart rate is 103beats per minutes.
3. No pathological Q wave or S-T,T changes seen.
4. Normal P,Q,R,S,T waves and axis.
5. No evidence of chamber, hypertrophy or enlargement see

Impression:

SINUS TACHYCARDIA

NO ST - T CHANGES

----- END OF THE REPORT -----

Dr. VIKASH KUMAR SHUKLA

AGE :
 Measurement Results:
 QRS : 86 ms
 QT/QTcB : 316 / 413 ms
 PR : 116 ms
 P : 96 ms
 RR/PP : 582 / 580 ms
 P/QRS/T : 67 / 48 / 42 degrees



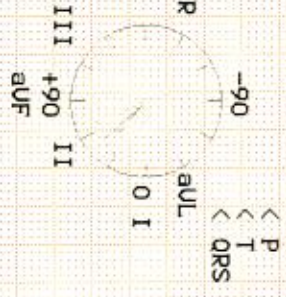

Interpretation:
 12SL - Interpretation:
 Sinus tachycardia
 Otherwise normal ECG

Sinus tachycardia
no ST changes

[Signature]

Unconfirmed report.

