

HEALTH CHECK UP

Name : Smriti Kumari

Date : 11/5/24

Age : 224

Sex : Male / Female

Marital status : Married / Single

PERSONAL HISTORY

Habits : Smoking / Tobacco & Snuff / Alcohol No

Drug allergy if any :

Medical : All

Surgical :

Height 154 cm Weight 59 Kg. BP 110/80 Pulse 87mt

Vision : Rt 6/6 Lt 6/6 With Spectacles Rt. Lt.

Colour Vision : Normal / Abnormal Near Vision NG, RE

FAMILY HISTORY

Father Mother Siblings

CVS : Heart Sound Normal Murmurs Absent Thrills Absent

RS : Rate /mt Breath sounds Normal Adventitious Absent

ABDOMEN : Tenderness Absent Rigidity Absent Bowel sound Normal

Liver NAD Kidney NAD Hernia Absent

CNS : Cranial Nerves NAD Sensory System NAD Motor System NAD

ENT NAD

Remarks

Dr. Bharti Jeswani
MBBS

Dr. Seema Kale
MBBS, MD

Dr. S. K. Suri
MBBS

Dr. Meenakshi
MBBS

HOME SAMPLE COLLECTION FACILITY AVAILABLE

Licensee : Bharti Medicare Pvt. Ltd. The Apollo Clinic, C-70, Major Sudesh Kumar Marg, Opp. Madhav Park, Near Main Market, Rajouri Garden, New Delhi-110 027
Phone : (011) 2591 8222 / 8333 / 8444, ☎ 9811061009, E-mail : rajourigarden@theapolloclinic.com, Website : www.apolloclinicrajourigarden.com

MSME UAM NO. : DL11E0021531

smriti kumari
Female 33Years
154cm 59kg / mmHg
Req. No. :
Room No. : 5

HR : 67 bpm
P : 96 ms
PR : 136 ms
QRS : 84 ms
QT/QTcBz : 360/380 ms
P/QRS/T : 38/69/44 °
RV5/SV1 : 0.729/0.572 mV

Diagnosis Information:
Sinus arrhythmia
Normal ECG

Report Confirmed by:



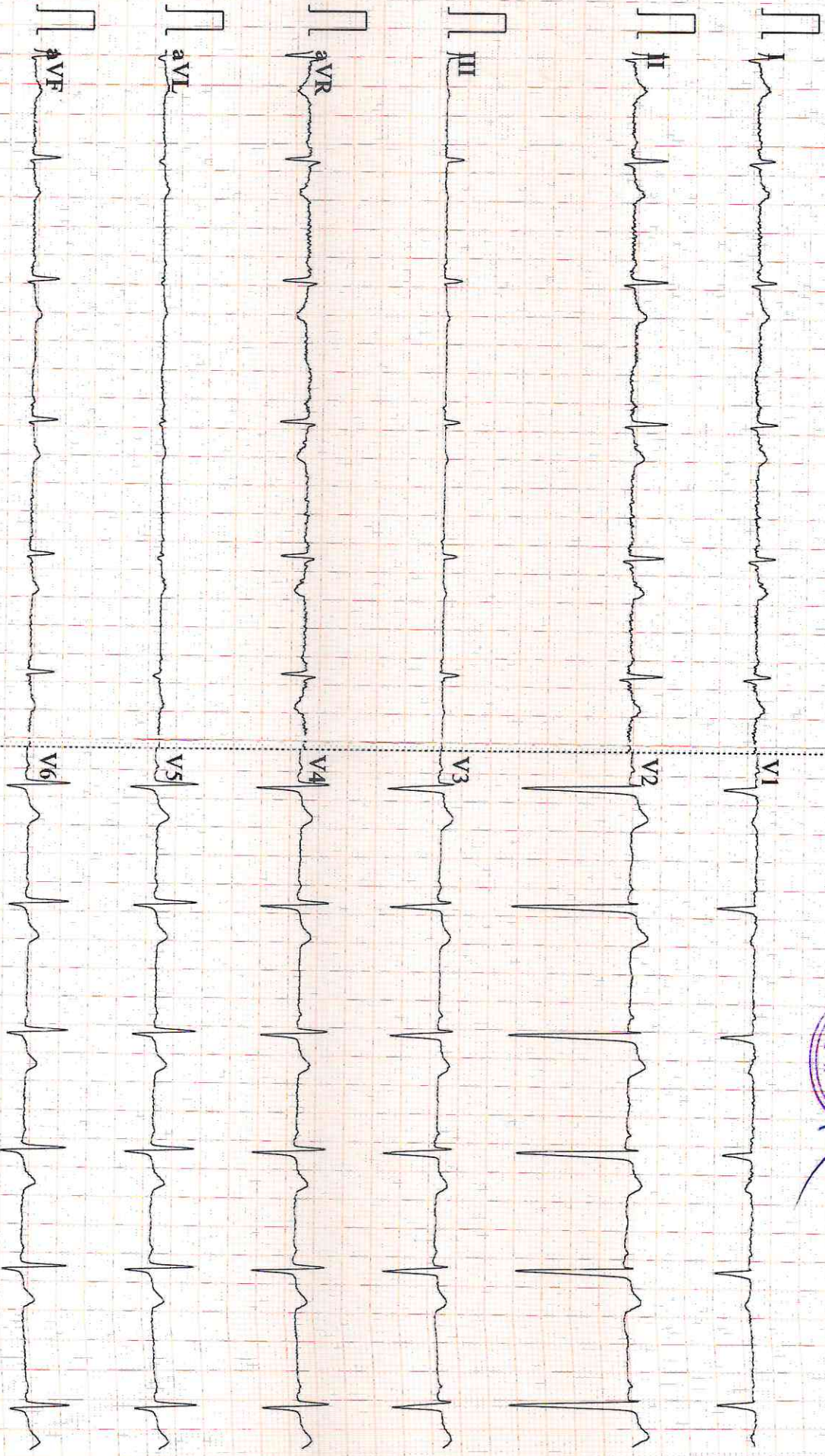

NAME: MS SMRITI KUMARI
REF :

AGE: 33 / Sex / F
DATE 11/05 /2024

ECHO ADULT (COLOUR DOPPLER)

DIMENSIONS		NORMAL	DIMENSIONS		NORMAL
Ao (ed)	28.9 mm	(1.5 cm/m ²)	IVS (Ed)	08.6 mm	(0.6-1.2cm)
LA (es)	33.0 mm	(1.5 cm/m ²)	LVPW (Ed)	08.0 mm	(.6-1.1cm)
RVID (ed)	Normal	(0.9cm/m ²)	EF	58.0 %	(0.62-0.85)
LVID (ed)	46 .0 mm	(2.6-3.4 cm/m ²)	FS	38.8	
LVID (es)	29.0 mm				

MORPHOLOGICAL DATA

Mitral Valve	Normal	Interatrial Septum	Normal
Aortic Valve	Normal	Interventricular Septum	Normal
Tricuspid Valve	Normal	Pulmonary Artery	Normal
Pulmonary Valve	Normal	Aorta	Normal
Right Ventricle	Normal	Right Atrium	Normal
Left Ventricle	Normal	Left Atrium	Normal
Pericardium	Normal		

Colour Doppler TRACE MR, TRACE TR, NO PAH, IVC NORMAL, LV DIASTOLIC FUNCTION NORMAL

Wall motion Normal

IMPRESSION : NORMAL STUDY

THE APOLLO CLINIC
Rajouri Garden
Dr. Seema Kale
MD
DMC REG. NO-14927

DR SEEMA KALE MD
SEN. (PHYSICIAN)

• CLINICAL CORRELATION IS ESSENTIAL FOR FINAL DIAGNOSIS. • IF THE TESTS RESULTS ARE UNEXPECTED PLEASE CONTACT THE LABORATORY.
• ALL THE CONGENITAL ANOMALIES IN THE FETUS MAY NOT BE DIAGNOSED IN ULTRASONOGRAPHY. • THIS REPORT IS NOT VALID FOR MEDICOLEGAL PURPOSE.

Licensee : Bharti Medicare Pvt. Ltd. The Apollo Clinic, C-70, Major Sudesh Kumar Marg, Opp. Madhav Park, Near Main Market, Rajouri Garden, New Delhi-110 027
Phone : (011) 2591 8222 / 8333 / 8444, 9811061009, E-mail : rajourigarden@theapolloclinic.com, Website : www.apolloclinicrajourigarden.com

MSME UAM NO. : DL11E0021531



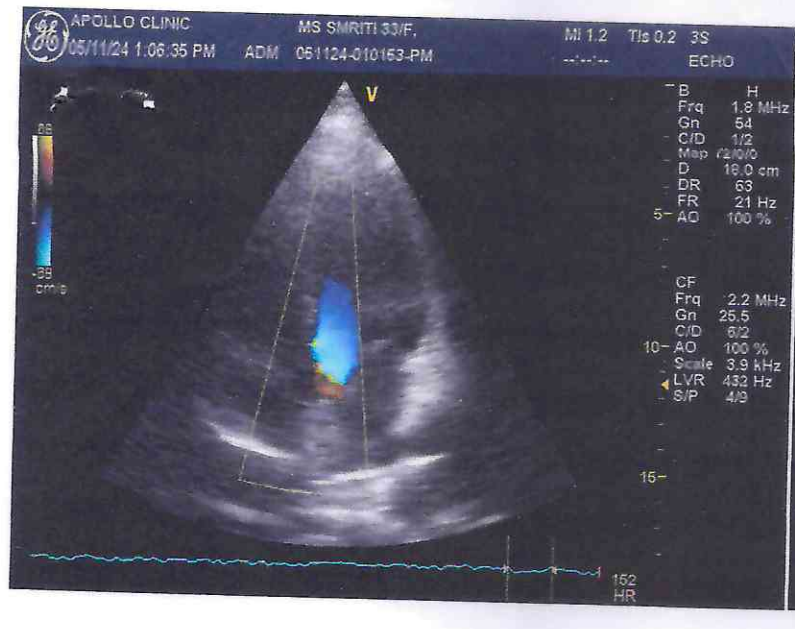

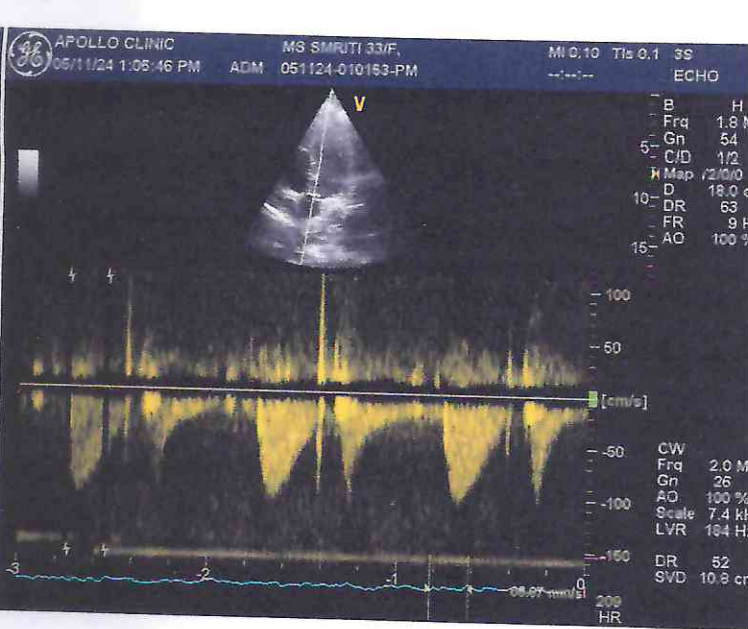

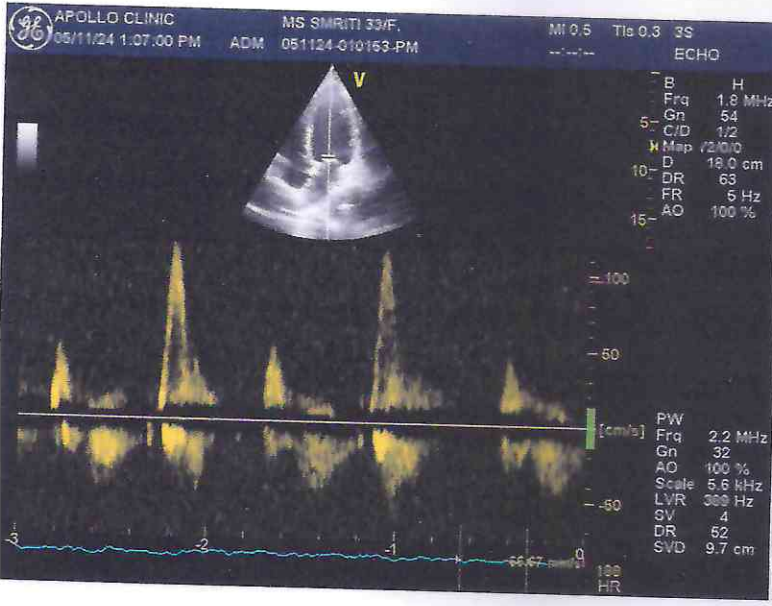

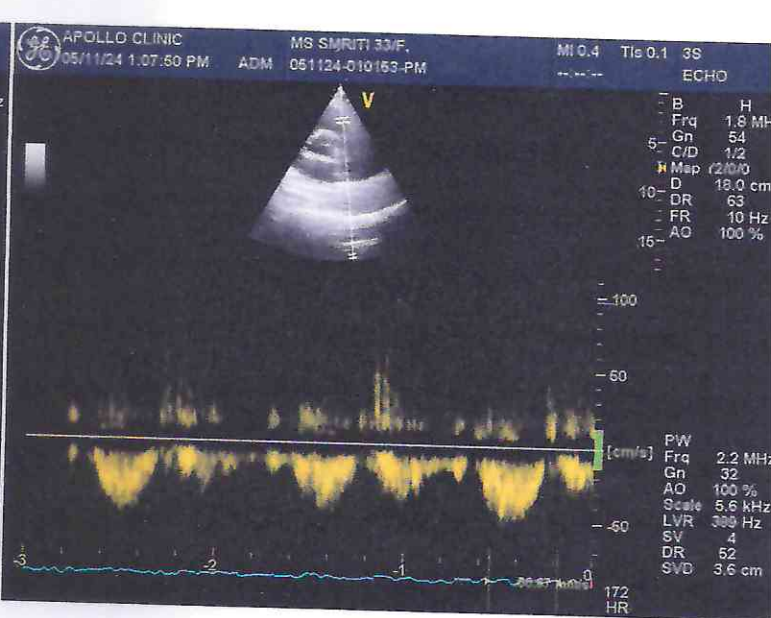

Patient Name : Mrs. Smriti Kumari
UHID/MR No. : FRAJ.0000247391
Visit Date : 11-05-2024 11:04
Sample Collected on : 11-05-2024 11:13
Sample No : WHB1430791
Ref Doctor : SELF
Emp/Auth/TPA ID : 1255
Sponsor Name : MEDIWHEELS HEALTH CARE

Age / Gender : 33Y/Female
OP Visit No : FRAJOPV122946
Reported on : 11-05-2024 15:03
Specimen : Whole Blood (Edta)
Pres Doctor: :


DEPARTMENT OF LABORATORY MEDICINE

TEST NAME	RESULT	BIOLOGICAL REFERENCE INTERVALS	UNITS
COMPLETE BLOOD COUNT			
Hb (Haemoglobin) Method: Non Cyanide	10.1*	11 - 15	gm/dl
PCV/Haematocrit Method: RBC pulse height detect	31.5*	36 - 46	%
ESR. Method: Westergren's Method	18	0 - 20	mm/1st Hr
TLC Method: DC Detection Method	5000	4000 - 10000	/cumm.
RBC COUNT. Method: DC Detection Method	3.50*	3.8 - 4.8	Million/cmm
PLATELET COUNT Method: DC Detection Method	1.76	1.5 - 4.1	lakh/cumm.
MCV Method: Derived	90.1	77 - 98	fl
MCH Method: Derived	28.8	27 - 32	pg
MCHC Method: Derived	32.0	31.5 - 34.5	gm/dl
NEUTROPHIL Method: Microscopy	65	40 - 70	%
LYMPHOCYTE Method: Microscopy	30	20 - 40	%
EOSINOPHIL Method: Microscopy	03	1.0 - 6.0	%
MONOCYTE Method: Microscopy	02	2.0 - 10.0	%
BLOOD GROUP AND RH TYPE			
ABO Group	O		
RH	Positive		

End of the report

Results are to be correlated clinically

Lab Technician / Technologist
 Dr_Prashant


 Dr. Prashant Purwar
 MBBS, DCP
 Consultant Pathologist



Patient Name : Mrs. Smriti Kumari
UHID/MR No. : FRAJ.0000247391
Visit Date : 11-05-2024 11:04
Sample Collected on : 11-05-2024 11:13
Sample No : PLF1358103
Ref Doctor : SELF
Emp/Auth/TPA ID : 1255
Sponsor Name : MEDIWHEELS HEALTH CARE

Age / Gender : 33Y/Female
OP Visit No : FRAJOPV122946
Reported on : 11-05-2024 16:56
Specimen : Plasma(Fluoride)
Pres Doctor: :


DEPARTMENT OF LABORATORY MEDICINE

TEST NAME	RESULT	BIOLOGICAL REFERENCE INTERVALS	UNITS
GLUCOSE - (FASTING)			
GLUCOSE - (FASTING) Method: (GOD-POD).	89	70 - 110	mg/dL
GLUCOSE - (POST PRANDIAL)			
GLUCOSE - (POST PRANDIAL) Method: (GOD-POD)	111	70-140	mg/dl
GLYCOSYLATED HEMOGLOBIN (HBA1C)			
GLYCOSYLATED HEMOGLOBIN (HBA1C) - WHOLE BLOOD Method: BORONATE AFFINITY	5.4	4.2 - 6.0	%
Thyroid Profile 2(Free T4, Free T3 And TSH)			
Serum FT3	3.7	3.2 - 5.9	pmol/l
Serum FT4	12.6	10.6 - 21.0	pmol/l
Serum TSH	4.4	0.38 - 5.0	uIU/ml

End of the report

Results are to be correlated clinically


 Lab Technician / Technologist
 Rakesh


 Dr. Prashant Purwar
 MBBS, DCP
 Consultant Pathologist



Patient Name : Mrs. Smriti Kumari
UHID/MR No. : FRAJ.0000247391
Visit Date : 11-05-2024 11:04
Sample Collected on : 11-05-2024 11:13
Sample No : SR01951566
Ref Doctor : SELF
Emp/Auth/TPA ID : 1255
Sponsor Name : MEDIWHEELS HEALTH CARE

Age / Gender : 33Y/Female
OP Visit No : FRAJOPV122946
Reported on : 11-05-2024 16:57
Specimen : Serum
Pres Doctor :

DEPARTMENT OF LABORATORY MEDICINE

TEST NAME	RESULT	BIOLOGICAL REFERENCE INTERVALS	UNITS
LIPID PROFILE TEST (PACKAGE)			
CHOLESTEROL Method: CHOD - PAP	152	Desirable < 200 Borderline High : 200-239 High : > 240	mg/dl
Triglyceride Method: GPO-PAP	71	50-200	mg/dl
HDL Method: DIRECT	44.8	30 - 70	mg/dl
LDL Method: DIRECT	93.0	60 - 100	mg/dl
VLDL Method: Calculated	14.2	<40	mg/dl
CHOLESTEROL / HDL RATIO Method: Calculated.	3.3	0 - 4.5	

End of the report

Results are to be correlated clinically


Lab Technician / Technologist
Rakesh


Dr. Prashant Purwar
MBBS, DCP
Consultant Pathologist



Patient Name : Mrs. Smriti Kumari
UHID/MR No. : FRAJ.0000247391
Visit Date : 11-05-2024 11:04
Sample Collected on : 11-05-2024 11:13
Sample No : SR01951566
Ref Doctor : SELF
Emp/Auth/TPA ID : 1255
Sponsor Name : MEDIWHEELS HEALTH CARE

Age / Gender : 33Y/Female
OP Visit No : FRAJOPV122946
Reported on : 11-05-2024 16:58
Specimen : Serum

Pres Doctor: :


DEPARTMENT OF LABORATORY MEDICINE

TEST NAME	RESULT	BIOLOGICAL REFERENCE INTERVALS	UNITS
LIVER FUNCTION TEST (PACKAGE)			
BILIRUBIN - TOTAL. Method: Jendrassik	1.0	0.1 - 1.3	mg/dl
Bilirubin (Direct)-Serum Method: Diazo.	0.29	0 - 0.3	mg/dl
A/G Method: Calculated	1.4	1.0 - 2.0	
BILIRUBIN - INDIRECT. Method: Calculated.	0.71	<1.1	mg/dl
SGOT /AST Method: IFCC (With P5P)	34.6	0 - 35	U/L
SGPT/ALT Method: IFCC (With P5P)	45.0	0 - 45	U/L
ALKALINE PHOSPHATE Method: AMP BUFFER	98.8	30 - 117	U/L
GGT. Method: SZAZ	11.2	10 - 50	U/L
TOTAL PROTEIN Method: Biuret	7.0	5.8-8.0	g/dl
ALBUMIN Method: BCG	4.1	3.7-5.2	g/dl
GLOBULIN Method: Calculated	2.9	2.5 - 3.5	mg/dL

End of the report

Results are to be correlated clinically

Lab Technician / Technologist
 Rakesh


 Dr. Prashant Purwar
 MBBS, DCP
 Consultant Pathologist



• CLINICAL CORRELATION IS ESSENTIAL FOR FINAL DIAGNOSIS. • IF THE TESTS RESULTS ARE UNEXPECTED PLEASE CONTACT THE LABORATORY.
 • ALL THE CONGENITAL ANOMALIES IN THE FETUS MAY NOT BE DIAGNOSED IN ULTRASONOGRAPHY. • THIS REPORT IS NOT VALID FOR MEDICOLEGAL PURPOSE.

Patient Name : Mrs. Smriti Kumari
UHID/MR No. : FRAJ.0000247391
Visit Date : 11-05-2024 11:04
Sample Collected on : 11-05-2024 11:13
Sample No : SR01951566
Ref Doctor : SELF
Emp/Auth/TPA ID : 1255
Sponsor Name : MEDIWHEELS HEALTH CARE

Age / Gender : 33Y/Female
OP Visit No : FRAJOPV122946
Reported on : 11-05-2024 16:59
Specimen : Serum
Pres Doctor: :

DEPARTMENT OF LABORATORY MEDICINE

TEST NAME	RESULT	BIOLOGICAL REFERENCE INTERVALS	UNITS
KFT - RENAL PROFILE-SERUM			
UREA Method: Urease	24.5	10-50	mg/dl
Creatinine Method: Jaffe	0.80	0.5 - 1.3	mg/dl
Uric Acid Method: Uricase	2.8	2.6 - 6	mg/dl
Sodium(Na) Method: ISE	138.2	136 - 142	mmol/L
Potassium(K) Method: ISE	4.5	3.8 - 5.0	mmol/L
Chloride(Cl) Method: ISE	97.5	95 - 103	mmol/L
Calcium. Method: OCPC	9.8	9.2 - 11.0	mg/dl
Phosphorus Method: Molybdate UV	3.3	2.3 - 4.7	mg/dl

End of the report

Results are to be correlated clinically

Lab Technician / Technologist
Rakesh

Dr. Prashant Purwar
MBBS, DCP
Consultant Pathologist



Patient Name : Mrs. Smriti Kumari
UHID/MR No. : FRAJ.0000247391
Visit Date : 11-05-2024 11:04
Sample Collected on : 11-05-2024 11:13
Sample No : UR1063476
Ref Doctor : SELF
Emp/Auth/TPA ID : 1255
Sponsor Name : MEDIWHEELS HEALTH CARE

Age / Gender : 33Y/Female
OP Visit No : FRAJOPV122946
Reported on : 11-05-2024 17:45
Specimen : Urine
Pres Doctor: :

DEPARTMENT OF LABORATORY MEDICINE

URINE ROUTINE EXAMINATION

URINE EXAMINATION TEST REPORT

Test Name	Observed Value	Unit	Reference Range
Urine R/M Examination			
Quantity	30	ml.	
Colour	Pale Yellow		Pale Yellow
Transparency	Clear		Clear
Urine Specific Gravity	1.020		1.005 - 1.030
Dipstick			
pH	6.5		5.5 - 7.5
Dipstick / pH paper			
Chemical Examination			
Protein	Nil		Nil
Dipstick/Heat & acetic acid			
Sugar	Nil		Nil
Dipstick/Benedicts reagent			
Microscopic Examination			
Pus Cells	1-2	/HPF	1-2
RBC'S	Nil	/HPF	Nil
Casts	Nil	/HPF	Nil
Crystals	Nil		Nil
Epithelial Cells	2-3	/HPF	1-2
Bacteria	Nil	/HPF	Nil

End of the report

Results are to be correlated clinically

Lab Technician / Technologist
Yogita

Dr. Prashant Purwar
MBBS, DCP
Consultant Pathologist



• CLINICAL CORRELATION IS ESSENTIAL FOR FINAL DIAGNOSIS. • IF THE TESTS RESULTS ARE UNEXPECTED PLEASE CONTACT THE LABORATORY.
 • ALL THE CONGENITAL ANAMOLIES IN THE FETUS MAY NOT BE DIAGNOSED IN ULTRASONOGRAPHY. • THIS REPORT IS NOT VALID FOR MEDICOLEGAL PURPOSE.

Licensee : Bharti Medicare Pvt. Ltd. The Apollo Clinic, C-70, Major Sudesh Kumar Marg, Opp. Madhav Park, Near Main Market, Rajouri Garden, New Delhi 110 027
 Phone : (011) 2591 8222 / 8333 / 8444, 9811061009, E-mail : rajourigarden@theapolloclinic.com, Website : www.apolloclinicrajourigarden.com

MSME UAM NO. : DL11E0021531

Patient Name	: Mrs. Smriti Kumari	MR No	: FRAJ.0000247391
Age/Sex	: 33 Y/F	Visit No	: FRAJOPV122946
Pres Doctor	:	Bill Date	: 11-05-2024 11:05
Ref.by	: SELF	Report Date	: 11-05-2024 13:13

ULTRASOUND WHOLE ABDOMEN

LIVER: Liver is normal in shape, size and echotexture. No focal intra-hepatic lesion detected. Intra-hepatic biliary radicals are not dilated. Portal vein is normal in calibre.

GALL BLADDER: Gall bladder is well visualized. Its wall thickness is normal. No calculus or mass lesion is seen in gall bladder. Common bile duct is normal (not dilated).

PANCREAS: Pancreas appears normal in size and echopattern.

SPLEEN: Spleen appears normal in size and echopattern.

KIDNEYS: Both kidneys are normal in position, size and outline. Cortico-medullary differentiation of both kidneys is maintained. Central sinus echoes are compact. No calculus / hydronephrosis seen. Visualised parts of retroperitoneum do not show any lymphadenopathy.

URINARY BLADDER: Urinary bladder is well distended and shows clear contents.

UTERUS: Uterus is anteverted and normal in size. Endometrium is central and appears normal in thickness. Myometrial echogenicity appears normal.

OVARY: B/L ovaries are normal in size, shape & echopattern. Both adnexal regions are normal. No free fluid is seen in cul-de-sac.

IMPRESSION: - NORMAL STUDY.

To be correlate clinically.

Dr. Shailza Minocha
Consultant Radiologist.

Patient Name : Mrs. Smriti Kumari
Age/Sex : 33 Y/F
Pres Doctor :
Ref.by : SELF

MR No : FRAJ.0000247393
Visit No : FRAJOPV122946
Bill Date : 11-05-2024 11:05
Report Date : 12-05-2024 10:10

X-RAY CHEST PA VIEW

- Both lungs fields do not show any active parenchymal lesion.
- Both costophrenic angles are normal.
- B/L hila appear normal in size & density.
- Both domes of diaphragm are normal.
- Cardiac silhouette appears normal.
- Visualised soft tissues and bony cage appear normal.

IMPRESSION:- NORMAL STUDY.

To be correlate clinically.


Dr. Rahul Gera
Consultant Radiologist.