

Patient Name : Mrs.MANISHA SINGH	Collected : 10/Aug/2024 10:51AM
Age/Gender : 41 Y 2 M 21 D/F	Received : 10/Aug/2024 11:45AM
UHID/MR No : CIND.0000107279	Reported : 10/Aug/2024 02:27PM
Visit ID : RINDOPV15166	Status : Final Report
Ref Doctor : Dr.SELF	Sponsor Name : ARCOFEMI HEALTHCARE LIMITED
Emp/Auth/TPA ID : 22S30324	

DEPARTMENT OF HAEMATOLOGY

PERIPHERAL SMEAR , WHOLE BLOOD EDTA

RBCs ARE NORMOCYTIC NORMOCHROMIC.

TLC , DLC WITHIN NORMAL LIMIT. NO IMMATURE CELLS ARE SEEN.
PLATELETS ARE ADEQUATE.
NO HEMOPARASITES SEEN



Dr.Kritika Jain
M.B.B.S,M.D(Pathology)
Consultant Pathologist

SIN No:BED240208985

This test has been performed at Apollo Health and Lifestyle Ltd/Lab

Apollo Health and Lifestyle Limited

(CIN - U85110TG2000PLC115819)

Corporate Office: 7-1-617/A, 7th Floor, Imperial Towers, Ameerpet, Hyderabad-500016, Telangana

Ph No: 040-4904 7777 | www.apollohl.com | Email ID:enquiry@apollohl.com



Patient Name : Mrs.MANISHA SINGH	Collected : 10/Aug/2024 10:51AM
Age/Gender : 41 Y 2 M 21 D/F	Received : 10/Aug/2024 11:45AM
UHID/MR No : CIND.0000107279	Reported : 10/Aug/2024 02:27PM
Visit ID : RINDOPV15166	Status : Final Report
Ref Doctor : Dr.SELF	Sponsor Name : ARCOFEMI HEALTHCARE LIMITED
Emp/Auth/TPA ID : 22S30324	

DEPARTMENT OF HAEMATOLOGY

ARCOFEMI - MEDIWHEEL - FULL BODY ANNUAL PLUS CHECK ADVANCED - FEMALE - 2D ECHO - PAN INDIA - FY2324

Test Name	Result	Unit	Bio. Ref. Interval	Method
HEMOGRAM , WHOLE BLOOD EDTA				
HAEMOGLOBIN	11.6	g/dL	12-15	Spectrophotometer
PCV	33.80	%	36-46	Electronic pulse & Calculation
RBC COUNT	3.66	Million/cu.mm	3.8-4.8	Electrical Impedance
MCV	92	fL	83-101	Calculated
MCH	31.8	pg	27-32	Calculated
MCHC	34.4	g/dL	31.5-34.5	Calculated
R.D.W	14.1	%	11.6-14	Calculated
TOTAL LEUCOCYTE COUNT (TLC)	4,400	cells/cu.mm	4000-10000	Electrical Impedance
DIFFERENTIAL LEUCOCYTIC COUNT (DLC)				
NEUTROPHILS	60	%	40-80	Electrical Impedance
LYMPHOCYTES	34	%	20-40	Electrical Impedance
EOSINOPHILS	02	%	1-6	Electrical Impedance
MONOCYTES	04	%	2-10	Electrical Impedance
BASOPHILS	00	%	<1-2	Electrical Impedance
ABSOLUTE LEUCOCYTE COUNT				
NEUTROPHILS	2640	Cells/cu.mm	2000-7000	Calculated
LYMPHOCYTES	1496	Cells/cu.mm	1000-3000	Calculated
EOSINOPHILS	88	Cells/cu.mm	20-500	Calculated
MONOCYTES	176	Cells/cu.mm	200-1000	Calculated
Neutrophil lymphocyte ratio (NLR)	1.76		0.78- 3.53	Calculated
PLATELET COUNT	155000	cells/cu.mm	150000-410000	Electrical impedance
ERYTHROCYTE SEDIMENTATION RATE (ESR)	40	mm at the end of 1 hour	0-20	Modified Westergren
PERIPHERAL SMEAR				
RBCs ARE NORMOCYTIC NORMOCHROMIC.				
TLC , DLC WITHIN NORMAL LIMIT. NO IMMATURE CELLS ARE SEEN.				
PLATELETS ARE ADEQUATE.				
NO HEMOPARASITES SEEN				



Dr.Kritika Jain
M.B.B.S,M.D(Pathology)
Consultant Pathologist



Patient Name : Mrs.MANISHA SINGH	Collected : 10/Aug/2024 10:51AM
Age/Gender : 41 Y 2 M 21 D/F	Received : 10/Aug/2024 11:45AM
UHID/MR No : CIND.0000107279	Reported : 10/Aug/2024 02:27PM
Visit ID : RINDOPV15166	Status : Final Report
Ref Doctor : Dr.SELF	Sponsor Name : ARCOFEMI HEALTHCARE LIMITED
Emp/Auth/TPA ID : 22S30324	

DEPARTMENT OF HAEMATOLOGY

ARCOFEMI - MEDIWHEEL - FULL BODY ANNUAL PLUS CHECK ADVANCED - FEMALE - 2D ECHO - PAN INDIA - FY2324

Test Name	Result	Unit	Bio. Ref. Interval	Method
BLOOD GROUP ABO AND RH FACTOR , WHOLE BLOOD EDTA				
BLOOD GROUP TYPE	AB			Forward & Reverse Grouping with Slide/Tube Aggluti
Rh TYPE	POSITIVE			Forward & Reverse Grouping with Slide/Tube Agglutination




Dr. Kritika Jain
M.B.B.S, M.D (Pathology)
Consultant Pathologist

SIN No: BED240208985

This test has been performed at Apollo Health and Lifestyle Ltd/Lab

Apollo Health and Lifestyle Limited

(CIN - U85110TG2000PLC115819)

Corporate Office: 7-1-617/A, 7th Floor, Imperial Towers, Ameerpet, Hyderabad-500016, Telangana

Ph No: 040-4904 7777 | www.apollohl.com | Email ID: enquiry@apollohl.com



Patient Name : Mrs.MANISHA SINGH	Collected : 10/Aug/2024 02:28PM
Age/Gender : 41 Y 2 M 21 D/F	Received : 10/Aug/2024 03:26PM
UHID/MR No : CIND.0000107279	Reported : 10/Aug/2024 06:21PM
Visit ID : RINDOPV15166	Status : Final Report
Ref Doctor : Dr.SELF	Sponsor Name : ARCOFEMI HEALTHCARE LIMITED
Emp/Auth/TPA ID : 22S30324	

DEPARTMENT OF BIOCHEMISTRY

ARCOFEMI - MEDIWHEEL - FULL BODY ANNUAL PLUS CHECK ADVANCED - FEMALE - 2D ECHO - PAN INDIA - FY2324

Test Name	Result	Unit	Bio. Ref. Interval	Method
GLUCOSE, FASTING , NAF PLASMA	112	mg/dL	70-100	GOD - POD

Comment:

As per American Diabetes Guidelines, 2023

Fasting Glucose Values in mg/dL	Interpretation
70-100 mg/dL	Normal
100-125 mg/dL	Prediabetes
≥126 mg/dL	Diabetes
<70 mg/dL	Hypoglycemia

Note:

- 1.The diagnosis of Diabetes requires a fasting plasma glucose of > or = 126 mg/dL and/or a random / 2 hr post glucose value of > or = 200 mg/dL on at least 2 occasions.
2. Very high glucose levels (>450 mg/dL in adults) may result in Diabetic Ketoacidosis & is considered critical.

Test Name	Result	Unit	Bio. Ref. Interval	Method
GLUCOSE, POST PRANDIAL (PP), 2 HOURS , SODIUM FLUORIDE PLASMA (2 HR)	106	mg/dl	70-140	GOD, POD

Comment:

It is recommended that FBS and PPBS should be interpreted with respect to their Biological reference ranges and not with each other.
Conditions which may lead to lower postprandial glucose levels as compared to fasting glucose levels may be due to reactive hypoglycemia, dietary meal content, duration or timing of sampling after food digestion and absorption, medications such as insulin preparations, sulfonylureas, amylin analogues, or conditions such as overproduction of insulin.



Dr. Kritika Jain
M.B.B.S,M.D(Pathology)
Consultant Pathologist



Patient Name : Mrs.MANISHA SINGH	Collected : 10/Aug/2024 10:51AM
Age/Gender : 41 Y 2 M 21 D/F	Received : 10/Aug/2024 03:35PM
UHID/MR No : CIND.0000107279	Reported : 10/Aug/2024 04:20PM
Visit ID : RINDOPV15166	Status : Final Report
Ref Doctor : Dr.SELF	Sponsor Name : ARCOFEMI HEALTHCARE LIMITED
Emp/Auth/TPA ID : 22S30324	

DEPARTMENT OF BIOCHEMISTRY

ARCOFEMI - MEDIWHEEL - FULL BODY ANNUAL PLUS CHECK ADVANCED - FEMALE - 2D ECHO - PAN INDIA - FY2324

Test Name	Result	Unit	Bio. Ref. Interval	Method
HBA1C (GLYCATED HEMOGLOBIN) , WHOLE BLOOD EDTA				
HBA1C, GLYCATED HEMOGLOBIN	5.2	%		HPLC
ESTIMATED AVERAGE GLUCOSE (eAG)	103	mg/dL		Calculated

Comment:

Reference Range as per American Diabetes Association (ADA) 2023 Guidelines:

REFERENCE GROUP	HBA1C %
NON DIABETIC	<5.7
PREDIABETES	5.7 – 6.4
DIABETES	≥ 6.5
DIABETICS	
EXCELLENT CONTROL	6 – 7
FAIR TO GOOD CONTROL	7 – 8
UNSATISFACTORY CONTROL	8 – 10
POOR CONTROL	>10

Note: Dietary preparation or fasting is not required.

- HbA1C is recommended by American Diabetes Association for Diagnosing Diabetes and monitoring Glycemic Control by American Diabetes Association guidelines 2023.
- Trends in HbA1C values is a better indicator of Glycemic control than a single test.
- Low HbA1C in Non-Diabetic patients are associated with Anemia (Iron Deficiency/Hemolytic), Liver Disorders, Chronic Kidney Disease. Clinical Correlation is advised in interpretation of low Values.
- Falsely low HbA1c (below 4%) may be observed in patients with clinical conditions that shorten erythrocyte life span or decrease mean erythrocyte age. HbA1c may not accurately reflect glycemic control when clinical conditions that affect erythrocyte survival are present.
- In cases of Interference of Hemoglobin variants in HbA1C, alternative methods (Fructosamine) estimation is recommended for Glycemic Control
 - A: HbF >25%
 - B: Homozygous Hemoglobinopathy.
 (Hb Electrophoresis is recommended method for detection of Hemoglobinopathy)



Dr Nidhi Sachdev
M.B.B.S,MD(Pathology)
Consultant Pathologist

SIN No:EDT240085562



Patient Name : Mrs.MANISHA SINGH	Collected : 10/Aug/2024 10:51AM
Age/Gender : 41 Y 2 M 21 D/F	Received : 10/Aug/2024 12:29PM
UHID/MR No : CIND.0000107279	Reported : 10/Aug/2024 02:29PM
Visit ID : RINDOPV15166	Status : Final Report
Ref Doctor : Dr.SELF	Sponsor Name : ARCOFEMI HEALTHCARE LIMITED
Emp/Auth/TPA ID : 22S30324	

DEPARTMENT OF BIOCHEMISTRY

ARCOFEMI - MEDIWHEEL - FULL BODY ANNUAL PLUS CHECK ADVANCED - FEMALE - 2D ECHO - PAN INDIA - FY2324

Test Name	Result	Unit	Bio. Ref. Interval	Method
LIPID PROFILE , SERUM				
TOTAL CHOLESTEROL	184	mg/dL	<200	CHE/CHO/POD
TRIGLYCERIDES	160	mg/dL	<150	Enzymatic
HDL CHOLESTEROL	40	mg/dL	40-60	CHOD
NON-HDL CHOLESTEROL	144	mg/dL	<130	Calculated
LDL CHOLESTEROL	111.92	mg/dL	<100	Calculated
VLDL CHOLESTEROL	31.92	mg/dL	<30	Calculated
CHOL / HDL RATIO	4.61		0-4.97	Calculated
ATHEROGENIC INDEX (AIP)	0.24		<0.11	Calculated

Comment:

Reference Interval as per National Cholesterol Education Program (NCEP) Adult Treatment Panel III Report.

	Desirable	Borderline High	High	Very High
TOTAL CHOLESTEROL	< 200	200 - 239	≥ 240	
TRIGLYCERIDES	<150	150 - 199	200 - 499	≥ 500
LDL	Optimal < 100 Near Optimal 100-129	130 - 159	160 - 189	≥ 190
HDL	≥ 60			
NON-HDL CHOLESTEROL	Optimal <130; Above Optimal 130-159	160-189	190-219	>220

Measurements in the same patient can show physiological and analytical variations.

NCEP ATP III identifies non-HDL cholesterol as a secondary target of therapy in persons with high triglycerides.



Dr. Kritika Jain
M.B.B.S, M.D (Pathology)
Consultant Pathologist



Patient Name : Mrs.MANISHA SINGH	Collected : 10/Aug/2024 10:51AM
Age/Gender : 41 Y 2 M 21 D/F	Received : 10/Aug/2024 12:29PM
UHID/MR No : CIND.0000107279	Reported : 10/Aug/2024 02:13PM
Visit ID : RINDOPV15166	Status : Final Report
Ref Doctor : Dr.SELF	Sponsor Name : ARCOFEMI HEALTHCARE LIMITED
Emp/Auth/TPA ID : 22S30324	

DEPARTMENT OF BIOCHEMISTRY

ARCOFEMI - MEDIWHEEL - FULL BODY ANNUAL PLUS CHECK ADVANCED - FEMALE - 2D ECHO - PAN INDIA - FY2324

Test Name	Result	Unit	Bio. Ref. Interval	Method
LIVER FUNCTION TEST (LFT) , SERUM				
BILIRUBIN, TOTAL	0.40	mg/dL	0.20-1.20	Colorimetric
BILIRUBIN CONJUGATED (DIRECT)	0.17	mg/dl	0-0.2	Diazotized sulfanilic acid
BILIRUBIN (INDIRECT)	0.23	mg/dL	0.0-1.1	Dual Wavelength
ALANINE AMINOTRANSFERASE (ALT/SGPT)	67.92	U/L	9-52	UV with P-5-P
ASPARTATE AMINOTRANSFERASE (AST/SGOT)	41.6	U/L	14-36	UV with P-5-P
AST (SGOT) / ALT (SGPT) RATIO (DE RITIS)	0.6		<1.15	Calculated
ALKALINE PHOSPHATASE	94.25	U/L	38-126	p-nitrophenyl phosphate
PROTEIN, TOTAL	6.75	g/dL	6.3-8.2	Biuret
ALBUMIN	4.77	g/dL	3.5 - 5	Bromocresol Green
GLOBULIN	1.98	g/dL	2.0-3.5	Calculated
A/G RATIO	2.41		0.9-2.0	Calculated

Kindly correlate clinically.

Comment:

LFT results reflect different aspects of the health of the liver, i.e., hepatocyte integrity (AST & ALT), synthesis and secretion of bile (Bilirubin, ALP), cholestasis (ALP, GGT), protein synthesis (Albumin) Common patterns seen:

1. Hepatocellular Injury:

*AST – Elevated levels can be seen. However, it is not specific to liver and can be raised in cardiac and skeletal injuries. *ALT – Elevated levels indicate hepatocellular damage. It is considered to be most specific lab test for hepatocellular injury. Values also correlate well with increasing BMI. Disproportionate increase in AST, ALT compared with ALP. AST: ALT (ratio) – In case of hepatocellular injury AST: ALT > 1 In Alcoholic Liver Disease AST: ALT usually >2. This ratio is also seen to be increased in NAFLD, Wilson's diseases, Cirrhosis, but the increase is usually not >2.

2. Cholestatic Pattern:

*ALP – Disproportionate increase in ALP compared with AST, ALT. ALP elevation also seen in pregnancy, impacted by age and sex. *Bilirubin elevated- predominantly direct , To establish the hepatic origin correlation with elevated GGT helps.

3. Synthetic function impairment:

*Albumin- Liver disease reduces albumin levels, Correlation with PT (Prothrombin Time) helps.

Page 7 of 15



Dr. Kritika Jain
M.B.B.S, M.D (Pathology)
Consultant Pathologist



SIN No: SE04805743

This test has been performed at Apollo Health and Lifestyle Ltd/Lab

Apollo Health and Lifestyle Limited

(CIN - U85110TG2000PLC115819)

Corporate Office: 7-1-617/A, 7th Floor, Imperial Towers, Ameerpet, Hyderabad-500016, Telangana

Ph No: 040-4904 7777 | www.apollohl.com | Email ID: enquiry@apollohl.com

Patient Name : Mrs.MANISHA SINGH
Age/Gender : 41 Y 2 M 21 D/F
UHID/MR No : CIND.0000107279
Visit ID : RINDOPV15166
Ref Doctor : Dr.SELF
Emp/Auth/TPA ID : 22S30324

Collected : 10/Aug/2024 10:51AM
Received : 10/Aug/2024 12:29PM
Reported : 10/Aug/2024 02:13PM
Status : Final Report
Sponsor Name : ARCOFEMI HEALTHCARE LIMITED

DEPARTMENT OF BIOCHEMISTRY

ARCOFEMI - MEDIWHEEL - FULL BODY ANNUAL PLUS CHECK ADVANCED - FEMALE - 2D ECHO - PAN INDIA - FY2324

4. Associated tests for assessment of liver fibrosis - Fibrosis-4 and APRI Index.



Dr.Kritika Jain
M.B.B.S,M.D(Pathology)
Consultant Pathologist

SIN No:SE04805743

This test has been performed at Apollo Health and Lifestyle Ltd/Lab

Apollo Health and Lifestyle Limited

(CIN - U85110TG2000PLC115819)

Corporate Office: 7-1-617/A, 7th Floor, Imperial Towers, Ameerpet, Hyderabad-500016, Telangana

Ph No: 040-4904 7777 | www.apollohl.com | Email ID:enquiry@apollohl.com


Patient Name : Mrs.MANISHA SINGH	Collected : 10/Aug/2024 10:51AM
Age/Gender : 41 Y 2 M 21 D/F	Received : 10/Aug/2024 12:29PM
UHID/MR No : CIND.0000107279	Reported : 10/Aug/2024 02:13PM
Visit ID : RINDOPV15166	Status : Final Report
Ref Doctor : Dr.SELF	Sponsor Name : ARCOFEMI HEALTHCARE LIMITED
Emp/Auth/TPA ID : 22S30324	

DEPARTMENT OF BIOCHEMISTRY

ARCOFEMI - MEDIWHEEL - FULL BODY ANNUAL PLUS CHECK ADVANCED - FEMALE - 2D ECHO - PAN INDIA - FY2324

Test Name	Result	Unit	Bio. Ref. Interval	Method
RENAL PROFILE/KIDNEY FUNCTION TEST (RFT/KFT) , SERUM				
CREATININE	0.69	mg/dL	0.51-1.04	Enzymatic colorimetric
UREA	17.84	mg/dL	15-36	Urease
BLOOD UREA NITROGEN	8.3	mg/dL	8.0 - 23.0	Calculated
URIC ACID	6.14	mg/dL	2.6-6	Uricase
CALCIUM	9.87	mg/dL	8.4 - 10.2	Arsenazo-III
PHOSPHORUS, INORGANIC	4.04	mg/dL	2.5-4.5	PMA Phenol
SODIUM	141	mmol/L	135-145	Direct ISE
POTASSIUM	3.9	mmol/L	3.5-5.1	Direct ISE
CHLORIDE	102	mmol/L	98 - 107	Direct ISE
PROTEIN, TOTAL	6.75	g/dL	6.3-8.2	Biuret
ALBUMIN	4.77	g/dL	3.5 - 5	Bromocresol Green
GLOBULIN	1.98	g/dL	2.0-3.5	Calculated
A/G RATIO	2.41		0.9-2.0	Calculated

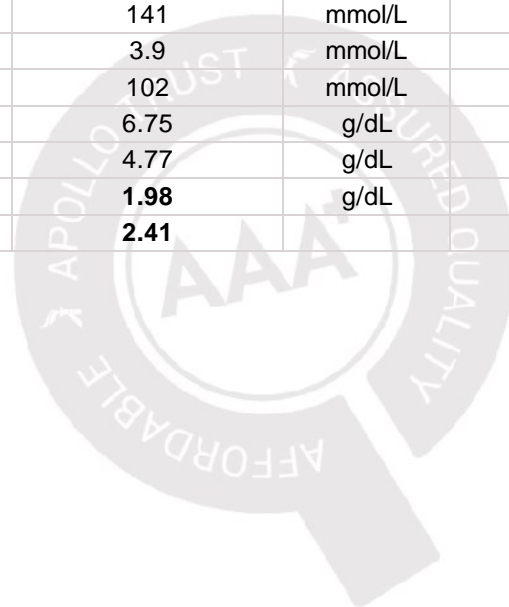

Dr. Kritika Jain
M.B.B.S, M.D (Pathology)
Consultant Pathologist



SIN No: SE04805743

This test has been performed at Apollo Health and Lifestyle Ltd/Lab

Apollo Health and Lifestyle Limited

(CIN - U85110TG2000PLC115819)

Corporate Office: 7-1-617/A, 7th Floor, Imperial Towers, Ameerpet, Hyderabad-500016, Telangana

Ph No: 040-4904 7777 | www.apollohl.com | Email ID: enquiry@apollohl.com

Patient Name : Mrs.MANISHA SINGH	Collected : 10/Aug/2024 10:51AM
Age/Gender : 41 Y 2 M 21 D/F	Received : 10/Aug/2024 12:29PM
UHID/MR No : CIND.0000107279	Reported : 10/Aug/2024 02:13PM
Visit ID : RINDOPV15166	Status : Final Report
Ref Doctor : Dr.SELF	Sponsor Name : ARCOFEMI HEALTHCARE LIMITED
Emp/Auth/TPA ID : 22S30324	

DEPARTMENT OF BIOCHEMISTRY

ARCOFEMI - MEDIWHEEL - FULL BODY ANNUAL PLUS CHECK ADVANCED - FEMALE - 2D ECHO - PAN INDIA - FY2324

Test Name	Result	Unit	Bio. Ref. Interval	Method
GAMMA GLUTAMYL TRANSPEPTIDASE (GGT) , SERUM	23.13	U/L	12-43	Glycylglycine Nitoranalide




Dr. Kritika Jain
M.B.B.S, M.D (Pathology)
Consultant Pathologist

SIN No: SE04805743

This test has been performed at Apollo Health and Lifestyle Ltd/Lab

Apollo Health and Lifestyle Limited

(CIN - U85110TG2000PLC115819)

Corporate Office: 7-1-617/A, 7th Floor, Imperial Towers, Ameerpet, Hyderabad-500016, Telangana

Ph No: 040-4904 7777 | www.apollohl.com | Email ID: enquiry@apollohl.com



Patient Name : Mrs.MANISHA SINGH	Collected : 10/Aug/2024 10:51AM
Age/Gender : 41 Y 2 M 21 D/F	Received : 10/Aug/2024 03:32PM
UHID/MR No : CIND.0000107279	Reported : 10/Aug/2024 04:57PM
Visit ID : RINDOPV15166	Status : Final Report
Ref Doctor : Dr.SELF	Sponsor Name : ARCOFEMI HEALTHCARE LIMITED
Emp/Auth/TPA ID : 22S30324	

DEPARTMENT OF IMMUNOLOGY

ARCOFEMI - MEDIWHEEL - FULL BODY ANNUAL PLUS CHECK ADVANCED - FEMALE - 2D ECHO - PAN INDIA - FY2324

Test Name	Result	Unit	Bio. Ref. Interval	Method
THYROID PROFILE TOTAL (T3, T4, TSH) , SERUM				
TRI-IODOTHYRONINE (T3, TOTAL)	1.04	ng/mL	0.87-1.78	CLIA
THYROXINE (T4, TOTAL)	10.4	µg/dL	5.48-14.28	CLIA
THYROID STIMULATING HORMONE (TSH)	2.754	µIU/mL	0.38-5.33	CLIA

Comment:

For pregnant females	Bio Ref Range for TSH in uIU/ml (As per American Thyroid Association)
First trimester	0.1 - 2.5
Second trimester	0.2 – 3.0
Third trimester	0.3 – 3.0

- TSH is a glycoprotein hormone secreted by the anterior pituitary. TSH activates production of T3 (Triiodothyronine) and its prohormone T4 (Thyroxine). Increased blood level of T3 and T4 inhibit production of TSH.
- TSH is elevated in primary hypothyroidism and will be low in primary hyperthyroidism. Elevated or low TSH in the context of normal free thyroxine is often referred to as sub-clinical hypo- or hyperthyroidism respectively.
- Both T4 & T3 provides limited clinical information as both are highly bound to proteins in circulation and reflects mostly inactive hormone. Only a very small fraction of circulating hormone is free and biologically active.
- Significant variations in TSH can occur with circadian rhythm, hormonal status, stress, sleep deprivation, medication & circulating antibodies.

TSH	T3	T4	FT4	Conditions
High	Low	Low	Low	Primary Hypothyroidism, Post Thyroidectomy, Chronic Autoimmune Thyroiditis
High	N	N	N	Subclinical Hypothyroidism, Autoimmune Thyroiditis, Insufficient Hormone Replacement Therapy.
N/Low	Low	Low	Low	Secondary and Tertiary Hypothyroidism
Low	High	High	High	Primary Hyperthyroidism, Goitre, Thyroiditis, Drug effects, Early Pregnancy
Low	N	N	N	Subclinical Hyperthyroidism
Low	Low	Low	Low	Central Hypothyroidism, Treatment with Hyperthyroidism
Low	N	High	High	Thyroiditis, Interfering Antibodies
N/Low	High	N	N	T3 Thyrotoxicosis, Non thyroidal causes



Dr Nidhi Sachdev
M.B.B.S,MD(Pathology)
Consultant Pathologist

SIN No:SPL24130759



Patient Name : Mrs.MANISHA SINGH	Collected : 10/Aug/2024 10:51AM
Age/Gender : 41 Y 2 M 21 D/F	Received : 10/Aug/2024 03:32PM
UHID/MR No : CIND.0000107279	Reported : 10/Aug/2024 04:57PM
Visit ID : RINDOPV15166	Status : Final Report
Ref Doctor : Dr.SELF	Sponsor Name : ARCOFEMI HEALTHCARE LIMITED
Emp/Auth/TPA ID : 22S30324	

DEPARTMENT OF IMMUNOLOGY

ARCOFEMI - MEDIWHEEL - FULL BODY ANNUAL PLUS CHECK ADVANCED - FEMALE - 2D ECHO - PAN INDIA - FY2324

High	High	High	High	Pituitary Adenoma; TSHoma/Thyrotropinoma
------	------	------	------	--




Dr Nidhi Sachdev
M.B.B.S,MD(Pathology)
Consultant Pathologist

SIN No:SPL24130759



Patient Name : Mrs.MANISHA SINGH	Collected : 10/Aug/2024 04:55PM
Age/Gender : 41 Y 2 M 21 D/F	Received : 10/Aug/2024 05:35PM
UHID/MR No : CIND.0000107279	Reported : 10/Aug/2024 06:25PM
Visit ID : RINDOPV15166	Status : Final Report
Ref Doctor : Dr.SELF	Sponsor Name : ARCOFEMI HEALTHCARE LIMITED
Emp/Auth/TPA ID : 22S30324	

DEPARTMENT OF CLINICAL PATHOLOGY

ARCOFEMI - MEDIWHEEL - FULL BODY ANNUAL PLUS CHECK ADVANCED - FEMALE - 2D ECHO - PAN INDIA - FY2324

Test Name	Result	Unit	Bio. Ref. Interval	Method
COMPLETE URINE EXAMINATION (CUE) , URINE				
PHYSICAL EXAMINATION				
COLOUR	PALE YELLOW		PALE YELLOW	Visual
TRANSPARENCY	CLEAR		CLEAR	Physical measurement
pH	6.0		5-7.5	DOUBLE INDICATOR
SP. GRAVITY	1.015		1.002-1.030	Dipstick
BIOCHEMICAL EXAMINATION				
URINE PROTEIN	NEGATIVE		NEGATIVE	PROTEIN ERROR OF INDICATOR
GLUCOSE	NEGATIVE		NEGATIVE	GLUCOSE OXIDASE
URINE BILIRUBIN	NEGATIVE		NEGATIVE	AZO COUPLING REACTION
URINE KETONES (RANDOM)	NEGATIVE		NEGATIVE	SODIUM NITRO PRUSSIDE
UROBILINOGEN	NEGATIVE		NORMAL	MODIFIED EHRlich REACTION
NITRITE	NEGATIVE		NEGATIVE	Griess reaction
LEUCOCYTE ESTERASE	NEGATIVE		NEGATIVE	Diazonium salt
CENTRIFUGED SEDIMENT WET MOUNT AND MICROSCOPY				
PUS CELLS	2-3	/hpf	0-5	Microscopy
EPITHELIAL CELLS	4-5	/hpf	<10	MICROSCOPY
RBC	ABSENT	/hpf	0-2	MICROSCOPY
CASTS	NIL		0-2 Hyaline Cast	MICROSCOPY
CRYSTALS	ABSENT		ABSENT	MICROSCOPY

Comment:

All urine samples are checked for adequacy and suitability before examination. All abnormal chemical examination are rechecked and verified by manual methods.

Microscopy findings are reported as an average of 10 high power fields.



Dr. Kritika Jain
M.B.B.S, M.D (Pathology)
Consultant Pathologist



Patient Name : Mrs.MANISHA SINGH	Collected : 10/Aug/2024 04:55PM
Age/Gender : 41 Y 2 M 21 D/F	Received : 10/Aug/2024 05:35PM
UHID/MR No : CIND.0000107279	Reported : 10/Aug/2024 06:23PM
Visit ID : RINDOPV15166	Status : Final Report
Ref Doctor : Dr.SELF	Sponsor Name : ARCOFEMI HEALTHCARE LIMITED
Emp/Auth/TPA ID : 22S30324	

DEPARTMENT OF CLINICAL PATHOLOGY

ARCOFEMI - MEDIWHEEL - FULL BODY ANNUAL PLUS CHECK ADVANCED - FEMALE - 2D ECHO - PAN INDIA - FY2324

Test Name	Result	Unit	Bio. Ref. Interval	Method
URINE GLUCOSE(FASTING)	NEGATIVE		NEGATIVE	Dipstick




Dr. Kritika Jain
M.B.B.S, M.D (Pathology)
Consultant Pathologist

SIN No: UF012048

This test has been performed at Apollo Health and Lifestyle Ltd/Lab

Apollo Health and Lifestyle Limited

(CIN - U85110TG2000PLC115819)

Corporate Office: 7-1-617/A, 7th Floor, Imperial Towers, Ameerpet, Hyderabad-500016, Telangana

Ph No: 040-4904 7777 | www.apollohl.com | Email ID: enquiry@apollohl.com



Patient Name : Mrs.MANISHA SINGH	Collected : 10/Aug/2024 01:50PM
Age/Gender : 41 Y 2 M 21 D/F	Received : 10/Aug/2024 07:04PM
UHID/MR No : CIND.0000107279	Reported : 12/Aug/2024 03:12PM
Visit ID : RINDOPV15166	Status : Final Report
Ref Doctor : Dr.SELF	Sponsor Name : ARCOFEMI HEALTHCARE LIMITED
Emp/Auth/TPA ID : 22S30324	

DEPARTMENT OF CYTOLOGY

LBC PAP SMEAR , CERVICAL BRUSH SAMPLE

	CYTOLOGY NO.	L-1272-24
I	SPECIMEN	
a	SPECIMEN ADEQUACY	ADEQUATE
b	SPECIMEN TYPE	LIQUID-BASED PREPARATION (LBC)
	SPECIMEN NATURE/SOURCE	CERVICAL SMEAR
c	ENDOCERVICAL-TRANSFORMATION ZONE	ABSENT
d	COMMENTS	SATISFACTORY FOR EVALUATION
II	MICROSCOPY	Smear shows sheets of superficial and intermediate squamous cells.
III	RESULT	
a	EPITHELIAL CELL	
	SQUAMOUS CELL ABNORMALITIES	NOT SEEN
	GLANDULAR CELL ABNORMALITIES	NOT SEEN
b	ORGANISM	NIL
IV	INTERPRETATION	NEGATIVE FOR INTRAEPITHELIAL LESION OR MALIGNANCY

Pap Test is a screening test for cervical cancer with inherent false negative results. Regular screening and follow-up is recommended (Bethesda-TBS-2014) revised

*** End Of Report ***



Dr Nidhi Sachdev
M.B.B.S,MD(Pathology)
Consultant Pathologist

SIN No:CS084624



Download Date: 13/10/2021



भारत सरकार
GOVERNMENT OF INDIA

मनीषा सिंह
Manisha Singh
जन्म तिथि/DOB: 20/05/1983
महिला/ FEMALE

3456 4549 0025

मेरा आधार मेरी पहचान

FO Cradle

From: noreply@apolloclinics.info
Sent: 09 August 2024 16:32
To: DKSINGH775233@GMAIL.COM
Cc: fo.indira@apollocradle.com
Subject: Your appointment is confirmed



Dear MANISHA k,

Greetings from Apollo Clinics,

Your corporate health check appointment is confirmed at **Apollo Cradle & Children's Hospital Indrapuram clinic** on **2024-08-10** at **08:00-08:30**.

Payment Mode	
Corporate Name	ARCOFEMI HEALTHCARE LIMITED
Agreement Name	[ARCOFEMI MEDIWHEEL FEMALE AHC CREDIT PAN INDIA OP AGREEMENT]
Package Name	[ARCOFEMI - MEDIWHEEL - FULL BODY ANNUAL PLUS CHECK ADVANCED - FEMALE - 2D ECHO - PAN INDIA - FY2324]

"Kindly carry with you relevant documents such as HR issued authorization letter and or appointment confirmation mail and or valid government ID proof and or company ID card and or voucher as per our agreement with your company or sponsor."

Note: Video recording or taking photos inside the clinic premises or during camps is not allowed and would attract legal consequences.

Note: Also once appointment is booked, based on availability of doctors at clinics tests will happen, any pending test will happen based on doctor availability and clinics will be updating the same to customers.

CERTIFICATE OF MEDICAL FITNESS

This is to certify that I have conducted the clinical examination

of Mrs. Manisha Singh on 13/08/24

After reviewing the medical history and on clinical examination it has been found that he/she is

	Tick
<ul style="list-style-type: none"> • Medically Fit 	✓
<ul style="list-style-type: none"> • Fit with restrictions/recommendations <p>Though following restrictions have been revealed, in my opinion, these are not impediments to the job.</p> <p>1.....</p> <p>2.....</p> <p>3.....</p> <p>However the employee should follow the advice/medication that has been communicated to him/her.</p> <p>Review after _____</p>	
<ul style="list-style-type: none"> • Currently Unfit. <p>Review after _____</p>	
<ul style="list-style-type: none"> • Unfit 	

Dr. SHAILENDRA KUMAR, (Physician)
M.D.B.S. recommended
Regd. No. DMC-12232
Apollo Cradle and Children's Hospital
NH-1, Shakti Khand 2, Indirapuram,
Ghaziabad; Uttar Pradesh-201014

Dr. 
Medical Officer

This certificate is not meant for medico-legal purposes

Address: NH-1, Shakti Khand 2, Indirapuram, Ghaziabad, Uttar Pradesh – 201014.
Ph No: +91 88106 85179, 1860 500 4424

Apollo Specialty Hospitals Private Limited

(Formerly known as Nova Specialty Hospitals Private Limited) CIN - U85100TG2009PTC099414

Regd Office: #7-1617/A, 615 & 616, 7th Floor, Imperial Towers, Opp: Ameerpet Metro Station, Ameerpet, Hyderabad - 500038.
Ph No: 040 - 4904 7777, Fax No: 4904 7744 | www.apollocradle.com | Email ID: info.cradle@apollocradle.com



Height: 164cm	Weight 62.9 kg	BMI: 23.4 kg/m ²	Waist Circum:
Temp: 37.5	Pulse 76 bpm	Resp: 18 bpm	B.P: 120/80 mmHg

General Examination/Allergies History

Cinical Diagnosis & Management Plan

90%
Intravenous
Fibrinolytic

Adv. Consultation

Follow up date

Doctor Signature

Dr. Eshu Tyagi

MBBS, MS,

Consultant - Obstetrics & Gynaecology

Contact no- 9717697932



10/8/24

Manisha 41y/f

LBC done

e/o Irregular Period x 1yr
dysmenorrhea.

LMP-13/6/24.

1-2d / Inq

Flow-4.

Adv

Tab Primelot-M. 10mg BD
x 5 days

Syp Menreg 2tsf HS x 3 months

P/S- cx (N)
No Erosion

[Signature]

Address: NH-1, Shakti Khand 2, Indrapuram, Ghaziabad, Uttar Pradesh - 201014.

Ph No: +91 88106 85179, 1860 500 4424

Apollo Specialty Hospitals Private Limited

(Formerly known as Nova Specialty Hospitals Private Limited) CIN - U85100TG2009PTC099414

Regd Office: #7-1617/A, 615 & 616, 7th Floor, Imperial Towers, Opp: Ameerpet Metro Station, Ameerpet, Hyderabad - 500038.

Ph No: 040 - 4904 7777, Fax No: 4904 7744 | www.apollocradle.com | Email ID: info.cradle@apollocradle.com

Date:

Dr. NILOTPAL MISHRA

B.D.S. | M.D.S.

Fellow Head & Neck Oncology

Sr. Consultant Dental

Mobile Number: +91 9625328945, 9667406341



PATIENT NAME:	Mandha Singh.	41/F
UHID:	CIND.0000/07279.	

o/e - Rabiesic Stern.

Adv - Brushing twice a day.

A handwritten signature, likely of the doctor, consisting of a vertical line with a flourish at the bottom.

Doctor Signature

Address: NH-1, Shakti Khand 2, Indirapuram, Ghaziabad, Uttar Pradesh - 201014.

Ph No: +91 88106 85179, 1860 500 4424

Apollo Specialty Hospitals Private Limited

(Formerly known as Nova Specialty Hospitals Private Limited) CIN - U85100TG2009PTC099414

Regd Office: #7-1617/A, 615 & 616, 7th Floor, Imperial Towers, Opp: Ameerpet Metro Station, Ameerpet, Hyderabad - 500038.

Ph No: 040 - 4904 7777, Fax No: 4904 7744 | www.apollocradle.com | Email ID: info.cradle@apollocradle.com

ID: 15552

10-08-2024 10:49:49

Diagnosis Information:

CARDIAC

Male Years
Req. No. :

Mr. Marios Ka Sauek

HR	: 73	bpm
P	: 67	ms
PR	: 106	ms
QRS	: 79	ms
QT/QTcBz	: 384/424	ms
P/QRS/T	: 7/59/27	°
RV5/SV1	: 1.339/0.863	mV

Keue
[Signature]

Unconfirmed Report.



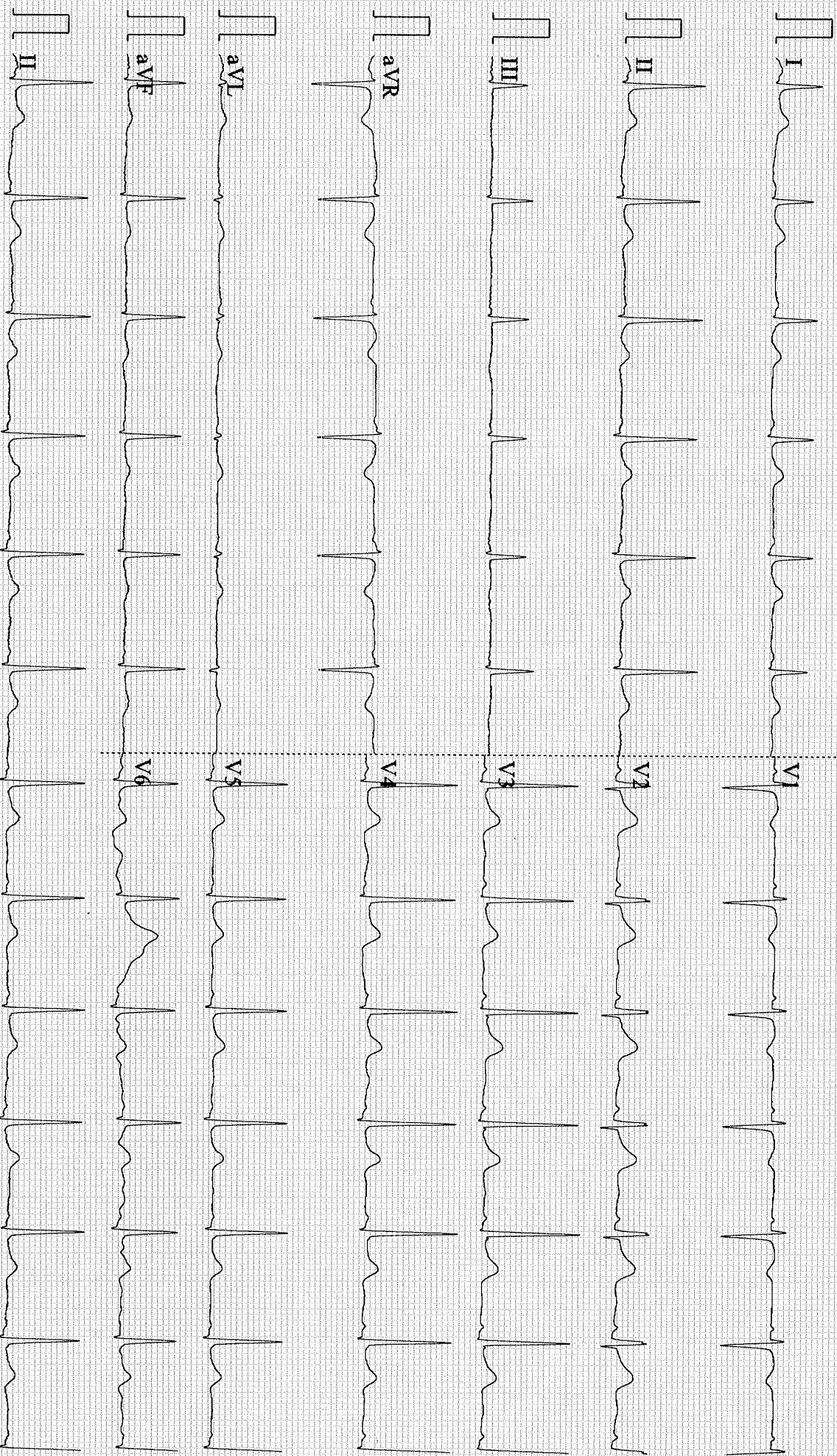

0.67-35Hz AC50 25mm/s 10mm/mV 2*5.0s+1r V2.23 SEMIP V1.92 APOLLO CRADLE & CHILDREN'S HOSPITAL

APOLLO CRADLE- INDRAPURAM

DIET CHART

NAME: *Mamisha*

DATE: *12/8/24*

AGE:

UHID: *high fiber diet, Avoid junk food.*

DIETARY ADVICE FOR A HEALTHY LIFESTYLE

1. Consume at least 500 ml. of milk per day (including coffee, tea, curd and buttermilk) preferably toned or double toned.
2. Use whole grains and pulses rather than refined cereals like maida.
3. If mixing cereals with pulses for chapathi, use in the following proportion; 4 parts of cereal + 1 part of soya atta.
4. Liberal intake of green leafy vegetables in the form of soups, salads, mixed vegetable raita, cooked vegetables as sabzis etc.
5. Judicious intake of roots and tubers like potatoes, colocasia, sweet potato, yam, etc.
6. Prefer taking fruits over their juices. Low calorie fruits like apple, papaya, pear, peach, orange, sweet lime melon, pomegranate, guava should be preferred.
7. Select roasted snacks such as channa, puffed rice and heart healthy nuts like almonds, walnuts and choose low fat milk beverages over other unhealthy option.
8. Consume at least 2 liter of water every day.
9. A gap of 2 hours is required between dinner and bed time.
10. Cultivate the habit of having food at smaller intervals and in small quantities like 3 major meals and 3 - 4

small sneaks in between (fruits, salad and buttermilk)

11. Include white meat only i. e. chicken, fish and egg white in the grilled, boiled or curry form.

FOOD TO BE AVOIDED

1. Extra sugar in the form of excess coffee, tea, sweets, glucose, soft drinks, honey, jams, jellies, candies, ice cream and other sweetened beverages.
2. Deep fried items such as samosa, Kachori, Namkeen, parathas, wafer etc. Eating bakery products on a daily basis.
3. Red meat like lamb (mutton), prawns, crab and organ meat.
4. Dried fruits like coconut and cashew nuts etc.
5. Fruits like avocados, mango, chikoo, grapes, custard apple, jackfruit and big bananas on a daily basis.
6. Extra salt on the table (top salt) daily consumption of pckeles, papads, ready-to-eat food, processed foods, salted nuts, salted fish and chutney powders which contain salt as a major preserving agent.

KINDLY NOTE: URINE GLUCOSE(POST PRANDIAL)- TEST PENDING FROM PATIENT SIDE

Patient Name	: Mrs. MANISHA SINGH	Age/Gender	: 41 Y/F
UHID/MR No.	: CIND.0000107279	OP Visit No	: RINDOPV15166
Sample Collected on	:	Reported on	: 12-08-2024 13:22
LRN#	: RAD2400008	Specimen	:
Ref Doctor	: SELF		
Emp/Auth/TPA ID	: 22S30324		

DEPARTMENT OF RADIOLOGY

ULTRASOUND - WHOLE ABDOMEN

LIVER : Liver is mildly enlarged in size (15.7cm) and the parenchymal echotexture shows grade-2 diffuse fatty infiltration. Intra-hepatic biliary radicals are not dilated. Portal vein is normal in course and calibre.

GALL BLADDER : Gall bladder appears echo free with normal wall thickness. No pericholecystic fluid noted. Common duct is not dilated.

PANCREAS : Pancreas is normal in size and echopattern.

SPLEEN : Spleen is normal in size, shape and echopattern. No focal lesion seen. Hilum is normal.

KIDNEYS : Both the kidneys are normal in position, shape, size, outline and echotexture. Cortico-medullary differentiation of both kidneys is maintained. Central sinus echoes are compact.

Visualized parts of the retroperitoneum do not reveal any lymphadenopathy.

URINARY BLADDER : Urinary bladder is normal in wall thickness with clear contents. No obvious focal lesion seen.

UTERUS : Is slightly retroverted, normal in size with heterogenous echotexture of myometrium seen. Endometrium measures (8.3 mm). **18 x 15 mm sized intramural fibroid seen in fundus of uterus.**

OVARIES : Both the ovaries appears normal in size and echopattern. No obvious adnexal mass or collection is seen.

No free fluid seen in cul-de-sac.

IMPRESSION:

- Mild hepatomegaly with grade 2 Fatty infiltration of the liver.**
- Adenomyotic changes in uterus with intramural uterine fibroid as described above.**

SUGGEST CLINICAL CORRELATION

Patient Name : Mrs. MANISHA SINGH

Age/Gender

: 41 Y/F

(The sonography findings should always be considered in correlation with the clinical and other investigation finding where applicable.) It is only a professional opinion, Not valid for medico legal purpose.



Dr. SANGEETA AGGARWAL
MBBS, MD
Radiology

Patient Name	: Mrs. MANISHA SINGH	Age/Gender	: 41 Y/F
UHID/MR No.	: CIND.0000107279	OP Visit No	: RINDOPV15166
Sample Collected on	:	Reported on	: 12-08-2024 09:07
LRN#	: RAD2400008	Specimen	:
Ref Doctor	: SELF		
Emp/Auth/TPA ID	: 22S30324		

DEPARTMENT OF RADIOLOGY

SONO MAMMOGRAPHY - SCREENING

Real time B–Mode USG of both breasts:

Sono mammography study reveals normal appearance and distribution of fibro glandular breast parenchyma.

No evidence of focal, solid or cystic lesion.

No obvious asymmetry or distortion is noted.

No abnormal axillary lymphadenopathy is detected.

CONCLUSION:

No significant abnormality is seen in this study.

Consultant Radiologist.

(The sonography findings should always be considered in correlation with the clinical and other investigation finding where applicable.) It is only a professional opinion, Not valid for medico legal purpose.



Dr. SANGEETA AGGARWAL
MBBS, MD
Radiology

Patient Name	: Mrs. MANISHA SINGH	Age/Gender	: 41 Y/F
UHID/MR No.	: CIND.0000107279	OP Visit No	: RINDOPV15166
Sample Collected on	:	Reported on	: 10-08-2024 16:59
LRN#	: RAD2400008	Specimen	:
Ref Doctor	: SELF		
Emp/Auth/TPA ID	: 22S30324		

DEPARTMENT OF RADIOLOGY

X-RAY CHEST PA

Both the lung fields and hilar shadows appears normal.

There is no obvious active pleuro-parenchymal lesion seen.

Both the costophrenic and cardiophrenic angles are clear.

Cardiac size appears within normal limits.

Both dome of hemidiaphragms are normal in position and contour.

Thoracic wall and soft tissues under view appear normal.

CONCLUSION :

No obvious abnormality seen



Dr. SANGEETA AGGARWAL
MBBS, MD
Radiology

Patient Name : Mrs. MANISHA SINGH Age : 41 Y/F
UHID : CIND.0000107279 OP Visit No : RINDOPV15166
Conducted By: : Dr. SANJIV KUMAR GUPTA Conducted Date : 10-08-2024 14:55
Referred By : SELF

2D-ECHO WITH COLOUR DOPPLER

Dimensions:

Ao (ed)	2.8 CM
LA (es)	3.3 CM
LVID (ed)	4.3 CM
LVID (es)	2.67 CM
IVS (Ed)	1.13 CM
LVPW (Ed)	1.41 CM
EF	63.00%
%FD	32.00%
MITRAL VALVE :	NORMAL
AML	NORMAL
PML	NORMAL
AORTIC VALVE	NORMAL
TRICUSPID VALVE	NORMAL
RIGHT VENTRICLE	NORMAL
INTER ATRIAL SEPTUM	NORMAL
INTER VENTRICULAR SEPTUM	INTACT
AORTA	NORMAL
RIGHT ATRIUM	NORMAL
LEFT ATRIUM	NORMAL
Pulmonary Valve	NORMAL
PERICARDIUM	NORMAL

Patient Name	: Mrs. MANISHA SINGH	Age	: 41 Y/F
UHID	: CIND.0000107279	OP Visit No	: RINDOPV15166
Conducted By:	: Dr. SANJIV KUMAR GUPTA	Conducted Date	: 10-08-2024 14:55
Referred By	: SELF		

NO REGIONAL WALL MOTION ABNORMALITY

NORMAL LEFT VENTRICULAR SYSTOLIC FUNCTION

COLOUR AND DOPPLER STUDIES NORMAL

PWD: A>E AT MITRAL INFLOW NORMAL

VELOCITY ACROSS THE AV NORMAL

IMPRESSION:

GOOD LV/RV FUNCTION

NO MR/NO AR /NO TR/NOPAH.NO CLOT

NO PERICARDIAL EFFUSION.



Dr. SANJIV
KUMAR

Patient Name : Mrs. MANISHA SINGH Age : 41 Y/F
UHID : CIND.0000107279 OP Visit No : RINDOPV15166
Conducted By: : Dr. SANJIV KUMAR GUPTA Conducted Date : 10-08-2024 14:55
Referred By : SELF

GUPTA