



UNIT NO.04,BASEMENT, C/O MEDICOVER
HOSPITALS,PLOT NO.01,SECTOR
NO.10,KHARGHAR,PANVEL (RAIGAD ZONE 1
)MAHARASHTRA INDIA 410210 ., Navimumbai

LABORATORY REPORT : BIOCHEMISTRY

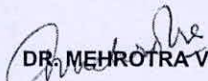
Name	: Mrs. LEENA KUMARI SAHU	Age /Sex	: 46Y Y(s)/FEMALE
Bill Date	: 24-Aug-2024 11:32 AM	UMR No.	: 542408002502
Rec. Dt	: 24-Aug-2024 01:16 PM	Bill No.	: MCB54240807176
Rept. Dt	: 24-Aug-2024 05:05 PM	Result No	: RMI240822560
Ref By	: Dr. ER PHYSICIAN	Sample ID	: MCNMI6017914
Sample Type	:		

SERUM URIC ACID

<u>Parameters</u>	<u>Result</u>	<u>Reference Range</u>	<u>Units</u>
SERUM URIC ACID <i>uricase</i>	5.1	2.4-5.7	mg/dL

Suggested Clinical Correlation * If necessary, Please discuss

*** End Of Report ***


DR. MEHROTRA VISHAL
MD PATHOLOGY



LABORATORY REPORT : BIOCHEMISTRY

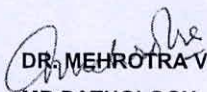
Name	: Mrs. LEENA KUMARI SAHU	Age /Sex	: 46Y Y(s)/FEMALE
Bill Date	: 24-Aug-2024 11:32 AM	UMR No.	: 542408002502
Rec. Dt	: 24-Aug-2024 03:28 PM	Bill No.	: MCB54240807176
Rept. Dt	: 24-Aug-2024 06:33 PM	Result No	: RMI240822797
Ref By	: Dr. ER PHYSICIAN	Sample ID	: MCNMI6018047
Sample Type	:		

PLBS (POST LUNCH BLOOD SUGAR WITH URINE SUGAR)

<u>Parameters</u>	<u>Result</u>	<u>Reference Range</u>	<u>Units</u>
PLBS (POST LUNCH BLOOD GLUCOSE)	242		
URINE SUGAR	Present (+)		

Suggested Clinical Correlation * If necessary, Please discuss

*** End Of Report ***


DR. MEHROTRA VISHAL
MD PATHOLOGY


LABORATORY REPORT : BIOCHEMISTRY

Name	: Mrs. LEENA KUMARI SAHU	Age /Sex	: 46Y Y(s)/FEMALE
Bill Date	: 24-Aug-2024 11:32 AM	UMR No.	: 542408002502
Rec. Dt	: 24-Aug-2024 01:16 PM	Bill No.	: MCB54240807176
Rept. Dt	: 24-Aug-2024 05:05 PM	Result No	: RMI240822561
Ref By	: Dr. ER PHYSICIAN	Sample ID	: MCNMI6017914
Sample Type	: SERUM		

LFT(LIVER FUNCTION TEST)

<u>Parameters</u>	<u>Result</u>	<u>Reference Range</u>	<u>Units</u>
TOTAL BILIRUBIN <i>DIAZO</i>	0.6	<1.2	mg/dL
DIRECT BILIRUBIN <i>DIAZO</i>	0.2	<=0.20	mg/dL
INDIRECT BILIRUBIN <i>Calculated</i>	0.4	<=1.0	mg/dL
SGPT (ALT) <i>UV without P5P</i>	7	<=33	U/L
SGOT (AST) <i>UV without P5P</i>	16	<= 32	U/L
ALKALINE PHOSPHATASE (ALP) <i>PNPP, AMP Buffer - IFCC Ref.</i>	96	35 - 105	U/L
TOTAL PROTEINS <i>Biuret method</i>	7.8	6.0 - 8.0 g/dL	g/dL
SERUM ALBUMIN <i>Bromcresol Green (BCG)</i>	4.5	3.5 - 5.2 g/dL	g/dL
GLOBULINS <i>Calculated</i>	3.3	2.5 - 3.5 g/dL	g/dL
A/G RATIO <i>Calculation</i>	1.36	1.2 - 2.5	
GAMMA GLUTAMYL TRANSFERASE(GGT) <i>G-glutamyl-carboxy-nitroanilide-IFCC</i>	11	6-42	U/L


DR. MEHROTRA VISHAL
MD PATHOLOGY



MEDICOVER HOSPITALS



UNIT NO.04,BASEMENT, C/O MEDICOVER
HOSPITALS,PLOT NO.01,SECTOR
NO.10,KHARGHAR,PANVEL (RAIGAD ZONE 1
)MAHARASHTRA INDIA 410210 ., Navimumbai

LABORATORY REPORT : BIOCHEMISTRY

Name	: Mrs. LEENA KUMARI SAHU	Age /Sex	: 46Y Y(s)/FEMALE
Bill Date	: 24-Aug-2024 11:32 AM	UMR No.	: 542408002502
Rec. Dt	: 24-Aug-2024 01:16 PM	Bill No.	: MCB54240807176
Rept. Dt	: 24-Aug-2024 05:05 PM	Result No	: RMI240822561
Ref By	: Dr. ER PHYSICIAN	Sample ID	: MCNMI6017914
Sample Type	: SERUM		

Suggested Clinical Correlation * If necessary, Please discuss

*** End Of Report ***


DR. MEHROTRA VISHAL
MD PATHOLOGY



LABORATORY REPORT : BIOCHEMISTRY

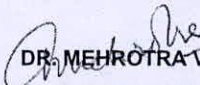
Name	: Mrs. LEENA KUMARI SAHU	Age /Sex	: 46Y Y(s)/FEMALE
Bill Date	: 24-Aug-2024 11:32 AM	UMR No.	: 542408002502
Rec. Dt	: 24-Aug-2024 01:16 PM	Bill No.	: MCB54240807176
Rept. Dt	: 24-Aug-2024 02:40 PM	Result No	: RMI240822570
Ref By	: Dr. ER PHYSICIAN	Sample ID	: MCNMI6017916
Sample Type	: SERUM		

T3,T4 AND TSH

<u>Parameters</u>	<u>Result</u>	<u>Reference Range</u>	<u>Units</u>
T3 ECLIA	75.75	70 - 204	ng/dL
T4 ECLIA	6.15	5.1 - 14.1	ug/dL
TSH(THYROID STIMULATING HORMONE) ECLIA	1.57	0.270 - 4.20	uIU/mL

Suggested Clinical Correlation * If necessary, Please discuss

*** End Of Report ***


DR. MEHROTRA VISHAL
MD PATHOLOGY



UNIT NO.04,BASEMENT, C/O MEDICOVER
HOSPITALS,PLOT NO.01,SECTOR
NO.10,KHARGHAR,PANVEL (RAIGAD ZONE 1
)MAHARASHTRA INDIA 410210 ., Navimumbai

LABORATORY REPORT : BIOCHEMISTRY

Name	: Mrs. LEENA KUMARI SAHU	Age /Sex	: 46Y Y(s)/FEMALE
Bill Date	: 24-Aug-2024 11:32 AM	UMR No.	: 542408002502
Rec. Dt	: 24-Aug-2024 01:16 PM	Bill No.	: MCB54240807176
Rept. Dt	: 24-Aug-2024 05:05 PM	Result No	: RMI240822562
Ref By	: Dr. ER PHYSICIAN	Sample ID	: MCNMI6017914
Sample Type	: SERUM		

BUN / CREATININE RATIO

<u>Parameters</u>	<u>Result</u>	<u>Reference Range</u>	<u>Units</u>
BUN / CREATININE RATIO CALCULATED	19.60	10-20	

Suggested Clinical Correlation * If necessary, Please discuss

*** End Of Report ***


DR. MEHROTRA VISHAL
MD PATHOLOGY



UNIT NO.04,BASEMENT, C/O MEDICOVER
HOSPITALS,PLOT NO.01,SECTOR
NO.10,KHARGHAR,PANVEL (RAIGAD ZONE 1
)MAHARASHTRA INDIA 410210 ., Navimumbai

LABORATORY REPORT : BIOCHEMISTRY

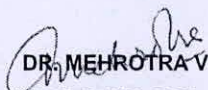
Name	: Mrs. LEENA KUMARI SAHU	Age /Sex	: 46Y Y(s)/FEMALE
Bill Date	: 24-Aug-2024 11:32 AM	UMR No.	: 542408002502
Rec. Dt	: 24-Aug-2024 01:16 PM	Bill No.	: MCB54240807176
Rept. Dt	: 24-Aug-2024 05:05 PM	Result No	: RMI240822563
Ref By	: Dr. ER PHYSICIAN	Sample ID	: MCNMI6017914
Sample Type	:		

SERUM CREATININE

<u>Parameters</u>	<u>Result</u>	<u>Reference Range</u>	<u>Units</u>
CREATININE <i>Jaffe</i>	0.51 *	0.6 - 1.2	mg/dL

Suggested Clinical Correlation * If necessary, Please discuss

*** End Of Report ***


DR. MEHROTRA VISHAL
MD PATHOLOGY



LABORATORY REPORT : BIOCHEMISTRY

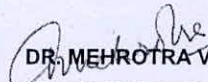
Name	: Mrs. LEENA KUMARI SAHU	Age /Sex	: 46Y Y(s)/FEMALE
Bill Date	: 24-Aug-2024 11:32 AM	UMR No.	: 542408002502
Rec. Dt	: 24-Aug-2024 01:16 PM	Bill No.	: MCB54240807176
Rept. Dt	: 24-Aug-2024 06:33 PM	Result No	: RMI240822571
Ref By	: Dr. ER PHYSICIAN	Sample ID	: MCNMI6017917
Sample Type	: PLASMA		

FBS (FASTING BLOOD GLUCOSE WITH URINE GLUCOSE)

<u>Parameters</u>	<u>Result</u>	<u>Reference Range</u>	<u>Units</u>
FASTING BLOOD GLUCOSE <i>Hexokinase</i>	119 *	Normal Range : 70 - 99 Impaired Glucose tolerance : 100 -125 Diabetes Mellitus : >=126	mg/dL
FASTING URINE SUGAR <i>Hexokinase</i>	NIL *	Normal Range : 77 - 99 (3.9 to 5.5 mmol/L)	mg/dL

Suggested Clinical Correlation * If necessary, Please discuss

*** End Of Report ***


DR. MEHROTRA VISHAL
MD PATHOLOGY



LABORATORY REPORT : BIOCHEMISTRY

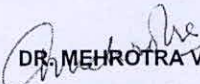
Name	: Mrs. LEENA KUMARI SAHU	Age /Sex	: 46Y Y(s)/FEMALE
Bill Date	: 24-Aug-2024 11:32 AM	UMR No.	: 542408002502
Rec. Dt	: 24-Aug-2024 01:16 PM	Bill No.	: MCB54240807176
Rept. Dt	: 24-Aug-2024 05:05 PM	Result No	: RMI240822564
Ref By	: Dr. ER PHYSICIAN	Sample ID	: MCNMI6017914
Sample Type	: SERUM		

LIPID PROFILE

<u>Parameters</u>	<u>Result</u>	<u>Reference Range</u>	<u>Units</u>
TOTAL CHOLESTEROL <i>Enzymatic colorimetric</i>	217 *	Desirable :: < 200 mg/dL Borderline High :: 200 - 239 mg/dL High risk : > 240 mg/dL	mg/dL
HDL CHOLESTEROL <i>Homogeneous enzymatic colorimetric</i>	55	Low :: < 40 mg/dL High :: > 60 mg/dL	mg/dL
LDL CHOLESTEROL <i>Direct-Enzymatic colorimetric</i>	138 *	Very High : - > 190 mg/dL Optimal : - < 100 mg/dL Near Optimal : 100 - 129 mg/dL High : 160 - 189 mg/dL Borderline High:130-159 mg/dl	mg/dL
VLDL <i>Calculation</i>	25	2 - 30 mg/dL	mg/dL
SERUM TRYGLYCERIDES <i>Enzymatic colorimetric</i>	127	< 150 mg/dL Borderline High : 150 - 199 mg/dL High : 200 - 499 mg/dL	mg/dL
CHO/HDL RATIO <i>Calculation</i>	3.95 *	Normal : - < 3.5 High Risk : - > 5.0	
LDL/HDL RATIO	2.51		

Suggested Clinical Correlation * If neccessary, Please discuss

*** End Of Report ***


DR. MEHROTRA VISHAL
MD PATHOLOGY



UNIT NO.04,BASEMENT, C/O MEDICOVER
HOSPITALS,PLOT NO.01,SECTOR
NO.10,KHARGHAR,PANVEL (RAIGAD ZONE 1
)MAHARASHTRA INDIA 410210 ., Navimumbai

LABORATORY REPORT : BIOCHEMISTRY

Name	: Mrs. LEENA KUMARI SAHU	Age /Sex	: 46Y Y(s)/FEMALE
Bill Date	: 24-Aug-2024 11:32 AM	UMR No.	: 542408002502
Rec. Dt	: 24-Aug-2024 01:10 PM	Bill No.	: MCB54240807176
Rept. Dt	: 24-Aug-2024 02:32 PM	Result No	: RMI240822572
Ref By	: Dr. ER PHYSICIAN	Sample ID	: MCNMI6017918
Sample Type	: SERUM		

HBA1C (GLYCOSYLATED HAEMOGLOBIN)

<u>Parameters</u>	<u>Result</u>	<u>Reference Range</u>	<u>Units</u>
HBA1C HPLC	6.3 *	" Normal : < 5.7% Pre diabetic : 5.7 % - 6.5 % Diabetic : > 6.5 %	

Suggested Clinical Correlation * If necessary, Please discuss

*** End Of Report ***


DR. MEHROTRA VISHAL
MD PATHOLOGY

LABORATORY REPORT : BIOCHEMISTRY

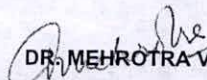
Name	: Mrs. LEENA KUMARI SAHU	Age /Sex	: 46 Y Y (F) FEMALE
Bill Date	: 24-Aug-2024 11:32 AM	UMR No.	: 542408002502
Rec. Dt	: 24-Aug-2024 01:16 PM	Bill No.	: MCB54240807176
Rept. Dt	: 24-Aug-2024 05:05 PM	Result No	: RMI240822565
Ref By	: Dr. ER PHYSICIAN	Sample ID	: MCNMI6017914
Sample Type	: SERUM		

BUN(BLOOD UREA NITROGEN)

Parameters	Result	Reference Range	Units
BUN (Blood Urea Nitrogen.) <i>Calculated</i>	10	7- 21.0	mg/dL

Suggested Clinical Correlation * If necessary, Please discuss

*** End Of Report ***


DR. MEHROTRA VISHAL
MD PATHOLOGY



LABORATORY REPORT : BLOOD BANK

Name	: Mrs. LEENA KUMARI SAHU	Age /Sex	: 46 Yrs / FEMALE
Bill Date	: 24-Aug-2024 11:32 AM	UMR No.	: 542408002502
Rec. Dt	: 24-Aug-2024 01:10 PM	Bill No.	: MCB54240807176
Rept. Dt	: 24-Aug-2024 06:13 PM	Result No	: RMI240822573
Ref By	: Dr. ER PHYSICIAN	Sample ID	: MCNMI6017919
Sample Type	: WHOLE BLOOD		

BLOOD GROUPING AND RH

<u>Parameters</u>	<u>Result</u>	<u>Reference Range</u>	<u>Units</u>
BLOOD GROUP <i>Automated microcolumn gel method</i>	A		
RH TYPE	POSITIVE		

INTERPRETATION

1. If Rh is Du positive it is best considered as Rh negative as recipient and Rh positive as donor. Proper Cross matching is recommended before transfusion.
2. In case of forward and reverse grouping discrepancy, clinical correlation and repeat sample analysis is recommended.
3. For Infants below 6 months only forward grouping is performed.
4. A sub-grouping is recommended after the age of 6 months.

Suggested Clinical Correlation * If necessary, Please discuss

*** End Of Report ***


DR. MEHROTRA VISHAL
MD PATHOLOGY



Name	: Mrs. LEENA KUMARI SAHU	Age /Sex	: 46 Yrs/FEMALE
Bill Date	: 24-Aug-2024 11:32 AM	UMR No.	: 542408002502
Rec. Dt	: 24-Aug-2024 01:10 PM	Bill No.	: MCB54240807176
Rept. Dt	: 24-Aug-2024 06:03 PM	Result No	: RMI240822574
Ref By	: Dr. ER PHYSICIAN	Sample ID	: MCNMI6017920
Sample Type	:		

CUE(COMPLETE URINE EXAMINATION)

<u>Parameters</u>	<u>Result</u>	<u>Reference Range</u>	<u>Units</u>
<u>PHYSICAL EXAMINATION</u>			
VOLUME	20 ML		ml
COLOUR	PALE YELLOW	PALE YELLOW	
APPEARANCE	SL. HAZY	CLEAR	
<u>CHEMICAL EXAMINATION</u>			
DEPOSIT	ABSENT	ANSENT	
SPECIFIC GRAVITY <i>Bromthymol blue</i>	1.015	1.000 - 1.030	
PH <i>Bromthymol blue</i>	5.0	5.0 - 8.0	
PROTEIN <i>Tetra-bromophenol blue/Heat coagulation test</i>	NIL	NIL (<15 mg/dL)	
GLUCOSE <i>Glucose oxidase Peroxidase/Benedict?s test</i>	NIL	NIL (<25 mg/dL)	
UROBILINOGEN <i>Diazonium salt</i>	NIL	NIL	

Neeta Shrivastava

Dr Neeta Shrivastava
MBBS, MD, DNB (MICROBIOLOGY)



Name	: Mrs. LEENA KUMARI SAHU	Age /Sex	: 46 Yrs / FEMALE
Bill Date	: 24-Aug-2024 11:32 AM	UMR No.	: 542408002502
Rec. Dt	: 24-Aug-2024 01:10 PM	Bill No.	: MCB54240807176
Rept. Dt	: 24-Aug-2024 06:03 PM	Result No	: RMI240822574
Ref By	: Dr. ER PHYSICIAN	Sample ID	: MCNMI6017920
Sample Type	:		

KETONE NIL NIL (<5 mg/dL)
Sodium nitroprusside/Rothera's test.

BLOOD + NEGATIVE
Dipstick/Microscopy

BILIRUBIN NIL NEGATIVE
Dipstick/Fouchets test

BILE SALT NIL NEGATIVE
Hays sulphur powder

BILE PIGMENT NIL NEGATIVE
Fouchet test

NITRITE NIL NEGATIVE
Sulfanilic acid

LEUCOCYTE ESTERASE + NEGATIVE

MICROSCOPIC EXAMINATION

PUS CELLS 8-10 0 - 5 /hpf

EPITHELIAL CELLS 2-3 0 - 5 hpf

RBC 3-4 0 - 5 /hpf

CAST NIL NIL
Microscopy examination

Neeta Shrivastava

Dr Neeta Shrivastava
MBBS, MD, DNB (MICROBIOLOGY)



Name	: Mrs. LEENA KUMARI SAHU	Age /Sex	: 46 Yrs FEMALE
Bill Date	: 24-Aug-2024 11:32 AM	UMR No.	: 542408002502
Rec. Dt	: 24-Aug-2024 01:10 PM	Bill No.	: MCB54240807176
Rept. Dt	: 24-Aug-2024 06:03 PM	Result No	: RMI240822574
Ref By	: Dr. ER PHYSICIAN	Sample ID	: MCNMI6017920
Sample Type	:		

CRYSTALS NIL NIL

BACTERIA NIL
Microscopic examination

YEAST NIL
Microscopic examination

AMORPHOUS DEPOSITS NIL
Microscopic examination

MUCUS THREAD NIL
Microscopic examination

NOTE

Microscopic examination of urine is carried out on centrifuged urinary sediment.

Suggested Clinical Correlation * If neccessary, Please discuss

*** End Of Report ***

Neeta Shrivastava

Dr Neeta Shrivastava

MBBS, MD, DNB (MICROBIOLOGY)



Name	: Mrs. LEENA KUMARI SAHU	Age /Sex	: 46 Yrs / FEMALE
Bill Date	: 24-Aug-2024 11:32 AM	UMR No.	: 542408002502
Rec. Dt	: 24-Aug-2024 01:10 PM	Bill No.	: MCB54240807176
Rept. Dt	: 24-Aug-2024 04:21 PM	Result No	: RMI240822575
Ref By	: Dr. ER PHYSICIAN	Sample ID	: MCNMI6017921
Sample Type	: WHOLE BLOOD		

CBP(COMPLETE BLOOD PICTURE)

Parameters	Result	Reference Range	Units
R B C COUNT <i>Electrical Impedance</i>	4.05	3.8-4.8	10 ¹² /L
HEMOGLOBIN <i>Photometric</i>	11.8 *	12.0 - 15.0	gms/dL
PCV/HCT <i>Calculated</i>	36.1	36 - 46	%
MCV <i>Calculated</i>	89.2	83 - 101	fl
MCH <i>Calculated</i>	29.2	27 - 32	pg
MCHC <i>Calculated</i>	32.7	31 - 37	g/dL
RDW(cv)	16.8 *	11.6 - 14.0 %	%
TLC (TOTAL LEUCOCYTE COUNT) <i>Impedance</i>	7.09	4.0 - 10.0	10 ³ /μl

DIFFERENTIAL COUNT

NEUTROPHILS <i>DHSS/Microscopy</i>	69	40 - 80 %
LYMPHOCYTES <i>DHSS/Microscopy</i>	25	20 - 40 %

DR. MEHROTRA VISHAL
DR. MEHROTRA VISHAL
MD PATHOLOGY



Name	: Mrs. LEENA KUMARI SAHU	Age /Sex	: 46 Yrs/FEMALE
Bill Date	: 24-Aug-2024 11:32 AM	UMR No.	: 542408002502
Rec. Dt	: 24-Aug-2024 01:10 PM	Bill No.	: MCB54240807176
Rept. Dt	: 24-Aug-2024 04:21 PM	Result No	: RMI240822575
Ref By	: Dr. ER PHYSICIAN	Sample ID	: MCNMI6017921
Sample Type	: WHOLE BLOOD		

MONOCYTES <i>DHSS/Microscopy</i>	05	02 - 10 %	
EOSINOPHILS <i>DHSS/Microscopy</i>	01	00 - 06 %	
BASOPHILS <i>DHSS/Microscopy</i>	00	00 - 01 %	
PLATELET COUNT <i>Electrical Impedance</i>	146 *	150 - 400 10 ³ /μL	10 ³ /μL

RBC

Mild anisopoikilocytosis. Predominantly normocytic normochromic with ovalocytes and some polychromatic macrocytes.

WBC

Normal morphology.

PLATELETS

Borderline reduced in smear. Macroplatelets and giant platelets are also seen.

Suggested Clinical Correlation * If necessary, Please discuss

*** End Of Report ***


DR. MEHROTRA VISHAL
MD PATHOLOGY





MEDICOVER HOSPITALS

UNIT NO.04,BASEMENT, C/O MEDICOVER
HOSPITALS,PLOT NO.01,SECTOR
NO.10,KHARGHAR,PANVEL (RAIGAD ZONE 1
)MAHARASHTRA INDIA 410210 ., Navimumbai



LABORATORY REPORT : HAEMATOLOGY

Name	: Mrs. LEENA KUMARI SAHU	Age /Sex	: 46Y Y (s) FEMALE
Bill Date	: 24-Aug-2024 11:32 AM	UMR No.	: 542408002502
Rec. Dt	: 24-Aug-2024 01:10 PM	Bill No.	: MCB54240807176
Rept. Dt	: 24-Aug-2024 04:21 PM	Result No	: RMI240822576
Ref By	: Dr. ER PHYSICIAN	Sample ID	: MCNMI6017922
Sample Type	:		

ESR

<u>Parameters</u>	<u>Result</u>	<u>Reference Range</u>	<u>Units</u>
ESR MODIFIED WESTERGREN'S METHOD	75 *	0 - 20	mm/1st hour

Suggested Clinical Correlation * If necessary, Please discuss

*** End Of Report ***


DR. MEHROTRA VISHAL
MD PATHOLOGY



MEDICAL HEALTH CHECK- UP ASSESMENT FORM

NAME :-Mr / Mrs Leena Sahu

DATE: 24/8/24

AGE : 46/y

SEX: Male/ Female

NMU: NMU000

DOCTOR'S NAME:

542408002502

Health paillage.

TEMP :	<u>97.8</u>	° f	BP :	<u>106/68</u>	mmHg
PULSE :	<u>80</u>	b/m	HEIGHT :	<u>148</u>	cm
RR :	<u>21</u>	b/m	WEIGHT :	<u>59.6</u>	kg
SPO2 :	<u>100</u>	%	HGT:	<u>—</u>	

REMARK:



MEDICOVER HOSPITALS

DEPARTMENT OF OPHTHALMOLOGY

NAVI MUMBAI

DATE:

PATIENT NAME: oooo keena sahu

AGE / SEX: 46 / f

UMR NO: 842408002502

	RE	LE
VA (DISTANCE) <u>EP4</u>	<u>6/6</u>	<u>6/6</u>
VA (NEAR) <u>EP4</u>	<u>N6</u>	<u>N6</u>
COLOUR VISION	<u>Normal</u>	<u>Normal</u>

		SPHERE	CYLINDER	AXIS	VA
MRx	O D				
	O S				

HISTORY :

- H/O on & on

- H/O using spectacle correction + on

no swelling of upper lid of CRE : 2 days

OCULAR FINDINGS :

do stye of U.L of CRE

ADVICE:

- CRE
- Ciplox / Apdroops 4td qid (777) X 1week
 - Ocupol 4td bd 1-7 X 1week
 - Hot fomentation
 - Flu after 1week

AS
DR. ANUSHREE VANUKAR





MEDICOVER
HOSPITALS
NAVI MUMBAI

Leena Sahu

24/8/24

8/B:- Dr. Mandira Kamble

O/E :- Stain + Calculus ++

Advice! Oral prophylaxis

M. Kamble

Dr Mandira Sushil Kamble
MDS In Conservative Dentistry And Endodontics
Reg. No. A-43282





MEDICOVER
HOSPITALS

NAVI MUMBAI

2D ECHO CARDIOGRAPHY WITH COLOR DOPPLER

Name : Mrs. Leena Sahu

Date:- 24/08/2024

Age / Sex : 45Yrs / Female

UMR No. 002502

Referred By : Health checkup

FINDINGS:

- No left ventricle regional wall motion abnormality.
- Normal left ventricle systolic function. LVEF = 60%.
- No left ventricle diastolic dysfunction.
- Trivial mitral regurgitation.
- No aortic regurgitation. No aortic stenosis.
- Trivial tricuspid regurgitation. No pulmonary hypertension.
PASP = 22 mmHg
- No left ventricle clot / vegetation / pericardial effusion.
- Intact IAS and IVS.
- Normal left atrium and left ventricle dimensions.
- Normal right atrium and right ventricle dimension.
- Normal right ventricle systolic function. No hepatic congestion.

IMP:

- No RWMA.
- Trivial MR & TR. No PH.
- Normal LV and RV systolic function.

DR. RISHI BHARGAVA
MD DM CARDIOLOGY





MEDICOVER
HOSPITALS

NAVI MUMBAI

M-MODE MEASUREMENTS:

LA	34	mm
AO root	29	mm
AO CUSP SEP	18	mm
LVID(s)	31	mm
LVID(d)	43	mm
IVS(d)	11	mm
LVPW(d)	10	mm
RVID(d)	28	mm
RA	31	mm
LVEF	60	%

	PEAK	MEAN	Vmax	Gradient of Regurgitation
MITRAL	N			Trivial
AORTIC	7			No
TRICUSPID	22			Trivial
PULMONERY	4.1			Nil



Patient ID:	542408002502	Patient Name:	LEENA KUMARI SAHU
Age:	46 Years	Sex:	F
Accession Number:	VMI240000006041	Modality:	DX
Referring Physician:	DR.DMO	Study:	Chest
Study Date:	24-Aug-2024		

X RAY CHEST PA VIEW

Both lungs are clear.

The frontal cardiac dimensions are normal.

The pleural spaces are clear.

Both hilar shadows are normal in position and density.

No diaphragmatic abnormality is seen.

The soft tissues and bony thorax are normal.

IMPRESSION:

- No significant abnormality is seen.



Dr. Chetan S Ravi
MD, DM (Neuro-Radiology)
Consultant Radiologist

Date: 24-Aug-2024 19:36:32

Patient ID:	54248002502	Patient Name:	LEENA SAHU 46YRS/F
Age:		Sex:	
Accession Number:		Modality:	US
Referring Physician:	EHC	Study:	USG ABDO
Study Date:	24-Aug-2024		

USG ABDOMEN & PELVIS

The Liver is normal in size and shows normal echotexture. No focal lesion is seen. The Hepatic veins appear normal. There is no IHBR dilatation. The portal vein appears normal.

The gall bladder is physiologically distended with normal wall thickness. There is no evidence of gallstones. C.B.D. is of normal caliber.

he Pancreas is normal in size and echotexture.

The spleen is normal size (8.9 cm). No focal lesion is seen.

The Right Kidney measures 9.4 x 4.3 cm.

The Left Kidney measures 10 x 4.6 cm.

Both kidneys are normal in size, shape and echotexture. They shows normal cortical echogenicity with maintained cortico-medullary distinction.

There is no evidence of a calculus, hydronephrosis, or hydroureter.

The Urinary bladder is adequately distended and shows normal wall thickness. No evidence of any intraluminal mass or calculi.

The uterus is normal in size and echotexture. It measures 7.9 x 3.7 x 4 cm.

No focal lesion is seen. The Endometrial thickness is 5.7 mm. IUCD is seen in the lower uterine segment.

Both ovaries are well visualized and appear normal in size and echotexture.

The Right ovary measures 2.6 x 2.4 cm

The Left ovary measures 2.8 x 2.7 cm

There is no evidence of any ovarian or adnexal mass lesion.

Visualised bowel loops are unremarkable.

There is no evidence of significant lymphadenopathy.

No ascitis is seen.

IMPRESSION:

No significant abnormality is seen.



Dr. Yogini Hetal Shah
MBBS, DNB, DMRD

HC 2502
46 Years

LEENA SAHU
Male

8/24/2024 1:07:40 PM

Rate 75 . Sinus rhythm.....normal P axis, V-rate 50- 99
. Borderline T wave abnormalities.....T/QRS ratio < 1/20 or flat T

PR 136
QRSD 93
QT 371
QTc 415

WNL

--AXIS--

P 41
QRS 56
T 25

- BORDERLINE ECG -

12 Lead; Standard Placement

Unconfirmed Diagnosis

