UNITED HOSPITAL
Care Par Excellence

ilac-MRA

DEPARTMENT OF LABORATORY MEDICINE

Patient Name	: Mr. SWAMY MEENUGA VANNUR	Order No	: 1000079151
UHID	: UHJA23021040	Registered On	: 23/03/2024 10:15:21 AM
Age/Sex	: 34/Years Male	Collected On	: 23/03/2024 10:45:30 AM
Ward / Bed No	:	Reported On	: 23/03/2024 05:14:22 PM
Reference	: Dr. Preventive Health Check Up	Bill No	: OPBJA230026035
Station	: At Hospital	Mobile No	: 9618643686
Payer Name	: Mediwheel	Report Status	: Final Report

BIOCHEMISTRY

Test Name	Result	Unit	Bio. Ref. Interval
FASTING GLUCOSE (Method: Hexokinase)	99	mg/dL	ADA Guidelines < 100 mg/dl - Normal 100 to 125 mg/dl - Prediabetes ≥ 126 mg/dl - Diabetes
POST PRANDIAL GLUCOSE (Method: Hexokinase)	118	mg/dL	70-140
GLYCOSYLATED HAEMOGLOBIN (HBA1C)			Sample: Whole blood (EDTA)
HBAIC (Method: HPLC)	5.2	%	ADA Guidelines < 5.7% - Normal 5.7 to 6.4% - Prediabetes ≥ 6.5% - Diabetes
Estimated Average Glucose (eAG) (Method: Calculated)	102.54	mg/dL	
THYROID PROFILE (TOTAL T3, TOTAL T4 & TSH)			Sample: Serum
TOTAL T3 (Method:CLIA)	1.24	ng/mL	0.87-1.78
TOTAL T4 (Method:CLIA)	9.64	≈g/dL	5.1-14.1
THYROID STIMULATING HORMONE (TSH) (Method:CLIA: Ultra-sensitive)	2.44	ı IU/mL	0.34-5.60
LIPID PROFILE			Sample: Serum
TOTAL CHOLESTEROL (Method:CHOD-POD)	180	mg/dL	ATP III Guidelines < 200 - Desirable 200-239 - Borderline high ≥ 240 - High
TRIGLYCERIDES (Method:Enzymatic GPO-POD)	151	mg/dL	< 150 - Normal 150-199 - Borderline High 200-499 - High ≥ 500 - Very High
HDL CHOLESTEROL (Method:ENZYMATIC METHOD)	41.6	mg/dL	< 40 - Low ≥ 60 - High

UNITED HOSPITAL
Care Par Excellence

ilac-MRA

DEPARTMENT OF LABORATORY MEDICINE

Patient Name	: Mr. SWAMY MEENUGA VANNUR	Order No	: 1000079151
UHID	: UHJA23021040	Registered On	: 23/03/2024 10:15:21 AM
Age/Sex	: 34/Years Male	Collected On	: 23/03/2024 10:45:30 AM
Ward / Bed No	:	Reported On	: 23/03/2024 05:14:22 PM
Reference	: Dr. Preventive Health Check Up	Bill No	: OPBJA230026035
Station	: At Hospital	Mobile No	: 9618643686
Payer Name	: Mediwheel	Report Status	: Final Report

Test Name	Result	Unit	Bio. Ref. Interval
LDL CHOLESTEROL (Method:ENZYMATIC METHOD)	108.2	mg/dL	<100 - Optimal 100-129 - Near or above optimal 130-159 - Borderline high 160-189 - High ≥190 - Very high
VLDL CHOLESTEROL (Method: Calculated)	30.19	mg/dL	< 30
TOTAL CHOLESTEROL : HDL RATIO (Method: Calculated)	4.3		Low Risk: 3.3 - 4.4 Average Risk: 4.5 - 7.1 Moderate Risk: 7.2 - 11.0
LDL/HDL CHOLESTEROL RATIO (Method: Calculated)	2.6		< 2.5 Optimal
NON HDL CHOLESTEROL (Method: Calculated)	138.4	mg/dL	< 130
URIC ACID (Method:Uricase - POD(Enzymatic))	6.8	mg/dL	3.5-7.2
CREATININE (Method:Modified Jaffe, Kinetic)	0.88	mg/dL	0.9-1.3

LIVER FUNCTION TEST

Sample: Serum

Test Name	Result	Unit	Bio. Ref. Interval
TOTAL BILIRUBIN (Method:Dichlorophenyl Diazotization)	0.42	mg/dL	0.3-1.2
DIRECT BILIRUBIN (Method:Dichlorophenyl Diazotization)	0.08	mg/dL	0.0-0.2
INDIRECT BILIRUBIN (Method: Calculated)	0.34	mg/dL	0.2-1.0
TOTAL PROTEIN (Method:BIURET)	7.4	g/dL	6.6-8.3
ALBUMIN (Method:BCG)	4.57	g/dL	3.5-5.2
GLOBULIN (Method: Calculated)	2.83	g/dL	2.3-3.5
AG RATIO (Method: Calculated)	1.61		2:1

UNITED HOSPITAL
Care Par Excellence

ilac-MRA

DEPARTMENT OF LABORATORY MEDICINE

Patient Name	: Mr. SWAMY MEENUGA VANNUR	Order No	: 1000079151
UHID	: UHJA23021040	Registered On	: 23/03/2024 10:15:21 AM
Age/Sex	: 34/Years Male	Collected On	: 23/03/2024 10:45:30 AM
Ward / Bed No	:	Reported On	: 23/03/2024 05:14:22 PM
Reference	: Dr. Preventive Health Check Up	Bill No	: OPBJA230026035
Station	: At Hospital	Mobile No	: 9618643686
Payer Name	: Mediwheel	Report Status	: Final Report

Test Name	Result	Unit	Bio. Ref. Interval
SERUM SGOT (Method:IFCC without P5P)	29	U/L	< 50
SERUM SGPT (Method:IFCC without P5P)	35	U/L	< 50
ALKALINE PHOSPHATASE, SERUM (Method:PNPP AMP Buffer)	101	U/L	50-116
GGT (Method:IFCC)	27	U/L	< 55

Dr. Shobha Emmanuel
MBBS, M.D(Pathology)
CONSULTANT PATHOLOGIST
KMC:66136

UNITED HOSPITAL
Care Par Excellence

ilac-MRA

DEPARTMENT OF LABORATORY MEDICINE

Patient Name	: Mr. SWAMY MEENUGA VANNUR	Order No	: 1000079151
UHID	: UHJA23021040	Registered On	: 23/03/2024 10:15:21 AM
Age/Sex	: 34/Years Male	Collected On	: 23/03/2024 10:45:30 AM
Ward / Bed No	:	Reported On	: 23/03/2024 05:14:22 PM
Reference	: Dr. Preventive Health Check Up	Bill No	: OPBJA230026035
Station	: At Hospital	Mobile No	: 9618643686
Payer Name	: Mediwheel	Report Status	: Final Report

HAEMATOLOGY

COMPLETE BLOOD COUNT(CBC) — Sample: Whole blood (EDTA)

Test Name	Result	Unit	Bio. Ref. Interval
HAEMOGLOBIN (Method:Photometric Measurement: Oxyhemoglobin method)	14.78	g/dL	13.5-17.5
PACKED CELL VOLUME/HEMATOCRIT (PCV/HCT) (Method: Calculated)	44.0	%	42-52
TOTAL WBC COUNT (TLC) (Method:Coulter Principle)	5220	Cells/Cum	4000-11000
DIFFERENTIAL COUNT			
NEUTROPHILS (Method:Optical/Impedance)	54.25	%	40-75
LYMPHOCYTES (Method:Optical/Impedance)	35.75	%	20-45
EOSINOPHILS (Method:Optical/Impedance)	4.16	%	0-6
MONOCYTES (Method:Optical/Impedance)	5.60	%	2-10
BASOPHILS (Method:Optical/Impedance)	0.24	%	0-2
RED BLOOD CORPUSCLES(RBC) (Method:Coulter Principle)	5.54	million/cum	4.5-5.9
MCV (Method:Derived from RBC Histogram)	79.4	fL	78-100
MCH (Method: Calculated)	26.7	pg	27-31
MCHC (Method: Calculated)	33.6	g/dL	31-37
RDW - CV (Method: Calculated)	14.7	%	11.5-14.5
PLATELET COUNT (Method:Electrical Impedance)	2.13	Lakhs/Cum	1.5-4.5

UNITED HOSPITAL
Care Par Excellence

ilac-MRA

DEPARTMENT OF LABORATORY MEDICINE

Patient Name	: Mr. SWAMY MEENUGA VANNUR	Order No	: 1000079151
UHID	: UHJA23021040	Registered On	: 23/03/2024 10:15:21 AM
Age/Sex	: 34/Years Male	Collected On	: 23/03/2024 10:45:30 AM
Ward / Bed No	:	Reported On	: 23/03/2024 05:14:22 PM
Reference	: Dr. Preventive Health Check Up	Bill No	: OPBJA230026035
Station	: At Hospital	Mobile No	: 9618643686
Payer Name	: Mediwheel	Report Status	: Final Report

Test Name	Result	Unit	Bio. Ref. Interval
MEAN PLATELET VOLUME(MPV) (Method:Derived from PLT Histogram)	8.81	fl	9-13
PLATELET DISTRIBUTION WIDTH (PDW) (Method: Calculated)	19.0	fl	9-19
ERYTHROCYTE SEDIMENTATION RATE(ESR) (Method:Modified Westergren Method)	10	mm/hour	1-15

BLOOD GROUPING & RH TYPING — Sample: Whole blood (EDTA)

Test Name	Result	Unit	Bio. Ref. Interval
ABO Group (Method:Agglutination Gel Method)	B		
Rh Factor (Method:Agglutination Gel Method)	Positive		

Interpretation Notes

Note: Both forward and reverse grouping performed

Dr. Shobha Emmanuel
MBBS, M.D(Pathology)
CONSULTANT PATHOLOGIST
KMC:66136

UNITED HOSPITAL
Care Par Excellence

ilac-MRA

DEPARTMENT OF LABORATORY MEDICINE

Patient Name	: Mr. SWAMY MEENUGA VANNUR	Order No	: 1000079151
UHID	: UHJA23021040	Registered On	: 23/03/2024 10:15:21 AM
Age/Sex	: 34/Years Male	Collected On	: 23/03/2024 10:45:30 AM
Ward / Bed No	:	Reported On	: 23/03/2024 05:14:22 PM
Reference	: Dr. Preventive Health Check Up	Bill No	: OPBJA230026035
Station	: At Hospital	Mobile No	: 9618643686
Payer Name	: Mediwheel	Report Status	: Final Report

CLINICAL PATHOLOGY

URINE EXAMINATION, ROUTINE — Sample: Urine

Test Name	Result	Unit	Bio. Ref. Interval
PHYSICAL EXAMINATION			
VOLUME	25	mL	
COLOUR	Pale Yellow		
APPEARANCE	Clear		
PH	5.0		5.0-8.0
SPECIFIC GRAVITY	1.030		1.005-1.030
CHEMICAL EXAMINATION			
PROTEIN (Method:Protein Error of pH Indicator)	Absent		Absent
GLUCOSE (Method:GOD-POD)	Absent		Absent
KETONE BODIES (Method:Nitroprusside method/ Rothera's test)	Absent		Absent
BILIRUBIN (Method:DIAZO/FOUCHET'S TEST)	Negative		Negative
BILE SALT (Method:Hay's sulfur test)	Absent		Absent
NITRITE (Method:Griess method)	Negative		Negative
UROBILINOGEN (Method:Azo coupling method)	Normal		
LEUKOCYTE ESTERASE (Method:Leukocyte Esterase activity)	Negative		Negative
BLOOD (Method:Peroxidase Reaction)	Negative		Negative
MICROSCOPIC EXAMINATION			

UNITED HOSPITAL
Care Par Excellence

ilac-MRA

DEPARTMENT OF LABORATORY MEDICINE

Patient Name	: Mr. SWAMY MEENUGA VANNUR	Order No	: 1000079151
UHID	: UHJA23021040	Registered On	: 23/03/2024 10:15:21 AM
Age/Sex	: 34/Years Male	Collected On	: 23/03/2024 10:45:30 AM
Ward / Bed No	:	Reported On	: 23/03/2024 05:14:22 PM
Reference	: Dr. Preventive Health Check Up	Bill No	: OPBJA230026035
Station	: At Hospital	Mobile No	: 9618643686
Payer Name	: Mediwheel	Report Status	: Final Report

Test Name	Result	Unit	Bio. Ref. Interval
EPITHELIAL CELLS	2-4	/HPF	0-5
PUS CELLS	2-4	/HPF	0-5
RBCs	Nil	/HPF	0-2
CASTS	Nil	/LPF	
CRYSTALS	Nil		
OTHERS	NA		
URINE SUGAR, FASTING (Method:GOD-POD)	Absent		

Verified By
NAGARATNA

---End of Report---

Dr. Shobha Emmanuel
MBBS, M.D(Pathology)
CONSULTANT PATHOLOGIST
KMC:66136

*NABL renewal under process.

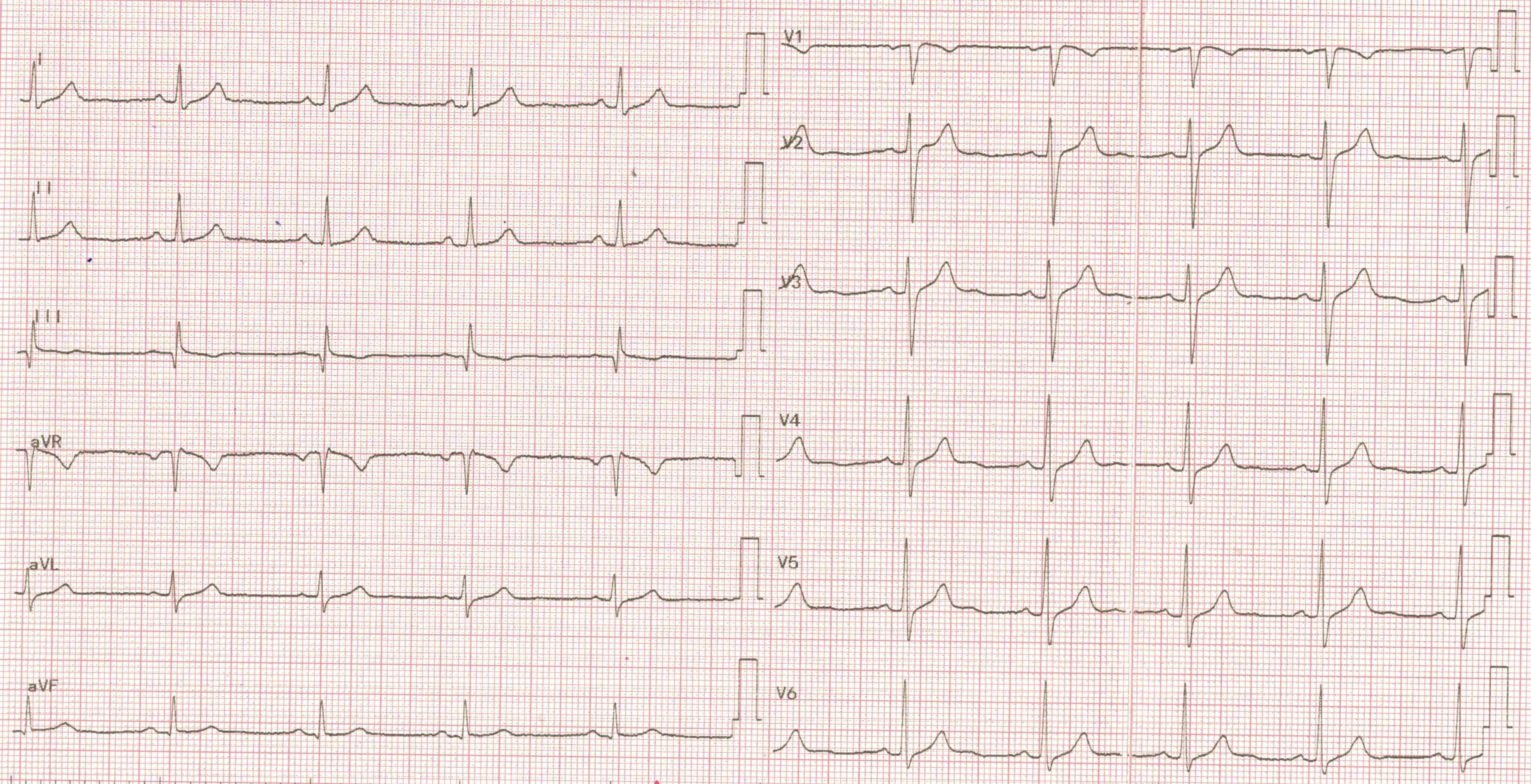

Sex:M
cm kg
Birth date:
/ mmHg
years
Medication:
Symptoms:
History:
Vent. rate 62 bpm
PR int 160 ms
QRS dur 94 ms
QT/QTc(E) int 380/ 386 ms
P/QRS/T axis 42/ 50/ 23 °
RV5/SV1 amp 1.34/ 0.71 mV
RV5+SV1 amp 2.05 mV
1100 Sinus rhythm
9110 ** normal ECG **
Unconfirmed Report
Reviewed by:
Mr. Swamy meenugara
34 M
10 mm/mV 25 mm/s Filter: H50 D 35 Hz
10 mm/mV
I
II
III
aVR
aVL
aVF
V1
V2
V3
V4
V5
V6
2350K 03-08 07-01 Dept.:
Exam: UNITED HOSPITAL
Part No.2.157017M
CE 0123
M.BD
SCHILLER

Patient name :	Mr. SWAMY MEENUGA VANNUR	Date :	23/03/24
Age :	34 years GENDER: MALE	Patient ID :	21040
Ref by :	DR. CMO	OP/IP :	HEALTH CHECK

2D- ECHOCARDIOGRAPHY

M – MODE AND DOPPLER MEASUREMENTS

(c.m)	(c.m)	(cm/sec)		
AO : 2.9 (2.5-3.7)	LVIDD : 4.6 (3.5-5.5)	MV EV : 74.2	AV : 61.3	MR : NORMAL
LA : 3.1 (1.9-4.0)	LVIDS : 2.9 (2.4-4.2)	AV : 95.6		AR : NORMAL
RA : 2.2 (<4.4)	IVSD : 1.0 (0.6-1.1)	PV.: 100		PR : NORMAL
RV : 2.0 (<3.5)	IVSS : 1.1 (0.9-1.2)	TV EV : ------	AV : ------	TR : NORMAL
TAPSE: 1.7 (>1.6)	LVPWD : 1.1 (0.6-1.1)	Diastolic Function : NO LVDD		
	LVPWS : 1.2 (0.9-1.2)			
	EF : 60%			

DESCRIPTIVE FINDINGS

Left Ventricle	: NORMAL
Right Ventricle	: NORMAL
Left Atrium	: NORMAL
Right Atrium	: NORMAL
Wall motion analysis	: NO RWMA
Mitral Valve	: NORMAL
Aortic Valve	:NORMAL
Tricuspid Valve	: NORMAL
Pulmonary Valve	: NORMAL
IAS	: INTACT
IVS	: INTACT
Pericardium	: NORMAL
Other Findings	: IVC NORMAL

IMPRESSION :

NORMAL CHAMBER DIMENSIONS
NORMAL LV SYSTOLIC FUNCTION EF : 60%
NORMAL LV DIASTOLIC FUNCTION
NO PULMONARY HYPERTENSION
NO REGIONAL WALL MOTION ABNORMALITIES
NO CLOTS/ PERICARDIAL EFFUSION /VEGETATION

DR.RAHUL PATIL
CONSULTANT CARDIOLOGIST

NABH NABL No.1

UNITED HOSPITAL
Care Par Excellence
Jayanagar, Bangalore

DEPARTMENT OF RADIODIAGNOSIS

Name	Swamy Meenuga Vannur	Date	23/03/24
Age	34 years	Hospital ID	UHJA23021040
Sex	Male	Ref.	Healthcheck

ULTRASOUND ABDOMEN AND PELVIS

FINDINGS:

Liver is normal in size and echopattern. No intra or extra hepatic biliary duct dilatation. No focal lesions. **Portal vein** is normal in caliber. **CBD** is not dilated.

Gall bladder is normal without evidence of calculi, wall thickening or pericholecystic fluid.

Pancreas - Visualized part of the pancreatic head and body appears normal in size, contour and echogenicity. Rest of the pancreas is obscured by bowel gas.

Spleen is normal in size, shape, contour and echopattern. No focal lesion.

Right Kidney is normal in size (9.2 x 3.6 cms), position, shape and echopattern. Corticomedullary differentiation is maintained. No calculus or hydronephrosis.
Left Kidney is normal in size (10.6 x 3.9 cms), position, shape and echopattern. Corticomedullary differentiation is maintained. No evidence of hydronephrosis. ***There is a interpolar calyceal calculus measuring 2 mm.***

Retroperitoneum - Visualized aorta appeared normal. No obvious enlarged para-aortic nodes.

Urinary Bladder is distended, normal in contour and wall thickness. No evidence of calculi, mass or mural lesion.

Prostate is normal in echopattern and size, measures ~ 10.6 cc.

No ascites or pleural effusion. Appendix could not be localized. No RIF probe tenderness.

IMPRESSION:

- **Tiny left renal calculus.**
- **No other definite sonological abnormality detected.**

Disclaimer : *Ultrasound is not sensitive in picking up small renal and ureteric stones. It should also be understood that normal renal structures like renal sinus fat could mimic renal stones on ultrasound. CT KUB is the investigation of choice for renal / ureteric calculi.*

Dr. Elluru Santosh Kumar
Consultant Radiologist

NABH NABL No.1

DEPARTMENT OF RADIODIAGNOSIS

Name	Swamy Meenuga Vannur	**Date**	23/03/24
Age	34 years	**Hospital ID**	UHJA23021040
Sex	Male	**Ref.**	Healthcheck

RADIOGRAPH OF THE CHEST (PA – VIEW)

FINDINGS:

Bilateral lung fields are normal.

Bilateral costo-phrenic angles are normal.

Cardia and mediastinal contours are normal.

The bony thorax is grossly normal.

IMPRESSION:

- **No radiographic abnormality.**

Dr. Elluru Santosh Kumar
Consultant Radiologist