

**Name :** Mr. BHUPATHI  
**Age:** 32 Y  
**Sex:** M  
**Address :** MYSORE  
**Plan :** ARCOFEMI MEDIWHEEL MALE AHC CREDIT PAN INDIA OP AGREEMENT

UHID:CMYS.0000060173



OP Number:CMYSOPV123747  
 Bill No :CMYS-OCR-22769  
 Date : 23.03.2024 07:49

| Sno           | Service Type/ServiceName   | Department |
|---------------|--|------------|
| 1             | ARCOFEMI - MEDIWHEEL - FULL BODY ANNUAL PLUS MALE - 2D ECHO - PAN INDIA - FY2324 |            |
| <del>1</del>  | <del>GAMMA GLUTAMYL TRANSFERASE (GGT)</del>                                      |            |
| <del>2</del>  | <del>2D ECHO</del>   |            |
| <del>3</del>  | <del>LIVER FUNCTION TEST (LFT)</del>   |            |
| <del>4</del>  | <del>GLUCOSE, FASTING</del>  |            |
| <del>5</del>  | <del>HEMOGRAM + PERIPHERAL SMEAR</del>   | HC-166     |
| <del>6</del>  | <del>DIET CONSULTATION</del> → P   |            |
| <del>7</del>  | <del>COMPLETE URINE EXAMINATION</del>  | Wb 271     |
| <del>8</del>  | <del>URINE GLUCOSE(POST PRANDIAL)</del>  | 100/70     |
| <del>9</del>  | <del>PERIPHERAL SMEAR</del>  |            |
| <del>10</del> | <del>ECG</del>   |            |
| <del>11</del> | <del>RENAL PROFILE/RENAL FUNCTION TEST (RFT/KFT)</del>                           |            |
| <del>12</del> | <del>DENTAL CONSULTATION</del>   |            |
| <del>13</del> | <del>GLUCOSE, POST PRANDIAL (PP), 2 HOURS (POST MEAL)</del>                      |            |
| <del>14</del> | <del>URINE GLUCOSE(FASTING)</del>  |            |
| <del>15</del> | <del>HbA1c, GLYCATED HEMOGLOBIN</del>  |            |
| <del>16</del> | <del>X-RAY CHEST PA</del>  |            |
| <del>17</del> | <del>ENT CONSULTATION</del> → P  |            |
| <del>18</del> | <del>FITNESS BY GENERAL PHYSICIAN</del> → P                                      |            |
| <del>19</del> | <del>BLOOD GROUP ABO AND RH FACTOR</del>   |            |
| <del>20</del> | <del>LIPID PROFILE</del>   |            |
| <del>21</del> | <del>BODY MASS INDEX (BMI)</del>   |            |
| <del>22</del> | <del>OPHTHAL BY GENERAL PHYSICIAN</del>  |            |
| <del>23</del> | <del>ULTRASOUND - WHOLE ABDOMEN</del> → P  |            |
| <del>24</del> | <del>THYROID PROFILE (TOTAL T3, TOTAL T4, TSH)</del>                             |            |

## CERTIFICATE OF MEDICAL FITNESS

This is to certify that I have conducted the clinical examination

of BHUPATHI on 23/03/2024

After reviewing the medical history and on clinical examination it has been found that he/she is

|  | Tick                                |
|--|-------------------------------------|
| <ul style="list-style-type: none"> <li>• Medically Fit</li> </ul>  | <input checked="" type="checkbox"/> |
| <ul style="list-style-type: none"> <li>• Fit with restrictions/recommendations</li> </ul> <p>Though following restrictions have been revealed, in my opinion, these are not impediments to the job.</p> <p>1.....</p> <p>2.....</p> <p>3.....</p> <p>However the employee should follow the advice/medication that has been communicated to him/her.</p> <p>Review after _____</p> | <input type="checkbox"/>            |
| <ul style="list-style-type: none"> <li>• Currently Unfit.</li> </ul> <p>Review after _____ recommended</p>   | <input type="checkbox"/>            |
| <ul style="list-style-type: none"> <li>• Unfit</li> </ul>  | <input type="checkbox"/>            |

  
 Dr. Ravichethan Kumar  
 Medical Officer  
 The Apollo Clinic, Mysore  
M.D., MD (General Medicine), KMC Reg. - E2085  
 Apollo Clinic, K.D. Road, Mysore.

**Apollo Health and Lifestyle Limited**

CIN: UMS110TG2000PLC11SR19  
 Regd Office: 1, 10, 62, Avinaka Rajgurunatha Chavara, 5th Floor, 2nd Stage, Apollo Road, Mysore  
 Ph: No: 0824 4904 7777 Fax: No: 4904 7744 | Email ID: enquiry@apollohl.com | www.apollohl.com

**APOLLO CLINICS NETWORK KARNATAKA**  
 Bangalore | Belavanehalli | Bellandur | Electronic City | Fraser Town | MSR Layout | Indira Nagar | JP Nagar | Kundalahalli |  
 Koramangala | Sarjapur Road | Mysore (VV Mahalla)  
 Online appointments: www.apolloclinic.com

*This certificate is not meant for medico-legal purposes*

**Apollo Clinic**

# 23, 1st Floor AN APPOINTMENT

Kalidasa Road **1860 500 7788**  
 Ph : 0821

Date : 23-03-2024  
MR NO : CMYS.0000060173  
Name : Mr. BHUPATHI  
Age/ Gender : 32 Y / Male

Department : GENERAL  
Doctor :  
Registration No :  
Qualification :

Consultation Timing: 07:49

|              |             |        |                |
|--------------|-------------|--------|----------------|
| Height : 166 | Weight : 71 | BMI :  | Waist Circum : |
| Temp :       | Pulse :     | Resp : | B.P : 100/70   |

General Examination /  
Allergies History

Clinical Diagnosis & Management Plan

Annual Health check up

No Complaints

O/E as per

CLs


AS

P. / m

Cons. Cervix and ant

Ad  
Life style modify

Follow up date :



Doctor Signature

Dr. Ravi Chethan Kumar  
M.D.B.S., MD (General Medicine)  
KMC Reg. No. 82089  
Apollo Clinic, K.D. Road, Mysore.

Date : 23-03-2024  
MR NO : CMYS.0000060173

Department : GENERAL  
Doctor : ENT

Name : Mr. BHUPATHI  
Age/ Gender : 32 Y / Male

Registration No :  
Qualification :

Consultation Timing: 07:49

|              |                |        |                |
|--------------|----------------|--------|----------------|
| Height : 166 | Weight : 71 kg | BMI :  | Waist Circum : |
| Temp :       | Pulse :        | Resp : | B.P : 100 / 70 |

General Examination /  
Allergies History

Clinical Diagnosis & Management Plan

ENT Examination

Ears - OK in hearing.  
nose ↑  
throat - NAD.



Follow up date :

Doctor Signature

Date : 23-03-2024  
MR NO : CMYS.0000060173

Department : GENERAL  
Doctor : Dewtd

Name : Mr. BHUPATHI

Registration No :

Age/ Gender : 32 Y / Male

Qualification :

Consultation Timing: 07:49

|              |             |        |                |
|--------------|-------------|--------|----------------|
| Height : 166 | Weight : 71 | BMI :  | Waist Circum : |
| Temp :       | Pulse :     | Resp : | B.P : 100/70   |

General Examination /  
Allergies History

Clinical Diagnosis & Management Plan

O/G

CAR + ST +

ADV: oral prophylaxis

I Ellis class II # H/O bleus Ry

ADV: ortho intervention

Follow up date :

  
Doctor Signature

Date : 23-03-2024  
MR NO : CMYS.0000060173

Department : GENERAL (Ophthal)  
Doctor :

Name : Mr. BHUPATHI

Registration No :

Age/ Gender : 32 Y / Male

Qualification :

Consultation Timing: 07:49

|              |                |               |                |
|--------------|----------------|---------------|----------------|
| Height : 166 | Weight : 71    | BMI :         | Waist Circum : |
| Temp : (N)   | Pulse : 90/min | Resp : 20/min | B.P : 100/70   |

General Examination /  
Allergies History

- NO -

Clinical Diagnosis & Management Plan

NOT used to wear spectacle.

No fresh complaints

No H/o T2 DM / HTN.

|          |     |     |
|----------|-----|-----|
| vision   | (R) | (L) |
| Far      | 6/6 | 6/6 |
| Near     | N6  | N6  |
| Colours. |     |     |

Not affected  
**Apollo Clinic**  
# 23, 1st Floor,  
Kalidasa Road, Mysore - 02  
Ph : 0821-400040/41

Follow up date :

Doctor Signature  
*[Signature]*

Regular Eye checks



Date : 23-03-2024  
 MR NO : CMYS.0000060173

Department : GENERAL Dietetics  
 Doctor : Madhava. B.P

Name : Mr. BHUPATHI  
 Age/ Gender : 32 Y / Male

Registration No :  
 Qualification : M.Sc Nutrition & Dietetics  
 PhD<sup>†</sup>

Consultation Timing: 07:49

|             |            |                           |                    |
|-------------|------------|---------------------------|--------------------|
| Height: 166 | Weight: 71 | BMI: 26 kg/m <sup>2</sup> | Waist Circum: 96cm |
| Temp:       | Pulse:     | Resp:                     | B.P: 100/70        |

General Examination / Allergies History

HDL - 36  
 NON HDL - 189.  
 LDL - 118.58

Clinical Diagnosis & Management Plan

→ Advised low calorie, high protein diet with fiber rich.  
 → Dietary guideline chart is given.

Follow up date :

**Apollo Clinic**  
 # 23, 1st Floor  
 Kalidasa Rd, Mysore - 02  
 Ph : 0821-4006040/41  
 Doctor Signature:   
 B.P  
 23/3/2024

ID: 60173  
MR BHUPATHI  
Male 32Years  
166cm 71kg 100/70 mmHg

23-03-2024 09:24:15 AM

CLINIC  
# 23, 1st Floor,  
Kalidasa Road, Mysore - 02  
Ph : 0821-4006040/41

Diagnosis Information:

Unconfirmed Report.

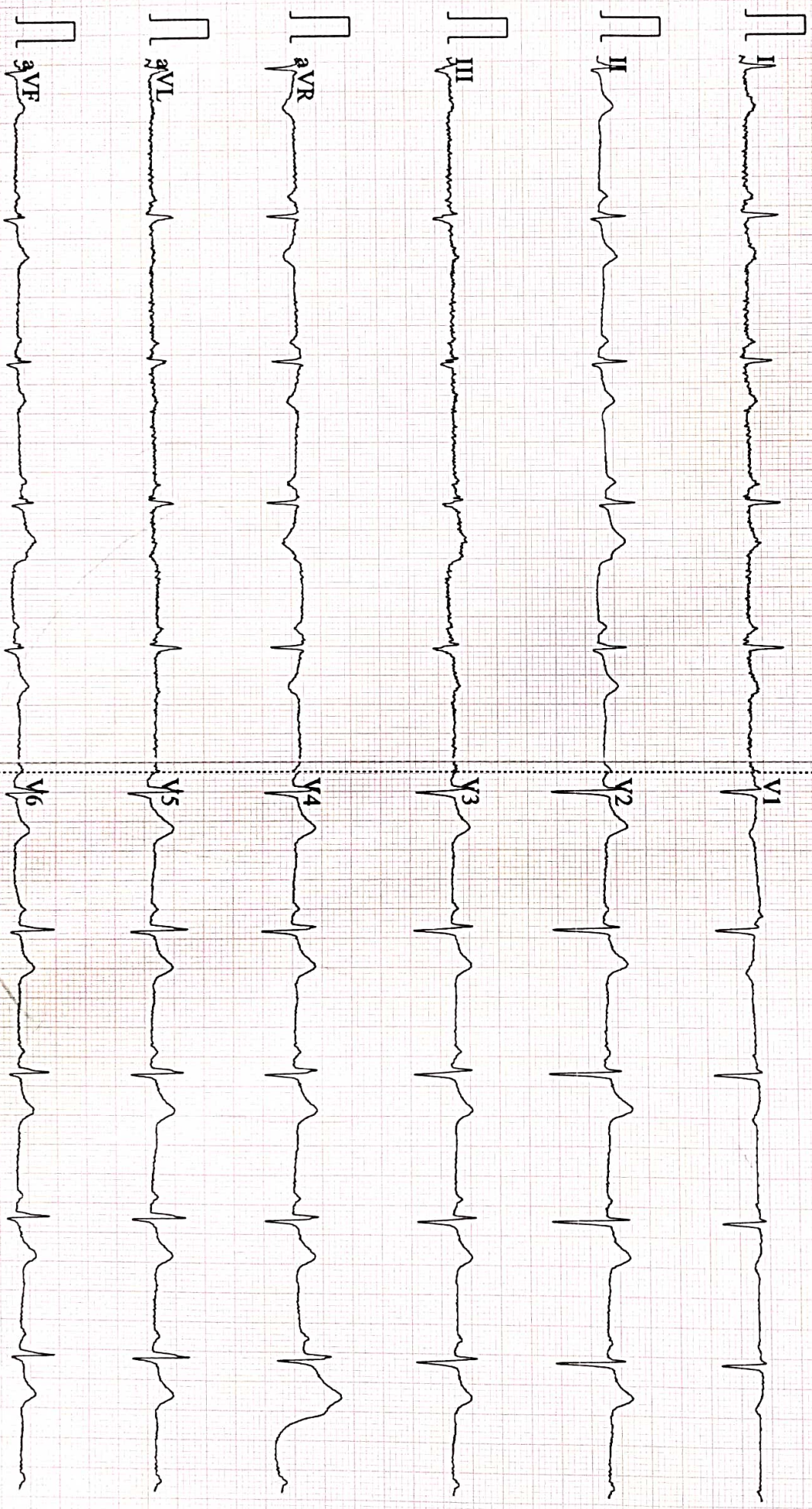



Patient Name : Mr. BHUPATHI  
UHID : CMYS.0000060173  
Reported on : 23-03-2024 15:02  
Adm/Consult Doctor :

Age : 32 Y M  
OP Visit No : CMYSOPV123747  
Printed on : 23-03-2024 15:02  
Ref Doctor : SELF

**DEPARTMENT OF RADIOLOGY**

**X-RAY CHEST PA**

Both lung fields and hila are normal .

No obvious active pleuro-parenchymal lesion seen .

Both costophrenic and cardiophrenic angles are clear .

Both diaphragms are normal in position and contour .

Thoracic wall and soft tissues appear normal.

**IMPRESSION :NORMAL STUDY .**

Printed on:23-03-2024 15:02

---End of the Report---

  
**Dr. CHETAN HOLEPPAGOL**  
**MBBS, DNB(RADIO DIAGNOSIS)**

Radiology

**Apollo Health and Lifestyle Limited**

ICIN: URS11DTG2000PLC115819  
Regd. Office: 1, 1D 6D 62, Ashoka Raghupathi Chambers, 5th Floor, Begumpet, Hyderabad, Telangana - 500 016  
Ph. No: (91) 4904 7777 Fax No: 4904 7744 | Email: enquiry@apollohl.com | www.apollohl.com

**APOLLO CLINICS NETWORK KARNATAKA**

Bangalore: Basavanagudi | Bellandur | Electronic City | Fraser Town | HSR Layout | Indira Nagar | JP Nagar | Kundalahalli |  
Koramangala | Sarjapur Road | Mysore: (VV Mahalla)

Online appointments: www.apolloclinic.com

TO BOOK AN APPOINTMENT

**1860 500 7788**

|   |                  |                        |
|---|------------------|------------------------|
| Patient Name: Mr. BHUPATHI                    | Date: 23.03.2024 | Referring Doctor: Self |
| Age / Sex : 32yrs /Male                       | UHID :060173     |                        |
| <b>ULTRASONOGRAPHY – ABDOMEN &amp; PELVIS</b> |                  |                        |

**LIVER:** It is normal in size, outline and echotexture. No focal lesions seen. IHBR are not dilated. CBD and Portal vein are normal.

**GALL BLADDER:** It is distended and normal. No evidence of calculi.

**SPLEEN:** It is normal in size, outline and echopattern. No e/o focal lesions.

**PANCREAS:** It is normal in size, outline and echopattern.

**RIGHT KIDNEY:** It measures 9.1x3.7cm with parenchymal thickness of 1.1 cm. It is normal in size, outline and echotexture. No e/o calculus or hydronephrosis seen.

**LEFT KIDNEY:** It measures 10.5x5.6cm with parenchymal thickness of 1.2 cm. It is normal in size, outline and echotexture. No e/o calculus or hydronephrosis seen.

**URINARY BLADDER:** It is well distended. The UB wall is normal. No e/o calculi.

**PROSTATE:** It is normal in size, outline and echotexture.

No e/o free fluid in the abdomen.

**IMPRESSION: NORMAL STUDY.**



**Dr. Chetan H, DNB**  
Consultant Radiologist.

**Apollo Health and Lifestyle Limited**

(CIN: U85110TG2000PLC115819)

Regd Office: 11D No 62, Ashoka Raghupathi Chambers, 5th Floor, Begumpet, Hyderabad, Telangana - 500 016

Ph. No: (040) 4904 7777 Fax No: 4904 7744 | Email ID: enquiry@apollohi.com | www.apollohi.com

**APOLLO CLINICS NETWORK KARNATAKA**

Bangalore | Beavanegudi | Bellandur | Electronic City | Fraser Town | MSR Layout | Indira Nagar | JP Nagar | Kundalahalli | Kuvempunagar | Sarjapur Road | Mysore (VV Mohalla)

Online appointments: [www.apolloclinic.com](http://www.apolloclinic.com)

TO BOOK AN APPOINTMENT

 **1860 500 7788**

Patient's Name : Mr.Bhoopathi

Age & sex :32 Yrs /Male

Date : 23.03.2024

UHID No :

## 2D ECHOCARDIOGRAPHY STUDY

### Impression:

- Normal chamber volumes
- Normal left ventricular function. EF 64%
- No regional wall motion abnormality
- Normal valves
- No clots. No pericardial effusion

### Findings

|                  |        |
|------------------|--------|
| Left Ventricle:  | Normal |
| Right Ventricle  | Normal |
| Left Atrium      | Normal |
| Right Atrium     | Normal |
| Aorta            | Normal |
| Pulmonary Artery | Normal |
| IAS              | Intact |
| IVS              | Intact |
| Valves           | Normal |
| Pericardium      | Normal |
| Doppler          | Normal |

Apollo Health and Lifestyle Limited  
**Dr. C.B. KESHAVAMURTHY MD, DM, DNB**  
**CONSULTANT CARDIOLOGIST**

Chambur, 5th Floor, Begumpet, Hyderabad, Telangana - 500 016  
Apollo Hospitals Private Limited, Apollo Clinic, Apollo Pharmacy, Apollo Diagnostics, Apollo IVF, Apollo Cancer Care, Apollo Eye Care, Apollo Fertility, Apollo Heart, Apollo Kidney, Apollo Liver, Apollo Lung, Apollo Neurology, Apollo Oncology, Apollo Orthopedics, Apollo Pediatrics, Apollo Skin, Apollo Spine, Apollo Urology, Apollo Women's Health

APOLLO CLINICS NETWORK BARNATARU  
Bangalore | Bengaluru | Bellary | Electronic City | Fraser Town | HSR Layout | Indira Nagar | JP Nagar | Kundalahalli |  
K. S. Narayana Hospital Road | Mysore | V V Mohalla

Online appointments: www.apollohospitals.com

TO BOOK AN APPOINTMENT

**1860 500 7788**

Patient's Name : Mr. Bhospathi

Date : 21.03.2024

Age & sex : 37 Yrs / Male

UHID No :

Measurements

|      |      |    |
|------|------|----|
| AO   | 2.52 | cm |
| LA   | 3.02 | cm |
| RV   | 2.00 | cm |
| LVIM | 4.38 | cm |
| LVIM | 2.86 | cm |
| IVNJ | 0.92 | cm |
| IVN  | 1.11 | cm |
| PWJ  | 0.89 | cm |
| PW   | 1.29 | cm |
| EF   | 64.0 | %  |
| FS   | 33.0 | %  |

Doppler

| MV           | TV           | AV               | PV               |
|--------------|--------------|------------------|------------------|
| E : 0.86 m/s | E : 0.47 m/s | V max : 1.04 m/s | V max : 0.71 m/s |
| A : 0.61 m/s | A : 0.30 m/s |                  |                  |
| MR Nil       | TR Nil       | AR Nil           | PR Nil           |

Dr. C.B. KESHAVAMURTHY MD, DM, DNB  
CONSULTANT CARDIOLOGIST