

DEPT. OF APOLLO HEALTH CHECK



CASE RECORD

AHJN.0000148986  
MR. SANTOSH KUMAR  
Age: 39 Year(s) Year(s)/Male  
21 Mar 2023 8:56:20 AM

Age :

Sex : M/F

UHID :



Physical Examination

General :

Build

Height

167.2 cm

Weight

76.8 kg

BMI :

Anaemia

Icterus

Cyanosis

Clubbing

Oedema

Glands

HEAD & NECK :

ENT :

CVS :

Heart Rate & Rhythm

69 bpm

B.P. : Supine

131/79

Sitting

Standing SpO2 99%

Chest shape

mmHg

Echo

Screening Report

Heart Sounds

Normal

LV systolic function

Murmurs

NO ROMA -

EF 60%

Thrills

RVSP - 26 + RAP.

RS :

Rate & Type

Breath Sounds

## YOUR CLINICAL TEST RESULTS

**Mr. SANTOSH KUMAR**

MALE / 39 Yrs / AHJN.0000146965 / AHBHC119792

2022 MEDIWHEEL FULL BODY HEALTH CHECK UP MALE BELOW 40 YEARS

Date : 21/03/2023

### HEMOGRAM

Test Name	Result	Unit	Level	Range
Hemoglobin :Oxyhemoglobin method(Photometric measurement)	14.4	g/dL	●	13-17
RBC Count (Impedance)	4.89	x(10) <sup>12</sup> /l	●	4.5 - 5.5
Packed cell volume (Calculated)	42	%	●	40 - 50
MCV (Derived from RBC histogram)	85	fl	●	83 - 101
MCH (Calculated)	30	pg	●	27 - 32
RDW (Calculated)	13.8	%	●	11.60-14.00
MCHC (Calculated)	35 *	g/dl	●	31.5 - 34.5
Platelet Count (Impedance)	262	x(10) <sup>9</sup> /l	●	150 - 450
WBC Count (Impedance)	6.3	x(10) <sup>9</sup> /l	●	4 - 11
Neutrophils	47	%	●	40 - 80
Lymphocytes	43 *	%	●	8.6 -23.8
Monocytes	5	%	●	2 - 10
Monocytes	5	%	●	2 - 10
Eosinophils	5	%	●	1 - 6
Basophils	0	%	●	0 - 2
ERYTHROCYTE SEDIMENTATION RATE (ESR) (Teflon Capillary Photometry)	16 *	mm/1st hr	●	Adult Male- 0 - 10

### URINE ROUTINE (CUE)

Test Name	Result	Unit	Level	Range
Color :	Yellow			Yellow
Appearance	Clear			Clear
Volume :	30	ml		
pH	6.0			

● Within Normal Range    ● Boderline High/Low    ● Outside Range

## YOUR CLINICAL TEST RESULTS

**Mr. SANTOSH KUMAR**

MALE / 39 Yrs / AHJN.0000146965 / AHBHC119792

2022 MEDIWHEEL FULL BODY HEALTH CHECK UP MALE BELOW 40 YEARS

Date : 21/03/2023

Specific Gravity	<=1.005			1.016 - 1.022
Protein :	NEGATIVE			NEGATIVE
Glucose:	NEGATIVE			NEGATIVE
Ketone	NEGATIVE			NEGATIVE
Bile Salts :	NEGATIVE			NEGATIVE
Bile Pigments:	NEGATIVE			NEGATIVE
Urobilinogen	0.2	E.U./dL	●	0.2 - 1.0
Blood :	NEGATIVE			NEGATIVE
Nitrate:	NEGATIVE			NEGATIVE
Leucocyte Esterases	NEGATIVE			NEGATIVE
RBC	Nil	Cells/hpf		0 - 2
Pus Cells	1-2 /h.p.f	/HPF		0 - 5
Epithelial Cells	Occasional			Occasional - Few

### BLOOD GROUPING AND TYPING (ABO and Rh)

Test Name	Result	Unit	Level	Range
Blood Group:	O			
Rh (D) Type:	POSITIVE			
Method:	COLUMN AGGLUTINATION			

### LIVER FUNCTION TEST (PACKAGE)

Test Name	Result	Unit	Level	Range
ALT(SGPT) - SERUM	22	U/L	●	<= 50
GLOBULIN - SERUM - CALCULATED	2.7	g/dL	●	Adult 2.0 - 4.0
ALBUMIN:GLOBULIN (RATIO) - CALCULATED	1.7		●	0.8 - 2.0
ALBUMIN - SERUM	4.5	g/dL	●	Adult- 3.5-5.2
ALKALINE PHOSPHATASE -	77	U/L	●	Adult: 30 - 120
	● Within Normal Range	● Boderline High/Low	● Outside Range	

## YOUR CLINICAL TEST RESULTS

**Mr. SANTOSH KUMAR**

MALE / 39 Yrs / AHJN.0000146965 / AHBHC119792

2022 MEDIWHEEL FULL BODY HEALTH CHECK UP MALE BELOW 40 YEARS

Date : 21/03/2023

Test Name	Result	Unit	Level	Range
SERUM AST (SGOT) - SERUM	20	U/L	●	<= 50
BILIRUBIN, TOTAL - SERUM	1.08	mg/dL	●	0.30-1.20

### NEPHROLOGY RENAL PROFILE (RANDOM)

Test Name	Result	Unit	Level	Range
CHLORIDE - SERUM	102	mmol/L	●	98 - 107

### LIPID PROFILE TEST (PACKAGE)

Test Name	Result	Unit	Level	Range
Total Cholesterol	174	mg/dL	●	"Desirable : <200 Borderline : 200 – 239 High Risk : >239 "

### NEPHROLOGY RENAL PROFILE (RANDOM)

Test Name	Result	Unit	Level	Range
CREATININE - SERUM	1.09	mg/dL	●	Male : 0.9 -1.3

### LIVER FUNCTION TEST (PACKAGE)

Test Name	Result	Unit	Level	Range
GGTP: GAMMA GLUTAMYL TRANSPEPTIDASE - SERUM	17	U/L	●	<= 55

### GLUCOSE - SERUM / PLASMA (FASTING)

Test Name	Result	Unit	Level	Range
Glucose - Plasma (Fasting)	88	mg/dL	●	"Non-Diabetic :<= 100 Impaired Fasting Glucose:100-125 Diabetic :>= 126 "

### GLUCOSE - SERUM / PLASMA (POST PRANDIAL)

Test Name	Result	Unit	Level	Range
Glucose - Plasma (POST PRANDIAL)	66	mg/dL	●	"Non-Diabetic :<=140 Impaired Glucose Tolerance : 140-199 Diabetic :>=200 "

### GLYCATED HEMOGLOBIN (HBA1C) - WHOLE BLOOD

● Within Normal Range    ● Boderline High/Low    ● Outside Range

## YOUR CLINICAL TEST RESULTS

**Mr. SANTOSH KUMAR**

MALE / 39 Yrs / AHJN.0000146965 / AHBHC119792

2022 MEDIWHEEL FULL BODY HEALTH CHECK UP MALE BELOW 40 YEARS

Date : 21/03/2023

Test Name	Result	Unit	Level	Range
Glycosylated Hemoglobin (HbA1c)	5.9	%	●	"NON-DIABETICS<=5.6PRE-DIABETIC: 5.7-6.4DIABETIC>=6.5"
<b>LIPID PROFILE TEST (PACKAGE)</b>				
HDL CHOLESTEROL - SERUM	41	mg/dL	●	"Low : <40High: >59"
LDL Cholesterol (Direct LDL)	118 *	mg/dL	●	"Optimal : <100Near/Above Optimal: 100 – 129Borderline High: 130 – 159High: 160 – 189Very High: > 189"
<b>NEPHROLOGY RENAL PROFILE (RANDOM)</b>				
POTASSIUM - SERUM	4.4	mmol/L	●	3.5-5.1
<b>LIVER FUNCTION TEST (PACKAGE)</b>				
PROTEIN TOTAL - SERUM	7.2	g/dL	●	ADULT: 6.0 - 8.5
<b>NEPHROLOGY RENAL PROFILE (RANDOM)</b>				
SODIUM - SERUM	138	mmol/L	●	135 - 145
<b>THYROID PROFILE - I(T3,T4 AND TSH)</b>				
TOTAL T3: TRI IODOTHYRONINE - SERUM	139.51	ng/dL	●	Adults: 87 - 178
TOTAL T4: THYROXINE - SERUM	9.3	µg/dL	●	5.93 - 13.29
<b>LIPID PROFILE TEST (PACKAGE)</b>				
Triglycerides - Serum	101	mg/dL	●	"Normal: < 150Borderline High: 150 – 199High: 200 – 499Very High: > 499"

● Within Normal Range    ● Boderline High/Low    ● Outside Range

## YOUR CLINICAL TEST RESULTS

**Mr. SANTOSH KUMAR**

MALE / 39 Yrs / AHJN.0000146965 / AHBHC119792

2022 MEDIWHEEL FULL BODY HEALTH CHECK UP MALE BELOW 40 YEARS

Date: 21/03/2023

TOTAL CHOLESTEROL/HDL CHOLESTEROL RATIO(Calculated) 4.2 ● < 5.0

### THYROID PROFILE - I(T3,T4 AND TSH)

Test Name	Result	Unit	Level	Range
THYROID STIMULATING HORMONE [TSH]	1.18	μIU/mL	●	0.34 - 5.6

### NEPHROLOGY RENAL PROFILE (RANDOM)

Test Name	Result	Unit	Level	Range
UREA - SERUM	17	mg/dL	●	15 - 45
URIC ACID - SERUM	6.1	mg/dL	●	Adult Male: 3.0 - 7.0

### LIPID PROFILE TEST (PACKAGE)

Test Name	Result	Unit	Level	Range
VLDL CHOLESTEROL - SERUM	20	mg/dl	●	Desirable: <30

### LIVER FUNCTION TEST (PACKAGE)

Test Name	Result	Unit	Level	Range
BILIRUBIN DIRECT - SERUM	0.16	mg/dL	●	upto 0.4
BILIRUBIN INDIRECT - SERUM - CALCULATED	0.92	mg/dL	●	0.1 - 1.0

### NEPHROLOGY RENAL PROFILE (RANDOM)

Test Name	Result	Unit	Level	Range
BICARBONATE (HCO <sub>3</sub> ) - SERUM	30		●	Healthy Adults: 22 - 29

### ECHO/TMT - OPTIONAL

STRESS TEST NEGATIVE FOR INDUCIBLE ISCHEMIA



Within Normal Range



Boderline High/Low



Outside Range

## YOUR CLINICAL TEST RESULTS

**Mr. SANTOSH KUMAR**

MALE / 39 Yrs / AHJN.0000146965 / AHBHC119792

2022 MEDIWHEEL FULL BODY HEALTH CHECK UP MALE BELOW 40 YEARS

Date : 21/03/2023

INVESTIGATIONS NOT DONE / NOT YET REPORTED / NOT PART OF PACKAGE (LAB, RADIOLOGY & CARDIOLOGY)

**Haematology**

STOOL ROUTINE

**Biochemistry**

GLUCOSE - SERUM / PLASMA (RANDOM)

**Ultrasound Radiology**

ULTRASOUND - WHOLE ABDOMEN

**CARDIOLOGY**

ECG

**X Ray**

X-RAY CHEST PA

● Within Normal Range

● Boderline High/Low

● Outside Range



AH-QF-RD-04

**DEPARTMENT OF RADIOLOGY**

Patient's Details :	Mr. SANTOSH KUMAR	M	039Y
UHID :	AHJN.0000146965	Ward/Bed No. :	AHC / AHC
I.P.No./Bill No. :	AHBHC119792	Scanned on :	21-Mar-2023 11:30
Accession Number :	10601.123033266	Reported On :	21-Mar-2023 12:37:58
Referring Doctor :	null		

**X-RAY CHEST PA VIEW**

Clinical information health check up  
Lung fields appear clear bilaterally with normal bronchovascular markings.  
Cardiac silhouette and cardiothoracic ratio appear normal.  
Costophrenic angles appear normal on both sides.  
Domes of the diaphragm appear normal.  
Underlying bony and soft tissue shadows appear normal.

=====

**IMPRESSION:**

No definite abnormality noted on the chest radiograph.

- Suggested clinical and other investigation correlation.

Dr sam k George  
Resident

---END OF THE REPORT---

N.B. : This is only a professional opinion and not the final diagnosis. Radiological investigations are subject to variations due to technical limitations. Hence, correlation with clinical findings and other investigations should be carried out to know true nature of illness.



AH-QF-RD-04

**DEPARTMENT OF RADIOLOGY**

<b>Patient's Details</b> :	Mr. SANTOSH KUMAR		M		039Y
<b>UHID</b> :	AHJN.0000146965	<b>Ward/Bed No.</b> :			AHC / AHC
<b>I.P.No./Bill No.</b> :	AHBHC119792	<b>Scanned on</b> :			21-Mar-2023 10:49
<b>Accession Number</b> :	10601.223025984	<b>Reported On</b> :			21-Mar-2023 14:09:43
<b>Referring Doctor</b> :	null				

**ULTRASOUND WHOLE ABDOMEN SCREENING**

*Clinical Information: - Routine health checkup.*

*Liver appears normal in size, shows diffuse increased parenchymal echogenicity. No focal parenchymal lesions identified. No evidence of intra/extrahepatic biliary tree dilatation noted. Portal vein appears to be of normal size.*

*Gall bladder is moderately distended. No definite calculi identified. No evidence of abnormal wall thickening noted.*

*Spleen appears normal in size, shape and echopattern. No focal parenchymal lesions identified.*

*Pancreas: Visualized head appears normal. Rest obscured by bowel gas shadows.*

*Both kidneys appear normal in size, shape and echopattern. Corticomedullary differentiation appears maintained. No sonological evidence of calculi or hydronephrosis seen on either side.*

*Urinary bladder is moderately distended and appears normal. No evidence of abnormal wall thickening noted.*

*Prostate appears normal in size. Normal echopattern noted within the gland.*

*No evidence of ascites or pleural effusion seen.*

=====

**IMPRESSION:**

*Fatty liver.*

- *Suggested clinical correlation.*

=====

(Enclosed report) *MI.*

**DR. SHADAB ALAM**  
**ASSOCIATE CONSULTANT**  
**RADIOLOGIST**

**N.B. :** This is only a professional opinion and not the final diagnosis. Radiological investigations are subject to variations due to technical limitations. Hence, correlation with clinical findings and other investigations should be carried out to know true nature of illness.

AH-QF-RD-04

**DEPARTMENT OF RADIOLOGY**

<b>Patient's Details</b> :	Mr. SANTOSH KUMAR		M	039Y
<b>UHID</b> :	AHJN.0000146965	<b>Ward/Bed No.</b> :		AHC / AHC
<b>I.P.No./Bill No.</b> :	AHBHC119792	<b>Scanned on</b> :		21-Mar-2023 10:49
<b>Accession Number</b> :	10601.223025984	<b>Reported On</b> :		21-Mar-2023 14:09:43
<b>Referring Doctor</b> :	null			

---END OF THE REPORT---

N.B. : This is only a professional opinion and not the final diagnosis. Radiological investigations are subject to variations due to technical limitations. Hence, correlation with clinical findings and other investigations should be carried out to know true nature of illness.



Dr. MEHTA  
MBBS, DNB (Phys. Medicine)  
Senior Consultant  
Reg. No. : ANP20010000845KTK

AUJN - 148965

Place Label Here

MR. SANTOSH KUMAR

AA - 30.

If label not available, write Pt. Name, UHID No., Age, Sex, Date, Name of Treating Physician

Allergies :  NIL	<b>Fall Risk Assessment</b>		Wt: 76.8	Ht: 167.2	T: 64	BP: 131/70
	H/o fall (within 1 year)	Yes No				
Mobility Aid	Yes No					
Gait	Dep. Indep.	Pain	0	/10	<input checked="" type="checkbox"/> Psychological & Social Assessment done	

① HbA1c - 5.9% .

② LDC - C - 118

③ Fatty liver

④ TMT - Negative

- neg

Adv

Diabetic, low fat diet  
weight reduction  
Regular exercise

Kindly get this document scanned at the counter for the record purpose

*[Signature]*  
Signature and Date



# APOLLO HOSPITALS

### Patient Details

Name: SANTOSH KUMAR ID: AHJN146965  
 Date: 21-Mar-23  
 Age: 39 y Sex: M

Time: 10:58:15

Height: 167 cms

Weight: 760 Kgs



### Interpretation

GOOD EFFORT TOLERANCE  
 NORMAL HR AND BP RESPONSE  
 NO ANGINA OR ARRHYTHMIAS  
 NO SIGNIFICANT ST-T CHANGES NOTED  
 IMP.-STRESS TEST NEGATIVE FOR INDUCIBLE ISCHEMIA.

Ref Doctor: AHC

Doctor: DR K M NAIR



R Rate 55

P-R 124

Q-RSD 109

Q-T 426

Q-Tc 408

---AXI S---

P 65

Q-RS 48

T 37

12 Lead: Standard Placement



APUN000140006  
MR. SANTOSH KUMAR  
Age: 38 Year(s) 10 Mo(s) 19 Day(s)  
21 Mar 2023 8:55:19 AM



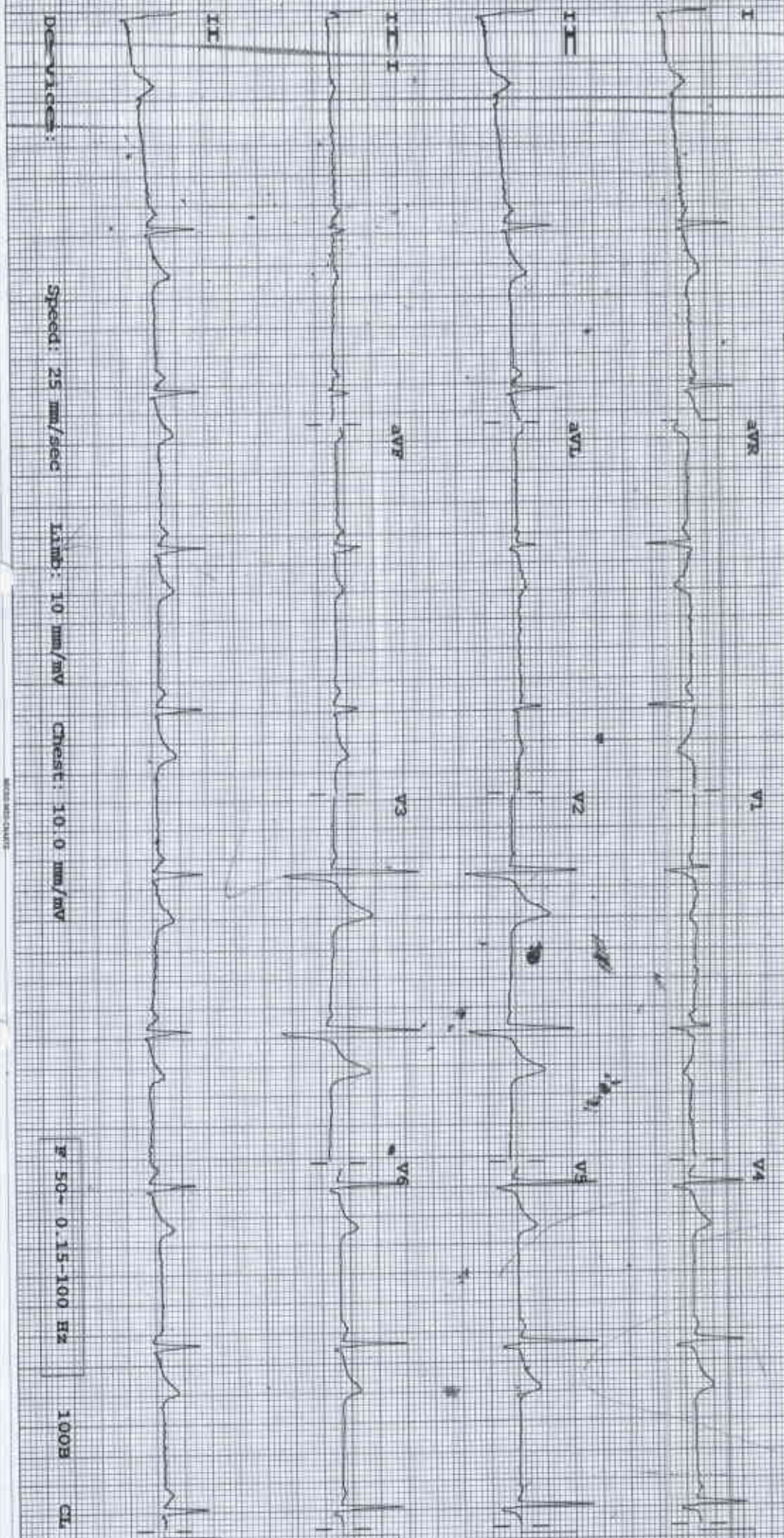

Devices:

Speed: 25 mm/sec

Gain: 10 mm/mV

Chart: 10.0 mm/mV

F 50-0.15-100 Hz

1000

CL