Age / Gender: 50/Male  
Patient ID: CVAR0053242122  
Patient Name: Mr.ALOK KUMAR SRIVASTAVA-  
PKG10000236

Date and Time: 23rd Aug 21 11:13 AM



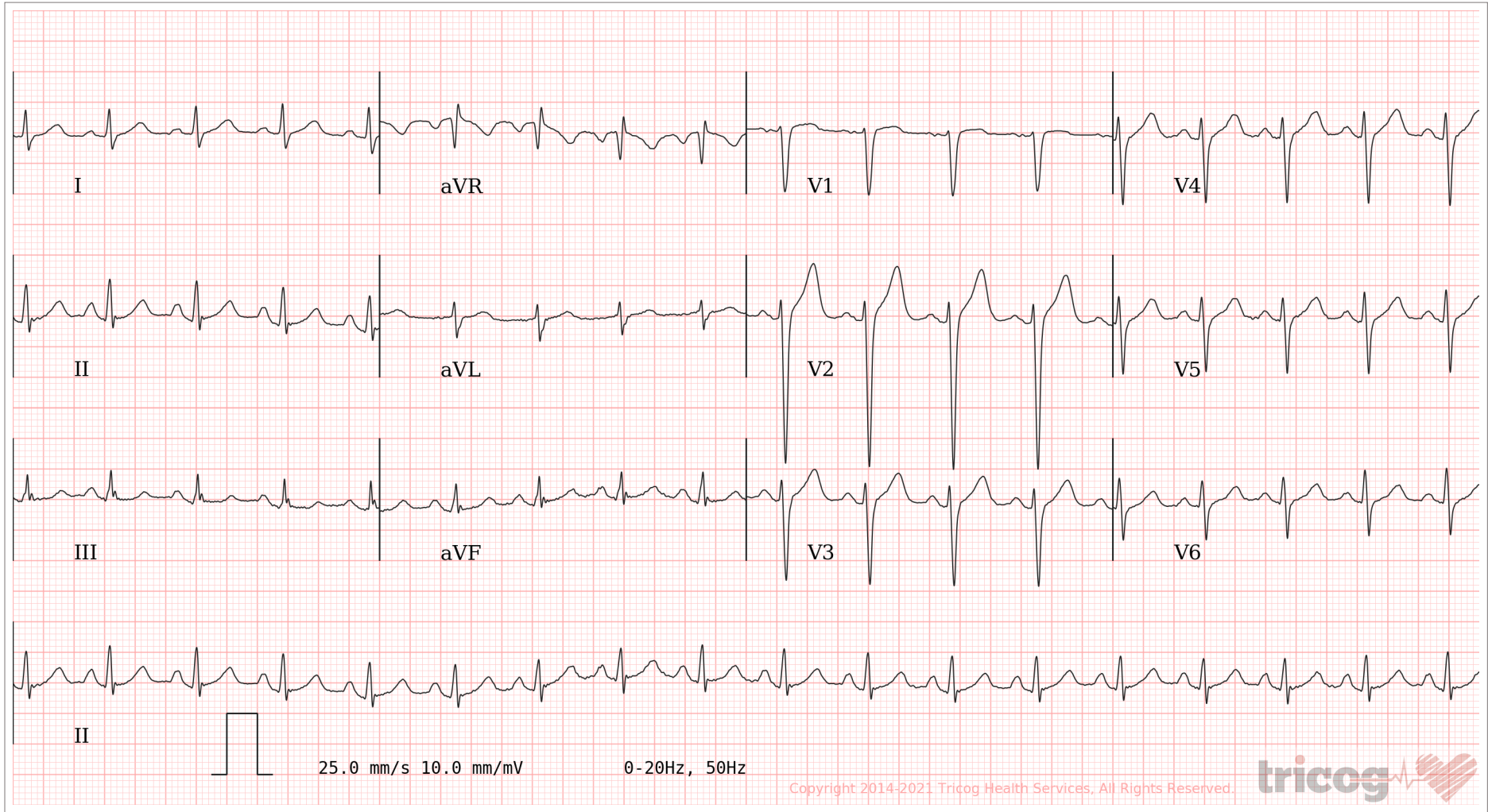

AR: 110 bpm VR: 110 bpm QRSD: 92 ms QT: 334 ms QTc: 452 ms PRI: 134 ms P-R-T: 63° 82° 46°

ECG Within Normal Limits: Sinus Tachycardia. Please correlate clinically.

AUTHORIZED BY

Dr. Charit  
MD, DM: Cardiology

REPORTED BY

Dr. Velmurugan. J